



Article Predictive Factors for Pancreatic Cancer and Its Early Detection Using Special Pancreatic Ultrasonography in High-Risk Individuals

Junko Fukuda ^{1,†}, Kenji Ikezawa ^{2,*,†}, Miho Nakao ¹, Suetsumi Okagaki ¹, Reiko Ashida ¹, Tatsuya Ioka ¹, Ryoji Takada ², Takuo Yamai ², Nobuyasu Fukutake ², Hiroyuki Uehara ², Shigenori Nagata ³, Hidenori Takahashi ⁴, Takahiro Tabuchi ⁵, Sachiko Tanaka ¹, Kazuyoshi Ohkawa ² and Kazuhiro Katayama ^{1,2}

- ¹ Department of Cancer Survey and Gastrointestinal Oncology, Osaka International Cancer Institute, Osaka 541-8567, Japan; fukuda-ju@mc.pref.osaka.jp (J.F.); nakao-mi@mc.pref.osaka.jp (M.N.); kanis@opho.jp (S.O.); rashida@goo.jp (R.A.); ioka-ta@umin.ac.jp (T.I.); sachi686@coccoa.plala.or.jp (S.T.); k.katayama@hosp.kaizuka.osaka.jp (K.K.)
- ² Department of Hepatobiliary and Pancreatic Oncology, Osaka International Cancer Institute, Osaka 541-8567, Japan; ryoji.takada@oici.jp (R.T.); takuo.yamai@oici.jp (T.Y.);
- fukutake-no@mc.pref.osaka.jp (N.F.); uehara@oici.jp (H.U.); kazuyoshi.ohkawa@oici.jp (K.O.)
 Department of Diagnostic Pathology and Cytology, Osaka International Cancer Institute, Osaka 541-8567, Japan; shnagata@oici.jp
- ⁴ Department of Surgery, Osaka International Cancer Institute, Osaka 541-8567, Japan; takahasi-hi@mc.pref.osaka.jp
- ⁵ Cancer Control Center, Osaka International Cancer Institute, Osaka 541-8567, Japan; tabuti-ta@mc.pref.osaka.jp
- Correspondence: ikezawa-ke@oici.jp; Tel.: +81-6-6945-1181
- † Co-first authorship.

Simple Summary: The early detection of pancreatic cancer is required to improve prognosis. We aimed to analyze the predictive factors of neoplastic progression in patients at high risk for pancreatic cancer and examined the efficiency of surveillance using transabdominal special ultrasonography focusing on the pancreas (special pancreatic US). On long-term surveillance with special pancreatic US of 498 patients who had main pancreatic duct (MPD) dilatation (≥ 2.5 mm) and/or pancreatic cysts (≥ 5 mm), neoplastic progression developed in 11 patients (2.2%). Findings of both MPD dilatation and pancreatic cysts, MPD growth (≥ 0.2 mm/year) and cyst growth (≥ 2 mm/year) during surveillance were risk factors for neoplastic progression. Periodic surveillance using special pancreatic US allowed the early diagnosis of neoplastic progression (stage 0/I: 72.7%), leading to a favorable prognosis (overall survival: 8.8 years). This study clarified the efficiency of surveillance with special pancreatic US for high-risk individuals and key changes during surveillance to watch for.

Abstract: Because pancreatic cancer has a dismal prognosis, a strategy for early diagnosis is required. This study aimed to identify predictive factors of neoplastic progression in patients at high risk for pancreatic cancer and examined the efficiency of surveillance using transabdominal special ultrasonography focusing on the pancreas (special pancreatic US). Patients with slight main pancreatic duct (MPD) dilatation (\geq 2.5 mm) and/or pancreatic cysts (\geq 5 mm) were enrolled in a prospective surveillance study with special pancreatic US in a Japanese cancer referral center. A total of 498 patients undergoing surveillance for \geq 3 years were included. During the median follow-up of 5.9 years, neoplastic progression developed in 11 patients (2.2%), including 9 patients who underwent pancreatectomy. Eight patients (72.7%) were diagnosed with stage 0/I disease, with an overall survival duration of 8.8 years. Findings of both MPD dilatation and pancreatic cysts at initial surveillance, MPD growth (\geq 0.2 mm/year) and cyst growth (\geq 2 mm/year) during surveillance were identified as independent risk factors for neoplastic progression. In summary, surveillance with special pancreatic US for high-risk individuals contributed to earlier detection of neoplastic progression, leading to a favorable prognosis. During surveillance, attention should be paid to MPD growth as well as to cyst growth.



Citation: Fukuda, J.; Ikezawa, K.; Nakao, M.; Okagaki, S.; Ashida, R.; Ioka, T.; Takada, R.; Yamai, T.; Fukutake, N.; Uehara, H.; et al. Predictive Factors for Pancreatic Cancer and Its Early Detection Using Special Pancreatic Ultrasonography in High-Risk Individuals. *Cancers* **2021**, *13*, 502. https://doi.org/ 10.3390/cancers13030502

Received: 22 December 2020 Accepted: 25 January 2021 Published: 28 January 2021

Publisher's Note: MDPI stays neutral with regard to jurisdictional claims in published maps and institutional affiliations.



Copyright: © 2021 by the authors. Licensee MDPI, Basel, Switzerland. This article is an open access article distributed under the terms and conditions of the Creative Commons Attribution (CC BY) license (https:// creativecommons.org/licenses/by/ 4.0/).

1. Introduction

The number of pancreatic cancer (PC) patients is increasing, and PC has become the third leading cause of cancer-related death in the United States [1,2]. PC has a poor prognosis, with a 5-year overall survival rate of 9% [1]. Approximately 80% of PC patients are diagnosed with metastatic or locally advanced disease because PC causes no or nonspecific symptoms in the early stage [3]. On the other hand, the 5-year survival rate of patients with tumors smaller than 10 mm (TS1a) was 80.4%, and that of patients with UICC stage 0 disease reached 85.8% [4,5]. Therefore, the development of a strategy for early diagnosis is required for improving the prognosis of PC [6].

There are several risk factors for PC, such as smoking history, chronic pancreatitis, diabetes mellitus and family history [7]. Based on a prospective follow-up, we previously reported that slight dilatation of the main pancreatic duct (MPD) (≥ 2.5 mm) and the presence of pancreatic cysts were also risk factors for the subsequent development of PC [8]. Therefore, periodic follow-up for patients who have slight MPD dilatation and/or pancreatic cysts could be a promising strategy for the early detection of PC.

Conventional transabdominal ultrasonography (US) is a useful screening examination for pancreatic diseases because of its minimal invasiveness. However, it has the following disadvantages. Its sensitivity for the detection of PC is approximately 75–89% [9], and its capability to detect PC is reduced by obesity or the presence of gastric gas [10]. To overcome these disadvantages of conventional US, we developed a special US examination focusing on the pancreas (hereafter referred to as special pancreatic US) [8,10–14]. Special pancreatic US is performed in the sitting position following the ingestion of liquid to reduce the effect of gastric gas [10].

Recently, Canto et al. reported that in a long-term follow-up study of high-risk individuals who had genetic factors of family history, most pancreatic ductal adenocarcinomas (PDACs) (9/10) were determined to be resectable [15]. They also identified radiologic features related to neoplastic progression. Although radiologic changes could be an important clue to the earlier detection of neoplastic progression, the characteristics of radiologic changes associated with neoplastic progression remain to be established. This study aimed to identify risk factors for predicting progression in terms of changes in imaging findings during surveillance with special pancreatic US as well as baseline characteristics at initial surveillance among patients at high risk of PC (patients with slight MPD dilatation and/or pancreatic cysts). We also examined the efficacy of periodic follow-up using special pancreatic US for detecting neoplastic progression in early stages.

2. Materials and Methods

2.1. Study Design and Patients

From 1998, we performed a prospective surveillance study with special pancreatic US (every 3–6 months) in patients with pancreatic diseases including MPD dilatation and pancreatic cysts in a Japanese cancer referral center. From June 2007 to December 2010, after excluding 87 patients whose pancreas was not clearly visualized by special pancreatic US, 625 patients with MPD dilatation and/or pancreatic cysts were enrolled in a new prospective surveillance study at our institution (Figure 1). Special pancreatic US was performed twice per year, and magnetic resonance imaging (MRI) was performed once per year. Written informed consent was obtained from all participants. The inclusion criteria were as follows:

MPD dilatation (\geq 2.5 mm) and/or pancreatic cysts (\geq 5 mm);

Age less than 80 years old;

Eastern Cooperative Oncology Group performance status score of 0 or 1; No active or recent malignancies of other organs; and Clear visualization of at least three of the five parts of the pancreas (uncinate process, head, body, body–tail, and tail) on special pancreatic US.

Clinical findings and imaging characteristics were tracked over time from enrollment (or April 2005 in patients who had already undergone periodic surveillance with special pancreatic US) to the last follow-up by prospective recording up to February 2014. At initial surveillance, special pancreatic US, blood chemistry, and tumor marker tests were performed in all subjects.

Special pancreatic US was performed by following a previously published protocol [8,10,11]. With the patient in the sitting position (the Fowler position) for more than 20 min, at least 12 standard images of the pancreas were obtained before and after the ingestion of 350 mL of liquid to observe the whole pancreas according to a manual of procedures for decreasing inter-examiner differences. The Fowler position is the standard position during special pancreatic US because the liver descends to the pancreas and serves as an acoustic window for clear visualization of the pancreas. To allow patients to maintain this position without increasing abdominal muscle pressure or without feeling stress, we used an examination table with an adjustable backrest set at an approximately 60-degree angle. After screening the pancreas by changing the patient's position, such as to the right lateral decubitus position and the left lateral decubitus position, the liquid-filled stomach method was used to eliminate the effect of gastric gas and to improve visualization of the pancreatic body–tail. At our institution, the patients ingested 350 mL of commercially available black tea with milk or green tea.

The MPD diameter was measured at the body of the pancreas on the magnified image before and after ingestion, and the larger size was used as the baseline value. The cyst size was defined as the major axis diameter. Special pancreatic US was conducted mainly by sonographers with \geq 7 years of experience. The recorded images were reviewed by gastroenterologists with \geq 5 years of experience. The major ultrasound diagnostic devices used for special pancreatic US were as follows: LOGIQ 7 (GE Healthcare, Milwaukee, WI, USA) with a 2–5.5 MHz wide-band convex probe; EUB-6500 and EUB-8500 (HITACHI, Tokyo, Japan); SSD5500 and SSD1700 (Aloka, Tokyo, Japan) with a 3–6 MHz wide-band convex probe; Aplio 500 and Aplio XG (TOSHIBA, Tokyo, Japan) with a 3–6 MHz wide-band microconvex probe.

Periodic examinations were primarily performed with only special pancreatic US, although MRI was also performed once per year in the new surveillance study from June 2007. When MRI was not indicated, contrast-enhanced computed tomography (CT) was alternatively used. According to each subject's condition, the patients underwent detailed clinical examinations, including contrast-enhanced CT, MRI, endoscopic retrograde cholangiopancreatography (ERCP) with pancreatic juice cytology, endoscopic ultrasound (EUS), EUS-guided fine-needle aspiration (EUS-FNA), and/or other examinations. In the patients with neoplastic progression, the clinical course after diagnosis was followed up with medical records at our institution and/or outside medical records, when applicable, up to June 2020. In the patients who underwent upfront pancreatectomy, the date of the procedure was determined as the starting point for evaluating survival. In the patients who underwent pancreatectomy after neoadjuvant therapy or those who did not undergo surgery, the date of treatment initiation for PC (chemotherapy) was defined as the starting point for the analysis of survival.

The endpoint was neoplastic progression defined as the development of pathologically proven PDAC, intraductal papillary mucinous neoplasm (IPMN) with associated invasive carcinoma and/or intraductal papillary mucinous neoplasm high-grade dysplasia (IPMN-HGD). The final diagnoses of these neoplasms were determined by pancreatic juice cytology during ERCP, EUS-FNA or surgical pathology. Pathological diagnoses were confirmed by an expert pathologist (S.N.), and pretherapeutic staging was performed according to the UICC staging system (8th edition) [16].

Because this study evaluated the cumulative incidence of neoplastic progression and identified its predictors during surveillance, we excluded patients who satisfied the following conditions: (1) periodic surveillance for less than 3 years after the initiation of surveillance (n = 88); (2) a diagnosis of serous cystic neoplasm, mucinous cystic neoplasm, pancreatic neuroendocrine neoplasm or chronic pancreatitis on imaging and/or pathology (n = 31); (3) MPD dilatation ≥ 10 mm or a mural nodule (≥ 5 mm) detected at surveillance initiation (n = 7); and (4) the presence of suspected PC during surveillance with patient refusal to undergo further examination (n = 1). After excluding these patients from the 625 enrolled patients, the data of 498 remaining patients, including the patients with IPMN, were used for the present analysis (Figure 1). The present study was approved by the Institutional Review Board at Osaka International Cancer Institute (No. 1802069357-2) and performed in accordance with the Declaration of Helsinki.



Figure 1. Flow chart of patient selection. MPD, main pancreatic duct; US, ultrasonography; SCN, serous cystic neoplasm; MCN, mucinous cystic neoplasm; pNEN, pancreatic neuroendocrine neoplasm; PC, pancreatic cancer.

2.2. Statistical Analysis

Categorical variables are described as percentages, and continuous variables are presented as the median and interquartile range (IQR). Patient characteristics were compared using Fisher's exact test for categorical variables or the Mann–Whitney U-test for continuous variables. The MPD diameter, number of cysts and maximal cyst diameter were collected using special pancreatic US.

To examine factors associated with neoplastic progression, hazard ratios (HRs) and 95% confidence intervals (CIs) were calculated using the proportional hazards model for competing risks [17]. Factors with a *p*-value < 0.10 on univariate analysis were entered into the multivariate logistic regression models. The MPD growth rate (diameter difference from the initial to the last surveillance visit/follow-up period [mm/year]) and the cyst growth rate (size difference from the initial to the last surveillance visit/follow-up period [mm/year]) were calculated. Patient survival time was analyzed using the Kaplan–Meier method, and differences were evaluated using the log-rank test. Statistical analyses were performed using EZR (Saitama Medical Center, Jichi Medical University, Saitama, Japan), a graphical interface for the R Commander software package for Windows (version 1.50) [18]. *p* values less than 0.05 were considered statistically significant.

3. Results

3.1. Patient Characteristics

The characteristics of the 498 patients included in the present study are summarized in Table 1. Two hundred five patients (41.2%) were men, and the median age was 65 years (IQR, 59–70 years). The median diameter of the MPD was 2.35 mm (IQR, 1.7–3.2 mm). The proportion of patients whose MPD was less than 5 mm in diameter was 95.0% (473/498). The median number of pancreatic cysts was 1 (IQR, 1–2). The median maximal cyst diameter was 14.0 mm (IQR, 9.3–20.0 mm). The median levels of carbohydrate antigen 19-9 (CA19-9), pancreas amylase (P-amylase), elastase, alkaline phosphatase (ALP), and fasting blood sugar (FBS) were 12 IU/mL (IQR, 8–22 IU/mL), 31 IU/L (IQR, 25–38.75 IU/L), 112 ng/dL (IQR, 84–156 ng/dL), 213 IU/L (IQR, 177–262 IU/L) and 95 mg/dL (IQR, 88–101 mg/dL), respectively.

Table 1. Baseline characteristics of the study patients at initial surveillance.

		Total (<i>n</i> = 498)	Progressor $(n = 11)$	Non-Progressor $(n = 487)$	<i>p</i> -Value	
Age, median (IQR), years		65 (59–70)	65 (59–70)	65 (59–70)	0.784	
Sex	Male, n (%) Female, n (%)	205 (41.2) 293 (58.8)	4 (36.4) 7 (63.6)	201 (41.3) 286 (58.7)	>0.999	
MPD, median (IQR), mm		2.35 (1.7–3.2)	3.8 (2.7–9.2)	2.3 (1.7–6.3)	0.005	
C	Median number	1 (1–2)	2 (0.5–2)	1 (1–2)	0.243	
Cyst	Max cyst size median (IQR), mm	14.0 (9.3–20.0)	17.5 (15.0–22.5)	13.0 (9.2–20.0)	0.087	
CA19-9, median (IQR), IU/mL		12 (8–22)	18 (12.5–23.75)	12 (8–21)	0.060	
P-amylase, median (IQR), IU/L		31 (25–38.75)	22.5 (6-24)	31 (25–39)	0.107	
Elastase, median (IQR), ng/dL		112 (84–156)	108 (72–169.5)	113 (84–156)	0.900	
ALP, median (IQR), IU/L		213 (177.25–262)	217 (167–248.5)	213 (178–252.5)	0.441	
FBS, median (IQR), mg/dL		95 (88–101)	100 (95–116)	95 (88–101)	0.030	

IQR, interquartile range; MPD, main pancreatic duct; CA19-9, carbohydrate antigen 19-9; P-amylase, pancreatic amylase; ALP, alkaline phosphatase; FBS, fasting blood sugar. Statistically significant at p < 0.05.

3.2. Cumulative Incidence of Neoplastic Progression

The median follow-up time for the entire cohort was 5.9 years (range: 3.0–8.8 years). Eleven of 498 patients (2.2%) had neoplastic progression. The cumulative incidence of neoplastic progression is shown in Supplementary Figure S1. The incidence at 5 years from initial surveillance was 2.0%, and the 8-year incidence was 3.9%. The median time from initial surveillance to neoplastic progression was 4.8 years (range: 3.0–8.0 years). The incidence in the patients with both findings of slight MPD dilatation (\geq 2.5 mm) and pancreatic cysts at initial surveillance was significantly higher than that in the patients with a single finding (either slight MPD dilatation or pancreatic cysts) (p = 0.008). At 5 years, the incidence in the patients with both findings was 6.4%, that in the patients with only MPD dilatation was 1.0%, and that in the patients with only pancreatic cysts was 0.8% (Figure 2).

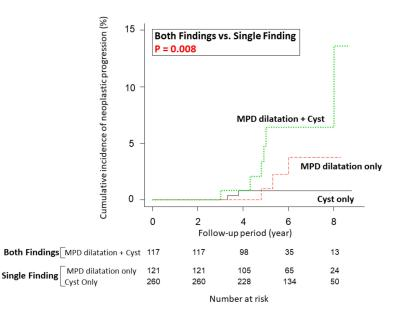

Figure 2. Comparison of the cumulative incidence of neoplastic progression in terms of MPD dilatation (\geq 2.5 mm) and the presence of pancreatic cysts (\geq 5 mm) at initial surveillance. The incidence at 5 years was 6.4% in patients with MPD dilatation (\geq 2.5 mm) and cysts, 1.0% in patients with only MPD dilatation, and 0.8% in patients with only pancreatic cysts. MPD, main pancreatic duct.

Detailed information on these 11 patients with neoplastic progression is summarized in Table 2. The final diagnosis was PDAC in five patients (including one carcinoma-in-situ and two PDACs concomitant with IPMN), IPMN with associated invasive carcinoma in three patients and IPMN-HGD in three patients. Findings leading to a detailed examination were obtained by special pancreatic US in eight patients, MRI in one patient, contrast-enhanced CT in one patient and symptoms (weight loss and back pain) in one patient. Among the eight patients whose initial findings were obtained by special pancreatic US, the same findings were detected by CECT or MRI in three patients (No. 2, No. 3, and No. 10). On the other hand, in the other five patients, echoic lesions (masses or mural nodules) were not detected by CECT performed as a detailed examination (No. 4, No. 5, No. 6, No. 8, and No. 9). All cases of neoplastic progression were cytopathologically confirmed by pancreatic juice cytology during ERCP (n = 7) or EUS-FNA (n = 4). Among the 11 patients with neoplastic progression, two patients did not undergo surgery. One patient (No. 7) was diagnosed with resectable PDAC (cT2N0M0, stage IB), but liver metastasis was detected during neoadjuvant chemotherapy. The other patient (No. 1) underwent chemotherapy due to a diagnosis of locally-advanced unresectable cancer (IPMN with associated invasive carcinoma) (cT4N0M0, stage III). The remaining nine patients underwent pancreatectomy (upfront surgery, 7; surgery after neoadjuvant therapy, 2). These neoplasms were classified as stage 0 in four patients, stage IA in two patients, stage IB in one patient, stage IIB in one patient and stage III in one patient. In patient No. 10, cyst growth and the appearance of mural nodules were detected with special pancreatic US (Figure 3). After confirming malignancy with pancreatic juice cytology during ERCP, this patient underwent total pancreatectomy (final diagnosis: IPMN-HGD) and survived without recurrence. In summary, among 11 patients with neoplastic progression, 8 patients (72.7%) had UICC stage 0 or I disease.

Among the patients with neoplastic progression, the median overall survival time was 8.8 years (Supplementary Figure S2). The median overall survival time of the eight patients who were diagnosed with UICC stage 0 or I disease was significantly longer than that of the three patients who were diagnosed with UICC stage II or III disease (8.8 years vs. 2.1 years (p = 0.013)) (Figure 4). There was no significant difference in overall survival between the six patients with neoplastic progression derived from IPMN and the other five patients with PDAC (including two PDACs concomitant with IPMN) (p = 0.805).

		Initial US		Ir	Initial US		Initial US		Initial US		Last US			Findings Leading to a Detailed Examination								
Patient Number Age, Ye	Age, Years/Sex		Cyst	— м	- חי	Cyst		- MPD	Imaging Modality	Findings/Location Time to Detection, Year	Diagnostic Method	Final Diagnosis	Management	c/pTNM Classification	Stage (UICC 8th)	OS, Year	Cause of Death					
		Num	ber Siz	e		Numbe	er Size	MI D	iniuging would be	Tinanigo, Location	,											
1	79/M	2	18.0) 5	1	5	20.0	9.8	CECT	Hypovascular tumor/head	4.9	ERCP/PJC	IPMN with associated invasive carcinoma	No surgery (Chemotherapy)	cT4N0M0	cStage III	Died, 2.1	Cancer progression				
2	80/M	4	33.0) 9	2	4	54.0	18.4	US	Hypoechoic mass/head	8.0	EUS-FNA	IPMN with associated invasive carcinoma	PD	pT3N2M0	pStage III	Died, 1.7	Cancer progression				
3	75/F	0	-	4	3	0	-	7.5	US	Rapid MPD dilata- tion/body	6.0	ERCP/PJC	PDAC (in situ)	PD	pTisN0M0	pStage 0	Alive, 8.7	NA				
4	74/F	2	16.0) 3	4	4	35.0	3.5	US	Cyst growth with appearance of a mural nodule/head	3.0	ERCP/PJC	IPMN-HGD	PD	pTisN0M0	pStage 0	Died, 8.8	Other disease				
5	71/F	2	12.0) 2	2	5	19.0	3.6	US	Hypoechoic mass/head	3.8	EUS-FNA	IPMN with associated invasive carcinoma	PD	pT2N1M0	pStage IIB	Died, 5.3	Cancer progression				
6	68/F	1	17.0) 1	2	2	19.0	1.6	US	Hypoechoic mass/body	3.3	ERCP/PJC	IPMN-HGD	DP	pTisN0M0	pStage 0	Alive, 11.0	NA				
7	70/F	3	19.0) 4	4	4	27.0	2.7	Symptoms *	-	5.0	ERCP/PJC	PDAC concomitant with IPMN	No surgery (Chemotherapy)	cT2N0M0	cStage IB	Died, 3.4	Cancer progression				
8	64/F	0	-	2	8	1	17.0	4.0	US	Hypoechoic mass/body- tail	5.3	EUS-FNA	PDAC	PD after NACRT	ycT1bN0M0 (ypT0N0M0 <no residual="" tumor="">)</no>	ycStage IA	Alive, 7.5	NA				
9	64/F	0	-	2	.6	0	-	5.1	US	Hypoechoic mass/body	4.8	ERCP/PJC	PDAC	PD	pT1bN0M0	pStage IA	Died, 5.0	Cancer progression				
10	62/M	1	40.0) 6	5	2	50.0	13.0	US	Cyst growth with appearance of a mural nodule/body	4.8	ERCP/PJC	IPMN-HGD	TP	pTisN0M0	pStage 0	Alive, 9.3	NA				
11	61/M	2	11.0) 3	.8	3	27.0	5.7	MRI	Solid mass/tail	4.3	EUS-FNA	PDAC concomitant with IPMN	DP after NACRT	ycT2N0M0 (ypT1bN0M0)	ycStage IB	Alive, 3.4	NA				

Table 2. Characteristics of pat	tients with neoplastic pr	ogression detected durin	g surveillance with spe	ecial pancreatic ultrasound.

US, ultrasonography; MPD, main pancreatic duct; OS, overall survival; M, male; F, female; CECT, contrast-enhanced computed tomography; MRI, magnetic resonance imaging; ERCP, endoscopic retrograde cholangiopancreatography; PJC, pancreatic juice cytology; EUS-FNA, endoscopic ultrasound-guided fine-needle aspiration; IPMN, intraductal papillary mucinous neoplasm; HGD, high-grade dysplasia; PD, pancreatoduodenectomy; DP, distal pancreatectomy; NACRT, neoadjuvant chemoradiation; TP, total pancreatectomy; NA, not applicable. * Symptoms: weight loss and back pain.

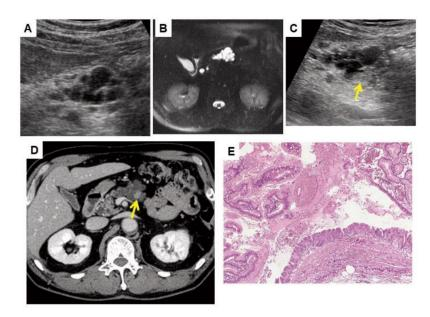

Figure 3. Images of a 62-year-old man who subsequently developed IPMN-HGD (patient No. 10 in Table 2). (**A**) Special pancreatic US at initial surveillance revealed a 40-mm multilocular cyst in the pancreatic body. (**B**) Abdominal MRI at initial surveillance revealed a multilocular cyst that was diagnosed as branched-duct IPMN. (**C**) Special pancreatic US 4.8 years after the initiation of surveillance revealed a 10 mm mural nodule (MN) (arrow) in the pancreatic cyst. The cyst size increased to 50 mm. (**D**) Contrast-enhanced CT revealed enhancement of the MN (arrow). (**E**) Histological examination revealed IPMN-HGD in the resected pancreas (total pancreatectomy; hematoxylin-eosin stain, original magnification ×100). The patient was still alive without recurrence 9.3 years after surgical resection.

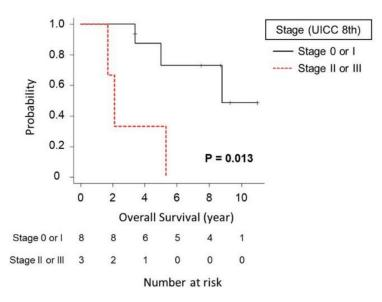

Figure 4. Comparison of overall survival between patients with neoplastic progression who were diagnosed with stage 0 or I disease and those who were diagnosed with stage II or III disease. The median overall survival time of the eight patients who were diagnosed with UICC stage 0 or I disease was significantly longer than that of the three patients who were diagnosed with UICC stage II or III disease (8.8 years vs. 2.1 years (p = 0.013)).

3.3. Factors Associated with Neoplastic Progression

Baseline patient characteristics at surveillance initiation were compared between progressors and non-progressors (Table 1). The MPD diameter was significantly larger in progressors than in non-progressors (median (IQR), 3.8 mm (2.7–9.2 mm) vs. 2.3 mm (1.7–6.3 mm); p = 0.005). The FBS level was significantly higher in progressors (median (IQR), 100 mg/dL (95–116 mg/dL) vs. 95 mg/dL (88–101 mg/dL); p = 0.030). There were no significant differences in age, sex, cyst number, maximum cyst diameter, or CA19-9, P-amylase, elastase or ALP levels. In terms of baseline characteristics, the univariate logistic regression analysis revealed that findings of both slight MPD dilatation and the presence of pancreatic cysts as well as the FBS level were significant risk factors for neoplastic progression (Table 3). On multivariate analysis, these two factors were identified as significant risk factors for neoplastic progression (Table 3). Findings of both slight MPD dilatation and pancreatic cysts at initial surveillance were significantly associated with neoplastic progression (HR: 5.095, 95% CI: 1.519–17.090, p = 0.008). A higher FBS level (\geq 95 mg/dL) was also revealed as a statistically significant factor associated with neoplastic progression (HR: 4.412, 95% CI: 1.027–18.950, p = 0.046).

On univariate analysis of factors associated with neoplastic progression in terms of changes in imaging findings during surveillance, the MPD growth rate ($\geq 0.2 \text{ mm/year}$), an increase in the cyst number and the cyst growth rate ($\geq 2 \text{ mm/year}$) were significant risk factors for neoplastic progression (Table 4). On multivariate analysis of these three factors, the MPD growth rate and the cyst growth rate were identified as independent risk factors for neoplastic progression (MPD growth rate, HR: 17.600, 95% CI: 3.547–87.310, *p* < 0.001; cyst growth rate, HR: 4.417, 95% CI: 1.240–15.740, *p* = 0.022) (Table 4).

Factor		Univariate	Multivariate			
Factor		HR (95% CI)	p Value	HR (95% CI)	p Value	
	<65 years	1				
Age	\geq 65 years	1.725 (0.502–5.935)	0.39			
-	Female	1				
Sex	Male	0.850 (0.250-2.885)	0.79			
MPD dilatation (\geq 2.5 mm) and/or	Single finding (either MPD dilatation or cysts)	1		1		
pancreatic cysts (\geq 5 mm)	Both findings	5.082 (1.537-16.810)	0.008	5.095 (1.519–17.090)	0.008	
Max cyst size	<15 mm	1				
	≥15 mm	3.742 (0.745–18.810)	0.11			
CA19-9	<15 IU/mL	1				
	\geq 15 IU/mL	2.162 (0.610–7.661)	0.23			
P-amylase	<30 IU/L	1				
	≥30 IU/L	0.469 (0.148–1.490)	0.2			
Elastase	<110 IU/mL	1				
Lindude	$\geq 110 IU/mL$	0.726 (0.226–2.337)	0.59			
ALP	<215 IU/mL	1				
2 200	\geq 215 IU/mL	1.204 (0.363–3.988)	0.76			
FBS	<95 mg/dL	1		1		
100	≥95 mg/dL	4.397 (0.998–19.37)	0.05	4.412 (1.027–18.950)	0.046	

Table 3. Univariate and multivariate analyses of factors associated with neoplastic progression in terms of baseline characteristics at initial surveillance.

HR, hazard ratio; CI, confidence interval; MPD, main pancreatic duct; P-amylase, pancreatic amylase; ALP, alkaline phosphatase; FBS, fasting blood sugar. Statistically significant at p < 0.05.

Fester		Univariate		Multivariate		
Factor		HR (95% CI)	p Value	HR (95% CI)	p Value	
MPD errorath rate (mean	<0.2 mm	1		1		
MPD growth rate/year –	$\geq 0.2 \text{ mm}$	30.150 (7.055–128.800)	<0.001	17.600 (3.547–87.310)	<0.001	
Ta and the state of the second second	No	1		1		
Increase in cyst number –	Yes	4.793 (1.251–18.360)	0.022	3.339 (0.986–11.310)	0.053	
Creat aire arrest the mate (arrest	<2 mm	1		1		
Cyst size growth rate/year –	$\geq 2 \text{ mm}$	11.740 (3.342–41.260)	<0.001	4.417 (1.240–15.740)	0.022	

Table 4. Univariate and multivariate analyses of factors associated with changes in imaging findings during surveillance in relation to neoplastic progression.

HR, hazard ratio; CI, confidence interval; MPD, main pancreatic duct. Statistically significant at p < 0.05.

4. Discussion

The purpose of the present study was to identify risk factors for predicting progression in patients with slight MPD dilatation (\geq 2.5 mm) and/or the presence of pancreatic cysts $(\geq 5 \text{ mm})$ undergoing long-term surveillance with special pancreatic US. We demonstrated that findings of both MPD dilatation and the presence of pancreatic cysts at initial surveillance were identified as independent predictive factors of neoplastic progression. We previously showed that patients with findings of both slight MPD dilatation and pancreatic cysts had a higher risk of PC than patients with no finding [8]. While this previous study did not show a direct comparison of PC risk between the patients with both findings and those with a single finding (either slight MPD dilatation or the presence of pancreatic cysts), the present study demonstrates that findings of both slight MPD dilatation and pancreatic cysts constitute an independent predictive factor of neoplastic progression compared to a single finding. Although the risk of cumulative neoplastic progression in the current cohort was relatively low (2.2%), the 5-year cumulative rate among patients with both findings at initial surveillance was high (6.8%). Taken together with the results of our previous study [8], the present study demonstrates that patients with both findings are appropriate candidates for periodic follow-up with imaging modalities.

A high FBS level at initial surveillance was also identified as a significant factor for neoplastic progression. While diabetes mellitus is a well-known risk factor for PC, an increase in the FBS level has been suggested to be associated with an increased risk of PC [7,19–21]. The present study suggests that assessment of the FBS level before periodic surveillance could contribute to the prediction of pancreatic carcinogenesis.

Several guidelines on IPMN and pancreatic cysts have shown that the cyst growth rate is associated with an increased risk for high-grade dysplasia or PC; however, the cutoff for the cyst growth rate is still controversial because it varies among guidelines (\geq 5 mm/2 years in the Revised International Association of Pancreatology (IAP) Consensus guidelines; \geq 5 mm/year in the guidelines of the European Study Group on Cystic Tumours of the Pancreas; and \geq 3 mm/year in the guidelines of the American College of Gastroenterology (ACG)) [22–25]. In the current study, the cyst growth rate (\geq 2 mm/year) was identified as an independent risk factor for neoplastic progression, which is consistent with previous reports showing that the cyst growth rate (\geq 2 mm/year) is a predictive factor of malignancy in patients with branch-duct IPMN (Br-IPMN) [26,27]. Collectively, these results suggest that smaller changes in cyst size than those defined in several guidelines should be watched for.

Limited data are available regarding the association between the MPD growth rate during surveillance and neoplastic progression. Yoshioka et al. showed that the 10-year incidence of PC was significantly higher in patients with MPD diameter increases of \geq 2 mm during the initial 5-year observation period among patients with pancreatic cystic lesions [18]. In the patients with Br-IPMN without worrisome features (WF) and high-risk stigmata (HRS), the MPD growth rate (\geq 0.2 mm/year) was shown to be an independent

predictor of WF/HRS development [28]. While guidelines on IPMN and pancreatic cysts indicate that MPD dilatation (\geq 5 mm) is a risk factor for PC, they do not mention the MPD growth rate during the surveillance period [22–24,29]. In the present study, which primarily consisted of patients with MPD of less than 5 mm in diameter (95.0%), the MPD growth rate (\geq 0.2 mm/year) was identified as a strong predictive factor of neoplastic progression on multivariate analysis. Although guidelines on IPMN and pancreatic cysts do not describe the risk of MPD growth, careful attention to the increases in the MPD diameter is required during surveillance even in patients with an MPD diameter of less than 5 mm.

Notably, surveillance in the present study allowed the early detection of neoplastic progression, contributing to a favorable prognosis. Previous studies on surveillance for IPMN and pancreatic cysts have not shown that surveillance is sufficiently successful in terms of early detection. In a study on the surveillance of Br-IPMN patients, 55.6% of the patients who developed PC (5/9) were diagnosed at an unresectable stage (stage III or IV) [30]. Oyama et al. reported that in patients with Br-IPMN who developed PC during follow-up, 33.8% (23/68) were diagnosed at stage 0/I [31]. In contrast, of the 11 patients with neoplastic progression in the present study, nine (81.8%) underwent pancreatectomy. Eight patients (72.7%) were diagnosed with stage 0/I disease, leading to a favorable prognosis (median overall survival: 8.8 years). These results indicate that the surveillance method described in the present study is an efficient strategy for the early detection of PC, yielding a favorable prognosis in patients with neoplastic progression.

In patients with neoplastic progression, special pancreatic US primarily led to a further examination by detecting changes over time. Initial findings for further investigation were obtained by special pancreatic US in 8 of 11 patients with neoplastic progression (72.7%). According to the revised IAP 2017, European and ACG guidelines, lifelong surveillance (until patients are no longer eligible for surgery) is recommended or suggested for patients with pancreatic cysts [22–24]. Therefore, for long-term surveillance in the aging patient population, less invasive and more efficient imaging modalities are expected to be proposed. EUS and MRI are recommended as the main imaging modalities for the surveillance of pancreatic cysts [22–24,32]. Although EUS is undoubtedly an efficient modality for the visualization of pancreatic cysts as well as the whole pancreas [33], EUS is an invasive modality because of the need for sedation and the occurrence of complications, such as bleeding and perforation [34]. On the other hand, special pancreatic US is a less invasive imaging modality because it does not require sedation or cause complications. Furthermore, special pancreatic US ingeniously overcomes the weaknesses of conventional abdominal US to clearly visualize the pancreas [10]. Meanwhile, it is noteworthy that the remaining three cases of neoplastic progression (27.3%) were initially detected by other modalities or symptoms. Therefore, periodic MRI examinations (approximately once a year) in combination with special pancreatic US would be a preferred approach to decrease the risk of overlooking neoplastic progression.

In the present study, special pancreatic US was performed primarily by experienced sonographers. It is difficult for inexperienced sonographers to clearly visualize the pancreas. During surveillance with special pancreatic US, sonographers need to detect the changes of MPD, those of cyst diameter and the appearance of hypoechoic masses and mural nodules. Therefore, after sufficient experience with conventional abdominal US, training for performing special pancreatic US might be necessary for a period of several months to two years.

The present study has limitations. The current study was an observational study of prospectively collected data at a single referral center. Another limitation is associated with the inclusion criteria. Patients whose pancreas could not clearly be visualized by special pancreatic US were not enrolled in this study. However, only 12.2% (87/712) were excluded from the enrollment of our study, suggesting that the majority of the patients with MPD dilatation and/or pancreatic cysts can undergo surveillance with special pancreatic US. It is supposed that obesity and the presence of gastric gas are the reasons for unclear

12 of 14

visualization of the pancreas. In our previous study, the ability of special pancreatic US to visualize the whole pancreas was reduced by obesity or the presence of gastric gas because subcutaneous/visceral fat and gastric gas attenuate ultrasound waves [14]. These patients need to undergo other follow-up examinations, such as EUS or MRI.

5. Conclusions

In conclusion, the patients who satisfied findings of both slight MPD dilatation (\geq 2.5 mm) and the presence of pancreatic cysts at initial surveillance had a significantly higher risk of neoplastic progression. During surveillance, attention should be paid to MPD growth as well as to cyst growth. Follow-up using special pancreatic US is a safe and efficient strategy for the early detection of neoplastic progression and an improvement in prognosis.

Supplementary Materials: The following are available online at https://www.mdpi.com/2072-669 4/13/3/502/s1, Figure S1: The cumulative incidence of neoplastic progression among 498 patients in the study population. Figure S2: Overall survival time of 11 patients with neoplastic progression.

Author Contributions: Study Concept and Design: J.F., K.I., M.N., R.A., T.I., S.T., K.O. and K.K. Acquisition of Data: J.F., K.I., M.N., S.O., R.A., T.I., R.T., T.Y., N.F., H.U., S.N., H.T. and S.T. Analysis and Interpretation of Data: J.F., K.I., M.N., S.N., H.T., K.O. and K.K. Drafting of the Manuscript: J.F. and K.I. Critical Revision of the Manuscript for Important Intellectual Content: S.N., H.T., T.T., K.O. and K.K. Statistical Analysis: J.F., K.I., T.T. and K.K. All authors have read and agreed to the published version of the manuscript.

Funding: This work was partly supported by research grant from Bristol-Myers Squibb (to K.K.).

Institutional Review Board Statement: The present study was approved by the Institutional Review Board at Osaka International Cancer Institute (No. 1802069357-2) and performed in accordance with the Declaration of Helsinki.

Informed Consent Statement: Written informed consent was obtained from all subjects involved in the study.

Data Availability Statement: The data presented in this study are available on request from the corresponding author. The data are not publicly available due to privacy issues.

Acknowledgments: We are grateful to Keiko Nakao and Hiromi Yamanaka (Department of Cancer Survey and Gastrointestinal Oncology, Osaka International Cancer Institute, Osaka, Japan) for their cooperation.

Conflicts of Interest: The authors disclose no conflict of interest.

Abbreviations

ACG	American College of Gastroenterology
ALP	alkaline phosphatase
Br	branch-duct
CA19-9	carbohydrate antigen 19-9
CI	confidence interval
CT	computed tomography
ERCP	endoscopic retrograde cholangiopancreatography
EUS	endoscopic ultrasound
FBS	fasting blood sugar
FNA	fine-needle aspiration
HGD	high-grade dysplasia
HR	hazard ratio
IAP	International Association of Pancreatology
IPMN	intraductal papillary mucinous neoplasm
IQR	interquartile range
MPD	main pancreatic duct
MRI	magnetic resonance imaging

PC pancreatic cancer

- PDAC pancreatic ductal adenocarcinoma
- US ultrasonography

References

- 1. Siegel, R.L.; Miller, K.D.; Jemal, A. Cancer statistics, 2020. CA Cancer J. Clin. 2020, 70, 7–30. [CrossRef] [PubMed]
- Bray, F.; Ferlay, J.; Soerjomataram, I.; Siegel, R.L.; Torre, L.A.; Jemal, A. Global cancer statistics 2018: GLOBOCAN estimates of incidence and mortality worldwide for 36 cancers in 185 countries. *CA Cancer J. Clin.* 2018, 68, 394–424. [CrossRef] [PubMed]
- Khorana, A.A.; Mangu, P.B.; Berlin, J.; Engebretson, A.; Hong, T.S.; Maitra, A.; Mohile, S.G.; Mumber, M.; Schulick, R.; Shapiro, M.; et al. Potentially Curable Pancreatic Cancer: American Society of Clinical Oncology Clinical Practice Guideline. *J. Clin. Oncol.* 2016, 34, 2541–2556. [CrossRef] [PubMed]
- 4. Egawa, S.; Takeda, K.; Fukuyama, S.; Motoi, F.; Sunamura, M.; Matsuno, S. Clinicopathological aspects of small pancreatic cancer. *Pancreas* **2004**, *28*, 235–240. [CrossRef]
- Egawa, S.; Toma, H.; Ohigashi, H.; Okusaka, T.; Nakao, A.; Hatori, T.; Maguchi, H.; Yanagisawa, A.; Tanaka, M. Japan pancreatic cancer registry; 30th year anniversary: Japan pancreas society. *Pancreas* 2012, *41*, 985–992. [CrossRef]
- 6. Kato, S.; Honda, K. Use of biomarkers and imaging for early detection of pancreatic cancer. Cancers 2020, 12, 1965. [CrossRef]
- Rawla, P.; Sunkara, T.; Gaduputi, V. Epidemiology of Pancreatic Cancer: Global Trends, Etiology and Risk Factors. World J. Oncol. 2019, 10, 10–27. [CrossRef]
- Tanaka, S.; Nakao, M.; Ioka, T.; Takakura, R.; Takano, Y.; Tsukuma, H.; Uehara, H.; Suzuki, R.; Fukuda, J. Slight dilatation of the main pancreatic duct and presence of pancreatic cysts as predictive signs of pancreatic cancer: A prospective study. *Radiology* 2010, 254, 965–972. [CrossRef]
- 9. Kamisawa, T.; Wood, L.D.; Itoi, T.; Takaori, K. Pancreatic cancer. Lancet 2016, 388, 73–85. [CrossRef]
- Nakao, M.; Katayama, K.; Fukuda, J.; Okagaki, S.; Misu, K.; Miyazaki, S.; Matsuno, N.; Ashida, R.; Ioka, T.; Ito, Y.; et al. Evaluating the ability to detect pancreatic lesions using a special ultrasonography examination focusing on the pancreas. *Eur. J. Radiol.* 2017, *91*, 10–14. [CrossRef]
- Ashida, R.; Tanaka, S.; Yamanaka, H.; Okagaki, S.; Nakao, K.; Fukuda, J.; Nakao, M.; Ioka, T.; Katayama, K. The role of transabdominal ultrasound in the diagnosis of early stage pancreatic cancer: Review and single-center experience. *Diagnostics* 2019, 9, 2. [CrossRef] [PubMed]
- Tanaka, S.; Nakaizumi, A.; Ioka, T.; Takakura, R.; Uehara, H.; Nakao, M.; Suzuki, R.; Fukuda, J.; Ishikawa, O.; Ohigashi, H. Periodic Ultrasonography Checkup for the Early Detection of Pancreatic Cancer: Preliminary Report. *Pancreas* 2004, 28, 268–272. [CrossRef] [PubMed]
- Fukuda, J.; Tanaka, S.; Ishida, N.; Ioka, T.; Ikezawa, K.; Takakura, R.; Nakao, M.; Ohkawa, K.; Katayama, K.; Nagata, S. A case of stage IA pancreatic ductal adenocarcinoma accompanied with focal pancreatitis demonstrated by contrast-enhanced ultrasonography. *J. Med. Ultrason.* 2018, 45, 617–622. [CrossRef] [PubMed]
- 14. Tanaka, S.; Takakura, R.; Ioka, T.; Nakao, M.; Fukuda, J.; Suzuki, R.; Ueda, E.; Yoshioka, F.; Ashida, R.; Arimoto, N. Detectability of high-risk signs of pancreatic cancer (pancreatic cysts and main pancreatic duct dilatation): Ultrasonography versus low-dose plain X-ray CT (in Japanese). *Jpn J. Med. Ultrason.* **2012**, *39*, 3–7. [CrossRef]
- Canto, M.I.; Almario, J.A.; Schulick, R.D.; Yeo, C.J.; Klein, A.; Blackford, A.; Shin, E.J.; Sanyal, A.; Yenokyan, G.; Lennon, A.M.; et al. Risk of Neoplastic Progression in Individuals at High Risk for Pancreatic Cancer Undergoing Long-term Surveillance. *Gastroenterology* 2018, 155, 740–751.e2. [CrossRef]
- 16. Brierley, J.; Gospodarowicz, M.; Wittekind, C. TNM Classification of Malignant Tumours, 8th ed.; Wiley-Blackwell: Hoboken, NJ, USA, 2017.
- 17. Fine, J.P.; Gray, R.J. A Proportional Hazards Model for the Subdistribution of a Competing Risk. *J. Am. Stat. Assoc.* **1999**, *94*, 496–509. [CrossRef]
- 18. Kanda, Y. Investigation of the freely available easy-to-use software "EZR" for medical statistics. *Bone Marrow Transplant*. **2013**, *48*, 452–458. [CrossRef]
- 19. Liao, W.C.; Tu, Y.K.; Wu, M.S.; Lin, J.T.; Wang, H.P.; Chien, K.L. Blood glucose concentration and risk of pancreatic cancer: Systematic review and dose-response meta-analysis. *BMJ* **2015**, *349*, g7371. [CrossRef]
- Yoshioka, T.; Shigekawa, M.; Ikezawa, K.; Tamura, T.; Sato, K.; Urabe, M.; Sueyoshi, H.; Yamai, T.; Suda, T.; Sakamori, R.; et al. Risk Factors for Pancreatic Cancer and the Necessity of Long-Term Surveillance in Patients With Pancreatic Cystic Lesions. *Pancreas* 2020, 49, 552–560. [CrossRef]
- 21. Menini, S.; Iacobini, C.; Vitale, M.; Pesce, C.; Pugliese, G. Diabetes and Pancreatic Cancer-A Dangerous Liaison Relying on Carbonyl Stress. *Cancers* 2021, *13*, 313. [CrossRef]
- Tanaka, M.; Fernández-del Castillo, C.; Kamisawa, T.; Jang, J.Y.; Levy, P.; Ohtsuka, T.; Salvia, R.; Shimizu, Y.; Tada, M.; Wolfgang, C.L. Revisions of international consensus Fukuoka guidelines for the management of IPMN of the pancreas. *Pancreatology* 2017, 17, 738–753. [CrossRef] [PubMed]
- 23. Del Chiaro, M.; Besselink, M.G.; Scholten, L.; Bruno, M.J.; Cahen, D.L.; Gress, T.M.; van Hooft, J.E.; Lerch, M.M.; Mayerle, J.; Hackert, T.; et al. European evidence-based guidelines on pancreatic cystic neoplasms. *Gut* **2018**, *67*, 789–804. [CrossRef]

- 24. Elta, G.H.; Enestvedt, B.K.; Sauer, B.G.; Lennon, A.M. ACG Clinical Guideline: Diagnosis and Management of Pancreatic Cysts. *Am. J. Gastroenterol.* **2018**, *113*, 464–479. [CrossRef] [PubMed]
- 25. Lanke, G.; Lee, J.H. Similarities and differences in guidelines for the management of pancreatic cysts. *World J. Gastroenterol.* **2020**, 26, 1128–1141. [CrossRef] [PubMed]
- Kang, M.J.; Jang, J.Y.; Kim, S.J.; Lee, K.B.; Ryu, J.K.; Kim, Y.T.; Yoon, Y.B.; Kim, S.W. Cyst Growth Rate Predicts Malignancy in Patients With Branch Duct Intraductal Papillary Mucinous Neoplasms. *Clin. Gastroenterol. Hepatol.* 2011, 9, 87–93. [CrossRef] [PubMed]
- Kwong, W.T.; Lawson, R.D.; Hunt, G.; Fehmi, S.M.; Proudfoot, J.A.; Xu, R.; Giap, A.; Tang, R.S.; Gonzalez, I.; Krinsky, M.L.; et al. Rapid Growth Rates of Suspected Pancreatic Cyst Branch Duct Intraductal Papillary Mucinous Neoplasms Predict Malignancy. *Dig. Dis. Sci.* 2015, 60, 2800–2806. [CrossRef] [PubMed]
- Crippa, S.; Pezzilli, R.; Bissolati, M.; Capurso, G.; Romano, L.; Brunori, M.P.; Calculli, L.; Tamburrino, D.; Piccioli, A.; Ruffo, G.; et al. Active Surveillance beyond 5 Years Is Required for Presumed Branch-Duct Intraductal Papillary Mucinous Neoplasms Undergoing Non-Operative Management. *Am. J. Gastroenterol.* 2017, *112*, 1153–1161. [CrossRef]
- 29. Hasan, A.; Visrodia, K.; Farrell, J.J.; Gonda, T.A. Overview and comparison of guidelines for management of pancreatic cystic neoplasms. *World J. Gastroenterol.* 2019, 25, 4405–4413. [CrossRef]
- Malleo, G.; Marchegiani, G.; Borin, A.; Capelli, P.; Accordini, F.; Butturini, G.; Pederzoli, P.; Bassi, C.; Salvia, R. Observational Study of the Incidence of Pancreatic and Extrapancreatic Malignancies during Surveillance of Patients with Branch-duct Intraductal Papillary Mucinous Neoplasm. Ann. Surg. 2015, 261, 984–990. [CrossRef]
- Oyama, H.; Tada, M.; Takagi, K.; Tateishi, K.; Hamada, T.; Nakai, Y.; Hakuta, R.; Ijichi, H.; Ishigaki, K.; Kanai, S.; et al. Long-term Risk of Malignancy in Branch-Duct Intraductal Papillary Mucinous Neoplasms. *Gastroenterology* 2020, 158, 226–237.e5. [CrossRef]
- 32. Vege, S.S.; Ziring, B.; Jain, R.; Moayyedi, P. American gastroenterological association institute guideline on the diagnosis and management of asymptomatic neoplastic pancreatic cysts. *Gastroenterology* **2015**, *148*, 819–822. [CrossRef] [PubMed]
- Kamata, K.; Kitano, M.; Kudo, M.; Sakamoto, H.; Kadosaka, K.; Miyata, T.; Imai, H.; Maekawa, K.; Chikugo, T.; Kumano, M.; et al. Value of EUS in early detection of pancreatic ductal adenocarcinomas in patients with intraductal papillary mucinous neoplasms. *Endoscopy* 2014, 46, 22–29. [CrossRef] [PubMed]
- 34. Jenssen, C.; Alvarez-Sánchez, M.V.; Napoléon, B.; Faiss, S. Diagnostic endoscopic ultrasonography: Assessment of safety and prevention of complications. *World J. Gastroenterol.* **2012**, *18*, 4659–4676. [CrossRef] [PubMed]