

The relation between genital wart and multiple sclerosis

Sir,
Human papillomavirus (HPV) is a contagious virus which is transmitted via sexual contact and cause genital warts in both genders. Infection persists for months and as a skin disease has a relationship with the prevalence of psychological disorders.^[1,2]

Multiple sclerosis (MS) is chronic inflammation of central nervous system. Cause of MS is unknown, but hypotheses have proposed possible roles of viral agents and vaccines in its pathogenesis, as studies have shown that viral infections are short-term risk factors for MS onset or relapses to occur in established MS.^[3] Because of host's hormonal or cellular immune response is responsible for the progression of HPV and hence MS and both are more common in early to middle adulthood of females, we studied two woman patients for searching this relation.^[1,3] Case-1 was a 25-year-old married woman from Iran that experienced genital wart after marriage. After confirming HPV infection by Pap smear test and curing with podophyllin, she afflicted to clinically isolated syndrome with symptoms such as left side numbness of the body after 4 months. Her personal history was significant for sever measles as a child, and strict chicken pox later in school but she had not medical history of MS among her first-degree relative.

In immunology tests of the patient, only the level of cardiolipin IgM was higher than normal range, [Table 1]. Furthermore, C-reactive protein, rheumatoid factor, rapid plasma reagin, and complete blood count (CBC) tests were normal. In neurologic test, abnormal upper

and lower limbs somatosensory evoked potential demonstrated cortical somatosensory pathways conduction delay [Figure 1]. In brain magnetic resonance imaging (MRI), hyperintense lesion of the paraventricular regions and centrum semi-oval were seen [Figure 2].

Case-2 was a 30-year-old daughter that had afflicted to relapsing-remitting MS for 6 years and had not any sign of relapse. She was infected by HPV during relation with a sexual partner. After confirming HPV infection by Pap smear test and curing with podophyllin and in despite consuming immune modulator drugs, interferon beta, she experienced relapses and secondary-progressive MS form with signs such as temporary palsy of body total after 2 months. Cancer, heart and autoimmune diseases were observed in her first-rate family, but there was not history of MS among them. Her personal history was significant for mumps and chicken pox in a child, and anemia later in life.

CBC and immunology tests were normal, but her active disease was shown by evolving neurologic deficits or MRI evidence of new gadolinium-enhanced lesions. So that in cervical spine MRI with and without contrast, focal hyperintense lesion of the cervical cord at C2–C3 level was seen that showed no sign of enhancement after injection of contrast media [Figure 3].

Table 1: Results of immunology tests for Case-1

Immunological tests	Results	Units	Normal range
C3	100	mg/dl	55-120
C4	34	mg/dl	10-40
CH50	124	U	70-150
Anti-ssDNA Ab	16.8	IU/ml	Normal: <20 Elevated: >20
Cardiolipin IgG	<1.0	GPLU/ml	Normal: <10.0 Positive: >10.0
Cardiolipin IgM	15	MPLU/ml	Normal: <7.0 Elevated: >7.0

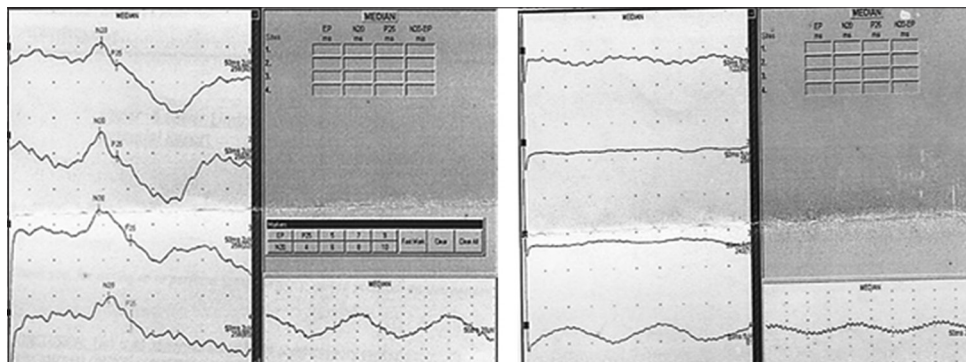

Figure 1: Upper and lower limbs somatosensory evoked potential report of Case-1

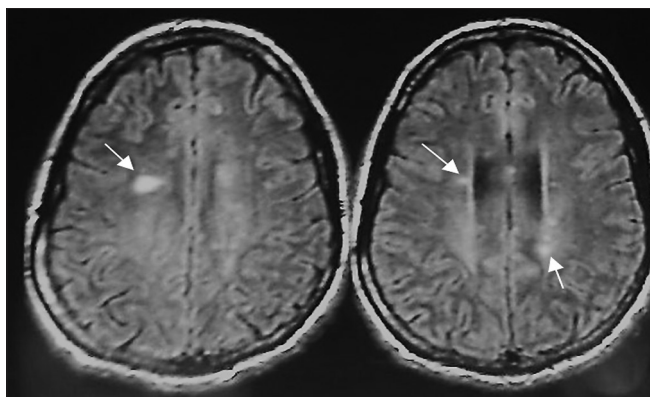

Figure 2: Magnetic resonance imaging study of the brain without contrast of Case-1: The desired lesions marked with arrow

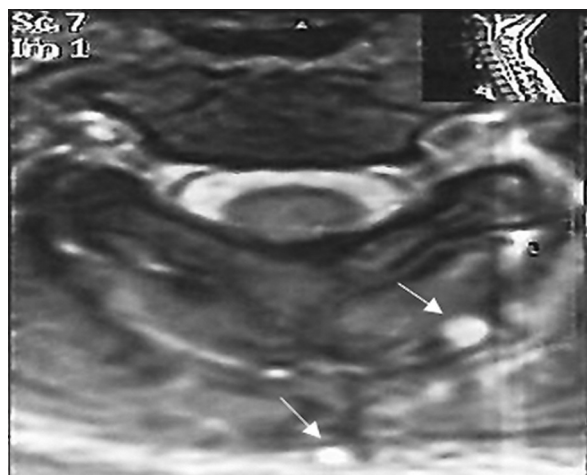

Figure 3: The cervical spine magnetic resonance imaging with and without contrast of Case-2: The desired lesions marked with arrow

Although our study suggested onset or exacerbation of MS disease following genital wart, in according to our laboratory tests, some studies did not provide diagnostic or experimental evidence including the time frame between administration of HPV vaccine and development of MS symptoms.^[4] Hence, more studies are needed for surveying association MS with HPV in different population in the future.

Financial support and sponsorship
Nil.

Conflicts of interest

The authors have no conflicts of interest.

Maryam Aghaei¹, Mohammad Ali Nilforoushzadeh², Mehdi Azami¹, Seyed Hossein Hejazi^{1,3}

¹Skin Diseases and Leishmaniasis Research Centre, Isfahan University of Medical Sciences, Isfahan, ²Skin and Stem Cell Research Center, Tehran University of Medical Sciences, Tehran, ³Department of Parasitology and Mycology, School of Medicine, Isfahan University of Medical Sciences, Isfahan, Iran

Address for correspondence: Prof. Seyed Hossein Hejazi, Skin Diseases and Leishmaniasis Research Center, Isfahan University of Medical Sciences, Isfahan, Iran. E-mail: hejazi@med.mui.ac.ir

REFERENCES

1. Jaffary F, Musini V, Nilforoushzadeh MA, Bassett K. Systematic review of imiquimod for the treatment of external genital wart. *Int J Pharmacol* 2007;3:1-10.
2. Neshat Doust HT, Nilforoush Zadeh MA, Dehghani F, Molavi H. Effectiveness of cognitive-behavioral stress management therapy on patients' quality of life with alopecia areata in Skin Disease and Leishmaniasis Research Centre of Isfahan. *Arak Med Univ J* 2009;12:125-33.
3. Buljevac D, Flach HZ, Hop WC, Hijdra D, Laman JD, Savelkoul HF, et al. Prospective study on the relationship between infections and multiple sclerosis exacerbations. *Brain* 2002;125(Pt 5):952-60.
4. Sutton I, Lahoria R, Tan I, Clouston P, Barnett M. CNS demyelination and quadrivalent HPV vaccination. *Mult Scler* 2009;15:116-9.

This is an open access article distributed under the terms of the Creative Commons Attribution-NonCommercial-ShareAlike 3.0 License, which allows others to remix, tweak, and build upon the work non-commercially, as long as the author is credited and the new creations are licensed under the identical terms.

Access this article online	
Quick Response Code:	Website: www.jmsjournal.net
	DOI: 10.4103/1735-1995.199097

How to cite this article: Aghaei M, Nilforoushzadeh MA, Azami M, Hejazi SH. The relation between genital wart and multiple sclerosis. *J Res Med Sci* 2017;22:9.