



Epstein–Barr-virus-associated hepatitis with aplastic anemia: A case report

Wan-Jun Zhang, Li-Qiang Wu, Jun Wang, Sheng-Yun Lin, Bo Wang

Specialty type: Hematology

Provenance and peer review:

Unsolicited article; Externally peer reviewed.

Peer-review model: Single blind

Peer-review report's scientific quality classification

Grade A (Excellent): 0

Grade B (Very good): B

Grade C (Good): 0

Grade D (Fair): 0

Grade E (Poor): 0

P-Reviewer: Silva LD, Brazil

Received: December 28, 2021

Peer-review started: December 28, 2021

First decision: April 8, 2022

Revised: April 19, 2022

Accepted: June 27, 2022

Article in press: June 27, 2022

Published online: August 16, 2022



Wan-Jun Zhang, Li-Qiang Wu, Jun Wang, Sheng-Yun Lin, Bo Wang, Department of Hematology, The First Affiliated Hospital, Zhejiang Chinese Medical University, Hangzhou 310006, Zhejiang Province, China

Corresponding author: Bo Wang, MM, Attending Doctor, Department of Hematology, The First Affiliated Hospital, Zhejiang Chinese Medical University, No. 54 Youdian Road, Hangzhou 310006, China. w_bo1223@163.com

Abstract

ABSTRACT

BACKGROUND

Hepatitis-associated aplastic anemia (HAAA) is a rare condition. Patients with HAAA usually present with acute hepatitis, jaundice and significantly increased transaminase. After 1–2 mo, hepatitis gradually improves, but progressive hemocytopenia, bone marrow hematopoietic failure, and severe or extremely severe aplastic anemia are manifest. Most cases of HAAA are fulminant and usually lethal if left untreated. The literature on Epstein–Barr virus (EBV)-associated HAAA is sparse.

CASE SUMMARY

We report a 30-year-old man who was admitted to our hospital because of pale yellow urine and skin with a simultaneous decrease in peripheral blood ternary cells. We made a diagnosis of EBV-associated HAAA. The treatment strategy for this patient included eltrombopag, an immunosuppressive regimen of rabbit anti-human thymocyte immunoglobulin, cyclosporine, and supportive care. The patient was discharged in normal physical condition after five months. A hemogram performed on follow-up revealed that he had achieved a complete response.

CONCLUSION

Eltrombopag plus anti-thymocyte globulin and cyclosporine may be a therapeutic option for EBV-associated HAAA. Larger studies are warranted to confirm.

Key Words: Epstein–Barr virus; Hepatitis-associated aplastic anemia; Immunosuppressive

therapy; Eltrombopag; Case report

©The Author(s) 2022. Published by Baishideng Publishing Group Inc. All rights reserved.

Core tip: We found an unexpected association between Epstein–Barr virus (EBV) and hepatitis-associated aplastic anemia (HAAA). Reports on EBV-associated HAAA are sparse. HAAA is a type of severe AA, and the treatment strategy pursued was in accordance with the 2016 British guidelines for AA. The patient achieved a complete response after immunosuppressive therapy. This current study highlights the importance of early diagnosis and timely therapy for EBV-associated HAAA.

Citation: Zhang WJ, Wu LQ, Wang J, Lin SY, Wang B. Epstein–Barr-virus-associated hepatitis with aplastic anemia: A case report. *World J Clin Cases* 2022; 10(23): 8242-8248

URL: <https://www.wjgnet.com/2307-8960/full/v10/i23/8242.htm>

DOI: <https://dx.doi.org/10.12998/wjcc.v10.i23.8242>

INTRODUCTION

Hepatitis-associated aplastic anemia (HAAA) was first reported by Lorenz and Quaiser in 1955[1]. This subtype of AA results in bone marrow failure because of the progression of hepatitis and usually appears 2–3 mo after an acute attack[2]. In most cases, HAAA is fulminant and usually lethal if left untreated[3,4]. Furthermore, it is most commonly caused by non-A, non-B, and non-C hepatitis, such as those due to Epstein–Barr virus (EBV), cytomegalovirus (CMV), human immunodeficiency virus, and parvovirus B19[4,5]. Specific viruses are not detected in most HAAA cases; however, studies have shown that the destruction of hematopoietic stem cells caused by abnormal T lymphocyte immunity is a potential pathogenic mechanism for HAAA[3]. In the current study, we report a case of a patient with EBV-associated HAAA who received antithymocyte globulin (ATG), cyclosporine (CsA), and eltrombopag. Effective recovery was observed after the treatment.

CASE PRESENTATION

Chief complaints

A 30-year-old man was admitted to our hospital because of pale yellow urine and skin for approximately 2 mo with a simultaneous decrease in peripheral blood ternary cells for nearly 1 mo.

History of present illness

The patient presented with pale yellow urine and skin, fatigue, nausea and vomiting in June 2019. Biochemical tests showed elevated liver enzymes and bilirubin, negative test results for hepatitis and CMV DNA, and a high EBV-DNA load. A liver biopsy revealed hepatitis lesions (unknown viruses). Treatment was aimed at protecting his liver by lowering the transaminase regimen and performing artificial liver therapy. His symptoms improved after the treatment.

In August 2019, a routine blood examination revealed thrombocytopenia; however, it was ignored. On 16 August 2019, he developed fever and scattered hemorrhagic points on the skin all over his body. A routine blood examination showed a decrease in peripheral blood ternary cells, and a routine bone marrow examination indicated a hyperplastic marrow with active granulocytes and erythrocytes. The distribution of megakaryocytes was reduced, and platelets were scattered. On 3 September 2019, he was transferred to the hematology department of our hospital for further treatment.

History of past illness

The patient had no previous medical history.

Personal and family history

The patient had no specific personal or family history.

Physical examination

His temperature was 38.5°C. The patient had anemia and scattered hemorrhagic spots on the skin all over his body. There was no yellow staining of the sclera, and the liver and spleen were not palpable under ribs.

Laboratory examinations

Bone marrow aspiration revealed a hyperplastic marrow with 70% granulocytes and 16% erythrocytes. A routine blood test indicated a white blood cell (WBC) count of 1100 cells/mm^3 , absolute neutrophil count (ANC) of 800 cells/mm^3 , hemoglobin level of 6.4 g/dL , platelet count of $37 \times 10^9/\text{L}$, and reticulocyte percentage (Ret%) of 1.80%. Additionally, biochemical tests showed a total bilirubin count of $21.6 \mu\text{mol/L}$, direct bilirubin count of $9.2 \mu\text{mol/L}$, indirect bilirubin of $12.4 \mu\text{mol/L}$, aspartate aminotransferase level of 35 U/L, alanine aminotransferase level of 133 U/L, and γ -glutamyl transpeptidase level of 68 U/L. The percentage of $\text{CD3}^+\text{CD45}^+$ cells was 91.90%, with 65.63% $\text{CD3}^+\text{CD8}^+$ cells, 17.74% $\text{CD3}^+\text{CD4}^+$ cells, 4.62% CD19^+ cells, 0.5% natural killer cells ($\text{CD3}^+/\text{CD16}^+\text{CD56}^+$), and a 0.27 $\text{CD4}/\text{CD8}$ ratio. On quantitative detection, HBV DNA was lower than the minimum detection limit. The EBV-DNA count was 1.91×10^4 copies/mL, and the test result for CMV-DNA was negative. The patient was diagnosed with HAAA and EBV infection.

Imaging examinations

Imaging examination showed no obvious abnormality.

Further diagnostic work-up

A previous liver biopsy specimen was tested again for EBV and showed negative EBV DNA in the liver tissue. On 16 September 2019, a bone marrow biopsy was performed, which showed significantly low myeloid hyperplasia. Immunohistochemical staining of the bone marrow showed CD34 (-), CD117 (minority +), MPO (partial +), CD235a (partial +), CD31 (minority +), CD20 (-), CD3 (-), and CD138 (minority +). Special staining revealed reticular fibers (-) and Perls (-) (Figure 1).

FINAL DIAGNOSIS

The patient was diagnosed with HAAA and EBV infection.

TREATMENT

The patient received symptomatic treatment for liver protection, granulocyte colony-stimulating factor, and blood transfusion. On 21 September 2019, he was treated with rabbit ATG (d1–d2: 225 mg/d; d3–d5: 250 mg/d), 100 mg CsA twice daily, 50 mg eltrombopag twice daily, and cord blood. On 8 October 2019, the CMV-DNA count was 2.53×10^3 copies/mL, and gammaglobulin was administered. The EBV-DNA copy number continued to increase during treatment and reached 3.08×10^5 copies/mL on 4 November 2019 with 3.34×10^3 copies/mL of CMV DNA. CsA administration was then stopped. Thereafter, the EBV-DNA copy number showed a decreasing trend but remained high, and the test for CMV DNA became negative. On 3 December 2019, he received anti-EBV therapy with 700 mg (375 mg/m^2) rituximab. During regular follow-up after treatment, tests for both EBV DNA and CMV DNA were negative, and CsA was administered again on 25 December 2019. During another follow-up, liver enzymes and bilirubin levels gradually decreased to normal levels.

OUTCOME AND FOLLOW-UP

After immunosuppressive therapy, transfusion was gradually terminated, and the patient's condition progressively improved. A bone marrow morphology test was performed again (Figures 2C–F), and the results of the complete blood count changed as the treatment progressed (Figure 3). At the follow-up, the patient's hemogram revealed that he achieved a complete response and returned to normal. On 30 September 2021, a routine blood test showed a WBC count of 7600 cells/mm^3 , ANC of 2400 cells/mm^3 , hemoglobin level of 11.6 g/dL , platelet count of $187 \times 10^9/\text{L}$, and Ret% of 1.07%.

DISCUSSION

Liver injury due to EBV infection is common, with 80%–90% of patients exhibiting mild to moderate transient liver function abnormalities. Although it is a self-limiting disease with a good prognosis, it affects the hematological system and can cause hematopoietic dysfunction in the bone marrow, which eventually manifests as AA [6,7]. In the current study, the EBV-DNA load in the peripheral blood increased during treatment, and liver biopsy indicated hepatitis. However, tests for hepatitis and other common viruses were negative. The patient was definitively diagnosed with HAAA by peripheral blood and liver enzyme tests, bone marrow biopsy, and other related assessments. It was speculated



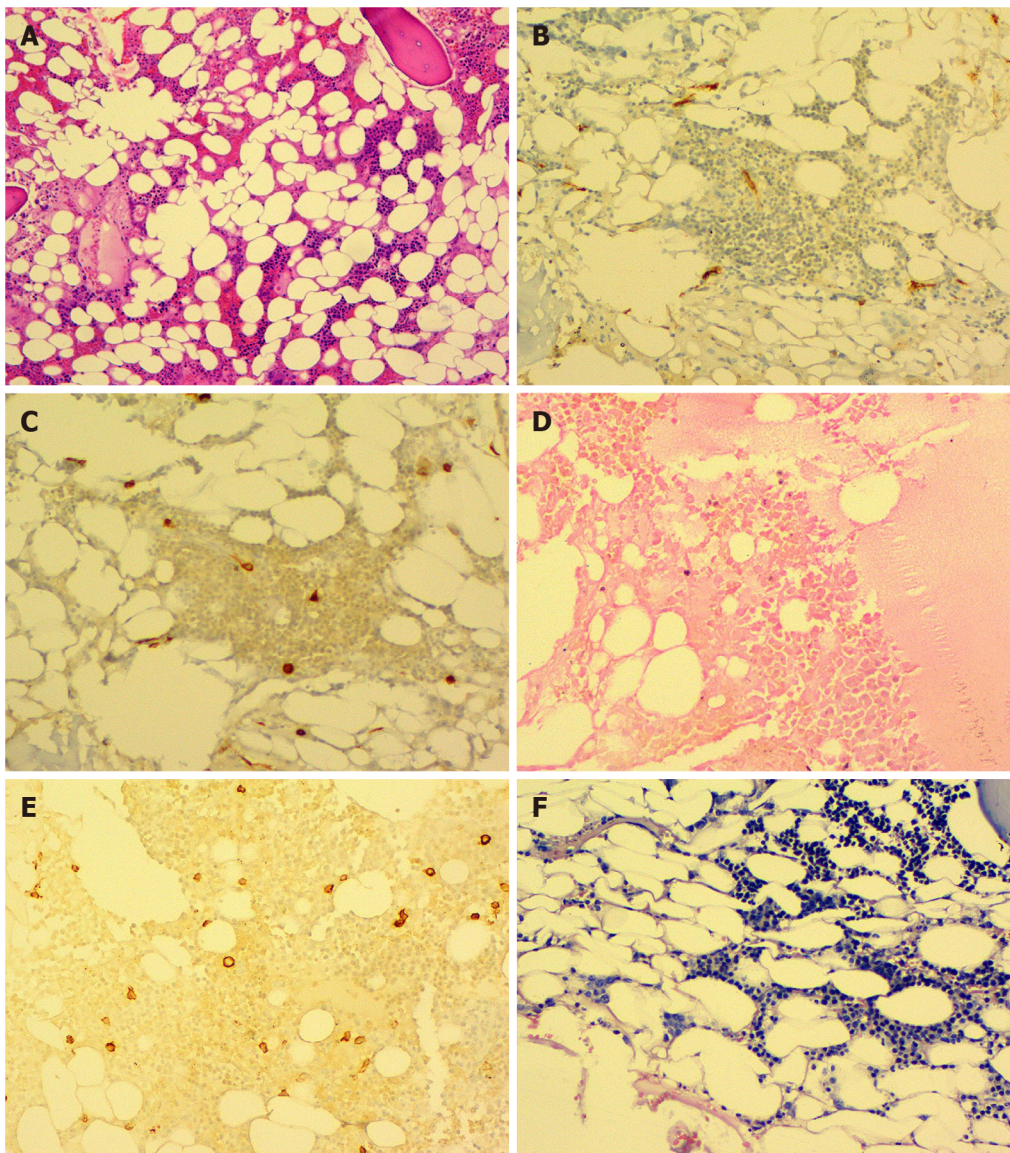

DOI: 10.12998/wjcc.v10.i23.8242 Copyright ©The Author(s) 2022.

Figure 1 Bone marrow biopsy result. A: CD34 (-); B: CD117 (minority +); C: myeloperoxidase (partial +); D: Reticular fiber (-); E: Perls (-); F: Eber (-).

that the patient might have suffered liver and bone marrow damage because of his persistently high EBV copy number.

The pathogenesis of HAAA is complex. HAAA patients have a decreased CD4⁺/CD8⁺ lymphocyte ratio and a high proportion of CD8⁺ lymphocytes, which can produce cytotoxicity and inhibit bone marrow hematopoiesis[8]. Worth *et al*[9] found that hepatitis-related symptoms and manifestations after EBV infection were more closely related to CD8⁺ and CD4⁺ lymphocyte proliferation than to EBV-DNA load. In our case, the detection of T lymphocyte subsets in the peripheral blood showed that CD4⁺ lymphocytes and the ratio of CD4⁺/CD8⁺ decreased, but CD8⁺ cells increased; this finding was consistent with those of previous studies[10,11]. The imbalance in the proportion of T cells leads to the enhancement of immunosuppression, which is conducive to virus replication and ultimately prevents the effective elimination of the virus. Therefore, it is speculated that the patient may have had HAAA because of abnormal T cell functioning and an immune disorder caused by EBV infection. In this case, EBV may not have been detected in the liver tissue because of the difference in detection concentrations between the peripheral blood and tissue or because the liver biopsy of the patient did not puncture the tissue site infected with EBV. Eventually, the immune disorder caused by EBV-DNA replication and liver damage led to HAAA.

HAAA is a type of severe aplastic anemia (SAA) that is characterized by high mortality and rapid progression, thus necessitating early diagnosis and treatment. Guidelines for SAA patients with a matched sibling donor recommend early hematopoietic stem cell transplantation[12]. In the current study, the patient was treated with eltrombopag and an immunosuppressive regimen of rabbit ATG and CsA to achieve a complete response. Eltrombopag is a low-molecular-weight, synthetic, nonpeptide, oral thrombopoietin receptor agonist approved by the US Food and Drug Administration



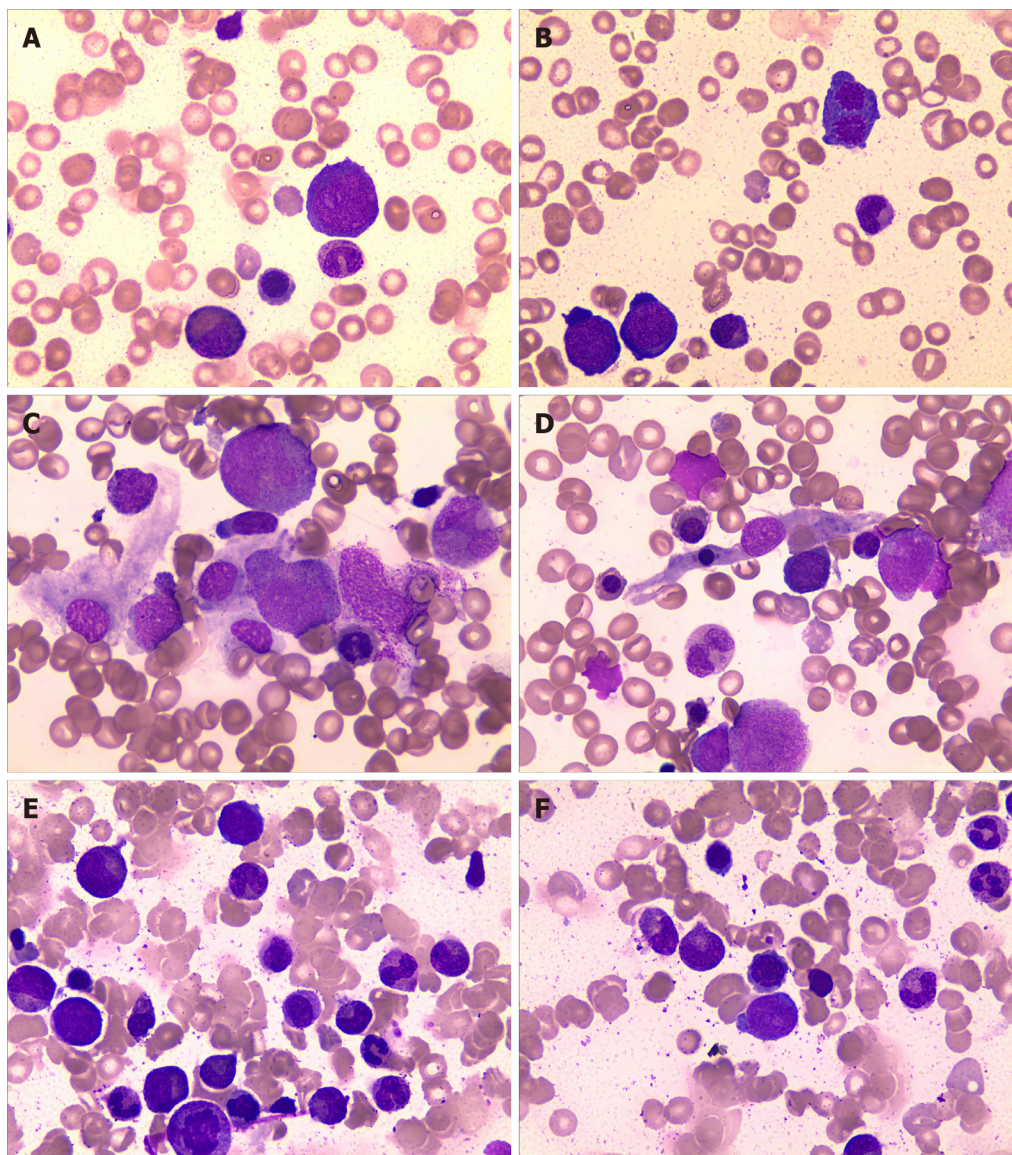

DOI: 10.12998/wjcc.v10.i23.8242 Copyright ©The Author(s) 2022.

Figure 2 Morphological observation of bone marrow cells (100×). A, B: Before immunosuppressive therapy; C, D: After immunosuppressive therapy for 6 mo; E, F: After immunosuppressive therapy for 12 mo.

in 2008 for the treatment of patients with SAA with poor response to immunosuppressive therapy[13]. Schifferli *et al*[14] suggested that eltrombopag might improve the hematopoietic microenvironment and promote hematopoiesis by increasing regulatory T and B cells, secreting transforming growth factor- β , impeding dendritic cell differentiation, and reducing the release of interferon- γ and tumor necrosis factor.

Previous studies have shown that the use of eltrombopag in AA did not show a significant elevation in abnormal cell clones compared with the use of IST alone[15]. Townsley *et al*[16] showed that the early combination of immunosuppressive therapy with eltrombopag significantly improved the overall serological response rate, hematological complete response rate, and timely rescue and expansion of residual HSPCs in SAA patients, thus accelerating the speed and quality of hematopoietic recovery.

CONCLUSION

The patient was critically ill and received eltrombopag with ATG and CsA, which led to a favorable result. It can be speculated that earlier treatment with eltrombopag leads to a better outcome. However, the optimal timing of eltrombopag for SAA with IST requires further confirmation in studies with large sample sizes.



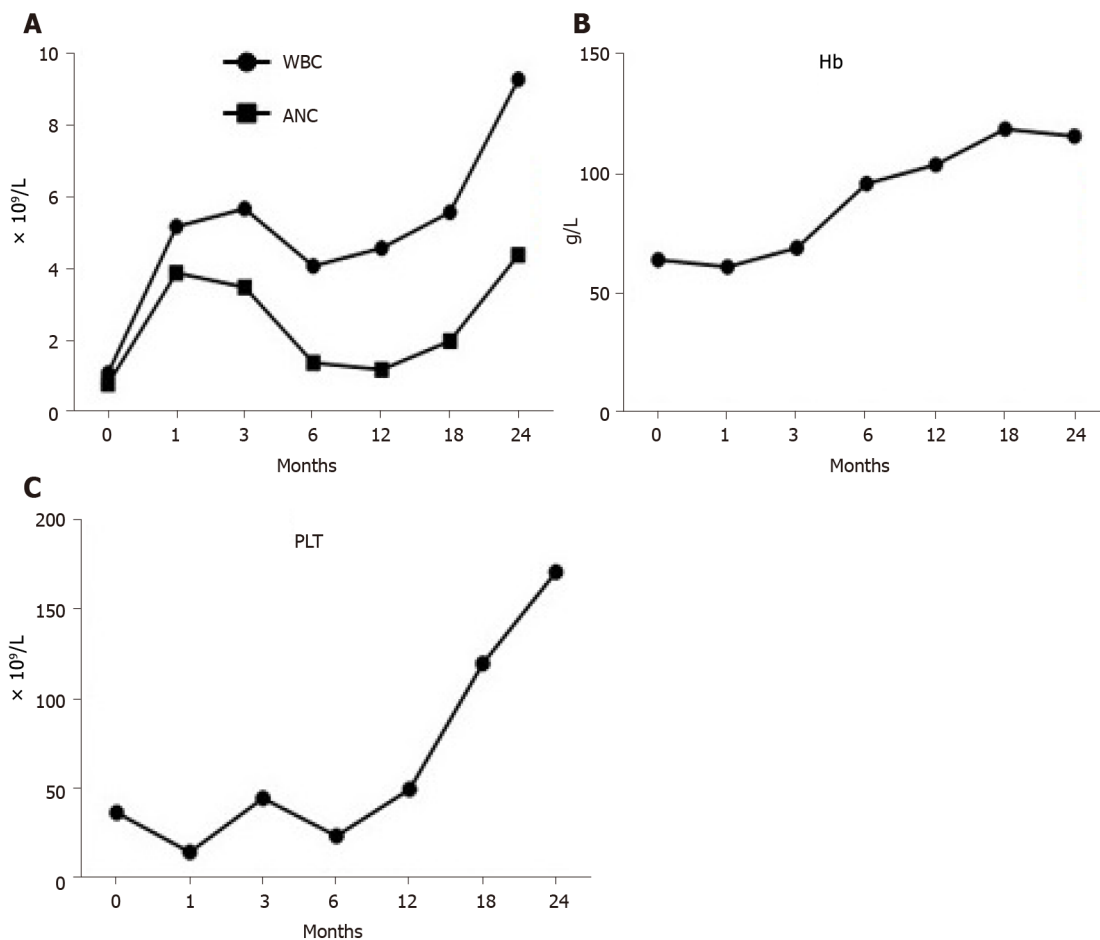

DOI: 10.12998/wjcc.v10.i23.8242 Copyright ©The Author(s) 2022.

Figure 3 Changes in complete blood count as treatment progressed. A: White blood cell (WBC) and absolute neutrophil count (ANC); B: Hemoglobin (Hb); C: Platelets (PLT).

FOOTNOTES

Author contributions: Zhang WJ collected, analyzed the data and wrote the manuscript; Wu LQ, Wang J, Lin SY and Wang B made the treatment plan of the patient and participated in the whole process of patient treatment; and all authors have read and approve the final manuscript.

Informed consent statement: Before treatment, patients and their families have signed informed consent for treatment.

Conflict-of-interest statement: There is no conflict of interest among all authors.

CARE Checklist (2016) statement: This manuscript was checked according to the checklist (2016) statement.

Open-Access: This article is an open-access article that was selected by an in-house editor and fully peer-reviewed by external reviewers. It is distributed in accordance with the Creative Commons Attribution NonCommercial (CC BY-NC 4.0) license, which permits others to distribute, remix, adapt, build upon this work non-commercially, and license their derivative works on different terms, provided the original work is properly cited and the use is non-commercial. See: <https://creativecommons.org/licenses/by-nc/4.0/>

Country/Territory of origin: China

ORCID number: Wan-Jun Zhang 0000-0001-9512-875X; Sheng-Yun Lin 0000-0002-2997-770X; Bo Wang 0000-0003-1158-7495.

S-Editor: Wang JL

L-Editor: Kerr C

P-Editor: Wang JL

REFERENCES

- 1 **Lorenz E**, Quaiser K. [Panmyelopathy following epidemic hepatitis]. *Wien Med Wochenschr* 1955; **105**: 19-22 [PMID: [14359977](#)]
- 2 **Rauff B**, Idrees M, Shah SA, Butt S, Butt AM, Ali L, Hussain A, Irshad-Ur-Rehman, Ali M. Hepatitis associated aplastic anemia: a review. *Viol J* 2011; **8**: 87 [PMID: [21352606](#) DOI: [10.1186/1743-422X-8-87](#)]
- 3 **Alshaibani A**, Dufour C, Risitano A, de Latour R, Aljurf M. Hepatitis-associated aplastic anemia. *Hematol Oncol Stem Cell Ther* 2020 [PMID: [33197413](#) DOI: [10.1016/j.hemonc.2020.10.001](#)]
- 4 **Brown KE**, Tisdale J, Barrett AJ, Dunbar CE, Young NS. Hepatitis-associated aplastic anemia. *N Engl J Med* 1997; **336**: 1059-1064 [PMID: [9091802](#) DOI: [10.1056/NEJM199704103361504](#)]
- 5 **Khurana A**, Dasanu CA. Hepatitis associated aplastic anemia: case report and discussion. *Conn Med* 2014; **78**: 493-495 [PMID: [25314890](#)]
- 6 **Kofteridis DP**, Koulentaki M, Valachis A, Christofaki M, Mazokopakis E, Papazoglou G, Samonis G. Epstein Barr virus hepatitis. *Eur J Intern Med* 2011; **22**: 73-76 [PMID: [21238898](#) DOI: [10.1016/j.ejim.2010.07.016](#)]
- 7 **Ontanilla Clavijo G**, Praena Segovia J, Giráldez Gallego Á, Cordero Matía ME, Sousa Martín JM. Severe acute hepatitis and cold agglutinin-related hemolytic anemia secondary to prime infection with Epstein-Barr virus. *Rev Esp Enferm Dig* 2017; **109**: 388-390 [PMID: [28376627](#) DOI: [10.17235/reed.2017.4072/2015](#)]
- 8 **Cengiz C**, Turhan N, Yolcu OF, Yilmaz S. Hepatitis associated with aplastic anemia: do CD8(+) kupffer cells have a role in the pathogenesis? *Dig Dis Sci* 2007; **52**: 2438-2443 [PMID: [17443406](#) DOI: [10.1007/s10620-006-9280-4](#)]
- 9 **Worth AJ**, Houldcroft CJ, Booth C. Severe Epstein-Barr virus infection in primary immunodeficiency and the normal host. *Br J Haematol* 2016; **175**: 559-576 [PMID: [27748521](#) DOI: [10.1111/bjh.14339](#)]
- 10 **Tu MF**, Shao ZH, Liu H, He GS, Bai J, Shi J, Cao YR, Wang HQ, Xing LM, Cui ZZ, Sun J, Chen HS, Xue YP, Yang CL. [The clinical features of hepatitis associated aplastic anemia]. *Zhonghua Xue Ye Xue Za Zhi* 2005; **26**: 239-242 [PMID: [15949270](#)]
- 11 **Ikeda T**, Morimoto A, Nakamura S, Yokoyama K, Hayase T, Oh Y, Kashii Y, Yotsumoto S, Okamoto H, Y Momoi M. A marked decrease in CD4-positive lymphocytes at the onset of hepatitis in a patient with hepatitis-associated aplastic anemia. *J Pediatr Hematol Oncol* 2012; **34**: 375-377 [PMID: [22246160](#) DOI: [10.1097/MPH.0b013e31822bf699](#)]
- 12 **Killick SB**, Bown N, Cavenagh J, Dokal I, Foukaneli T, Hill A, Hillmen P, Ireland R, Kulasekararaj A, Mufti G, Snowden JA, Samarasinghe S, Wood A, Marsh JC; British Society for Standards in Haematology. Guidelines for the diagnosis and management of adult aplastic anaemia. *Br J Haematol* 2016; **172**: 187-207 [PMID: [26568159](#) DOI: [10.1111/bjh.13853](#)]
- 13 **Drexler B**, Passweg J. Current evidence and the emerging role of eltrombopag in severe aplastic anemia. *Ther Adv Hematol* 2021; **12**: 2040620721998126 [PMID: [33747425](#) DOI: [10.1177/2040620721998126](#)]
- 14 **Schifferli A**, Kühne T. Thrombopoietin receptor agonists: a new immune modulatory strategy in immune thrombocytopenia? *Semin Hematol* 2016; **53** Suppl 1: S31-S34 [PMID: [27312161](#) DOI: [10.1053/j.seminhematol.2016.04.010](#)]
- 15 **Scheinberg P**. Activity of eltrombopag in severe aplastic anemia. *Hematology Am Soc Hematol Educ Program* 2018; **2018**: 450-456 [PMID: [30504345](#) DOI: [10.1182/asheducation-2018.1.450](#)]
- 16 **Townsley DM**, Scheinberg P, Winkler T, Desmond R, Dumitriu B, Rios O, Weinstein B, Valdez J, Lotter J, Feng X, Desierto M, Leuva H, Bevans M, Wu C, Larochelle A, Calvo KR, Dunbar CE, Young NS. Eltrombopag Added to Standard Immunosuppression for Aplastic Anemia. *N Engl J Med* 2017; **376**: 1540-1550 [PMID: [28423296](#) DOI: [10.1056/NEJMoa1613878](#)]



Published by **Baishideng Publishing Group Inc**
7041 Koll Center Parkway, Suite 160, Pleasanton, CA 94566, USA

Telephone: +1-925-3991568

E-mail: bpgoffice@wjgnet.com

Help Desk: <https://www.f6publishing.com/helpdesk>

<https://www.wjgnet.com>

