

ORIGINAL RESEARCH

Differential Cell Susceptibilities to $Kras^{G12D}$ in the Setting of Obstructive Chronic Pancreatitis



Chanjuan Shi,^{1,a} Fong Cheng Pan,^{2,a} Jessica N. Kim,³ M. Kay Washington,¹ Chandrasekhar Padmanabhan,³ Christian T. Meyer,⁴ Janel L. Kopp,⁵ Maike Sander,⁵ Maureen Gannon,^{2,6,7} R. Daniel Beauchamp,^{2,3} Christopher V. Wright,² and Anna L. Means^{2,3}

¹Department of Pathology, Microbiology, and Immunology, ²Department of Cell and Developmental Biology, ³Section of Surgical Sciences, ⁴Department of Biochemistry, ⁶Department of Medicine, Vanderbilt University Medical Center, Nashville, Tennessee; ⁵Departments of Pediatrics and Cellular and Molecular Medicine, University of California, San Diego, La Jolla, California; and ⁷Department of Veterans Affairs, Tennessee Valley Health System, Nashville, Tennessee

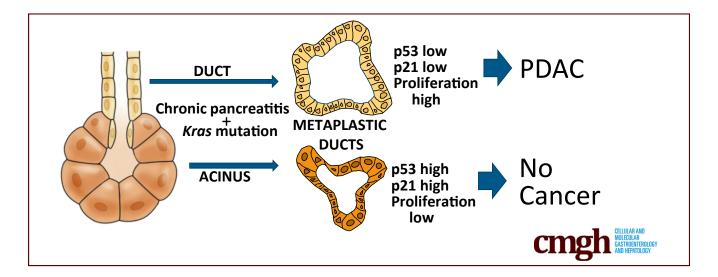

SUMMARY

In a mouse model of chronic obstructive pancreatitis, *Kras* mutation in pancreatic ducts led to rapid development of pancreatic ductal adenocarcinoma, whereas *Kras* mutation in acinar cells resulted in growth arrest and no neoplastic changes.

BACKGROUND & AIMS: Activating mutation of the *KRAS* gene is common in some cancers, such as pancreatic cancer, but rare in other cancers. Chronic pancreatitis is a predisposing condition for pancreatic ductal adenocarcinoma (PDAC), but how it synergizes with *KRAS* mutation is not known.

METHODS: We used a mouse model to express an activating mutation of *Kras* in conjunction with obstruction of the main pancreatic duct to recapitulate a common etiology of human chronic pancreatitis. Because the cell of origin of PDAC is not clear, *Kras* mutation was introduced into either duct cells or acinar cells.

RESULTS: Although *Kras*^{G12D} expression in both cell types was protective against damage-associated cell death, chronic pancreatitis induced p53, p21, and growth arrest only in acinarderived cells. Mutant duct cells did not elevate p53 or p21

expression and exhibited increased proliferation driving the appearance of PDAC over time.

CONCLUSIONS: One mechanism by which tissues may be susceptible or resistant to *KRAS*^{G12D}-initiated tumorigenesis is whether they undergo a p53-mediated damage response. In summary, we have uncovered a mechanism by which inflammation and intrinsic cellular programming synergize for the development of PDAC. (*Cell Mol Gastroenterol Hepatol* 2019;8:579–594; https://doi.org/10.1016/j.jcmgh.2019.07.001)

Keywords: Cdkn1a; Cell of Origin; Acinar-to-Ductal Metaplasia; Pancreatic Duct Ligation.

See editorial on page 645.

Inflammation plays a pivotal role in cancer initiation and progression in many organs. In the pancreas, chronic pancreatitis (CP) is a predisposing condition for pancreatic ductal adenocarcinoma (PDAC), the most common and deadly cancer of the pancreas, but the link between CP and PDAC is not known. PDAC is usually diagnosed in late-stage disease, leaving little information about how the cancer originated or progressed.

In older people, the presence of KRAS mutations in some cells of the healthy pancreas is not uncommon,^{3,4} yet pancreatic cancer remains a relatively rare disease, suggesting that KRAS mutation alone is not sufficient for carcinogenesis. Mouse models support this hypothesis. In mice, widespread pancreatic expression of the Kras^{G12D} mutation alone beginning during embryogenesis leads to PDAC only after long latency,⁵ suggesting that other, subsequent events that may be genetic, epigenetic, and/or microenvironmental are required. We found previously that introduction of Kras^{G12D} expression in CK19+ epithelial cells resulted in neoplastic changes principally in the oral cavity, lungs, and stomach, 3 sites in which damage and inflammation are common.⁶ In this work, we directly test whether damage and inflammation in the mouse pancreas can promote Kras G12D-initiated pancreatic cancer, uncovering a mechanism by which inflammation and intrinsic cellular programming synergize for the development of PDAC.

PDAC is a disease of the exocrine pancreas that is composed of 2 predominant tissues, acini that produce zymogens and ducts that transport zymogens to the common bile duct and thence the duodenum. PDAC lesions express a number of ductal markers and have long been thought to arise from a ductal precursor. However, there is evidence from mouse models that acinar cells may be more susceptible than ductal cells to PDAC when tumor suppressor alleles are mutated concomitantly with an activating Kras mutation. 7-9 This is likely due to the ability of acini to undergo a process of acinar-toductal metaplasia (ADM) in which they transdifferentiate into ductal cells in response to damage or growth factor signaling. 10-12 How this etiology relates to the usual pathway of progression of human PDAC is not yet clear.

CP is one of the highest risk factors for human pancreatic cancer, 13 but the underlying mechanism remains obscure. Although all etiologies of CP are not known, many are thought to occur via duct obstruction or defects in duct flow. 14 Therefore, to determine the role of CP arising from duct impairment in pancreatic cancer initiation and progression, we induced duct obstruction in mice carrying an activating Kras mutation. Because it remains unclear whether PDAC arises from a ductal or an acinar progenitor cell, we investigated both sources in the setting of CP by using lineage tracing and cell type-specific KRAS^{G12D} induction. We found that chronic obstructive pancreatitis promotes KRAS^{G12D}-initiated pancreatic cancer in duct cells but not in acinar cells. Mechanistically, in the context of duct obstruction, KRAS^{G12D} protects both duct and acinar cells from the widespread cell loss that occurs immediately after duct obstruction. Acinar Kras^{G12D}-expressing cells are able to undergo ADM distal to obstruction but up-regulate p53 and its target gene p21, undergoing growth arrest and failing to develop neoplastic changes. In contrast, ductal *Kras*^{G12D}-expressing cells distal to obstruction lack a p53/p21 response and become proliferative after obstructive CP, leading to a dysplasiacarcinoma sequence of PDAC development.

Results

Obstructive Chronic Pancreatitis Promotes Pancreatic Ductal Adenocarcinoma Development From Ducts but not Acinar Cells Bearing a Kras^{G12D}Mutation

Ductal vs acinar origin of PDAC is unclear, but recent experiments in mice suggest that either cell type can give rise to PDAC if both copies of the Trp53 gene as well as 1 copy of the Kras gene are mutated simultaneously.^{7,9} Whereas acinar cells developed PDAC when only 1 Trp53 allele was mutated in conjunction with Kras mutation, duct cells required both Trp53 alleles be mutated.^{7,9} However, mutation of TP53 is thought to occur late in PDAC progression in humans, making it an unlikely initiating event. Because it is well-established in both humans and mice that Kras mutation is the initiating event in greater than 90% of PDAC, we compared neoplastic potential between acinar and ductal cells of the pancreas when Kras mutation alone was introduced in the setting of chronic obstructive pancreatitis. We introduced Kras G12D expression using the Cre-inducible LSL-Kras^{G12D} allele¹⁵ combined with cell type-specific, tamoxifen-inducible CreERT alleles. When recombined, the LSL-Kras^{G12D} allele expresses mutated Kras from the endogenous Kras locus. It is important to note that once the LSL-Kras^{G12D} allele is recombined, all progeny of those cells will carry the activated Kras G12D allele even if they no longer express any Cre or CreERT protein. The Ptf1a^{CreERTM} allele¹⁶ was used for inducible expression of $Kras^{G12D}$ in acinar cells, and the $CK19^{CreERT2}$ allele¹⁷ was used for inducible expression of *Kras*^{G12D} in ductal cells. It is critical to trace the lineage of cells expressing Kras^{G12D} to understand how cancer arises. However, no antibody has thus far been developed that allows detection specifically of Kras^{G12D} mutant protein in tissue sections. One antibody has been reported to distinguish Kras G12D on Western blots but is not recommended for immunohistochemistry by the manufacturer. We tested this antibody on tissue sections and found that it did label metaplastic and dysplastic ducts in mouse pancreas and did not label normal ducts. However, even metaplastic ducts arising in *Kras*^{+/+} mice were labeled by this antibody, indicating that it is not specific to mutant KRAS (data not shown). Because antibodies cannot distinguish wild-type from mutant KRAS mice, the R26REYFP reporter allele 18 was bred into mice to label cells that had undergone recombination and therefore were likely to express Kras^{G12D}. R26R^{EYFP} is an inefficient reporter

^aAuthors share co-first authorship.

Abbreviations used in this paper: ADM, acinar-to-ductal metaplasia; CCK, cholecystokinin; CP, chronic pancreatitis; PanIN, pancreatic intraepithelial neoplasm; PDAC, pancreatic ductal adenocarcinoma; PDL, pancreatic duct ligation; SA- β gal, senescence-associated β galactosidase.

Most current article

© 2019 The Authors. Published by Elsevier Inc. on behalf of the AGA Institute. This is an open access article under the CC BY-NC-ND license (http://creativecommons.org/licenses/by-nc-nd/4.0/). 2352-345X

https://doi.org/10.1016/j.jcmgh.2019.07.001

undergoing recombination at lower rates than other reporters.
¹⁹ We found that the $R26R^{EYFP}$ allele under-reports phenotypes resulting from LSL- $Kras^{G12D}$ recombination in multiple organs including the pancreas (Figure 1), in which some pancreatic intraepithelial neoplasm (PanIN) lesions arising in $Ptf1a^{CreERTM}$ LSL- $Kras^{G12D}$ $R26R^{EYFP}$ mice treated with tamoxifen are labeled with EYFP and some are not. Because of the apparent higher efficiency of LSL- $Kras^{G12D}$ recombination compared with $R26R^{EYFP}$ recombination, we can be confident that most EYFP+ cells will be $KRAS^{G12D}$ +, although a number of EYFP- cells will also be $KRAS^{G12D}$ +. For this reason, we do not compare EYFP+ and EYFP- cells in the same mouse but rather compare EYFP+ cells in mice with and without the LSL- $Kras^{G12D}$ allele.

Mice were administered tamoxifen at 8-10 weeks of age for adult onset expression of Kras^{G12D}. Approximately 4 weeks after tamoxifen administration, CP was induced via duct obstruction by using pancreatic duct ligation (PDL). Tamoxifen was administered at a dose shown to allow CreERT-mediated recombination only up to 1 month after administration because it was shown that higher doses resulted in continued CreERT-mediated recombination 2 months or more after injection.²⁰ By waiting 4 weeks and using a low dosage of tamoxifen, there would be no tamoxifen-mediated recombination subsequent to PDL. This is critical because when acinar cells undergo ADM, they become ducts and could express duct-specific CreERT alleles if tamoxifen was still available to mediate recombination. This low dose of tamoxifen resulted in $26.4\% \pm 4.0\%$ of acinar cells labeled with EYFP in Ptf1a^{CreERTM} LSL-Kras^{G12D} $R26R^{EYFP}$ mice and 15.7% \pm 2.1% of duct cells labeled in $CK19^{CreERT2}$ LSL- $Kras^{G12D}$ $R26R^{EYFP}$ mice. For PDL, a ligature was placed midway along the main pancreatic duct, allowing the head of the pancreas to remain unaffected while the

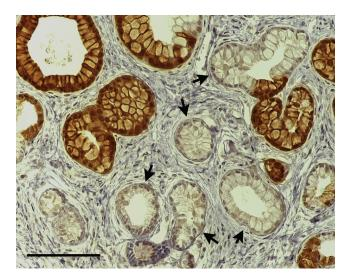

Figure 1. Kras mutant phenotype occurs in EYFP+ and in EYFP- cells in Ptf1a^{CreERTM} LSL-Kras^{G12D} R26R^{EYFP} mice, reflecting broader recombination of the LSL-Kras^{G12D} allele than of the R26R^{EYFP} allele. Note the PanIN-like lesions with tall columnar morphology and basal nuclei, some of which are positive for EYFP (brown) and some of which are negative (arrows).

tail region distal to ligation was subjected to effects of duct obstruction. We have previously shown that PDL results in apoptosis of acini distal to the site of ligation with concomitant inflammation and fibrosis. Mice were followed for up to 4 months after PDL, until CK19^{CreERT2} LSL-Kras^{G12D} mice had to be killed because of development of oral papillomas.

Although PDAC tumors have ductal characteristics, acinar cells have been proposed to be the cell of origin²² through a process of ADM in which acinar cells transdifferentiate into abnormal duct cells. ^{10–12} To determine whether acinar cells and ductal cells had different propensities to develop pancreatic cancer in the context of obstructive CP, we compared Ptf1a^{CreERTM} LSL-Kras^{G12D} R26R^{EYFP} (acinar Kras^{G12D}) and CK19^{CreERT2} LSL-Kras^{G12D} R26R^{EYFP} (ductal Kras^{G12D}) mice with control mice with no Kras^{G12D} expression (Ptf1a^{CreERTM} R26R^{EYFP} or CK19^{CreERT2} R26R^{EYFP} mice) (Figure 2). Ten acinar Kras^{G12D} mice and 4 acinar control mice were all analyzed at 4 months after PDL (Table 1). Seven ductal Kras^{G12D} mice and 4 ductal controls were analyzed between 2 and 4 months after PDL, the exact timing depending on oral papilloma development that necessitated euthanasia.

By 4 months after PDL, all 8 mice lacking the $LSL-Kras^{G12D}$ allele completely lost acinar mass but maintained the main pancreatic duct and variable numbers of interlobular and intralobular ducts surrounded by fibrotic and steatotic regions (Figure 2A). In addition, islets and vasculature remained intact distal to ligation (data not shown). The head of the pancreas, proximal to the site of ligation, remained normal (Figure 2A').

Introduction of *Kras*^{G12D} expression into acinar cells of 10 mice followed by PDL resulted in a distal phenotype similar to mice bearing wild-type alleles of *Kras*, with no acinar cells remaining and no dysplastic lesions observed distal to ligation 4 months after PDL (Figure 2B). As in *Kras* wild-type pancreas, remaining distal ducts maintained a low cuboidal epithelium with no apparent cytologic abnormalities. In the head of the pancreas, ADMs and lesions similar to PanINs, thought to be precursors to PDAC, were abundant in acinar *Kras*^{G12D} mice by 4 months after PDL, indicating that *Kras*^{G12D} recombination occurred efficiently (Figure 2B'). Although it is possible that manipulation occurring during surgery contributed to the abundance of PanIN-like lesions proximal to ligation, these lesions also occur in mice that are not subjected to surgery²³ (data not shown).

When *Kras*^{G12D} mutation was introduced into ductal cells of 6 mice, cytologically and architecturally abnormal ductal lesions were found throughout the distal, post-ligation pancreas (Figure 2C) as early as 2 months after tamoxifen. Rare PanIN-like lesions and no ADMs were found in the head of the pancreas of ductal *Kras*^{G12D} mice (Figure 2C') in agreement with previous observations in mice without duct ligation or other insult.⁶ Two mice followed for 2 months after PDL developed focal atypic ductal hyperplasia (Table 1, Figure 2D). All ductal *Kras*^{G12D} mice that survived to at least 2 months after PDL had cytologic and architectural atypia characteristic of carcinoma in situ in lesions

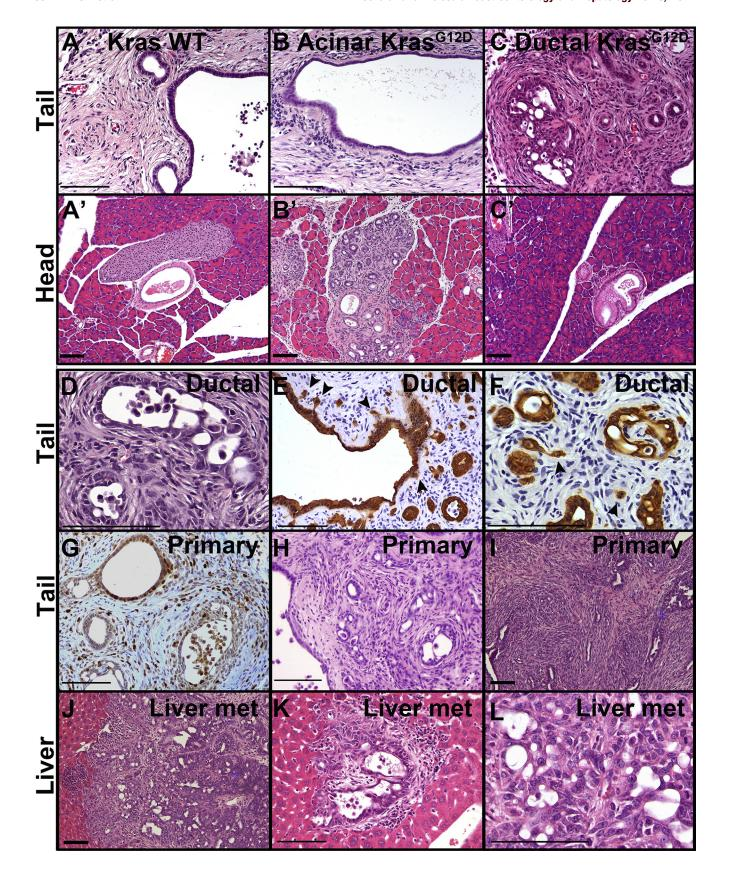

Table 1.Mice Analyzed 2–10 Months After PDL									
Genotype	Kras ^{G12D} expression	Sex	Mo after PDL	Tail region pathology	Islets in tai				
Ptf1a ^{CreERT2} R26R ^{EYFP}	None	f	4	Normal duct epithelium	Yes				
Ptf1a ^{CreERT2} R26R ^{EYFP}	None	f	4	Normal duct epithelium	Yes				
Ptf1a ^{CreERT2} R26R ^{EYFP}	None	m	4	Normal duct epithelium	Yes				
Ptf1a ^{CreERT2} R26R ^{EYFP}	None	m	4	Normal duct epithelium	Yes				
Ptf1a ^{CreERT2} LSL-Kras ^{G12D} R26R ^{EYFP}	Acinar	f	4	Normal duct epithelium	Yes				
Ptf1a ^{CreERT2} LSL-Kras ^{G12D} R26R ^{EYFP}	Acinar	f	4	Normal duct epithelium	Yes				
Ptf1a ^{CreERT2} LSL-Kras ^{G12D} R26R ^{EYFP}	Acinar	f	4	No ducts	Yes				
Ptf1a ^{CreERT2} LSL-Kras ^{G12D} R26R ^{EYFP}	Acinar	f	4	Normal duct epithelium	Yes				
Ptf1a ^{CreERT2} LSL-Kras ^{G12D} R26R ^{EYFP}	Acinar	f	4	No ducts	Yes				
Ptf1a ^{CreERT2} LSL-Kras ^{G12D} R26R ^{EYFP}	Acinar	f	4	Normal duct epithelium	Yes				
Ptf1a ^{CreERT2} LSL-Kras ^{G12D} R26R ^{EYFP}	Acinar	m	4	No ducts	Yes				
Ptf1a ^{CreERT2} LSL-Kras ^{G12D} R26R ^{EYFP}	Acinar	m	4	Normal duct epithelium	Yes				
Ptf1a ^{CreERT2} LSL-Kras ^{G12D} R26R ^{EYFP}	Acinar	m	4	No ducts	Yes				
Ptf1a ^{CreERT2} LSL-Kras ^{G12D} R26R ^{EYFP}	Acinar	m	4	Normal duct epithelium	Yes				
CK19 ^{CreERT2} R26R ^{EYFP}	None	m	2	Normal duct epithelium	Yes				
CK19 ^{CreERT2} R26R ^{EYFP}	None	f	2	Normal duct epithelium	Yes				
CK19 ^{CreERT2} R26R ^{EYFP}	None	f	2.5	Normal duct epithelium	Yes				
CK19 ^{CreERT2} R26R ^{EYFP}	None	f	4	Normal duct epithelium	Yes				
CK19 ^{CreERT2} LSL-Kras ^{G12D} R26R ^{EYFP}	Duct	f	2	Focal atypic ductal hyperplasia	Yes				
CK19 ^{CreERT2} LSL-Kras ^{G12D} R26R ^{EYFP}	Duct	f	2	Focal atypic ductal hyperplasia	Yes				
CK19 ^{CreERT2} LSL-Kras ^{G12D} R26R ^{EYFP}	Duct	m	2.5	CIS; focal invasion	Yes				
CK19 ^{CreERT2} LSL-Kras ^{G12D} R26R ^{EYFP}	Duct	f	3	CIS; focal invasion	Yes				
CK19 ^{CreERT2} LSL-Kras ^{G12D} R26R ^{EYFP}	Duct	m	3	CIS; focal invasion	Yes				
CK19 ^{CreERT2} LSL-Kras ^{G12D} R26R ^{EYFP}	Duct	m	4	Early PDAC	Yes				
^a CK19 ^{CreERT2} LSL-Kras ^{G12D} R26R ^{EYFP}	Duct	m	4	Connective tissue only	No ^a				
Sox9-CreERT2 R26R ^{EYFP}	None	m	4	Normal duct epithelium	Yes				
Sox9-CreERT2 R26R ^{EYFP}	None	f	8	No ducts	Yes				
Sox9-CreERT2 R26R ^{EYFP}	None	f	8	Normal duct epithelium	Yes				
Sox9-CreERT2 R26R ^{EYFP}	None	m	8	Normal duct epithelium	Yes				
Sox9-CreERT2 R26R ^{EYFP}	None	f	10	No ducts	Yes				
Sox9-CreERT2 R26R ^{EYFP}	None	f	10	Normal duct epithelium	Yes				
Sox9-CreERT2 LSL-Kras ^{G12D} R26R ^{EYFP}	Duct	m	4	Connective tissue only	No ^a				
Sox9-CreERT2 LSL-Kras G12D R26R EYFP	Duct	m	4	Early invasion	Yes				
Sox9-CreERT2 LSL-Kras ^{G12D} R26R ^{EYFP}	Duct	f	8	Early PDAC	Yes				
Sox9-CreERT2 LSL-Kras ^{G12D} R26R ^{EYFP}	Duct	f	8	PDAC; liver metastasis	Yes				
Sox9-CreERT2 LSL-Kras ^{G12D} R26R ^{EYFP}	Duct	m	8	Early PDAC	Yes				
Sox9-CreERT2 LSL-Kras ^{G12D} R26R ^{EYFP}	Duct	f	10	PDAC	Yes				
^a Sox9-CreERT2 LSL-Kras ^{G12D} R26R ^{EYFP}	Duct	f	8	Connective tissue only	No ^a				

CIS, carcinoma in situ.

^aMice that were excluded from study because of loss of all pancreatic parenchyma distal to ligation.

Figure 2. (See previous page). Obstructive CP promotes tumorigenesis from duct cells but not from acinar cells. Mice were subjected to PDL 1 month after tamoxifen treatment and then followed for up to 4 months. (*A*–*C*) Pancreas distal to ligation (tail region) from mice with no *Kras* mutation (*A*) or *Kras*^{G12D} mutation specifically in acinar cells (*B*) or ductal cells (*C*) 4 months after PDL. (*A'*, *B'*, and *C'*) show corresponding pancreata proximal to ligation (head region). (*D*) H&E staining of lesions in *CK19*^{CreERT2} *LSL-Kras*^{G12D} *R26R*^{EYFP} mouse 2 months after PDL. Note that no invasion was observed at this time point, but atypia occurred focally. (*E* and *F*) EYFP immunostaining *CK19*^{CreERT2} *LSL-Kras*^{G12D} *R26R*^{EYFP} mice showing early invasion. (*G*) Some *CK19*^{CreERT2} *LSL-Kras*^{G12D} lesions have high proliferative index as shown by Ki67 immunohistochemistry (*G*). (*H* and *I*) H&E staining of two *Sox9-CreERT LSL-Kras*^{G12D} *R26R*^{EYFP} distal pancreata showing extensive invasion 8–10 months after PDL. (*J–L*) H&E staining of liver metastatic lesions from *Sox9-CreERT LSL-Kras*^{G12D} mouse 10 months after PDL showing low magnification of a large lesion (*J*), a micrometastasis (*K*), and high magnification within a different large metastasis. *Size bars*, 100 μm. met, metastasis; WT, wild-type.

Shi et al

distal to ligation (Figure 2D). Either focally or widespread throughout the distal pancreas, these lesions displayed nuclear hyperchromasia, loss of polarity, and increased nuclear/cytoplasmic ratio. At 2.5-4 months after ligation, varying numbers of lesions showed signs of early invasion with loss of basement membrane integrity and increased stromal cellularity (Figure 2C-F, Table 1). Invasion was evident by the morphology of the lesions and the presence of small groups of tumor cells, and occasional single cells, located near larger dysplastic lesions, consistent with having emerged from those lesions (Figure 2E and F). Many of the benign-appearing lesions were highly proliferative as indicated by Ki67 positivity, whereas regions of carcinoma in situ and early invasion contained sporadic Ki67+ cells (Figure 2G), consistent with invading cells having lower proliferation and highly proliferative cells being less invasive. 24,25 Thus, in the context of duct obstruction, ductal cells but not acinar cells expressing activated KRAS can undergo neoplasia and progression to dysplasia and local

Because only one CK19^{CreERT2} LSL-Kras^{G12D} mouse could be followed for 4 months (because of development of oral papillomas), we used a second duct-specific CreERT driver, the Sox9-CreERT2 transgene. 23,26 Sox9-CreERT LSL-Kras G12D R26R^{EYFP} mice were followed for 4, 8, or 10 months after PDL. As seen with the CK19^{CreERT2} driver allele, six Sox9-CreERT2 LSL-Kras G12D mice exhibited complete loss of acinar mass distal to ligation, along with carcinoma in situ and early invasion similar to that seen at up to 4 months in $\it CK19^{\it Cre\~ERT2}$ $\it LSL-Kras^{\it G12D}$ mice. However, by 8 and 10 months after ligation, lesions were more extensive, and there were larger numbers of invading cells (Figure 2H and I, Table 1). In ductal Kras^{G12D} mice followed for 4–8 months after PDL, 20%-52% of lobules distal to ligation contained invasive PDAC lesions (Table 2). In 1 case followed for 10 months, a large tumor engulfed the entire distal region of the pancreas. In this mouse, multiple metastases and micrometastases were found in the liver. The lack of

Table 2. Frequency of Invasive PDAC Lesions

		No. of lol			
Sample	Cre driver	With invasive PDAC	Total quantified	%	Mo after PDL
782-2	CK19	0	25	0	2
782-3	CK19	0	15	0	2
764-2	CK19	1	36	2.8	2.5
706-1	CK19	3	18	12.5	3
791-1	CK19	1	17	3.03	3
709-9	CK19	6	21	28.9	4
865-2	Sox9	2	12	20	4
875-3	Sox9	8	35	22.9	8
883-2	Sox9	6	14	52.6	8
886-3	Sox9	3	7	35.7	8
886-2	Sox9	Tumor 1.5 × 1.2	× 0.7 cm		10

precursor lesions and multiple lesions within the liver and the morphology of tumors were consistent with metastatic were likely not cholangiocarcinomas PDAC and (Figure 2*J–L*). EYFP is an inefficient reporter not labeling all Kras G12D - expressing cells, and the large pancreatic tumor and the liver metastases were all negative for EYFP. Although this does not prove that the metastases derived from this large pancreatic tumor, the data are consistent with this link.

Intriguingly, few of the CP-induced lesions in ductal Kras^{G12D} mice exhibited the classic morphology of PanINs, the best characterized precursors of PDAC. PanINs are characterized, in part, by columnar mucinous cell morphology, often with papillary architecture.²⁷ In ductal Kras^{G12D} mice subjected to obstructive CP, lesions with increasing degrees of atypia comprised flat epithelial structures with little papillary or mucinous architecture (Figure 2D-I). In humans, well-differentiated PDAC lesions typically contain cuboidal or low columnar, mucinous cells, similar to PanIN precursors (Figure 3A). However, most human PDAC cases are moderately or poorly differentiated (Figure 3B and C), and these lesions with low cuboidal cells containing minimal mucin are morphologically similar to the lesions developing from duct cells in response to CP in our mouse model (Figure 3D–F).

The microenvironment around the dysplastic lesions in mice bore remarkable similarity to that of human PDAC. Collagen fibrils, visualized in blue by trichrome staining, were disorganized around regions of subepithelial invasion but showed the characteristic well-organized, dense parallel bundles around benign lesions (Figure 4A). Alcian blue was used to detect myxoid stroma around some of the dysplastic and invasive lesions (Figure 4B) as well as to show the low frequency of mucin-producing cells in epithelial lesions. As in human PDAC progression, early precursor lesions had little periostin or αSMA+ myofibroblasts surrounding them, with dense, localized accumulation of both occurring as carcinoma in situ developed (Figure 4C and D). On the other hand, macrophages were widely distributed throughout and showed characteristic morphologies of infiltrating macrophages in regions of edema and elongated morphologies of murine tissue-resident macrophages surrounding epithelial lesions (Figure 4E). As cancer progressed, myofibroblasts became more widely distributed around regions of extensive invasion (Figure 4G and H) as occurs in human PDAC.²⁸ We also observed that fibronectin becomes reorganized into well-organized parallel fibrils at regions of invasion in human PDAC and in prostate cancer.²⁹ In both ductal Kras models, regions of invading cells were aligned with parallel fibronectin fibrils (Figure 4F).

KRAS^{G12D} Promotes Survival but not Proliferation in Acinar-derived Cells

To understand how CP promotes KRAS G12D-initiated neoplasia in ductal cells but not in acinar cells, we examined an earlier time point at which all genotypes were morphologically similar. At 2 weeks after PDL, all pancreata distal to ligation exhibited comparable fibrosis and loss of acinar

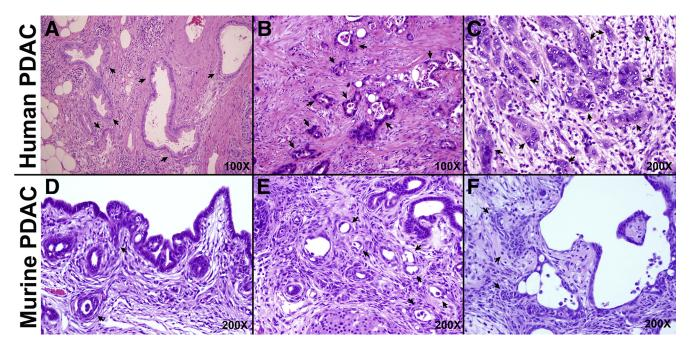

Figure 3. Comparison of human and mouse PDAC lesions. (A-C) Human PDAC exhibits a range of morphologies that can be broadly classified as well-differentiated (A), moderately differentiated (B), and poorly differentiated (C). (D-F) In the setting of obstructive CP, mouse lesions appear moderately (D) and (D) or poorly differentiated (D). Arrows, cancer cells.

mass (Figure 5A-F; data not shown). Numerous ADM-like ductal lesions were present throughout this region regardless of genotype, whereas the head region proximal to ligation remained normal. Previous studies have shown that normal acinar cells undergo p53-dependent apoptosis within a week of duct ligation. 21 To determine whether Kras^{G12D} mutation protects against this early loss of acinar cells, we compared the relative number of remaining EYFP+ cells at 2 weeks after PDL in mice that were labeled with acinar-specific Ptf1a^{CreERTM} or duct-specific CK19^{CreERT2}, with and without Kras mutation, with EYFP serving as a surrogate for *Kras^{G12D}* expression as described above. To control for mouse-to-mouse differences in recombination efficiency, we normalized the percentage of EYFP+ cells in the distal affected portion of the pancreas to the percentage of EYFP+ cells in the unaffected head region (Figure 5G and H). The rapid, apoptotic loss of acinar cells without Kras mutation²¹ is reflected in loss of EYFP+ cells in $Ptf1a^{CreERTM}$ $R26R^{EYFP}$ pancreas in which there is a 6-fold reduction $(0.172\% \pm 0.053\% \text{ tail-to-head labeling})$ in EYFP-labeled cells distal to ligation compared with the unaffected head region of the pancreas (Figure 51). However, acinar Kras^{G12D} mice exhibited a 1-to-1 ratio (1.02% ± 0.27% tail-to-head labeling) of labeled cells in the ligated tail compared with the unaffected head region of the pancreas, suggesting that Kras mutation protects acinar cells from undergoing early apoptotic loss (Figure 51).

Previous work²¹ demonstrated that duct cells do not undergo apoptosis after duct ligation. We found that epithelial cells labeled with EYFP expression by *CK19*^{CreERT2} but lacking an activating *Kras* mutation were enriched in the tail of the pancreas compared with the unaffected head

region (5.61% \pm 1.48% tail-to-head labeling; Figure 51), but this was likely due to loss of acinar cells and therefore enrichment of duct-derived cells. When only duct cells, as opposed to all non-endocrine epithelium, were quantified, there was a reduction of approximately half of the EYFP+ cells without Kras mutation (0.461% \pm 0.0018% tail-tohead labeling; Figure 5/). Introduction of a Kras mutation caused enrichment of duct-derived cells both when comparing total non-endocrine epithelium (17.81% ± 3.19% tail-to-head labeling; Figure 51) and when comparing only ducts $(1.70\% \pm 0.30\% \text{ tail-to-head labeling}; Figure 5J)$. Because Kras mutation was able to enrich both acinar- and duct-derived cells as well as inducing ADM during the first 2 weeks after duct ligation, we determined whether KRAS^{G12D} had cell type-specific effects subsequent to ADM. Using Ki67 labeling to mark proliferative cells, we found that Kras^{G12D} mutation resulted in higher proliferation in duct-derived cells compared with acinar-derived cells (19.10% \pm 0.75% of EYFP+ cells compared with $3.77\% \pm 1.13\%$) (Figure 6A-C). Two weeks after PDL, both acinar-derived and duct-derived Kras mutant cells had very low rates of apoptosis as measured by cleaved caspase 3+ cells, and the difference was not statistically significant (Figure 6D-F).

As previously reported, wild-type acinar cells express p53 protein in response to duct obstruction, whereas wild-type ductal cells do not.²¹ Expression of Kras^{G12D} did not change this differential response, with high p53 seen widely throughout acinar-derived epithelium but only low or no p53 detected immunohistologically in duct-derived epithelium (Figure 7*A* and *B*). One target of p53 that could explain the difference in proliferation between acinar-derived and duct-derived *Kras* mutant cells is the cell cycle inhibitor p21.

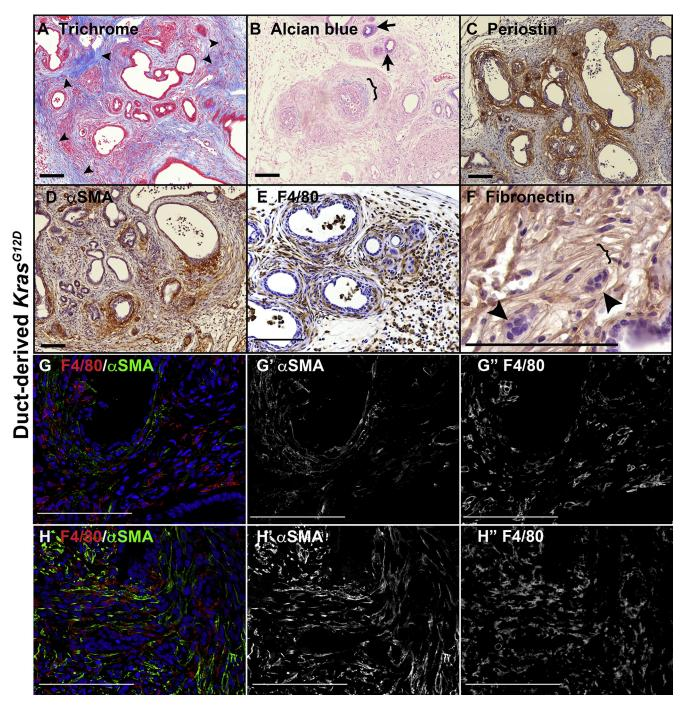

Figure 4. Duct obstruction promotes PDAC with a microenvironment similar to that seen in human PDAC. All images are distal to ligation. (A) $CK19^{CreERT2}$ LSL- $Kras^{G12D}$ pancreas stained with Gomori's trichrome, which stains fibrillar collagen blue. *Arrowheads*, dense, well-organized collagen bundles not in contact with dysplasia, whereas dysplastic and invasive regions are in contact with poorly organized collagen. (B) Alcian blue, pH 2.5, labels myxoid stroma (*bracket*) as well as a small number of ductal lesions (*arrows*). (C) Matrix remodeling protein periostin (*brown*) surrounding dysplastic and invasive lesions but scarce surrounding cytologically normal lesions (*upper right corner*). (D) Myofibroblasts labeled for αSMA (*brown*) are concentrated around dysplastic and invasive lesions but not cytologically normal lesions. (E) Macrophages labeled with F4/80 antibody (*brown*) are widely dispersed throughout distal pancreas. (F) Extracellular matrix protein fibronectin (*brown*) forming parallel bundles (*bracket*) around invading cells (*arrowheads*). (G and H) Macrophages (labeled for F4/80 in *red*) and myofibroblasts (labeled for αSMA in *green*) show the shift in distribution of myofibroblasts from cytologically normal lesions (G, *lower right*) with few surrounding myofibroblasts to atypic lesions with increased myofibroblast accumulation (G, *upper left*) to widespread distribution in areas of invasion (H), whereas macrophages are broadly distributed throughout. (G' and H') show αSMA labeling alone. (G" and H") show F4/80 alone. *Size bars*, 100 μm.

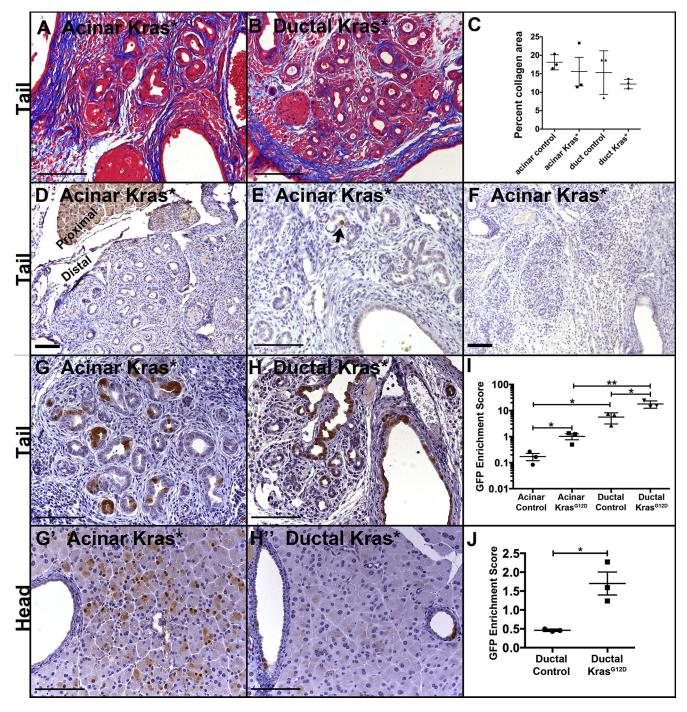

Figure 5. Before morphologic differences, Kras mutation alters the abundance of acinar- and duct-derived cells 2 weeks after duct obstruction. (*A* and *B*) Gomori's trichrome staining showing fibrillar collagen in blue in $Ptf1a^{CreERTM}$ $Kras^{G12D}$ (*A*) and in $CK19^{CreERT2}$ $Kras^{G12D}$ (*B*) mice. (*C*) Percent collagen+ area per genotype showing no statistically significant differences. (*D*–*F*) Pancreata from 3 different $Ptf1a^{CreERTM}$ $Kras^{G12D}$ mice showing loss of nearly all amylase staining distal to ligation 2 weeks after PDL. Note positive staining in region proximal to ligation in (*D*). (*G* and *H*) $Ptf1a^{CreERTM}$ LSL- $Kras^{G12D}$ $R26R^{EYFP}$ pancreas (*G*) and $CK19^{CreERT2}$ LSL- $Kras^{G12D}$ $R26R^{EYFP}$ pancreas (*H*) were labeled for the EYFP protein (*brown*) distal to ligation (tail). (*G*' and *H*') are corresponding proximal regions (heads) of the pancreata shown in (*G*) and (*H*). (*I*) Quantification of enrichment for EYFP+ (CreERT-activated) cells. Enrichment score is the ratio of the percent of non-endocrine epithelium that is EYFP+ in the tail region to the percent that is EYFP+ in the unaffected head region. (*J*) Similar to (*I*), but only ductal epithelium, not acinar epithelium, was quantified. Size bars, 100 μ m. *P < .05; *P < .01.

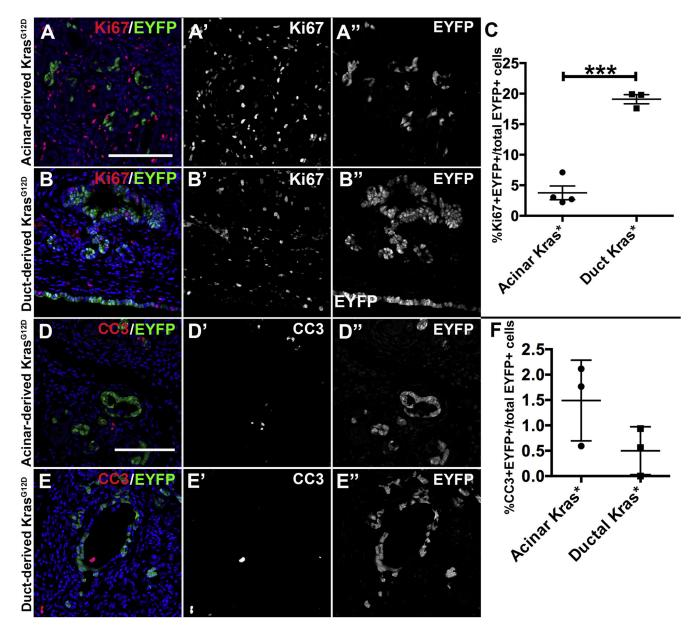

Figure 6. Duct-derived cells are more highly proliferative than acinar-derived cells in response to Kras mutation distal to duct obstruction. (A–C) $Ptf1a^{CreERT}$ LSL- $Kras^{G12D}$ $R26R^{EYFP}$ pancreata (A) and $CK19^{CreERT2}$ LSL- $Kras^{G12D}$ $R26R^{EYFP}$ pancreata (B) were labeled for Ki67 (red) and EYFP (green) and quantified 2 weeks after PDL for the percent of EYFP+ cells that were also Ki67+ in the affected (distal) region of each pancreas (C). (A' and B') labeling for Ki67 alone. (A" and B") labeling for EYFP alone. (D–F) Apoptosis in the same pancreata was quantified for the percent of EYFP+ cells that were also positive for cleaved caspase 3. $^*P < .05$; $^{***P} < .001$.

In acinar $Kras^{G12D}$ mice, 13.86% \pm 2.64% of EYFP+ cells were p21-positive, whereas only $1.04\% \pm 0.61\%$ of EYFP+ cells were p21-positive in ductal Kras^{G12D} (Figure 7C-E). No p53 or p21 protein was detected in normal acinar or ductal cells proximal to the site of ligation (data not shown). Sox9-CreERT2 LSL-Kras^{G12D} R26R^{EYFP} mice had similar phenotypes to $CK19^{CreERT2}$ $LSL-Kras^{G12D}$ R26R^{EYFP} mice with low levels of p21, p53, and cleaved caspase 3 and high levels of Ki67 (Figure 8).

Because Kras mutation and Cdkn1a (encoding p21) expression have been linked to oncogene-induced senescence, we compared senescence-associated β -galactosidase (SA- β gal) activity in acinar-derived and duct-derived Kras mutant cells. No SA- β gal activity was seen in either acinar-derived or duct-derived cells with or without Kras mutation distal to ligation (Figure 9A-C), although islets showed weak positivity. As a positive control, PanIN-like lesions occurring in the head of pancreata in acinar Kras^{G12D} mice exhibited SA- β gal activity (Figure 9D) as published.30,31

The reduced proliferation of acinar-derived compared with duct-derived KRAS^{G12D}+ cells suggests that acinar cells

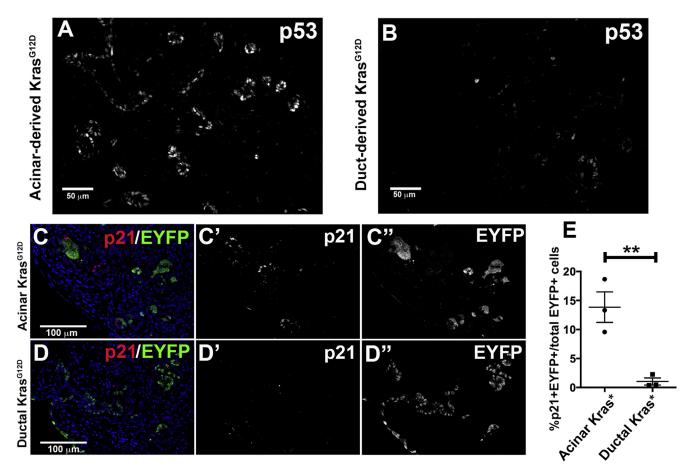

Figure 7. Mutant Kras induces p53 and p21 in acinar-derived but not duct-derived cells distal to duct obstruction. (A and B) Immunofluorescent labeling for p53 in $Ptf1a^{CreERT}$ LSL-Kras G12D cells (A) and in $CK19^{CreERT2}$ LSL-Kras G12D cells (B). Images were captured at identical gain and offset. (C-E) $Ptf1a^{CreERT}$ LSL-Kras G12D R26R G12D Pancreata (C) and G12D R26R G12D Pancreata (D) were quantified (E) for the percent of EYFP+ cells that were also p21+ distal to ligation. G12D R26R G12D R26R G12D R26R G12D Pancreata (D) were quantified (E) for the percent of EYFP+ cells that were also p21+ distal to ligation.

may not give rise to tumors in the setting of CP because the cells are eliminated over time. To test this possibility, we determined whether EYFP+ cells remained 2-4 months after ligation. Indeed, in both Ptfa1^{CreERTM} R26R^{EYFP} mice and Ptfa1^{CreERTM} LSL-Kras^{G12D} R26R^{EYFP} mice that had undergone tamoxifen injection and PDL, we found that some mice no longer contained EYFP+ acinar-derived cells distal ligation, whereas all CK19^{CreERT2} R26R^{EYFP} CK19^{CreERT2} LSL-Kras^{G12D} R26R^{EYFP} mice retained EYFP+ duct-derived cells. However, with or without Kras mutation, acinar-derived cells were retained 4 months after PDL in some mice. In 2 of 4 of the Kras+/+ mice, acinar-derived EYFP+ cells comprised 6.7% and 9.8% of epithelial cells distal to ligation (Figure 10A). In 3 of 5 acinar Kras^{G12D} mice retaining EYFP+ cells, $54.9\% \pm 8.4\%$ of distal epithelial cells were EYFP+. In ductal control mice, $16.0\% \pm 2.3\%$ of distal epithelium was EYFP+, and in ductal Kras G12D mice, 52.0% ± 6.4% was EYFP+, indicating an enrichment with mutant KRAS in cells of ductal origin (P < .01). Remaining acinarderived as well as duct-derived EYFP+ cells were variably proliferative regardless of Kras status (Figure 10B). This may be in response to occurrence of areas of delamination in some distended ducts (Figure 10C). However, p21 was

significantly more prevalent in acinar-derived EYFP+ cells (Figure 10D–G).

Discussion

The work presented here indicates that obstructive CP is a potent promoter of PDAC, suggesting that the local tissue microenvironment plays a major regulatory role in PDAC development. In studies of adult mouse pancreas, expression of Kras^{G12D} from the endogenous Kras locus does not lead to carcinoma unless a tumor suppressor such as Trp53 and/or Fbw7 is also mutated. The However, with Kras 12D expression in ducts, CP led to neoplastic changes including carcinoma in situ by 2 months. Focal areas of invasion were observed between 2.5 and 3 months, with widespread invasion by 4 months after obstruction. This rapid development of pancreatic cancer supports previous studies that invasion happens at a relatively early stage of PDAC development.³² Furthermore, PDAC lesions developed within a dynamic microenvironment that recapitulated that seen in the development of human PDAC. 28 This microenvironment includes a gradual transition in accumulation of myofibroblasts and periostin protein as lesions progress from benign

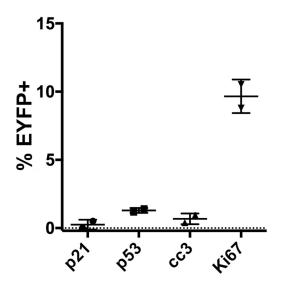

Figure 8. Sox9-CreERT2 LSL-Kras^{G12D} R26R^{EYFP} mice phenocopy CK19^{CreERT2} LSL-Kras^{G12D} R26R^{EYFP} mice 2 weeks after PDL. Two Sox9-CreERT2 LSL-Kras^{G12D} mice were injected with tamoxifen, and PDL was performed as described. Sections were analyzed distal to ligation 2 weeks after PDL for the indicated markers as described in Figures 6 and 7.

to malignant, whereas macrophages are prevalent throughout this transition.

KRAS is mutated in >90% of human PDAC tumors. Studies of human tissues and mouse models indicate that it acts as a cancer initiator that relies on other events to promote tumor development. We found in previous studies that effects of Kras mutation are very context-dependent in vivo, with tissues most exposed to environmental damage (oral cavity, lungs, and stomach) being much more susceptible to neoplasia than are the less exposed liver, kidney, and pancreas tissues. Here we have uncovered one mechanism by which damage and associated inflammation may promote transformation in some cells while preventing transformation in other cells. Obstructive CP induces apoptosis via p53 induction in acinar cells but not duct cells of the pancreas.21 We found that Kras mutation does not block p53 induction in acinar cells after obstructive CP but does block the early loss of acinar cells after duct obstruction, thus bypassing one of the functions of p53. Because loss of acinar cells was shown to result from p53-dependent apoptosis in Kras^{+/+} mice,²¹ the Kras^{G12D}-dependent enrichment of acinar cells is likely due to decreased apoptosis. However, we cannot rule out that there is also a transient burst of proliferation during the first 2 weeks after duct obstruction. Despite protecting acinar-derived cells from early loss, induction of p53 and its target gene Cdkn1a, encoding the cell cycle inhibitor p21, correlated with decreased proliferation of acinar-derived cells even though they express Kras^{G12D}. Ductal cells do not undergo p53 or p21 induction after duct obstruction and thus rapidly proliferate in response to *Kras^{G12D}* expression. This proliferation then allows cell expansion and eventual neoplasia. Thus, one determinant of the ability of the Kras^{G12D}

mutation to initiate carcinogenesis may be whether the cells undergo a robust p53/p21 response.

In some mice, reduced proliferation in acinar-derived, Kras-mutated cells was associated with loss of these cells over time, and this may be one of the mechanisms by which acinar cells are less susceptible to carcinogenesis in the setting of obstructive CP. However, some acinar-derived mutant cells escaped this selection and were maintained up to 4 months after PDL. Although many of these cells continue to express p21, some cells become proliferative, perhaps in response to duct dilation and resultant loss of epithelial integrity. It is possible that these remaining mutant cells could, over time, acquire mutation of Trp53 or other tumor suppressor genes that would then lead to carcinogenesis. This would be consistent with data in the field that mutation of Trp53 in conjunction with Kras mutation rapidly leads to acinar-derived PDAC, whereas Kras mutation alone does not.^{7,9} Our mouse model of acinar *Kras* mutation relies on loss of one *Ptf1a* allele, and this may also contribute to the inability of acinar-derived cells to undergo tumorigenesis. However, work from others indicates that loss of Ptf1a makes acinar cells more susceptible, not less susceptible, to tumorigenesis.33,34 It is also unlikely that differences in Cre-mediated recombination in our acinarderived and duct-derived cell models are responsible for the differences in carcinogenesis. Slightly higher percentages of acinar cells underwent Cre-mediated recombination, and there are many more acinar cells than duct cells in the pancreas, yet acinar cells were unable to undergo neoplastic changes. Another caveat to these experiments is that we are inducing CP and PDAC in the tail of the pancreas, whereas humans develop PDAC in the head of the pancreas in 60%-70% of cases.³⁵

Our results and the work of others^{8,21,23} indicate that the 2 principal cells of the exocrine pancreas, acinar cells and duct cells, have variable responses to oncogenic and inflammatory stimuli. In terms of inflammatory responses, most prior work has studied the inflammatory response to cerulein, a cholecystokinin (CCK) analog that binds CCK receptors on mouse acinar cells and supraphysiologically stimulates zymogen secretion, provoking inflammation and ADM that gradually resolve when treatment is stopped. 12 In the presence of mutant Kras, these ADM lesions gain a PanIN-like morphology and are maintained as such after cerulein administration has stopped.³⁶ In Kras mutant mouse models, the high occurrence of acinarderived PanIN-like lesions and low occurrence of ductderived PanIN-like lesions in the presence of cerulein led to the conclusion that acinar cells are the most likely source of PDAC.²³ However, cerulein does not directly target duct cells and does not appear to promote neoplastic events in duct cells.²³ In addition, the ceruleininduced inflammation models are likely irrelevant to human disease because human acinar cells lack CCK receptors and are unresponsive to cerulein.³⁷ Our obstructive CP model affects both acinar and ductal cells and models a common etiology of human CP. From this etiology, Kras mutation in duct cells but not in acinar cells was able to induce PDAC. Although introducing a Kras

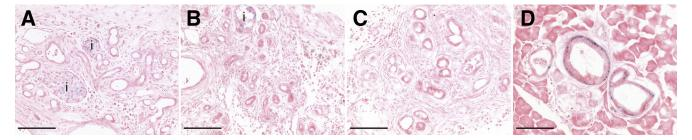

Figure 9. Kras mutation does not result in oncogene-induced senescence in the setting of obstructive CP. Cryosections of each genotype were stained for acidic βgal activity (blue) as an indicator of oncogene-induced senescence. Tissues shown are $CK19^{CreER12}$ $R26R^{EYFP}$ pancreas (A), $CK19^{CreER12}$ LSL- $Kras^{G12D}$ $R26R^{EYFP}$ pancreas (B), and $Ptf1a^{CreER1}$ LSL- $Kras^{G12D}$ $R26R^{EYFP}$ pancreas (C) each at 2 weeks after PDL. (D) PanIN-like lesions in the head of the pancreas of $Ptf1a^{CreER1}$ LSL- $Kras^{G12D}$ $R26R^{EYFP}$ mice 4 months after PDL. i, islet. Size bars, 100 μm.

mutation embryonically allows PDAC to develop at >6 months of age in the FVB/N background⁵ and >10 months in C57BL/6] (data not shown), no other model has shown that adult-onset endogenously controlled expression of Kras^{G12D} without further genetic modification is sufficient for PDAC development. In the setting of obstructive CP, we show that there is a clear difference in response of acinar cells and duct cells to Kras mutation. Whereas the susceptibility to PDAC was confined to cells of ductal origin distal to duct obstruction, PanIN-like lesions developed and appeared to be maintained in the head of the pancreata of acinar Kras^{G12D} mice. Although these lesions occur even without surgical manipulation, we cannot rule out that the inflammation induced by duct ligation had an effect on the timing or abundance of these lesions.

The PDAC lesions developing in the context of obstructive CP did not appear to proceed through the classic PanIN series. Rather than columnar, mucinous precursor cells, benign lesions had low cuboidal cells ("flat" morphology) even as they exhibited increasing cellular atypia. Carcinoma in situ lesions showed extensive dysplasia, and the cancer itself was moderately to poorly differentiated. In humans, PDAC tumors show variable morphologies, some with well-differentiated ductal structures with columnar mucinous cells, whereas others consist of scattered clusters of moderately or poorly differentiated cells that may or may not be mucinous. These different morphologies may reflect different cells of origin. In a recent report, Lee et al⁹ found that acinar-derived tumors arising from Kras G12D mutation combined with targeted deletion of Trp53 (Ptf1a^{CreERT} LSL-Kras^{G12D} Trp53^{f1/f1} mice) resulted in more frequent mucinous lesions than occurred in Sox9-CreERT LSL-Kras^{G12D} Trp53^{fl/fl} mice. Indeed, it has become appreciated that intraductal papillary mucinous neoplasm, once thought to be a separate and usually benign neoplasm, can be a precursor to PDAC.³⁸ It has recently been suggested that atypical flat lesions, similar to those we see in our mouse model of CP-promoted PDAC, can also be precursors for human PDAC. 39,40 It is plausible that the differing morphologies of PDAC result from different etiologies with different types of precursor lesions.

Materials and Methods

Mice

Ptf1a^{CreERTM}, 16 CK19^{CreERT2}, 17 Sox9-CreERT2, 23 LSL-Kras^{G12D} 15 and R26R^{EYFP} 18 mice have been described previously. Cre-mediated recombination was performed at 8-12 weeks of age, with 3 intraperitoneal injections of 2.0 mg tamoxifen, once daily on alternating days (days 1, 3, and 5). One month later, PDL was performed as described, 16 suturing around the main pancreatic duct in the body of the pancreas where the parenchyma narrows before again widening. Mice were allowed to recover and were followed for the times indicated. Two mice were excluded from the studies (but shown in Table 1) because of loss of all exocrine and endocrine tissue distal to ligation with only a small amount of connective tissue remaining, suggesting that necrosis may have occurred. All mouse procedures were approved by the Vanderbilt Institutional Animal Care and Use Committee.

Histology

Tissues were fixed in 4% paraformaldehyde, washed, then either cryopreserved or dehydrated and paraffin embedded. Sections were cut at a depth of 5 μ m. For immunohistologic analyses, slides were deparaffinized and washed, and antigens were retrieved in 10 mmol/L sodium citrate, pH 6 for all except the GFP antibody, which was retrieved in 100 mmol/L Tris, pH 10. Retrieval was done in a pressure cooker (Cuisinart, Stamford, CT) set on high pressure for 15 minutes but left heating for 1 hour. Tissues were quenched in 3% hydrogen peroxide and then washed and blocked in phosphate-buffered saline + 5% normal goat or donkey serum + 1% bovine serum albumin. Slides were then incubated in the indicated antibody overnight at 4°C, detected with biotin-labeled secondary antibody and avidinbiotin amplification using Vector ABC Elite kits (Vector Laboratories, Burlingame, CA) and 3,3'-diaminobenzidine substrate (Vector Laboratories) according to manufacturer's recommendation, and then counterstained with hematoxylin (Fisher Scientific, Pittsburgh, PA). Double immunofluorescence was performed by using TSA-plus kits (Perkin Elmer LAS, Boston, MA) according to manufacturer's protocol except the tyramide reagent was diluted 1:1000 and

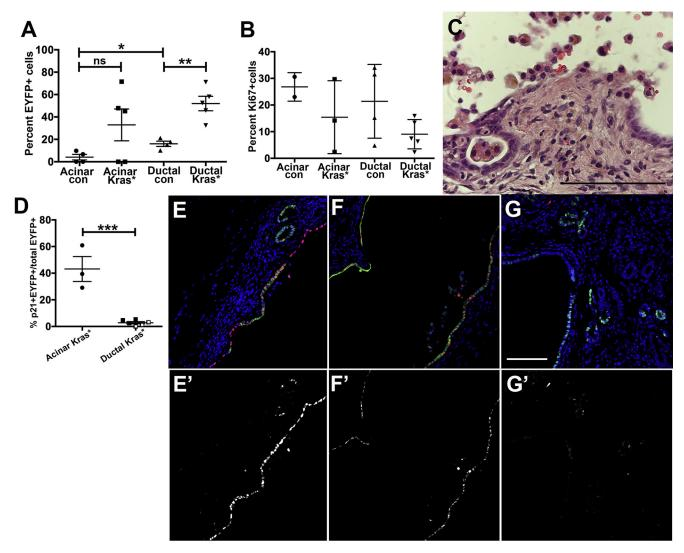

Figure 10. Up to 4 months after PDL, many remaining lesions have recombined cells and varying degrees of proliferation. (A) Two to 4 months after PDL, recombined cells as measured by EYFP were still present in lesions from some acinar control and acinar Kras^{G12D} mice and in all duct-derived control and Kras^{G12D} pancreata. (B) Both acinar-derived and ductderived lesions exhibited varying levels of proliferation. (C) Many dilated lesions of all genotypes exhibited loss of epithelial integrity associated with inflammatory infiltrates distal to ligation. Image shown is Ptf1a^{CreERT} LSL-Kras^{G12D} pancreas 4 months after obstruction. (*D*) Acinar-derived lesions continued to express p21 at a much higher level than did duct-derived lesions. Squares with white centers correspond to Sox9-CreERT2 LSL-Kras^{G12D} mice, and solid black squares correspond to CK19^{CreERT2} LSL-Kras^{G12D} mice. (E-G) Images showing p21 (red) and EYFP (green) in acinar control (E), acinar Kras^{G12D} (F), and duct Kras^{G12D} (G). p21 alone is shown in corresponding images below (E'-G'). *P < .05; **P < .01; ***P < .001.

counterstained with Toto3 (Molecular Probes, Eugene, OR). Antibodies used were rabbit anti-GFP (EYFP) (Novus Biologicals, Centennial, CO), mouse anti- α SMA (clone 1A4; Dako, Carpinteria, CA), rabbit anti-periostin (Abcam, Cambridge, England), rabbit anti-cleaved caspase 3 (Cell Signaling Technology, Boston, MA), rabbit anti-Ki67 (Abcam), rabbit anti-p53 (Novocastra Laboratories, Newcastle upon Tyne, UK), rabbit anti-p21(Abcam), goat antiamylase (Santa Cruz Technology, Santa Cruz, CA), and rabbit anti-Kras G12D (Cell Signaling). SA- β gal activity on cryosections was done as published. 41 Brightfield images were captured on an Axioskop40 microscope using an Axiocam MRC camera (Zeiss, Jena, Germany) except images in Figure 3, which were captured on a BX41 microscope using a U-CAM3 camera (Olympus, Center Valley, PA). Fluorescent images were captured on an LSM 510 META inverted confocal microscope (Zeiss).

Statistical Analyses

Trichrome analysis was performed in the Digital Histology Shared Resource at Vanderbilt University Medical Center. Trichrome images were captured by using a high throughput SCN400 Slide Scanner (Leica Microsystems, Buffalo Grove, IL) and analyzed by the Tissue Image Analysis 2 software (Leica). Graphs were made and analyzed by using Prism (Graphpad, San Diego, CA). Student *t* tests were used to analyze labeled cell numbers between different genotypes. Numbers of mice analyzed are indicated in tables and by data points in graphs.

References

- Elinav E, Nowarski R, Thaiss CA, Hu B, Jin C, Flavell RA. Inflammation-induced cancer: crosstalk between tumours, immune cells and microorganisms. Nat Rev Cancer 2013;13:759–771.
- Pinho AV, Chantrill L, Rooman I. Chronic pancreatitis: a path to pancreatic cancer. Cancer Lett 2014; 345:203–209.
- Luttges J, Reinecke-Luthge A, Mollmann B, Menke MA, Clemens A, Klimpfinger M, Sipos B, Kloppel G. Duct changes and K-ras mutations in the disease-free pancreas: analysis of type, age relation and spatial distribution. Virchows Arch 1999;435:461–468.
- Luttges J, Schlehe B, Menke MA, Vogel I, Henne-Bruns D, Kloppel G. The K-ras mutation pattern in pancreatic ductal adenocarcinoma usually is identical to that in associated normal, hyperplastic, and metaplastic ductal epithelium. Cancer 1999;85:1703–1710.
- Hingorani SR, Petricoin EF, Maitra A, Rajapakse V, King C, Jacobetz MA, Ross S, Conrads TP, Veenstra TD, Hitt BA, Kawaguchi Y, Johann D, Liotta LA, Crawford HC, Putt ME, Jacks T, Wright CV, Hruban RH, Lowy AM, Tuveson DA. Preinvasive and invasive ductal pancreatic cancer and its early detection in the mouse. Cancer Cell 2003;4:437–450.
- Ray KC, Bell KM, Yan J, Gu G, Chung CH, Washington MK, Means AL. Epithelial tissues have varying degrees of susceptibility to Kras(G12D)-initiated tumorigenesis in a mouse model. PLoS One 2011;6: e16786.
- Bailey JM, Hendley AM, Lafaro KJ, Pruski MA, Jones NC, Alsina J, Younes M, Maitra A, McAllister F, lacobuzio-Donahue CA, Leach SD. p53 mutations cooperate with oncogenic Kras to promote adenocarcinoma from pancreatic ductal cells. Oncogene 2016;35:4282–4288.
- 8. Ferreira RMM, Sancho R, Messal HA, Nye E, Spencer-Dene B, Stone RK, Stamp G, Rosewell I, Quaglia A, Behrens A. Duct- and acinar-derived pancreatic ductal adenocarcinomas show distinct tumor progression and marker expression. Cell Reports 2017;21:966–978.
- Lee AYL, Dubois CL, Sarai K, Zarei S, Schaeffer DF, Sander M, Kopp JL. Cell of origin affects tumour development and phenotype in pancreatic ductal adenocarcinoma. Gut 2018;68:487–498.
- Blaine SA, Ray KC, Anunobi R, Gannon MA, Washington MK, Means AL. Adult pancreatic acinar cells give rise to ducts but not endocrine cells in response to growth factor signaling. Development 2010; 137:2289–2296.
- Means AL, Meszoely IM, Suzuki K, Miyamoto Y, Rustgi AK, Coffey RJ Jr, Wright CV, Stoffers DA, Leach SD. Pancreatic epithelial plasticity mediated by acinar cell transdifferentiation and generation of nestin-positive intermediates. Development 2005;132:3767–3776.

- Strobel O, Dor Y, Alsina J, Stirman A, Lauwers G, Trainor A, Castillo CF, Warshaw AL, Thayer SP. In vivo lineage tracing defines the role of acinar-to-ductal transdifferentiation in inflammatory ductal metaplasia. Gastroenterology 2007;133:1999–2009.
- Raimondi S, Lowenfels AB, Morselli-Labate AM, Maisonneuve P, Pezzilli R. Pancreatic cancer in chronic pancreatitis: aetiology, incidence, and early detection. Best Pract Res Clin Gastroenterol 2010;24:349–358.
- Kloppel G, Maillet B. Pathology of chronic pancreatitis. In: Beger HG, Warshaw AL, Buchler MW, Carr-Locke DL, Neoptolemos JP, Russell C, Sarr MG, eds. The Pancreas. London: Blackwell Science, Ltd, 1998:720–723.
- Jackson EL, Willis N, Mercer K, Bronson RT, Crowley D, Montoya R, Jacks T, Tuveson DA. Analysis of lung tumor initiation and progression using conditional expression of oncogenic K-ras. Genes Dev 2001;15:3243–3248.
- Pan FC, Bankaitis ED, Boyer D, Xu X, Van de Casteele M, Magnuson MA, Heimberg H, Wright CV. Spatiotemporal patterns of multipotentiality in Ptf1a-expressing cells during pancreas organogenesis and injury-induced facultative restoration. Development 2013;140:751–764.
- Means A, Xu Y, Zhao A, Ray K, Gu G. A CK19-CreERT knockin mouse line allows for conditional DNA recombination in epithelial cells in multiple endodermal organs. Genesis 2008;46:318–323.
- Srinivas S, Watanabe T, Lin CS, William CM, Tanabe Y, Jessell TM, Costantini F. Cre reporter strains produced by targeted insertion of EYFP and ECFP into the ROSA26 locus. BMC Dev Biol 2001;1:4.
- 19. Liu J, Willet SG, Bankaitis ED, Xu Y, Wright CV, Gu G. Non-parallel recombination limits Cre-LoxP-based reporters as precise indicators of conditional genetic manipulation. Genesis 2013;51:436–442.
- 20. Reinert RB, Kantz J, Misfeldt AA, Poffenberger G, Gannon M, Brissova M, Powers AC. Tamoxifen-induced Cre-loxP recombination is prolonged in pancreatic islets of adult mice. PLoS One 2012;7:e33529.
- Scoggins CR, Meszoely IM, Wada M, Means AL, Yang L, Leach SD. p53-dependent acinar cell apoptosis triggers epithelial proliferation in duct-ligated murine pancreas. Am J Physiol Gastrointest Liver Physiol 2000; 279:G827–G836.
- Rooman I, Real FX. Pancreatic ductal adenocarcinoma and acinar cells: a matter of differentiation and development? Gut 2012;61:449–458.
- 23. Kopp JL, von Figura G, Mayes E, Liu FF, Dubois CL, Morris JPt, Pan FC, Akiyama H, Wright CV, Jensen K, Hebrok M, Sander M. Identification of Sox9-dependent acinar-to-ductal reprogramming as the principal mechanism for initiation of pancreatic ductal adenocarcinoma. Cancer Cell 2012;22:737–750.
- Gao CF, Xie Q, Su YL, Koeman J, Khoo SK, Gustafson M, Knudsen BS, Hay R, Shinomiya N, Vande Woude GF. Proliferation and invasion: plasticity in tumor cells. Proc Natl Acad Sci U S A 2005;102:10528–10533.
- 25. Hecht I, Natan S, Zaritsky A, Levine H, Tsarfaty I, Ben-Jacob E. The motility-proliferation-metabolism interplay during metastatic invasion. Scientific Reports 2015; 5:13538.

- 26. Kopp JL, Dubois CL, Schaffer AE, Hao E, Shih HP, Seymour PA, Ma J, Sander M. Sox9+ ductal cells are multipotent progenitors throughout development but do not produce new endocrine cells in the normal or injured adult pancreas. Development 2011;138:653-665.
- 27. Hruban RH, Takaori K, Klimstra DS, Adsay NV, Albores-Saavedra J, Biankin AV, Biankin SA, Compton C, Fukushima N, Furukawa T, Goggins M, Kato Y, Kloppel G, Longnecker DS, Luttges J, Maitra A, Offerhaus GJ, Shimizu M, Yonezawa S. An illustrated consensus on the classification of pancreatic intraepithelial neoplasia and intraductal papillary mucinous neoplasms. Am J Surg Pathol 2004;28:977-987.
- 28. Shi C, Washington MK, Chaturvedi R, Drosos Y, Revetta FL, Weaver CJ, Buzhardt E, Yull FE, Blackwell TS, Sosa-Pineda B, Whitehead RH, Beauchamp RD, Wilson KT, Means AL. Fibrogenesis in pancreatic cancer is a dynamic process regulated by macrophage-stellate cell interaction. Lab Invest 2014; 94:409-421.
- 29. Erdogan B, Ao M, White LM, Means AL, Brewer BM, Yang L, Washington MK, Shi C, Franco OE, Weaver AM, Hayward SW, Li D, Webb DJ. Cancer-associated fibroblasts promote directional cancer cell migration by aligning fibronectin. J Cell Biol 2017;216:3799–3816.
- 30. Carriere C, Gore AJ, Norris AM, Gunn JR, Young AL, Longnecker DS, Korc M. Deletion of Rb accelerates pancreatic carcinogenesis by oncogenic Kras and impairs senescence in premalignant lesions. Gastroenterology 2011;141:1091-1101.
- 31. Guerra C, Schuhmacher AJ, Canamero M, Grippo PJ, Verdaguer L, Perez-Gallego L, Dubus P, Sandgren EP, Barbacid M. Chronic pancreatitis is essential for induction of pancreatic ductal adenocarcinoma by K-Ras oncogenes in adult mice. Cancer Cell 2007;11:291-302.
- 32. Rhim AD, Mirek ET, Aiello NM, Maitra A, Bailey JM, McAllister F, Reichert M, Beatty GL, Rustgi AK, Vonderheide RH, Leach SD, Stanger BZ. EMT and dissemination precede pancreatic tumor formation. Cell 2012;148:349-361.
- 33. Jakubison BL, Schweickert PG, Moser SE, Yang Y, Gao H, Scully K, Itkin-Ansari P, Liu Y, Konieczny SF. Induced PTF1a expression in pancreatic ductal adenocarcinoma cells activates acinar gene networks, reduces tumorigenic properties, and sensitizes cells to gemcitabine treatment. Molecular Oncology 2018; 12:1104-1124.
- 34. Krah NM, De La OJ, Swift GH, Hoang CQ, Willet SG, Chen Pan F, Cash GM, Bronner MP, Wright CV, MacDonald RJ, Murtaugh LC. The acinar differentiation determinant PTF1A inhibits initiation of pancreatic ductal adenocarcinoma. Elife 2015;4.
- 35. Kloppel G. Pathology of nonendocrine pancreatic tumors. In: Go VLW, ed. The Pancreas: Biology, Pathobiology, and Disease. New York: Raven Press, Ltd, 1993:871-897.

- 36. Morris JPt, Cano DA, Sekine S, Wang SC, Hebrok M. Beta-catenin blocks Kras-dependent reprogramming of acini into pancreatic cancer precursor lesions in mice. J Clin Invest 2010;120:508-520.
- 37. Ji B, Bi Y, Simeone D, Mortensen RM, Logsdon CD. Human pancreatic acinar cells lack functional responses to cholecystokinin and gastrin. Gastroenterology 2001; 121:1380-1390.
- 38. Shi C, Hruban RH. Intraductal papillary mucinous neoplasm. Hum Pathol 2012;43:1-16.
- 39. Aichler M, Seiler C, Tost M, Siveke J, Mazur PK, Da Silva-Buttkus P, Bartsch DK, Langer P, Chiblak S, Durr A, Hofler H, Kloppel G, Muller-Decker K, Brielmeier M, Esposito I. Origin of pancreatic ductal adenocarcinoma from atypical flat lesions: a comparative study in transgenic mice and human tissues. J Pathol 2012;226:723-734.
- 40. Esposito I, Konukiewitz B, Schlitter AM, Kloppel G. Pathology of pancreatic ductal adenocarcinoma: facts, challenges and future developments. World J Gastroenterol 2014;20:13833-13841.
- 41. Debacq-Chainiaux F, Erusalimsky JD, Campisi J, Toussaint O. Protocols to detect senescence-associated beta-galactosidase (SA-betagal) activity, a biomarker of senescent cells in culture and in vivo. Nature Protocols 2009;4:1798-1806.

Received March 14, 2019. Accepted July 5, 2019.

Correspondence

Address correspondence to: Anna L. Means, PhD, Section of Surgical Sciences, D2300 Medical Center North, Vanderbilt University Medical Center, 1161 21st Avenue S, Nashville, Tennessee 37232-2733. e-mail: anna.means@vumc.org; fax: (615) 343-1355.

Acknowledgments

The authors thank Jamie Adcock for excellent surgical assistance, Joseph Roland for imaging assistance, and Susan Majka for helpful critiques of the manuscript.

Current affiliations: FCP: Department of Surgery, Weill Cornell Medical College, New York, New York; JNK: Department of Internal Medicine-Pediatrics, Loma Linda University, Loma Linda, California; JLK: Department of Cellular and Physiological Sciences, University of British Columbia, Vancouver, British Columbia, Canada,

Author contributions

C. Shi and M. K. Washington acquired human tissues and analyzed pathology on all mouse and human tissues. F. C. Pan, J. N. Kim, C. Padmanabhan, C. T. Meyer, and A. L. Means performed experiments. M. Gannon, J. L. Kopp, and M. Sander provided antibody and mouse reagents and unpublished results. R. D. Beauchamp, C. V. Wright, and A. L. Means supervised the research. A.L. Means wrote the manuscript. All authors reviewed the manuscript and provided edits and comments.

Conflicts of interest

The authors disclose no conflicts.

Supported by NIH grants R21CA123061 (A.L.M.), P50CA095103 (A.L.M., C.S., M.K.W., C.V.W.), P30DK058404 (C.S., M.K.W.), R01DK105689 (M.G.), F32CA136124 (J.L.K.), P30CA068485 (R.D.B.); JDRF Advanced Postdoctoral Fellowship (J.L.K.): U01DK072473 (CVW), R01DK078803 (M.S.). R21CA194839 (M.S.); and VA Merit award 1101BX003744-01 (M.G.). Core services used for cell imaging and tissue morphology were supported by Vanderbilt-Ingram Cancer Center P30CA068485 and the Vanderbilt Digestive Diseases Research Center P30DK08404.