# Catastrophic consequences of a caesarean scar pregnancy missed on ultrasound

## Abstract

Ectopic pregnancy that implants within the scar tissue of a previous caesarean scar is a situation that is seldom encountered and is almost invariably incompatible with a successful pregnancy. Caesarean scar ectopic pregnancies are fraught with life threatening complications such as scar rupture, significant haemorrhage, disseminated intravascular coagulation and the need for emergency life saving hysterectomy. The clinical diagnosis can be elusive, particularly in the early stages; therefore clinicians should be familiar with the condition's sonographic hallmarks. Early diagnosis and management is the key to preventing these complications. We describe a case of caesarean scar pregnancy which was initially misdiagnosed as "a spontaneous miscarriage in progress", resulting in uncontrollable bleeding, necessitating an emergency abdominal hysterectomy. We also endeavour to review the literature with regards to the use of ultrasound in its management, treatment and follow up.

Keywords: caesarean, ectopic, hysterectomy, scar, ultrasound.

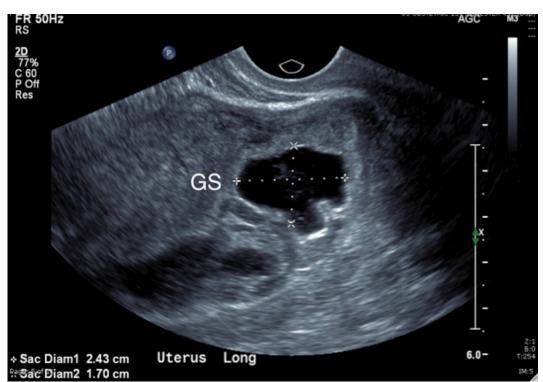

**Figure 1:** Trans-vaginal longitudinal ultrasound scan showing a gestational sac implanted anteriorly in the lower uterus, encroaching on to the cervix. Note is made of decidual reaction around the gestational sac.

## **Case report**

A 31-year-old multiparous female presented to the emergency department with a history of vaginal bleeding, cramping lower abdominal pain and dizziness. This was on a background of an earlier presentation to the emergency department four weeks prior, when a diagnosis of a "spontaneous miscarriage in progress" was made. This was managed expectantly due to patient preference. Transvaginal (TV) ultrasound on initial presentation had revealed a non-viable intrauterine pregnancy in the lower part of the uterus with an estimated gestational age of 7 weeks (Figures 1, 2 and 3). She had five pregnancies in total; three miscarriages and two live children born by lower segment caesarean

Kelly Collins<sup>1</sup> BSc. MBBS

Alka Kothari<sup>2,3</sup> FRANZCOG, MD, DDU

<sup>1</sup>Caboolture Hospital Caboolture Queensland Australia

<sup>2</sup>Redcliffe Hospital Redcliffe Queensland Australia

<sup>3</sup>The University of Queensland St Lucia Queensland Australia

Correspondence to email alka.kothari@uq.edu.au

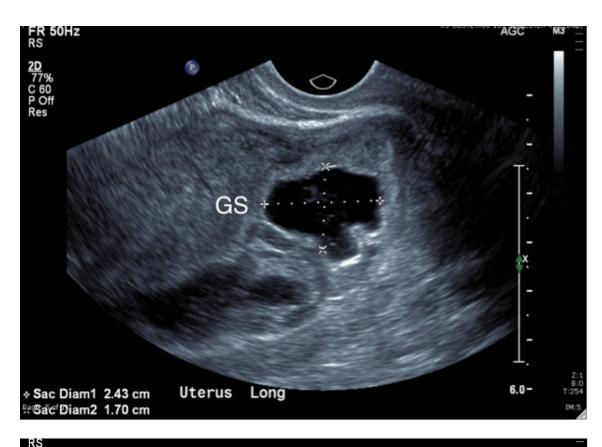

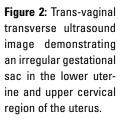

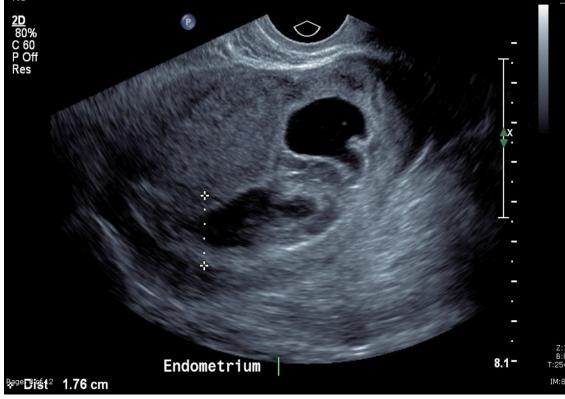

Figure 3: TV Ultrasound image showing the endometrial cavity dilated with bleeding superior to the sac.

section. The most recent caesarean was performed four years prior, which was complicated by a post-operative wound infection.

In the emergency department, it was noted that the bleeding had been significant, resulting in hemodynamic compromise. The speculum examination confirmed the cervix partially dilated with blood clots. Estimated blood loss initially was 1 litre resulting in a drop of the haemoglobin to 109g/L, platelets to  $73x10^{9}/L$ , and an increase in INR to 1.4IU. She underwent an emergency dilatation and curettage with significant ongoing bleeding of a further 2 litres. Post-operatively, she was admitted to the intensive care unit (ICU) where she continued to be

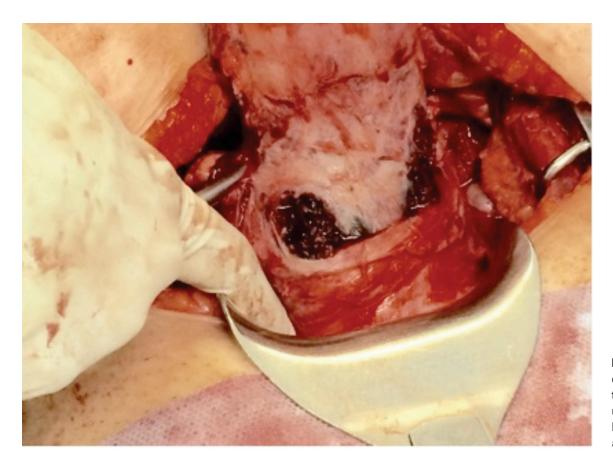

Figure 4: Intraoperative image of the lower segment of uterus, demonstrating blue- black discoloration of the cervix.

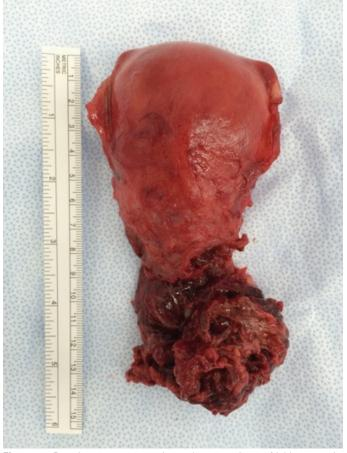

**Figure 5:** Post hysterectomy specimen demonstrating a friable, necrotic appearing lower part of the uterus and cervix.

hypotensive with a blood pressure of 65/30 mm Hg and ongoing bleeding. She was returned to the operating theatre for an urgent total abdominal hysterectomy.

During the hysterectomy, it was noted that the lower part of the uterus and the cervix appeared quite abnormal and fragile with a blue-black discoloration (Figure 4). After completion of the surgical procedure, gross inspection of the uterus revealed a necrotic and friable lower segment of the uterus and the cervix (Figure 5). She was admitted to the ICU again post operatively and required inotropic support to maintain her blood pressure. The total estimated blood loss was 6.5 litres. Recovery was gradual, and she was discharged 6 days post hysterectomy.

While histopathology of the uterine curettings showed blood with no chorionic villi or fetal parts, histopathology of the uterus confirmed the diagnosis of a caesarean scar pregnancy (CSP). There was evidence of a 10 mm gestational sac in the lateral cervix, closely related to the disrupted caesarean scar. Chorionic villi were noted throughout the cervix, almost obliterating it entirely (Figure 6). There was no evidence of invasive gestational trophoblastic disease.

## Discussion

CSP, where the ovum implants in the scar of a previous caesarean delivery, is one of the rare forms of ectopic pregnancy, with an incidence of 1 in 1800–2200 pregnancies, and comprises 6.1% of all ectopic pregnancies.<sup>1-4</sup> In recent years, the rate of diagnosis of CSP has risen and is believed to be, in part, due to improvements in imaging technology.<sup>3</sup> CSP is histologically very similar to placenta accreta, whereby scarring and dehiscence of the uterine wall may allow deep penetration of the trophoblastic

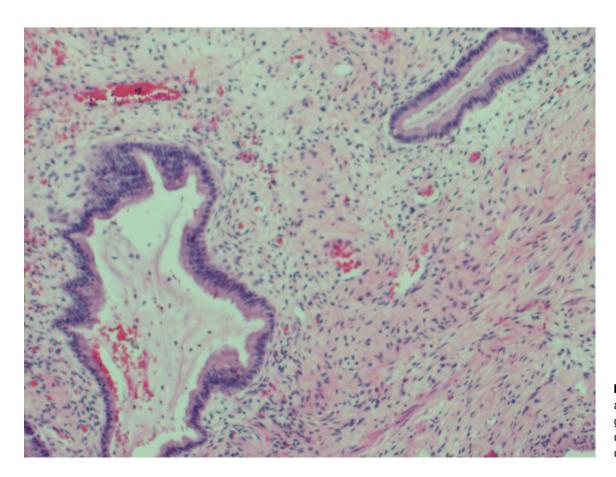

Figure 6: Histological appearance of the gestational sac with chorionic villi in cervical tissue.

tissue during implantation.<sup>5,6</sup> This is analogous to the blastocyst implanting in the fibrous tissue of a caesarean scar.

Risk factors for the condition, other than a history of caesarean sections, have not been established, however multiple caesareans, a past history of scar ectopic pregnancy, trauma, previous myomectomy or curette, poor wound healing, manual removal of the placenta, and assisted reproductive therapy may be implicated.<sup>1,7-9</sup>

Ultrasound is highly useful for diagnosing CSP in the early stages of pregnancy and the diagnosis is usually made at 5–6 weeks gestation on TV examination. Late diagnosis does occasionally occur, with an increase in the incidence of complications such as scar rupture and major haemorrhage.<sup>10,11</sup> Early intervention has been shown to be important in minimising the risk of such complications<sup>12</sup> and facilitation of conservative management.<sup>1,13</sup>

Ultrasonography is often the first step in detecting a CSP. Transabdominal (TA) ultrasound may be used to obtain a panoramic view of the uterus, prior to more close inspection with the TV probe.<sup>14</sup> The CSP usually presents as a heterogeneous mass, containing cystic-solid, or mixed echoes within the caesarean scar or lower uterine segment.<sup>12,15</sup> Ultrasound is highly useful for diagnosing CSP in the early stages of pregnancy, with a sensitivity of 86.4% and a specificity of 92.3%.<sup>16-18</sup>

Adherence to a standard set of diagnostic criteria may help reduce the risk of misdiagnosis and potentially catastrophic consequences of this condition.<sup>19</sup> Based on ultrasound findings, CSPs may be classified into two types: Type 1 characterised by an amniotic sac that protrudes toward the cervico-isthmic space and uterine cavity and Type 2, an implantation that bulges toward the serosa, less than 4 mm from the bladder wall. Clinically, a Type 1 CSP may progress to term, though with a high risk of massive bleeding.  $^{\rm 20}$ 

- In addition, one set of diagnostic criteria for CSP is well described in the literature:
- 1 An empty uterus and cervical canal
- 2 Development of a gestational sac or mixed echogenic mass in the anterior isthmic portion
- 3 The presence of very thin myometrium between the bladder wall and the sac, or discontinuity of the anterior uterine wall on a sagittal view of the uterus.<sup>21</sup>

Other sonographic markers include peri-trophoblastic color Doppler with low impedance, high velocity flow, resistive index of < 0.5 and peak systolic-diastolic ratio of < 3.<sup>14</sup>

The differential diagnosis of CSP includes a spontaneous miscarriage in process, a vascular tumour or a molar pregnancy.<sup>7,22-24</sup> CSP has been reported to be misdiagnosed in 36% of cases as reported by Li, *et al.*<sup>12</sup> which may be predominantly due to CSPs often presenting in a manner very similar to an early miscarriage, with pain and vaginal bleeding with an elevated beta HCG. In addition to this, the ultrasound findings may resemble a gestational sac in the cervico-isthmic space, where one would expect to see a sac in the process of being expelled. Adequate visualisation of a scar pregnancy depends on factors such as the gestational age, equipment quality and the skill and technique of the examiner, maternal factors including BMI, presence of fibroids or ovarian pathology.<sup>25,26</sup>

Failed pregnancies and cervical ectopics may be distinguished from cesarean scar ectopics by features such as location in the cervical canal, thickness of the overlying myometrium, colour flow, and the 'sliding organ sign' where displacement of the sac in the cervico-isthmic space is possible with gentle probe pressure.<sup>3,27</sup> A decidual reaction around the gestational sac is usually present in a scar ectopic, which is suggestive of the pregnancy being implanted in the scar area rather than retained products.<sup>28</sup>

If, rather than retained products (Figures 1, 2, 3), CSP is suspected or equivocal, and the patient is hemodynamically stable, interval ultrasound or magnetic resonance imaging (MRI) may be useful in making the diagnosis.<sup>29-32</sup> One study showed that contrast-enhanced MRI resulted in the accurate diagnosis of CSP in 95.5% of cases, as opposed to 88.6% with regular ultrasound.<sup>33</sup> However, the use of MRI should best be limited to equivocal cases on ultrasound, due to the prolonged acquisition time.<sup>3,10,34</sup>

The early diagnosis of a scar ectopic would permit a greater range of management options that are less invasive, have a lower rate of complications and a higher chance of preserving fertility.<sup>13,35,36</sup> Additionally, ultrasound can serve as a powerful decision making tool, allowing the clinician to form an individual management plan based on gestational age, the precise location of the sac, vascularity and thickness of the myometrium.<sup>37</sup>

#### Treatment

A CSP may frequently culminate in a hysterectomy, with the prevalence ranging from 2-12.5%.<sup>7,16,34,38</sup> Reasons for performing hysterectomy include massive or persistent vaginal bleeding,<sup>39</sup> delay in diagnosis,<sup>25,40</sup> failure of fertility preserving measures<sup>41,42</sup> and occasionally patient preference.43 It has been shown that management with bilateral uterine artery ablation (UAA) results in less haemorrhage and fewer hysterectomies.41,44 However, UAA may not be readily available or be an appropriate option in the event of torrential bleeding. In these instances, hysterectomy may be a life saving measure. Additionally, ultrasound has been found to be a valuable tool in the management of CSP allowing the administration of embryocidal agents directly to the sac under sonographic guidance.45 The use of local treatment is widely documented and has proven to be very safe and effective in appropriately selected patients, while also reducing the need for systemic therapy.46,47 TV and TA methods have both been described in the literature, however a TV approach is preferred, as it allows for better visualisation, the use of a shorter needle, and confers a lower risk of damage to local structures.<sup>37</sup> One case report describes using transrectal sonography for local treatment with an embryocide, which has benefits over a TV route as it allows more room for instruments in the vagina and better visualisation of the uterine cavity.<sup>48</sup> Sonographic signs of a successful embryocide instillation include slowing of embryonic heart movement and the contents of the gestational sac becoming more echogenic and less well defined.23

Surgical termination of pregnancy has also been undertaken under ultrasound guidance, permitting a more directed surgical approach, also with a potentially decreased risk of injury to local structures.<sup>49,50</sup> One study describes a technique where the ultrasound itself is the embryocidal agent- high intensity focussed ultrasound (HIFU), where by the heat energy is directed at the gestation, stopping cardiac activity and resulting in rapidly falling HCG levels.<sup>51</sup> This technique was found to be effective for larger gestations with strong peripheral colour Doppler signals.

Another way in which ultrasound may be beneficial is in the diagnosis of sequelae related to the CSP, such as the development of arteriovenous malformations,<sup>52</sup> persistent gestational sac<sup>53</sup> and gestational trophoblastic disease,54 as well as post operative complications such as hematoma formation.<sup>6</sup> Ultrasound has also been found to be valuable in the follow up of patients treated for CSP, to ensure the success of treatment and subsequent resolution of the gestational sac.55 The literature suggests that time to resolution on ultrasound scan is highly variable, and the sac remnants may be visible on ultrasound long after the beta human chorionic gonadotrophin (hCG) becomes undetectable and can range from 2 to 12 months.<sup>26,56,57</sup> There do not seem to be any universal protocols for follow up of these patients, but most centres perform weekly hCG and weekly to monthly ultrasounds until resolution.<sup>19</sup> Furthermore, several studies have been published looking at the power of ultrasound in assessing caesarean scars in the non-pregnant state. It has been proposed that a CSP may develop from the seeding of a blastocyst within scar defects. Several studies have demonstrated that these defects can be identified in the non-pregnant state, using this method.  $^{\scriptscriptstyle 45}$  TV ultrasound has been found to be up to 100% sensitive and specific for detecting caesarean scars defects with the use of saline sonohysterography.<sup>58-60</sup> The use of ultrasound in the evaluation of pregnant patients with previous caesarean deliveries has been recommended.16

In summary, CSP is a very rare occurrence that deserves further attention due to its increasing incidence and risk of significant complications. It may present, as it did in this case, with vaginal bleeding or abdominal pain, or it may be an incidental finding on a routine antenatal ultrasound. It is a diagnosis that must be considered by clinicians and sonographers alike, due to the serious consequences of a missed diagnosis and delayed treatment.

### Consent

Verbal consent was obtained from the patient for this publication and for the accompanying images.

#### **Competing interests**

The authors declare that they have no competing interests

#### **Authors' contributions**

AK was involved in the surgical management of the case. AK also contributed to the interpretation of the ultrasound scans. AK and KC compiled and approved the final manuscript and ultrasound images.

#### References

- 1 Winder SR, Condous G. Ultrasound Diagnosis of Ectopic Pregnancy. *AJUM* 2011; 14 (2): 29–33.
- 2 Ushakov FB, Aceman PJ, Schenker JG. Cervical pregnancy: past and future. *Obstet Gynecol Surv* 1997; 52 (1): 45–59.
- Ash A, Smith A, Maxwell D. Caesarean scar pregnancy. *BJOG* 2007; 114 (3): 253–63. Epub 23 February, 2007.
- 4 Seow KM, Huang LW, Lin YH, Lin MY, Tsai YL, Hwang JL. Cesarean scar pregnancy: issues in management. *Ultrasound Obstet Gynecol* 2004; 23 (3): 247–53. Epub 18 March, 2004.
- 5 Tantbirojn P, Crum CP, Parast MM. Pathophysiology of placenta creta: the role of decidua and extravillous trophoblast. *Placenta*

2008; 29 (7): 639-45. Epub 03 June, 2008.

- 6 Timor-Tritsch IE, Monteagudo A, Cali G, Palacios-Jaraquemada JM, Maymon R, Arslan AA, *et al.* Cesarean scar pregnancy and early placenta accreta share common histology. *Ultrasound Obstet Gynecol* 2014; 43 (4): 383–95. Epub 2013/12/21.
- 7 Qian Z-D. Li-Li Huang, Identifying risk factors for recurrent cesarean scar pregnancy: a case-control study. *Fertil Steril* 2014; 102 (1): 129–34.
- Bij de Vaate AJ vdVL, Naji O, Witmer M, Veersema S, Brölmann HA, Bourne T, Huirne JA. Prevalence, potential risk factors for development and symptoms related to the presence of uterine niches following Cesarean section: systematic review. *Ultrasound Obstet Gynecol* 2014; 43 (4): 372–82.
- 9 Marcus SC, Goff B. Extrauterine pregnancy resulting from early uterine rupture. *Obstet Gynecol* 1999; 94 (5 Pt 2): 804–05.
- 10 Smith A, Ash A, Maxwell D. Sonographic diagnosis of cesarean scar pregnancy at 16 weeks. *J Clin Ultrasound: JCU*. 2007; 35 (4): 212–15. Epub 17 March, 2007.
- 11 Overcash RT, Khackician ZH. Late-first-trimester cesarean section scar ectopic pregnancy with placenta increta: a case report. *J Clin Ultrasound* 2012; 57 (1-2): 61–64. Epub 14 February, 2012.
- 12 Li Y, Xiang Y, Wan X, Feng F, Ren T. (Clinical study on 39 cases with caesarean scar pregnancy with sonographic mass). *Chinese*. 2014; 49 (1): 10–13. Epub 04 April, 2014.
- Chueh HY, Cheng PJ, Wang CW, Shaw SW, Lee CL, Soong YK. Ectopic twin pregnancy in cesarean scar after in vitro fertilization/ embryo transfer: case report. Fertil Steril. 2008;90(5):2009 e19-21. Epub 2008/02/19.
- 14 Osborn DA, Williams TR, Craig BM. Cesarean scar pregnancy: sonographic and magnetic resonance imaging findings, complications, and treatment. *J Ultrasound Med* 2012; 31 (9): 1449– 56. Epub 28 August, 2012.
- 15 Ko JK, Cheung VY. Caesarean scar pregnancy: A 10 year experience. Aust N Z J Obstet Gynaecol 2014; 55 (1): 64–9.
- 16 Polat I, Alkis I, Sahbaz A, Sahin O, Ekiz A, Gulac B, et al. Diagnosis and management of cesarean scar pregnancy. Clin Exp Obstet Gynecol 2012; 39 (3): 365–68. Epub 20 November, 2012.
- 17 Rotas MA, Haberman S, Levgur M. Cesarean scar ectopic pregnancies: etiology, diagnosis, and management. Obstet Gynecol 2006; 107 (6): 1373–81. Epub 02 June, 2006.
- 18 Wu QY, Xue Q, Huang XZ, Tan J. Clinical analysis of diagnosis and treatment of 13 cases with cesarean scar pregnancy. *Clin Exp Obstet Gynecol* 2014; 41 (2): 128–31.
- Shih JC. Cesarean scar pregnancy: diagnosis with three-dimensional (3D) ultrasound and 3D power Doppler. *Ultrasound Obstet Gynecol* 2004; 23 (3): 306–07. Epub 18 March, 2004.
- 20 Vial Y, Petignat P, Hohlfeld P. Pregnancy in a cesarean scar. Ultrasound Obstet Gynecol 2000; 16 (6): 592–93. Epub 13 February, 2001.
- 21 Godin PA, Bassil S, Donnez J. An ectopic pregnancy developing in a previous caesarian section scar. *Fertil Steril* 1997; 67 (2): 398–400. Epub 01 February, 1997.
- 22 Tan G, Chong YS, Biswas A. Caesarean scar pregnancy: a diagnosis to consider carefully in patients with risk factors. *Ann Acad Med Singapore, Singapore.* 2005; 34 (2): 216–19. Epub 14 April, 2005.
- 23 Kochhar PK, Sarangal M, Gupta U. Conservative management of cesarean scar pregnancy with uterine arteriovenous malformation: a case report. J Reprod Med 2013; 58 (1-2): 81–84. Epub 02 March, 2013.
- 24 Soydinc HE, Evsen MS, Sak ME, Gul T. Cesarean scar pregnancy mimicking malignant tumor: a case report. *J Reprod Med* 2011; 56 (11-12): 518–20. Epub 27 December, 2011.
- 25 Hong SC, Lau MS, Yam PK. Ectopic pregnancy in previous Caesarean section scar. *Singapore Med J* 2011; 52 (6): e115–17. Epub 07 July, 2011.

- 26 Haimov-Kochman R, Sciaky-Tamir Y, Yanai N, Yagel S. Conservative management of two ectopic pregnancies implanted in previous uterine scars. *Ultrasound Obstet Gynecol* 2002; 19 (6): 616–19. Epub 06 June, 2002.
- 27 Jurkovic DH, Woelfer B, Lawrence A, Salim R, Elson CJ. First trimester diagnosis and management of pregnancies implanted in the lower uterine segment cesarean segment scar. *Ultrasound Obstet Gynecol* 2003; 21 (3): 220–27.
- 28 Simons ME, Cooperberg PL, Graham MF. Ultrasound findings in ectopic gestation. *Can Assoc Radiol J* 1986; 37 (1): 9–12. Epub 01 March, 1986.
- 29 Holland MG, Bienstock JL. Recurrent ectopic pregnancy in a cesarean scar. *Obstet Gynecol* 2008; 111 (2 Pt 2): 541–45. Epub 02 February, 2008.
- 30 Yazicioglu HF, Turgut S, Madazli R, Aygun M, Cebi Z, Sonmez S. An unusual case of heterotopic twin pregnancy managed successfully with selective feticide. *Ultrasound Obstet Gynecol* 2004; 23 (6): 626– 27. Epub 02 June, 2004.
- 31 Wu R, Klein MA, Mahboob S, Gupta M, Katz DS. Magnetic resonance imaging as an adjunct to ultrasound in evaluating cesarean scar ectopic pregnancy. *J Clin Imaging Sci.* 2013; 3: 16. Epub 03 July, 2013.
- 32 de Vaate AJ, Brolmann HA, van der Slikke JW, Wouters MG, Schats R, Huirne JA. Therapeutic options of caesarean scar pregnancy: case series and literature review. *J Clin Ultrasound: JCU.* 2010; 38 (2): 75–84. Epub 11 November, 2009.
- Huang Q ZM, Zhai RY. The use of contrast- enhanced magnetic resonance imaging to diagnose cesarean scar pregnancies. Int J Gynaecol Obstet. 2014;127(2):144-6. Epub Jun 30.
- 34 Zhang Y, Gu Y, Wang JM, Li Y. Analysis of cases with cesarean scar pregnancy. J Obstet Gynaecol Res 2013; 39 (1): 195–202. Epub 30 May, 2012.
- 35 Yu XL, Zhang N, Zuo WL. (Cesarean scar pregnancy: an analysis of 100 cases). *Chinese*. 2011; 91 (45): 3186–89. Epub 16 February, 2012.
- 36 Liang F, He J. Methotrexate-based bilateral uterine arterial chemoembolization for treatment of cesarean scar pregnancy. AOGS 2010; 89 (12): 1592–94. Epub 24 August, 2010.
- Zhang Y DH, Cheng JM, Guo YS. Treatment options to terminate persistent caesarean scar pregnancy. Gynaecol Obstet Invest. 2013;75(2):115-9. Epub Dec 29.
- 38 Timor-Tritsch IE, Monteagudo A. Unforeseen consequences of the increasing rate of cesarean deliveries: early placenta accreta and cesarean scar pregnancy. A review. *Am J Obstet Gynecol* 2012; 207 (1): 14–29. Epub 21 April, 2012.
- 39 Chen ZY, Zhang XM, Xu H, Zhang J, Huang XF. (Management of cesarean scar pregnancy by hysteroscopy combined with uterine artery embolism). *Chinese*. 2011; 46 (8): 591–94. Epub 16 December, 2011.
- 40 Hanif S, Hanif H, Sharif S. Acute abdomen at 12 weeks secondary to placenta percreta. JCPSP -Pakistan. *J Coll Physicians Surg Pak* 2011; 21 (9): 572–73. Epub 15 September, 2011.
- 41 Shen L, Tan A, Zhu H, Guo C, Liu D, Huang W. Bilateral uterine artery chemoembolization with methotrexate for cesarean scar pregnancy. *Am J Obstet Gynecol* 2012; 207 (5): 386 e1-6. Epub 31 October 2012.
- 42 Zhang B, Jiang ZB, Huang MS, Guan SH, Zhu KS, Qian JS, *et al.* Uterine artery embolization combined with methotrexate in the treatment of cesarean scar pregnancy: results of a case series and review of the literature. *J Vasc Interv Radiol* 2012; 23 (12): 1582–88. Epub 28 November, 2012.
- 43 Sekiguchi A, Okuda N, Kawabata I, Nakai A, Takeshita T. Ultrasound detection of lacunae-like image of a cesarean scar pregnancy in the first trimester. J Nippon Med Sch 2013; 80 (1): 70–73. Epub 09 March, 2013.

- 44 Wu X, Zhang X, Zhu J, Di W. Caesarean scar pregnancy: comparative efficacy and safety of treatment by uterine artery chemoembolization and systemic methotrexate injection. *EJOG* 2012; 161 (1): 75–79. Epub 14 December, 2011.
- 45 Li N, Zhu F, Fu S, Shi X. Transvaginal ultrasound-guided embryo aspiration plus local administration of low-dose methotrexate for caesarean scar pregnancy. *UMB* 2012; 38 (2): 209–13. Epub 20 December, 2011.
- 46 Smorgick N, Vaknin Z, Pansky M, Halperin R, Herman A, Maymon R. Combined local and systemic methotrexate treatment of viable ectopic pregnancy: outcomes of 31 cases. *J Clin Ultrasound: JCU.* 2008; 36 (9): 545–50. Epub 16 July, 2008.
- 47 Doubilet PM, Benson CB, Frates MC, Ginsburg E. Sonographically guided minimally invasive treatment of unusual ectopic pregnancies. *J Ultrasound Med* 2004; 23 (3): 359–70. Epub 02 April, 2004.
- 48 Bignardi T, Condous G. Transrectal ultrasound-guided surgical evacuation of Cesarean scar ectopic pregnancy. UOG 2010; 35 (4): 481–85. Epub 26 February, 2010.
- 49. Demirel LC, Bodur H, Selam B, Lembet A, Ergin T. Laparoscopic management of heterotopic cesarean scar pregnancy with preservation of intrauterine gestation and delivery at term: case report. Fertil Steril. 2009;91(4):1293 e5-7. Epub 2008/03/21.
- 50 Arslan M, Pata O, Dilek TU, Aktas A, Aban M, Dilek S. Treatment of viable cesarean scar ectopic pregnancy with suction curettage. *Int J Gynaecol Obstet* 2005; 89 (2): 163–66. Epub 26 April, 2005.
- 51 Huang L, Du Y, Zhao C. High-intensity focused ultrasound combined with dilatation and curettage for Cesarean scar pregnancy. UOG 2014; 43 (1): 98–101. Epub 10 July, 2013.
- 52 Kim D, Moon NR, Lee SR, Won YD, Lee HJ, Park TC, *et al.* Acquired uterine arteriovenous malformation in a cesarean scar pregnancy. *TJOG* 2013; 52 (4): 590–92. Epub 15 January, 2014.
- 53 Zhang Y, Duan H, Cheng JM, Guo YS. Treatment options to terminate persistent cesarean scar pregnancy. *Gynecol Obstet Invest* 2013; 75 (2): 115–19. Epub 09 January, 2013.

- 54 Wu CF, Hsu CY, Chen CP. Ectopic molar pregnancy in a cesarean scar. *TJOG* 2006; 45 (4): 343–45. Epub 19 December, 2006.
- 55 Deb S, Clewes J, Hewer C, Raine-Fenning N. The management of Cesarean scar ectopic pregnancy following treatment with methotrexate – a clinical challenge. *UOG* 2007; 30 (6): 889–92. Epub 04 October, 2007.
- 56 Zhang XB, Zhong YC, Chi JC, Shen JL, Qiu XX, Xu JR, *et al.* Caesarean scar pregnancy: treatment with bilateral uterine artery chemoembolization combined with dilation and curettage. *J Int Med Res* 2012; 40 (5): 1919–30. Epub 05 December, 2012.
- 57 Muraji M, Mabuchi S, Hisamoto K, Muranishi M, Kanagawa T, Nishio Y, *et al.* Cesarean scar pregnancies successfully treated with methotrexate. *Acta Obstet Gynecol Scand* 2009; 88 (6): 720–23. Epub 31 March, 2009.
- 58 Armstrong V, Hansen WF, Van Voorhis BJ, Syrop CH. Detection of cesarean scars by transvaginal ultrasound. *Obstet Gynecol* 2003; 101 (1): 61–65. Epub 09 January, 2003.
- 59 Monteagudo A, Carreno C, Timor-Tritsch IE. Saline infusion sonohysterography in nonpregnant women with previous cesarean delivery: the "niche" in the scar. J Ultrasound Med 2001; 20 (10): 1105–15. Epub 06 October, 2001.
- 60 Roberge SB, Chaillet N, Moore L, Jastrow N, Demers S, Bujold E. Systematic review of cesarean scar assessment in the nonpregnant state: imaging techniques and uterine scar defect. *Am J Perinatol* 2012; 29 (6): 465–71.