

 $\bigcirc (i) = \$$

Early-Onset Fulminant Sepsis in a Preterm Neonate due to *Streptococcus gallolyticus*: A Case Report and Literature Review

Chandler Williams, DNP¹ Rishika P. Sakaria, MBBS¹⁰

Massroor Pourcyrous, MD¹

¹ Division of Neonatal-Perinatal Medicine, Department of Pediatrics, The University of Tennessee Health Science Center, Memphis, Tennessee Address for correspondence Rishika Sakaria, MBBS, FAAP, Division of Neonatal-Perinatal Medicine, The University of Tennessee Health Science Center, 853 Jefferson Avenue, Suite 201, Memphis, TN 38103 (e-mail: rsakaria@uthsc.edu; rishika.sakaria@gmail.com).

AJP Rep 2022;12:e117-e122.

Abstract

Keywords

- neonatal sepsis
- Streptococcus bovis
- Streptococcus gallolyticus
- Streptococcus pasteurianus
- neonatal meningitis
- chorioamnionitis
- ► preterm

Streptococcus gallolyticus is an uncommon cause of neonatal infections. We describe the first case of fulminant lethal neonatal sepsis due to *S. gallolyticus* reported in literature. Our patient was an extremely low birth weight premature infant born to a mother with prolonged rupture of amniotic membranes and chorioamnionitis. We also review the cases of neonatal *S. gallolyticus* infections reported in literature. Fifty-eight percent neonatal *S. gallolyticus* infections presented in the first week of life. Importantly, *S. gallolyticus* meningitis is more commonly reported with early-onset infections compared with group B streptococcal meningitis, which is more common with late-onset infections. *Streptococcus gallolyticus* should be included in differential for neonatal sepsis, particularly in the presence of meningitis in the first week of life. Most cases are sensitive to penicillin; however, cases of reduced sensitivity to penicillin have also been reported.

Streptococcus gallolyticus is a group of bacteria that belong to the nonenterococcal group D streptococci previously known as *S. bovis/S. equinus* complex (SBSEC).¹ *Streptococcus gallolyticus* has been reported as a cause of adult gastrointestinal tract infections and infective endocarditis for decades but is an uncommon cause of neonatal infections.^{1,2} However, over the past decade, there have been increasing reports of neonatal sepsis, meningitis, and intrauterine infections due to *S. gallolyticus*. Here, we report an unusual case of a preterm, extremely low birth weight (ELBW) male neonate who developed fulminant early-onset sepsis due to *S. gallolyticus*. To the best of our knowledge, no prior cases of fulminant lethal sepsis due to *S. gallolyticus* have been reported to date. We also review the cases of neonatal *S. gallolyticus* infections reported in literature.

received December 20, 2021 accepted after revision January 28, 2022 DOI https://doi.org/ 10.1055/a-1762-0096. ISSN 2157-6998.

Case Presentation

A male infant was born at 26 weeks of gestation to a 25-yearold G5 now P5 mother with good prenatal care. Pregnancy was complicated by chronic hypertension and premature prolonged rupture of membranes 12 days before delivery for which the mother received 7 days of latency antibiotics (48 hours of intravenous ampicillin followed by 5 days of oral amoxicillin and a single dose of azithromycin) that was completed 5 days prior to delivery. She developed chorioamnionitis prior to delivery for which she received one dose of ampicillin.

Mother had a history of trichomonas infection during pregnancy which was treated. Her other prenatal infectious laboratories including group B streptococcal (GBS) culture

^{© 2022.} The Author(s).

This is an open access article published by Thieme under the terms of the Creative Commons Attribution-NonDerivative-NonCommercial-License, permitting copying and reproduction so long as the original work is given appropriate credit. Contents may not be used for commercial purposes, or adapted, remixed, transformed or built upon. (https://creativecommons.org/licenses/bv-ncnd/4.0/)

Thieme Medical Publishers, Inc., 333 Seventh Avenue, 18th Floor, New York, NY 10001, USA

were negative. The infant was born via spontaneous vaginal delivery with a birth weight of 950 g. In the delivery room, the infant required positive pressure ventilation and intubation. APGAR scores were 6, 3, and 4 at 1, 5, and 10 minutes, respectively. The infant was then admitted to the neonatal intensive care unit (NICU).

The infant's arterial cord blood gas pH was 6.96 with a pCO_2 of 76 mm Hg and a base excess of -15.9 mmol/L. His venous cord blood gas pH was 7.17 with a pCO_2 of 42 mm Hg and a base excess of -12.7 mmol/L.

The infant had mixed metabolic and respiratory acidosis on admission (pH 6.9) and required high ventilator support. The respiratory acidosis improved with ventilator adjustments and surfactant administration; however, he had persistent metabolic acidosis. He also had leukopenia (white blood cell count 1.5×10^3 /mm³), thrombocytopenia (platelet count was 89×10^3 /mm³), and an elevated C-reactive protein level of 21.1 mg/L. Blood culture was sent on admission and the infant was prescribed ampicillin and gentamicin.

Around 4.5 hours of life, the infant became hypotensive and rapidly deteriorated despite fluid resuscitation and receiving pressors (dopamine and dobutamine). A repeat blood culture and tracheal aspirate were obtained, but the infant died at 5.5 hours of life after he remained unresponsive to resuscitative efforts.

Parents declined an autopsy. Both blood cultures resulted positive for gram-positive cocci within 12 hours of incuba-

tion, which were further identified as *S. gallolyticus* using MALDI-TOF (matrix-assisted laser desorption/ionization time-of-flight) biotyper. Unfortunately, genotyping was not possible in our laboratory, and hence, we were unable to further classify this pathogen. The tracheal aspirate culture was negative. Placental pathology confirmed acute chorioamnionitis of the fetal membranes.

Discussion

This is the first case of S. gallolyticus in an ELBW infant leading to fulminant sepsis. Streptococcus gallolyticus has been often used interchangeably with S. bovis in literature.² Over the years, SBSEC has undergone numerous taxonomical changes. Based on their ability to ferment mannitol, S. bovis has been classified in the older literature into two biotypes, mannitol-fermenting biotype I and mannitol nonfermenting biotype II. Biotype II has been divided further into subtypes 1 and 2 based on starch and bile-esculin hydrolysis and trehalose acidification.^{1,3–5} The most recent taxonomic classification uses genetic methodology to classify SBSEC into four species S. gallolyticus (further divided into subsp. gallolyticus, pasteurianus, and macedonicus), S. alactolyticus, S. infantarius (divided into subsp. infantarius and coli), and S. equinus.^{1,3–5} \rightarrow Fig. 1 shows a simplified taxonomical classification of S. bovis.

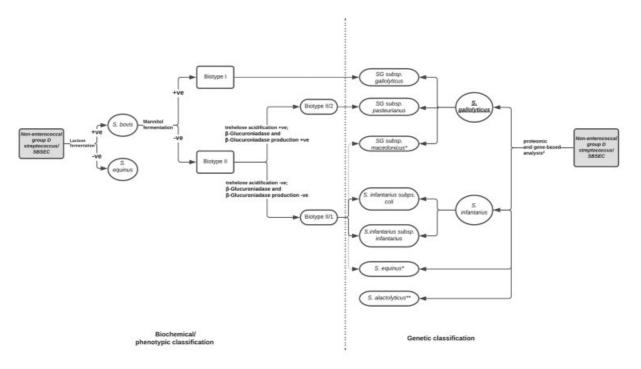

Fig. 1 Taxonomical classification of *S. bovis*: This figure shows the correlation between the previously used biochemical/phenotypic classification and the new genetic classification of nonenterococcal group D *Streptococcus*. Reconstructed based on the description by Dekker and Lau, ¹ Schlegel et al, ⁴ and Jans et al.⁵ [#]Methods used for analysis include MALDI-TOF (proteomic-based), 16s rRNA, sodA, and groEL sequencing (single-gene-based) and/or whole genome sequencing.^{1,5} **Streptococcus equinus* and *S. macedonicus* likely belong to biotype II/1 based on phenotypic data.⁵ **Phenotypic data for *S. alactolyticus* is variable, and hence, biotypic classification is not possible.⁵ BE, bile-esculin; MALDI-TOF, matrix-assisted laser desorption/ionization time-of-flight; SBSEC, *Streptococcus bovis/Streptococcus equinus* complex; SG, *Streptococcus gallolyticus*; subsp., subspecies.

Streptococcus gallolyticus is prevalent in the bowel flora in humans. In adults, *S. gallolyticus* subsp. *gallolyticus* is commonly associated with infective endocarditis, bacteremia, gastrointestinal infections including hepatobiliary infections, and colon cancer.^{1–3} *Streptococcus pasteurianus* has been commonly associated with meningitis.¹ Although uncommon, *S. gallolyticus* subsp. *gallolyticus* and *S. pasteurianus* have emerged as important causes of neonatal sepsis in recent years. *Streptococcus gallolyticus* subsp. *macedonicus* has not been associated with infections in humans.

Streptococcus infantarius has been associated with noncolonic cancers and is an uncommon cause of adult sepsis.¹ Only two cases of neonatal infections with *S. infantarius* subsp. *coli* (also known as *S. lutetiensis*) have been reported in literature.⁶

To review the cases of neonatal invasive S. gallolyticus infections reported in the English literature, we performed a MEDLINE search and found 66 cases of neonates (\leq 28 days old) reported to be infected by S. bovis. Twenty-nine cases were classified only as S. bovis and four cases as S. bovis biotype II. Infections with S. pasteurianus (S. bovis biotype II/2) has been much more commonly reported compared with that with S. infantarius (S. bovis biotype II/1) in both neonates and adults, thus making it likely that the cases without further identification beyond S. bovis/S. bovis biotype II belong to the S. gallolyticus species. However, due to lack of certainty, these cases (n = 33) were not included in this review. Of the remaining 33 cases, two cases were reported as S. lutetiensis infection and one case as S. alactolyticus infection and hence were also not included. We analyzed the remaining 30 cases of neonatal S. gallolyticus infections reported in literature before November 30, 2021, and the present case (n=31) (**-Table 1**).^{2,7-21} Of the 30 cases reported in literature, only 10 cases were reported from the United States.^{10,13,14,21}

Fifty-eight percent of the patients presented during the first week of life. There was a slightly higher incidence of early-onset (≤ 6 days) (n = 17; 55%) and late-onset infections (> 6 days) (n = 14; 45%) due *S. gallolyticus*. Gestational age was unknown for one infant and 12 of 30 (40%) infants were premature (gestational age 26–36 weeks). Presenting symptoms included respiratory distress, apnea, metabolic acidosis, fever, lethargy, abdominal distension, loose stools, congestion, poor feeding, and seizures. In five cases, further identification beyond S. *gallolyticus* was not performed. When classification was available, *S. pasteurianus* was more common than *S. gallolyticus* subsp. *gallolyticus* (25 vs. 1).

Meningitis was reported in 19 patients (18 due to *S. pasteurianus* and 1 due to *S. gallolyticus* subsp. *gallolyticus*). Hede et al¹³ hypothesized that *S. gallolyticus* infection in neonates follows the pattern of early- and late-onset GBS diseases. However, unlike GBS infection, *S. gallolyticus* infection was associated with a higher rate of meningitis (63%), and early-onset *S. gallolyticus* infection was more likely to be associated with meningitis compared with late-onset infection (76 vs. 43%).²² Meningitis was more commonly reported in term neonates (16 of 18; 89%) compared with preterm neonates (2 of 12; 17%).

In one patient, bacteremia was associated with infective endocarditis, and in another patient with liver abscess.^{2,18} Park et al¹⁵ reported a case of urinary tract infection due to *S. pasteurianus* in the absence of pyuria.

Most patients were treated with a penicillin and/or a third-generation cephalosporin and the duration of antimicrobial therapy ranged from 7 days to 8 weeks (median: 14 days; average: 15 days). Although all patients had a severe clinical course, most patients had a favorable outcome. All patients, except this case, survived the acute infection. One patient had to be rehospitalized 2 weeks postdischarge due to partially treated meningitis but had no long-term neuro-logical sequalae.¹⁵ Only one patient with meningitis was reported to have long-term neurological deficits.¹³

This is the first reported case of fulminant lethal sepsis due to *S. gallolyticus*. Our patient was an ELBW preterm infant with history of prolonged rupture of amniotic membranes (12 days) and acute chorioamnionitis which may have resulted in the particularly severe course in this case.

The exact route of S. gallolyticus infection in neonates remains uncertain. It is presumed that like GBS, S. gallolyticus infection occurs either vertically via transvaginal transmission or postnatal horizontal transmission.¹³ Fikar and Levy²³ reported positive rectal and vaginal cultures from the patient's mother 2 weeks following the onset of symptoms in a neonate with S. bovis meningitis. In another report, mother of the infant with S. pasteurianus meningitis grew Escherichia coli and Group D Streptococcus in the urine culture collected on fourth postpartum day.¹² A case of intrapartum infection and postpartum bacteremia without neonatal infection has also been reported.²⁴ Floret et al⁹ and Saegeman et al¹⁶ reported clusters of neonatal infections due to S. pasteurianus in their respective NICUs, likely due to horizontal transmission from health care workers. In one case series, one of the four patients had history of maternal contact with chicken who died 1 week prior to patient's birth; however, postmortem testing of chickens was not performed.10

Similar to GBS, *S. gallolyticus* is often sensitive to penicillin; however, cases with reduced susceptibility to penicillin have been reported including two cases of neonatal meningitis due to *S. pasteurianus*.^{3,8,10} This organism is also susceptible to aminoglycosides, cephalosporin, and vancomycin, and high rates of resistance to quinolones, macrolides, and tetracyclines have been reported.³

Conclusion

Streptococcus gallolyticus must be considered an important differential for neonatal sepsis particularly, in the presence of meningitis in the first week of life when maternal GBS is negative. Appropriate identification and classification of the organism are important to further understand the epidemiology of neonatal infections due to *S. gallolyticus*. Culture sensitivity should be performed to determine appropriate antibiotic for treatment due to the increasing rates of reduced susceptibility to penicillin. Although no mortality was reported in previous cases of neonatal *S. gallolyticus* infections, this case shows that *S. gallolyticus* in ELBW infants may be lethal.

Reference	Number of pts reported	Birthweight (kg)	GA (wk)	Delivery type	Age of presentation	Organism	Clinical symptoms	Sites organism isolated from	Diagnosis	Final antibiotic therapy course	Final disposition
Gavin et al (2003) 21	1	3.925	Term	Vaginal	3 d	SG subsp. pasteurianus	Fever, seizures	Blood + CSF	Bacteremia, meningitis	Penicillin $G \times 14 \text{ d}$	Survived
Onoyama et al (2009) ⁷	1	3.19	Term	Vaginal	4 d	SG subsp. pasteurianus	Fever, decreased activity	Blood + CSF	Bacteremia, meningitis	Cefotaxime $ imes$ 14 d	Survived
Khan (2009) ⁸	1	Not reported	Not reported	Not reported	з d	SG subsp. pasteurianus	Apnea, lethargy	Blood + CSF	Bacteremia, meningitis	Penicillin and gentamicin $ imes$ 14 d	Survived
Floret et al (2010) ⁹	Sa	Not reported	Preterm	Not reported	13–56 d	SG subsp. pasteurianus	Gastrointestinal symptoms in all pts including abdominal distension and diarrhea	Blood	Bacteremia	Cefotaxime × 10 d	Survived
Klatte et al. (2012) 10	4	Not reported	Term	Vaginal	2-13 d	SG subsp. pasteurianus	Pt 1: congestion, respiratory distress, increased sleepiness Pt 2: fever, seizures Pt 3: lethargy, seizures Pt 4: fever, congestion, lethargy	CSF in all pts Blood in pts 2–4	Meningitis: all pts Bacteremia: pts 2– 4	Pts 1 and4: Cefotaxime × 14–16 d Pts 2 and 3: ampicillin 14–16 d	Survived
Nagamatsu et al (2012) ¹¹	1	3.092	40	Vaginal	8 d	SG subsp. pasteurianus	Seizures, fever, inconsolability, decreased oral intake	CSF	Meningitis	Ampicillin, panipenem/ betamipron × 20 d	Survived
Thatrimontrichai et al (2012) ¹²	1	3.188	39	Vaginal	3 d	SG subsp. pasteurianus	Fever, lethargy, poor oral intake, bulging fontanelle	CSF	Meningitis	Cefotaxime $ imes$ 14 d	Survived
Hede et al (2015) 13	2 (twins)	Pt 1: 2:12 Pt 2: 1:47	32	C-section	3 wk	SG subsp. pasteurianus	Pt 1: lethargy, irritability, respiratory distress, poor feeding, loose stools, seizures Pt 2: respiratory distress	Pt 1: blood + CSF Pt 2: blood	Meningitis in both pts Sepsis in pt 1 Bacteremia in pt 2	Ampicillin × 10–20 d	Both pts survived, but pt 1 was reported to have long-term neurologic deficits
Kennedy et al (2015) ¹⁴	1	3.05	37	Vaginal	4 d	SG subsp. gallolyticus	Fever, lethargy, irritability.	Blood + CSF	Bacteremia and meningitis	Ampicillin \times 14 d	Survived
Park et al (2015) ¹⁵	1	3.6	38	Vaginal	28 d	SG subsp. pasteurianus	Fever, lethargy	CSF + blood + urine	Meningitis, UTI, bacteremia	Ampicillin + cefotaxime × 21 d	Survived, but rehospitalized 2 wk later due to fever and seizures, requiring 31 additional d of ampicillin
Saegeman et al (2016) ¹⁶	1	Not reported	30	Not reported	7 d	SG subsp. pasteurianus	Sepsis	Blood	Sepsis	Penicillin, duration unknown	Survived
Yamamura et al (2018) ¹⁷	1	3.68	Term	Vaginal	27 d	SG subsp. pasteurianus	Fever, lethargy, irritability, cold extremities	Blood + CSF	Sepsis, meningitis	Ampicillin × 22 d	Survived
Nguyen et al (2019) ¹⁸	2	3.25-4.19	39-40	Vaginal	< 24 h	SG subsp. Pasteurianus	Pt 1: respiratory distress Pt 2: respiratory distress, sepsis	Blood	Pt 1: sepsis, infective endocarditis, meningitis Pt 2: sepsis	Pt 1: cefepime × 28 d, gentamicin × 14 d Pt 2: cefepime and clindamycin × 14 d	Survived

American Journal of Perinatology Reports Vol. 12 No. 1/2022 © 2022. The Author(s).

Table 1 Summary of the neonatal cases of Streptococcus gallolyticus reported in literature

	Number of pts reported	Birthweight (kg)	GA (wk)	Delivery type	Age of presentation	Organism	Clinical symptoms	Sites organism isolated from	Diagnosis	Final antibiotic therapy course	Final disposition
Chen et al (2021) ¹⁹	3 (pt 2 and 3 were twins)	1.86–2.58	Pt 1: 35 Pts 2 and 3: 37	Pt 1: Gsection Pts 2 and 3: not reported	2–5 d	SG subsp. Pasteurianus	Pt 1: apnea, desaturation Pts 2 and 3: fever, tachypnea, desaturation	Pt 1: blood Pt 2: blood + CSF Pt 3: blood	Sepsis, meningitis	Ampicillin + cefotaxime × 14 d	Survived
Geetha et al (2021) ²	-	3.77	36	Vaginal	< 24 h	SG subsp. pasteurianus	Respiratory distress, sepsis	Blood	Liver abscess, sepsis	Cefotaxime × 5 wk, coamoxiclav for 3 wk	Survived
Sim et al (2021) ²⁰	4	1.81–3.37	Pts 1–3: term; Pt 4: 34	Pts 1–3: vaginal Pt 4: Gsection	1-23 d	SG	Pts 1 and 2: respiratory distress Pts 2-4: fever Pts 3 and 4: lethargy/poor feeding	Pts 1–4: blood Pts 1 and 2: CSF	Sepsis: all pts Meningitis: pts 1 and 2	Ampicillin, clindamycin, or vancomycin × 7–14 d	Survived
	1	0.95	26	Vaginal	< 24 h	SG	Respiratory distress, sepsis	Blood	Sepsis	n/a	Died at 5 h
ons: CSF	, cerebrospina	al fluid; GA, ge	estational age; (GBS, group B Stre	eptococcus; pt	., patient; S., S	Abbreviations: CSF, cerebrospinal fluid; GA, gestational age; GBS, group B Streptococcus; pt, patient; S., Streptococcus; SG, Streptococcus gallolyticus; subspecies; UTI, urinary tract infection.	ptococcus gallolytic	us; subsp., subspe	cies; UTI, urinary tract	: infection.

Exact number of neonates (\leq 28 days) unknown.

Conflict of Interest None declared.

References

- 1 Dekker JP, Lau AF. An update on the *Streptococcus bovis* group: classification, identification, and disease associations. J Clin Microbiol 2016;54(07):1694–1699
- ² Geetha O, Cherie C, Natalie TWH, Merchant K, Chien CM, Chandran S. *Streptococcus gallolyticus* subspecies *pasteurianus* causing early onset neonatal sepsis complicated by solitary liver abscess in a preterm infant. Access Microbiol 2021;3(03):000200
- ³ Pompilio A, Di Bonaventura G, Gherardi G. An overview on *Streptococcus bovis/Streptococcus equinus* complex isolates: identification to the species/subspecies level and antibiotic resistance. Int J Mol Sci 2019;20(03):480
- 4 Schlegel L, Grimont F, Ageron E, Grimont PAD, Bouvet A. Reappraisal of the taxonomy of the *Streptococcus bovis/Streptococcus equinus* complex and related species: description of *Streptococcus gallolyticus* subsp. *gallolyticus* subsp. nov., *S. gallolyticus* subsp. *macedonicus* subsp. nov. and *S. gallolyticus* subsp. *pasteurianus* subsp. nov. Int J Syst Evol Microbiol 2003;53(Pt 3):631–645
- 5 Jans C, Meile L, Lacroix C, Stevens MJ. Genomics, evolution, and molecular epidemiology of the *Streptococcus bovis/Streptococcus* equinus complex (SBSEC). Infect Genet Evol 2015;33:419–436
- 6 Yu AT, Shapiro K, Beneri CA, Wilks-Gallo LS. *Streptococcus lutetiensis* neonatal meningitis with empyema. Access Microbiol 2021;3(09):000264
- 7 Onoyama S, Ogata R, Wada A, Saito M, Okada K, Harada T. Neonatal bacterial meningitis caused by *Streptococcus gallolyticus* subsp. *pasteurianus*. J Med Microbiol 2009;58(Pt 9):1252–1254
- 8 Khan A. Relative penicillin resistance in *Streptococcus bovis*. A case of neonatal meningitis. J Paediatr Child Health 2009;45(7-8):474-475
- 9 Floret N, Bailly P, Thouverez M, et al. A cluster of bloodstream infections caused by *Streptococcus gallolyticus* subspecies *pasteurianus* that involved 5 preterm neonates in a university hospital during a 2-month period. Infect Control Hosp Epidemiol 2010;31(02):194–196
- 10 Klatte JM, Clarridge JE III, Bratcher D, Selvarangan R. A longitudinal case series description of meningitis due to *Streptococcus gallolyticus* subsp. *pasteurianus* in infants. J Clin Microbiol 2012; 50(01):57–60
- 11 Nagamatsu M, Takagi T, Ohyanagi T, et al. Neonatal meningitis caused by *Streptococcus gallolyticus* subsp. *pasteurianus*. J Infect Chemother 2012;18(02):265–268
- 12 Thatrimontrichai A, Chanvitan P, Janjindamai W, Dissaneevate S, Maneenil G. Early onset neonatal bacterial meningitis caused by *Streptococcus gallolyticus* subsp. *pasteurianus*. Southeast Asian J Trop Med Public Health 2012;43(01):145–151
- 13 Hede SV, Olarte L, Chandramohan L, Kaplan SL, Hulten KG. Streptococcus gallolyticus subsp. pasteurianus infection in twin infants. J Clin Microbiol 2015;53(04):1419–1422
- 14 Kennedy GJ, Kavanagh KL, Kashimawo LA, Cripe PJ, Steele RW. An unlikely cause of neonatal sepsis. Clin Pediatr (Phila) 2015;54 (10):1017–1020
- 15 Park JW, Eun SH, Kim EC, Seong MW, Kim YK. Neonatal invasive Streptococcus gallolyticus subsp. pasteurianus infection with delayed central nervous system complications. Korean J Pediatr 2015;58(01):33–36
- 16 Saegeman V, Cossey V, Loens K, Schuermans A, Glaser P. Streptococcus Gallolyticus subsp. pasteurianus infection in a neonatal intensive care unit. Pediatr Infect Dis J 2016;35(11):1272–1275
- 17 Yamamura Y, Mihara Y, Nakatani K, Nishiguchi T, Ikebe T. Unexpected ventriculitis complication of neonatal meningitis caused by *Streptococcus gallolyticus* subsp. *pasteurianus*: a case report. Jpn J Infect Dis 2018;71(01):68–71

- 18 Nguyen MT, Idriss S, Guzman E, De Oliveira ER. Neonatal meningitis, endocarditis, and pneumonitis due to *Streptococcus gallolyticus* subsp. *pasteurianus*: a case report. BMC Pediatr 2019;19 (01):265
- 19 Chen WC, Lee PI, Lin HC, et al. Clustering of *Streptococcus gallolyticus* subspecies *pasteurianus* bacteremia and meningitis in neonates. J Microbiol Immunol Infect 2021; 54(06):1078–1085
- 20 Sim JY, Wang LW, Chow JC, et al. Streptococcus gallolyticus a potentially neglected pathogen causing neonatal sepsis not covered by routine group B Streptococcus screening. J Microbiol Immunol Infect 2021;54(06):1190–1192
- 21 Gavin PJ, Thomson RB Jr, Horng SJ, Yogev R. Neonatal sepsis caused by *Streptococcus bovis* variant (biotype II/2): report

of a case and review. J Clin Microbiol 2003;41(07): 3433-3435

- 22 Puopolo KM, Lynfield R, Cummings JJCOMMITTEE ON FETUS AND NEWBORN; COMMITTEE ON INFECTIOUS DISEASES. Management of Infants at Risk for Group B Streptococcal Disease. [published correction appears in *Pediatrics* 2019 Oct;144(4): e20192350]Pediatrics 2019;144(02):e20191881
- 23 Fikar CR, Levy J. *Streptococcus bovis* meningitis in a neonate. Am J Dis Child 1979;133(11):1149–1150
- 24 Binghuai L, Wenjun S, Xinxin L. Intrauterine infection and post-partum bacteraemia due to *Streptococcus gallolyticus* subsp. *pasteurianus*. J Med Microbiol 2013;62(Pt 10):1617–1619