

Educational & Teaching Material Case Report

(Check for updates

OPEN ACCESS

Received: May 15, 2019 Accepted: Jul 30, 2019

*Correspondence to

Mara Fernandes

Serviço de Imunoalergologia, Hospital de Santa Maria, Centro Hospitalar Universitário Lisboa Norte, Av. Prof. Egas Moniz s/n, 1649-035 Lisboa, Portugal. Tel: +351-21-780-5000 Fax: +351-21-780-5610 E-mail: maravfernandes@gmail.com

Copyright © 2019. Asia Pacific Association of Allergy, Asthma and Clinical Immunology. This is an Open Access article distributed under the terms of the Creative Commons Attribution Non-Commercial License (https:// creativecommons.org/licenses/by-nc/4.0/) which permits unrestricted non-commercial use, distribution, and reproduction in any medium, provided the original work is properly cited.

Conflict of Interest

The authors have no financial conflicts of interest.

Author Contributions

Conceptualization: Mara Fernandes, Tatiana Lourenço, Anabela Lopes, Amélia Spínola Santos, Maria Conceição Pereira Santos. Data curation: Mara Fernandes, Tatiana Lourenço. Investigation: Mara Fernandes, Tatiana Lourenço, Anabela Lopes, Amélia Spínola Santos, Maria Conceição Pereira Santos. Supervision: Maria Conceição Pereira Santos, Manuel Pereira Barbosa. Validation: Mara Fernandes, Amélia Spínola Santos. Writing

Chlorhexidine: a hidden life-threatening allergen

Mara Fernandes^{1,2,*}, Tatiana Lourenço¹, Anabela Lopes¹, Amélia Spínola Santos¹, Maria Conceição Pereira Santos^{3,4}, and Manuel Pereira Barbosa^{1,4}

¹Serviço de Imunoalergologia, Hospital de Santa Maria, Centro Hospitalar Universitário Lisboa Norte EPE, Portugal

²Unidade de Imunoalergologia, Hospital Dr. Nélio Mendonça, SESARAM EPE, Funchal, Portugal ³Laboratório de Imunologia Clínica, Instituto de Medicina Molecular, Faculdade de Medicina da Universidade de Lisboa, Portugal

⁴Clínica Universitária de Imunoalergologia, Faculdade de Medicina da Universidade de Lisboa, Portugal

ABSTRACT

Chlorhexidine is a commonly used antiseptic and disinfectant in the health-care setting. Anaphylaxis to chlorhexidine is a rare but potentially life-threatening complication. Epidemiologic data suggest that the cases of chlorhexidine allergy appears to be increasing. In this article we report a life-threatening anaphylactic shock with cardiorespiratory arrest, during urethral catheterization due to chlorhexidine. The authors also performed a literature review of PubMed library of anaphylactic cases reports due to this antiseptic between 2014 and 2018, demonstrating the increase in the number of cases occurring worldwide and the importance of detailed anamnesis and appropriate diagnostic workup of allergic reactions to disinfectants.

Keywords: Allergy; Anaphylaxis; Chlorhexidine

INTRODUCTION

Chlorhexidine is an antiseptic and disinfectant used against a broad of bacteria, viruses and fungi [1]. Since its introduction in 1954, it is used in the hospital settings for medical and surgical products and widely in over-the-counter products [1, 2]. Many health professionals are unaware of its presence in different products, so it is often a 'hidden' allergen.

The most common allergic reactions described to chlorhexidine are delayed reactions (type IV hypersensitivity), T cell mediated, and occur after exposure to the antiseptic for topical use. Contact dermatitis is the most frequent manifestation [2-4]. Immediate reactions (type I hypersensitivity), have also been reported, but much less frequently, and symptoms can range from urticaria to anaphylaxis with a risk of cardiorespiratory arrest and death [2-4].

It has not been described cross reactivity between chlorhexidine and other antiseptic agents [1].



- original draft: Mara Fernandes, Tatiana
 Lourenço, Anabela Lopes, Amélia Spínola
 Santos, Maria Conceição Pereira Santos.
 Writing - review & editing: Anabela Lopes,
 Amélia Spínola Santos, Maria Conceição
 Pereira Santos.

CASE REPORT

A 75-year-old male with hypertension receiving beta-blocker and bladder cancer underwent transurethral tumor resection in 2014. Surveillance postsurgical cystoscopy under local anesthesia was performed every 6 months. During the 2nd procedure he developed generalized cutaneous pruritus with no other symptoms with spontaneous resolution after one hour. This reaction was interpreted as allergy to cefoxitin and it was recommended to avoid 2nd generation cephalosporins.

Twenty minutes after the 4th cystoscopy, he developed generalized urticaria, oropharyngeal tightening, dyspnea, hypotension (75/40 mmHg) and loss of consciousness with cardiorespiratory arrest. Cardiopulmonary resuscitation was initiated immediately with endovenous administration of adrenaline (1 mg), clemastine (2 mg) and hydrocortisone (200 mg) and orotracheal intubation with invasive ventilation. The patient recovered over the next 2 hours and was extubated on the same day.

The patient was referred to the immunoallergology outpatient clinic and a complete workup was performed. Local disinfection and anesthesia were performed with iodopovidone (Betadine, manufacturer, city, country) and lidocaine + chlorhexidine gel (Optilube, manufacturer, city, country). Prophylactic antibiotic therapy was performed only in 2nd procedure (cefoxitin) and ortho-phthalaldehyde (Cidex, manufacturer, city, country) was not used as cystoscope disinfectant.

The allergologic investigation revealed negative skin prick test (SPT) to iodopovidone and latex, and negative cutaneous tests (standard concentration [5] to PPL, MDM, amoxicillin, penicillin, cefoxitin). Specific IgE (sIgE) available (latex, penicillin, amoxicillin) were negative. Provocation tests to lidocaine and cefoxitin were negative.

SPT to chlorhexidine (2%) was strongly positive (11 mm × 10 mm wheal), with a positive sIgE - 4 kU/L (normal value: <0.35 kU/L). **Table 1** summarizes the allergologic workup.

Table 1. Allergologic workup carried out in our immunoallergology outpatient clinic

Reagent	Skin prick test	Intradermal test	Specific IgE	Challenge	
0		(standard ENDA concentration) [5]	(RV <0.35 kU/L)		
Antiseptic agents					
Iodopovidone	Negative	Not advised	Not available	Tolerated	
Chlorhexidine	Positive	Not advised	4 kU/L	Contraindicated	
Local anesthetics					
Lidocaine	Negative	Not advised	Not available	Negative (SC)	
Antibiotics					
PPL and MDM	Negatives	Negative	-	-	
Amoxicillin	Negative	Negative	Negative	Not performed	
Penicillin	Negative	Negative	Negative	Not performed	
Cefaclor	Negative	Negative	Negative	Not performed	
Cefoxitin	Negative	Negative	Not available	Negative (IV)	
Cefazolin	Negative	Negative	Not available	Not performed	
Cefuroxime	Negative	Negative	Not available	Not performed	
Other					
Latex	Negative	-	Negative	Tolerated	

ENDA, European Network for Drug Allergy; RV, reference value; SC, subcutaneous; PPL, abc; MDM, abc; IV, intravenous.

Chlorhexidine: a hidden life-threatening allergen



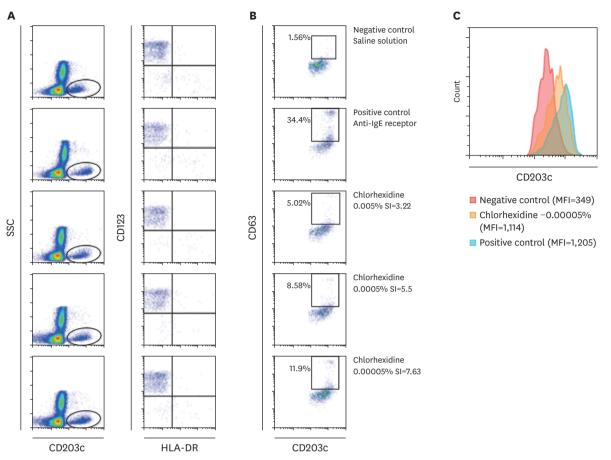

Fig. 1. Basophil activation test performed in whole blood. (A) Identification of basophil population in the lymphocyte-monocyte gate a SSC/CD203c+. (B) Flow cytometry dot plots of CD63 expression (%) on CD123+/HLA-DR-/CD203c+ cells. (C) Histogram showing the mean fluorescence intensity (MFI) median of CD203c expression. SI, stimulation index (ratio of stimulated/unstimulated basophils).

We also performed a basophil activation test (BAT) using chlorhexidine digluconate 20% (1062 mg/mL) at 0.05%, 0.005%, 0.005%, and 0.00005% [6]. The basophil population was identified as HLA-DR-CD123+ CD203c+ cells and activation by CD63 expression. BAT was positive at 0.005%, 0.0005%, and 0.00005% with activation of 5.02%, 8.58%, and 11.9% and stimulation index of 3.22, 5.5, and 7.63 respectively (**Fig. 1**).

The diagnosis of severe allergic reaction to chlorohexidine was confirmed. The patient was advised to avoid products containing chlorhexidine. Subsequent cystoscopy was uneventful using lidocaine gel as local anesthetic and iodopovidone as disinfectant. Moreover, he was informed to be aware of chlorhexidine as a component of over the counter products and the need to avoid them.

DISCUSSION

The first case of anaphylaxis to chlorhexidine has been reported in 1984 in Japan [1, 3]. Although rare, the number of clinical case reports of anaphylaxis (type I hypersensitivity) to this antiseptic is increasing. Odedra et al. [1] published that from 1994 to 2013, 65 case reports of chlorhexidine-related anaphylaxis were diagnosed. The majority was among surgical patients (urology and cardiothoracic) [6]. From 1984 to 2014, 36 cases of perioperative anaphylaxis to chlorhexidine were published [2].

Most reactions have been reported after application of chlorhexidine to damaged skin surfaces (wounds, burns, surgical incision); and to mucous membranes (urethra, eyes, nose) or after insertion of medical devices (central venous catheters, CVC) impregnated with chlorhexidine [4].

The prevalence of perioperative anaphylaxis range from 0.05%–2% and is increasing [2]. True incidence attributed to chlorhexidine is unknown, with several authors suggesting that is rare, but some studies referring incidences ranging from 5.5% to 8.8% [2]. Sharp et al. (Australia, 2016) [2] in a review to chlorhexidine-induced anaphylaxis in surgical patient (total of 68 anaphylactic reactions) showed that most frequent cases occur due to the presence of chlorhexidine in urinary catheter lubricant (n = 30 [44.12%]), CVC (n=24 [35.29%]) and topical solutions (n=11 [16.18%]).

It appears to occur more frequently in men with mean age of 58 years, previously reporting a mild cutaneous reaction on chlorhexidine exposure [1].

Patients rarely have history of atopic disease. The clinical presentation is variable. In most cases patients developed erythematous rash/urticarial at the time of reaction and hypotension, with some presenting cardiorespiratory arrest [1, 2]. Bronchospasm is rarely reported [1, 2]. Our patient was older than the mean presented, however the reaction occurred during a cystoscopy. This procedure and the severity of the symptoms were similar to the most commonly described.

To our knowledge, in the last five years (2014–2018), a total of 24 cases of chlorhexidine-related anaphylaxis were published (**Table 2**). The male gender is the most affected (83%).

Study	Country	No. of cases	Sex	Age (yr)	SPT	slgE (<0.35 kU/L)	BAT
Nakonechna et al., 2014 [7]	United Kingdom	6	М	50	NR	30	NR
			М	78	NR	2.3	NR
			М	72	Pos	4.4	NR
			М	73	Pos	3.3	NR
			М	73	Pos	11.8	NR
			М	60	Pos	0.69	NR
Weng et al., 2014 [8]	China	2	М	48	Pos	NR	NR
			F	34	Pos	NR	NR
Buergi et al., 2014 [9]	Switzerland	1	М	45	Pos	6.1	NR
Odedra et al., 2015 [1]	United Kingdom	1	М	62	Pos	NR	NR
Rutkowski et al., 2015 [10]	United Kingdom	1	М	73	Pos	13.1	NR
Hong et al., 2015 [11]	Singapore	1	М	66	Pos	NR	NR
Stewart et al., 2015 [12]	Australia	1	М	60	Pos	Pos	NR
Chen et al., 2016 [13]	United Kingdom	1	-	-	Pos	NR	NR
Wang et al., 2016 [14]	Thailand	1	М	54	NR	7.21	NR
Teixeira de Abreu et al., 2017 [15]	Brazil	1	F	25	Pos	NR	NR
Lasa et al., 2017 [16]	Spain	2	М	3	Pos	2.31	Pos
			М	12	Pos	24.5	Pos
Totty et al., 2017 [17]	United Kingdom	1	М	70	Pos	NR	NR
Kow et al., 2017 [18]	Malaysia	1	М	20	Pos	0.77	NR
Postolova et al., 2017 [19]	United States	2	М	60	Pos	0.25 (RV=0.1)	NR
			F	29	Pos	NR	NR
Toletone et al., 2018 [3]	Italy	1	М	63	Pos	0.04	Pos
Gu et al., 2018 [20]	China	1	М	57	Neg*	NR	NR

 Table 2. Published cases of chlorhexidine-induced anaphylaxis between 2014–2018

SPT, skin prick test; BAT, basophil activation test; NR, not reported; Pos, positive; RV, reference value; Neg, abc.

*The diagnosis was confirmed after the 2nd provocation test.



Mean age was 51 ± 15 years (range, 3–78 years) in agreement with what has already been described. The majority of the diagnosis was established through SPT. Twenty-one patients performed SPT, 20 were positive. The diagnosis in patient with negative SPT was determined by positive provocation test. Fifteen patients performed sIgE and were all positive (mean, 7.12 kU/L; range, 0.04–30 kU/L). Only 3 performed BAT and were positive.

Our review showed that immediate type I allergic reactions to chlorhexidine are increasing, with a mean of 4.8 cases/yr described over the last 5 years, comparing with the 3.25 cases/ yr referred in Odedra et al. [1] review over 20 years. This allows us to admit that true incidence of chlorhexidine anaphylaxis is likely to be underestimated in view of its large use as a disinfectant. Undervaluation of previous chlorhexidine reactions increases the risk of a possibly fatal outcome for the patient after re-exposure in future medical-surgical procedures.

A prompt referral to a specialist consultation and detailed allergy study is crucial. Detailed history and diagnostic testing allow to confirm the diagnosis of chlorhexidine allergy.

REFERENCES

- Odedra KM, Farooque S. Chlorhexidine: an unrecognised cause of anaphylaxis. Postgrad Med J 2014;90:709-14.
 PUBMED | CROSSREF
- Sharp G, Green S, Rose M. Chlorhexidine-induced anaphylaxis in surgical patients: a review of the literature. ANZ J Surg 2016;86:237-43.
 PUBMED | CROSSREF
- Toletone A, Dini G, Massa E, Bragazzi NL, Pignatti P, Voltolini S, Durando P. Chlorhexidine-induced anaphylaxis occurring in the workplace in a health-care worker: case report and review of the literature. Med Lav 2018;109:68-76.
- 4. Pemberton MN. Allergy to Chlorhexidine. Dent Update 2016;43:272-4. PUBMED | CROSSREF
- Brockow K, Garvey LH, Aberer W, Atanaskovic-Markovic M, Barbaud A, Bilo MB, Bircher A, Blanca M, Bonadonna B, Campi P, Castro E, Cernadas JR, Chiriac AM, Demoly P, Grosber M, Gooi J, Lombardo C, Mertes PM, Mosbech H, Nasser S, Pagani M, Ring J, Romano A, Scherer K, Schnyder B, Testi S, Torres M, Trautmann A, Terreehorst I; ENDA/EAACI Drug Allergy Interest Group. Skin test concentrations for systemically administered drugs -- an ENDA/EAACI Drug Allergy Interest Group position paper. Allergy 2013;68:702-12.
 PUBMED I CROSSREF
- Egner W, Helbert M, Sargur R, Swallow K, Harper N, Garcez T, Savic S, Savic L, Eren E. Chlorhexidine allergy in four specialist allergy centres in the United Kingdom, 2009-13: clinical features and diagnostic tests. Clin Exp Immunol 2017;188:380-6.
 PUBMED | CROSSREF
- Nakonechna A, Dore P, Dixon T, Khan S, Deacock S, Holding S, Abuzakouk M. Immediate hypersensitivity to chlorhexidine is increasingly recognised in the United Kingdom. Allergol Immunopathol (Madr) 2014;42:44-9.
 PUBMED I CROSSREF
- Weng M, Zhu M, Chen W, Miao C. Life-threatening anaphylactic shock due to chlorhexidine on the central venous catheter: a case series. Int J Clin Exp Med 2014;7:5930-6.
- Buergi A, Jung B, Padevit C, John H, Ganter MT. Severe anaphylaxis: the secret ingredient. A A Case Rep 2014;2:34-6.
 PUBMED | CROSSREF
- Rutkowski K, Wagner A. Chlorhexidine: a new latex? Eur Urol 2015;68:345-7.
 PUBMED | CROSSREF



- Hong CC, Wang SM, Nather A, Tan JH, Tay SH, Poon KH. Chlorhexidine anaphylaxis masquerading as septic shock. Int Arch Allergy Immunol 2015;167:16-20.
- Stewart M, Lenaghan D. The danger of chlorhexidine in lignocaine gel: a case report of anaphylaxis during urinary catheterisation. Australas Med J 2015;8:304-6.
 PUBMED | CROSSREF
- 13. Chen P, Huda W, Levy N. Chlorhexidine anaphylaxis: implications for post-resuscitation management. Anaesthesia 2016;71:242-3.

PUBMED | CROSSREF

- Wang ML, Chang CT, Huang HH, Yeh YC, Lee TS, Hung KY. Chlorhexidine-related refractory anaphylactic shock: a case successfully resuscitated with extracorporeal membrane oxygenation. J Clin Anesth 2016;34:654-7.
 PUBMED | CROSSREF
- Teixeira de Abreu AP, Ribeiro de Oliveira LR, Teixeira de Abreu AF, Ribeiro de Oliveira E, Santos de Melo Ireno M, Aarestrup FM, Aarestrup MF, Aarestrup PF. Perioperative anaphylaxis to chlorhexidine during surgery and septoplasty. Case Rep Otolaryngol 2017;2017:9605804.
- Lasa EM, González C, García-Lirio E, Martínez S, Arroabarren E, Gamboa PM. Anaphylaxis caused by immediate hypersensitivity to topical chlorhexidine in children. Ann Allergy Asthma Immunol 2017;118:118-9.
 PUBMED | CROSSREF

17. Totty J, Forsyth J, Mekako A, Chetter I. Life-threatening intraoperative anaphylaxis as a result of chlorhexidine present in Instillagel. BMJ Case Rep 2017;2017:pii: bcr-2017-221443.

- Kow RY, Low CL, Ruben JK, Zaharul-Azri MZ, Ng MS. Life-threatening chlorhexidine anaphylaxis: a case report. Malays Orthop J 2017;11:72-4.
 PUBMED | CROSSREF
- Postolova A, Bradley JT, Parris D, Sherr J, McGhee SA, Hernandez JD. Anaphylaxis to invasive chlorhexidine administration despite tolerance of topical chlorhexidine use. J Allergy Clin Immunol Pract 2018;6:1067-1069.e1.
 PUBMED | CROSSREF
- Gu JQ, Liu S, Zhi YX. Provocation Test-confirmed chlorhexidine-induced anaphylaxis in dental procedure. Chin Med J (Engl) 2018;131:2893-4.