Veterinary Research Forum

Journal Homepage: vrf.iranjournals.ir

Congenital lumbar vertebrae agenesis in a lamb

Mohammad Farajli Abbasi¹, Bahador Shojaei^{2*}, Omid Azari³

¹ Post Graduate Student of Veterinary Surgery, Shahid Bahonar University of Kerman, Kerman, Iran; ² Department of Basic Sciences, Faculty of Veterinary Medicine, Shahid Bahonar University of Kerman, Kerman, Iran; ³ Department of Clinical Sciences, Faculty of Veterinary Medicine, Shahid Bahonar University of Kerman, Kerman, Iran.

Article Info

Article history:

Received: 20 August 2017 Accepted: 04 October 2017 Available online: 15 December 2017

Key words:

Congenital anomaly Lamb Lumbar vertebrae agenesis

Abstract

Congenital agenesis of lumbar vertebrae was diagnosed in a day-old female lamb based on radiology and clinical examinations. There was no neurological deficit in hindlimb and forelimb associated with standing disability. Radiography of the abdominal region revealed absence of lumbar vertebrae. Necropsy confirmed clinical and radiographic results. No other anomaly or agenesis was seen macroscopically in the abdominal and thoracic regions as well as vertebral column. Partial absence of vertebral column has been reported in human and different animal species, as an independent occurrence or associated with other organs anomalies. The latter has been designated as caudal regression syndrome. Vertebral agenesis may arise from irregularity in the differentiation of somites to the sclerotome or sclerotome to the vertebral primordium. Most of the previously reported cases of agenesis were related to the lumbosacral region, lonely or along with other visceral absences. This case was the first report of congenital agenesis of lumbar vertebrae in a lamb.

© 2017 Urmia University. All rights reserved.

فقدان مادرزادی مهره های کمری در یک رأس بره

چكىدە

فقدان مادرزادی مهرههای کمری در یک راس بره ماده یک روزه بر اساس معاینات بالینی و پرتونگاری تشخیص داده شد. هیچ نقص عصب شناختی در اندامهای قدامی و خلفی دال بر ناتوانی دام جهت ایستادن وجود نداشت. پرتونگاری ناحیه شکمی عدم وجود مهرههای کمری را نشان داد. کالبد گشایی نتایج حاصل از معاینه بالینی و پرتونگاری را تایید کرد. ناهنجاری و یا عدم شکل گیری دیگری به صورت ماکروسکویی در نواحی سینه ای و شکمی و نیز ستون مهره ا دیده نشد. فقدان قسمتی از ستون مهره در انسان و گونه های حیوانی مختلف به صورت مستقل یا همراه با ناهنجاری های سایر اندام ها گزارش شده است. به مورد اخیر نشانگان پس رفت خلفی اطلاق می شود. فقدان مهره ممکن است مربوط به اختلال در تمایز سومایت ها به اسکلروتوم به ستون مهرههای اولیه باشد. اغلب موارد گزارش شده ی قبلی فقدان مهره تنها مربوط به نقدان مادرزادی مهره های کندن بوده است. گزارش حاضر، اولین گزارش مربوط به فقدان مادرزادی مهره های کمری در یک رأس بره می باشد.

واژه های کلیدی: بره، فقدان مهرههای کمری، ناهنجاری مادرزادی

Introduction

In the embryonic period, somites have a critical role in vertebral column formation. Somites will form from the paraxial mesoderm and fashion craniocaudally according to the cervical, thoracic, lumbar, sacral and caudal regions. Each somite differentiates into two cell groups of dermomyotome and sclerotome. Sclerotomes develop to vertebrae and the dermomyotome cells form muscle and overlying dermal tissue. Leach half of a vertebra develops separately and then fuses with its counterpart, so capable of surrounding the notochord and spinal cord. Therefore, any disorder in the sclerotome differentiation affects the formation of the vertebral column and results in related anomalies. Li3

Most of the reported cases of vertebral anomalies of human and animals are according to the disturbance in the fusion process of ossification centers^{4,5} or failure of sclerotome differentiation.^{2,6,7} Among these, associated anomalies which occur in the visceral organs, soft tissues and neural tubes have been repeatedly reported.^{3,8} Lack of several vertebrae mostly occurs in the lumbosacral region of the vertebral column, however, it is usually accompanied by other defects which have been mentioned as caudal regression syndrome.³

We could not find any reported case of lumbar agenesis without any other defects in animal species and human. We aimed to describe the first one which was observed in a lamb.

Case Description

A day-old female lamb, delivered as a single lamb of 5th pregnancy of a healthy ewe, was presented to veterinary hospital, Shahid Bahonar University of Kerman, Kerman, Iran. Clinical examinations revealed normal body condition, muscle tonicity and integument. Both thoracic and pelvic limbs showed positive sensory reactions and there was no neurological deficit or cutaneous stigmata. The lamb had attempts for standing with no success. On whole body palpation, the lumbar vertebral anomaly was diagnosed. For further evaluation, the lamb was referred to diagnostic imaging section. Radiography of the abdominal region revealed that no lumbar vertebrae were seen in their place (Figs. 1 and 2). Blood biochemistry analysis was not performed. No other congenital anomaly was reported in the previous parturitions of the ewe and in the flock.

Vertebral column was normal in all other cervical, thoracic and sacral regions. Necropsy confirmed radiological findings (Fig. 3). No osseous or cartilaginous tissue was found in the lumbar region. The spinal cord was intact and detected in its right place without any macroscopic defect.

It was the 5th pregnancy of mother of presented lamb and there was not any problem or any kind of congenital anomaly in previous parturitions. Feeding of the herd was free grazing and all the lambs were completely healthy.

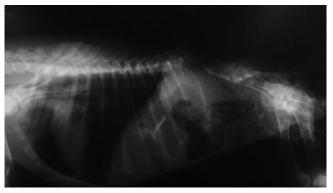

Fig. 1. Lumbar vertebrae were absent, sacrum and pelvis were normal in the lateral radiograph.

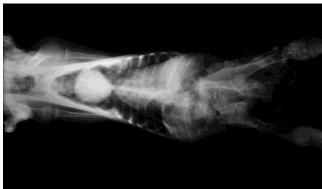

Fig. 2. Thoracic and abdominal organs were seen normal, the sacrum and hind limbs were normal in venterodorsal radiograph.

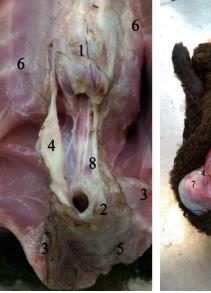

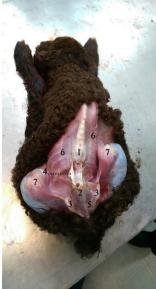

Fig. 3. As seen in the photo that taken after autopsy, the spine was seem normal. 1) Thoracic vertebrae, 2) Sacrum, 3) Wing of ilium, 4) Muscular sheath, 5) Sacroiliac junction, 6) Ribs, 7) Stifle, 8) Spinal cord.

Discussion

Defects in sclerotome differentiation can result in the anomalous development of the vertebral column. These defects have usually been categorized as spina bifida occulta, fusion of adjacent vertebrae and hemivertebrae.9 The first two defects result from disturbance in the fusion process of ossification centers. However, the hemivertebrae, the condition which is usually confined to the thoracolumbar region, is due to failure of sclerotome differentiation on one side of the developing vertebral body.7 In the present case, no lumbar vertebrae and other bony elements were diagnosed in the lumbar region. It was interesting that the musculature and the skin of the lumbar region were seen normal. It means that among the derivative cells of the somites of this region, only two groups of dermatome and myotome, have been differentiated and reached to their fate. In other words, while the sclerotome of the lumbar region has been affected, the other somitic cells of this region and the entire somites of the other regions showed no irregularity.

Partial agenesis of vertebral column has been reported in the human and animals.^{4,7,10} Most of these cases describe sacral or sacrolumbar agenesis, alone or along with other soft tissue anomalies. According to Renshaw classification, spectrum of sacral agenesis based on bone and articular defect is classified into five types. Type I: unilateral total or partial agenesis of sacrum; type II: agenesis of variable lumbar and total sacrum and iliac articulate with the lowest vertebra sides; type III: agenesis of variable lumbar and total sacrum, and the caudal end plate of the lowest vertebra rests fusion with iliac or an iliac amphiarthrosis; type IV: both lower limb soft tissue fusing and type V: formation a single femur and tibia, also known as sirenomelia or mermaid syndrome.^{3,7} In the present case, only lumbar vertebral agenesis without any other anomaly in the vertebral column or adjacent soft tissues was observed. It could be attributed to the disorder of the sclerotomal cells and formation or differentiation in the lumbar region.

Lack of lumbar vertebrae has been reported as an associated anomaly in the type II and III of sacral agenesis^{5,7,11} and renal agenesis⁷ in the human and animals. However, according to the literature this was the first report of lumbar vertebrae agenesis without any other mentioned anomalies.

References

- 1. Kaplan KM, Spivak JM, Bendo JA. Embryology of the spine and associated congenital abnormalities. Spine J 2005; 5(5): 564-576.
- 2. Kale P, Dhawas A, Kale S, et al. Congenital kyphosis in thoracic spine secondary to absence of two thoracic vertebral bodies. J Clin Diagn Res 2015; 9(1): 3-4.
- 3. Semba K, Ki Y. Etiology of caudal regression syndrome. Hum Genet Embryol 2013; 3: 107. doi: 10.4172/2161-0436.1000107.
- 4. Newitt A, German AJ, Barr FJ. Congenital abnormalities of the feline vertebral column. Vet Radio Ultrasound 2008; 49(1): 35-41.
- 5. Harlow CL, Partington MD, Thieme GA. Lumbosacral agenesis: Clinical characteristics, imaging, and embryogenesis. Pediatr Neurosurg 1995; 23(3): 140-147.
- 6. Johal J, Loukas M, Fisahn C, et al. Hemivertebrae: A comprehensive review of embryology, imaging, classification, and management. Child Nerv Syst. 2016; 32(11): 2105-2109.
- 7. Hybki GC, Murphy LA, Marchi JP, et al. Lumbosacral agenesis in a cat. JFMS Open Rep 2016; 2(1): 1-3.
- 8. Lynch SA, Wang Y, Strachan T, et al. Autosomal dominant sacral agenesis: Currarino syndrome. J Med Genet 2000; 37(8): 561-566.
- 9. McGeady TA, Quinn PJ, Fitzpatrick E, et al. Veterinary embryology. 2nd ed. Ames, USA: John Wiley & Sons; 2017.p: 211-213.
- 10. Westworth DR, Sturges BK. Congenital spinal malformations in small animals. Vet Clin North Am Small 2010; 40(5): 951-981.
- 11. Ignelzi R, Lehman R. Lumbosacral agenesis: Management and embryological implications. J Neurol Neurosurg Psychiatry 1974; 37(11): 1273-1276.