

Transilluminating testicular mass

Santosh Kumar Mahalik,

Alpana Prasad¹,

Suneeta Bhalla²,

Rajeev Kulshrestha¹

Department of Pediatric Surgery,
Advanced Pediatric Center,
Post Graduate Institute of
Medical Education and Research
(PGIMER), Chandigarh,

¹Center for Child Health, and

²Department of Pathology,
Sir Ganga Ram Hospital,
Rajinder Nagar, New Delhi, India

Address for correspondence:

Dr. Santosh Kumar Mahalik,
Department of Pediatric Surgery,
Advanced Pediatric Center, Post
Graduate Institute of Medical
Education and Research,
Chandigarh 160012, India.
E-mail: dr.santosh25@gmail.com

ABSTRACT

Testicular tumor in prepubertal age group is uncommon. Most of the testicular tumors are benign in this age group and present as painless, hard testicular mass. We present a case where a 7 year male child presented to us with painless scrotal swelling, which was cystic and transilluminating, clinically mimicking as hydrocele. On ultrasonography, the mass was solid. Orchidectomy was performed and histopathology revealed mature cystic teratoma.

Key words: Hydrocele, prepubertal testicular tumor, teratoma testis, testicular tumor

INTRODUCTION

Prepubertal testicular tumors are rare accounting for 1–2% of all pediatric tumors with incidence of 0.5–2.0 per 100,000 children.^[1] The testicular tumors show a bimodal age distribution, with a large peak in young adults and a much smaller but distinct peak in the first 3 years of life.^[2] They differ greatly from adult testicular tumors. While seminoma is most common in adults, teratoma is more common in pediatric age group. Majority of patients present with a testicular mass, which is typically hard and painless. We present a case where testicular teratoma presented as a completely transilluminating scrotal mass clinically mimicking as hydrocele.

CASE REPORT

A 7-year-old male child presented with complaints of

painless progressive swelling in the left scrotum noticed by parents for last 1 month. The patient had an unremarkable birth history and no significant past medical history. There was no history of trauma. On physical examination, the child was well nourished with normal developmental milestones. He had a normal uncircumcised phallus and a descended right testis. The left half of scrotum was enlarged, tensely cystic in consistency, and nontender. The scrotal skin of the left side was stretched. The swelling was not compressible but transilluminated brilliantly [Figure 1]. The left testis was not palpable. There was no regional lymphadenopathy. The clinical diagnosis of hydrocele was made initially. On scrotal ultrasound, on the left side, unexpectedly there was no hydrocele; left testis was 13×23×21 mm (6.2 cc) in size and parenchyma was hypochoic as compared to right testis. Multiple tiny specks of parenchymal calcification were also noted. On color Doppler study, there was generalized hypervascularity as compared to the right side. Left epididymis was hypochoic, hypovascular, and thickened. Right testis was homogenous in appearance and measured 22×11×10 mm (2.4 cc). The ultrasonologist reported it as suspected chronic epididymo-orchitis, and it may be tubercular. Additional investigations like complete blood count, liver function test, renal function test, chest X-ray, β-HCG, serum alfa-fetoprotein (AFP), montoux test, ELISA for

Access this article online

Quick Response Code:



Website:
www.ijmpo.org

DOI:
10.4103/0971-5851.81891

tuberculosis were conducted. All investigations were within normal limit.

During surgery, the testis was approached through a left inguinal skin crease incision. Vas and vessel were temporarily occluded after opening the inguinal canal. The testis was delivered, which looked normal in appearance but size was larger. On incising the testis, white gelatinous material with yellowish-white flakes came out and no solid component was found [Figure 2]. Orchidectomy was performed. The histopathological finding revealed benign mature cystic teratoma testis with component of all three germ layers, confined within the left testis [Figure 3]. At 3-month followup, the child is asymptomatic.

DISCUSSION

Teratoma is a neoplasm of germ cell origin that is composed of multiple cell types derived from one or more of the three germ layers. The exact frequency of testicular tumors in pediatric population needs to be rectified. According to the prepubertal testis tumor registry of urology section of the American Academy of Pediatrics, 62% of primary testicular tumors were yolk sac tumors followed by teratoma, which accounts for 26%.^[1] But, recent reviews of single-center or captive population studies have shown that benign tumors of the testis are more common in children and teratoma is the most common pathology.^[3-5]

Most testicular tumors present as painless hard mass though rarely they may present with acute scrotum due to hemorrhage or torsion. More rarely, it may present with precocious puberty with gynecomastia. On physical examination, a mass that cannot be separated from the testis is assumed to be a testicular tumor until proved otherwise. Hydrocele is associated in 15–50% of testicular tumor.^[2] If a hydrocele is large and firm enough to preclude palpation of the testis, an ultrasound should be obtained.^[6] Preoperative evaluation of testicular tumor always includes an ultrasound and an estimation of serum AFP. Ultrasound with Doppler study is helpful in distinguishing testicular from paratesticular lesions in nearly 100% cases. It also determines whether the entire testis is replaced by tumor or if there is some normal testicular tissue that may be salvaged if the tumor is benign. Tumor markers including AFP elevated in malignant germ cell tumors and particularly in yolk sac tumors. Since, AFP may be physiologically elevated in normal infants of less than 6 months, it is less helpful for the diagnosis in this age group.^[2] Testicular teratoma can be suspected in a prepubertal child with testicular mass who does not have endocrine manifestation (gonadal stromal tumor) and an elevated AFP level

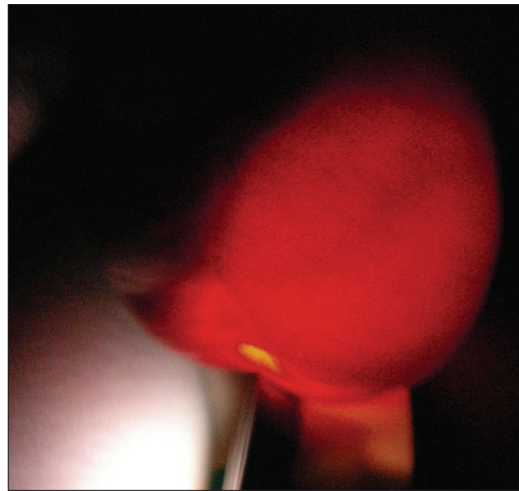

Figure 1: Left side scrotal swelling which transilluminates brilliantly



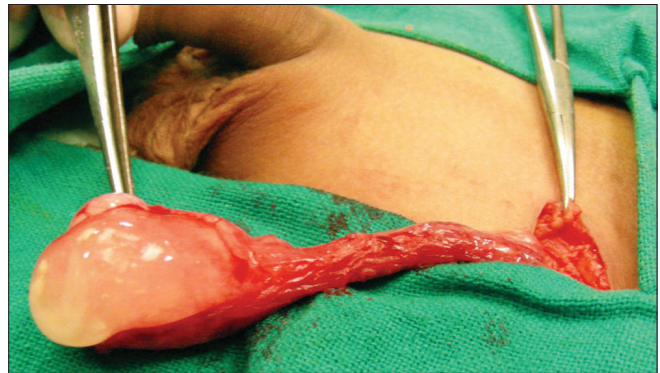

Figure 2: Gelatinous material with yellowish-white flakes on incising the testis

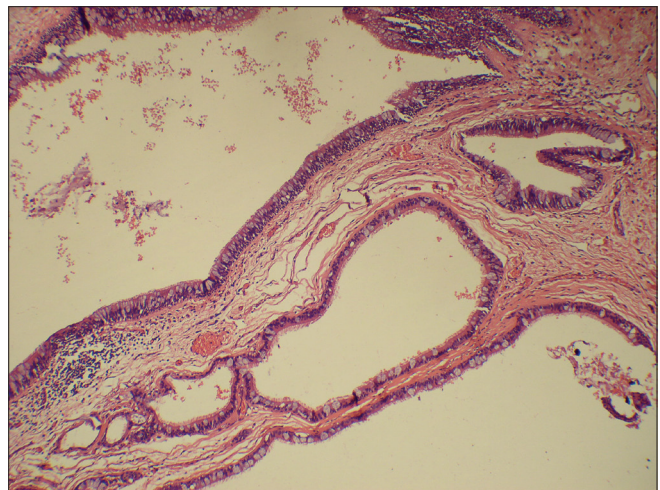

Figure 3: Histopathological finding revealed benign mature cystic teratoma testis with component of all three germ layers. Here mature respiratory epithelium is seen

(yolk sac tumor), especially when ultrasound demonstrates well-circumscribed partially cystic, intratesticular lesion. However, the diagnosis of testicular tumor is confirmed at the time of surgery.

Natural history of prepubertal testicular teratoma differs significantly from testicular teratoma of adults. Testicular teratomas are almost always benign in prepubertal children, and they rarely have associated intratubular germ cell neoplasia (or carcinoma *in situ*) in the remainder of the normal testis compared with nearly 90% of adult cases.^[2] For this reason, metastatic evaluation may be deferred until a histopathological diagnosis of the primary tumor is obtained. This fact also supports the use of testis-sparing surgery if any salvageable normal testicular tissue is present.^[5,6] If AFP level is mildly raised or if there is any doubt in the diagnosis, then initial excision biopsy and frozen section should be done. If biopsy reveals malignant tumor or potentially malignant tumor, then radical orchidectomy is performed. Otherwise in case of benign histopathology, the testis should be preserved. If teratoma is diagnosed and child is near pubertal age, surrounding parenchyma should be examined for intratubular germ cell neoplasia, presence of which warrants radical orchidectomy; enucleation or partial orchidectomy for teratoma in pubertal boys is not recommended.^[2]

REFERENCES

1. Ross JH, Kay R. Prepubertal testis tumors. *Rev Urol* 2004;6:11-8.
2. Ahmed HU, Arya M, Muneer A, Mustaq I, Sebire NJ. Testicular and paratesticular tumors in the prepubertal population. *Lancet Oncol* 2010;11:476-83.
3. Pohl HG, Shukla AR, Metcalf PD, Cilento BG, Retik AB, Bagli DJ, *et al.* Prepubertal testis tumors: Actual prevalence rate of histological types. *J Urol* 2004;172:2370-2.
4. Metcalfe PD, Farivar-Mohseni H, Farhat W, McLorie G, Khoury A, Bägli DJ. Pediatric testicular tumors: Contemporary incidence and efficacy of testicular preserving surgery. *J Urol* 2003;170:2412-5.
5. Shukla AR, Woodard C, Carr MC, Huff DS, Canning DA, Zderic SA, *et al.* Experience with testis sparing surgery for testicular teratoma. *J Urol* 2004;171:161-3.
6. Lin HC, Clark JY. Testicular teratoma presenting as a transilluminating scrotal mass. *Urology* 2006;67:1290.e3-5.

How to cite this article: Mahalik SK, Prasad A, Bhalla S, Kulshrestha R. Transilluminating testicular mass. *Indian J Med Paediatr Oncol* 2011;32:46-8.

Source of Support: Nil, **Conflict of Interest:** None declared.