CLINICAL IMAGE



Diffuse large B-cell lymphoma with cardiac invasion diagnosed using transesophageal ultrasound-guided bronchoscopic aspiration

Daiki Nagayama^{1,2} | Toshiyuki Sumi^{1,2} | Yoshiko Keira³ | Yusuke Tanaka² | Haruhiko Michimata^{1,2} | Yuta Koshino^{1,2} | Hiroki Watanabe¹ | Yuichi Yamada¹ | Hirofumi Chiba²

Correspondence

Toshiyuki Sumi, Department of Pulmonary Medicine, Hakodate Goryoukaku Hospital, 38-3 Goryoukaku-cho, Hakodate-shi, Hokkaido 040-8611, Japan.

Email: tsh715@gmail.com

Associate Editor: Jennifer Ann Wi

Key message

Transesophageal ultrasound-guided bronchoscopic aspiration (EUS-B-FNA) allowed for minimally invasive and simultaneous diagnosis and evaluation of the degree of invasion by echocardiography. EUS-B-FNA may be useful for the evaluation and diagnosis of tumours with cardiac invasion.

KEYWORDS

cardiac invasion, DLBCL, EUS-B-FNA, mediastinal tumour, transesophageal approach

CLINICAL IMAGE

A 34-year-old woman presented with dyspnoea and a 1-month history of coughing. Chest computed tomography

showed a mass in the anterior mediastinum with suspected partial cardiac invasion (Figure 1). Transesophageal ultrasound-guided bronchoscopic aspiration (EUS-B-FNA) confirmed tumour invasion of the left atrium (Video 1).

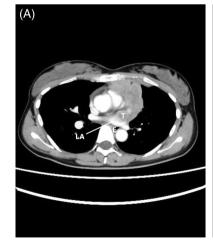

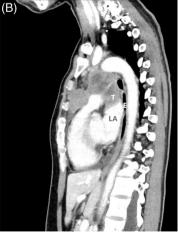

FIGURE 1 Enhanced computed tomography findings. Chest CT reveals suspected partial invasion of tumour adjacent to the heart into the left atrium. CT, computed tomography; LA, left atrium; T, tumour; E, oesophagus

This is an open access article under the terms of the Creative Commons Attribution License, which permits use, distribution and reproduction in any medium, provided the original work is properly cited.

¹Department of Pulmonary Medicine, Hakodate Goryoukaku Hospital, Hokkaido, Japan

²Department of Respiratory Medicine and Allergology, Sapporo Medical University School of Medicine, Sapporo, Japan

³Department of Surgical Pathology, Hakodate Goryoukaku Hospital, Hokkaido, Japan

^{© 2022} The Authors. Respirology Case Reports published by John Wiley & Sons Australia, Ltd on behalf of The Asian Pacific Society of Respirology.

2 of 3 NAGAYAMA ET AL.

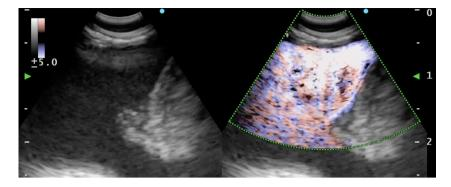

VIDEO 1 EUS-B-FNA findings. Tumours invading the endocardium of the left atrium can be observed visible and hidden with the heartbeat. Video content can be viewed at https://onlinelibrary.wiley.com/doi/10.1002/rcr2.1022

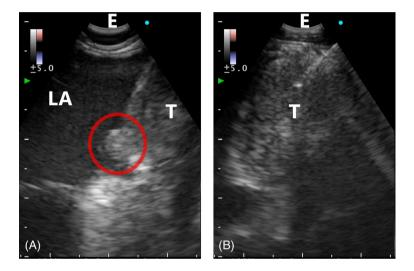

FIGURE 2 EUS-B-FNA findings. EUS-B-FNA findings show tumour invasion into the left atrium (A) and fine-needle aspiration (B) of the mediastinal tumour adjacent to the heart. The red circle indicates tumour invasion. EUS-B-FNA, transesophageal ultrasound-guided bronchoscopic aspiration

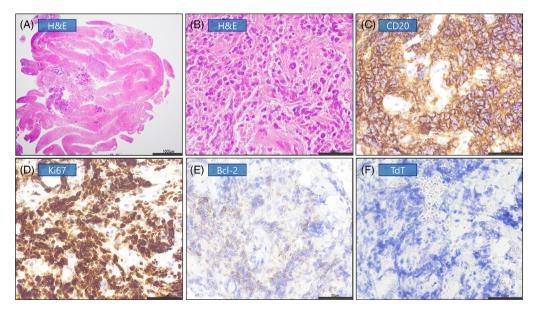

FIGURE 3 Pathological examination of specimens. H&E staining of specimens and immunohistochemistry for CD20, Ki67, Bcl-2 and TdT. The tumour cells expressed CD20 and Ki67 (index 90%–100%) but not Bcl-2 and TdT. The scale bar represents 1000 μm (A), 50 μm (B–F). H&E, haematoxylin and eosin

Transesophageal needle biopsy of the tumour adjacent to the heart was performed while simultaneously visualizing the cardiac invasion (Figure 2). Diffuse large B-cell lymphoma (DLBCL) diagnosis was confirmed through immunohistochemical staining (Figure 3). No arrhythmia, bleeding, extravasation, pericardial tamponade or other adverse events occurred. The patient received rituximab, etoposide, prednisolone, vincristine, cyclophosphamide and doxorubicin (R-EPOCH), and the tumour shrank enough without developing tumour embolism. EUS-B-FNA enables safe real-time sampling of lung tumours and mediastinal lymph nodes adjacent to the oesophagus.1 While a percutaneous needle biopsy could have been performed to confirm left atrial invasion, EUS-B-FNA allowed for minimally invasive and simultaneous diagnosis and evaluation of the degree of invasion by echocardiography, which resulted in prompt initiation of chemotherapy. Thus, EUS-B-FNA may be useful for evaluating and diagnosing tumours with cardiac invasion.²

AUTHOR CONTRIBUTION

Conceptualization: Toshiyuki Sumi. Data curation: Yusuke Tanaka, Haruhiko Michimata and Daiki Nagayama. Formal analysis: Yoshiko Keira and Hiroki Watanabe. Investigation: Yoshiko Keira and Yuichi Yamada. Roles/Writing – original draft: Toshiyuki Sumi. Writing – review & editing: Hirofumi Chiba.

ACKNOWLEDGMENT

The authors thank Editage (www.editage.jp) for English language editing.

CONFLICT OF INTEREST

None declared.

DATA AVAILABILITY STATEMENT

Data sharing not applicable to this article as no datasets were generated or analysed during the current study.

ETHICS STATEMENT

The authors declare that appropriate written informed consent was obtained for the publication of this manuscript and accompanying images.

ORCID

Toshiyuki Sumi https://orcid.org/0000-0002-2540-5878

REFERENCES

- Kuijvenhoven JC, Leoncini F, Crombag LC, Spijker R, Bonta PI, Korevaar DA, et al. Endobronchial ultrasound for the diagnosis of centrally located lung tumors: a systematic review and meta-analysis. Respiration. 2020;99:441–50. https://doi.org/10.1159/000500363
- Martinez HA, Kuijvenhoven JC, Annema JT. Intracardiac EUS-B-guided FNA for diagnosing cardiac tumors. Respiration. 2021;100: 918–22. https://doi.org/10.1159/000516504

How to cite this article: Nagayama D, Sumi T, Keira Y, Tanaka Y, Michimata H, Koshino Y, et al. Diffuse large B-cell lymphoma with cardiac invasion diagnosed using transesophageal ultrasound-guided bronchoscopic aspiration. Respirology Case Reports. 2022;10:e01022. https://doi.org/10.1002/rcr2.1022