Endoscopic ultrasound-guided radiofrequency ablation for solid pseudopapillary neoplasm of the pancreas

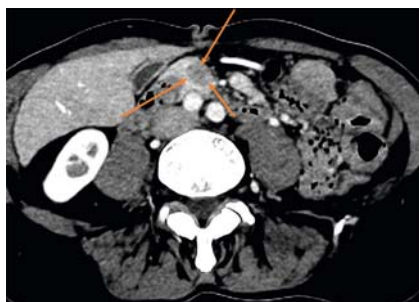

► **Fig. 1** Computed tomography scan showing hypodense pancreatic head lesion (red arrow).

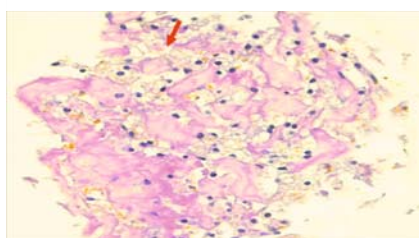

► **Fig. 3** Biopsy showing inflammatory and necrotic cells not stained for beta-catenin (red arrow).

A solid pseudopapillary neoplasm (SPN) is considered a low-grade malignant neoplasm, more often composed of both solid and cystic components with pseudopapillary areas but predominantly solid in 15% of cases [1]. It is estimated to account for 1% to 3% of all pancreatic tumors [2]. Immunostaining of SPNs for beta-catenin is specific [3]. The natural history of these lesions is unknown, but the malignant potential is demonstrated especially in large lesions. The gold standard therapy is surgical resection. Nonetheless, an alternative such as endoscopic ultrasound-guided radiofrequency ablation (EUS-RFA), which is less invasive [4], should be discussed, especially for young patients with small lesions [5]. All cases of SPN seen and treated with EUS-RFA between 2018 and 2020 were reviewed (IRB 00010835).



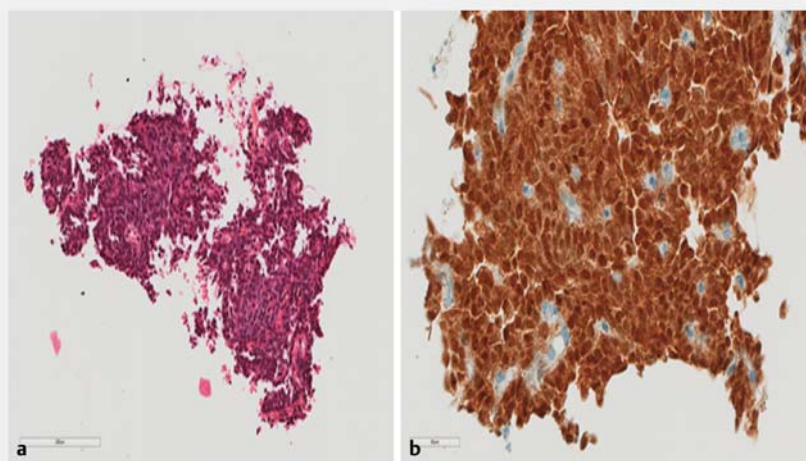

► **Fig. 2** a Biopsy showing monomorphic cells on histology. b Cells are positively stained for beta-catenin.



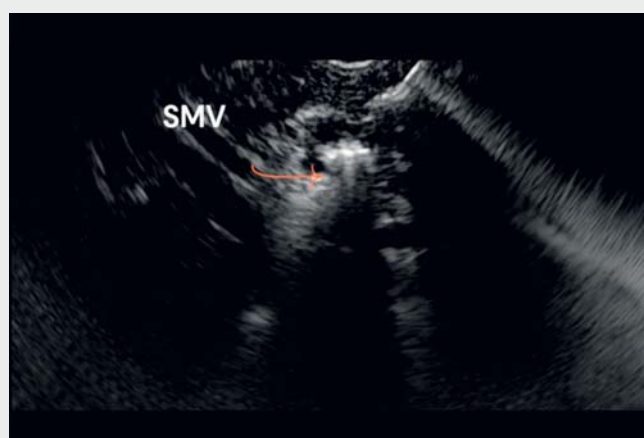

► **Video 1** Endoscopic ultrasound-guided radiofrequency ablation for solid pseudopapillary neoplasm of the pancreas.

Herein, we report on three women, ages 26, 27, and 63, who had pancreatic head lesions (19, 11, and 20 mm, respectively). The case of the 63-year-old woman is described (► **Fig. 1**). EUS fine needle biopsy (FNB) diagnosed an SPN (► **Fig. 2 a,b**). ► **Video 1** demonstrates the initial appearance of the lesion in B mode and

contrast harmonic mode. The procedure was successfully performed (four shots) with no remaining vascularization in contrast harmonic mode after RFA. At the 3-month follow-up, EUS evidenced hyperechoic nonvascularized necrotic tissue (► **Fig. 3**). No remaining lesion was seen on magnetic resonance imag-

ing (MRI), computed tomography (CT), and EUS at 1 and 2 years.

For the two other cases, one and two RFA sessions were respectively required to completely destroy the lesions. EUS-RFA procedures were uneventful with no post-procedural adverse events. No recurrence was noted at the 24-month follow-up. This treatment option should be considered in patients unfit for pancreatic surgery and could be discussed for small lesions ≤ 2 cm.

Endoscopy_UCTN_Code_TTT_1AS_2AD

Competing interests

Bertrand Napoleon is giving teaching sessions for TaeWong company.

Antoine Coupier: Nothing to disclose

Tawfik Khoury: Nothing to disclose

Rodica Gincul: Nothing to disclose

Fabien Fumex: Nothing to disclose

Andrea Lisotti: Nothing to disclose

Sarah Leblanc: Nothing to disclose

The authors

Antoine Coupier¹, Tawfik Khoury^{1,2}, Rodica Gincul¹, Fabien Fumex¹, Andrea Lisotti³  , Sarah Leblanc¹, Bertrand Napoléon¹

1 Department of Gastroenterology, Hôpital privé Jean Mermoz, Ramsay Santé, Lyon, France

2 Galilee Medical Center, Gastroenterology, Nahariya, Israel, Azrieli Faculty of Medicine, Bar-Ilan University, Safed, Israel

3 Gastroenterology Unit, Hospital of Imola, University of Bologna, Bologna, Italy

Corresponding author

Bertrand Napoléon, MD

Department of Gastroenterology, Hôpital privé Jean Mermoz Ramsay Santé, 55 Avenue J Mermoz 69008 Lyon, France
Fax: +33-478-742655
dr.napoleon@wanadoo.fr

References

- [1] Karsenti D, Caillol F, Chaput U et al. Safety of endoscopic ultrasound-guided fine-needle aspiration for pancreatic solid pseudopapillary neoplasm before surgical resection: A European multicenter registry-based study on 149 patients. *Pancreas* 2020; 49: 34–38
- [2] Sacco Casamassima MG, Gause CD, Goldstein SD et al. Pancreatic surgery for tumors in children and adolescents. *Pediatr Surg Int* 2016; 32: 779–788
- [3] Kim EK, Jang M, Park M et al. LEF1, TFE3, and AR are putative diagnostic markers of solid pseudopapillary neoplasms. *Oncotarget* 2017; 8: 93404–93413
- [4] Napoleon B, Lisotti A, Caillol F et al. Risk factors for endoscopic ultrasound-guided radiofrequency ablation adverse events in patients with pancreatic neoplasms: a large national French study (RAFPAN study). *Gastrointest Endosc* 2023. doi:10.1016/j.gie.2023.04.003
- [5] Salvia R, Bassi C, Festa L et al. Clinical and biological behavior of pancreatic solid pseudopapillary tumors: report on 31 consecutive patients. *J Surg Oncol* 2007; 95: 304–310

Bibliography

Endoscopy 2023; 55: E951–E952

DOI 10.1055/a-2127-4890

ISSN 0013-726X

© 2023. The Author(s).

This is an open access article published by Thieme under the terms of the Creative Commons Attribution License, permitting unrestricted use, distribution, and reproduction so long as the original work is properly cited.

(<https://creativecommons.org/licenses/by/4.0/>)

Georg Thieme Verlag KG, Rüdigerstraße 14, 70469 Stuttgart, Germany



ENDOSCOPY E-VIDEOS

<https://eref.thieme.de/e-videos>



E-Videos is an open access online section of the journal *Endoscopy*, reporting on interesting cases

and new techniques in gastroenterological endoscopy. All papers include a high-quality video and are published with a Creative Commons CC-BY license. *Endoscopy E-Videos* qualify for HINARI discounts and waivers and eligibility is automatically checked during the submission process. We grant 100% waivers to articles whose corresponding authors are based in Group A countries and 50% waivers to those who are based in Group B countries as classified by Research4Life (see: <https://www.research4life.org/access/eligibility/>).

This section has its own submission website at

<https://mc.manuscriptcentral.com/e-videos>