

CLINICAL AND SYSTEMATIC REVIEWS

Diversity of Precursor Lesions For Pancreatic Cancer: The Genetics and Biology of Intraductal Papillary Mucinous Neoplasm

Krushna C. Patra, PhD¹, Nabeel Bardeesy, PhD¹ and Yusuke Mizukami, MD, PhD^{1,2}

Pancreatic ductal adenocarcinoma (PDA), one of the most lethal cancers worldwide, is associated with two main types of morphologically distinct precursors—pancreatic intraepithelial neoplasia (PanIN) and intraductal papillary mucinous neoplasm (IPMN). Although the progression of PanIN into invasive cancer has been well characterized, there remains an urgent need to understand the biology of IPMNs, which are larger radiographically detectable cystic tumors. IPMNs comprise a number of subtypes with heterogeneous histopathologic and clinical features. Although frequently remaining benign, a significant proportion exhibits malignant progression. Unfortunately, there are presently no accurate prognosticators for assessing cancer risk in individuals with IPMN. Moreover, the fundamental mechanisms differentiating PanIN and IPMN remain largely obscure, as do those that distinguish IPMN subtypes. Recent studies, however, have identified distinct genetic profiles between PanIN and IPMN, providing a framework to better understand the diversity of the precursors for PDA. Here, we review the clinical, biological, and genetic properties of IPMN and discuss various models for progression of these tumors to invasive PDA.

Clinical and Translational Gastroenterology (2017) 8, e86; doi:10.1038/ctg.2017.3; published online 6 April 2017

Subject Category: Clinical Review

OVERVIEW

Pancreatic ductal adenocarcinoma (PDA) is among the most aggressive cancer types, with surgery offering the only possibility of cure for early stage tumors, and with only a modest response to current chemotherapeutics. At present, there are no reliable methods for early PDA detection, nor is there a comprehensive classification system that links PDA subtypes to specific pharmacological vulnerabilities.^{1–3} PDA is associated with several distinct precursor lesions that likely impact disease biology, efficacy of therapy, and prognosis. These include pancreatic intraepithelial neoplasia (PanIN), intraductal papillary mucinous neoplasm (IPMN), and mucinous cystic neoplasm (MCN).⁴ The stepwise progression of microscopic PanIN lesions to invasive PDA has been well characterized (for reviews, see refs 5–7). MCN are relatively rare, slow growing cystic tumors, arising primarily in women, and their potential for progression to PDA remains uncertain (reviewed in refs 8,9). IPMNs are more common cystic tumors, that are being increasingly appreciated as important PDA precursors, and have overlapping, but distinct genetic alterations as compared with PanINs (**Figure 1**).^{10,11} Here we focus on IPMNs and the relationship of this tumor type to PanIN and to invasive cancer.^{10,11}

Although the overall incidence of IPMN is not known, the frequency of the disease diagnosis is increasing.¹² As the

disease has become more well characterized, the diagnostic criteria for IPMN have been refined,¹³ highlighting the diversity of PDA precursors.¹⁴ Many patients with IPMN are asymptomatic, and these tumors typically do not progress rapidly;¹⁵ however, the presence of IPMN may result in other complications such as abdominal pain, pancreatitis, and jaundice.^{14,16} Moreover, IPMNs comprise a heterogeneous group of tumors with a wide range of grades and histotypes. These tumors have variable prognosis including subsets with unequivocal malignant potential. Therefore, physicians need to categorize the tumors based on symptoms, imaging modalities, and cytological findings to predict the risk of progression to invasive disease (see review on guidelines defined by International Association of Pancreatology (IAP) and European Study Group on Cystic Tumors of the Pancreas).^{14,16} Given the increasing number of benign cases identified by advanced imaging modalities, the incidence of the tumors associated with invasive carcinoma is low (~10%). Among surgically resected cases (histologically proven IPMN), the frequency of invasive tumors is found to be approximately 30%. Notably, IPMN patients with “high-risk stigmata” defined by IAP guidelines have a 5-year risk of PDA development of approximately 50%.¹⁷ Another property of this tumor type is its multifocal nature and the appearance of recurrences distant from the resection margin.^{18–20} It is not clear at the time whether these features reflect the presence of a field defect,

¹Massachusetts General Hospital Cancer Center and Harvard Medical School, Boston, Massachusetts, USA and ²Center for Clinical and Biomedical Research, Sapporo Higashi Tokushukai Hospital, Sapporo, Hokkaido, Japan

Correspondence: Yusuke Mizukami, MD, PhD, Division of Cancer Research, Center for Clinical and Biomedical Research, Sapporo Higashi Tokushukai Hospital, 3-1, North-33, East-14, Higashi-Ku, Sapporo, Hokkaido 065-0033, Japan. E-mail: ymizu_ccbr@tohtoku.jp or ymizukami@mgh.harvard.edu

Received 23 July 2016; accepted 3 January 2017

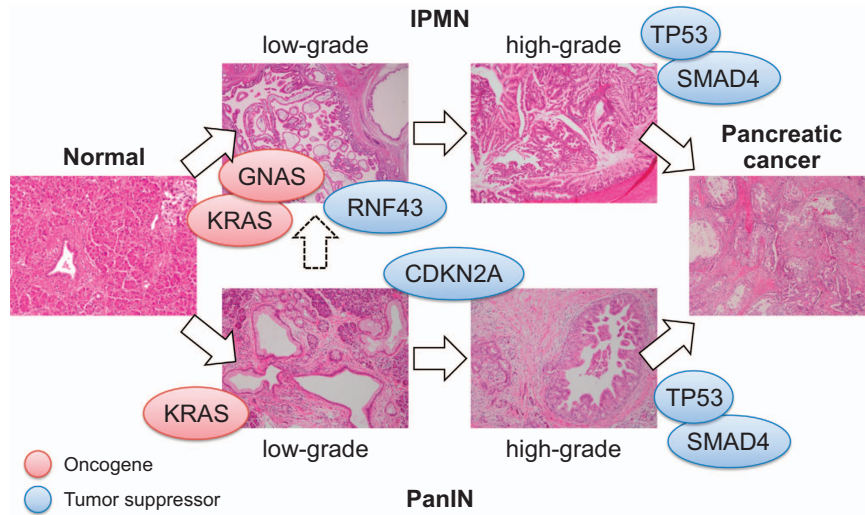

Figure 1 Precursors of pancreatic cancer. Pancreatic ductal adenocarcinoma (PDA) can arise from the progression of IPMN (top) or PanIN (bottom). It is not known whether early IPMNs (incipient IPMN) originate from low-grade PanIN, or develop independently from normal pancreatic ducts or other pancreatic cell lineages. Red and blue circles indicate oncogenes and tumor-suppressor genes, respectively. The precise timing of *RNF43* mutations and the order of *GNAS* and *KRAS* mutations have not been fully established. IPMN, intraductal papillary mucinous neoplasm; PanIN, pancreatic intraepithelial neoplasia.

Table 1 Major subtype of IPMN and their characteristics

| Histologic subtype | Frequency | Morphologic subtype | Genetics ^a | | | Immunostaining markers | Progression to invasion | Type of associated adenocarcinoma |
|--------------------|-----------|---------------------|-----------------------|-------------|--------------|------------------------------|-------------------------|-----------------------------------|
| | | | <i>KRAS</i> | <i>GNAS</i> | <i>RNF43</i> | | | |
| Gastric type | 60–70% | MD << BD | 53–87% | 39–65% | ? | Muc1–, Muc2–, Muc5AC+, Muc6+ | Low | Tubular ≅ classic PDA? |
| Intestinal type | 30–40% | MD >> BD | 40–46% | 48–83% | ? | Muc1–, Muc2+, Muc5AC+, Muc6– | High | Colloid |
| Overall | (100%) | MD < BD | 41–79% | 41–75% | 14–75% | | | |

BD, branch-duct type; MD, main-duct type.
^a% of case with mutation.

migration of the neoplastic cells, or the initiation of multiple independent lesions.

Currently, the surgical removal of IPMN remains the best option for cure, but this also can be associated with significant morbidity and mortality.¹⁰ Moreover, recurrence arises in 1.3%–8% and 46%–67% of resected patients with noninvasive IPMNs and invasive carcinomas associated with IPMN, respectively.^{21–23} At present, there are no objective criteria—other than broad morphologic features—for guiding whether patients diagnosed with IPMN should undergo surgical interventions.^{10,14} Furthermore, there is still a debate regarding the appropriate guidelines for the management of asymptomatic pancreatic cysts.²⁴

Therefore, the current challenges in the field include the need to better understand the tumor biology of IPMN subtypes and to assemble a detailed registry of IPMN patients that provides a complete population view of disease progression.²⁵ Studying the influence of gene mutations and the associated pathways on IPMN development and malignant potential will enable better clinical decisions (e.g., surgery vs. monitoring). Finally, defining the molecular signatures of PDAs that arise from IPMNs may unveil more effective and specific therapeutic approaches for this subset of PDA patients.

DIVERSITY OF PRECURSOR LESIONS FOR PANCREATIC CANCER

PanINs are microscopic lesions, whereas IPMNs are larger and can be detected radiographically. Histologically, IPMNs are characterized by intraluminal mucin and papillary growth. These phenotypes are also seen in PanINs, but are less pronounced. The definitions of these lesions are partially based on size, with PanINs considered as microscopic lesions typically < 5 mm in size and IPMNs as grossly visible masses usually > 10 mm in size. At the microscopic level, there is a “gray area” presented by intermediate sized lesions (between 5 and 10 mm) for which pathologists have recently proposed the term “incipient IPMN”.^{26–28} Overall, the considerable overlap between PanINs and early IPMNs is one of the key issues of debate at present in the clinical community. For example, it remains unclear whether lesions fated to become IPMN arise *de novo* or whether IPMN arise from early PanIN lesions, or whether both scenarios exist.

IPMNs involve the main pancreatic duct (main-duct type), its side branch (branch-duct type), or both (mixed type). There are significant differences in biological behavior depending on the anatomic involvement: the main-duct type has highest risk of

malignant progression, followed by the mixed-type IPMN and branch-duct lesions. However, there are no clear molecular differences that distinguish the anatomical types.²⁹

Fully formed IPMNs can be classified into multiple subtypes (i.e., gastric, intestinal, pancreatobiliary, and oncocytic) according to well-characterized histopathologic features.^{30,31} The two most common histologic subtypes, gastric and intestinal, have distinct locations and mucin profiles (**Table 1**). Gastric-type IPMNs are usually associated with branch duct lesions, whereas the intestinal type typically involves the main pancreatic duct. Regions with intestinal or pancreatobiliary histology can often be observed mixed with gastric-type IPMN, and therefore may represent transitional disease.³² It should also be noted that in the current criteria gastric-type IPMN are histologically defined as lesions with “basally located nuclei”.³³ Therefore, by definition, this subtype tends to have lower grade dysplasia. On the other hand, “complex papillae” and “enlarged hyperchromatic nuclei” are included in the criteria for pancreatobiliary IPMN, restricting this subtype to severely dysplastic lesions. Hence, although the subtype classification is a significant predictor of survival,³⁴ this may simply reflect distinct histological grades. Finally, the oncocytic subtype is a rare variant, characterized by complex (arborizing) papillae lined by multilayers of cuboidal cells with large nuclei and abundant mitochondria.³² These tumors are mostly associated with the main duct and are characterized by frequent high-grade dysplasia and/or invasion. However, the prognosis for these patients is better than that for invasive tumors associated with the other IPMN subtypes (see IPMN progression section below).³⁵ Overall, this complexity highlights the need for the more detailed study of the molecular underpinnings and natural history of these heterogeneous tumors.

GENETICS OF PDA AND IPMN

KRAS and other key mutations implicated in pancreatic cancer. The classic route to PDA, as established by studies of human specimens and by the development of genetically engineered mouse models (GEMMs), involves the early acquisition of *KRAS* mutations resulting in the development of PanIN that have low malignant potential (**Figure 1**).^{36,37} *KRAS* is mutated in the great majority of PDA, and this genetic event has been identified at earliest stages of PanINs.²⁸ Approximately 80–95% of PDA patients have major hot spot mutations at *KRAS* codon 12 (G12D, G12V, and G12R) or other less frequent variants at codons 13, 61, and 146.^{2,38} There is emerging evidence suggesting that there may be differences in the biologic/clinical impact of these various mutant alleles, with potential differential effects on resistance to apoptosis,³⁹ metastatic efficiency,⁴⁰ and patient survival.³⁸ Further functional studies using cellular and *in vivo* models will be required to answer how different *KRAS* variants potentially regulate unique oncogenic functions.

Mutant *KRAS*-expressing PanIN undergo progression to higher grade PanIN lesions and to invasive PDA upon subsequent acquisition of inactivating mutations in tumor-suppressor genes such as *CDKN2A* and/or *TP53* (and frequently *SMAD4*).^{41–45} Multiple other recurrent mutations

have been identified in PDA, most notably in chromatin regulators (e.g., ARID1A and KDM6A),^{3,38} although the timing of such mutations and their roles in disease pathogenesis remain under study.

IPMN-associated genetic alterations. Recent in depth sequencing studies have revealed a recurrent set of mutations that define IPMN and distinguish these tumors genetically from PanIN lesions. The data also reveal that the gastric, pancreatobiliary, and intestinal subtypes of IPMN have overlapping mutational spectra whereas oncocytic IPMN are distinct and will be discussed separately at the end of the following section.

GNAS as a key IPMN oncogene. The discovery of oncogenic *GNAS* mutations in IPMNs provides an opening for the elucidation of molecular mechanisms driving IPMN and IPMN-related PDAs.^{46,47} *GNAS* encodes the G-protein alpha stimulatory subunit of heterotrimeric G proteins.⁴⁸ Somatic *GNAS* mutations are found in each major IPMN subtype, with highest frequency in intestinal-type tumors⁴⁹ (**Table 1**). Notably, increased risk of IPMN has been described in McCune-Albright syndrome, which is caused by post-zygotic mosaic autosomal dominant activating mutations of *GNAS*.^{50,51} Oncogenic *GNAS* has also been identified in other tumor types including those from the pituitary, liver, and colon.^{52–54}

Catalogs of somatic mutations in the earliest stage of PanINs demonstrated *GNAS* mutation albeit with low frequency, either occurring alone or in combination with oncogenic *KRAS*,²⁸ suggesting a biological overlap between PanIN and IPMN. Although these pathways have yet to be examined in depth in IPMN, some insights can be gleaned from studies in other contexts. Although wild-type *GNAS* cycles between its inactive GDP bound form and its active GTP bound form in response upstream activation of associated G-protein-coupled receptors, oncogenic *GNAS* (typically R201C and R201H mutations in IPMN) is constitutively activated.⁵⁵ In turn, active *GNAS* stimulates adenylyl cyclase, leading to elevated synthesis of the second messenger, cyclic AMP (cAMP). cAMP acts through multiple effectors including activating protein kinase A (PKA), and EPAC1 and 2, which are nucleotide exchange factors for the Rap subfamily of RAS-like small GTPases, as well as regulating the opening of cyclic nucleotide-gated ion channels (**Figure 2a**).

The pathways relevant to pancreatic tumorigenesis have not been established. However, both PKA and EPAC1/2 have been implicated in many cancer relevant processes.^{56,57} For example, PKA can activate the MAP-kinase pathway in some cell types and has central roles in controlling cell metabolism in many tissues.^{58,59} In addition, EPAC1 and 2 have important functions in the control of cell adhesion and migration in multiple contexts.^{57,60,61} cAMP has been shown to induce mucin secretion that is dependent on PKA in some cell types,^{62–64} which potentially accounts for the characteristic mucinous phenotype of IPMN. Interestingly, *GNAS* also has a tissue-specific tumor-suppressor function relating to a role of *GNAS*–PKA signaling in inactivation of the GLI and YAP oncogenic transcriptional regulators.^{65,66} Therefore, it will be of significant importance to not only determine the critical downstream program for *GNAS*-mediated tumorigenesis but

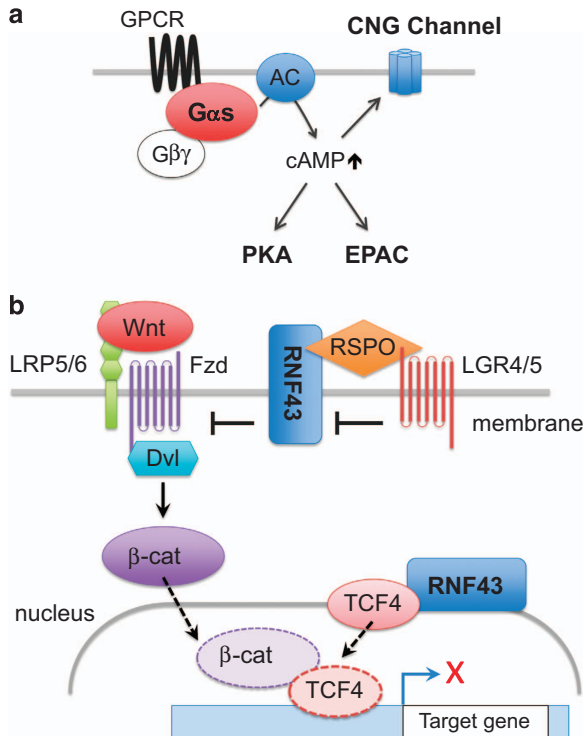

Figure 2 Signaling pathways controlling IPMN and associated PDA. (a) Mutant *GNAS* (encoding the $G\alpha_s$ protein) constitutively activates Adenylyl cyclase (AC), leading to generation of cyclic AMP (cAMP) and consequent induction of diverse intracellular signaling pathways. Effectors of cAMP include protein kinase A (PKA), exchange protein directly activated by cAMP (EPAC1 and EPAC2) and cyclic nucleotide-gated (CNG) channels. The relevant pathways mediating the oncogenic functions of mutant *GNAS* in pancreatic tumorigenesis have not been elucidated. (b) *RNF43* is a transmembrane E3 ubiquitin ligase that inhibits Wnt/ β -catenin signaling by reducing the level of Frizzled receptors (Fzd). *RNF43* has also been suggested to localize to the nuclear envelope where it inactivates Tcf4, a transcription factor that cooperates with β -catenin to induce Wnt target genes. Therefore, loss-of-function mutations in *RNF43* can enhance Wnt signaling. $G\alpha_s$, G-protein alpha stimulatory subunit; IPMN, intraductal papillary mucinous neoplasm; PDA, pancreatic ductal adenocarcinoma.

also to understand this dichotomy between oncogenic and tumor suppressive functions. Another key clinically relevant question is to address to what extent mutant *GNAS* supports the maintenance of established IPMN or resulting PDA. This will indicate whether *GNAS* or its downstream effectors may be potential therapeutic targets. In this regard, as a mutated GTPase, oncogenic *GNAS* poses similar challenges to drug development as does activated *KRAS*, and thus, deciphering its key downstream pathways would be of central importance.

Loss of function of *RNF43* in cystic pancreatic cancers. Loss of function *RNF43* mutations have recently been found in IPMN and mucinous cystic neoplasm.^{46,47} Although such mutations were first reported in high-grade IPMN,⁶⁷ it is now clear that they are also present in low-grade tumors.^{68,69} Moreover, subsequent studies have indicated that inactivation of *RNF43* is not unique to the cystic pancreatic neoplasms and associated PDA, but can also be found in classic PDA.^{3,38,70} Other cancer types exhibiting frequent *RNF43* mutations include colorectal and endometrial cancers.⁷¹

The *RNF43* gene encodes a transmembrane E3 ubiquitin ligase that can antagonize Wnt signaling via internalization and turnover of low-density lipoprotein receptor-related protein 5 (LRP5) and LRP6, which are Wnt ligand co-receptors.^{71–73} The binding of Wnt ligands to Frizzled receptors (FZD) and the LRP5/LRP6 co-receptors activates canonical WNT signaling via the stabilization of β -catenin (Figure 2b). *RNF43* and its related protein *ZNRF3* are β -catenin target genes, and hence serve as negative feedback regulators to limit Wnt signaling by inducing the ubiquitinylation and lysosomal degradation of FZD receptors.^{72,73} The negative regulatory function of *RNF43* is blocked when R-spondin, a Wnt signaling enhancer, binds to LGR4 or LGR5; the R-spondin-LGR4/LGR5 complex then sequesters *RNF43*, thereby preventing it from interfering with Wnt activity. Another model has suggested that *RNF43* inhibits Wnt signaling downstream of the Wnt receptors, acting to sequester the T-cell factor 4 (TCF4) transcription factor, a binding partner of β -catenin in the regulation of target genes.⁷⁴ Taken together, both models predict that loss-of-function mutations in *RNF43* confer Wnt activation. Notably, studies of PDA cell lines harboring *RNF43* loss-of-function mutations exhibit heightened sensitivity to pharmacologic inhibition of the Wnt-specific acyltransferase, porcupine, which is required for Wnt ligand secretion.^{70,75} These data suggest a clinical path forward to treat *RNF43* mutant tumors with porcupine inhibitors, such as the Novartis drug, LGK974, that is presently in clinical trials. It will also be interesting to determine whether *RNF43* regulates additional pathways. In this regard, *in vitro* studies have suggested that *RNF43* inactivation dampens the ATR/ATM-mediated DNA damage response pathway, which may involve Wnt-dependent or -independent mechanisms.⁷⁶

Other tumor-suppressor genes potentially involved in IPMN tumorigenesis. Mutations in *TP53*, *CDKN2A*, and *SMAD4* also found in IPMN, particularly in high-grade lesions, and are candidate regulator of the malignant progression of these tumors to PDA (Figure 1 and Table 1).^{68,77–79} A number of other molecular alterations have been associated with IPMN. A subset of these tumors shows inactivating mutation or deletion of *STK11* (LKB1), and patients with heterozygous germline LKB1 mutations (i.e., Peutz–Jeghers syndrome patients) show elevated incidence of IPMN.⁸⁰ The LKB1 tumor suppressor encodes a serine–threonine kinase that is central to the control of cellular energy metabolism. Another pathway that is recurrently altered in pancreatic cancers involves the SWI/SNF chromatin remodeling complex, including mutations in *ARID1A*, *ARID1B*, *PBRM1*, *SMARCA2*, and *SMARCA4*.^{38,81} Although mutations in components of SWI/SNF complex have not been specifically observed in IPMNs, expression of *SMARCA4* (*BRG1*) is downregulated in some of these tumors.⁸² Both LKB1 and BRG1 have been proposed to suppress Wnt signaling,^{83,84} suggesting that intersection between *RNF43* and these pathways may be associated with IPMN pathogenesis. The patterns in which tumor-suppressor genes are impaired may be tightly linked to unique phenotypes of the tumor, pharmacologic vulnerabilities, and outcome.^{38,70}

Genetic features of oncocytic IPMN. The genetics of oncocytic IPMN have been subject to less study than the other IPMN subtypes. Nevertheless, it appears clear that oncocytic IPMNs are distinct. Targeted sequencing of a panel of 300 cancer genes in nine histologically typical oncocytic IPMNs failed to identify mutations in *KRAS* and *GNAS*, and an *RNF43* mutations was seen in only a single case.⁸⁵ A number of variants in other genes were found, although the clear identification of the key mutations underlying this IPMN subtype will require sequencing a larger number of tumors and possibly a broader set of genes. Immunohistochemical analysis of a series of markers reinforces the molecular differences between oncocytic tumors and the other IPMN subtypes.⁸⁶

IPMN PROGRESSION

Approximately 20–30% of surgically resected IPMN patients are found to have invasive cancer.^{34,87} These invasive cancers are likely to arise through multiple distinct routes (**Figure 3**). First, IPMN can directly progress to two types of malignant tumor, colloid carcinoma, which is an atypical variant of PDA (~3% of total PDAs), and tubular carcinoma (~7% of total PDA diagnoses overall).^{34,88,89,90} The direct evolution from IPMN to invasive carcinoma can be demonstrated histologically by documentation of transitions between high-grade and invasive PDA, however, there are cases where the possibility of collision between noninvasive and invasive lesion. Genetic approach is useful to clarify the origin of each tumor compartment if they are intimate by showing shared mutational signatures (e.g., common *KRAS* and *GNAS* mutations).^{88,91} Tubular carcinoma is histologically indistinguishable from “classic” PDA (i.e., PDA not associated with cystic tumors), and these tumors are thought to be mainly derived from gastric- and pancreatobiliary-type IPMNs.^{34,87,88} Although some studies have indicated that the outcomes for tubular carcinoma have a more favorable diagnosis than classic PDA, this reflect earlier diagnosis.⁸⁹ Notably, invasive tubular carcinomas result in significantly worse patient outcomes than colloid carcinoma.³⁴

Colloid carcinoma, the second type of invasive cancer associated with IPMN, is highly distinctive, characterized by extensive stromal pools of acellular mucin with floating tumor cells and more favorable survival.⁹⁰ Pathologic analysis indicates that colloid carcinoma originates from intestinal subtype IPMN, which is supported by genetic data showing common driver mutations in adjacent noninvasive and invasive lesions.^{46,88} Despite the documentation of accumulating genetic alterations in the low-grade to advanced disease sequence in some cases (**Figures 1 and 3**, and see below), the histologic progression of colloid carcinoma remains to be fully defined. It should be noted that, in this more indolent type of IPMN-associated adenocarcinoma, recurrence of the IPMN can be seen, even years after the initial diagnosis.^{34,92}

Another subset of invasive cancers resembling “classic PDA” occurring in IPMN patients may be derived from independent neoplastic lesions rather than from direct progression of index IPMN lesions.⁸⁹ The view that these tumors, sometimes referred to as “concurrent *de novo* PDAs”, arise as clonally distinct lesions is based on the observation

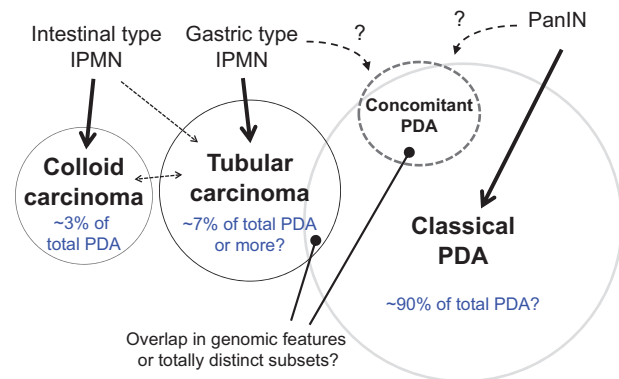

Figure 3 PDA subtypes and their precursors. Pathologic analysis indicates that intestinal-type IPMN can progress directly to an unusual subtype of invasive pancreatic cancer known as colloid carcinoma. In addition, a subset of, typically gastric- (and pancreatobiliary) type, progress to invasive tubular carcinomas, which are histologically indistinguishable from “classic PDA”. The frequency shown is based on the studies on histologically confirmed IPMN-derived carcinomas and classic PDAs reported in the same time period.^{34,88,89,90} Moreover, recent studies demonstrated that about 8–11% of PDA harbor *GNAS* mutations or amplifications,³⁸ (also see TCGA data set, <http://www.cbioportal.org>) and IPMN-derived PDA accounts for ~10% of all PDA resected; therefore, ~90% PDA are considered to originate from PanIN, however, there is significant variability between studies. Thus, this estimate largely depends on institutional definition of PanIN and IPMN. Note that the precise origins of concomitant PDA remain to be fully defined (see text for details). IPMN, intraductal papillary mucinous neoplasm; PanIN, pancreatic intraepithelial neoplasia; PDA, pancreatic ductal adenocarcinoma.

that some patients have PDA that is geographically separate from the IPMN. Such distal cancers have been reported in ~10% of IPMN patients during follow-up (the great majority having gastric-type IPMN⁹³). Multicentric tumor development is one of the hallmarks of IPMNs, leading to the suggestion that IPMN create a field defect, which has a causal role in provoking concurrent PDA. Multicentric IPMN lesions range in size, most commonly >10 mm size and radiographically detectable, but sometimes microscopic and thus PanIN-like. Notably, distinct *KRAS* mutations have been detected in multiple such PanIN-like lesions in pancreata harboring IPMN, consistent with field cancerization.^{18,94} The most likely explanation for the “concomitant PDA” is that patients with IPMN often have concurrent PanIN or small gastric-type IPMN lesions that develop into PDA.^{26,93} Supporting data have been described in the literature particularly among patients with a familial susceptibility who have undergone pancreatic resection.^{95,96} To fully understand biologic features of such PDA evolving from either microscopic PanIN lesions or visible gastric-type IPMN lesions, it will be critical to conduct systematic analysis of the signature IPMN gene mutations (*GNAS* and *RNF43*) in the histologically distinct precursor lesions. Overall, the models for the pathogenesis of “concurrent PDA” are largely conjectural, and are a further stimulus to study IPMN progression experimentally.

More broadly, it is critical to identify the core machinery by which an apparently indolent IPMN is transformed into an aggressive carcinoma. In this respect, the temporal order of the different genetic mutations in IPMN is an important area in need of investigation, which can be addressed using both refined genetic analysis and genetically engineered mouse models. Such studies will provide new insight into IPMN

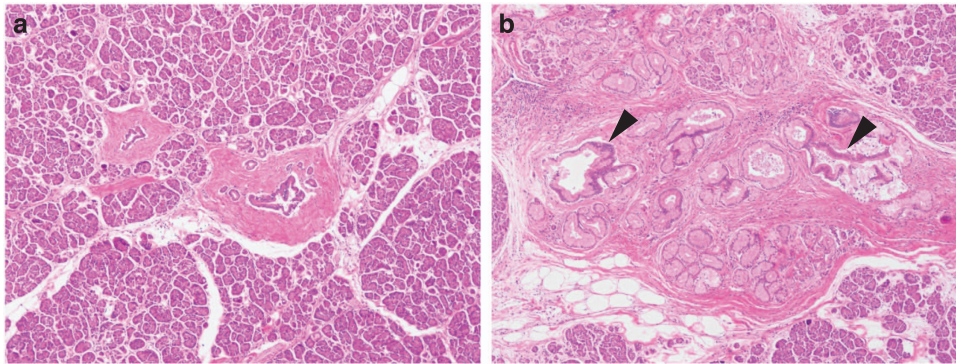

Figure 4 Human PanINs observed in resected specimens of PDA. Classic PDAs are often accompanied by multiple PanIN-like lesions, with varying grade and morphology. The presence of these microscopic lesions have been the subject of investigation as potentially predicting post-surgery recurrence. Such lesions may include early IPMNs, as some have been reported to harbor *GNAS* mutations (see refs 31,48). There are two patterns of morphology. (a) Solitary PanINs observed in normal pancreatic tissue (acinar compartment without pancreatitis) apart from PDA. (b) PanINs (arrowheads) associated with acinar-to-ductal metaplasia (ADM). This pattern is more frequently seen in IPMN patients. IPMN, intraductal papillary mucinous neoplasm; PanIN, pancreatic intraepithelial neoplasia; PDA, pancreatic ductal adenocarcinoma.

pathogenesis, potentially offering a framework for patient management and informing novel therapeutic strategies for subsets of PDA patients. Finally, it is important to determine whether invasive cancers associated with IPMN are indeed distinct from “classic” PDA in terms of underlying molecular circuitry and therapeutic responsiveness.⁹³

The issues of clonality and field defect are presently under discussion as potentially having more general importance in PDA. Classic PDAs are often accompanied by multiple PanIN-like lesions with diverse grades of atypia in the “normal area” of the resected specimens.^{97,98} These lesions are usually solitary, localized in the normal acinar compartment without pancreatitis. However, PanINs associated with regions of acinar-to-ductal metaplasia (ADM; see below for discussion of these lesions) can also be seen (**Figure 4**). The value of these lesions as a prognostic factor in postoperative recurrence of patients with PDAs has been controversial.^{26,98–100} It has been shown that the presence of PanINs in the pancreatic transection margin does not influence outcome in patients with R0 resected PDA.¹⁰¹ In addition, the presence of incidentally discovered PanINs found in patients who underwent pancreatectomy for non-PDA did not result in an appreciable cancer risk in the pancreatic remnant after short-term follow-up (median 3.7 years).¹⁰² Nevertheless, such satellite lesions have been proposed by some investigators to be either early sub-clones of the associated PDA or independent clones reflecting a field defect.^{26,97,103} To better understand these lesions, it will be necessary to conduct careful analysis by immunostaining for TP53 and SMAD4 and sequencing various PDA/IPMN oncogenes and tumor suppressors.^{28,103} In addition, considering the fact that even individuals with non-IPMN pancreatic cysts have higher risk of developing PDA,¹⁰⁴ the definitions of precursor lesions for human PDA will need to be carefully re-considered at the molecular level.

IMAGING OF HIGH-GRADE IPMN AND ASSOCIATED INVASIVE FOCI

Features detected by imaging modalities that are predictive of invasive carcinoma with an associated IPMN include

involvement and marked dilatation of the main pancreatic duct, diffuse or multifocal involvement, the presence of a large mural nodule (i.e., solid mass within the cystic tumor), and obstruction of the common bile duct.¹⁴ A number of studies also highlight the presence of large mural nodules as a reliable sign indicative of malignant IPMN.^{105,106} High-resolution imaging tools such as endoscopic ultrasound can visualize fine morphology of the IPMN cyst and related solid components, and the modality is highly recommended to risk-stratify the lesion.^{107–109} Magnetic resonance can provide three-dimensional reconstruction images of the entire pancreatic ductal system, magnetic resonance cholangiopancreatography, rendering it a common diagnostic tool.^{107,110} However, it should be noted that thus far, no imaging techniques have reliably demonstrated a significant capability to distinguish invasive from noninvasive disease.

What then is the first radiologic sign suggestive of high-grade IPMN and early invasion? Such signs would be critical for clinical management. It remains to be determined whether an invasive lesion can originate from mural nodules *per se*. Previous studies have not specifically addressed the localization of the most severely dysplastic lesions in resected IPMN specimens, and it is noteworthy that flat/low-papillary IPMN lesions outside of mural nodules can be potential precursors of invasive carcinoma.¹¹¹ The presence of a mural nodule does correlate with the histological grade of the entire lesion, supporting the notion that massively growing papillary tumors are highly suggestive of malignancy in IPMN.^{105,106} However, we have demonstrated that invasive carcinomas continuously associated with mural nodules were found only in the pancreatobiliary subtype.¹¹¹ By contrast, high-grade dysplasia and invasive carcinoma with components of colloid and tubular carcinoma were observed in the areas apart from mural nodules in the intestinal and gastric type. Therefore, the emergence of invasion from IPMN is not always limited to the mural nodules, and so flat/low-papillary lesions need to be carefully surveyed.^{111,112} To better understand clonal evolution during IPMN progression, systematic evaluation of the molecular signatures in each tumor compartment including both mural nodules and surrounding flat/low-papillary areas

will be necessary. These studies may support the development of novel molecular imaging that allow us to monitor the emergence of invasion at earlier time points.

BIOMARKERS FOR SURVEILLANCE OF IPMN AND STRATEGIES FOR RISK ASSESSMENT

Despite significant advances in the imaging of IPMN during past decades, there are still limitations in discriminating invasive lesions from benign/indolent tumors. Better prediction of histological grades using noninvasive tools is imminently needed for IPMN patients to make appropriate management decisions. One promising approach is monitoring metabolism of the tumor. A prospective study evaluating [F-18] fluorodeoxyglucose–positron emission tomography in the assessment of IPMN malignancy has suggested that this method has a very high diagnostic accuracy as a prognostic factor.^{113,114} However, using fluorodeoxyglucose–positron emission tomography in standard diagnosis is not feasible due to its prohibitive cost. Considering that serum metabolomic analysis offers potential discrimination of PDA from chronic inflammation,¹¹⁵ such an approach can also be utilized as a cut-off tool to distinguish malignant vs. benign IPMNs. Fatty acid synthase, a metabolic enzyme that catalyzes the synthesis of long-chain fatty acids, is expressed at high levels not only in PDA but also in IPMN, and fatty acid synthase expression in IPMNs correlated with histologic grade and with the presence of an associated invasive cancer.¹¹⁶ Other serum metabolite levels are also emerging diagnostic tools for early detection of the PDA and predictors of the prognosis,^{117,118} and may have particular value in the context of inherited disease.¹¹⁹ However, our understanding of tumor cell metabolism during the progression of IPMN has not been well elucidated, in part due to a paucity of human IPMN-derived cell lines.^{120,121} Establishing such materials for research may be vital to characterize IPMN cell metabolism and potentially develop novel diagnostic tests that may capitalize on that knowledge.

Among the currently available techniques, direct tumor sampling by means of endoscopic ultrasound-guided fine needle aspiration is recommended due to its high specificity to predict malignancy.^{122,123} In addition to cytology and CEA levels in cyst fluid, this procedure has some additional benefits that cannot be obtained by other modalities. This approach can provide levels of inflammatory cytokines such as IL-1 β and IL-8 that have significant diagnostic value to identify cysts at a high risk of malignancy.¹²⁴ High-risk/malignant IPMNs and lesions with low-intermediate grade have been reported to be distinguished via ELISA of the cyst fluid using the Das-1 monoclonal antibody, which detects an intestinal epithelial antigen and can recognize premalignant conditions of the upper GI tract.¹²⁵ These new biomarkers may improve our ability to predict patient outcomes. The genetic alterations that are responsible for the initiation and progression of IPMN and PanIN could serve as immediate biomarkers for diagnosis. Indeed, genetic analysis of the cyst fluid utilizing recent sequencing technologies can also offer accurate classification of cystic neoplasms of the pancreas and identify cysts that require surgery.¹²⁶ However, in clinical practice, it is often difficult to obtain sufficient amount of tissue and cyst fluid from

the index IPMN lesion by endoscopic ultrasound–fine needle aspiration and the success rate is largely operator dependent. There are still arguments over the risk for the procedure-associated tumor dissemination,^{127,128} and serial sampling is not feasible as a routine assessment for the tumor grading. In addition, IPMN often presents as a multicentric lesion and even a single cyst can be composed of multiple clones with distinct sets of driver mutations.^{18,79} Thus, the diversity of IPMN clonality may be an obstacle to discrimination between benign and malignant IPMN.

Circulating cell-free DNA (cfDNA) shed from tumors into the blood has been studied for monitoring tumor genetics and offers opportunities to trace the genomic evolution of cancer systematically.¹²⁹ Although the level of cfDNA is generally higher in cancer patients than healthy individuals, specifically detecting the rare fraction of circulating tumor-derived DNA in patient plasma remains a technical challenge. Initial efforts have been made to quantify the circulating tumor-derived DNA in cancer patients using conventional PCR,^{130,131} but the low sensitivity of this approach has limited its feasibility as a routine clinical test. New technologies for quantifying cfDNA are now sensitive enough for reliable application in the clinic.^{132,133} Targeted sequencing of major driver mutations such as *KRAS* and *GNAS* in cfDNA is currently under investigation in Japanese patients who have pancreatic tumors and cysts (UMIN000012810). Given the high sensitivity of droplet digital PCR,¹³³ somatic mutations in plasma cfDNA from patients with localized pancreatic neoplasms, including low-grade IPMNs, can be successfully quantified. Sometimes referred to as liquid biopsy, this approach could provide a powerful molecular test to predict the likelihood of malignancy. By setting an appropriate protocol for clinical tests, serial blood sampling allows physicians to conduct real-time monitoring of tumor genomic alterations (manuscript in preparation). Cancer-derived exosomes in the blood are another intensively studied area, and cell surface markers have been reported to be specifically enriched in cancer cell-derived exosomes.¹³⁴ These technologies may further expand the capabilities of liquid biopsies although large validation studies are required before introduction into the clinic.

MOUSE MODELS OF PANCREATIC CANCER

GEMMs can help dissect the molecular mechanisms underlying progression of pancreatic cancer precursors and specifying different tumor subtypes. Studies in GEMMs indicate that PanINs arise from pancreatic acinar cells that incur *Kras* mutations⁶ and undergo the process of ADM. ADM involves the conversion of acinar cells to those with a morphology and marker profile resembling that of the pancreatic ductal cells. ADM can be transiently induced upon pancreatic injury and may represent acinar de-differentiation, creating a state that is at increased vulnerability to oncogenic transformation. *Kras* mutations appear to fix ADM cells toward a course leading to PanIN lesions, therefore, ADMs has been recognized as the initial lesion in GEMMs for PDA. Although human acinar cells also possess plasticity to trans-differentiate to ductal cells,¹³⁵ it is not known whether human PDA also goes through an ADM stage.¹³⁶ Notably, GEMMs targeting ductal cells with *Kras* and *p53* mutations can also

Table 2 Genes that cooperate with mutant *Kras* to produce an IPMN-like phenotype in GEMMs

| Gene | Function | Genotype of GEMM | Reference |
|---------------------|---|--|----------------------------------|
| <i>Smad4</i> | TGF- β signaling (tumor suppressor) | <i>Pdx1</i> (or <i>Ptf1a</i>)- <i>Cre</i> ; <i>LSL-Kras</i> ^{G12D} ; <i>Smad4</i> ^{lox/lox} | Bardeesy et al. ⁴¹ |
| <i>Tgfa</i> | Growth factor | <i>Pdx1-Cre</i> ; <i>LSL-Kras</i> ^{G12D} ; <i>Ela-Tgfa</i> | Siveke et al. ¹⁴³ |
| <i>Tif1g</i> | TGF- β signaling (tumor suppressor) | <i>Pdx1-Cre</i> ; <i>LSL-Kras</i> ^{G12D} ; <i>Tif1g</i> ^{lox/lox} | Vincent et al. ¹⁴⁰ |
| <i>Smarca4/Brg1</i> | Chromatin remodeling complex (tumor suppressor) | <i>Ptf1a-Cre</i> ; <i>LSL-Kras</i> ^{G12D} ; <i>Brg1</i> ^{lox/lox} | von Figura et al. ¹⁴² |
| <i>Gnas</i> | Guanine nucleotide-binding protein | <i>Ptf1a-Cre</i> ; <i>LSL-Kras</i> ^{G12D} ; <i>Tg(CAG-LSL-GNAS</i> ^{R201H}) | Taki et al. ¹³⁹ |
| <i>Acvr1b</i> | TGF- β signaling (tumor suppressor) | <i>Pdx1-Cre</i> ; <i>LSL-Kras</i> ^{G12D} ; <i>Acvr1b</i> ^{lox/lox} | Qiu et al. ¹⁴¹ |

give rise to PDA, however, these tumors arise without involving clear PanIN precursors.¹³⁷

Several GEMMs of cystic neoplasms of the pancreas have been established (Table 2).^{5,138} Mice with combined activating mutations in *Kras* and *GNAS* develop IPMNs that resemble the human tumors.¹³⁹ As *Kras* mutations alone result in PanINs, this model suggests that mutant *GNAS* may reprogram *Kras*-induced early PanIN into IPMN-like tumors. This model does not appear to undergo progression to PDA, and thus, knockout of *Smad4* in the context of *Kras* activation also promotes the formation of IPMN-like tumors in mice,⁴¹ although mutational inactivation of TGF- β signaling (e.g., mutation of *SMAD4* or *TGFBR*) is not thought to be a major event in the early stages of human IPMN. Knockout of TIF1 gamma (*Tif1y*) and activin A receptor type IB (*Acvr1B*), which are other potential TGF- β pathway components, demonstrated similar IPMN phenotypes.^{140,141} The loss of chromatin regulators *Brg1* is also known to form cystic pancreatic neoplasms that resemble human IPMN via the cooperation with oncogenic *Kras*.¹⁴² This suggests that *Brg1* has an inhibitory role against IPMN tumorigenesis. Expression of the EGF receptor ligand, *Tgf- α* , is also able to synergize with oncogenic *Kras* to promote development of cystic papillary lesions resembling human IPMNs,¹⁴³ consistent with the relevant role of EGFR expression to assess the clinical course of IPMN.¹⁴⁴ It remains to be seen whether loss of *Rnf43* also recapitulates the biology of cystic tumors in GEMMs.

To date, all available GEMMs for IPMN-like tumors have been developed in the context of oncogenic *Kras*, in which ADM-PanINs axis may be directed to cystic and papillary growing phenotype instead of their typical progression with marked desmoplasia. Therefore, it is reasonable to speculate that small PanINs can develop into IPMN depending on the nature of co-existing mutations (such as *GNAS*), although this has not been formally demonstrated in these models, and moreover, there is no clinical evidence showing this transition. IPMNs may have been proposed to originate from the large pancreatic ducts—either the main duct or a large branch duct.¹⁴² However, it is presently unknown whether IPMN may also arise from ADM and whether the differences in cell of origin might contribute to the distinct biology of IPMN and PanIN. To address this question experimentally, it will be interesting to examine cohorts of mice with combinations of mutations in *Kras*, *Gnas*, and *Rnf43* targeted specifically to the acinar cells or ductal cells. Such an effort may provide a new insight regarding the fundamental diversity of the precursor lesions for pancreatic cancer.

CONCLUDING REMARKS AND FUTURE PERSPECTIVES

Over the past several decades, a growing number of studies have contributed to establishing guidelines for the management of IPMN patients.^{14,16} Clinical efforts to gain further insights into the natural history and biology of the IPMN are necessary for a better consensus in the field. An improved risk stratification algorithm needs to be established not only for index IPMN lesions but also for unexpected emergence of concomitant PDA. Mouse models harboring combinations of *Kras*, *Gnas*, and *Rnf43* mutations will be important tools in the functional dissection of the different types of IPMN. Detailed genetic studies in surgical specimens of IPMN-associated “early” PDA based on minute pathological navigation are also greatly needed. In addition, establishment of patient-derived IPMN cell lines (and cell lines from IPMN-originating PDA) is also critical to allow experimental study of the biology of these tumors. Outstanding questions to be addressed include the nature of the core machinery leading specific subtypes of the precursors as well as their cell of origin. In addition, the potential role of a field defect and multicentric precursors and the associated molecular pathways that may influence invasive tumor development are other important issues to be clarified. To ultimately reduce the mortality from PDA, first a more reliable screening strategy based on genetics and molecular signature is necessary to identify individuals with imminent risk. Second, understanding the pathways supporting the growth of invasive cancers associated with IPMN will be critical for the development of more specific and effective therapies. The current dilemma regarding the management of IPMN patients will likely only be overcome through collaboration between clinicians and basic scientists.

CONFLICT OF INTEREST

Guarantor of the article: Yusuke Mizukami, MD, PhD.

Specific author contributions: KCP, NB and YM wrote and edited the manuscript. All the authors have critically reviewed the manuscript. The final version of the manuscript was approved by all the authors.

Financial support: This work was supported by JSPS KAKENHI Grant Number 25461029 and by a Pancreas Research Foundation in Japan to YM and support from the Granara-Skerry Trust, the Linda J. Verville Foundation, the Begg Family, and grants from the NIH (P01 CA117969-07, R01 CA133557-05) to NB. KCP is supported by a post-doctoral fellowship from the Department of Defense, USA (W81XWH-16-1-0285). The authors are Andrew L. Warshaw

Institute for Pancreatic Cancer Research scholars. N.B. is the holder of the Gallagher Chair in Gastrointestinal Cancer Research at the Massachusetts General Hospital, USA.
Potential competing interests: None.

Acknowledgments. We are thankful to members of the Bardeesy Lab, Drs Carlos Fernández-del Castillo (Massachusetts General Hospital), Hiroyuki Maguchi (Teine Keijinkai Hospital), and Hidenori Karasaki (Sapporo Higashi Tokushukai Hospital) for critical reading of the manuscript and helpful discussions. We appreciate Dr Yuko Omori (Teine Keijinkai Hospital) for providing pathology images.

1. Singh A, Greninger P, Rhodes D et al. A gene expression signature associated with "K-Ras addiction" reveals regulators of EMT and tumor cell survival. *Cancer Cell* 2009; **15**: 489–500.
2. Collisson EA, Sadanandam A, Olson P et al. Subtypes of pancreatic ductal adenocarcinoma and their differing responses to therapy. *Nat Med* 2011; **17**: 500–503.
3. Waddell N, Pajic M, Patch AM et al. Whole genomes redefine the mutational landscape of pancreatic cancer. *Nature* 2015; **518**: 495–501.
4. Matthaei H, Schulick RD, Hruban RH et al. Cystic precursors to invasive pancreatic cancer. *Nat Rev Gastroenterol Hepatol* 2011; **8**: 141–150.
5. Bardeesy N, Aguirre AJ, Chu GC et al. Both p16(Ink4a) and the p19(Arf)-p53 pathway constrain progression of pancreatic adenocarcinoma in the mouse. *Proc Natl Acad Sci USA* 2006; **103**: 5947–5952.
6. Kopp JL, von Figura G, Mayes E et al. Identification of Sox9-dependent acinar-to-ductal reprogramming as the principal mechanism for initiation of pancreatic ductal adenocarcinoma. *Cancer Cell* 2012; **22**: 737–750.
7. Morris JPT, Wang SC, Hebrok M. KRAS, Hedgehog, Wnt and the twisted developmental biology of pancreatic ductal adenocarcinoma. *Nat Rev Cancer* 2010; **10**: 683–695.
8. Sakorafas GH, Smyrniotis V, Reid-Lombardo KM et al. Primary pancreatic cystic neoplasms revisited: part II. Mucinous cystic neoplasms. *Surg Oncol* 2011; **20**: e93–101.
9. Yamao K, Yanagisawa A, Takahashi K et al. Clinicopathological features and prognosis of mucinous cystic neoplasm with ovarian-type stroma: a multi-institutional study of the Japan pancreas society. *Pancreas* 2011; **40**: 67–71.
10. Fernandez-del Castillo C, Adsay NV. Intraductal papillary mucinous neoplasms of the pancreas. *Gastroenterology* 2010; **139**: 708–713; 713.e1–2.
11. Maguchi H, Tanno S, Mizuno N et al. Natural history of branch duct intraductal papillary mucinous neoplasms of the pancreas: a multicenter study in Japan. *Pancreas* 2011; **40**: 364–370.
12. Klibansky DA, Reid-Lombardo KM, Gordon SR et al. The clinical relevance of the increasing incidence of intraductal papillary mucinous neoplasm. *Clin Gastroenterol Hepatol* 2012; **10**: 555–558.
13. Obara T, Saitoh Y, Maguchi H et al. Papillary adenoma of the pancreas with excessive mucin secretion. *Pancreas* 1992; **7**: 114–117.
14. Tanaka M, Fernandez-del Castillo C, Adsay V et al. International consensus guidelines 2012 for the management of IPMN and MCN of the pancreas. *Pancreatol* 2012; **12**: 183–197.
15. Tanno S, Nakano Y, Nishikawa T et al. Natural history of branch duct intraductal papillary-mucinous neoplasms of the pancreas without mural nodules: long-term follow-up results. *Gut* 2008; **57**: 339–343.
16. Del Chiaro M, Verbeke C, Salvia R et al. European experts consensus statement on cystic tumours of the pancreas. *Dig Liver Dis* 2013; **45**: 703–711.
17. Mukewar S, de Pretis N, Aryal-Khanal A et al. Fukuoka criteria accurately predict risk for adverse outcomes during follow-up of pancreatic cysts presumed to be intraductal papillary mucinous neoplasms. *Gut* 2016.
18. Izawa T, Obara T, Tanno S et al. Clonality and field cancerization in intraductal papillary-mucinous tumors of the pancreas. *Cancer* 2001; **92**: 1807–1817.
19. Kitago M, Ueda M, Aiura K et al. Comparison of K-ras point mutation distributions in intraductal papillary-mucinous tumors and ductal adenocarcinoma of the pancreas. *Int J Cancer* 2004; **110**: 177–182.
20. Frankel TL, LaFermina J, Bamboat ZM et al. Dysplasia at the surgical margin is associated with recurrence after resection of non-invasive intraductal papillary mucinous neoplasms. *HPB (Oxford)* 2013; **15**: 814–821.
21. Wada K, Kozarek RA, Traverso LW. Outcomes following resection of invasive and noninvasive intraductal papillary mucinous neoplasms of the pancreas. *Am J Surg* 2005; **189**: 632–636; discussion 637.
22. Raut CP, Cleary KR, Staerkel GA et al. Intraductal papillary mucinous neoplasms of the pancreas: effect of invasion and pancreatic margin status on recurrence and survival. *Ann Surg Oncol* 2006; **13**: 582–594.
23. Chari ST, Yadav D, Smyrk TC et al. Study of recurrence after surgical resection of intraductal papillary mucinous neoplasm of the pancreas. *Gastroenterology* 2002; **123**: 1500–1507.

24. Vege SS, Ziring B, Jain R et al. American gastroenterological association institute guideline on the diagnosis and management of asymptomatic neoplastic pancreatic cysts. *Gastroenterology* 2015; **148**: 819–822.
25. Fernandez-Del Castillo C, Tanaka M. Management of pancreatic cysts: the evidence is not here yet. *Gastroenterology* 2015; **148**: 685–687.
26. Basturk O, Hong SM, Wood LD et al. A revised classification system and recommendations from the baltimore consensus meeting for neoplastic precursor lesions in the pancreas. *Am J Surg Pathol* 2015; **39**: 1730–1741.
27. Ma C, Gocke CD, Hruban RH et al. Mutational spectrum of intraepithelial neoplasia in pancreatic heterotopia. *Hum Pathol* 2016; **48**: 117–121.
28. Kanda M, Matthaei H, Wu J et al. Presence of somatic mutations in most early-stage pancreatic intraepithelial neoplasia. *Gastroenterology* 2012; **142**: 730–733 e9.
29. Benzel J, Fendrich V. Molecular Characterization and Pathogenesis of Intraductal Papillary Mucinous Neoplasms of the Pancreas. *Eur Surg Res* 2015; **55**: 352–363.
30. Ban S, Naitoh Y, Mino-Kenudson M et al. Intraductal papillary mucinous neoplasm (IPMN) of the pancreas: its histopathologic difference between 2 major types. *Am J Surg Pathol* 2006; **30**: 1561–1569.
31. Furukawa T, Kloppel G, Volkan Adsay N et al. Classification of types of intraductal papillary-mucinous neoplasm of the pancreas: a consensus study. *Virchows Arch* 2005; **447**: 794–799.
32. Adsay V, Mino-Kenudson M, Furukawa T et al. Pathologic evaluation and reporting of intraductal papillary mucinous neoplasms of the pancreas and other tumoral intraepithelial neoplasms of pancreatobiliary tract: recommendations of Verona Consensus Meeting. *Ann Surg* 2016; **263**: 162–177.
33. Adsay NV, Merati K, Basturk O et al. Pathologically and biologically distinct types of epithelium in intraductal papillary mucinous neoplasms: delineation of an "intestinal" pathway of carcinogenesis in the pancreas. *Am J Surg Pathol* 2004; **28**: 839–848.
34. Mino-Kenudson M, Fernandez-del Castillo C, Baba Y et al. Prognosis of invasive intraductal papillary mucinous neoplasm depends on histological and precursor epithelial subtypes. *Gut* 2011; **60**: 1712–1720.
35. Marchegiani G, Mino-Kenudson M, Ferrone CR et al. Oncocytic-type intraductal papillary mucinous neoplasms: a unique malignant pancreatic tumor with good long-term prognosis. *J Am Coll Surg* 2015; **220**: 839–844.
36. Bardeesy N, DePinho RA. Pancreatic cancer biology and genetics. *Nat Rev Cancer* 2002; **2**: 897–909.
37. Hingorani SR, Petricoin EF, Maitra A et al. Preinvasive and invasive ductal pancreatic cancer and its early detection in the mouse. *Cancer Cell* 2003; **4**: 437–450.
38. Witkiewicz AK, McMillan EA, Balaji U et al. Whole-exome sequencing of pancreatic cancer defines genetic diversity and therapeutic targets. *Nat Commun* 2015; **6**: 6744.
39. Guerrero I, Casalova I, Farre L et al. K-ras codon 12 mutation induces higher level of resistance to apoptosis and predisposition to anchorage-independent growth than codon 13 mutation or proto-oncogene overexpression. *Cancer Res* 2000; **60**: 6750–6756.
40. Alamo P, Gallardo A, Di Nicolantonio F et al. Higher metastatic efficiency of KRas G12V than KRas G13D in a colorectal cancer model. *FASEB J* 2015; **29**: 464–476.
41. Bardeesy N, Cheng KH, Berger JH et al. Smad4 is dispensable for normal pancreas development yet critical in progression and tumor biology of pancreas cancer. *Genes Dev* 2006; **20**: 3130–3146.
42. Hingorani SR, Wang L, Multani AS et al. Trp53R172H and KrasG12D cooperate to promote chromosomal instability and widely metastatic pancreatic ductal adenocarcinoma in mice. *Cancer Cell* 2005; **7**: 469–483.
43. Murphy SJ, Hart SN, Lima JF et al. Genetic alterations associated with progression from pancreatic intraepithelial neoplasia to invasive pancreatic tumor. *Gastroenterology* 2013; **145**: 1098–1109 e1.
44. Notta F, Chan-Seng-Yue M, Lemire M et al. A renewed model of pancreatic cancer evolution based on genomic rearrangement patterns. *Nature* 2016; **538**: 378–382.
45. Bailey P, Chang DK, Nones K et al. Genomic analyses identify molecular subtypes of pancreatic cancer. *Nature* 2016; **531**: 47–52.
46. Wu J, Matthaei H, Maitra A et al. Recurrent GNAS mutations define an unexpected pathway for pancreatic cyst development. *Sci Transl Med* 2011; **3**: 92ra66.
47. Furukawa T, Kuboki Y, Tanji E et al. Whole-exome sequencing uncovers frequent GNAS mutations in intraductal papillary mucinous neoplasms of the pancreas. *Sci Rep* 2011; **1**: 161.
48. O'Hayre M, Vazquez-Prado J, Kufareva I et al. The emerging mutational landscape of G proteins and G-protein-coupled receptors in cancer. *Nat Rev Cancer* 2013; **13**: 412–424.
49. Dal Molin M, Matthaei H, Wu J et al. Clinicopathological correlates of activating GNAS mutations in intraductal papillary mucinous neoplasm (IPMN) of the pancreas. *Ann Surg Oncol* 2013; **20**: 3802–3808.
50. Weinstein LS, Shenker A, Gejman PV et al. Activating mutations of the stimulatory G protein in the McCune-Albright syndrome. *N Engl J Med* 1991; **325**: 1688–1695.
51. Gaujoux S, Salenave S, Ronot M et al. Hepatobiliary and pancreatic neoplasms in patients with McCune-Albright syndrome. *J Clin Endocrinol Metab* 2014; **99**: E97–E101.
52. Mantovani G, Lania AG, Spada A. GNAS imprinting and pituitary tumors. *Mol Cell Endocrinol* 2010; **326**: 15–18.
53. Yamada M, Sekine S, Ogawa R et al. Frequent activating GNAS mutations in villous adenoma of the colorectum. *J Pathol* 2012; **228**: 113–118.
54. Nault JC, Fabre M, Couchy G et al. GNAS-activating mutations define a rare subgroup of inflammatory liver tumors characterized by STAT3 activation. *J Hepatol* 2012; **56**: 184–191.

55. O'Hayre M, Degese MS, Gutkind JS. Novel insights into G protein and G protein-coupled receptor signaling in cancer. *Curr Opin Cell Biol* 2014; **27**: 126–135.
56. Ji Z, Mei FC, Johnson BH *et al.* Protein kinase A, not Epac, suppresses hedgehog activity and regulates glucocorticoid sensitivity in acute lymphoblastic leukemia cells. *J Biol Chem* 2007; **282**: 37370–37377.
57. Burdyya A, Conant A, Haynes L *et al.* cAMP inhibits migration, ruffling and Paxillin accumulation in focal adhesions of pancreatic ductal adenocarcinoma cells: effects of PKA and EPAC. *Biochim Biophys Acta* 2013; **1833**: 2664–2672.
58. Almahariq M, Mei FC, Cheng X. Cyclic AMP sensor EPAC proteins and energy homeostasis. *Trends Endocrinol Metab* 2014; **25**: 60–71.
59. Kim EJ, Juhn YS. Cyclic AMP signaling reduces siRTUIN 6 expression in non-small cell lung cancer cells by promoting ubiquitin-proteasomal degradation via inhibition of the Raf-MEK-ERK (Raf/mitogen-activated extracellular signal-regulated kinase/extracellular signal-regulated kinase) pathway. *J Biol Chem* 2015; **290**: 9604–9613.
60. Yu JL, Deng R, Chung SK *et al.* Epac activation regulates human mesenchymal stem cells migration and adhesion. *Stem Cells* 2016; **34**: 948–959.
61. Howe AK, Juliano RL. Regulation of anchorage-dependent signal transduction by protein kinase A and p21-activated kinase. *Nat Cell Biol* 2000; **2**: 593–600.
62. Chin EC, Harris TE, Abayasekara DR. Changes in cAMP-dependent protein kinase (PKA) and progesterone secretion in luteinizing human granulosa cells. *J Endocrinol* 2004; **183**: 39–50.
63. Bradbury NA. Protein kinase-A-mediated secretion of mucin from human colonic epithelial cells. *J Cell Physiol* 2000; **185**: 408–415.
64. Nakamura M, Endo K, Nakata K. Mucin-like glycoprotein secretion is mediated by cyclic-AMP and protein kinase C signal transduction pathways in rat corneal epithelium. *Exp Eye Res* 1998; **66**: 513–519.
65. He X, Zhang L, Chen Y *et al.* The G protein alpha subunit Galphas is a tumor suppressor in Sonic hedgehog-driven medulloblastoma. *Nat Med* 2014; **20**: 1035–1042.
66. Iglesias-Bartolome R, Torres D, Marone R *et al.* Inactivation of a Galphas-PKA tumour suppressor pathway in skin stem cells initiates basal-cell carcinogenesis. *Nat Cell Biol* 2015; **17**: 793–803.
67. Wu J, Jiao Y, Dal Molin M *et al.* Whole-exome sequencing of neoplastic cysts of the pancreas reveals recurrent mutations in components of ubiquitin-dependent pathways. *Proc Natl Acad Sci USA* 2011; **108**: 21188–21193.
68. Amato E, Molin MD, Mafficini A *et al.* Targeted next-generation sequencing of cancer genes dissects the molecular profiles of intraductal papillary neoplasms of the pancreas. *J Pathol* 2014; **233**: 217–227.
69. Sakamoto H, Kuboki Y, Hatori T *et al.* Clinicopathological significance of somatic RNF43 mutation and aberrant expression of ring finger protein 43 in intraductal papillary mucinous neoplasms of the pancreas. *Mod Pathol* 2015; **28**: 261–267.
70. Jiang X, Hao HX, Growney JD *et al.* Inactivating mutations of RNF43 confer Wnt dependency in pancreatic ductal adenocarcinoma. *Proc Natl Acad Sci USA* 2013; **110**: 12649–12654.
71. Giannakis M, Hodis E, Jasmine Mu X *et al.* RNF43 is frequently mutated in colorectal and endometrial cancers. *Nat Genet* 2014; **46**: 1264–1266.
72. Koo BK, Spit M, Jordens I *et al.* Tumour suppressor RNF43 is a stem-cell E3 ligase that induces endocytosis of Wnt receptors. *Nature* 2012; **488**: 665–669.
73. Hao HX, Xie Y, Zhang Y, Zhang Y *et al.* ZNRF3 promotes Wnt receptor turnover in an R-spondin-sensitive manner. *Nature* 2012; **485**: 195–200.
74. Loregger A, Grandl M, Mejias-Luque R *et al.* The E3 ligase RNF43 inhibits Wnt signaling downstream of mutated beta-catenin by sequestering TCF4 to the nuclear membrane. *Sci Signal* 2015; **8**: ra90.
75. Madan B, Ke Z, Harmston N *et al.* Wnt addition of genetically defined cancers reversed by PORCN inhibition. *Oncogene* 2016; **35**: 2197–2207.
76. Gala MK, Mizukami Y, Le LP *et al.* Germ-line mutations in oncogene-induced senescence pathways are associated with multiple sessile serrated adenomas. *Gastroenterology* 2014; **146**: 520–529.
77. Okabayashi T, Shima Y, Kosaki T *et al.* Invasive carcinoma derived from branch duct-type IPMN may be a more aggressive neoplasm than that derived from main duct-type IPMN. *Oncol Lett* 2013; **5**: 1819–1825.
78. Takano S, Fukasawa M, Maekawa S *et al.* Deep sequencing of cancer-related genes revealed GNAS mutations to be associated with intraductal papillary mucinous neoplasms and its main pancreatic duct dilation. *PLoS ONE* 2014; **9**: e98718.
79. Tan MC, Basturk O, Brannon AR *et al.* GNAS and KRAS mutations define separate progression pathways in intraductal papillary mucinous neoplasm-associated carcinoma. *J Am Coll Surg* 2015; **220**: 845–854 e1.
80. Sato N, Rosty C, Jansen M *et al.* STK11/LKB1 Peutz-Jeghers gene inactivation in intraductal papillary-mucinous neoplasms of the pancreas. *Am J Pathol* 2001; **159**: 2017–2022.
81. Shain AH, Giacomini CP, Matsukuma K *et al.* Convergent structural alterations define SWI/SNF chromatin remodeler as a central tumor suppressive complex in pancreatic cancer. *Proc Natl Acad Sci USA* 2012; **109**: E252–E259.
82. Dal Molin M, Hong SM, Hebbur S *et al.* Loss of expression of the SWI/SNF chromatin remodeling subunit BRG1/SMARCA4 is frequently observed in intraductal papillary mucinous neoplasms of the pancreas. *Hum Pathol* 2011; **43**: 585–591.
83. Jacob LS, Wu X, Dodge ME *et al.* Genome-wide RNAi screen reveals disease-associated genes that are common to Hedgehog and Wnt signaling. *Sci Signal* 2011; **4**: ra4.
84. Wang G, Fu Y, Yang X *et al.* Brg-1 targeting of novel miR550a-5p/RNF43/Wnt signaling axis regulates colorectal cancer metastasis. *Oncogene* 2016; **35**: 651–661.
85. Basturk O, Tan M, Bhanot U *et al.* The oncocytic subtype is genetically distinct from other pancreatic intraductal papillary mucinous neoplasm subtypes. *Mod Pathol* 2016; **29**: 1058–1069.
86. Basturk O, Chung SM, Hruban RH *et al.* Distinct pathways of pathogenesis of intraductal oncocytic papillary neoplasms and intraductal papillary mucinous neoplasms of the pancreas. *Virchows Arch* 2016; **469**: 523–532.
87. Yamada S, Fujii T, Shimoyama Y *et al.* Clinical implication of morphological subtypes in management of intraductal papillary mucinous neoplasm. *Ann Surg Oncol* 2014; **21**: 2444–2452.
88. Tamura K, Ohtsuka T, Date K *et al.* Distinction of invasive carcinoma derived from intraductal papillary mucinous neoplasms from concomitant ductal adenocarcinoma of the pancreas using molecular biomarkers. *Pancreas* 2015; **45**: 826–835.
89. Yamaguchi K, Kanemitsu S, Hatori T *et al.* Pancreatic ductal adenocarcinoma derived from IPMN and pancreatic ductal adenocarcinoma concomitant with IPMN. *Pancreas* 2011; **40**: 571–580.
90. Yopp AC, Katabi N, Nanakos M *et al.* Invasive carcinoma arising in intraductal papillary mucinous neoplasms of the pancreas: a matched control study with conventional pancreatic ductal adenocarcinoma. *Ann Surg* 2011; **253**: 968–974.
91. Matsuzaka S, Karasaki H, Ono Y *et al.* Tracking the clonal evolution of adenocarcinoma carcinoma, a rare variant of intraductal papillary mucinous neoplasm of the pancreas. *Pancreas* 2016; **45**: 915–918.
92. Winter JM, Jiang W, Basturk O *et al.* Recurrence and survival after resection of small intraductal papillary mucinous neoplasm-associated carcinomas (<1=20-mm invasive component): a multi-institutional analysis. *Ann Surg* 2016; **263**: 793–801.
93. Ideno N, Ohtsuka T, Kono H *et al.* Intraductal papillary mucinous neoplasms of the pancreas with distinct pancreatic ductal adenocarcinomas are frequently of gastric subtype. *Ann Surg* 2013; **258**: 141–151.
94. Matthaei H, Norris AL, Tsiatis AC *et al.* Clinicopathological characteristics and molecular analyses of multifocal intraductal papillary mucinous neoplasms of the pancreas. *Ann Surg* 2012; **255**: 326–333.
95. Shi C, Klein AP, Goggins M *et al.* Increased prevalence of precursor lesions in familial pancreatic cancer patients. *Clin Cancer Res* 2009; **15**: 7737–7743.
96. Bartsch DK, Dietzel K, Bargello M *et al.* Multiple small "imaging" branch-duct type intraductal papillary mucinous neoplasms (IPMNs) in familial pancreatic cancer: indicator for concomitant high grade pancreatic intraepithelial neoplasia? *Fam Cancer* 2013; **12**: 89–96.
97. Imai K, Karasaki H, Ono Y *et al.* Metachronous pancreatic cancer originating from disseminated founder pancreatic intraductal neoplasias (PanINs). *J Pathol Clin Res* 2015; **1**: 76–82.
98. Hwang IK, Kim H, Lee YS *et al.* Presence of pancreatic intraepithelial neoplasia-3 in a background of chronic pancreatitis in pancreatic cancer patients. *Cancer Sci* 2015; **106**: 1408–1413.
99. Hassid BG, Lucas AL, Salomao M *et al.* Absence of pancreatic intraepithelial neoplasia predicts poor survival after resection of pancreatic cancer. *Pancreas* 2014; **43**: 1073–1077.
100. Oda Y, Aishima S, Morimatsu K *et al.* Pancreatic intraepithelial neoplasia in the background of invasive ductal carcinoma of the pancreas as a prognostic factor. *Histopathology* 2014; **65**: 389–397.
101. Matthaei H, Hong SM, Mayo SC *et al.* Presence of pancreatic intraepithelial neoplasia in the pancreatic transection margin does not influence outcome in patients with R0 resected pancreatic cancer. *Ann Surg Oncol* 2011; **18**: 3493–3499.
102. Konstantinidis IT, Vinuela EF, Tang LH *et al.* Incidentally discovered pancreatic intraepithelial neoplasia: what is its clinical significance? *Ann Surg Oncol* 2013; **20**: 3643–3647.
103. Matthaei H, Wu J, Dal Molin M *et al.* GNAS sequencing identifies IPMN-specific mutations in a subgroup of diminutive pancreatic cysts referred to as 'Incipient IPMNs'. *Am J Surg Pathol* 2014; **38**: 360–363.
104. Tada M, Kawabe T, Arizumi M *et al.* Pancreatic cancer in patients with pancreatic cystic lesions: a prospective study in 197 patients. *Clin Gastroenterol Hepatol* 2006; **4**: 1256–1270.
105. Uehara H, Ishikawa O, Katayama K *et al.* Size of mural nodule as an indicator of surgery for branch duct intraductal papillary mucinous neoplasm of the pancreas during follow-up. *J Gastroenterol* 2011; **46**: 657–663.
106. Seo N, Byun JH, Kim JH *et al.* Validation of the 2012 International Consensus Guidelines using computed tomography and magnetic resonance imaging: branch duct and main duct intraductal papillary mucinous neoplasms of the pancreas. *Ann Surg* 2015; **263**: 557–564.
107. Vullierme MP, d'Assignies G, Ruzsniowski P *et al.* Imaging IPMN: take home messages and news. *Clin Res Hepatol Gastroenterol* 2011; **35**: 426–429.
108. Kamata K, Kitano M, Kudo M *et al.* Value of EUS in early detection of pancreatic ductal adenocarcinomas in patients with intraductal papillary mucinous neoplasms. *Endoscopy* 2014; **46**: 22–29.
109. Kim KW, Park SH, Pyo J *et al.* Imaging features to distinguish malignant and benign branch-duct type intraductal papillary mucinous neoplasms of the pancreas: a meta-analysis. *Ann Surg* 2014; **259**: 72–81.
110. Kang HJ, Lee JM, Joo I *et al.* Assessment of malignant potential in intraductal papillary mucinous neoplasms of the pancreas: comparison between multidetector CT and MR imaging with MR cholangiopancreatography. *Radiology* 2016; **279**: 128–139.

111. Karasaki H, Mizukami Y, Tokusashi Y et al. Localization of the most severely dysplastic/invasive lesions and mucin phenotypes in intraductal papillary mucinous neoplasm of the pancreas. *Pancreas* 2011; **40**: 588–594.
112. Koshita S, Fujita N, Noda Y et al. Invasive carcinoma derived from "flat type" branch duct intraductal papillary mucinous neoplasms of the pancreas: impact of classification according to the height of mural nodule on endoscopic ultrasonography. *J Hepatobiliary Pancreat Sci* 2015; **22**: 301–309.
113. Baiocchi GL, Bertagna F, Gheza F et al. Searching for indicators of malignancy in pancreatic intraductal papillary mucinous neoplasms: the value of 18FDG-PET confirmed. *Ann Surg Oncol* 2012; **19**: 3574–3580.
114. Kauhanen S, Rinta-Kiikka I, Kempainen J et al. Accuracy of 18F-FDG PET/CT, multidetector CT, and MR imaging in the diagnosis of pancreatic cysts: a prospective single-center study. *J Nucl Med* 2015; **56**: 1163–1168.
115. Kobayashi T, Nishiumi S, Ikeda A et al. A novel serum metabolomics-based diagnostic approach to pancreatic cancer. *Cancer Epidemiol Biomarkers Prev* 2013; **22**: 571–579.
116. Walter K, Hong SM, Nyhan S et al. Serum fatty acid synthase as a marker of pancreatic neoplasia. *Cancer Epidemiol Biomarkers Prev* 2009; **18**: 2380–2385.
117. Yuan C, Qian ZR, Babic A et al. Prediagnostic plasma 25-hydroxyvitamin D and pancreatic cancer survival. *J Clin Oncol* 2016; **34**: 2899–2905.
118. Mayers JR, Wu C, Clish CB et al. Elevation of circulating branched-chain amino acids is an early event in human pancreatic adenocarcinoma development. *Nat Med* 2014; **20**: 1193–1198.
119. Yuan C, Clish CB, Wu C et al. Circulating metabolites and survival among patients with pancreatic cancer. *J Natl Cancer Inst* 2016; **108**: djv409.
120. Fritz S, Fernandez-del Castillo C, Iafrae AJ et al. Novel xenograft and cell line derived from an invasive intraductal papillary mucinous neoplasm of the pancreas give new insights into molecular mechanisms. *Pancreas* 2010; **39**: 308–314.
121. Kamiyama H, Kamiyama M, Hong SM et al. *In vivo* and *in vitro* propagation of intraductal papillary mucinous neoplasms. *Lab Invest* 2010; **90**: 665–673.
122. Jacobson BC, Baron TH, Adler DG et al. ASGE guideline: the role of endoscopy in the diagnosis and the management of cystic lesions and inflammatory fluid collections of the pancreas. *Gastrointest Endosc* 2005; **61**: 363–370.
123. Nakai Y, Isayama H, Itoi T et al. Role of endoscopic ultrasonography in pancreatic cystic neoplasms: where do we stand and where will we go? *Dig Endosc* 2014; **26**: 135–143.
124. Maker AV, Katabi N, Qin LX et al. Cyst fluid interleukin-1beta (IL1beta) levels predict the risk of carcinoma in intraductal papillary mucinous neoplasms of the pancreas. *Clin Cancer Res* 2011; **17**: 1502–1508.
125. Das KK, Xiao H, Geng X et al. mAb Das-1 is specific for high-risk and malignant intraductal papillary mucinous neoplasm (IPMN). *Gut* 2014; **63**: 1626–1634.
126. Springer S, Wang Y, Dal Molin M et al. A combination of molecular markers and clinical features improve the classification of pancreatic cysts. *Gastroenterology* 2015; **149**: 1501–1510.
127. Hirooka Y, Goto H, Itoh A et al. Case of intraductal papillary mucinous tumor in which endosonography-guided fine-needle aspiration biopsy caused dissemination. *J Gastroenterol Hepatol* 2003; **18**: 1323–1324.
128. Yoon WJ, Daglilar ES, Fernandez-del Castillo C et al. Peritoneal seeding in intraductal papillary mucinous neoplasm of the pancreas patients who underwent endoscopic ultrasound-guided fine-needle aspiration: the PIPE Study. *Endoscopy* 2014; **46**: 382–387.
129. Crowley E, Di Nicolantonio F, Loupakis F et al. Liquid biopsy: monitoring cancer-genetics in the blood. *Nat Rev Clin Oncol* 2013; **10**: 472–484.
130. Giacona MB, Ruben GC, Iczkowski KA et al. Cell-free DNA in human blood plasma: length measurements in patients with pancreatic cancer and healthy controls. *Pancreas* 1998; **17**: 89–97.
131. Sakamoto J, Fujiya M, Okamoto K et al. Immunoprecipitation of nucleosomal DNA is a novel procedure to improve the sensitivity of serum screening for the p16 hypermethylation associated with colon cancer. *Cancer Epidemiol* 2010; **34**: 194–199.
132. Bettgowda C, Sausen M, Leary RJ et al. Detection of circulating tumor DNA in early- and late-stage human malignancies. *Sci Transl Med* 2014; **6**: 224ra24.
133. Sausen M, Phallen J, Adleff V et al. Clinical implications of genomic alterations in the tumour and circulation of pancreatic cancer patients. *Nat Commun* 2015; **6**: 7686.
134. Melo SA, Luecke LB, Kahlert C et al. Glypican-1 identifies cancer exosomes and detects early pancreatic cancer. *Nature* 2015; **523**: 177–182.
135. Houbracken I, de Waele E, Lardon J et al. Lineage tracing evidence for transdifferentiation of acinar to duct cells and plasticity of human pancreas. *Gastroenterology* 2011; **141**: 731–741; 741.e1–4.
136. Aichler M, Seiler C, Tost M et al. Origin of pancreatic ductal adenocarcinoma from atypical flat lesions: a comparative study in transgenic mice and human tissues. *J Pathol* 2012; **226**: 723–734.
137. Bailey JM, Hendley AM, Lafaro KJ et al. p53 mutations cooperate with oncogenic Kras to promote adenocarcinoma from pancreatic ductal cells. *Oncogene* 2015; **35**: 4282–4288.
138. Perez-Mancera PA, Guerra C, Barbacid M et al. What we have learned about pancreatic cancer from mouse models. *Gastroenterology* 2012; **142**: 1079–1092.
139. Taki K, Ohmura Y, Tanji E et al. GNAS and Kras cooperate to promote murine pancreatic tumorigenesis recapitulating human intraductal papillary mucinous neoplasm. *Oncogene* 2015; **35**: 2407–2412.
140. Vincent DF, Yan KP, Treilleux I et al. Inactivation of T1F1gamma cooperates with Kras to induce cystic tumors of the pancreas. *PLoS Genet* 2009; **5**: e1000575.
141. Qiu W, Tang SM, Lee S et al. Loss of activin receptor type 1B accelerates development of intraductal papillary mucinous neoplasms in mice with activated KRAS. *Gastroenterology* 2016; **150**: 218–228.e12.
142. von Figura G, Fukuda A, Roy N et al. The chromatin regulator Brg1 suppresses formation of intraductal papillary mucinous neoplasm and pancreatic ductal adenocarcinoma. *Nat Cell Biol* 2014; **16**: 255–267.
143. Siveke JT, Einwachter H, Sipos B et al. Concomitant pancreatic activation of Kras(G12D) and Tgfa results in cystic papillary neoplasms reminiscent of human IPMN. *Cancer Cell* 2007; **12**: 266–279.
144. Kuboki Y, Shimizu K, Hatori T et al. Molecular biomarkers for progression of intraductal papillary mucinous neoplasm of the pancreas. *Pancreas* 2015; **44**: 227–235.



Clinical and Translational Gastroenterology is an open-access journal published by Nature Publishing Group.

This work is licensed under a Creative Commons Attribution-NonCommercial-NoDerivs 4.0 International License. The images or other third party material in this article are included in the article's Creative Commons license, unless indicated otherwise in the credit line; if the material is not included under the Creative Commons license, users will need to obtain permission from the license holder to reproduce the material. To view a copy of this license, visit <http://creativecommons.org/licenses/by-nc-nd/4.0/>