



Intimal granulomatous angiitis in sarcoid pulmonary vasculitis: worth remembering

Copyright ©The authors 2023

This version is distributed under the terms of the Creative Commons Attribution Non-Commercial Licence 4.0. For commercial reproduction rights and permissions contact permissions@ersnet.org

Received: 17 Oct 2022
Accepted: 9 Nov 2022

To the Editor:

Sarcoidosis is a systemic disease characterised by non-necrotic epithelioid granulomas that preferentially involve the respiratory tract [1]. In pulmonary sarcoidosis, granulomas develop throughout the lung parenchyma, notably in the perivascular and peribronchiolar interstitial spaces, as well as in the walls of small pulmonary arteries and veins [2]. This vascular involvement defines sarcoid vasculitis, which was classified among the vasculitides associated with systemic diseases at the 2012 Chapel Hill consensus conference [3]. Pulmonary hypertension is a major complication that occurs in 5% of patients with sarcoidosis and may cause death or require lung transplantation [4–6]. Sarcoid granulomatosis of the pulmonary vessels was documented in 9% of 128 open lung biopsies and 100% of 40 autopsies reviewed by ROSEN *et al.* [7] and TAKEMURA *et al.* [8]. Broad agreement exists that granulomas first develop within the perivascular interstitial sheaths adjacent to the lymphatics and subsequently compress or invade the blood vessels from the outside in. However, work reported in the 1970s by CARRINGTON [2] and by ROSEN *et al.* [7] demonstrated intimal or transmural granulomas that were not continuous with the perivascular parenchymal granulomas. This finding suggests angiitis mechanisms in addition to, or instead of, the spread of adjacent parenchymal granulomas.

We recently identified a pattern of granulomatous intimal and transmural angiitis when reviewing lung explants from a 54-year-old Caucasian former smoker who had received a double-lung transplant for very severe COPD and emphysema (forced expiratory volume in 1 s <25% of predicted). Mild asymptomatic pulmonary sarcoidosis had been diagnosed 2 years before the procedure when a pre-transplantation assessment showed non-compressive bilateral hilar and mediastinal lymphadenopathy on chest computed tomography scan, with enhanced fluorodeoxyglucose uptake and typical non-necrotising granulomas by endobronchial ultrasound [1]. No sarcoid involvement outside the lungs was identified. At transplantation in 2016, the mean pulmonary artery pressure was 34 mmHg at right heart catheterisation and the capillary pressure was normal.

Pathological findings were similar in all explant samples across the recipient lung lobes. Severe diffuse emphysema consistent with the reason for transplantation was seen (not shown) in conjunction with typical full-blown pulmonary sarcoidosis manifesting as numerous florid intranodal (figure 1a), parenchymal and pleural granulomas (figure 1b). Both compression of the pulmonary vessels by adjacent peripheral granulomas (figure 1c) and vascular transmural granuloma spread (figure 1d) were visualised. More surprisingly, numerous independent intimal granulomas bulging into the vessel lumina were observed (figure 1e–j), chiefly within the walls of intra-acinar vessels and septal pulmonary veins. Granulomas composed of CD68⁺ macrophages and macrophage-derived epithelioid cells (figure 1g and h) associated with lymphocytes were clearly organised in the intimal space and overlaid by endothelial cells, without luminal thrombosis. Macrophages extended from these granulomas through the vascular wall (figure 1f and h). Primitive unorganised granulomas containing giant cells (figure 1j) were also observed, as well as circumferential intimal infiltration by CD68⁺ macrophages (figure 1l) at a distance from the granulomas.

This finding of intimal granulomas should routinely prompt consideration of other forms of granulomatous angiitis such as polyarteritis nodosa or granulomatosis with polyangiitis. These diagnoses were ruled out in our patient by the medical history, abundant typical florid granulomas within the mediastinal lymph nodes and lung parenchyma in all sampled lobes, and absence of fibrinoid necrosis within vessel walls.



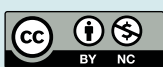

Shareable abstract (@ERSpublications)

Intimal granulomatous angiitis is a facet of pulmonary sarcoidosis vasculitis that has almost been forgotten. Its observation may offer new understanding of the various patterns of pulmonary hypertension associated with sarcoidosis. <https://bit.ly/3g6Ms76>

Cite this article as: Bernaudin J-F, Le Pavec J, Fadel E, *et al.* Intimal granulomatous angiitis in sarcoid pulmonary vasculitis: worth remembering. *ERJ Open Res* 2023; 9: 00549-2022 [DOI: 10.1183/23120541.00549-2022].

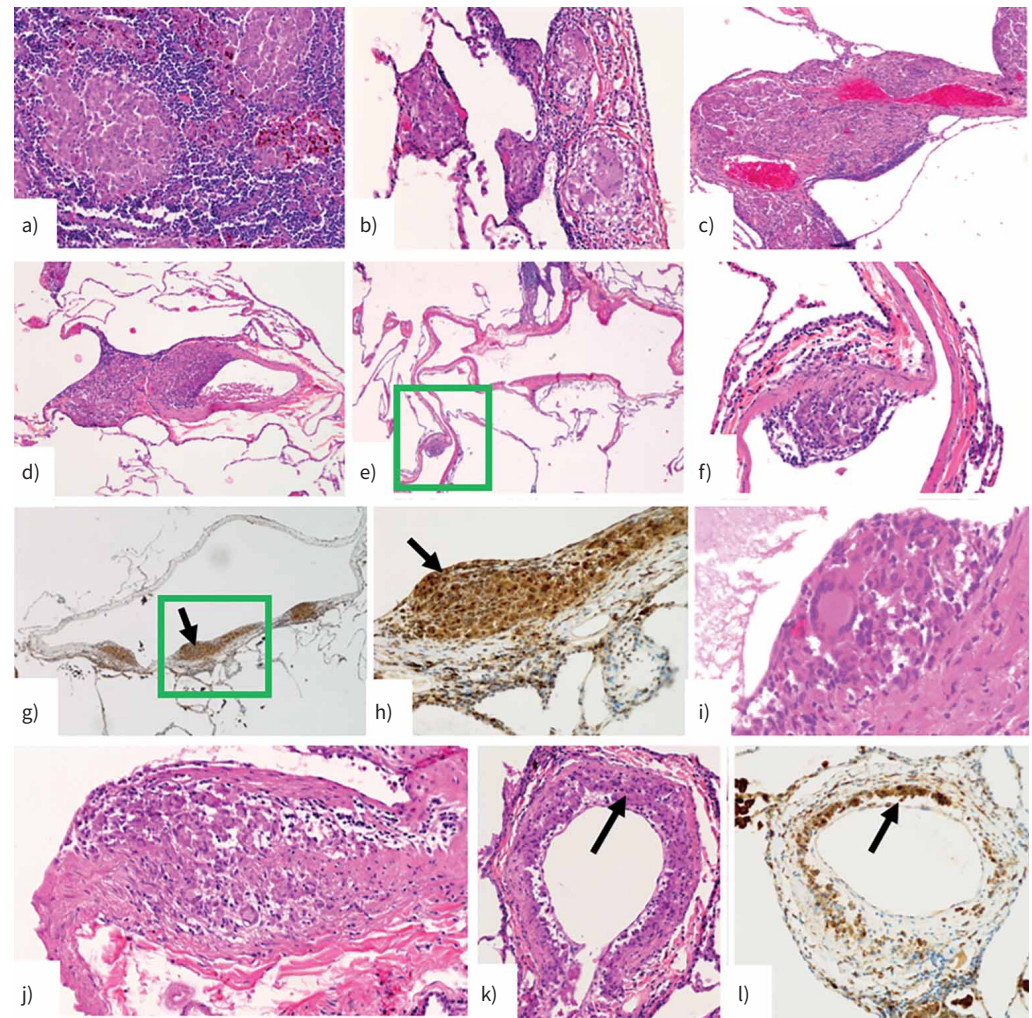

FIGURE 1 Light microscopy of **a**) mediastinal lymph node and **b–l**) lung explant samples (haematoxylin–eosin staining except CD68 immunohistochemistry for **g, h and l**). **a**) Florid nodal granulomas (250× magnification). **b**) Pleural granulomas (100×). **c and d**) Vascular compression by granulomas with **d**) transmural extension (50×). **e and f**) Intimal granuloma in a pulmonary vein wall; **f**) is a magnification of the box in **e** (**e**) 50×; **f**) 125×). **g and h**) Intimal granuloma in a pulmonary vein wall after CD68 immunolabelling showing contact with the endothelial layer (arrow); **h**) is a magnification of the box in **g** (**g**) 50×; **h**) 125×). **i and j**) higher magnification of **i**) intimal (500×) and **j**) transmural (300×) granulomas in an arterial wall. **k**) Intimal infiltration by macrophages (arrow) in a small pulmonary artery wall, **l**) highlighted by CD68 immunolabelling (125×).

Four episodes of cellular rejection occurred within 1 year after transplantation. Sequential transbronchial lung biopsies indicated two sarcoidosis relapses with intraparenchymatous granulomas, 1 (2017) and 5 (2021) years after transplantation, during prednisone 10 mg·day⁻¹ and tacrolimus therapy, respectively, prompting a switch from tacrolimus to everolimus.

The findings in our patient are reminiscent of previous reports of intimal or mural granulomatous arteritis and phlebitis [2, 7, 8]. The granulomas confined to the vessel walls at a distance from peripheral granulomas and the subendothelial intimal granulomas strongly support a non-classical pattern of vasculitis coexisting with, and independent from, the classical spread of perivascular granulomas through the vessel wall, in keeping with the suggestion nearly 50 years ago by ROSEN *et al.* [7]. Moreover, as illustrated in figure 1j, marked intimal infiltration by macrophages and monocytes, often combined with lymphocytes, was observed at a distance from the granulomas, with cells seen to cross the endothelial layer. This infiltration, together with the formation of unorganised intimal granulomas, might be a first step in the development of vasculitis pathology. Moreover, injury to small lung vessels at a distance from, or in the absence of, granulomas has been documented in patients with sarcoidosis, including at the ultrastructural

level [9]. Inflammatory vasculitis distinct from, but synchronous with, granulomas has been described within sarcoid skin lesions [10]. These data support the hypothesis of inflammatory luminal vasculitis as an alternative pattern of sarcoid angiitis, at least at some point in the course of the disease.

Why this pattern is no longer described in recent work on vascular involvement in pulmonary sarcoidosis deserves discussion. Conceivably, it may be transient, being present only at the initial or florid phase of sarcoidosis. Our patient had recent-onset sarcoidosis with widespread, florid, nonfibrotic granulomas, and the transplantation may have allowed detection of the early steps of sarcoid vasculitis. In keeping with this possibility, between 1976 and 1992, when descriptions of this pattern were published, surgical lung biopsies were widely performed for the diagnosis of interstitial lung diseases, including sarcoidosis [2, 7, 8].

The role for cellular and humoral immunity in pulmonary hypertension, including the idiopathic form, is a focus of growing attention [11]. The part played by monocytes and macrophages is of special interest. The vascular inflammation chiefly mediated by macrophages and lymphocytes in this non-classical pattern of sarcoid vasculitis may be pivotal in the development of pulmonary hypertension in sarcoidosis and may explain, at least in part, some of the pathological features, such as septal fibrosis, responsible for vein occlusion even in the absence of local fresh granulomas or granuloma ghosts.

The spread of intimal subendothelial granulomas in contact with endothelial cells suggests an immune conflict at the blood–vessel interface. In the late 1970s, several studies identified circulating immune complexes in patients with sarcoidosis, notably at the florid phase [12, 13]. The possible involvement in sarcoidosis of autoimmunity with autoantibody production is being actively investigated [14]. Although pulmonary sarcoidosis may be chiefly related to airborne triggers or antigens, bloodborne humoral or cellular autoimmune factors targeting structural lung components may also be involved, as suggested by the rapid recurrence of this systemic disease in our patient.

In conclusion, the replication of older findings in our patient may suggest new avenues of research into the various pulmonary hypertension patterns associated with sarcoidosis and, more specifically, may point to hypotheses for explaining the presence of pulmonary hypertension despite limited pulmonary involvement [4, 15].

Jean-François Bernaudin ^{1,2}, Jérôme Le Pavec^{3,4,5}, Elie Fadel^{3,4,5}, Florence Jeny ¹,
Dominique Valeyre^{1,6} and Vincent Thomas de Montpreville^{4,5,7}

¹INSERM UMR 1272 Université Sorbonne Paris-Nord AP-HP, Hôpital Avicenne Service de Pneumologie, Bobigny, France. ²Faculté de Médecine, Sorbonne Université, Paris, France. ³Service de Chirurgie Thoracique, Vasculaire et Transplantation Cardio-pulmonaire, Hôpital Marie-Lannelongue, Le Plessis-Robinson, France. ⁴Université Paris-Sud, Faculté de Médecine, Université Paris-Saclay, Le Kremlin-Bicêtre, France. ⁵UMR_S 999, Université Paris-Sud, INSERM, Hôpital Marie Lannelongue, Le Plessis-Robinson, France. ⁶Groupe Hospitalier Paris Saint Joseph, Paris, France. ⁷Service d'Anatomie Pathologique, Hôpital Marie-Lannelongue, Le Plessis-Robinson, France.

Corresponding author: Jean-François Bernaudin (jean-francois.bernaudin@sorbonne-universite.fr)

Provenance: Submitted article, peer reviewed.

Conflict of interest: F. Jeny has received payment or honoraria from Boehringer Ingelheim, outside the submitted work; and support for attending meetings from Oxyvie, outside the submitted work. D. Valeyre has received payment or honoraria from Roche, Boehringer Ingelheim and AstraZeneca, outside the submitted work; and support to attend meetings from Boehringer Ingelheim, outside the submitted work. The remaining authors have nothing to disclose.

References

- 1 Valeyre D, Prasse A, Nunes H, *et al.* Sarcoidosis. *Lancet* 2014; 383: 1155–1167.
- 2 Carrington CB. Structure and function in sarcoidosis. *Ann NY Acad Sci* 1976; 278: 265–283.
- 3 Jennette JC, Falk RJ, Bacon PA, *et al.* 2012 revised International Chapel Hill Consensus Conference Nomenclature of Vasculitides. *Arthritis Rheum* 2013; 65: 1–11.
- 4 Nunes H, Humbert M, Capron F, *et al.* Pulmonary hypertension associated with sarcoidosis: mechanisms, haemodynamics and prognosis. *Thorax* 2006; 61: 68–74.

- 5 Savale L, Huitema M, Shlobin O, *et al.* WASOG statement on the diagnosis and management of sarcoidosis-associated pulmonary hypertension. *Eur Respir Rev* 2022; 31: 210165.
- 6 Le Pavec J, Valeyre D, Gazengel P, *et al.* Lung transplantation for sarcoidosis: outcome and prognostic factors. *Eur Respir J* 2021; 58: 2003358.
- 7 Rosen Y, Moon S, Huang CT, *et al.* Granulomatous pulmonary angiitis in sarcoidosis. *Arch Pathol Lab Med* 1977; 101: 170–174.
- 8 Takemura T, Matsui Y, Saiki S, *et al.* Pulmonary vascular involvement in sarcoidosis: a report of 40 autopsy cases. *Hum Pathol* 1992; 23: 1216–1223.
- 9 Takemura T, Matsui Y, Oritsu M, *et al.* Pulmonary vascular involvement in sarcoidosis: granulomatous angiitis and microangiopathy in transbronchial lung biopsies. *Virchows Arch A Pathol Anat Histopathol* 1991; 418: 361–368.
- 10 Takemura T, Shishiba T, Akiyama O, *et al.* Vascular involvement in cutaneous sarcoidosis. *Pathol Int* 1997; 47: 84–89.
- 11 Funk-Hilsdorf TC, Behrens F, Grune J, *et al.* Dysregulated immunity in pulmonary hypertension: From companion to composer. *Front Physiol* 2022; 13: 819145.
- 12 Jones JV, Cumming RH, Asplin CM. Evidence for circulating immune complexes in erythema nodosum and early sarcoidosis. *Ann NY Acad Sci* 1976; 278: 212–219.
- 13 Daniele RP, McMillan LJ, Dauber JH, *et al.* Immune complexes in sarcoidosis: a correlation with activity and duration of disease. *Chest* 1978; 74: 261–264.
- 14 Bagavant H, Cizio K, Araszkiwicz AM, *et al.* Systemic immune response to vimentin and granuloma formation in a model of pulmonary sarcoidosis. *J Transl Autoimmun* 2022; 5: 100153.
- 15 Baughman RP, Shlobin OA, Wells AU, *et al.* Clinical features of sarcoidosis associated pulmonary hypertension: Results of a multi-national registry. *Respir Med* 2018; 139: 72–78.