

RESEARCH ARTICLE

Open Access

# Longitudinal MRI contrast enhanced monitoring of early tumour development with manganese chloride (MnCl<sub>2</sub>) and superparamagnetic iron oxide nanoparticles (SPIOs) in a CT1258 based *in vivo* model of prostate cancer

Katharina A Sterenczak<sup>1</sup>, Martin Meier<sup>3†</sup>, Silke Glage<sup>4</sup>, Matthias Meyer<sup>4</sup>, Saskia Willenbrock<sup>1</sup>, Patrick Wefstaedt<sup>1</sup>, Martina Dorsch<sup>4</sup>, Jörn Bullerdiek<sup>1,2</sup>, Hugo Murua Escobar<sup>1\*</sup>, Hans Hedrich<sup>4</sup> and Ingo Nolte<sup>1</sup>

## Abstract

**Background:** Cell lines represent a key tool in cancer research allowing the generation of neoplasias which resemble initial tumours in *in-vivo* animal models. The characterisation of early tumour development is of major interest in order to evaluate the efficacy of therapeutic agents. Magnetic resonance imaging (MRI) based *in-vivo* characterisation allows visualisation and characterisation of tumour development in early stages prior to manual palpation. Contrast agents for MRI such as superparamagnetic iron oxide nanoparticles (SPIOs) and manganese chloride (MnCl<sub>2</sub>) represent powerful tools for the *in-vivo* characterisation of early stage tumours. In this experimental study, we labelled prostate cancer cells with MnCl<sub>2</sub> or SPIOs *in vitro* and used 1 T MRI for tracing labelled cells *in-vitro* and 7 T MRI for tracking in an *in-vivo* animal model.

**Methods:** Labelling of prostate cancer cells CT1258 was established *in-vitro* with MnCl<sub>2</sub> and SPIOs. *In-vitro* detection of labelled cells in an agar phantom was carried out through 1 T MRI while *in-vivo* detection was performed using 7 T MRI after subcutaneous (s.c.) injection of labelled cells into NOD-Scid mice (n = 20). The animals were scanned in regular intervals until euthanization. The respective tumour volumes were analysed and corresponding tumour masses were subjected to histologic examination.

**Results:** MnCl<sub>2</sub> *in-vitro* labelling resulted in no significant metabolic effects on proliferation and cell vitality. *In-vitro* detection-limit accounted 10<sup>5</sup> cells for MnCl<sub>2</sub> as well as for SPIOs labelling. *In-vivo* 7 T MRI scans allowed detection of 10<sup>3</sup> and 10<sup>4</sup> cells. *In-vivo* MnCl<sub>2</sub> labelled cells were detectable from days 4–16 while SPIO labelling allowed detection until 4 days after s.c. injection. MnCl<sub>2</sub> labelled cells were highly tumourigenic in NOD-Scid mice and the tumour volume development was characterised in a time dependent manner. The amount of injected cells correlated with tumour size development and disease progression. Histological analysis of the induced tumour masses demonstrated characteristic morphologies of prostate adenocarcinoma.

**Conclusions:** To the best of our knowledge, this is the first study reporting direct *in-vitro* MnCl<sub>2</sub> labelling and 7 T based *in-vivo* MRI tracing of cancer cells in a model of prostate cancer. MnCl<sub>2</sub> labelling was found to be suitable for *in-vivo* tracing allowing long detection periods. The labelled cells kept their highly tumourigenic potential *in-vivo*. Tumour volume development was visualised prior to manual palpation allowing tumour characterisation in early stages of the disease.

\* Correspondence: hescobar@tiho-hannover.de

†Equal contributors

<sup>1</sup>Small Animal Clinic and Research Cluster of Excellence "REBIRTH", University of Veterinary Medicine Hannover, Hannover, Germany

Full list of author information is available at the end of the article

## Background

Prostate cancer is the second most common form of cancer and the sixth leading cause of cancer deaths among males worldwide [1,2]. During the last decade, several human prostate cancer cell lines were established and of these, DU 145, LNCaP and PC-3 represent the most prevalent lines [3-5]. In contrast to humans, in animals occurrence of prostate cancer is uncommon. In larger non-human mammals, only the dog is known to develop prostatic cancer with considerable numbers. Canine prostate cancer shares many characteristics with its human counterpart regarding its clinical presentation and pathogenesis. These characteristics include high grade prostatic intraepithelial neoplasia (PIN) which represents the most common precursor of human prostate cancers [6-8], as well as the metastatic pattern and increased incidence with age [6,9,10]. Nevertheless, unlike the human form, canine prostate cancer is an uncommon neoplasm [7] which does not appear to respond to androgen deprivation [11], and most canine prostate cancers do not express the androgen receptor [12]. The prognosis is poor due to late diagnosis and treatment options remain palliative in most cases. Nevertheless, the dog displays a unique model of prostate cancer and the characterisation of therapeutic approaches could be of benefit for human as well as for veterinarian patients.

Currently, five canine prostate cancer cell lines have been published including CPA 1, CT1258, DPC-I, Ace-1, and Leo [13-18]. Until now, the histological type, the karyotype and the *in vivo* behaviour of the CT1258 cell line, which was shown to be highly tumorigenic, were characterised [13,14]. Thereby, the induced tumours mimicked histopathologic and cytogenetic characteristics of the original tumour [14].

In terms of experimental comparability, this study aimed at the controlled delivery of CT1258 cells and early *in vivo* characterisation of tumour development without the need of sacrificing animals. The *in vivo* localisation, migrative behaviour and progression of the tumour growth after injection of CT1258 cells were monitored in regular time periods via 7 T MRI. Thereby, the cells were labelled *in vitro* with the MRI contrast agents manganese chloride (MnCl<sub>2</sub>) and superparamagnetic iron oxide nanoparticles (SPIOs).

Iron oxide nanoparticles are widely used as MRI contrast agents. Scientific and clinical applications include the tracking of labelled transplanted stem cells in neurological and cardiovascular diseases as well as diagnostic imaging of liver and spleen for tumour detection and staging [19-23]. In prostate cancer, labelling of the human cell line PC-3 with lipid-coated SPIOs has been reported [24] and *in vitro* labelling with micron sized iron oxide nanoparticles (MPIOs) and subsequent

*in vivo* tracing via MRI was performed in the rodent prostate cancer cell line TRAMPC1 [25].

In contrast, the use of MnCl<sub>2</sub> for cell labelling and non-invasive *in vivo* cell tracing is much less common. In most cases, manganese-enhanced MRI (MEMRI) has been used in studies of the anatomy and function of the central nervous system and the heart after systemic administration of manganese [26-29]. So far, *in vitro* labelling of cells with MnCl<sub>2</sub> for MR imaging was performed in murine pancreatic beta cells, human lymphocytes, embryonic stem cells and bone marrow stromal cells [23,30-33]. The manganese agent Mn (III)-transferin was used for labelling and *in vivo* detection of murine hepatocytes [34]. The use of manganese oxide (MnO) for *in vitro* cell labelling was evaluated in human cell lines including a prostate adenocarcinoma cell line. Labelling with MnO and subsequent MRI-based *in vivo* tracking has been carried out in rat glioma cells [35,36].

The aim of the present study was to evaluate appropriate labelling parameters which enable MR imaging of cells with MnCl<sub>2</sub> and SPIOs, in a CT1258-based *in vivo* model of canine prostate cancer. This is the first study, reporting direct *in vitro* cell labelling with MnCl<sub>2</sub> and subsequent MRI-based *in vivo* tracing of prostate cancer cells. This technique enables a time-dependent characterisation of tumour development in regard to tumour size prior to manual palpation in early stages of the disease.

## Results

### Cell viability and proliferation assays

Cell viability was analysed 24 h after the labelling reactions. Labelling for 1.5 h with 0.02 M to 0.04 M MnCl<sub>2</sub> revealed the percentages of living cells ranging from 91.7% to 23% (tab. 1). The unlabelled control cells revealed 95% of living cells (Table 1). Cells labelled with 0.035 M MnCl<sub>2</sub> for different time periods (1.5 h to over night) revealed viability values from 89% to 37% (Table 2). Respective control cells revealed 98% of living cells (tab 2).

Cell proliferation levels that were measured after labelling with 0.035 M MnCl<sub>2</sub> for 1.5 h revealed mean values

**Table 1 Trypane-blue based cell viability test after labelling of CT1258 cells with different concentrations of MnCl<sub>2</sub> for 1.5 h**

Concentration of MnCl <sub>2</sub> [M]	Cell viability [%]
0 (control)	95
0.02	91.7
0.025	83
0.03	91
0.035	90
0.04	32
0.045	23

**Table 2 Cell viability test after labelling of CT1258 cells with 0.035 M MnCl<sub>2</sub> for different incubation times**

Incubation time [h]	Cell viability [%]
0 (control)	98
1.5	89
3	86
4.5	81
6	80
Over night	37

CT1258 cells were labelled with 0.035 M MnCl<sub>2</sub> for different incubation times at 37°C and 5% CO<sub>2</sub>. After labelling, the cells were further cultivated overnight in culture medium at 37°C and 5% CO<sub>2</sub>. Cell viability test was performed with Trypane-blue dye.

of 0.09413 for labelled cells and 0.1128 for control cells (mean values were calculated from 16 measurements per group). Statistical *t* test analysis resulted in a *p* value of *p* = 0,008 showing statistical significant difference between both groups.

**In vitro 1 T MRI scans**

*In vitro* MRI (1 T) examination of the agar block revealed identical detection limits of 10<sup>5</sup> cells/well for cells labelled with MnCl<sub>2</sub> (T1-weighted sequences; Figure 1 A) and SPIOs (T2/T2\*-weighted sequences; Figure 1 B).

**In vivo inoculations, in vivo 7 T MRI scans and analysis of tumour volumes**

Based on the previous described *in vitro* results, we inoculated two NOD-Scid mice with 10<sup>4</sup> unlabelled cells subcutaneously prior to the MRI contrast *in vivo* studies. The induced tumours were detectable via manual palpation on day 28 and the animals were sacrificed on day 32 and 40 due to tumour burden. The observed tumour diameters at the scarification date were 10 mm in the respective animals.

In the first MRI group (n = 2) of animals, MnCl<sub>2</sub> and SPIOs labelled cells were detected *in vivo*. MnCl<sub>2</sub> labelled cells were detected through signal enhancements in T1 weighted MRI on day 1 (Figures 2 A, B; Figure 3 A), day 4 (Figure 3 B) and day 9 (Figure 3 C) after contrast-agent injection. On day 28, a tumour mass was identified in the animal (Figure 3 D).

SPIOs labelled cells were detected through signal extinctions in T2/T2\* weighted MRI on day 1 (Figures 4 A, B, C; Figure 3 E), and day 4 (Figure 3 F) after contrast-agent injection. On day 9, no signal extinctions were identified and the animal did not show evidence of tumour development (Figure 3 G, H). Within the second group of animals (n = 18), in all animals of the first subgroup (n = 8) MnCl<sub>2</sub> labelled cells were detected in T1-weighted MRI on the first day after injection. Due to



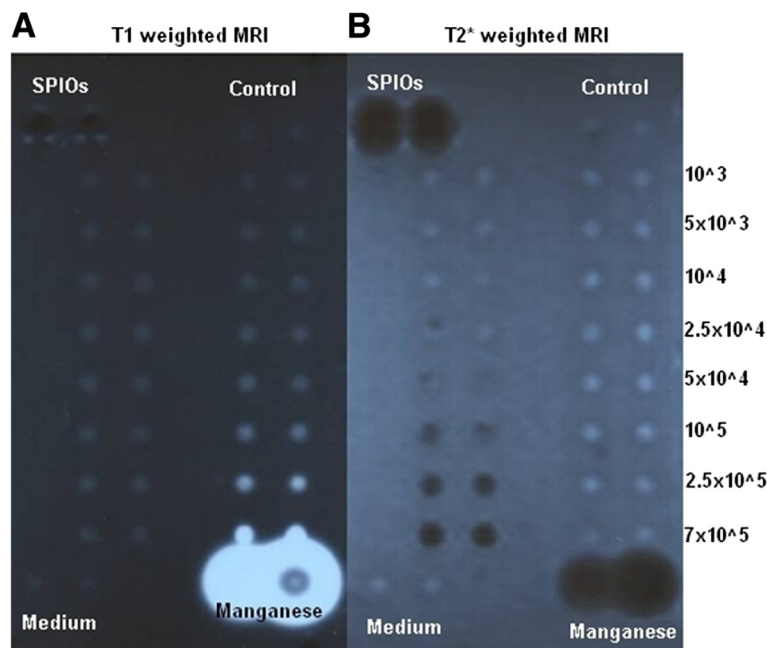

**Figure 1 1T MRI scan of MnCl<sub>2</sub> and SPIOs labelled cells in a 1% agar phantom.** The numbers of labelled cells accounted: 7 × 10<sup>5</sup>, 2.5 × 10<sup>5</sup>, 10<sup>5</sup>, 5 × 10<sup>4</sup>, 2.5 × 10<sup>4</sup>, 10<sup>4</sup>, 5 × 10<sup>3</sup>, 10<sup>3</sup>. As controls 1 × 10<sup>5</sup> unlabelled cells, the culture medium, 1 M MnCl<sub>2</sub>, and Endorem solution were used.

**A:** T1 weighted MRI. SPIOs labelled cells (left two lanes), the controls with un-labelled cells and the culture medium showed comparable signals. 1 M MnCl<sub>2</sub> solution showed a strong signal enhancement. MnCl<sub>2</sub> labelled cells (right two lanes) were detected to a limit of 10<sup>5</sup> cells. **B:** T2\* weighted MRI scan. MnCl<sub>2</sub> labelled cells (right two lanes), the controls, and the culture medium showed comparable signals. Endorem solution showed a strong signal extinction. SPIOs labelled cells (left two lanes) were detected to a limit of 10<sup>5</sup> cells.



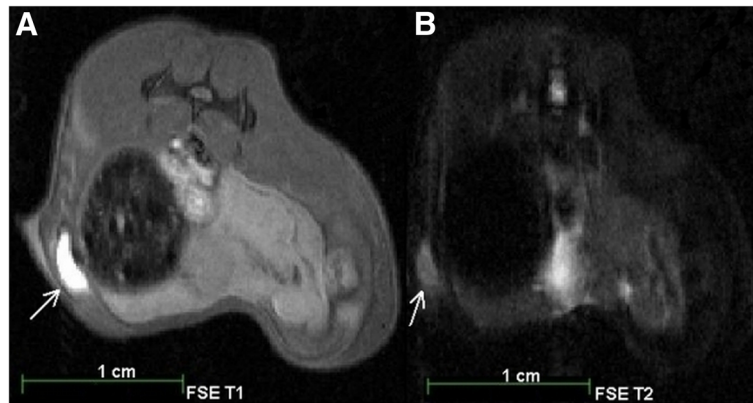

**Figure 2** 7T MRI of a male NOD-scid mouse after subcutaneous injection of  $10^4$   $\text{MnCl}_2$  labelled CT1258 cells. The MRI scans were performed on the same day as the injection (day 1). A: FSE T1 weighted MRI Scan. B: FSE T2 weighted MRI scan. Arrows: localisation of the injected  $\text{MnCl}_2$  labelled cells in T1 (A) and T2 (B) weighted MRI. In T1 weighted MRI (A) the  $\text{MnCl}_2$  labelled cells were detected due to a strong signal enhancement.

tumour burden the number of animals available on days 4 and 8 decreased and on day 10 two remaining animals showed slight signal enhancements indicating the location of the injected cells. Tumour development occurred in all animals and these tumours were detected prior to manual palpation through T1 and T2 weighted MRI. In nine animals of the second subgroup ( $n = 10$ ),  $\text{MnCl}_2$  labelled cells were detected on the second day after injection. On days 10 and 16, the number of animals decreased to remaining two animals on day 16. In these animals, slight signal enhancements were detected indicating the presence of  $\text{MnCl}_2$  labelled cells. In five from ten animals, tumours developed which were detected in T1 and T2 weighted MRI prior to manual palpation. Figure 5 shows a T1 weighted MRI scan of a male animal that developed a tumour at the site of injection 24 days after injection (Figure 5 A).

Altogether, in 13 of 18 animals, tumour masses developed at the site of injection. All male animals which had

received  $10^4$  cells ( $n = 4$ ) developed tumours (100%) while injection of  $10^3$  cells (6 female, 8 male) led to tumour development in 4 female (66%) and 5 male (62.5%) animals. The increment of tumour volumes in [ $\text{mm}^3/\text{day}$ ] was analysed for each animal and is shown in Tables 3, 4, and 5. The animals were numbered from 1 to 13 and grouped according to their gender and amount of injected cells. Table 3 shows increment of tumour growth in animals 1–4 (4 male; 2 intact, 2 castrated;  $10^4$  cells). Table 4 displays increment of tumour growth in animals 5–9 (5 male, 3 intact, 2 castrated,  $10^3$  cells). Table 5 presents the increment of tumour volumes in animals 10–13 (4 female, 2 intact, 2 ovariectomised,  $10^3$  cells).

#### Autopsies and histological analyses

All tumours were located subcutaneously, were non-adhesive to the surrounding tissue and its diameters varied from 10 to 15 mm. Some tumours developed



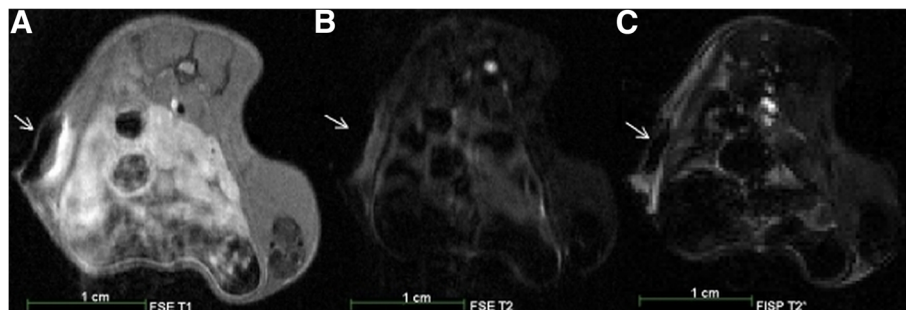

**Figure 3** 7T MRI scans of a male NOD-scid mouse after subcutaneous injection of  $10^4$  SPIOs labelled CT1258 cells. The MRI scans were performed on the same day as the injection (day 1). A: FSE T1 weighted MRI Scan. B: FSE T2 weighted MRI scan. C: FISP T2\* weighted MRI scan. Arrows: localisation of the injected SPIOs labelled cells in T1 (A), T2 (B) and T2\* (C) weighted MRI. In T2 (B) and T2\* (C) weighted MRI the SPIOs labelled cells were detected due to a strong signal extinguishment.



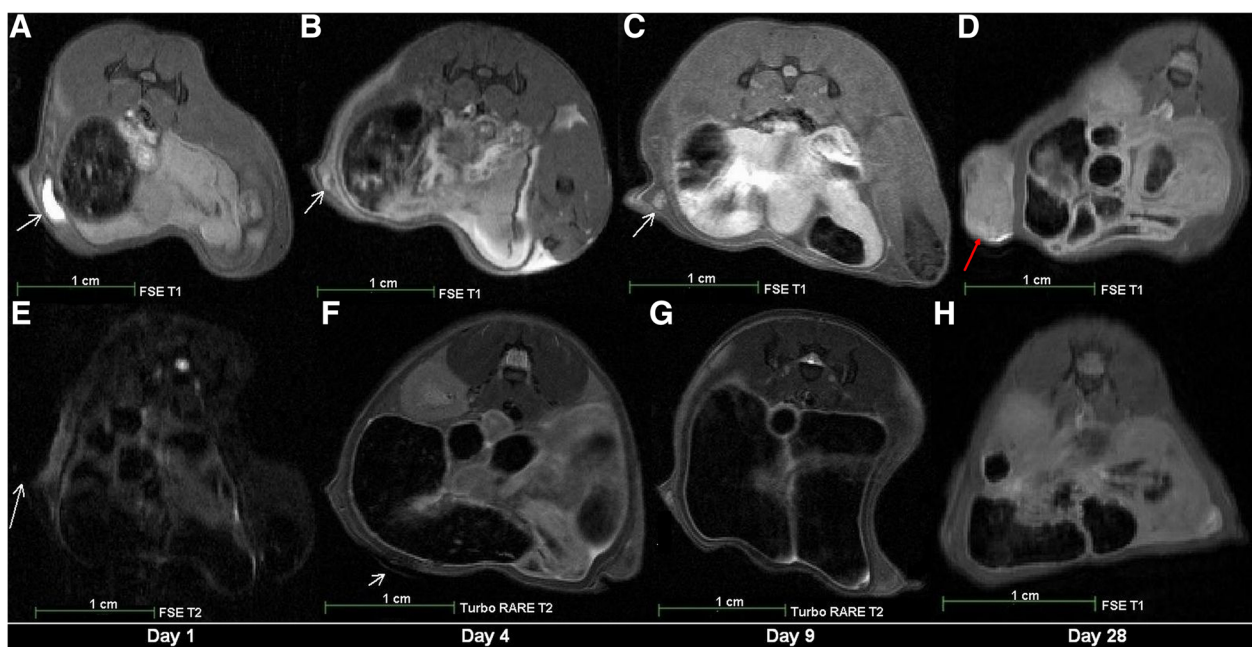

**Figure 4** Longitudinal *in vivo* 7 T MRI scans of two male NOD-scid mice after subcutaneous injection of  $10^4$  CT1258 cells labelled with either  $MnCl_2$  or SPIOs at the day 1, 4, 9 and 28 after injection. **A-D:** *in vivo* MRI scans of an animal which received  $MnCl_2$  labelled cells. **A:** FSE T1 weighted MRI scan on the day of injection (day 1). **B:** FSE T1 weighted MRI scan on day 4 after injection. **C:** FSE T1 weighted MRI scan on day 9 after injection. **D:** FSE T1 weighted MRI scan on day 28 after injection. The  $MnCl_2$  labelled cells were not detectable and a tumour mass developed at the site of injection. **E-H:** *in vivo* MRI scans of an animal which received SPIOs labelled cells. **E:** FSE T2 weighted MRI scan on the day of injection (day 1). **F:** Turbo RARE T2 weighted MRI scan on day 4 after injection. **G:** Turbo RARE T2 weighted MRI scan on day 9 after injection. The cells were not detected and there were no signs of tumour development. **H:** FSE T1 weighted MRI scan on day 28 after injection. White arrows: localisation of labelled cells. Red arrow: localisation of the developed tumour at the site of injection.

ulceration while animals showed no signs of metastasis or of invasive tumour growth. Histological analysis of the tumours showed pleomorphic cells with a high mitotic index (Figure 5 C and D). The centres of the obtained tumours were highly necrotic (Figure 5 C). Most of the tumours infiltrated into the subcutaneous fat tissue (Figure 5 D) and some tumours developed an incomplete fibrous capsule.

## Discussion

One of the major challenges of this study was the identification of adequate  $MnCl_2$  *in vitro* cell labelling parameters due to the cellular toxicity of  $MnCl_2$  [27]. We aimed at identifying dosages as low as possible but still high enough to produce a robust MRI contrast. Incubation of approximately  $1 \times 10^7$  cells with 0.035 M  $MnCl_2$  for 1.5 h was evaluated to be suitable for cell labelling as comparable effects on viability and cell proliferation were observed. The labelling reaction resulted in cell viability of 89–90% and *t*-test analysis of cell proliferation resulted in a *p* value of  $p = 0,008$  matching the viability test results. After the labelling reaction, the medium was discarded, and the cells were further cultivated in non-labelled culture medium overnight. This ensured the recovery of cells and removal of residual  $MnCl_2$ . Prior to

*in vivo* injections, the labelled cells were washed again to ensure that the positive signal enhancement in T1 weighted MRI is generated by the labelled cells and not residual  $MnCl_2$  in the injected solution.

The labelling parameters reported for human lymphocytes, embryonic stem cells and bone marrow stromal cells differed from the ones of the presented study. Concentrations of labelling  $MnCl_2$  solutions reported in the literature range from 0.1 to 0.5 mM and therefore, are lower than the concentration used in our study.

The therein reported incubation time spans did not exceed 30 to 60 min and - apart from the lymphocyte study with a cell number of approximately  $2.4 \times 10^7$  - the applied absolute cell numbers were lower ( $3 \times 10^6$ ) than the cell number applied in the present study [23,31-33]. The reported labelling reactions were uniformly performed in 0.9% sodium chloride solutions, whereas the labelling reactions within the present study were performed directly in culture medium. This might have led to higher tolerated concentrations of labelling  $MnCl_2$  showing no major cytotoxic effects. During our labelling reactions, the respective cells remained in a buffered medium system and were supplied with nutrients in order to ensure their viability.

After labelling of the canine CT1258 cells with  $MnCl_2$  and SPIOs, an *in vitro* 1 T MRI pre-study using an agar



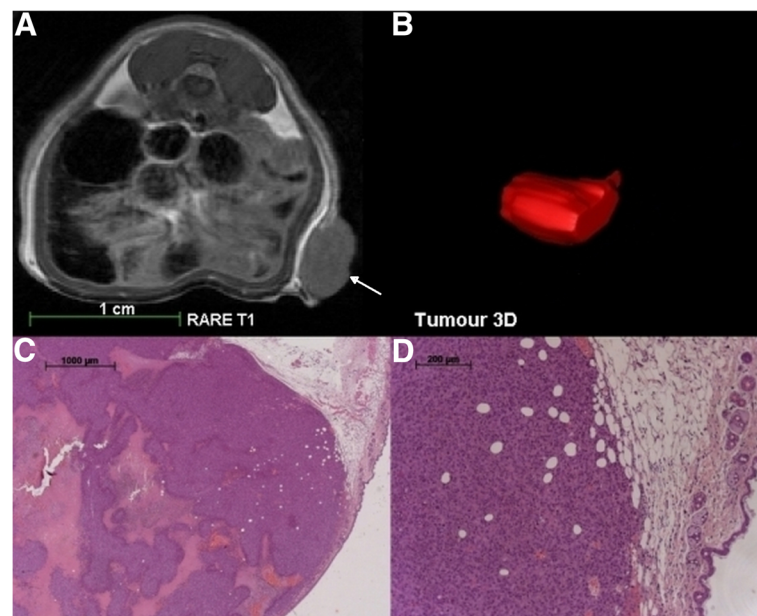

**Figure 5** T1 weighted MRI scan, three dimensional reconstruction and histological analyses of a tumour induced by injection of  $MnCl_2$  labelled CT1258 cells into a male NOD-scid mouse. **A:** RARE T1 weighted *in vivo* MRI scan 24 days after sc injection of the labelled cells. On the right abdominal flank, a tumour mass developed. No signs of metastasis were detected. **B:** Three dimensional graphical analysis of the tumour structure 24 days after injection of the labelled cells. **C and D:** Histological analysis of the obtained tumour mass. The obtained tumour showed the characteristic appearance and morphology of a prostate adenocarcinoma. The analysis displayed pleomorphic cells with a high mitotic index. The centre of the obtained tumour was highly necrotic and the tumour infiltrated into the subcutaneous fat tissue. The tumour developed an incomplete fibrous capsule. White arrow: localisation of the developed tumour at the site of injection.

phantom was performed. In general, agar phantoms share similar MRI characteristics with tissue during MRI. This part of the study was performed to evaluate whether labelled cells are also detectable at low magnetic fields (absolute cell number detection limit) as in most cases of human and veterinary examinations, MRI

**Table 3** Analysis of tumour volumes detected via 7 T *in vivo* MRI in a CT1258 based *in vivo* model of prostate cancer

Animal	Day 17; Tumour volume [mm <sup>3</sup> ]	Day 22; Tumour volume [mm <sup>3</sup> ]	Day 24; Tumour volume [mm <sup>3</sup> ]
1 (♂, intact)	5.22	124.02	276.13
2 (♂, intact)	5.26	71.90	148.58
3 (♂, castrated)	1.61	40.59	66.14
4 (♂, castrated)	2.12 1.03	120.51 32.70	39.74 69.87

The male animals received  $10^4$   $MnCl_2$  labelled cells. The tumour volumes are displayed for the respective days of MRI measurements after subcutaneous injection. In animal 4, tumour masses developed on the left and right abdominal flanks due to incorrect injection of cells. ♂ = male animal.

devices with magnetic field strengths of one to three Tesla are used. Thus, besides the herein generated data for basic research a potential translation into clinical setups was evaluated. Furthermore, the *in vitro* pre-study allowed a reduction of animal numbers for subsequent *in vivo* studies.

$MnCl_2$  and SPIOs labelled CT1258 cells showed the same *in vitro* detection limit accounting  $1 \times 10^5$  cells. In the literature, lower numbers of SPIO labelled cells have been detected *in vitro* (as reviewed for example in [20,37]) while detection of labelled  $MnCl_2$  cells was reported for cell numbers exceeding  $1 \times 10^6$  using MRI systems with a magnetic field strength of more than 1 T [23,31-34,36]. However, it should be considered that within these studies, determination of manganese concentrations or characterisation of relaxation properties represented the primary study goals. In contrast, the evaluation of cell detection thresholds was not a primary objective of these studies. Nevertheless, the results of our study demonstrate that cell numbers lower than those already reported are sufficient for *in vitro* MRI detection.

Within the MRI scans of the first animal group the  $MnCl_2$  labelled cells were detectable for a longer time span than SPIOs labelled cells. The  $MnCl_2$  labelled cells were locatable until nine days after injection in T1

**Table 4 Analysis of tumour volumes detected via 7 T *in vivo* MRI in a CT1258 based *in vivo* model of prostate cancer**

Animal	Day 17; Tumour volume [mm <sup>3</sup> ]	Day 22; Tumour volume [mm <sup>3</sup> ]	Day 24; Tumour volume [mm <sup>3</sup> ]	Day 25; Tumour volume [mm <sup>3</sup> ]	Day 39; Tumour volume [mm <sup>3</sup> ]	Day 43; Tumour volume [mm <sup>3</sup> ]	Day 53; Tumour volume [mm <sup>3</sup> ]	Day 59; Tumour volume [mm <sup>3</sup> ]	Day 66; Tumour volume [mm <sup>3</sup> ]
5 (♂, intact)		7.26	13.42						
6 (♂, intact)		0.531	11.78			699.19			
7 (♂, intact)				1.37	1.51		2.14	11.43	36.50
8 (♂, castrated)	1.65	11.27	24.72			1,928.83			
9 (♂, castrated)		8.66	32.42			1,533.26			

The male animals received 10<sup>3</sup> MnCl<sub>2</sub> labelled cells. The tumour volumes are displayed for the respective days of MRI measurements after subcutaneous injection. ♂ = male animal.

weighted MRI scans. The cells were not detectable in T2 and T2\* weighted MRI scans and this makes false positive interpretation about the position of the cells unlikely. SPIOs labelled cells were detected up to four days after injection in T2 and T2\* weighted MRI. On the following days, an exact distinction of cells and surrounding tissue was not possible. Generally, SPIOs generate a loss of signal on MRI and depending on the localisation, it is difficult, to distinguish the signal voids caused by SPIOs from other sources of hypointense MRI signals such as motion artefacts, susceptibility artefacts, bleeding/hemosiderin, calcification, water-fat interfaces, and air [23,35,36].

Thus, we decided to use only MnCl<sub>2</sub> for the subsequent *in vivo* MRI scans in the second group of animals.

**Table 5 Analysis of tumour volumes detected via 7 T *in vivo* MRI in a CT1258 based *in vivo* model of prostate cancer**

Animal	Day 23; Tumour volume [mm <sup>3</sup> ]	Day 25; Tumour volume [mm <sup>3</sup> ]	Day 39; Tumour volume [mm <sup>3</sup> ]	Day 47; Tumour volume [mm <sup>3</sup> ]
10 (♀, intact)	5.16	10.76	420.45	
11 (♀, intact)		1.33	1.18	3.60
12 (♀, OHM)	8.73	12.3	271.19	
13 (♀, OHM)	19.48	29.75	148.65	

The female animals received 10<sup>3</sup> MnCl<sub>2</sub> CT1258 labelled cells. The tumour volumes are displayed for the respective days of MRI measurements after subcutaneous injection.

♀ = female animal; OHM = Ovariohysterectomised.

Moreover, as manganese is transported actively through Ca<sup>2+</sup> channels into biologically active cells, MRI enables a correlation between cellular viability and a T1-weighted positive signal [23]. Thus, information about the localisation and survival of administrated cells like in injured myocardium was generated [31-33]. SPIO labelling in contrast, does not provide any biologic information of the labelled cells, as residual SPIOs particles from dead SPIO-labelled cells are also phagocytised non-specifically by macrophages from the surrounding tissue [23,33]. After death of manganese labelled cells, Mn<sup>2+</sup> diffuses passively out of these cells resulting in reduced T1-shortening effect and loss of contrast effect [23,36]. This was also observed during the present study as the signal intensity of MnCl<sub>2</sub> labelled cells decreased (within the first group (n = 2) until 9 days after injection, within the second group (n = 18) until 16 days after injection) in a time dependent manner. In an *in vivo* study by Chung et al. [23], MnCl<sub>2</sub> labelled human embryonic stem cells (hESC) were detected through 3 T MRI until four to five days after injection. Our scans were performed in a 7 T system which might have led to the detection during longer time periods. However, in most cases, the MnCl<sub>2</sub> labelled cells were detected during the first five days comparable to the previously reported findings [23]. Regarding the cell numbers injected (10<sup>3</sup> and 10<sup>4</sup>), no significant correlation between cell numbers and signal intensity was observed. Within a total of 18 animals which were part of the second group of animals, 13 animals developed tumours which mimicked the natural behaviour of the original tumour. This demonstrates that MnCl<sub>2</sub> labelling did not alter the biological activity and characteristics of CT1258 cells.

In conventional *in vivo* studies characterising tumour development in rodent models as the study by Fork

et al., the tumour development was analysed via manual palpation whereby the tumours were allowed to grow to a size ranging from 5 to 8 mm which lasted 20 to 42 days after s.c. injection of CT1258 cells [14]. In the present study, the two animals inoculated with unlabeled cells showed comparable results to the Fork study. Due to the use of contrast enhanced 7 T MRI scans, the induced tumours were detected prior to manual palpation and in some cases earlier than 20 days after injection although lower cell numbers were applied. Taken together, the time spans to sacrifice of the unlabelled animals and the MRI contrast group were comparable to those of the Fork study.

Furthermore, the comparison of the tumours in the male animals showed a correlation between cell number injected and the tumour size and disease progression. Animals of both genders which had received  $10^3$  cells, developed tumours after comparable time periods ranging from 17 to 25 days following injections. We did not observe significant gender-dependent and hormone-status dependent effects on tumour size and progression.

Consistent with observations by Fork et al. [14] no animal developed metastases which might have been caused by fast tumour progression leading to euthanasia of the animal. Moreover, there seems to be a low disposition of CT1258 cells to metastasise as the primary tumour was obtained from a 10 year old dog which - despite of several small metastases in the mesentery - showed no signs of abnormalities [13].

The histological analysis of the tumour masses showed cells with characteristic appearances and morphologies of a prostate adenocarcinoma, comparable to the findings which were reported during establishment of the cell line [13,14].

## Conclusions

In conclusion, we demonstrate that labelling cells of the prostate cancer cell line CT1258 with  $MnCl_2$  and SPIOs represents a feasible method allowing detection through MRI in *in vitro* and *in vivo* models. This is the first study reporting  $MnCl_2$  labelling and *in vivo* tracing of prostate cancer cells allowing monitoring of tumour development in early stages *in vivo* prior to manual palpation. The opportunity to characterise early tumour development and cellular behaviour may be of major interest since it allows evaluation of agents intervening in early stages of *in vivo* tumour development. Thereby, the contrast enhanced MRI based visualisation allows calculation of actual tumour volumes at different points of time without scarifying the animal (Figure 5). Thus, in addition to a possible significant reduction of animals required for studies, the tumour development can be monitored and described in single individuals reducing inter-individual variance. The  $MnCl_2$  labelled prostate cancer cells

kept their highly tumourigenic potential in male and female NOD-scid mice indicating that the labelling does not majorly affect the cellular behaviour. Furthermore, histological analyses of the induced tumours showed the same characteristics as described for the original tumour. Consequently, the possible contrast enhanced *in vivo* visualisation of early tumour stages may be of significant benefit for the evaluation of therapeutic strategies in *in vivo* animal models used in veterinary and human medicine.

## Methods

### Cell line

The characteristics, cultivation conditions, and a basic *in vivo* growth pattern were previously described for the canine prostate cell line CT1258 [13,14].

### *In vitro* labelling of CT1258 cells with $MnCl_2$

$MnCl_2 \cdot 4H_2O$  (Appli-Chem, Darmstadt, Germany) was dissolved to a concentration of 1 M  $MnCl_2$  and sterile-filtered. Aliquots were pipetted into CT1258 cell culture flasks and mixed with the culture medium (Medium 199 (Gibco, Karlsruhe, Germany) 20% heat-inactivated fetal calf serum (PAA Laboratories GmbH, Coelbe, Germany), 200 U/ml penicillin and 200 ng/ml streptomycin (Biochrom AG, Berlin, Germany)) to a final volume of 5 ml. Labelling of the cells was performed with the following  $MnCl_2$  concentrations: 0.02 M, 0.025 M, 0.03 M, 0.035 M, 0.04 M, 0.045 M. Incubation was performed for 1.5 h at 37°C and 5%  $CO_2$ . Cells which were labelled with 0.035 M  $MnCl_2$  were also incubated for 3 h, 4 h, 5 h, 6 h and 24 h at 37°C and 5%  $CO_2$ . After incubation the labelling medium was discarded, the cell layer washed with PBS and the cells further cultivated overnight in culture medium at 37°C and 5%  $CO_2$ .

### *In vitro* labelling of CT1258 cells with SPIOs

According to an established protocol,  $5 \times 10^6$  cells were transferred in a culture flask with 5 ml culture medium and 41.15  $\mu$ l Endorem infusion suspension (Guerbet S.A., Roissy, France) according to 130 pg iron oxide nanoparticles per cell. The cells were incubated overnight at 37°C and 5%  $CO_2$ .

### Cell viability

Cell staining was performed with 500  $\mu$ l 0.5% solution of Trypane-blue (Sigma Aldrich, Munich, Germany). The cells were incubated for 10 min at room temperature, the Trypane-blue solution was discarded, the cell layer washed with PBS, the cells trypsinised with 1 ml TrypLE Express (Invitrogen, Karlsruhe, Germany) and the cell number was determined.



### Cell proliferation assay

$5 \times 10^4$   $\text{MnCl}_2$  labelled CT1258 cells/well were transferred into a 96 well plate (BD Falcon, Heidelberg, Germany) and incubated for 24 h in 100  $\mu\text{l}$  culture medium at  $37^\circ\text{C}$  and 5%  $\text{CO}_2$ . As control, unlabelled cells were co-incubated. Cell proliferation was evaluated using the Cell Proliferation ELISA, BrdU (colorimetric) kit (Roche Diagnostics, Mannheim, Germany) according to the manufacturer's instructions. The measurements and data analyses were performed with Synergy 2 multi-mode microplate reader and the Gen5<sup>TM</sup> software (BioTek, Bad Friedrichshall, Germany). A *T*-test was performed for analysis of the cell proliferation experiments.

### Agar phantom construction

A 1% agar (Invitrogen, Karlsruhe, Germany) gel solution was filled half-full into a pipette tip box (Greiner Bio-One, Frickenhausen, Germany) and an unskirted 96 well PCR plate (Eppendorf, Hamburg, Germany) was embedded onto the liquid agar solution, so that sample wells were formed. The labelled cells were trypsinised, the cell number was determined, aliquoted into 1.5 ml reaction tubes (Eppendorf, Hamburg, Germany) and pelleted. The following cell numbers of either  $\text{MnCl}_2$  or SPIOs labelled cells were used:  $7 \times 10^5$ ,  $2.5 \times 10^5$ ,  $10^5$ ,  $5 \times 10^4$ ,  $2.5 \times 10^4$ ,  $10^4$ ,  $5 \times 10^3$ , and  $10^3$ . As controls 1  $\mu\text{l}$  1 M  $\text{MnCl}_2$  solution, 1  $\mu\text{l}$  Endorem solution,  $10^5$  unlabelled cells and 30  $\mu\text{l}$  culture medium were used. The cell aliquots and controls were mixed with 30  $\mu\text{l}$  hand-warm 4% gelatine solution and the samples were pipetted into the wells of the polymerised agar phantom. The air bubbles were removed. After polymerisation, the phantom was covered with 1% agar gel and air bubbles were removed. The plastic box was removed prior to MRI scans.

### Animals

Prior to the MRI contrast scanning analysis two male NOD.CB17-*Prkdc<sup>scid</sup>/J* (in the following NOD-Scid) mice were inoculated with  $10^4$  unlabelled CT1258 cells subcutaneously at the abdominal flank. We monitored the tumour growth by regular daily observation and manual palpation.

The MRI contrast study involved 20 NOD.CB17-*Prkdc<sup>scid</sup>/J* mice (6 female, 14 male). Three female and six male animals were ovariectomised/and castrated, respectively.

All animals were bred and maintained in a protected environment at the Central Animal Facility of the Hannover Medical School. Mice were fed autoclaved food and water and any manipulation was performed in a laminar flow hood. The animals were observed daily and euthanasia was carried out if necessary, depending on the clinical condition, tumour size, and occurrence of tumor mass ulceration. The animals were

euthanised by exsanguination after inhalation of  $>70\%$   $\text{CO}_2$ . The study was approved by the Lower Saxony State Office of Consumer Security and Food Safety (33-42502-05/950).

### Inoculation of labelled cells

Aliquots of the respective cell number/animal (either  $10^3$  or  $10^4$  cells) were transferred into 1.5 ml cups. The cells were centrifuged for 10 min at 1,000 rpm and the cell pellet was washed twice with sterile PBS. The cells were resuspended in 200  $\mu\text{l}$  PBS, aspirated into Insulin-Syringes (BD Micro-Fine, BD, Heidelberg, Germany), and injected subcutaneously into the abdominal flank of the respective animals.

Altogether 19 animals were inoculated with  $10^3$  (6 female, 8 male) or  $10^4$  (5 male)  $\text{MnCl}_2$  labelled cells. One male animal was inoculated with  $10^4$  SPIOs labelled cells.

### Autopsy and histological staining

Animals were autopsied immediately after euthanasia. Tumour masses were fixed in 4% buffered formalin (pH 7.2) embedded in paraffin. Sections (4  $\mu\text{m}$  thick) were stained with hematoxylin and eosin.

### MRI Scans

The agar phantom was scanned with a 1 T MRI system (Siemens Magnetom Expert, Erlangen, Germany) and data were analysed with dicomPACS version 5.2 (Oehm and Rehbein, Rostock, Germany). T1 weighted MRI scanning parameters were as follows: pulse repetition time (TR) = 330 ms, echo time (TE) = 12 ms, flip angle (FA) =  $90^\circ$ , slice thickness (ST) = 3 mm. T2\* weighted MRI scanning parameters were: TR = 800 ms, TE = 26 ms, FA =  $20^\circ$ , ST = 2 mm.

*In vivo* MRI was performed on a 7 T Bruker Pharmascan 70/16 (Bruker Biospin, Ettlingen, Germany) under Paravision 5.0 equipped with a 6 cm Volume Resonator. Anaesthesia of the animals was maintained with a concentration of 1–2% isoflurane and the body temperature was held at approximately  $37^\circ\text{C}$  using a temperature control unit (Small Animal Instruments, Stony Brook, NY, USA). The animals were divided into two groups.

Within the first group, two males received  $10^4$  cells labelled with either  $\text{MnCl}_2$  or SPIOs subcutaneously into the left abdominal flank. The animals were scanned on day 1, 4, 9, 15 and 28.

Although in general RARE and FSE MRI sequences are very similar we have chosen the standard Bruker Turbo-RARE for easy comparison with other groups and a modified FSE Protocol for the detection of our labeled tumour cells.

In order to nearly null the signal from the surrounding tissue an Inversion pulse before the normal pulse sequence is applied. The FSE tailored to T2 contrast has

decreased scan time allowing for more signal averages and higher resolution. The drawbacks are some edge blurring and brighter fat due to lack of J-coupling. Scan parameters were as follows: Fast Spin Echo (FSE) T1: TR = 1300 ms, TE = 9.5 ms, ST = 1 mm; FSE T2: TR = 2500 ms, TE = 36 ms, 2 echoes; (Turbo-RARE) Rapid Acquisition with Relaxation Enhancement T2: TR = 2500 ms, TE = (eff) 36 ms, 1 echo, ST = 1 mm; T2\*: Multi Gradient Echo (MGE) TR = 2000 ms, TE = 9 ms, FA = 30°, ST = 1 mm. The second group contained 18 animals (6 female, 12 male) which received either 10<sup>3</sup> or 10<sup>4</sup> MnCl<sub>2</sub> labelled cells subcutaneously into the right abdominal flank. The animals were divided into two subgroups. In the first subgroup (n = 8; 4 castrated, 4 intact male mice) the animals were scanned on days 1, 4, 8, 10, 15, 17, 22, 24, and 43. The animals of the second subgroup (n = 10; 3 ovariectomised, 3 intact female mice, 2 castrated, 2 intact male mice) were scanned on days 2, 10, 16, 23, 25, 39, 47, 53, 60, and 67. Scan parameters were as follows: RARE T1: TR = 1300 ms, TE = 9 ms, ST = 1 mm, Turbo-RARE T2: TR = 2500 ms, TE = (eff) 36 ms, 1 echo, ST = 1 mm.

#### MRI data analysis

MRI image data were analysed with the ITK-SNAP 2.1.4-rc1 software [38] (<http://www.itksnap.org/>). Tumour sizes in [mm<sup>3</sup>] were determined threefold and the mean value was calculated.

#### Competing interests

The authors declare that they have no competing interests.

#### Authors' contributions

KAS cell culture work, labelling with MnCl<sub>2</sub>, viability and cytotoxicity testing, assistance with agar phantom construction, assistance with MRI scans and interpretation of data, analysis of tumour volumes, partial manuscript drafting, MM performed MRI scans and supervised the data analyses, partial manuscript drafting and study design, SG performed castration of mice, autopsy and immunohistochemistry, partial manuscript drafting, MM2 performed the *in vivo* inoculation of the NOD-Scid mice, SW performed the ironoxide nanoparticle labelling and agar phantom construction, PW performed the *in vivo* inoculation of the NOD-Scid mice, MD supervised the *in vivo* work, partial study design, partial manuscript drafting, JB, head of the Centre for Human Genetics Bremen, performed partial study design, HME partial study design, coordination and supervision of cell culture and contrast agent labelling and *in vitro* work, partial manuscript drafting and finalisation, HJH, head of the Institute of Laboratory Animal Science, performed partial study design, approved the final manuscript, IN initiated the study and coordinated the operational procedure, approved the final manuscript. All authors read and approved the final manuscript.

#### Acknowledgements

The work was funded by the German Research Foundation (DFG) grant 299/9-1 and supported by the cluster of excellence REBIRTH.

#### Author details

<sup>1</sup>Small Animal Clinic and Research Cluster of Excellence "REBIRTH", University of Veterinary Medicine Hannover, Hannover, Germany. <sup>2</sup>Center for Human Genetics, University of Bremen, Bremen, Germany. <sup>3</sup>Institute of Laboratory Animal Science and Research Cluster of Excellence "REBIRTH" (AG36), Hannover Medical School, Hannover, Germany. <sup>4</sup>Institute of Laboratory Animal Science, Hannover Medical School, Hannover, Germany.

Received: 2 December 2011 Accepted: 26 June 2012

Published: 11 July 2012

#### References

1. Jemal A, Bray F, Center MM, Ferlay J, Ward E, Forman D: **Global cancer statistics**. *CA: a cancer journal for clinicians* 2011, **61**(2):69–90.
2. Ferlay J, Shin HR, Bray F, Forman D, Mathers C, Parkin D: *GLOBOCAN 2008, Cancer Incidence and Mortality Worldwide: IARC No. 10*. Lyon, France: International Agency for Research on Cancer; 2010. Available from: <http://globocan.iarc.fr> 2008.
3. Sobel RE, Sadar MD: **Cell lines used in prostate cancer research: a compendium of old and new lines—part 1**. *J Urol* 2005, **173**(2):342–359.
4. Sobel RE, Sadar MD: **Cell lines used in prostate cancer research: a compendium of old and new lines—part 2**. *J Urol* 2005, **173**(2):360–372.
5. Pienta KJ, Abate-Shen C, Agus DB, Attar RM, Chung LW, Greenberg NM, Hahn WC, Isaacs JT, Navone NM, Peehl DM, Simons JW, Solit DB, Soule HR, VanDyke TA, Weber MJ, Wu L, Vessella RL: **The current state of preclinical prostate cancer animal models**. *Prostate* 2008, **68**(6):629–639.
6. Waters DJ, Sakr WA, Hayden DW, Lang CM, McKinney L, Murphy GP, Radinsky R, Ramoner R, Richardson RC, Tindall DJ: **Workgroup 4: spontaneous prostate carcinoma in dogs and nonhuman primates**. *Prostate* 1998, **36**(1):64–67.
7. Fan TM, de Lorimier LP: **Tumors of the male reproductive system**. In *Withrow and MacEwen's Small Animal Clinical Oncology*. 4th edition. Edited by Withrow SJ, Vail DM. St Louis: Saunders; 2007:637–648.
8. Waters DJ, Bostwick DG: **The canine prostate is a spontaneous model of intraepithelial neoplasia and prostate cancer progression**. *Anticancer Res* 1997, **17**(3A):1467–1470.
9. Bell FW, Klausner JS, Hayden DW, Feeney DA, Johnston SD: **Clinical and pathologic features of prostatic adenocarcinoma in sexually intact and castrated dogs: 31 cases (1970–1987)**. *Journal of the American Veterinary Medical Association* 1991, **199**(11):1623–1630.
10. Cornell KK, Bostwick DG, Cooley DM, Hall G, Harvey HJ, Hendrick MJ, Pauli BU, Render JA, Stoica G, Sweet DC, Waters DJ: **Clinical and pathologic aspects of spontaneous canine prostate carcinoma: a retrospective analysis of 76 cases**. *Prostate* 2000, **45**(2):173–183.
11. Johnston SD, Kamolpatana K, Root-Kustritz MV, Johnston GR: **Prostatic disorders in the dog**. *Anim Reprod Sci* 2000, **60–61**:405–415.
12. Leroy BE, Northrup N: **Prostate cancer in dogs: comparative and clinical aspects**. *Vet J* 2009, **180**(2):149–162.
13. Winkler S, Murua Escobar H, Eberle N, Reimann-Berg N, Nolte I, Bullerdiek J: **Establishment of a cell line derived from a canine prostate carcinoma with a highly rearranged karyotype**. *J Hered* 2005, **96**(7):782–785.
14. Fork MA, Murua Escobar H, Soller JT, Sterenczak KA, Willenbrock S, Winkler S, Dorsch M, Reimann-Berg N, Hedrich HJ, Bullerdiek J, Nolte I: **Establishing an *in vivo* model of canine prostate carcinoma using the new cell line CT1258**. *BMC cancer* 2008, **8**:240.
15. Eaton CL, Pierrepont CG: **Growth of a spontaneous canine prostatic adenocarcinoma *in vivo* and *in vitro*: isolation and characterization of a neoplastic prostatic epithelial cell line, CPA 1**. *Prostate* 1988, **12**(2):129–143.
16. Anidjar M, Villette JM, Devauchelle P, Delisle F, Cotard JP, Billotey C, Cochand-Priollet B, Copin H, Barnoux M, Triballeau S, Rain JD, Fiet J, Teillac P, Berthon P, Cussenot O: ***In vivo* model mimicking natural history of dog prostate cancer using DPC-1, a new canine prostate carcinoma cell line**. *Prostate* 2001, **46**(1):2–10.
17. LeRoy BE, Thudi NK, Nadella MV, Toribio RE, Tannehill-Gregg SH, van Bokhoven A, Davis D, Corn S, Rosol TJ: **New bone formation and osteolysis by a metastatic, highly invasive canine prostate carcinoma xenograft**. *Prostate* 2006, **66**(11):1213–1222.
18. Thudi NK, Shu ST, Martin CK, Lanigan LG, Nadella MV, Van Bokhoven A, Werbeck JL, Simmons JK, Murahari S, Kisseberth WC, Breen M, Williams C, Chen CS, McCauley LK, Keller ET, Rosol TJ: **Development of a brain metastatic canine prostate cancer cell line**. *Prostate* 2011, **71**(12):1251–1263.
19. Bernsen MR, Moelker AD, Wielopolski PA, van Tiel ST, Krestin GP: **Labelling of mammalian cells for visualisation by MRI**. *Eur Radiol* 2009, **20**(2):255–274.
20. Himmelreich U, Hoehn M: **Stem cell labeling for magnetic resonance imaging**. *Minim Invasive Ther Allied Technol* 2008, **17**(2):132–142.
21. Bulte JW: ***In vivo* MRI cell tracking: clinical studies**. *Ajr* 2009, **193**(2):314–325.
22. Liu W, Frank JA: **Detection and quantification of magnetically labeled cells by cellular MRI**. *Eur J Radiol* 2009, **70**(2):258–264.

23. Chung J, Yamada M, Yang PC: **Magnetic resonance imaging of human embryonic stem cells.** *Current protocols in stem cell biology* 2009, **10**:5A.3.1–5A.3.9.
24. Huang HC, Chang PY, Chang K, Chen CY, Lin CW, Chen JH, Mou CY, Chang ZF, Chang FH: **Formulation of novel lipid-coated magnetic nanoparticles as the probe for in vivo imaging.** *J Biomed Sci* 2009, **16**:86.
25. Rodriguez O, Fricke S, Chien C, Dettin L, VanMeter J, Shapiro E, Dai HN, Casimiro M, Ileva L, Dagata J, Johnson MD, Lisanti MP, Koretsky A, Albanese C: **Contrast-enhanced in vivo imaging of breast and prostate cancer cells by MRI.** *Cell Cycle* 2006, **5**(1):113–119.
26. Koretsky AP, Silva AC: **Manganese-enhanced magnetic resonance imaging (MEMRI).** *NMR Biomed* 2004, **17**(8):527–531.
27. Silva AC, Lee JH, Aoki I, Koretsky AP: **Manganese-enhanced magnetic resonance imaging (MEMRI): methodological and practical considerations.** *NMR Biomed* 2004, **17**(8):532–543.
28. Wendland MF: **Applications of manganese-enhanced magnetic resonance imaging (MEMRI) to imaging of the heart.** *NMR Biomed* 2004, **17**(8):581–594.
29. Silva AC, Bock NA: **Manganese-enhanced MRI: an exceptional tool in translational neuroimaging.** *Schizophr Bulletin* 2008, **34**(4):595–604.
30. Gimi B, Leoni L, Desai T, Magin RL, Roman BB: **Imaging of pancreatic beta cell function by Mn<sup>2+</sup>-enhanced MRI.** In Edited by. Honolulu, Hawaii: Hawaii convention center; 2002:18–24. May 2002.
31. Aoki I, Takahashi Y, Chuang KH, Silva AC, Igarashi T, Tanaka C, Childs RW, Koretsky AP: **Cell labeling for magnetic resonance imaging with the T1 agent manganese chloride.** *NMR Biomed* 2006, **19**(1):50–59.
32. Yamada M, Yang P: **In vitro labeling of human embryonic stem cells for magnetic resonance imaging.** *J Vis Exp* 2008, (17):. doi:10.3791/827.
33. Yamada M, Gurney PT, Chung J, Kundu P, Drukker M, Smith AK, Weissman IL, Nishimura D, Robbins RC, Yang PC: **Manganese-guided cellular MRI of human embryonic stem cell and human bone marrow stromal cell viability.** *Magn Reson Med* 2009, **62**(4):1047–1054.
34. Sotak CH, Sharer K, Koretsky AP: **Manganese cell labeling of murine hepatocytes using manganese(III)-transferrin.** *Contrast media & molecular imaging* 2008, **3**(3):95–105.
35. Na HB, Lee JH, An K, Park YI, Park M, Lee IS, Nam DH, Kim ST, Kim SH, Kim SW, Lim KH, Kim KS, Kim SO, Hyeon T: **Development of a T1 contrast agent for magnetic resonance imaging using MnO nanoparticles.** *Angew Chem* 2007, **46**(28):5397–5401. International ed.
36. Gilad AA, Walczak P, McMahon MT, Na HB, Lee JH, An K, Hyeon T, van Zijl PC, Bulte JW: **MR tracking of transplanted cells with "positive contrast" using manganese oxide nanoparticles.** *Magn Reson Med* 2008, **60**(1):1–7.
37. Himmelreich U, Dresselaers T: **Cell labeling and tracking for experimental models using magnetic resonance imaging.** *Methods* 2009, **48**(2):112–124. San Diego, Calif.
38. Yushkevich PA, Piven J, Hazlett HC, Smith RG, Ho S, Gee JC, Gerig G: **User-guided 3D active contour segmentation of anatomical structures: significantly improved efficiency and reliability.** *NeuroImage* 2006, **31**(3):1116–1128.

doi:10.1186/1471-2407-12-284

**Cite this article as:** Sterenczak *et al.*: Longitudinal MRI contrast enhanced monitoring of early tumour development with manganese chloride (MnCl<sub>2</sub>) and superparamagnetic iron oxide nanoparticles (SPIOs) in a CT1258 based *in vivo* model of prostate cancer. *BMC Cancer* 2012 **12**:284.

**Submit your next manuscript to BioMed Central and take full advantage of:**

- Convenient online submission
- Thorough peer review
- No space constraints or color figure charges
- Immediate publication on acceptance
- Inclusion in PubMed, CAS, Scopus and Google Scholar
- Research which is freely available for redistribution

Submit your manuscript at  
www.biomedcentral.com/submit

