

## Prognostic Significance of Aquaporin 5 Expression in Non-small Cell Lung Cancer

Young Min Jo · Tae In Park  
Hwa Young Lee<sup>1</sup> · Ji Yun Jeong  
Won Kee Lee<sup>2</sup>

Department of Pathology, Kyungpook National University Hospital, Kyungpook National University School of Medicine, Daegu; <sup>1</sup>Department of Pathology, Kyungpook National University School of Medicine, Daegu; <sup>2</sup>Biostatistics, Biomedical Research Institute, Kyungpook National University School of Medicine, Daegu, Korea

Received: August 31, 2015  
Revised: October 30, 2015  
Accepted: October 30, 2015

### Corresponding Author

Tae In Park, MD, PhD  
Department of Pathology, Kyungpook National University Hospital, Kyungpook National University School of Medicine, 680 Gukchaebosang-ro, Jung-gu, Daegu 41944, Korea  
Tel: +82-53-200-4854  
Fax: +82-53-426-1525  
E-mail: tipark@knu.ac.kr

**Background:** Aquaporins are water channel proteins that play a major role in the movement of water in various human tissues. Recently, it has been found that aquaporins have influence in the carcinogenesis of human malignancies. We analyzed the prognostic impact of aquaporin 5 (AQP5) in non-small lung cancer (NSCLC). **Methods:** Seventy-six cases of NSCLC were studied, including 44 cases of adenocarcinoma (ADC) and 32 cases of squamous cell carcinoma (SQCC). Tissue microarray was constructed and immunohistochemical staining for AQP5 was performed. **Results:** AQP5 was positive in 59.2% of the total enrolled NSCLCs (63.7% in ADC and 53.1% in SQCC). The difference in expression of AQP5 according to the histologic grade of the tumor was significant ( $p < .047$ ), but not in a serial order. When ADC and SQCC were separately evaluated, no significant difference was observed according to the histologic grade of the tumor ( $p = .076$  in ADC and  $p = .631$  in SQCC). No difference was observed between AQP5 expression and other demographic data and tumor characteristics. Disease-free survival (DFS) was higher in AQP5 negative cases than positive cases in ADC ( $p = .047$ ), but no significance was found in SQCC ( $p = .068$ ). We were unable to find a significance between AQP5 overexpression and overall survival in either ADC ( $p = .210$ ) or SQCC ( $p = .533$ ). **Conclusions:** AQP5 expression is associated with DFS in ADC of the lung and tumor grade of NSCLC. The present study suggests that AQP5 can be a prognostic factor of NSCLC.

**Key Words:** Aquaporin 5; Carcinoma, non-small cell lung; Adenocarcinoma; Carcinoma, squamous cell

Lung cancer is a leading cause of cancer-related morbidity and mortality worldwide, and non-small cell lung cancer (NSCLC), which includes adenocarcinoma (ADC) and squamous cell carcinoma (SQCC), is the most prevalent subtype.<sup>1</sup> Despite the discovery of molecular mutations and advances in diagnosis and treatment, the prognosis for patients with NSCLC remains poor, and a considerable number of patients experience recurrence of their disease. Therefore, there is a strong need for reliable biomarkers associated with various characteristics of patients with tumors that can predict the prognosis of NSCLCs.

In recent years, molecules expected to reflect the prognosis of patients with NSCLCs have been studied worldwide. Aquaporin (AQP) is one of such molecules. AQP is a water channel protein and plays a major role in transcellular water movement and homeostasis in various human tissues.<sup>2,3</sup> It is a family of transmembrane proteins, and about 10 distinct subtypes of AQPs have been discovered.<sup>3</sup> Recent studies have reported that certain

subtypes of AQPs play a role in carcinogenesis and tumor progression in many human malignancies including colon cancer, pancreatic cancer, brain tumors, and renal cell carcinoma.<sup>4-7</sup> Although the role of AQPs in carcinogenesis has not been clearly defined, an ectopic overexpression of AQPs is known to promote the phosphorylation of a cAMP-protein kinase consensus site in the cytoplasmic area of AQP, which is the transcellular protein. This phosphorylation is also preferentially found in tumors.<sup>8</sup> AQPs are also thought to be related to angiogenesis, an essential step in the growth, invasion, and metastasis of a tumor. Vacca *et al.*<sup>9</sup> reported that AQPs are expressed in higher levels in the bone marrow tissues in active multiple myeloma than in non-active multiple myeloma tissues. In this study, immunohistochemical staining for AQP1 revealed significantly greater microvessel staining patterns in active multiple myeloma tissues compared to non-active multiple myeloma tissues. In view of the functional role of AQPs, AQP1 is one of the delayed response genes, and it

is thought to be involved in cell migration and angiogenesis.<sup>10,11</sup> AQP3 and AQP5, other members of transmembrane channel proteins, are known to induce the process of lymphocyte activation.<sup>12</sup> Notably, a few studies have been conducted regarding AQPs in lung cancer. In one study, Chae *et al.*<sup>13</sup> reported that the ectopic expression of AQP5 in the NIH3T3 cell, the murine fibroblast cell line, and BEAS-SB cell, the normal lung cell line, resulted in a phenotypic change both *in vivo* and *in vitro*. This change seemed to be caused by the signaling pathway activated by Ras. In another study, Guo and Jin<sup>14</sup> reported that the nuclear factor of activated T-cells 5 (NFAT5), which is an osmoregulated transcription factor, and AQP5 are upregulated in ADC of the lung. In addition, knockdown of each *NFAT5* or *AQP5* gene inhibits proliferation and migration of ADC cells.

Laboratories worldwide are studying the molecules and pathways associated with the carcinogenesis of lung cancer, looking for a correlation with prognostic significance in these patients. In our study, we evaluated the expression of AQP5 in NSCLC and its relationship with various clinicopathologic features. We also examined the prognostic impact of AQP5 in NSCLC.

## MATERIALS AND METHODS

### Patients and tissue selection

All tissues used in this study were formalin-fixed and paraffin-embedded NSCLC tissues obtained from the Kyungpook National University Hospital between 1998 and 2008. Clinicopathologic information was obtained from electronic medical records. Two pathologists examined the slides of selected cases and reconfirmed the diagnoses of ADC and SQCC according to the World Health Organization classifications. The pathologic TNM stages were evaluated based on the seventh edition of the American Joint Committee on Cancer (AJCC) cancer staging system. A total of 385 cases of NSCLC were identified, of which 338 cases were ADC and SQCC. Other types of NSCLC such as large cell neuroendocrine carcinoma were excluded due to their rare incidence. However, only 76 cases were used in this study; cases with loss of tissue due to other experiments, cases lost to follow-up, and cases that lacked certain clinicopathologic data were all excluded. Consequently, 44 cases of ADC and 32 cases of SQCC were enrolled in the study. This study has been approved by the Institutional Review Board of Kyungpook National University.

### Tissue microarray and immunohistochemical staining

Tissue microarrays were constructed from the representative

tumor areas, each core measuring 3 mm in diameter. Normal human lung tissues were used as controls. Immunohistochemical staining was performed using the BenchMark automated staining instrument (Ventana Medical System, Tucson, AZ, USA). The AQP5 antibody was an affinity-purified goat antibody, used at a dilution of 1:50. Tissue sections were cut in 4  $\mu$ m thickness and deparaffinized in xylene, rehydrated in three graded alcohol chambers, and treated with 3% hydrogen peroxide in methanol. The avidin-biotin-peroxidase technique was used for visualization (DAKO LSAB Kit, DAKO Cytomation, Carpinteria, CA, USA). All the stained slides were examined by two pathologists who were blinded from all clinicopathologic data.

### Scoring of AQP5 immunohistochemistry

For semi-quantitative analysis of the AQP5 immunoreactivity, we used H-score method.<sup>15</sup> All cells had cytoplasmic staining pattern. We counted 100 tumor cells in the hot spot, and the H-score was calculated by adding the percentages of strongly stained (3  $\times$ ), moderately stained (2  $\times$ ), and weakly stained (1  $\times$ ) nuclei, resulting in a possible range of 0–300. Two pathologists evaluated and obtained this score. We divided the H-score interval into 0–15 (less than 5% of the maximum score, AQP5 negative), 15–75 (5%–25%, AQP5 weak positivity, 1 +), 75–150 (25%–50%, AQP5 moderate positivity, 2 +), and over 151 (50%–100%, AQP5 strong positivity, 3 +). The median values of H-score for each interval were 4 for negative cases, 53 for weak, 108 for moderate, and 267 for strong staining. We considered over 1 + immunohistochemical staining as positive.

### Statistical analysis

Statistical analysis was performed using SAS ver. 9.4 (SAS Institute Inc., Cary, NC, USA) and R ver. 3.2.1 (R Foundation for Statistical Computing, Vienna, Austria), and the t test and log-rank test were used. Patient's mean age, histologic grade, and tumor stage were evaluated by t test. Survival curves were produced by log-rank test to evaluate the disease-free survival (DFS) status and overall survival (OS) status. Age, sex, histological grade, and tumor stage were accounted. All p-values were two-sided, and differences at  $p < .05$  were considered statistically significant.

## RESULTS

### Patient characteristics

Patient characteristics are shown in Table 1. Of the 76 cases, 52 were men and 24 were women. The mean age was 64 years (range, 41 to 82 years). All cases were diagnosed as either ADC

**Table 1.** Association between AQP5 expression, demographic data, and tumor characteristics

| Clinical and tumor characteristic | AQP5 status in NSCLC   |                        | p-value |
|-----------------------------------|------------------------|------------------------|---------|
|                                   | AQP5 (-) (n=31, 40.8%) | AQP5 (+) (n=45, 59.2%) |         |
| Age, mean ± SD (range, yr)        | 64 ± 8.3 (41–78)       | 64 ± 8.1 (49–82)       | .985    |
| Sex                               |                        |                        |         |
| Male                              | 22 (42.3)              | 30 (57.7)              | .692    |
| Female                            | 9 (37.5)               | 15 (62.5)              |         |
| Histologic subtype                |                        |                        |         |
| Adenocarcinoma                    | 16 (36.4)              | 28 (63.6)              | .357    |
| Squamous cell carcinoma           | 15 (47)                | 17 (53)                |         |
| Grade                             |                        |                        |         |
| Well differentiated               | 7 (36.9)               | 12 (63.1)              | .047    |
| Moderately differentiated         | 22 (51.2)              | 21 (48.8)              |         |
| Poorly differentiated             | 2 (14.3)               | 12 (85.7)              |         |
| Grade among ADCs                  |                        |                        |         |
| Well differentiated               | 5 (38.5)               | 8 (61.5)               | .076    |
| Moderately differentiated         | 10 (50)                | 10 (50)                |         |
| Poorly differentiated             | 1 (9.1)                | 10 (90.9)              |         |
| Grade among SQCCs                 |                        |                        |         |
| Well differentiated               | 2 (33.3)               | 4 (66.7)               | .631    |
| Moderately differentiated         | 12 (52.2)              | 11 (47.8)              |         |
| Poorly differentiated             | 1 (33.3)               | 2 (66.7)               |         |
| T stage                           |                        |                        |         |
| T1                                | 7 (43.7)               | 9 (56.3)               | .305    |
| T2                                | 16 (38.1)              | 26 (61.9)              |         |
| T3                                | 4 (36.4)               | 7 (63.6)               |         |
| T4                                | 4 (57.2)               | 3 (42.8)               |         |
| N stage                           |                        |                        |         |
| N0                                | 20 (40.8)              | 29 (59.2)              | .479    |
| N1                                | 4 (30.8)               | 9 (69.2)               |         |
| N2                                | 4 (40)                 | 6 (60)                 |         |
| N3                                | 3 (75)                 | 1 (25)                 |         |
| TNM stage                         |                        |                        |         |
| I                                 | 18 (50)                | 18 (50)                | .094    |
| II                                | 7 (28)                 | 18 (72)                |         |
| III                               | 4 (30.8)               | 9 (69.2)               |         |
| IV                                | 0                      | 0                      |         |

Values are presented as number (%) unless otherwise indicated.

AQP5, aquaporin 5; NSCLC, non-small lung cancer; SD, standard deviation; ADC, adenocarcinoma; SQCC, squamous cell carcinoma.

(n = 44) or SQCC (n = 32). The most prevalent histologic grade was moderately differentiated, with 43 cases (56.6%). The pathologic stages were as follows: stage I (n = 36, 47.3%), stage II (25, 32.9%), stage III (15, 19.8%), and stage IV (0, 0%). AQP5 showed significantly different expressions depending on the histologic grade ( $p < .047$ ), but not in a serial order. When ADC and SQCC were separately evaluated, there was no significance regarding the histologic grade (in ADC,  $p = .076$  and in SQCC,  $p = .631$ ). No difference was identified between AQP5 expression and other clinical and tumor characteristics. We included N3 patients who underwent surgery due to tumor burden. In all cases, complete resection was performed, and resection margins were free from tumor in all cases.

### AQP5 immunoexpression

Following immunohistochemical staining, AQP5 expression was evaluated by H-score with staining intensity in the hot spot and categorized into the following: no staining (-), weak or mild staining (1+), moderate staining (2+), and strong staining (3+). The representative images of each score are shown in Fig. 1 and the results are shown in Table 2. The positive cases totaled 28 (57.9%) in ADC and 17 (42.1%) in SQCC. Specifically, 1+, 2+, and 3+ were scored in six ADC and three SQCC cases (total nine), seven ADC and six SQCC cases (total 13), and 15 ADC and eight SQCC cases (total 23), respectively.



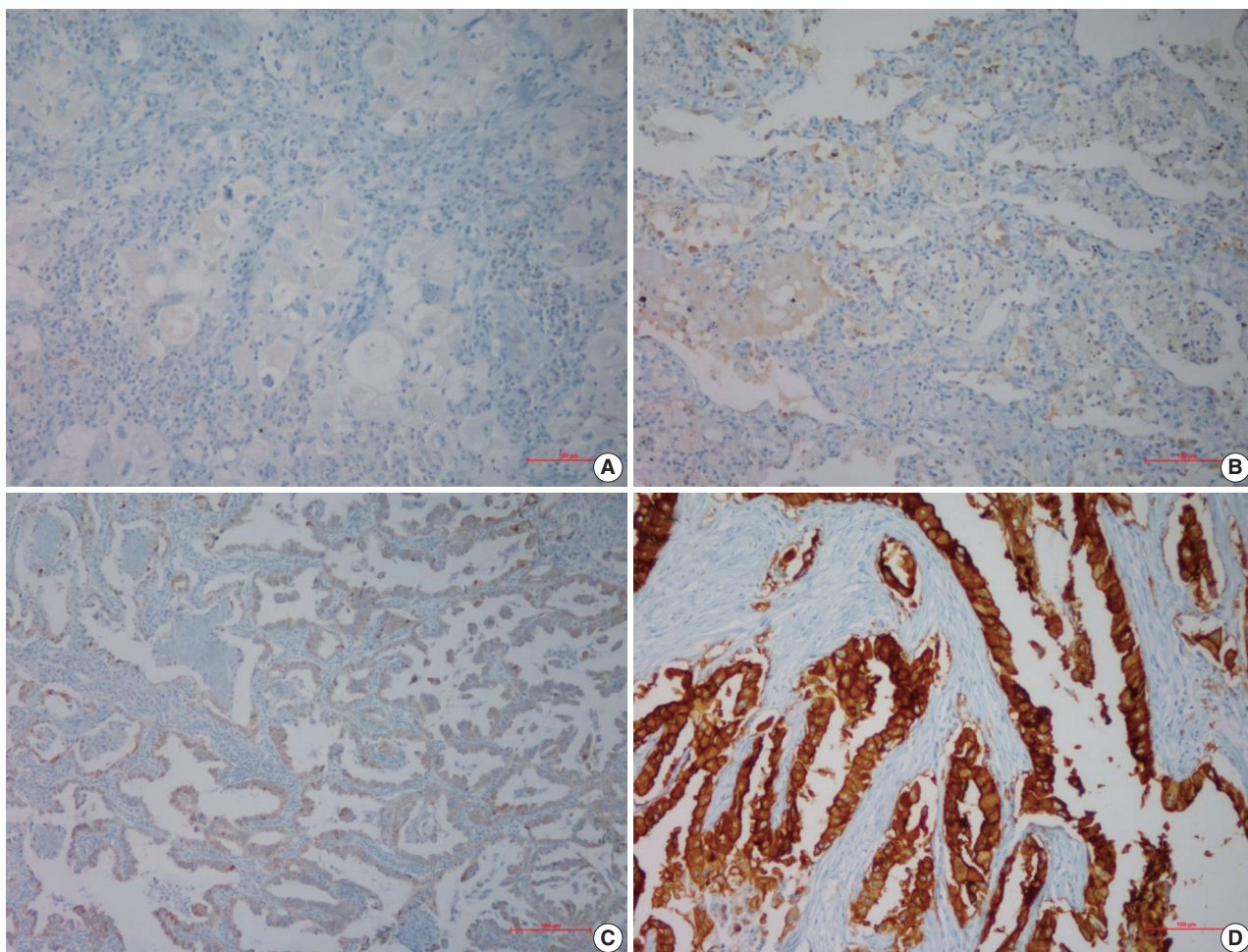

**Fig. 1.** Immunohistochemical staining with aquaporin 5. (A) No staining (0). (B) Weak, mild staining (1+). (C) Moderate staining (2+). (D) Strong staining (3+).

**Table 2.** Histologic subtype of non-small cell lung cancer and aquaporin 5 immunohistochemical staining status

| Aquaporin 5 immunohistochemical staining status | 0         | 1+       | 2+        | 3+        | Total     |
|---|-----------|----------|-----------|-----------|-----------|
| Adenocarcinoma                                  | 16 (36.3) | 6 (13.6) | 7 (15.9)  | 15 (34.2) | 44 (57.9) |
| Squamous cell carcinoma                         | 15 (46.9) | 3 (9.3)  | 6 (18.8)  | 8 (25)    | 32 (42.1) |
| Total   | 31 (40.8) | 9 (11.8) | 13 (17.1) | 23 (30.3) | 76 (100)  |

Values are presented as number (%).

### Prognostic impact of AQP5 in NSCLC

We had long-term follow-up data for all patients included in this study, ranging from 1 year to 9 years. Within that period, 31 patients died of primary lung cancer or related complications. Eighteen of the 44 patients with ADC and 13 of the 32 patients with SQCC died. Seven cases of death in ADC were due to the primary disease and others deaths were due to complications including pneumonia, cachexia and treatment related death. In SQCC, five cases were died due to the primary disease and others were due to complications. The number of patients with re-

current lung cancer was 21 in ADC and 12 in SQCC. DFS and OS along with AQP5 positive and negative cases are shown in Fig. 2 for ADC and in Fig. 3 for SQCC. In the log-rank test graph, AQP5 positive cases are represented with a dotted line and AQP5 negative cases are represented with a solid line in both ADC and SQCC with 95% confidence interval.

In the DFS graph, the p-value of AQP5 positive patients is .047 in ADC, which shows the significance in terms of prognostic impact. However, the other parameters were not significant, as shown in Figs. 2 and 3. We did find more correlation with



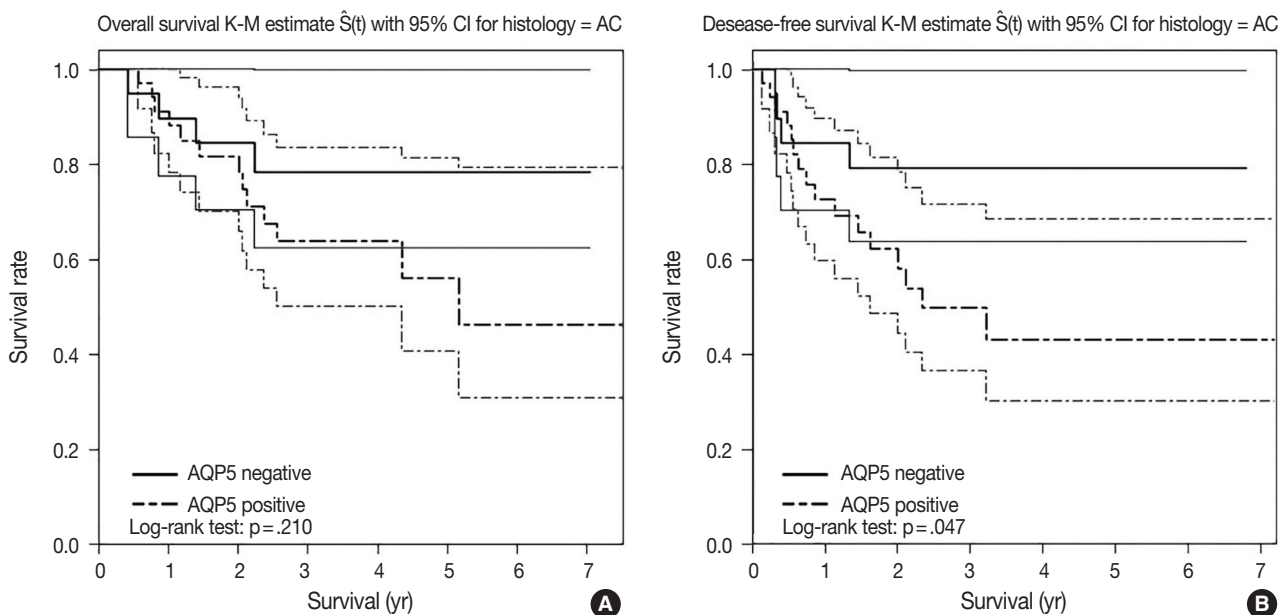

**Fig. 2.** Overall survival (A) and disease-free survival (B) graphs with log-rank test in adenocarcinoma. Aquaporin 5 (AQP5) positive and negative cases are illustrated with bold dotted and solid lines, respectively. A 95% confidence interval (CI) is included in this graph and illustrated with fine dotted and solid lines. KM, Kaplan-Meier; AC, adenocarcinoma.



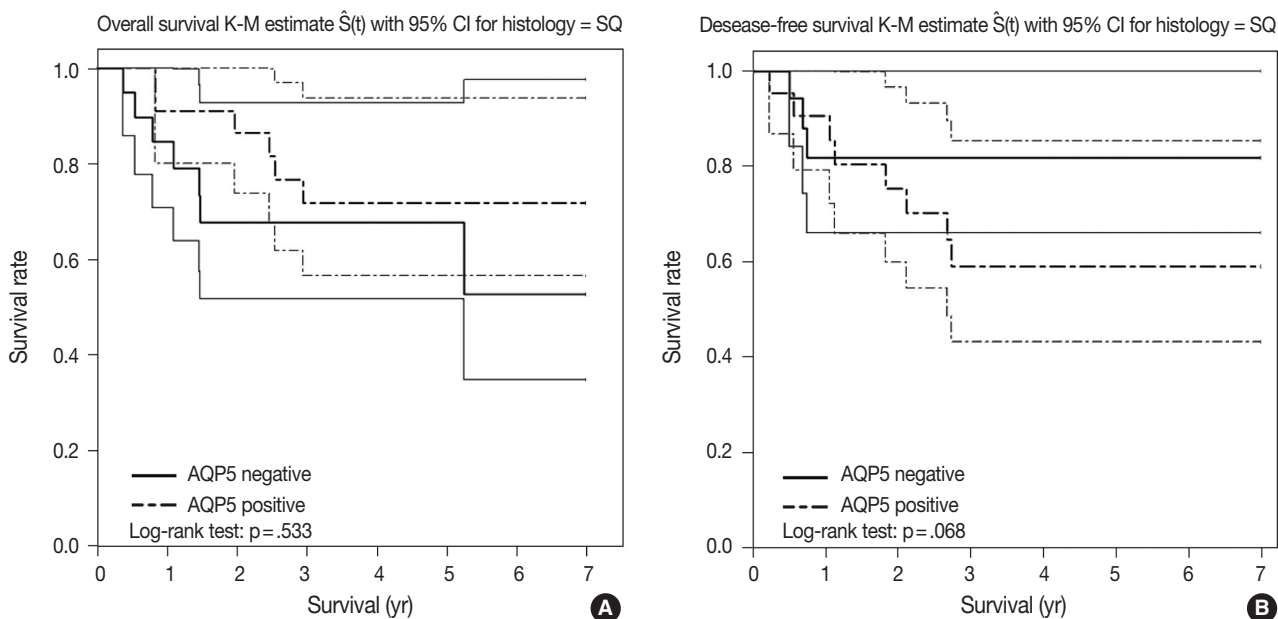

**Fig. 3.** Overall survival (A) and disease-free survival (B) graph with log-rank test in squamous cell carcinoma. Aquaporin 5 (AQP5) positive and negative cases are illustrated with bold dotted and solid lines, respectively. A 95% confidence interval (CI) is included in this graph and illustrated with fine dotted and solid lines. KM, Kaplan-Meier; SQ, squamous cell carcinoma.

AQP5 positive status in the earlier stage (stage I) than in the higher stages in the DFS, but statistical correlation was not significant ( $p = .152$  vs.  $p = .929$ ). Meanwhile, recurrence rate, stage at the time of diagnosis and the cause of patient death (primary disease vs. other complications) did not correlate with the AQP5 status.

## DISCUSSION

Although the role of AQP5 in both normal control and tumor tissue has not been clarified, few studies have reported the effect of AQPs in carcinogenesis and tumor progression. Some studies reported that expression of AQP1 was frequently involved in the

development of colon cancer, pancreatic cancer, brain tumors, and renal cell carcinoma with paralleling angiogenesis.<sup>5,6</sup> Additionally, AQP5 expression in various human cancers has been studied. Burghardt *et al.*<sup>7</sup> reported the expression of AQP5 in pancreatic cancer and ovarian cancer. In another study conducted by Kang *et al.*,<sup>16</sup> AQP5 showed a good correlation with lymph node metastasis in patients with colon cancer, but the OS or DFS was not found to be significant. Lee *et al.*<sup>17</sup> showed that the AQP5 upregulation led to unfavorable prognoses in patients with estrogen receptor positive breast cancer, and it led to significantly worse prognosis especially in the case of early breast cancer. In lung cancer, Guo and Jin<sup>14</sup> showed that NFAT5 promotes proliferation and migration of ADC partly via regulation of AQP5 expression. However, very few studies have been conducted in this field until recently. Based on these observations, we hypothesized that the NSCLCs with AQP5 positive staining would have more frequent tumor recurrence, shorter DFS, and poorer OS.

In our study, AQP5 was expressed in the portion of the lung cancer patients in both ADC and SQCC. Among various clinicopathologic features, tumor grade was significantly correlated with p-value of .047. This is suggestive of a prognostic implication of AQP5 in NSCLCs. Although the percentage of AQP5 positive cases is not serially ordered as the degree of differentiation in our results, more extensive study should be conducted to verify the exact significance. In addition, when we separately evaluated the tumor grade with AQP5 in both ADC and SQCC, no significant correlation was identified. For the other variables, we could not find any significant correlation with AQP5 expression.

AQP5 positive cases showed a poorer DFS rate than the negative ones ( $p = .047$ ) in ADC. However, the AQP5 positive status was not significantly correlated with OS in ADC cases ( $p = .210$ ). The crude hazard ratio (HR) and 95% confidence interval of ADC in DFS were 2.291 (0.97–8.75) and the HR and 95% confidence interval after adjustment for smoking status, age, tumor stage, etc. were 2.95 (0.98–8.92). Median survival rate in AQP5 positive cases was 1.94 year. While median survival rate in AQP5 negative cases was not evaluated. Its level was not fall below the 0.75. In the DFS graph for SQCC, the p-value of AQP5 positive patients is .068, and the prognostic impact was not significant for OS between AQP5 positive and negative cases ( $p = .533$ ). Additionally, neither recurrence rate nor tumor stage correlated with the AQP5 status. That is, no parameter correlated with AQP5 positivity in SQCC cases. This may be explained by the small number of cases involved in the study, and perhaps a study with a large number of cases can demonstrate its significance as a prognostic marker.

In addition to the relatively small sample size, our study had several limitations. We originally sought to determine the clinical usefulness of immunohistochemical staining for AQP5 protein for determining prognosis in NSCLC. We examined earlier studies for the significance of AQP5 in detecting and predicting prognosis in patients with ADC or SQCC. In addition, we focused on correlating DFS rate, OS rate, recurrence rate, and histological stage with AQP5. However, the correlation of immunoeexpression of AQP5 in malignant tissue with poor prognosis has already been reported. However, to date, only a few studies on this topic have been published, and our study will provide an additional evidence to support the correlation of AQP5 with survival rates in ADC.

We examined the usefulness of immunohistochemical staining of AQP5 for clinical significance. However, we did not evaluate the molecular pathogenesis, molecular pathway, or carcinogenetic mechanisms. Many such pathways and molecules were unknown until recently. More molecules and carcinogenetic processes related to invasion, adhesion, migration, and motility should be identified and studied.

Lung cancer subtypes may have distinct carcinogenetic pathways. Although ADC and SQCC are the predominant subtypes, others such as large cell neuroendocrine carcinoma and small cell carcinoma do exist. Even though they are rare, they should be included when studying carcinogenetic molecules and pathways in NSCLC. Lastly, many studies referenced in our study had been performed using a single cell line. More studies using other cell lines and subtypes of NSCLC can be the basis for future research.

In conclusion, the results of the current study show a correlation between AQP5 expression and poorer DFS in the ADC subtype of NSCLC. We believe that AQP5 can be a potential novel prognostic biomarker in ADC. Further research is needed to determine its utility in other subtypes of lung cancer.

### Conflicts of Interest

No potential conflict of interest relevant to this article was reported.

### Acknowledgments

This research was supported by Kyungpook National University Research Fund, 2012.

### REFERENCES

1. Travis WD, Brambilla E, Burke AP, Marx A, Nicholson AG. WHO

- classification of tumours of the lung, pleura, thymus and heart. 4th ed. Lyon: IARC Press, 2015; 26-52.
2. King LS, Agre P. Pathophysiology of the aquaporin water channels. *Annu Rev Physiol* 1996; 58: 619-48.
  3. Verkman AS, van Hoek AN, Ma T, *et al.* Water transport across mammalian cell membranes. *Am J Physiol* 1996; 270(1 Pt 1): C12-30.
  4. Vogelstein B, Kinzler KW. Cancer genes and the pathways they control. *Nat Med* 2004; 10: 789-99.
  5. Saadoun S, Papadopoulos MC, Davies DC, Bell BA, Krishna S. Increased aquaporin 1 water channel expression in human brain tumours. *Br J Cancer* 2002; 87: 621-3.
  6. Moon C, Soria JC, Jang SJ, *et al.* Involvement of aquaporins in colorectal carcinogenesis. *Oncogene* 2003; 22: 6699-703.
  7. Burghardt B, Elkaer ML, Kwon TH, *et al.* Distribution of aquaporin water channels AQP1 and AQP5 in the ductal system of the human pancreas. *Gut* 2003; 52: 1008-16.
  8. Woo J, Lee J, Chae YK, *et al.* Overexpression of AQP5, a putative oncogene, promotes cell growth and transformation. *Cancer Lett* 2008; 264: 54-62.
  9. Vacca A, Frigeri A, Ribatti D, *et al.* Microvessel overexpression of aquaporin 1 parallels bone marrow angiogenesis in patients with active multiple myeloma. *Br J Haematol* 2001; 113: 415-21.
  10. Moon C, Williams JB, Preston GM, *et al.* The mouse aquaporin-1 gene. *Genomics* 1995; 30: 354-7.
  11. Saadoun S, Papadopoulos MC, Hara-Chikuma M, Verkman AS. Impairment of angiogenesis and cell migration by targeted aquaporin-1 gene disruption. *Nature* 2005; 434: 786-92.
  12. Moon C, Rousseau R, Soria JC, *et al.* Aquaporin expression in human lymphocytes and dendritic cells. *Am J Hematol* 2004; 75: 128-33.
  13. Chae YK, Woo J, Kim MJ, *et al.* Expression of aquaporin 5 (AQP5) promotes tumor invasion in human non small cell lung cancer. *PLoS One* 2008; 3: e2162.
  14. Guo K, Jin F. NFAT5 promotes proliferation and migration of lung adenocarcinoma cells in part through regulating AQP5 expression. *Biochem Biophys Res Commun* 2015; 465: 644-9.
  15. Ishibashi H, Suzuki T, Suzuki S, *et al.* Sex steroid hormone receptors in human thymoma. *J Clin Endocrinol Metab* 2003; 88: 2309-17.
  16. Kang BW, Kim JG, Lee SJ, *et al.* Expression of aquaporin-1, aquaporin-3, and aquaporin-5 correlates with nodal metastasis in colon cancer. *Oncology* 2015; 88: 369-76.
  17. Lee SJ, Chae YS, Kim JG, *et al.* AQP5 expression predicts survival in patients with early breast cancer. *Ann Surg Oncol* 2014; 21: 375-83.