

Improved outcomes of endoscopic treatment for delayed perforation following endoscopic submucosal dissection for gastric epithelial neoplasms



Authors

Daiki Kitagawa^{1,2}, Noriya Uedo¹, Noboru Hanaoka³, Takashi Kanesaka¹, Yasuhiro Tani¹, Yuki Okubo¹, Yuya Asada¹, Tomoya Ueda¹, Atsuko Kizawa¹, Takehiro Ninomiya¹, Yoshiaki Ando¹, Gentaro Tanabe¹, Yuta Fujimoto¹, Mori Hitoshi¹, Minoru Kato¹, Shunsuke Yoshii¹, Satoki Shichijo¹, Sachiko Yamamoto¹, Koji Higashino¹, Tomoki Michida¹, Ryu Ishihara¹, Yasuhiro Fujiwara²

Institutions

- 1 Gastrointestinal Oncology, Osaka International Cancer Institute, Osaka, Japan
- 2 Gastroenterology, Osaka Metropolitan University Graduate School of Medicine School of Medicine, Osaka, Japan
- 3 Gastroenterology and Endoscopy, HANAOKA Gastroenterology and Endoscopy Clinic, Osaka, Japan

Key words

Endoscopy Upper GI Tract, Endoscopic resection (ESD, EMRC, ...), Precancerous conditions & cancerous lesions (dysplasia and cancer) stomach, Quality and logistical aspects, Performance and complications

received 14.5.2024

accepted after revision 24.10.2024

accepted manuscript online 11.12.2024

Bibliography

Endosc Int Open 2025; 13: a24517835

DOI 10.1055/a-2451-7835

ISSN 2364-3722

© 2025. The Author(s).

This is an open access article published by Thieme under the terms of the Creative Commons Attribution-NonDerivative-NonCommercial License, permitting copying and reproduction so long as the original work is given appropriate credit. Contents may not be used for commercial purposes, or adapted, remixed, transformed or built upon. (<https://creativecommons.org/licenses/by-nc-nd/4.0/>)

Georg Thieme Verlag KG, Oswald-Hesse-Straße 50, 70469 Stuttgart, Germany

Corresponding author

Noriya Uedo, Osaka International Cancer Institute, Gastrointestinal Oncology, 1-69, OTEMAE 3-CHOME, CHUO-KU, 541-8567 Osaka, Japan
noriya.uedo@gmail.com

ABSTRACT

Background and study aims Emergency surgery is usually required for patients with delayed perforation after gastric endoscopic submucosal dissection (ESD); however, cases of successful endoscopic treatment recently have been reported. Here, we elucidated the usefulness of endoscopic intervention for patients with delayed perforation.

Patients and methods Patients who underwent gastric ESD from 2005 to 2022 were assessed for eligibility. Delayed perforation was defined as no intraprocedural perforation after the ESD but subsequent development of peritoneal irritation and free air on computed tomography scan. Participants were divided into early- and late-period groups based on time (October 2015) of implementation of the polyglycolic acid (PGA) sheet and the over-the-scope clip (OTSC) in clinical practice. We evaluated changes in incidence of required surgery.

Results Among the 5,048 patients who underwent gastric ESD, delayed perforation occurred in 28 patients (0.6%, 95% confidence interval [CI] 0.4%-0.8%). Incidence of delayed perforation did not differ significantly between the early- and late-period groups (0.5% vs. 0.6%). The proportion of patients who underwent surgery was significantly smaller in the late-period group than in the early-period group (54% vs. 13%, odds ratio [OR] 0.14, 95% CI 0.02–0.83; $P = 0.042$); this was confirmed by multivariate analysis (adjusted OR 0.04, 95% CI 0.002–0.9; $P = 0.043$) after adjustment for age, sex, Charlson's comorbidity index, tumor location, and size.

Conclusions Endoscopic intervention using PGA sheets and OTSC was associated with a low incidence of required surgery for delayed perforation after gastric ESD and is recommended.

Introduction

Endoscopic submucosal dissection (ESD) is a minimally invasive treatment for gastric epithelial neoplasms and is widely performed worldwide [1, 2]. Delayed perforation is a life-threatening adverse event (AE) in ESD. Previously, 43% to 83% of patients with delayed perforation in gastric ESD required surgery [3, 4, 5]. However, many case reports have demonstrated that patients with delayed perforation in gastric ESD could avoid surgery by undergoing endoscopic closure of the perforation [6, 7, 8, 9, 10, 11]. In those reports, polyglycolic acid (PGA) sheets and over-the-scope clip (OTSC) were used for endoscopic closure of the delayed perforation [6, 7, 10]. We hypothesized that using PGA sheets and OTSC could offer a successful alternative to surgery. Therefore, in this study, we aimed to clarify incidence of delayed perforation after gastric ESD and the effect of endoscopic intervention on clinical outcomes of these patients.

Patients and methods

Study design and participants

This was a single-center, retrospective, observational study conducted at Osaka International Cancer Institute. Patients provided written informed consent for use of medical information in clinical studies as a component of providing comprehensive consent. The study protocol was approved by the Institutional Review Board (IRB No. 23111).

The ESD database in our department and the hospital's electronic medical record were used to identify patients with delayed perforation and to assess their outcomes. In addition, to avoid missing data, electronic searches were supplemented with verbal and email interviews with endoscopists who were involved in the ESD procedures and patient management.

Patients who underwent ESD for gastric epithelial neoplasms between January 2005 and December 2022 were assessed for eligibility. Onset of delayed perforation was reported to be within 24 to 72 hours [3, 4, 5, 9, 12]. However, these reports were retrospective studies, and the accurate onset time of delayed perforation was poorly clarified. Therefore, patients who underwent computed tomography (CT) scans within 1 month after gastric ESD were initially screened to avoid missing those with delayed perforation. Among them, patients were excluded if they met any of the following criteria: 1) had intraprocedural perforation; 2) did not experience subsequent peritoneal irritation during the post-ESD period; 3) had no free air in the CT scan; or 4) had other causes of delayed perforation besides ESD.

The study participants were divided into early- and late-period groups based on October 1, 2015, because the PGA sheets and OTSC were introduced in our clinical practice at that time.

ESD procedure

ESD was performed by experienced board-certified endoscopists or their supervised endoscopy fellows. Carbon dioxide (CO₂) was used for endoscopic insufflation. An insulated-tip knife (KD-610L or KD-611L; Olympus Corporation, Tokyo, Japan), a needle-typed knife (FlushKnife, DK 2620J; FUJIFILM

Medical Co., Ltd., Tokyo, Japan), or a scissor-type knife (Clutch Cutter, DP2618DT; FUJIFILM Medical Co., Ltd.) was used with an electrosurgical generator (ICC-200, VIO 300 D, or VIO 3; ERBE, Tübingen, Germany, or PSD-60; Olympus Corporation). Following injection of 0.4% hyaluronic acid (MucoUp; Boston Scientific Japan K.K., Tokyo, Japan) with or without 0.001% epinephrine (Bosmin; Daiichi Sankyo Co., Ltd., Tokyo, Japan) into the submucosa, mucosal incision and submucosal dissection were performed using the standard strategy [13]. During the procedure, minor bleeding from a thin vessel was cauterized with the electrosurgical knife and major bleeding from a thick vessel was managed with hemostatic forceps (Radial Jaw 4 Hot Biopsy Forceps; Boston Scientific Japan K.K., or Coagrasper, FD-410LR; Olympus Corporation) using a soft coagulation mode. After resection, any exposed vessels on the post-resection ulcer were cauterized using these hemostatic forceps. The endoscope was removed after careful observation to ensure that no intraoperative perforation was found in the post-ESD ulcer.

Perioperative management

Immediately after ESD, abdominal palpation was performed to assess whether there were any findings suspicious for intraoperative perforation, and simple X-ray or CT scans examinations were not routinely performed. Water intake was initiated on postoperative day (POD) 0 after confirming absence of AEs such as perforation or bleeding. A blood test was conducted on POD 1. If the patient remained symptom-free, food intake was initiated on POD 2, and the patient was discharged on POD 4. Second-look endoscopy was not routinely performed unless there was a sign of delayed AEs. Perioperative management of antithrombotic agents followed the guidelines issued by the Japan Gastroenterological Endoscopy Society [14, 15].

Management after detection of delayed perforation

When delayed perforation was suspected, an abdominal CT scan was initially performed. When free air was confirmed in the peritoneal space, management of the delayed perforation was decided in discussion among the endoscopic team and the surgeons. An emergency endoscopy was performed under CO₂ insufflation if: 1) the patient's condition was stable; and 2) peritonitis was localized within a quadrant of the abdomen. If a perforation hole was identified during the emergency endoscopy, endoscopic closure was attempted. However, if a perforation hole was not confirmed, patients were followed up carefully under conservative treatment, such as placement of a nasogastric tube and administration of intravenous (IV) antibiotics. Surgical operation was indicated when peritoneal signs were observed throughout the abdomen or if peritonitis did not improve with conservative treatment or endoscopic intervention.

PGA sheet placement

In placing PGA sheets (Neoveil 015; Gunze Medical Ltd., Osaka, Japan) for closure of delayed perforation, a fibrin glue (Berioplast P Combi-Set; CSL Behring Pharma, Tokyo, Japan) was used to fix the PGA sheet [7]. Berioplast included solution A (fibrinogen) and solution B (thrombin). After detecting the perforation hole, a 100 × 50 mm PGA sheet was cut into small pieces (ap-

proximately 15 × 7 mm to 20 × 20 mm), inserted through the working channel using hot-biopsy forceps (FD-1L-1; Olympus Corporation), and placed onto the perforation hole. After applying several sheets, solution A was applied to the PGA sheets using an endoscopic catheter (Fine Jet; Top Corporation, Tokyo, Japan), and solution B (thrombin) was sprayed over the PGA sheets using another endoscopic catheter.

OTSC closure

The OTSC system (Ovesco Endoscopy, Tübingen, Germany) comprises an applicator cap, a clip, and a handle. The 9-mm “t” type OTSC, which has short and sharp teeth, was commonly used in this study. After detecting the delayed perforation hole, the endoscope was withdrawn and the OTSC was mounted. The tissues around the perforation hole were suctioned into the applicator cap and the clip was deployed. If an insufficient amount of tissue was pulled into the cap, a grasping forceps or a double grasping forceps (Twin Grasper; Ovesco Endoscopy, Tübingen, Germany) was used to retract the tissue.

Variables and definition

Body mass index was calculated as weight in kilograms divided by height in meters squared. Comorbidity was considered present based on the definition in the Charlson comorbidity index. The prognostic nutritional index was calculated using the formula: $10 \times \text{serum albumin (g/dL)} + 0.005 \times \text{lymphocytes}/\mu\text{L}$. Tumor characteristics were described according to the Japanese classification of gastric carcinoma [16].

Outcomes

Delayed perforation was defined as absence of intraoperative perforation or abdominal symptoms immediately after ESD and subsequent appearance of peritoneal irritation with free air outside the gastric wall on CT scan. The primary outcome was the change in incidence of surgery for delayed perforation between the early and late periods.

Statistical analysis

All continuous variables are reported as the median (interquartile range [IQR]), and all categorical variables are summarized as numbers (frequencies). To compare clinical variables between the early and late periods, we used Fisher’s exact test for categorical variables and Mann-Whitney U test for continuous variables. As an exploratory analysis, multivariate logistic regression analysis was performed to test the independence of association between the periods and incidence of surgery. $P < 0.05$ was considered statistically significant. All analyses were performed using the EZR software package v. 1.55 (Saitama Medical Center, Jichi Medical University, Tochigi, Japan).

Results

Incidence of delayed perforation

Among the 5,048 patients who underwent ESD for gastric neoplasms between January 2005 and December 2022, 444 patients had CT scans within 1 month after ESD. After excluding 300 patients who received CT scans for indications other than



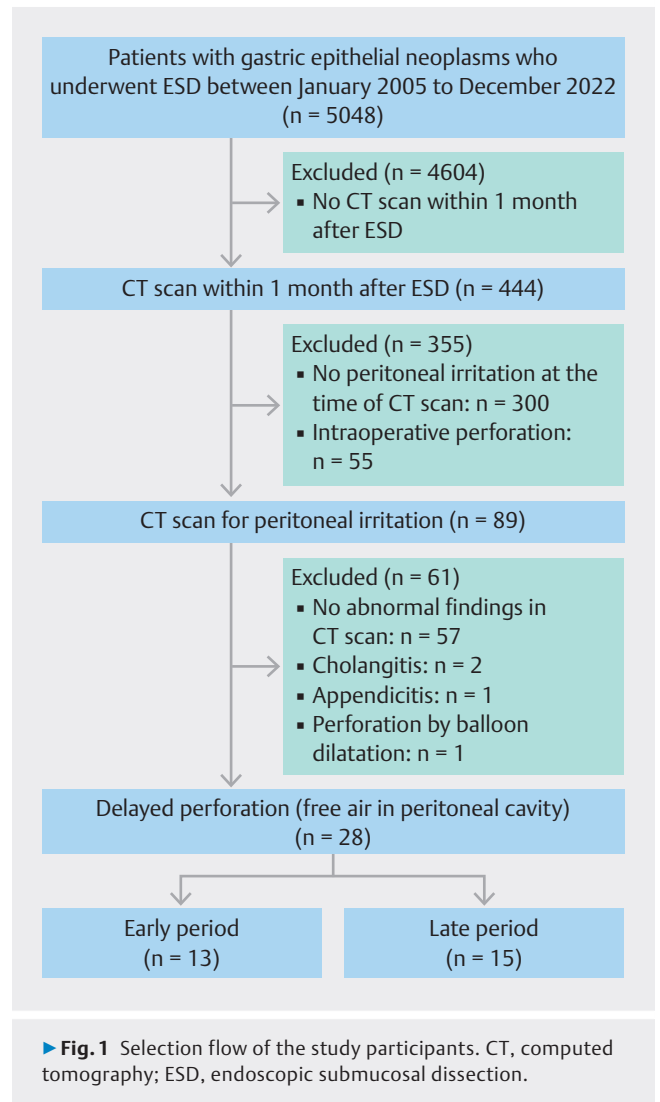

peritoneal irritation and 55 who had intraprocedural perforation, 89 patients had CT scans because of symptoms of peritoneal irritation after ESD. Of these, 61 patients were excluded due to absence of free air in the abdominal cavity. Verbal and email interviews with all endoscopists involved in ESD procedures during the study period revealed that no other patients developed delayed perforation. Therefore, delayed perforation developed in 28 patients (0.6%, 95% confidence interval [CI] 0.4%–0.8%, ► **Fig. 1**). Incidence of delayed perforation was similar between the early period (13 of 2,616 or 0.5%; 95% CI 0.3%–0.8%) and the late period (15 of 2,432 or 0.6%; 95% CI 0.3%–1.0%) groups.

Background characteristics of patients with delayed perforation are presented in ► **Table 1**. Median age of these patients was 69 years (IQR 63–81), and 16 patients (57%) were men. Regarding the location, delayed perforation was most frequently observed in the upper third of the stomach (43%). No significant difference was observed in background characteristics of the study participants and lesions between the early- and late-period groups.

► **Table 1** Characteristics of patients and lesions with delayed perforation.

Clinical characteristics	Total n = 28	Early period n = 13	Late period n = 15	P value
Age, years	69 (63–81)	68 (65–80)	71 (60–82)	0.945
Sex				0.276
▪ Male	16 (57)	9 (69)	7 (47)	
▪ Female	12 (43)	4 (31)	8 (53)	
Body mass index, kg/m ²	22 (20–24)	23 (21–24)	22 (19–23)	0.170
Comorbidity				0.460
▪ Present	17 (61)	9 (69)	8 (53)	
▪ Absent	11 (39)	4 (31)	7 (47)	
Preoperative white blood cell, μ L	5635	5640	5630	0.254
Preoperative C-reactive protein, mg/dL *	0.05	0.12	0.04	0.344
Serum albumin, g/dL†	4.2 (4.0–4.4)	4.3 (4.0–4.4)	4.2 (4.0–4.4)	0.922
Prognostic nutritional index†	44 (40–45)	43 (41–45)	44 (40–45)	0.905
Operated stomach				0.484
▪ No	26 (93)	13 (100)	13 (87)	
▪ Yes	2 (7)	0	2 (13)	
Longitudinal location				0.082
▪ Upper	12 (43)	7 (54)	5 (33)	
▪ Middle	8 (29)	1 (7.7)	7 (47)	
▪ Lower	8 (29)	5 (38)	3 (20)	
Circumferential location				0.720
▪ Anterior wall	8 (29)	4 (31)	4 (27)	
▪ Posterior wall	5 (18)	3 (23)	2 (13)	
▪ Greater curvature	7 (25)	2 (15)	5 (33)	
▪ Lesser curvature	8 (29)	4 (31)	4 (27)	
Endoscopic size, mm	16 (12–30)	15 (12–30)	16 (12–28)	0.871
Ulceration/scar				1.000
▪ Present	6 (21)	3 (23)	3 (20)	
▪ Absent	22 (79)	10 (77)	12 (80)	
Number of lesions				0.852
▪ 1	20 (71)	9 (69)	11 (73)	
▪ 2	3 (11)	2 (15)	3 (20)	
▪ 3	5 (18)	2 (15)	1 (7)	
Main ESD device				0.173
▪ Insulated-tip knife	21 (75)	11 (84)	10 (67)	
▪ Needle-typed knife	6 (21)	1 (7.7)	5 (33)	
▪ Scissor type knife	1 (4)	1 (7.7)	0	
Fibrosis during procedure				0.696
▪ Present	8 (29)	3 (23)	5 (33)	
▪ Absent	20 (71)	10 (77)	10 (67)	

► **Table 1** (Continuation)

Clinical characteristics	Total n = 28	Early period n = 13	Late period n = 15	P value
Procedure time (from initial scope insertion to the last withdrawal), min	153 (116–211)	137 (86–185)	166 (130–217)	0.254

Data are presented as the median (interquartile range) or n (%).

*Three patients were excluded in the early-period group because of lack of data. †One patient was excluded in the early-period group because of the lack of data. ESD, endoscopic submucosal dissection.

► **Table 2** Clinical outcomes of delayed perforation.

	Total n = 28	Early period n = 13	Late period n = 15	P value
Time until peritonitis was identified after ESD, hours	14 (9–20)	14 (10–21)	6 (13–18)	0.650
Fever ($\geq 37.6^{\circ}\text{C}$)	23 (82)	10 (77)	13 (87)	0.639
Maximum white blood cell, μL	11855	11760	11950	0.363
Maximum C-reactive protein, mg/dL	14.9	15.7	14.1	0.156
Emergency endoscopy after delayed perforation	14 (50)	2 (15)	12 (80)	0.002
Final treatment for delayed perforation				0.007
▪ Conservative treatment	12 (43)	6 (46)	6 (40)	
▪ Endoscopic treatment	7 (25)	0	7 (47)	
▪ Surgical operation	9 (32)	7 (54)	2 (13)	
Time until white blood cell decrease, POD	1.5 (1–2)	2 (1–2)	1 (1–2.5)	1.000
Time until C-reactive protein decrease, POD	3 (2–3)	2 (2–3)	3 (2–3)	0.238
Time to resume oral intake, POD	7 (6–8)	8 (7–13)	6 (5–7) *	0.021
Length of hospitalization, days	14 (11–17)	17 (14–25)	11 (9–13) *	0.001

Data are presented as the median (interquartile range) or n (%).

*One patient was excluded because of an inability to start oral intake and transferred to a different hospital.

ESD, endoscopic submucosal dissection; POD, postoperative day

Difference in clinical outcomes in patients with delayed perforation between the early and late period

Clinical outcomes of patients with delayed perforation are presented in ► **Table 2** and ► **Fig. 2**. Median time until diagnosis of peritonitis after the ESD procedure was 14 hours (IQR 9–20) and the maximum time was 46 hours.

In patients who developed delayed perforation in the early-period group (n = 13), only two (15%) received emergency endoscopy, whereas 12 of 15 patients (80%) received emergency endoscopy in the late-period group ($P = 0.002$). In the early-period group, six patients underwent surgical operation without receiving emergency endoscopy. Among them, four received surgical operation several hours after delayed perforation was identified and two received surgery the day after conservative treatment with IV antibiotics failed to improve the peritonitis. One patient received emergency endoscopy and endoscopic clipping but eventually underwent surgery the next day because the peritonitis was not improved. In the late-period group, one patient underwent surgical operation without re-

ceiving an emergency endoscopy several hours after delayed perforation was identified, 12 received emergency endoscopy, eight received endoscopic intervention (endoclip in one, PGA sheet in three, and OTSC in four), one of whom underwent surgery the next day because of persistent peritonitis symptoms (► **Fig. 2**). Among the 28 patients with delayed perforation, 27 (96%) started oral intake and were discharged without additional AEs. One patient (4%) (an 83-year-old man) who underwent surgery without an emergency endoscopy could not start oral intake because of impaired swallowing function due to disuse syndrome after surgery. He was transferred to another hospital for rehabilitation of swallowing function 37 days after ESD.

Accordingly, the proportion of patients whose delayed perforation was managed by endoscopic intervention was significantly higher in the late-period group than in the early-period group (0% [0 of 13 patients] vs. 47% [7 of 15 patients], ► **Table 2**). The success rate of endoscopic treatment in cases of detected perforation was 85.7% (6 of 7 patients) in the late-period group (► **Fig. 2**). The number of patients who required surgery was lower in the late-period group than in the early-period group (13% [2 of 15 patients] vs. 54% [7 of 13 patients], $P =$



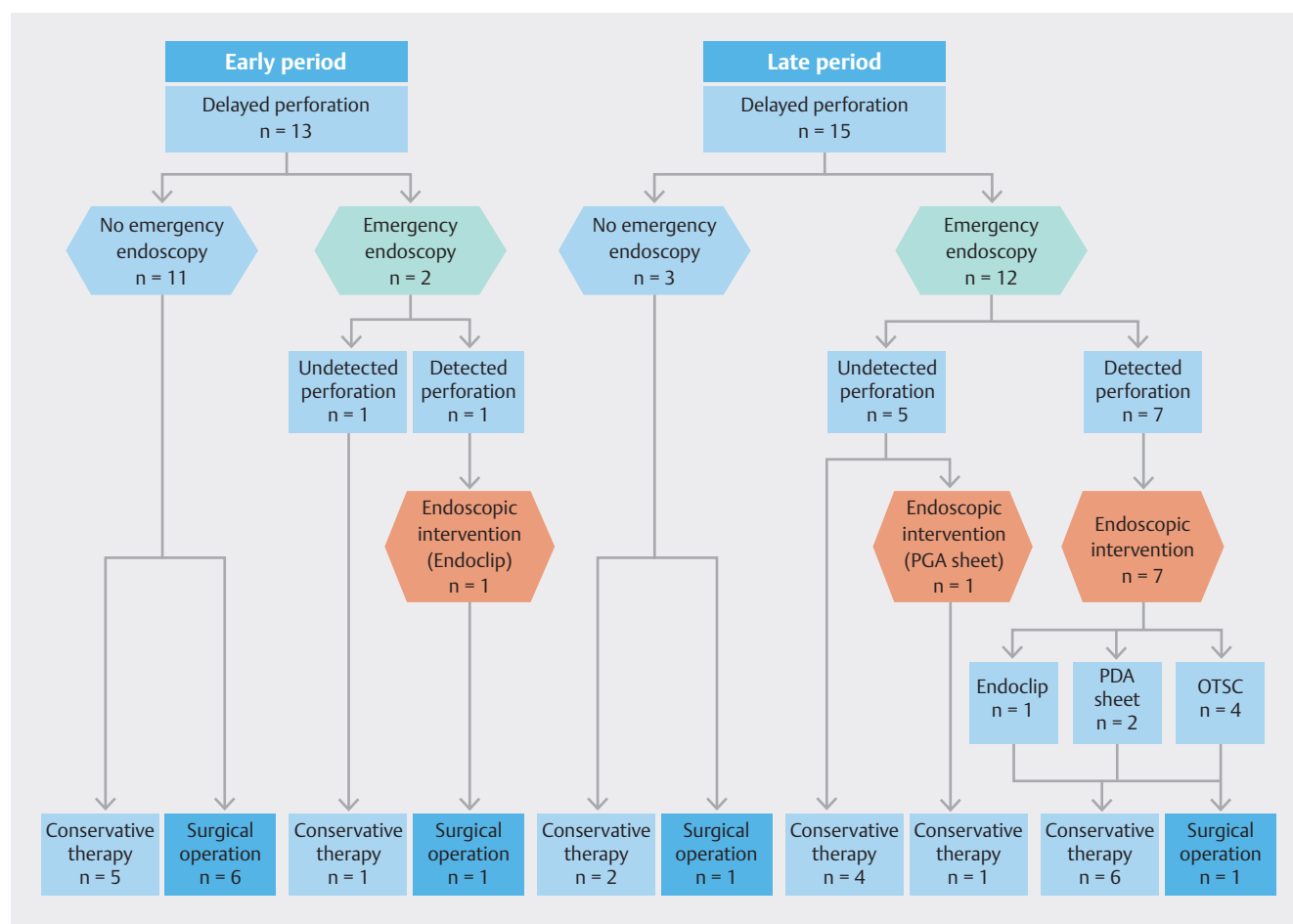

► **Fig. 2** Clinical outcomes of the patients with delayed perforation. OTSC, over-the-scope clip; PGA, polyglycolic acid.

0.007, ► **Table 2**). Over time, OTSC was more commonly used than the PGA sheet for endoscopic intervention (► **Table 3**, **Fig. 3** and ► **Fig. 4**). Inflammatory parameters such as incidence of fever ($> 37.6^{\circ}\text{C}$), maximum white blood cell count, C-reactive protein levels, and time to recovery of these values were similar in early and late periods. Median (IQR) time to start food intake after ESD (6 days [5–7] vs. 8 days [7–13], $P = 0.021$) and the period of hospitalization (11 days [9–13] vs. 17 days [14–25], $P = 0.001$) were significantly shorter in the late-period group than in the early-period group (► **Table 2**).

Univariate analysis revealed that the late period was significantly associated with a lower incidence of surgery for delayed perforation (odds ratio [OR] 0.14, 95% CI 0.02–0.83; $P = 0.042$, ► **Table 4**). Even after adjusting for age, sex, comorbidity, tumor location, and size by multivariate logistic regression analysis, the significant association between low incidence of surgery and the period remained (adjusted OR 0.04, 95% CI 0.002–0.9; $P = 0.043$).

Discussion

In this study, we demonstrated that, after implementing the PGA sheet and OTSC, emergency endoscopy was more frequently performed in patients with delayed perforation after gastric ESD, endoscopic intervention was attempted when possible, and the number of patients who required surgery was significantly reduced.

Delayed perforation in gastric ESD is rare, with an incidence ranging from 0.1% to 0.6% [3, 4, 5, 9, 12]. Risk factors include older age, gastric tube reconstruction after esophagectomy, and procedures performed on the lesser curvature or the upper third of the stomach [3, 4, 9, 12]. The background characteristics of our study participants were consistent with those in these reports. We encountered no cases of gastric tube reconstruction after esophagectomy; however, we observed two cases of remnant stomach after distal gastrectomy. Regarding the mechanism of delayed perforation, Hanaoka et al. suggested an association with ischemic change caused by electrical cautery during ESD or repeated coagulation [3]. Yamamoto et al. demonstrated an association between the average duration of electrical cautery needed for hemostasis and the areas that developed delayed perforation, with significantly longer dura-

► **Table 3** Characteristics and clinical outcomes of nine patients with delayed perforation treated by endoscopic closure.

Period (year)	Age, year	Sex	Longitudinal location	Circumferential location	Endoscopic tumor size, mm	Time until peritonitis was identified after ESD, hours	Perforation size, mm	Endoscopic treatment for delayed perforation	Surgical operation after endoscopic closure	Length of hospitalization, day
Early (2011)	68	Male	U	Posterior wall	10	17	5	Clipping	Present	45
Late (2015)	66	Male	U	Greater curvature	20	1.5	5	PGA sheets	Absent	14
Late (2016)	71	Male	M	Lesser curvature	25	43	2	PGA sheets	Absent	13
Late (2018)	82	Female	L	Greater curvature	12	15	Unclear	PGA sheets	Absent	12
Late (2018)	78	Male	M	Posterior wall	8	13	10	OTSC	Absent	16
Late (2020)	45	Female	U	Lesser curvature	15	4.9	5	Clipping	Absent	11
Late (2021)	55	Female	U	Greater curvature	5	13	5	OTSC	Absent	6
Late (2022)	82	Female	L	Greater curvature	12	13	2	OTSC	Present	13
Late (2022)	80	Female	M	Anterior wall	16	20	3	OTSC	Absent	13

L, lower third; M, middle third; OTSC, over-the-scope clip; PGA, polyglycolic acid; U, upper third.

tions observed in areas that developed delayed perforation than non-delayed perforation areas (9 s vs. 3.5 s) [5].

Delayed perforation differs from intraoperative perforation in that it often involves a larger perforation size and the tissues around the perforation site are more friable, which can make closure with conventional endoclips challenging [17]. A PGA sheet is an absorbable reinforcement material that, when used in combination with the fibrin glue, acts as a scaffold for tissue generation and promotes healing of the perforation site [18]. Takimoto et al. reported three cases of delayed perforation in gastric ESD that were successfully managed without surgery using PGA sheets for endoscopic closure [7]. OTSC is a novel endoscopic device that enables full-thickness closure of the digestive tract [19]. Voermans et al. investigated the efficacy of OTSC in gastrointestinal perforation and demonstrated a successful endoscopic closure rate of 89% (32 of 36 cases), particularly achieving a 100% rate (6 of 6 cases) in the stomach [20].

Previous studies have suggested that perforation size is associated with likelihood of avoiding surgery in patients with delayed perforation in gastric ESD [9, 12]. Yamamoto et al. reported that all patients (n = 5) with delayed perforation, in which the perforation was < 5 mm, could avoid surgery [9]. Kim et al. reported that a small perforation size (< 1 cm) was significantly associated with avoidance of surgery. In our study, endoscopic closure was technically successful in all patients (n

= 9) whose perforation size was ≤ 1 cm (► **Table 3**). However, even after successful endoscopic closure, two patients required surgery because of unimproved peritonitis. Our results underscore the importance of careful monitoring of the patient's condition to avoid missing the optimal timing of surgery after successful endoscopic closure.

Despite technical advancements in gastric ESD, incidence of delayed perforation was similar between the early- and the late-period groups in this study. Thus, monitoring and managing delayed perforation remains important after gastric ESD. A recent systematic review by Yamamoto et al. indicated that endoscopic treatment, including clip closure, PGA sheet placement, or OTSC, is considered for delayed perforation when peritonitis is absent or localized [17]. Our results demonstrated that among the nine patients who were treated with PGA sheet or OTSC, seven recovered without requiring surgery. Regarding selection of PGA sheet or OTSC for perforation closure, recently OTSC was initially used in our hospital. The advantage of using OTSC over PGA sheets is robustness of perforation closure. The OTSC mechanically enables full-thickness closure, whereas PGA sheets merely act as a scaffold for tissue generation. In contrast, PGA sheet may be useful for a perforation in which the surrounding muscle tissue is fragile or as a complement to clip/OTSC closure when microperforation remains after clip/OTSC placement.

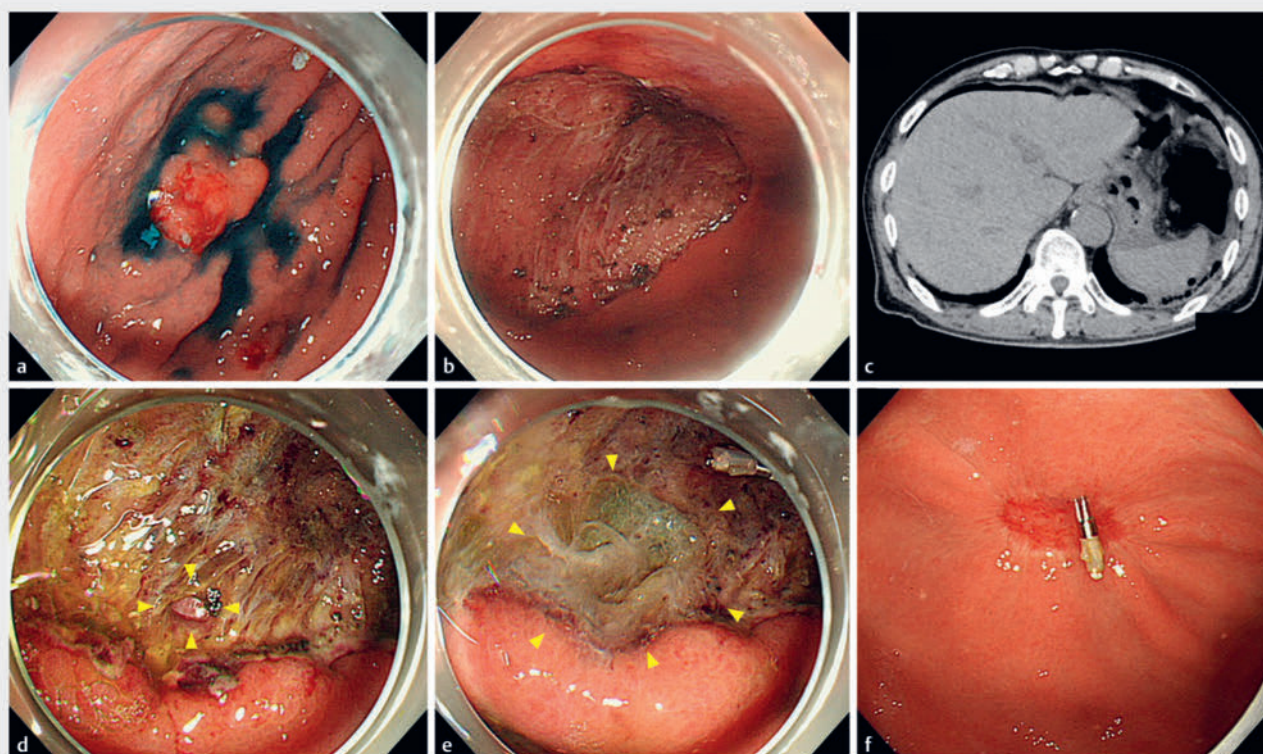

► **Fig. 3** Endoscopic images of the case of delayed perforation treated using a polyglycolic acid (PGA) sheet. **a** A 20-mm tumor located in the greater curvature of the upper body of the operated stomach after distal gastrectomy by Billroth I anastomosis. **b** The tumor was removed by endoscopic submucosal dissection (ESD) without intraoperative perforation. **c** The patient had epigastric pain 1.5 hours after ESD. Computed tomography showed free air. **d** Endoscopy revealed a 5-mm muscle defect in the post-ESD ulcer (yellow head). **e** The perforation was closed using a PGA sheet (yellow head). **f** After 2 months, the post-ESD ulcer was healed, including the perforation.

It has been reported that intra-abdominal free air of no clinical significance (so-called “transmucosal air leakage”) can be detected on abdominal CT scan after gastric ESD in up to 38% of cases [21,22]. In addition, it could be difficult to differentiate between peritoneal irritation due to post-ESD coagulation syndrome and true delayed perforation. Therefore, patients with post-ESD coagulation syndrome with “transmucosal air leakage” may have been included as “delayed perforation” in this study. In fact, among the 14 patients diagnosed with delayed perforation on CT scan, the perforation hole was not confirmed during emergency endoscopy in six patients and all the patients recovered conservatively without surgical or endoscopic intervention (► **Fig. 2**). The results suggest the usefulness of emergency endoscopy to confirm delayed perforation and determine need for endoscopic/surgical intervention.

This study has several strengths. First, it included the largest number of cases of delayed perforation among studies conducted to date [3,4,5,9,12]. In addition, we mitigated selection bias by extracting a list of patients who underwent CT scan within 1 month after gastric ESD from the electronic medical records. However, this study also has some limitations. First, this was a single-center, retrospective study conducted in a high-volume center; thus, reproducibility in general hospitals needs to be confirmed. Second, although the number of

cases was relatively large, considering the low incidence of delayed perforation in gastric ESD, the number of cases remained insufficient to draw reliable conclusions. Third, patients who did not receive a CT scan for delayed perforation and who developed delayed perforation more than 1 month after ESD were missed. Although risk of recall bias remains, oral and email interviews were conducted with all endoscopists involved in patient management to minimize this problem. Fourth, availability of the closure device and technique may differ from other countries. The PGA sheet may be unavailable outside Japan and endoscopic vacuum therapy [23] is rarely performed in Japanese practice. Although the method of closure may differ, we believe the importance of early endoscopic evaluation and endoscopic intervention at the site of delayed perforation is the same. Fifth, the time acclimatization of the endoscopists for management of delayed perforation may affect the length of time taken to resume oral intake, length of hospitalization, and indication for emergency endoscopy. However, the low incidence of surgery for delayed perforation in the late period cannot be explained by endoscopist habituation. Even if emergency endoscopy was performed and delayed perforation was identified in the early-period, the patients could not avoid surgery because no endoscopic intervention method was available. We believe endoscopic intervention using PGA sheets



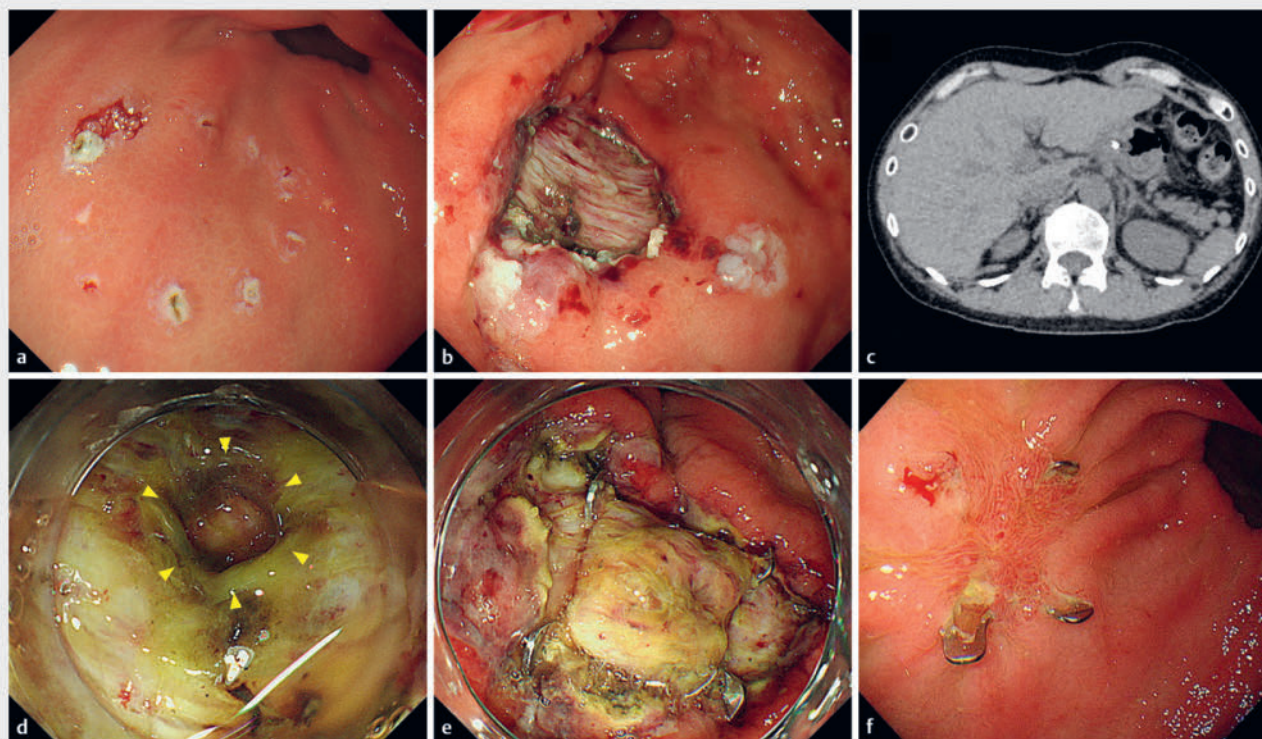

► **Fig. 4** Endoscopic images of the case of delayed perforation treated using an over-the-scope clip (OTSC). **a** A tumor located in the greater curvature of the upper body of the operated stomach after distal gastrectomy by Billroth I anastomosis. The tumor was unclear in the biopsy in the previous endoscopic examination. Thus, the marking was performed around the biopsy scar. **b** The tumor was removed by endoscopic submucosal dissection (ESD) without intraoperative perforation. **c** The patient had epigastric pain 13 hours after ESD. Computed tomography showed free air. **d** Endoscopy revealed a 5-mm muscle defect in the post-ESD ulcer (yellow head). **e** The perforation was closed using an OTSC. **f** After 2 months, the post-ESD ulcer healed, including the perforation.

and OTSC offers a successful alternative to surgery. Despite these limitations, our study provides meaningful insights into management of delayed perforation in gastric ESD. Conducting a large-scale, multicenter study would be useful to validate our results.

Conclusions

In conclusion, implementation of endoscopic intervention using PGA sheets and OTSC was associated with a low incidence of surgery for delayed perforation in patients after gastric ESD. Emergency endoscopy and endoscopic intervention are recommended for such patients when they have stable clinical conditions and localized peritonitis.

Acknowledgement

We would like to thank Editage (www.editage.jp) for English language editing.

► **Table 4** Factors associated with surgical operation for delayed perforation.

	Surgical operation n = 9	No surgical operation n = 19	Univariate analysis		Multivariate analysis	
			OR (95% CI)	P value	OR (95% CI)	P value
Age, years	68 (64–82)	70 (63–81)	1.0 (0.93–1.1)	1	1.0 (0.93–1.1)	0.59
Sex				0.432		0.083
▪ Male	4 (44)	12 (63)	0.48 (0.07–3.1)		0.04 (0.001–1.5)	
▪ Female	5 (56)	7 (37)	ref		ref	
Comorbidity				1		0.751
▪ Present	4 (44)	9 (47)	0.89 (0.13–5.7)		0.66 (0.05–8.4)	
▪ Absent	5 (56)	10 (53)	ref		ref	
Longitudinal location				0.461		0.192
▪ Upper third	5 (56)	7 (37)	2.1 (0.32–14.6)		6.2 (0.40–97)	
▪ Middle/Lower third	4 (44)	12 (63)	ref		ref	
Circumferential location						0.613
▪ Lesser curvature	3 (33)	5 (26)	1.4 (0.16–10.3)		0.49 (0.03–7.7)	
▪ Others	6 (67)	14 (74)	ref		ref	
Endoscopic size, mm	20 (12–30)	15 (11–28)	1.0 (0.95–1.1)	0.639	1.0 (0.93–1.1)	0.915
Period				0.042		0.043
▪ Early (before implementing PGA/OTSC)	7 (78)	6 (32)	ref		ref	
▪ Late (after implementing PGA/OTSC)	2 (22)	13 (68)	0.14 (0.02–0.83)		0.04 (0.002–0.9)	

Data are presented as the median (interquartile range) or n (%).

CI, confidence interval; OR, odds ratio; OTSC, Over-the-scope clip; PGA, polyglycolic acid.

Conflict of Interest

Dr. Noriya Uedo is an Editorial Board member of EIO and a co-author of this article. To minimize bias, he was excluded from all editorial decision-making related to the acceptance of this article for publication. The other authors have no potential conflicts of interest to disclose.

References

- [1] Ono H, Yao K, Fujishiro M et al. Guidelines for endoscopic submucosal dissection and endoscopic mucosal resection for early gastric cancer (second edition). *Dig Endosc* 2021; 33: 4–20 doi:10.1111/den.13883
- [2] Pimentel-Nunes P, Libanio D, Bastiaansen BAJ et al. Endoscopic submucosal dissection for superficial gastrointestinal lesions: European Society of Gastrointestinal Endoscopy (ESGE) Guideline - Update 2022. *Endoscopy* 2022; 54: 591–622 doi:10.1055/a-1811-7025
- [3] Hanaoka N, Uedo N, Ishihara R et al. Clinical features and outcomes of delayed perforation after endoscopic submucosal dissection for early gastric cancer. *Endoscopy* 2010; 42: 1112–1115 doi:10.1055/s-0030-1255932
- [4] Suzuki H, Oda I, Sekiguchi M et al. Management and associated factors of delayed perforation after gastric endoscopic submucosal dissection. *World J Gastroenterol* 2015; 21: 12635–12643 doi:10.3748/wjg.v21.i44.12635
- [5] Yano T, Tanabe S, Ishido K et al. Delayed perforation after endoscopic submucosal dissection for early gastric cancer: Clinical features and treatment. *World J Gastrointest Endosc* 2016; 8: 368–373 doi:10.4253/wjge.v8.i8.368
- [6] Ono H, Takizawa K, Kakushima N et al. Application of polyglycolic acid sheets for delayed perforation after endoscopic submucosal dissection of early gastric cancer. *Endoscopy* 2015; 47: E18–E19 doi:10.1055/s-0034-1390730
- [7] Takimoto K, Hagiwara A. Filling and shielding for postoperative gastric perforations of endoscopic submucosal dissection using polyglycolic acid sheets and fibrin glue. *Endosc Int Open* 2016; 4: E661–E664 doi:10.1055/s-0042-105867
- [8] Homma S, Tokodai K, Watanabe M et al. Delayed perforation occurring on the 24th day after endoscopic submucosal dissection for early gastric cancer. *Clin J Gastroenterol* 2017; 10: 124–127 doi:10.1007/s12328-016-0709-9
- [9] Yamamoto Y, Nishisaki H, Sakai H et al. Clinical factors of delayed perforation after endoscopic submucosal dissection for gastric neoplasms. *Gastroenterol Res Pract* 2017; 2017: 7404613 doi:10.1155/2017/7404613
- [10] Kono M, Kanesaka T, Maekawa A et al. Delayed perforation after gastric endoscopic submucosal dissection can be treated by using over-the-scope clips. *Ann Gastroenterol* 2019; 32: 526 doi:10.20524/aog.2019.0398
- [11] Takimoto K, Matsuura N, Nakano Y et al. Efficacy of polyglycolic acid sheeting with fibrin glue for perforations related to gastrointestinal

- endoscopic procedures: a multicenter retrospective cohort study. *Surg Endosc* 2022; 36: 5084–5093
- [12] Kim TS, Min BH, Min YW et al. Delayed perforation occurring after gastric endoscopic submucosal dissection: Clinical features and management strategy. *Gut Liver* 2023; 15: 40–49
 - [13] Ishihara R, Iishi H, Uedo N et al. Comparison of EMR and endoscopic submucosal dissection for en bloc resection of early esophageal cancers in Japan. *Gastrointest Endosc* 2008; 68: 1066–1072 doi:10.1016/j.gie.2008.03.1114
 - [14] Fujimoto K, Fujishiro M, Kato M et al. Guidelines for gastroenterological endoscopy in patients undergoing antithrombotic treatment. *Dig Endosc* 2014; 26: 1–14 doi:10.1111/den.12183
 - [15] Kato M, Uedo N, Hokimoto S et al. Guidelines for gastroenterological endoscopy in patients undergoing antithrombotic treatment: 2017 appendix on anticoagulants including direct oral anticoagulants. *Dig Endosc* 2018; 30: 433–440 doi:10.1111/den.13184
 - [16] Japanese Gastric Cancer Association. Japanese classification of gastric carcinoma: 3rd English edition. *Gastric Cancer* 2011; 14: 101–112
 - [17] Yamamoto Y, Kikuchi D, Nagami Y et al. Management of adverse events related to endoscopic resection of upper gastrointestinal neoplasms: Review of the literature and recommendations from experts. *Dig Endosc* 2019; 31: 4–20
 - [18] Kouketsu A, Shimizu Y, Nogami S et al. Wound healing effect of autologous fibrin glue and polyglycolic acid sheets in a rat back skin defect model. *Transfus Apher Sci* 2021; 60: 103144 doi:10.1016/j.transci.2021.103144
 - [19] Kirschniak A, Kratt T, Stuker D et al. A new endoscopic over-the-scope clip system for treatment of lesions and bleeding in the GI tract: first clinical experiences. *Gastrointest Endosc* 2007; 66: 162–167 doi:10.1016/j.gie.2007.01.034
 - [20] Voermans RP, Le Moine O, von Renteln D et al. Efficacy of endoscopic closure of acute perforations of the gastrointestinal tract. *Clin Gastroenterol Hepatol* 2012; 10: 603–608
 - [21] Watari J, Tomita T, Toyoshima F et al. The incidence of “silent” free air and aspiration pneumonia detected by CT after gastric endoscopic submucosal dissection. *Gastrointest Endosc* 2012; 76: 1116–1123 doi:10.1016/j.gie.2012.07.043
 - [22] Cho SJ, Choi IJ, Kim SJ et al. Clinical significance of intraperitoneal air on computed tomography scan after endoscopic submucosal dissection in patients with gastric neoplasms. *Surg Endosc* 2014; 28: 307–313
 - [23] Rodrigues-Pinto E, Repici A, Donatelli G et al. International multicenter expert survey on endoscopic treatment of upper gastrointestinal anastomotic leaks. *Endosc Int Open* 2019; 7: E1671–E1682 doi:10.1055/a-1005-6632