

Circumferential Fusion Employing Transforaminal vs. Direct Lateral Lumbar Interbody Fusion—A Potential Impact on Implants Stability

Andrey Bokov¹, Svetlana Kalinina², Andrei Leontev¹ and Sergey Mlyavykh^{2*}

¹ Department of Oncology and Neurosurgery, Privolzhsky Research Medical University, Nizhny Novgorod, Russia, ² Department of Traumatology, Orthopedics and Neurosurgery, Privolzhsky Research Medical University, Nizhny Novgorod, Russia

Background: Different fusion techniques were introduced in clinical practice in patients with lumbar degenerative disc disease, however, no evidence has been provided on the advantages of one technique over another.

OPEN ACCESS

Edited by:

Morgan B. Giers, Oregon State University, United States

Reviewed by:

Reuben C. Soh, Singapore General Hospital, Singapore Kevin Chen, University of Michigan, United States

> *Correspondence: Sergey Mlyavykh serg.mlyavykh@gmail.com

Specialty section:

This article was submitted to Neurosurgery, a section of the journal Frontiers in Surgery

Received: 02 December 2021 Accepted: 30 March 2022 Published: 16 May 2022

Citation:

Bokov A, Kalinina S, Leontev A and Mlyavykh S (2022) Circumferential Fusion Employing Transforaminal vs. Direct Lateral Lumbar Interbody Fusion—A Potential Impact on Implants Stability. Front. Surg. 9:827999. doi: 10.3389/fsurg.2022.827999 **The Objective of This Study:** Is to assess the potential impact of circumferential fusion employing transforaminal lumbar interbody fusion (TLIF) vs. direct lateral interbody fusion (DLIF) on pedicle screw stability.

Materials and Methods: This is a single-center prospective evaluation of consecutive 138 patients with degenerative instability of lumbar spinal segments. Either conventional transforaminal lumbar interbody fusion (TLIF) with posterior fusion or direct lateral interbody fusion (DLIF) using cages of standard dimensions, were applied. The conventional open technique was used to supplement TLIF with pedicle screws while percutaneous screw placement was used in patients treated with DLIF. The duration of the follow-up accounted for 24 months. Signs of pedicle screws loosening (PSL) and bone union after fusion were assessed by the results of CT imaging. Fisher's exact test was used to assess the differences in the rate of CT loosening and revision surgery because of implant instability. Logistic regression was used to assess the association between potential factors and complication rate.

Results: The rate of PSL detected by CT and relevant revision surgery in groups treated with TLIF and DLIF accounted for 25 (32.9%) vs. 2 (3.2%), respectively, for the former and 9 (12.0%) vs. 0 (0%) for the latter (p < 0.0001 and p = 0.0043) respectively. According to the results of logistic regression, a decrease in radiodensity values and a greater number of levels fused were associated with a rise in PSL rate. DLIF application in patients with radiodensity below 140 HU was associated with a considerable decrease in complication rate. Unipolar or bipolar pseudoarthrosis in patients operated on with TLIF was associated with a rise in PSL rate while patients treated with DLIF tolerate delayed interbody fusion formation. In patients treated with TLIF supplementary total or partial posterior fusion resulted in a decline in PSL rate.

1

Conclusion: Even though the supplementary posterior fusion may considerably reduce the rate of PSL in patients treated with TLIF, the application of DLIF provide greater stability resulting in a substantial decline in PSL rate and relevant revision surgery.

Keywords: direct lateral interbody fusion, transforaminal lumbar interbody fusion, degenerative diseases, lumbar spine, screw loosening, hounsfield units

INTRODUCTION

Degenerative stenosis of the lumbar spine is a frequently encountered condition in the aging population. Patients with spinal stenosis and segmental instability require decompression of nerve roots and fusion with pedicle screw fixation, which is the most effective solution in those cases (1, 2).

Different techniques were worked out to provide a fusion of altered segments, including PLF (posterolateral fusion), PLIF (posterior lumbar interbody fusion), TLIF (transforaminal lumbar interbody fusion), DLIF (direct lateral interbody fusion), and ALIF (anterior lumbar interbody fusion), however, no evidence has been provided on the advantages and superior outcomes of one technique over another. Even though TLIF is frequently supplemented by PLF to achieve circumferential fusion, those techniques are frequently opposed in relevant studies (3). DLIF using a lateral minimally invasive approach is getting more popular as an effective option to achieve indirect decompression and restoration of sagittal alignment (4). On the other hand, the evidence that the application of DLIF provides better outcomes than direct decompression with TLIF is insufficient especially if short fusion is required, therefore, no clear guidelines exist on the rational application of those techniques (5-8). An additional source of confusion is that the majority of studies focused on comparative analysis of various fusion techniques and the results are based on numeric scores, which can be strongly biased by different reasons that are irrelevant to the applied surgery (9-11).

Altered bone quality has a high prevalence in the elderly adult population and is associated with the most frequently reported complication associated with spinal instrumentation—implant instability development (12, 13). Taking into account concerns associated with a considerable upward trend in the number of fusions performed annually, an optimal surgical strategy should be worked out to decrease the complication rate. For now, there is some evidence that the application of cages with greater surface provides better distribution of load consequently it is expected that patients who are at risk of pedicle screw loosening development (PSL) may benefit from an application of broad cages (14, 15).

The objective of this study is to assess the influence of fusion type on the rate of implant instability development and associated revision surgery.

MATERIALS AND METHODS

This study is a non-randomized single-center prospective evaluation of consecutive 138 patients with degenerative diseases

of the lumbar spine and instability of spinal segments, including 33 (23.9%) men and 105 (76.1%) women. The average age of participants at the time of operation was 56 years (SD = 8.7763; range 29–79 years). Patients with axial pain and neurogenic claudication or radiculopathy associated with spinal stenosis were enrolled. Participants underwent spinal instrumentations employing pedicle screw fixation either with transforaminal interbody fusion (TLIF) supplemented with posterior fusion (PF) or direct lateral interbody fusion (DLIF) during the period from 2012 to 2018. The duration of follow-up accounted for 24 months. Radiographic criteria of PSL were used to assess outcomes. This study was reviewed and approved by the local institutional board committee, given that no additional risks were anticipated; all patients signed informed written consent.

The Inclusion Criteria Were

- Presence of degenerative disease of the lumbar spine with unstable spinal segments confirmed by functional radiograms or presence of low-grade symptomatic unstable spondylolisthesis,
- Radiculopathy or neurogenic claudication caused by degenerative diseases of the lumbar spine,
- Axial and radicular pain syndromes with visual analog scale (VAS) over 4 (0–10) and Oswestry Disability Index (ODI) over 40% resistant to repeated conservative treatment during 3 months or neurogenic claudication.

The Exclusion Criteria Were

- High-grade spondylolisthesis (grades 3 and 4),
- Degenerative deformities that required correction of sagittal and frontal balance,
- Tumor-related lesions of the lumbar spine,
- Patients hospitalized for revision surgery,
- Cases with screw malposition and redirection detected on postoperative CT images,
- Patients with different types of fusion applied on different levels (hybrid constructs),
- Cases operated on more than two levels,
- Spinal instrumentation involving lumbosacral segment,
- Patients with the presence of pars interarticularis defects detected on CT images.
- Patients with excessive posterior decompression employing bilateral facet joints removal and laminectomy.

Before surgery, all patients underwent functional X-ray imaging and CT examination. The criterion for spinal instability was the difference in anterior translation on flexion-extension images >3 mm (16). The CT scans were performed from the T12-L5 levels using a single CT scanner (Aquilion 32, Toshiba

Corporation). The scans used a slice thickness of 0.5 mm, covering a scan area of 50 cm. The scan parameters included tube voltage 120 kV, tube current 300 mA, auto mAs range 180-400; 1.0 s/3.0 mm/0.5 \times 32, helical-pitch 21.0. Integrated software was used for calculations of bone density (Vitrea Version 5.2.497.5523) incorporating a window width/window level ratio of 2,000/500. During CT examinations, measurements of a vertebral body cancellous bone radiodensity in HU were obtained at the standard level of L3 in the sagittal, axial, and coronal planes. CT examination results were assessed by two independent certified radiologists. Measurements in the axial plane were taken at the level of the middle of the pedicles while those in the sagittal and coronal planes were taken along the geometric center of the vertebral body. Trabecular bone samples were selected using the maximal achievable square without traversing into the cortical bone to calculate bone density in each plane. Out of those figures, an average radiodensity was calculated for each case.

Either TLIF (75 cases-54.3%) with a single cage or DLIF (63 cases-45.7%) were used in this study. The allocation to DLIF or TLIF was based on the consensus of the committee of surgeons and the patient's consent (signed written consent was received from all patients). The applied technique of TLIF was a standard open one with unilateral facet joint removal, the applied DLIF technique was conventional as described previously (17). Cages of standard dimensions were used to perform DLIF and TLIF procedures with a footprint accounting for 1,000 mm² for the former (Figure 1) and 290 mm² for the latter (Figure 2). Autograft of locally harvested bone was used to perform TLIF while an allogeneic bone provided by the tissue laboratory of the institution was used for the DLIF procedure. Neither BMP nor other products that accelerate fusion formation were used in this study. The anterior longitudinal ligament has not been transacted during the DLIF procedure. Open TLIF was supplemented with posterior fusion in all cases while only in 15 (23.8%) cases treated with DLIF a posterior fusion was performed using tubular retractors. The technique of posterior fusion included the removal of facet joint capsules, cartilages, and decortication of the adjacent bone. Then the gap formed by capsule and cartilages resection was filled up with a locally harvested bone. Bilateral pedicle screw fixation with polyaxial screws was used in all cases, the applied technique was standard; a strait trajectory for screw placement was used. The conventional open technique was applied to supplement TLIF with pedicle screws while percutaneous screw placement was used in patients treated with DLIF. Pedicle screws were introduced at least to the anterior third of a vertebral body; bicortical screw placement was not used in the enrolled patients. The qualification of a surgeon was at least 7 years of experience.

The duration of the follow-up accounted for 24 months. All patients underwent clinical examination at the time of 3, 6, 12, and 24 months. CT examinations were performed at the time of 6, 12, months after surgery, and regardless of the time if clinical signs of implant failure signs were detected. CT examination was given at the time of 18 and 24 months if unipolar or bipolar non-union was detected according to the results of the former investigation. Interbody fusion was classified

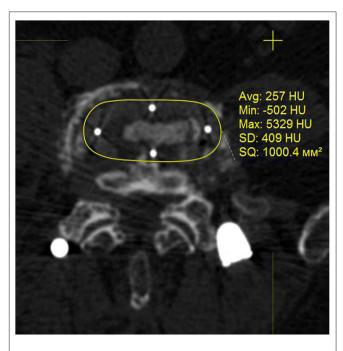

FIGURE 1 | Cage used for DLIF, postoperative CT image in axial plane.

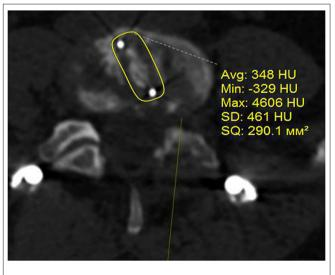

FIGURE 2 | Cage used for TLIF, postoperative CT image in axial plane.

according to Tan classification as complete fusion, partial fusion, unipolar pseudoarthrosis, and bipolar pseudoarthrosis (18). Posterior fusion was assessed according to Christiansen's classification of fusion status as total facet joint ankylosing, partial ankylosing, and non-union (19, 20). Cases with PSL detected on CT images were registered. The criterion for screw loosening was a 1-mm or greater radiolucent zone around the screw, a double-halo sign, or both (21). Finally, patient outcomes were classified as either presence of PSL signs, regardless of the number of screws loosened, or the absence of this complication.

TABLE 1 | Characteristics of the enrolled groups.

Characteristics	Group of patients treated employing DLIF, $n = 63$	Group of patients treated employing TLIF, $n = 75$	Statistical significance
Age, years	M = 56 25-75% [74; 49]	M = 58 25-75% [64; 51]	p = 0.0705 Mann- Whitney test
Male to female ratio	12:51	19:56	p = 0.4183 (two tailed Fisher's exact test)
Radiodensity, in Hounsfield Units	$\begin{array}{c} m = 125,1323 \pm \\ 5,0689 \end{array}$	m = 118.2551 ± 4.2611	р = 0.2972
	SD = 40,2332	SD = 36.9020	(Student's <i>t-</i> test)
Number of patients with two level fusion	11 (17.5%)	18 (24.0%)	p = 0.4050 (two tailed Fisher's exact test)
Patients with radiodensity of cancellous bone below 110 HU	21 (33.3%)	35 (46.7%)	p = 0.1212 (two tailed Fisher's exact test)

TABLE 2 | The initial analysis of the results.

	Group of patients treated employing DLIF, $n = 63$	Group of patients treated employing TLIF, $n = 75$	Statistical significance
PSL signs detected on CT images	2 (3.2%)	25 (33.3%)	p < 0.0001 (two tailed Fisher's exact test)
Cases with symptomatic pedicle screws instability	0	9 (12%)	p = 0.0039 (two tailed Fisher's exact test)
Non-union after interbody fusion – Tan 3 and Tan 4	38 (60.3%)	36 (48.0%)	p = 0.1722 (two tailed Fisher's exact test)
Complete and partial posterior fusion	16 (25.4%)	41 (54.6%)	p = 0.0018 (two tailed Fisher's exact test)

Bold values were given to highlight statistically significant values.

Cases with PSL were subdivided into clinically significant and asymptomatic ones.

Statistical Analysis

Two-tailed Fisher's exact test was used to test the statistical significance of the observed differences in the rate of PSL and revision surgeries applied. Students' *t*-test for independent samples was used to test the significance of the difference of means; *p* Values <0.05 were considered statistically significant. Shapiro-Wilk's test was used to test the normality of continuous

TABLE 3 | Parameters of the estimated logistic regression function.

Components of regression model	Regression coefficient and its statistical significance	OR per unit change with 95% CI
Intercept	0.5594	
	p = 0.7701	
Radiodensity in HU	0,0356	0.9650
	p = 0.0077	[0.9399; 0.9909]
Number of levels fused	1.9043	6.7148
	p = 0.0206	[1.3193; 31.1754]
DLIF application in patients with cancellous bone radiodensity below 140 HU	-3.7270	0.0241
	p = 0.0182	[0.0011; 0.5455]
Unipolar and bipolar pseudoarthrosis in patients treated with TLIF	2.5825	13.2308
	p = 0.0018	[2.6669; 65.6408]
Partial and total posterior fusion in patients treated with TLIF	-3.4008	0.0334
	p = 0.0010	[0.0045; 0.2445]
Unipolar and bipolar pseudoarthrosis in patients treated with DLIF	0.5482	1.7302
	p = 0.6170	[0.1988; 15.0560]
Partial and total posterior fusion in patients treated with DLIF	-0.0299	0.9705
	p = 0.9820	[0.0708; 13.3068]

Bold values were given to highlight statistically significant values.

data distribution. The association between PSL rate and potential risk factors was estimated using logistic regression analysis (a general multivariate logistic regression model was used). Statistica 12 (Statsoft) was used to perform calculations.

RESULTS

A total number of 138 patients with degenerative diseases of the lumbar spine were enrolled. The characteristics of the enrolled groups of patients are given in **Table 1**. According to the results of the analysis, no statistically significant differences were detected between the enrolled groups of patients.

By the end of the follow-up period, CT signs of PSL were detected in 27 (19.6%) patients, out of those only 9 (6.5%) were symptomatically deteriorating with axial pain VAS of more than 4 and ODI scores over 40; the latter 9 patients underwent revision surgery. Patients with clinically significant instability presented with either multiple pedicle screws instability or bilateral one-level screw loosening along with either unipolar or bipolar interbody pseudoarthrosis (Tan 3 or Tan 4) with complete posterior non-union. The primary analysis of the results with a breakdown by groups is given in **Table 2**.

According to the results given in **Table 2**, the rate of pedicle screw loosening detected on CT and the rate of revision surgery was greater in the group of patients treated with TLIF. Relatively high prevalence of CT loosening signs, anterior and posterior non-union can be explained by a considerable proportion of patients with radiodensity below the threshold of 110 HU which corresponds to 90% specificity of osteoporosis detection. The number of those cases accounted for 56 (40.5%) in the total cohort of enrolled patients. It was expected that the application of autograft may favor interbody fusion formation in patients treated employing TLIF, however, the difference between two groups in Tan 3 and Tan 4 rate pseudoarthrosis turned out statistically insignificant. It should be mentioned, that in 16 cases a spontaneous posterior fusion was evaluated in the group of patients treated with DLIF.

To estimate a relative contribution of the applied fusion technique to screw loosening, to detect other contributing factors, and to assess their interaction, a general logistic regression analysis was used. The dependent variable was the presence of CT signs of PSL. Finally, the model with the best subsets of variables that provides the best explanatory value was chosen. Mining the data, it has been estimated that the best model can be estimated only if higher-order effects were taken into account. The parameters of the estimated general multivariate logistic regression model with the best characteristics are present in **Table 3**.

The overall goodness of fit of the estimated general multivariate model was $\chi^2 = 69,722, p < 0.0001$. According to the results of the analysis, a decrease in radiodensity values and a greater number of levels fused were associated with a rise in pedicle screw instability development rate. DLIF application in patients with radiodensity below 140 HU was associated with a considerable decrease in PSL rate. Unipolar or bipolar pseudoarthrosis in patients operated on applying TLIF was associated with a rise in the PSL rate while non-union grade 3 and 4 was not associated with an increment in PSL rate in a group of patients treated with DLIF. In patients treated with TLIF, a supplementary total or partial posterior fusion resulted in a decline in PSL rate conversely this factor turned out insignificant in patients treated with DLIF. The estimated logistic regression model had a specificity accounting for 95.5%, sensitivity of 68.0%, and preciseness of classification 90.4%.

DISCUSSION

Even though pedicle screw fixation with interbody fusion has been proven to be the most effective treatment option for patients with spinal stenosis and segment instability, the rate of instrumentation failure caused by altered bone quality remains considerable given the high prevalence of the latter in the elderly adult population (21–23). Different diagnostic tools are used to detect patients who are at risk of implant instability development and the application of radiodensity in HU becomes popular because those figures correlate with bone mechanical properties. Furthermore, it has been defined that thresholds of 110 HU and 135 HU have maximal specificity for osteoporosis and osteopenia detection, respectively (24–26). The initial analysis demonstrates a high prevalence of cases with altered bone quality that accounted for 54 (41.2%) in the enrolled group. Those figures explain a relatively high rate of screw loosening and non-union detected during the follow-up period.

To achieve substantial stability of the altered segment various types of interbody fusion were suggested, out of those the most frequently used are PLIF, TLIF, DLIF, OLIF, and ALIF (4). Despite a considerable number of relevant works published, no clear guidelines were worked out for the rational application of those techniques. The source of additional confusion to the reported results is that a hefty majority of relevant studies are based on the dynamics of subjective numeric scores assessment. Apparently, those studies have evident weak points. Firstly, the application of numeric scores is not standardized yet (8). Secondly, the results of those studies can be influenced by many irrelevant to the applied surgery causes, including the accuracy of diagnoses, socioeconomic, behavioral, psychological factors, sacroiliac joints dysfunction, and adjacent level degeneration (9, 10, 27, 28). To avoid bias relevant to the application of subjective numeric scores, radiographic signs of PSL were used in the current study. Considering that signs of CT loosening can be asymptomatic, questioning their clinical relevance, the rate of clinically significant loosening that requires revision surgery was taken as an additional criterion for the assessment of the results.

According to the results of research on biomechanics, the most reliable mechanism of PSL are micro-movements caused by craniocaudal toggling and rotational stress that increase the load to the zone of the bone-screw interface (29). To minimize micro-movements that cause PSL the application of the most stable type of fusion is required. By using biomechanical tests some evidence has been provided, that application of broad cages may lead to better load distribution, decreasing stress on screws, rods, and endplates (13, 30). The results of our study confirm the clinical relevance of biomechanical studies since a considerable decline in the rate of PSL detected was associated with DLIF application. The observed effect achieves maximum in patients with radiodensity of cancellous bone below 140 HU. According to our results, unipolar or bipolar pseudoarthrosis is a significant factor promoting PSL in patients operated on applying TLIF while those treated with DLIF tolerate delay in interbody fusion formation. Although posterior fusion is frequently opposed to interbody fusion, it has been defined that circumferential fusion using both listed provides a greater success rate in patients with degenerative diseases of the lumbar spine (31-34). Our findings demonstrate that total and even partial posterior fusion is associated with a decline in PSL rate if TLIF was employed, conversely, posterior fusion turned out to be an insignificant factor in patients treated with DLIF, consequently, additional posterior fusion is not required in this group of patients.

Eventually, the main findings of the analysis demonstrate that the application of DLIF may provide a considerable decline in the rate of PSL detected by CT, especially in patients with radiodensity below 140 HU. Those findings can be explained by a beneficial distribution of forces alleviating stress on the screw-bone interface. A statistically significant difference in clinically significant loosening rate supports the conclusion that the observed effect of DLIF application is clinically relevant and has the potential as a beneficial option in patients who are at risk of implant instability development.

LIMITATIONS

This study has limitations that should be acknowledged. Firstly, this study is not a randomized one; secondly, the number of participants is relatively small to provide a robust regression model suitable for instrumentation failure prediction. On the other hand, the results of the study provide evidence that the application of DLIF with a broad cage results in a decline in the rate of pedicle screw loosening and associated revision surgery. Also, a potential bias was addressed in this study associated with heterogeneity in bone properties, number of levels fused, and application of supplementary posterior fusion.

CONCLUSION

Even though the supplementary posterior fusion may considerably reduce the rate of pedicle screw loosening in patients treated with TLIF, the application of DLIF provide greater stability resulting in a substantial decline in PSL rate and relevant revision surgery.

REFERENCES

- Resnick DK, Watters WC, Sharan A, Mummaneni PV, Dailey AT, Wang JC, et al. Guideline update for the performance of fusion procedures for degenerative disease of the lumbar spine. Part 9: lumbar fusion for stenosis with spondylolisthesis. J Neurosurg Spine. (2014) 21:54– 61. doi: 10.3171/2014.4.SPINE14274
- Wang JC, Dailey AT, Mummaneni PV, Ghogawala Z, Resnick DK, Watters C III, et al. Guideline update for the performance of fusion procedures for degenerative disease of the lumbar spine. Part 8: lumbar fusion for disc herniation and radiculopathy. *J Neurosurg Spine*. (2014) 21:48– 53. doi: 10.3171/2014.4.SPINE14271
- Bozkurt G, Isikay I, Hanalioglu S. Radiological and clinical comparison of posterolateral fusion and transforaminal interbody fusion techniques in degenerative lumbar stenosis. *World Neurosurg.* (2018) 116:e1060– e1065. doi: 10.1016/j.wneu.2018.05.165
- Formica M, Quarto E, Zanirato A, Mosconi L, Vallerga D, Zotta I, et al. Lateral lumbar interbody fusion: what is the evidence of indirect neural decompression? A systematic review of the literature. *HSS J.* (2020) 16:143– 54. doi: 10.1007/s11420-019-09734-7
- Mobbs RJ, Phan K, Malham G, Seex K, Rao PJ. Lumbar interbody fusion: techniques, indications and comparison of interbody fusion options including PLIF, TLIF, MI-TLIF, OLIF/ATP, LLIF and ALIF. J Spine Surg. (2015) 1:2– 18. doi: 10.3978/j.issn.2414-469X.2015.10.05
- Joseph JR, Smith BW, La Marca F, Park P. Comparison of complication rates of minimally invasive transforaminal lumbar interbody fusion and lateral lumbar interbody fusion: a systematic review of the literature. *Neurosurg Focus.* (2015) 39:E4. doi: 10.3171/2015.7.FOCUS15278
- Cho JY, Goh TS, Son SM, Kim DS, Lee JS. Comparison of anterior approach and posterior approach to instrumented interbody fusion for spondylolisthesis: a meta-analysis. *World Neurosurg.* (2019) 129:e286– e293. doi: 10.1016/j.wneu.2019.05.130
- Keorochana G, Setrkraising K, Woratanarat P, Arirachakaran A, Kongtharvonskul J. Clinical outcomes after minimally invasive transforaminal lumbar interbody fusion and lateral lumbar interbody fusion for treatment of degenerative lumbar disease: a systematic review and meta-analysis. *Neurosurg Rev.* (2018) 41:755–70. doi: 10.1007/s10143-016-0806-8

DATA AVAILABILITY STATEMENT

The raw data supporting the conclusions of this article will be made available by the authors, without undue reservation.

ETHICS STATEMENT

The studies involving human participants were reviewed and approved by Local IRB Committee of Privolzhsky Research Medical University. The patients/participants provided their written informed consent to participate in this study.

AUTHOR CONTRIBUTIONS

AB contributed to study concept and design. SK contributed to data collection, data mining, and manuscript editing. AL contributed to data collection and data mining. SM supervised the project and reviewed the manuscript. All authors contributed to the article and approved the submitted version.

FUNDING

This study was supported by the state assignment (Theme No. 121030100311-3).

- Winebrake JP, Lovecchio F, Steinhaus M, Farmer J, Sama A. Wide variability in patient-reported outcomes measures after fusion for lumbar spinal stenosis: a systematic review. *Global Spine J.* (2020) 10:209– 15. doi: 10.1177/2192568219832853
- Baber Z, Erdek MA. Failed back surgery syndrome: current perspectives. J Pain Res. (2016) 9:979–87. doi: 10.2147/JPR.S92776
- Clancy C, Quinn A, Wilson F. The aetiologies of failed back surgery syndrome: a systematic review. J Back Musculoskelet Rehabil. (2017) 30:395– 402. doi: 10.3233/BMR-150318
- Zou D, Sun Z, Zhou S, Zhong W, Li W. Hounsfield units value is a better predictor of pedicle screw loosening than the T-score of DXA in patients with lumbar degenerative diseases. *Eur Spine J.* (2020) 29:1105– 11. doi: 10.1007/s00586-020-06386-8
- St Jeor JD, Jackson TJ, Xiong AE, Freedman BA, Sebastian AS, Currier BL, et al. Average lumbar hounsfield units predicts osteoporosis-related complications following lumbar spine fusion. *Global Spine J.* (2020) 2192568220975365. doi: 10.1177/2192568220975365. [Epub ahead of print].
- 14. Zhang T, Bai S, Dokos S, Cheung JP, Diwan AD. XLIF interbody cage reduces stress and strain of fixation in spinal reconstructive surgery in comparison with TLIF cage with bilateral or unilateral fixation: a computational analysis. *Annu Int Conf IEEE Eng Med Biol Soc.* (2019) 2019:1887–90. doi: 10.1109/EMBC.2019.8856592
- Lu T, Lu Y. Comparison of biomechanical performance among posterolateral fusion and transforaminal, extreme, and oblique lumbar interbody fusion: a finite element analysis. World Neurosurg. (2019) 129:e890–e899. doi: 10.1016/j.wneu.2019.06.074
- Leone A, Guglielmi G, Cassar-Pullicino VN, Bonomo L. Lumbar intervertebral instability: a review. *Radiology.* (2007) 245:62–77. doi: 10.1148/radiol.2451051359
- Spiker WR, Goz V, Brodke DS. Lumbar interbody fusions for degenerative spondylolisthesis: review of techniques, indications, and outcomes. *Global Spine J.* (2019) 9:77–84. doi: 10.1177/2192568217712494
- Tan GH, Goss BG, Thorpe PJ, Williams RP. CT-based classification of long spinal allograft fusion. *Eur Spine J.* (2007) 16:1875– 81. doi: 10.1007/s00586-007-0376-0
- 19. Christensen FB, Laursen M, Gelineck J, Eiskjaer SP, Thomsen K, Bünger E, et al. Interobserver and intraobserver agreement of radiograph interpretation

with and without pedicle screw implants: the need for a detailed classification system in posterolateral spinal fusion. *Spine.* (2001) 26:538-43. doi: 10.1097/00007632-200103010-00018

- Lehr AM, Oner FC, Delawi D, Stellato RK, Hoebink EA, Kempen DHR, et al.C. Dutch Clinical Spine Research Group. Increasing Fusion Rate Between 1 and 2 Years After Instrumented Posterolateral Spinal Fusion and the Role of Bone Grafting. Spine. (2020) 45:1403–10. doi: 10.1097/BRS.000000000003558
- Galbusera F, Volkheimer D, Reitmaier S, Berger-Roscher N, Kienle A, Wilke J, et al. Pedicle screw loosening: a clinically relevant complication? *Eur Spine J*. (2015) 24:1005–16. doi: 10.1007/s00586-015-3768-6
- Wu ZX, Gong FT, Liu L, Ma ZS, Zhang Y, Zhao X, et al. A comparative study on screw loosening in osteoporotic lumbar spine fusion between expandable and conventional pedicle screws. *Arch Orthop Trauma Surg.* (2012) 132:471– 6. doi: 10.1007/s00402-011-1439-6
- Bredow J, Boese CK, Werner CM, Siewe J, Löhrer L, Zarghooni K, et al.J. Predictive validity of preoperative CT scans and the risk of pedicle screw loosening in spinal surgery. Arch Orthop Trauma Surg. (2016) 136:1063– 7. doi: 10.1007/s00402-016-2487-8
- Khan SN, Warkhedkar RM, Shyam AK. Analysis of Hounsfield unit of human bones for strength evaluation. *Procedia Mater Sci.* (2014) 6:512– 9. doi: 10.1016/j.mspro.2014.07.065
- Schwaiger BJ, Gersing AS, Baum T, Noël PB, Zimmer C, Bauer S, et al. Bone mineral density values derived from routine lumbar spine multidetector row CT predict osteoporotic vertebral fractures and screw loosening. *AJNR Am J Neuroradiol.* (2014) 35:1628–33. doi: 10.3174/ajnr.A3893
- Zaidi Q, Danisa OA, Cheng W. Measurement techniques and utility of hounsfield unit values for assessment of bone quality prior to spinal instrumentation: a review of current literature. *Spine*. (2019) 44:E239– E244. doi: 10.1097/BRS.00000000002813
- Peh W. Image-guided facet joint injection. *Biomed Imaging Interv J.* (2011) 7:e4. doi: 10.2349/biij.7.1.e4
- Bokov A, Isrelov A, Skorodumov A, Aleynik A, Simonov A, Mlyavykh S, et al. An analysis of reasons for failed back surgery syndrome and partial results after different types of surgical lumbar nerve root decompression. *Pain Physician*. (2011) 14:545–57. doi: 10.36076/ppj.2011/14/545
- Mizuno T, Kasai Y, Sakakibara T, Yoshikawa T, Inaba T. Biomechanical study of rotational micromovement of the pedicle screw. Springerplus. (2016) 5:1016. doi: 10.1186/s40064-016-2694-3

- Cadman J, Sutterlin C III, Dabirrahmani D, Appleyard R. The importance of loading the periphery of the vertebral endplate. J Spine Surg. (2016) 2:178-84. doi: 10.21037/jss.2016.09.08
- 31. Høy K, Bünger C, Niederman B, Helmig P, Hansen ES, Li H, et al. Transforaminal lumbar interbody fusion (TLIF) versus posterolateral instrumented fusion (PLF) in degenerative lumbar disorders: a randomized clinical trial with 2-year follow-up. *Eur Spine J.* (2013) 22:2022–9. doi: 10.1007/s00586-013-2760-2
- Kang YN, Ho YW, Chu W, Chou WS, Cheng SH. Effects and safety of lumbar fusion techniques in lumbar spondylolisthesis: a network metaanalysis of randomized controlled trials. *Global Spine J.* (2021) 12:493– 502. doi: 10.1177/2192568221997804
- 33. Rao PJ, Mobbs RJ. The "TFP" fusion technique for posterior 360° lumbar fusion: a combination of open decompression, transforaminal lumbar interbody fusion, and facet fusion with percutaneous pedicle screw fixation. *Orthop Surg.* (2014) 6:54–9. doi: 10.1111/os.12086
- Salehi SA, Tawk R, Ganju A, LaMarca F, Liu JC, Ondra SL. Transforaminal lumbar interbody fusion: surgical technique and results in 24 patients. *Neurosurgery*. (2004) 54:368–74. doi: 10.1227/01.NEU.0000103493.25162.18

Conflict of Interest: The authors declare that the research was conducted in the absence of any commercial or financial relationships that could be construed as a potential conflict of interest.

Publisher's Note: All claims expressed in this article are solely those of the authors and do not necessarily represent those of their affiliated organizations, or those of the publisher, the editors and the reviewers. Any product that may be evaluated in this article, or claim that may be made by its manufacturer, is not guaranteed or endorsed by the publisher.

Copyright © 2022 Bokov, Kalinina, Leontev and Mlyavykh. This is an open-access article distributed under the terms of the Creative Commons Attribution License (CC BY). The use, distribution or reproduction in other forums is permitted, provided the original author(s) and the copyright owner(s) are credited and that the original publication in this journal is cited, in accordance with accepted academic practice. No use, distribution or reproduction is permitted which does not comply with these terms.