



# Case Report: Postoperative Recurrence of Adrenal Epithelioid Angiosarcoma Achieved Complete Response by Combination Chemotherapy With Liposomal Doxorubicin and Paclitaxel

Hangping Wei<sup>1</sup>, Jie Mao<sup>2</sup>, Yandan Wu<sup>3</sup> and Qinfei Zhou<sup>4,5\*</sup>

### **OPEN ACCESS**

### Edited by:

Adam R. Metwalli, Howard University Hospital, United States

### Reviewed by:

Vanessa Aponte,
Howard University, United States
Alexis Rompre-Brodeur,
National Institutes of Health Clinical
Center (NIH), United States
Nikhil Gopal,
National Cancer Institute (NCI),
United States
Joshua Cabral,
Howard University, United States

## \*Correspondence:

Qinfei Zhou applewhp1988@163.com

### Specialty section:

This article was submitted to Genitourinary Oncology, a section of the journal Frontiers in Oncology

Received: 07 October 2021 Accepted: 30 November 2021 Published: 16 December 2021

### Citation:

Wei H, Mao J, Wu Y and Zhou Q (2021) Case Report: Postoperative Recurrence of Adrenal Epithelioid Angiosarcoma Achieved Complete Response by Combination Chemotherapy With Liposomal Doxorubicin and Paclitaxel. Front. Oncol. 11:791121.

<sup>1</sup> Department of Medical Oncology, Dongyang Hospital Affiliated to Wenzhou Medical University, Dongyang, China,

**Background:** Primary adrenal epithelioid angiosarcoma is an extremely rare cancer with a poor prognosis. Because of the rarity of this disease, treatment options have not been well-studied.

Case presentation: A 51-year-old man was admitted to Zhejiang Cancer Hospital, diagnosed with a recurrence of adrenal epithelioid angiosarcoma. He had undergone a surgical resection seven months earlier. Combination chemotherapy with liposomal doxorubicin and paclitaxel was administered. After two cycles of chemotherapy, his pain was relieved. Computed tomography (CT) suggested that the soft tissue tumour lesions in the surgical area had disappeared, mediastinal and mediastinal-hilar lymph nodes were significantly reduced or had disappeared, and the patient had achieved a partial response (PR). CT after six cycles of chemotherapy indicated that the patient had achieved a complete response (CR).

**Conclusion:** Combination chemotherapy with liposomal doxorubicin and paclitaxel may be a preferred therapy for recurrent or advanced adrenal epithelioid angiosarcoma.

Keywords: epithelioid angiosarcoma, adrenal gland, liposomal doxorubicin, paclitaxel, combination chemotherapy

### INTRODUCTION

Angiosarcoma is a rare, highly malignant, soft tissue tumour that originates from vascular endothelial cells and accounts for less than 1% of all soft tissue sarcomas (1, 2). It localises mainly in the deep, soft tissues of the extremities, although visceral sites, including the lung, breast, liver, and bone, have been reported (2). Epithelioid angiosarcoma is a unique morphologic subtype of angiosarcoma that is histologically mostly composed of epithelioid cells and is highly aggressive (3). Primary angiosarcoma of the adrenal gland

1

<sup>&</sup>lt;sup>2</sup> Department of Radiology, Dongyang Hospital Affiliated to Wenzhou Medical University, Dongyang, China, <sup>3</sup> Department of Gynaecology and Obstetrics, Dongyang Hospital Affiliated to Wenzhou Medical University, Dongyang, China, <sup>4</sup> Department of Rare and Head and Neck Oncology, Cancer Hospital of the University of Chinese Academy of Sciences (Zhejiang Cancer Hospital), Hangzhou, China, <sup>5</sup> Institute of Cancer and Basic Medicine (IBMC), Chinese Academy of Sciences, Hangzhou, China

is extremely rare and is usually epithelioid (4). Up to now, about 40 cases of adrenal epithelioid angiosarcoma have been reported worldwide, and the aetiology remains unknown. At present, chronic lymphoedema, familial angiodysplasia, prior anabolic steroid therapy, and exposure to environmental toxins have been identified as predisposing factors (2). Because of the rarity of this disease, treatment options have not been wellstudied. Furthermore, epithelioid angiosarcomas are prone to metastasis and have an unfavourable prognosis, even in cases where surgical removal of the tumour is possible (2, 5). To our knowledge, there are no cases of adrenal epithelioid angiosarcomas with excellent treatment responses. Herein, we report on a case of adrenal epithelioid angiosarcoma recurrence after surgery that achieved complete response (CR) by means of combination chemotherapy with liposomal doxorubicin and paclitaxel.

### CASE PRESENTATION

A 51-year-old man was admitted to Zhejiang Hospital at the end of June 2020, complaining of lower back pain of over a month's duration. He had a 10-year history of diabetes, controlled with oral metformin (2 tablets daily). After computed tomography (CT) examination, he was diagnosed with adrenal tumour and no abnormality in other parts. Due to the limitation of focus and the possibility of malignancy considered in imaging, a retroperitoneal laparoscopic resection of the left adrenal tumour was performed under general anaesthesia. During surgery, it was found that the tumour, identified in the left adrenal region, was about 4 cm in diameter, with a complete capsule and obvious adhesion to the left upper pole. Then, the tumour body and adrenal tissue were completely removed. Postoperative pathology revealed an adrenal angiogenic malignant tumour with massive necrosis (combined with morphology and immunohistochemistry, an epithelioid angiosarcoma was also considered), and a negative margin (R0 resection). (Figures 1A, B). The results of immunohistochemistry were as follows: CD34 (+), CD31 (+), ERG (partially weak+), FLI-1 (partially weak+), CK (+), CK7 (+), CK20 (-), CD56 (-), CgA (-), Syn (-), SMA (-), S-100 (-), desmin (-), HMB 45 (-), melan-A (-), and Ki67 (+, 20%) (Figures 1C, D). The patient decided not to undergo chemotherapy despite medical advice but followed up regularly after surgery. Seven months after operation, a positron emission tomography/computed tomography (PET-CT) examination was performed in response to further abdominal and back pain. The results showed a soft tissue mass in the operative area that was accompanied by an abnormal increase of fluorodeoxyglucose metabolism (maximum standardized uptake value, 21.0), and the diameter of the larger cross-section was about 2.4 × 1.6 cm. Furthermore, the lesion involved the left renal upper pole and left renal fascia, and the fat space around the lesion was slightly blurred (Figures 2A, B). Meanwhile, multiple enlarged lymph nodes were found in the bilateral clavicular area, bilateral mediastinal-hilar, mediastinum, bilateral anterior diaphragm, left retrocrural space, hepatic hilum, retroperitoneum (perirenal and pericaval) and left inguinal area, and the larger ones were located in the 8R area (4.2× 1.9 cm,

maximum standardized uptake value, 7.9, Figures 2E, F). Postoperative recurrence of adrenal epithelioid angiosarcoma was comprehensively considered. The patient was then admitted to the Zhejiang Cancer Hospital and given 10 mg oxycontin every 12 h to control the pain. Given the extent of the local recurrence and possibility of new distant metastatic disease, our multi-disciplinary team discussions concluded that further surgery would not be indicated and that systemic chemotherapy should be considered. At the end of January 2021, the patient received combination chemotherapy, consisting of six cycles of liposomal doxorubicin (25 mg/m<sup>2</sup> on day 1) plus paclitaxel (90 mg/m<sup>2</sup> on days 1 and 8) once every 3 weeks. Fortunately, the patient had good tolerance and no obvious adverse reactions to the therapy (grade II peripheral neurotoxicity only, manifested as numbness of hands and feet). In addition, after two cycles of chemotherapy, the pain was relieved. At that time (after two cycles of chemotherapy), a CT scan showed a disappearance of the soft tissue tumour lesions in the operation area and a significant reduction or disappearance of the mediastinal and mediastinal-hilar lymph nodes (Figures 2C, G). He achieved partial response (PR) according to the RECIST 1.1 criteria. Further, he underwent four cycles of the treatment, and a total of six cycles ended in mid-May 2021 (day 1 of cycle 6). After six cycles of chemotherapy, a CT re-examination showed that the soft tissue tumour lesions in the operation area were responding to the treatment, and the diameters of the larger lymph nodes (8R) were less than 1 cm (Figures 2D, H). Finally, he had achieved a CR.

### DISCUSSION

Adrenal gland angiosarcomas are very rare malignant tumours, most of which have been reported to have characteristic epithelioid morphology rather than spindled morphology (1, 3). Because of their rarity, their diagnosis may be challenging (3). Several differential diagnoses should be considered, including adrenal cortical carcinoma, pheochromocytoma, metastatic carcinoma, and metastatic melanoma. However, imaging findings of primary adrenal epithelioid angiosarcomas are classically non-specific and the cytology is considered to be exceedingly difficult for diagnosis. Thus, the most reliable and definitive diagnostic method is a combination of histology and immunohistochemistry.

The histologic features of epithelioid angiosarcoma include the presence of interlacing vascular spaces lined by endothelial cells that show nuclear pleomorphism, increased mitotic activity, abundant amphophilic or eosinophilic cytoplasm, round-to-irregular vesicular nuclei, and accentuated nucleoli (1). In addition, immunohistochemistry is of great value in the diagnosis of epithelioid angiosarcoma. Positive staining for ERG, CD34, and CD31, which are vascular endothelial markers, indicate that the tumour has endothelial characteristics (1, 6). FLI-1 is also used as an endothelial marker, but it is not specific and can be expressed in other soft tissue sarcomas. In the present case, the patient showed CD34 and CD31 positivity. At the same time, the ERG and FLI-1 were weakly positive. The above findings can be used to diagnose epithelial angiosarcomas, and melan-A negativity can serve as an ancillary tool in distinguishing them from adrenal cortical tumours (7).

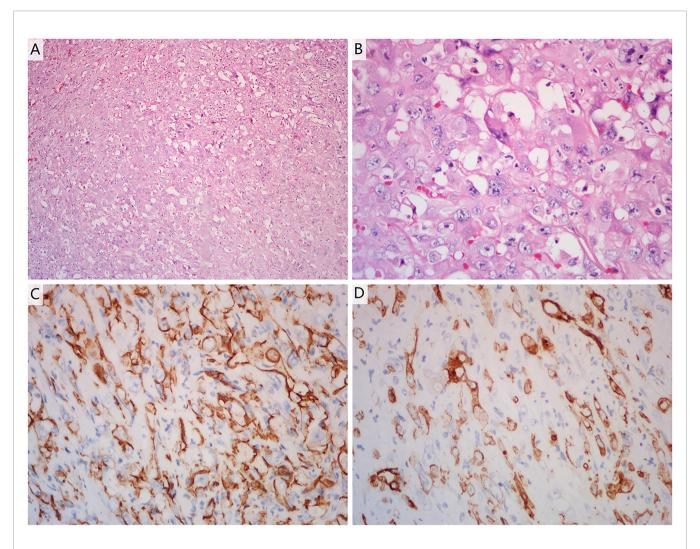

FIGURE 1 | (A, B) Haematoxylin and eosin staining of a tumour section (A: ×10 magnification; B: ×40 magnification). The pathological diagnosis was adrenal angiogenic malignant tumour with massive necrosis. (C, D) Immunohistochemistry showed positive reactivity for CD31 (C) and CD34 (D) in the tumour cells, indicating that they were of endothelial origin (×40 magnification).

According to previous reports, primary adrenal epithelioid angiosarcomas, presenting as non-functional masses (1), are associated with a male predilection and an age range of 60-70 years. Symptoms are non-specific, and the most common clinical feature is abdominal pain. In some cases there are no symptoms, in others, symptoms may range from significant weight loss, abdominal mass, episodic fevers, anorexia, and weakness (2). The patient presented with abdominal and back pain, which relieved after operation and after the tumour shrunk. Adrenal epithelioid angiosarcoma is a highly aggressive malignant tumour, in which the prognosis is generally poor, with a 5-year survival rate of approximately 20% (1, 2, 8). Advanced age, increased tumour size, high-grade, and a proliferative index >10% are considered adverse prognostic factors (1, 9). Because of its rarity, the treatment of this tumour has no uniform standard.

We searched databases (PubMed, Cochrane Library electronic databases, Google Scholar) for primary adrenal

epithelioid angiosarcoma cases reported in the English literature over the past decade, and about 40 articles were found. However, when we carefully reviewed the information associated with these cases, only half of the reports covered the treatment of the disease. If the lesion was resectable, radical excision appeared to be justified (2, 10). Furthermore, doxorubicin-based chemotherapeutic regimens and adjuvant radiation therapy potentially resulted in a decreased risk of recurrence for localised resectable disease (2, 11). There were few reports on treatment for recurrent or advanced adrenal epithelioid angiosarcomas. Palliative therapy with cytoxan, doxorubicin, methotrexate, and vincristine were used, but the effect was unsatisfactory (12). A summary of previously reported cases which involved the treatment of recurrent or advanced adrenal epithelioid angiosarcoma are listed in **Table 1**.

The efficacy of liposomal doxorubicin in sarcomas was also generally limited, but it was considered to be an option for

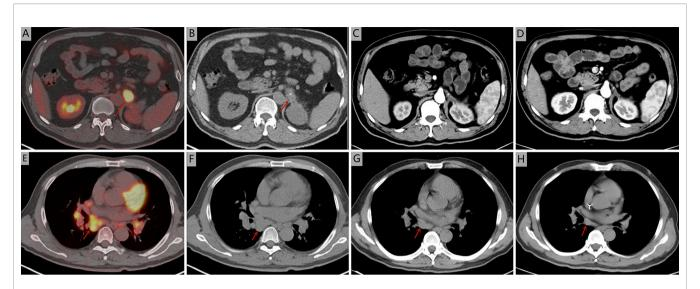

FIGURE 2 | Seven months after operation, positron emission tomography/computed tomography was performed. (A, B) The soft tissue mass in the operative area was accompanied by an abnormal increase of fluorodeoxyglucose metabolism (maximum standardized uptake value, 21.0). (E, F) The larger lymph nodes were located in the 8R area (4.2× 1.9 cm, maximum standardized uptake value, 7.9). Computed tomography during treatment showed that the tumour lesions disappeared in the arterial phase and the mediastinal and mediastinal-hilar lymph nodes were significantly reduced or had disappeared. (C, G) after two cycles of chemotherapy. (D, H) after six cycles of chemotherapy.

patients who could not tolerate more intensive chemotherapy (2). According to the guidelines for angiosarcoma, paclitaxelbased chemotherapy could be effective and was often used in a first- or second-line setting, but a study of 30 patients with angiosarcoma who received paclitaxel showed a response rate of 19% (2). We, therefore, questioned whether combination chemotherapy with liposomal doxorubicin and paclitaxel would be a more effective treatment. Several studies had shown that combination chemotherapy with doxorubicin and paclitaxel had a synergistic antitumour effect on patients with advanced solid tumours, such as breast cancer, ovarian cancer, and head and neck cancer (18, 19). Moreover, compared with doxorubicin, liposomal doxorubicin is not rapidly absorbed by the liver, circulates for prolonged periods in the bloodstream, accumulates in tissues with increased vascular permeability, such as tumour tissues, and has low cardiac toxicity (18, 20). A phase II study showed that the combination of liposomal

doxorubicin and paclitaxel is a safe and modestly efficient first-line treatment in patients with advanced soft tissue sarcoma, with an overall response rate of 16% (21). We, therefore, used combination chemotherapy with liposomal doxorubicin and paclitaxel for this patient, with a successful result.

This study has certain limitations in that it remains unclear whether combination chemotherapy with liposomal doxorubicin and paclitaxel is suitable for all patients with adrenal epithelioid angiosarcomas, including angiosarcomas of other viscera. The accumulation of more cases will further reveal the effect of combination chemotherapy on this disease.

# CONCLUSION

In summary, we have presented a case of a 51-year-old male with a postoperative recurrence of adrenal epithelioid angiosarcoma. He

TABLE 1 | Summary of previously reported cases which involved the treatment of recurrent or advanced adrenal epithelioid angiosarcoma.

Reference	Sex	Age	Surgery	Adjuvant therapy	Recurrence time	Treatment of recurrence	Curative effect	Overall survival
Sarah Imran et al. (13)	F	38	None	None	None	PTX	NA	NA
Takizawa et al. (14)	М	66	Resection	None	3 months	PTX	Not controlled	died with another disease at 1.5 years
Kristine et al. (15)	F	53	Resection	None	NA	Chemotherapy+ Radiotherapy	Not controlled	died 3 months after metastasis
Grajales-Cruz et al. (16)	М	69	Resection	Al	1 year	Radiotherapy	Not controlled	died some weeks after recurrence
Sung et al. (17)	М	42	Resection	Radiotherapy	9 months	Resection	Not controlled	NA

NA, not available; M, male; F, female; AI, adriamycin/ifosfamide; PTX, paclitaxel.

underwent palliative chemotherapy combined with liposomal doxorubicin and paclitaxel. Fortunately, he obtained CR. This case report indicates that combination chemotherapy with liposomal doxorubicin and paclitaxel may be a preferred therapy for recurrent or advanced adrenal epithelioid angiosarcoma.

### DATA AVAILABILITY STATEMENT

The original contributions presented in the study are included in the article/supplementary material. Further inquiries can be directed to the corresponding author.

### **ETHICS STATEMENT**

This study was approved by the Zhejiang Cancer Hospital Medicine Ethics Committee. The patient provided their written

### REFERENCES

- Antonescu C. Malignant Vascular Tumors—An Update. Mod Pathol (2014) Suppl 1:S30–8. doi: 10.1038/modpathol
- Florou V, Wilky BA. Current Management of Angiosarcoma: Recent Advances and Lessons From the Past. Curr Treat Options Oncol (2021) 22 (7):61. doi: 10.1007/s11864-021-00858-9
- Schreiner AM, Hoda RS. Primary Adrenal Epithelioid Angiosarcoma Showing Rhabdoid Morphology on Air-Dried Smears. *Diagn Cytopathol* (2012) 40(Suppl 2):E162-4. doi: 10.1002/dc.21690
- Hayashi T, Gucer H, Mete O. A Mimic of Sarcomatoid Adrenal Cortical Carcinoma: Epithelioid Angiosarcoma Occurring in Adrenal Cortical Adenoma. Endocr Pathol (2014) 25(4):404–9. doi: 10.1007/s12022-014-9330-y
- Peng X, Duan Z, Yin H, Dai F, Liu H. Ovarian Epithelioid Angiosarcoma Complicating Pregnancy: A Case Report and Review of the Literature. J Int Med Res (2021) 49(5):1–8. doi: 10.1177/03000605211019641
- Komatsu Y, Miyamoto I, Ohashi Y, Katagiri K, Saito D, Obara M, et al. Primary Epithelioid Angiosarcoma Originating From the Mandibular Gingiva: A Case Report of an Extremely Rare Oral Lesion. World J Surg Oncol (2020) 18(1):260. doi: 10.1186/s12957-020-01999-1
- Hayashi T, Gucer H, Mete O. A Mimic of Sarcomatoid Adrenal Cortical Carcinoma: Epithelioid Angiosarcoma Occurring in Adrenal Cortical Adenoma. Endocr Pathol (2014) 25(4):404–9. doi: 10.1007/s12022-014-9330-y
- Grajales-Cruz A, Baco-Viera F, Rive-Mora E, Ramirez-Tanchez C, Tasso D, Arroyo-Portela N, et al. Primary Adrenal Angiosarcoma: A Rare and Potentially Misdiagnosed Tumor. *Cancer Control* (2017) 24(2):198–201. doi: 10.1177/107327481702
- Gusenbauer K, Ruzhynsky V, Kak I, Adili AF, Giedraitis K, Popovic S, et al. Angiosarcoma of the Adrenal Gland With Concurrent Contralateral Advanced Renal Cell Carcinoma: A Diagnostic and Management Dilemma. Can Urol Assoc J (2015) 9(5-6):E302–5. doi: 10.5489/cuaj.2322.400213
- Babinska A, Peksa R, Swiątkowska-Stodulska R, Sworczak K. The Collection of Five Interesting Cases of Adrenal Tumors From One Medical Center. World J Surg Oncol (2014) 12:377. doi: 10.1186/1477-7819-12-377
- Antao N, Ogawa M, Ahmed Z, Piao J, Poddar N. Adrenal Angiosarcoma: A Diagnostic Dilemma. Cureus (2019) 11(8):e5370. doi: 10.7759/cureus.5370
- Fuletra JG, Ristau BT, Milestone B, Cooper HS, Browne A, Movva S. Angiosarcoma of the Adrenal Gland Treated Using a Multimodal Approach. *Urol Case Rep* (2016) 10:38–41. doi: 10.1016/j.eucr
- Imran S, Allen A, Saeed DM, Garzon S, Xie K. Adrenal Angiosarcoma With Metastasis: Imaging and Histopathology of a Rare Adrenal Cancer. *Radiol Case Rep* (2020) 15(5):460–6. doi: 10.1016/j.radcr.2020.01.016

informed consent to participate in this study. Written informed consent was obtained from the individual for the publication of any potentially identifiable images or data included in this article.

### **AUTHOR CONTRIBUTIONS**

HW and QZ acquired the data. JM analysed the radiological images. YW analysed the histological images. HW, JM, YW, and QZ prepared the manuscript. All authors contributed to the article and approved the submitted version.

### **ACKNOWLEDGMENTS**

The authors thank the patient who kindly agreed to provide them with the data used in this case.

- Takizawa K, Kohashi K, Negishi T, Taguchi K, Yamada Y, Nakamura M, et al. A Exceptional Collision Tumor of Primary Adrenal Angiosarcoma and Non-Functioning Adrenocortical Adenoma. *Pathol Res Pract* (2017) 213(6):702–5. doi: 10.1016/j.prp.2017.04.017
- Cornejo KM, Hutchinson L, St Cyr M, Nose V, McLaughlin PJ, Iafrate AJ, et al. MYC Analysis by Fluorescent In Situ Hybridization and Immunohistochemistry in Primary Adrenal Angiosarcoma (PAA): A Series of Four Cases. Endocr Pathol (2015) 26(4):334–41. doi: 10.1007/s12022-015-9385-4
- Grajales-Cruz A, Baco-Viera F, Rive-Mora E, Ramirez-Tanchez C, Tasso D, Arroyo-Portela N, et al. Primary Adrenal Angiosarcoma: A Rare and Potentially Misdiagnosed Tumor. Cancer Control (2017) 24(2):198–201. doi: 10.1177/107327481702400213
- Sung J-Y, Ahn S, Kim SJ, Park YS, Choi Y-L. Angiosarcoma Arising Within a Long-Standing Cystic Lesion of the Adrenal Gland: A Case Report. J Clin Oncol (2013) 31(9):e132–6. doi: 10.1200/JCO.2012.44.0800
- Androulakis N, Kouroussis C, Mavroudis D, Kakolyris S, Souglakos J, Agelaki S, et al. Phase I Study of Weekly Paclitaxel and Liposomal Doxorubicin in Patients With Advanced Solid Tumours. Eur J Cancer (2002) 38(15):1992–7. doi: 10.1016/s0959-8049(02)00168-5
- Gavilá J, Oliveira M, Pascual T, Perez-Garcia J, Gonzàlez X, Canes J, et al. Safety, Activity, and Molecular Heterogeneity Following Neoadjuvant non-Pegylated Liposomal Doxorubicin, Paclitaxel, Trastuzumab, and Pertuzumab in HER2-Positive Breast Cancer (Opti-HER HEART): An Open-Label, Single-Group, Multicenter, Phase 2 Trial. BMC Med (2019) 17(1):8. doi: 10.1186/s12916-018-1233-1
- Liu Y, Fang J, Kim Y-J, Wong MK, Wang P. Codelivery of Doxorubicin and Paclitaxel by Cross-Linked Multilamellar Liposome Enables Synergistic Antitumor Activity. *Mol Pharm* (2014) 11(5):1651–61. doi: 10.1021/ mp5000373
- Bafaloukos D, Papadimitriou C, Linardou H, Aravantinos G, Papakostas P, Skarlos D, et al. Combination of Pegylated Liposomal Doxorubicin (PLD) and Paclitaxel in Patients With Advanced Soft Tissue Sarcoma: A Phase II Study of the Hellenic Cooperative Oncology Group. Br J Cancer (2004) 91(9):1639–44. doi: 10.1038/sj.bjc.6602148

**Conflict of Interest:** The authors declare that the research was conducted in the absence of any commercial or financial relationships that could be construed as a potential conflict of interest.

**Publisher's Note:** All claims expressed in this article are solely those of the authors and do not necessarily represent those of their affiliated organizations, or those of the publisher, the editors and the reviewers. Any product that may be evaluated in

this article, or claim that may be made by its manufacturer, is not guaranteed or endorsed by the publisher.

Copyright © 2021 Wei, Mao, Wu and Zhou. This is an open-access article distributed under the terms of the Creative Commons Attribution License

(CC BY). The use, distribution or reproduction in other forums is permitted, provided the original author(s) and the copyright owner(s) are credited and that the original publication in this journal is cited, in accordance with accepted academic practice. No use, distribution or reproduction is permitted which does not comply with these terms.