

International Journal of Medical Sciences

2020; 17(13): 2024-2030. doi: 10.7150/ijms.46729

**Research Paper** 

# Two-year outcome of Trabeculo-Canalectomy for Chinese Glaucoma Patients

Zhan Xie<sup>1\*</sup>, Zhao-Xia Mu<sup>1\*</sup>, Mu-Long Du<sup>2</sup>, Ying-Ting Zhu<sup>3</sup> and Hong Sun<sup>1<sup>M</sup></sup>

1. Department of Ophthalmology, the First Affiliated Hospital of Nanjing Medical University, Nanjing, Jiangsu Province 210029, China.

2. Department of Biostatistics, School of Public Health, Nanjing Medical University, Nanjing, Jiangsu Province 210029, China.

3. Tissue Tech, Inc., Miami, FL, 33126, USA.

\*These authors contributed equally to this manuscript.

Corresponding author: Hong Sun, Department of Ophthalmology, the First Affiliated Hospital of Nanjing Medical University, 300 Guangzhou Road, Nanjing, 210029, P.R. China; Telephone: +8613390766677; Fax: +86 (025) 68303160; E-mail: sunhong@njmu.edu.cn.

© The author(s). This is an open access article distributed under the terms of the Creative Commons Attribution License (https://creativecommons.org/licenses/by/4.0/). See http://ivyspring.com/terms for full terms and conditions.

Received: 2020.04.06; Accepted: 2020.07.10; Published: 2020.07.25

#### Abstract

To evaluate the efficacy of trabeculo-canalectomy in treating glaucoma patients, a retrospective investigation of 53 glaucoma patients (53 eyes) who underwent trabeculo-canalectomy was conducted at the First Affiliated Hospital of Nanjing Medical University, China, from April 2017 to January 2019. Intraocular pressure (IOP), visual acuity, surgical success rates, medications, and complications were monitored at post-operative 1 day, 1 week, 1, 3, 6, 12 and 24 months. Surgical success criteria were defined as 6 mm Hg≤IOP≤21 mmHg with or without additional medications. Our results showed that average IOP was statistically significant between pre-operative visit and each follow-up visit (all P < 0.05). The total success rate of trabeculo-canalectomy at 1, 3, 6, 12 and 24 months was 92.5%, 86.8%, 94.3%, 92.5% and 90.6% respectively. After 3 months post-operatively, all patients had no obvious filtering blebs. The main early complications included postoperative hyphema (7.5%), elevated IOP (5.7%) and anterior chamber exudation (3.8%), which were all cured after conservative treatment. No blebitis, shallow anterior chamber, choroidal detachment and endophthalmitis were observed. Logistic regression analysis showed that patients with secondary glaucoma were more likely to undergo surgical failure 24 months post-operatively (P= 0.008). Thus, we conclude that trabeculo-canalectomy is effective and safe for the treatment of glaucoma.

Key words: trabeculo-canalectomy; glaucoma; IOP

### Introduction

Glaucoma is a multifactorial optic neuropathy, which causes progressive optic nerve damage and irreversible visual loss. Intraocular pressure (IOP) is considered the only modifiable risk factor in glaucoma patients. Even though a neuroprotective strategy has been developed [1, 2], lowering IOP is currently the most effective way to prevent progression of glaucomatous optic neuropathy. Surgical treatment is adopted in cases of failed medical treatment.

It was in 1968 that Cairns [3] first modified fullthickness sclerectomy into trabeculectomy. During the surgical procedure, part of the trabecular meshwork (TM) was removed, then the scleral flap tightly sutured. Consequently, the aqueous humor could drain directly into the Schlemm's canal, increasing the outflow of aqueous humor through its normal pathway. Even today, trabeculectomy remains the golden standard filtration procedure, which is applicable to almost all types of glaucoma. However, trabeculectomy is now generally regarded as an external filtration surgery depending on a functional filtration bleb, in which a small strip of corneal tissue on the limbus is removed, instead of the actual trabecular tissue. A combination of trabeculectomy and the use of anti-fibroblastic agents, laser suture lysis or releasable suture technique, offers improved efficacy for the treatment of glaucoma [3, 4]. Despite continuous improvements in surgical techniques, a fraction of glaucoma patients still fail to achieve target IOP with additional topical medication and even experience trabeculectomy failure [5]. Scarring of the conjunctiva and sclera is the most important factor, as the resulting fibrosis ultimately impairs the function of the filtering bleb. The study of Gedde et al. [6] showed only a 50% success rate five years after trabeculectomy over time.

With the development of modern microsurgical technology, doctors have been able to accurately position the Schlemn's canal. By removing its outer wall and the juxtacanalicular meshwork, it is possible to go back to Cairns' original idea that aqueous humor enters through the cut end of the Schlemms' canal in order to restore the natural outflow pathway of the eyeball. The growing interest in blebless surgery has led to the emergence of innovative surgical methods restoring physiological drainage [7]. Our study was designed to evaluate the efficacy and safety of trabeculo-canalectomy, to build internal drainage with non-filtration blebs dependence, thus avoiding management of filtering blebs and scarring post-operatively.

# **Subjects and Methods**

## **Ethical approval**

This was a retrospective study approved by the Medical Ethics Committee of the First Affiliated Hospital of Nanjing Medical University in compliance with the *Declaration of Helsinki*. All participants were informed of the whole surgical procedures and signed informed consent.

### **Patient Selection**

The data of patients who underwent trabeculocanalectomy from April 2017 to January 2019 at the First Affiliated Hospital of Nanjing Medical University were obtained from medical records. Patient characteristics are presented in **Table 1**.

### **Inclusion Criteria**

- Patients who failed to achieve the target intraocular pressure when given maximal IOP lowering medication or laser treatment;
- Positive diagnosis of primary open-angle glaucoma, primary angle closure glaucoma and secondary glaucoma such as traumatic and uveitic glaucoma;
- Patients failed in the routine anti-glaucoma surgery;
- Completed at least 24 months of follow-up duration postoperatively.

#### Table 1. The basic data for patient enrollments

Demographics	Values		
Gender			
Male, n (%)	24 (45.3%)		
Female, n (%)	29 (54.7%)		
Age (Year)	55.53±11.54		
Glaucoma Classification			
Primary Glaucoma			
POAG, n (%)	7 (13.2%)		
PACG, n (%)	39 (73.6%)		
Secondary Glaucoma			
Uveitic Glaucoma, n (%)	6 (11.3%)		
Traumatic Glaucoma, n (%)	1 (1.9%)		
Ocular Characteristics			
Left Sided, n (%)	20 (37.7%)		
Right sided, n (%)	33 (62.3%)		
C/D Ratio	0.72±0.19		
Mean Preoperative IOP-Lowing Medications, n (%)	3 (1~4)		
Mean BCVA (Logmar), n (%)	0.2 (0~3)		
IOP (mmHg)	28.23±11.05		
Previous History			
Trabeculectomy, n (%)	5 (9.4%)		
Cataract Surgery, n (%)	1 (1.9%)		
Combined phaco-trabeculectomy, n (%)	3 (5.7%)		
Non-penetrating trabeculectomy, n (%)	3 (5.7%)		

N, number; POAG, primary open-angle glaucoma; PACG, primary angle-closure glaucoma; C/D, Cup/Disc; IOP, Intraocular pressure; BCVA, Best-corrected visual acurity.

# **Exclusion criteria**

Patients with any other ocular or systemic diseases affecting vision or IOP.

# **Surgical Method**

All the surgeries were performed by the same surgeon. 2.5 ml of 2% lidocaine + 0.75% bupivacaine (mixed at a ratio of 1:1) was applied for peribulbar anesthesia. A suspension wire was made in the corneal limbus. A fornix-based incision through the conjunctiva and Tenon's capsule was taken, dissected through Tenon's and the episclera to bare the sclera superiorly. Gentle cautery was applied at the surgical site. A rectangular superficial scleral flap of  $4 \times 4$  mm at the superior limbus was dissected at approximately one-half scleral thickness into the transparent cornea. Locate schlemm's canal (SC) (Figure 1A), open its outer wall (Figure 1B,C) and then remove the outer wall of SC as well as trabecular meshwork measuring  $1 \times 2$  mm excluded inner wall of SC (Figure 1D), followed by iridectomy with Wecker scissors. The scleral flap was closed tightly with 2 sutures of 10-0 nylon (Figure 1E). In addition to the fixed sutures, 2 releasable sutures were placed at 2 sides of the flap (**Figure 1F**). The conjunctiva-Tenon's layer was sutured with 10-0 nylon at the ends of the incision. The corneal side port incisions were hydrated and made watertight.

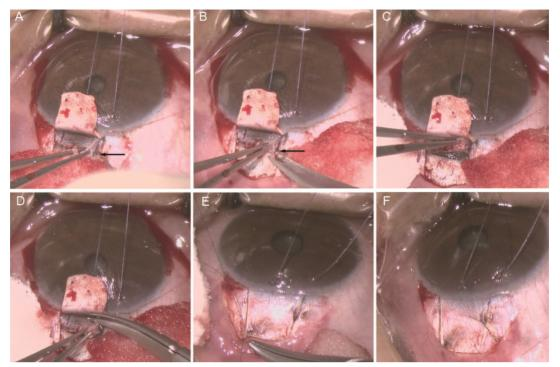

Figure 1. Trabeculo-canalectomy surgical technique. A Locating Schlemn's canal (SC); B Inserting the microscissor into the broken end of SC; C Opening the outer wall of SC; D Removal of the outer wall of SC and the juxtacanalicular trabecular meshwork; E Closing the scleral flap tightly with two sutures; F Closing the scleral flap with two releasable sutures. Black arrow: Schlemn's canal (SC).

### **Observational Indexes**

Regular follows-ups were conducted 1 day, 1 week, 1, 3, 6, 12 and 24 months after surgery, with additional visits whenever necessary, for documentation of IOP, number of intraocular pressure-lowering drugs, best corrected visual acuity (BCVA), results of anterior and posterior segment examination, frequency of complications and postsurgical interventions and filtering bleb changes.

### **Evaluation of Surgical Success or Failure**

- Complete success: IOP was 6 to 21 mmHg without anti- glaucoma medications postoperatively;
- Conditional success: IOP was 6 to 21 mm Hg with local application of anti-glaucoma medications post-operatively;
- Failure: IOP was lower than 6 mmHg or higher than 21 mmHg after applying anti-glaucoma medications post-operatively. In such cases, severe eye complications were observed, for example, retinal detachment and endophthalmitis.

The height and extent of blebs are graded by Indiana Bleb Appearance Grading Scale (IBAGS) [8]. Bleb height assesses the vertical dimension of the filtering bleb representing elevation of the conjunctival flap above the scleral surface and is divided into 4 scaling intervals serving as boundaries for classification: H0, flat bleb without visible elevation; H1, low bleb elevation; H2, moderate bleb elevation; and H3, high bleb as compared with the standard images. Bleb extent represents the horizontal dimension of the filtering bleb, or bleb area, and is also divided into 4 scaling intervals based on clock hours serving as boundaries for classification: E0, no visible bleb extent to less than 1 clock hour; E1, extent equal to or greater than 1 clock hour but less than 2 clock hours; E2, extent equal to or greater than 2 clock hours but less than 4 clock hours; and E3, extent equal to or greater than 4 clock hours.

### **S**tatistics

All statistical analyses were conducted using the SPSS 21.0. Continuous variables were summarized using means, standard deviations, medians, and ranges. Categorical variables were summarized using frequencies and percentages. For continuous variables, t-test was performed for normal-distributed samples, while a corresponding non-parametric test was used for non-normally distributed samples. Repeated-measures analysis of variance (ANOVA) was used to analyze the IOP changes of patients before and after surgery. Friedman test was used to analyze the drug use changes before and after surgery. Logistic regression analysis was used for the effect evaluation of the candidate risk factors. A p-value of less than 0.05 was considered statistically significant.

OP(mmHg

50

40

30

20

10

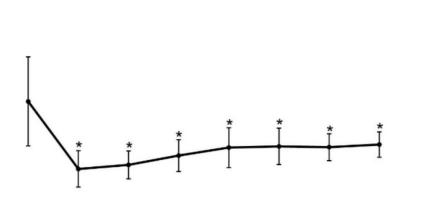

0\_] Baseline 1<sup>d</sup> 1<sup>wh</sup> 1<sup>m0</sup> 3<sup>m0</sup> 6<sup>m0</sup> 12<sup>m0</sup> 2<sup>4</sup>m<sup>0</sup>

#### Follow-up time(month)

Figure 2. Intraocular pressure at baseline and follow-up time. The number of anti-glaucoma drugs before surgery was 3 (1~4). The number of anti-glaucoma drugs at 1 day, 1 week, 1, 3, 6, 12 and 24 months were 0 (0~0), 0 (0~1), 0 (0~1), 0 (0~2), 0 (0~2), 0 (0~4) and 0 (0~4), respectively. The difference between the baseline and the number of anti-glaucoma drugs at each follow-up point was statistically significant ( $\chi^2$ =223.191, P<0.001). \*P<0.05 vs baseline. IOP, intraocular pressure.

	Ν	Follow-up Time (Months)	Total Success, n (%)	Complete Success, n (%)	Conditional Success, n (%)	Failure, n (%)
SUM	53	1	49 (92.5%)	49 (92.5%)	0	4 (7.5%)
	53	3	46 (86.8%)	43 (81.1%)	3 (5.7%)	7 (13.2%)
	53	6	50 (94.3%)	43 (81.1%)	7 (13.2%)	3 (5.7%)
	53	12	49 (92.5%)	40 (75.5%)	9 (17.0%)	4 (7.5%)
	53	24	48 (90.6%)	40 (75.1%)	8 (15.1%)	5 (9.4%)
Primary Glaucoma						
	46	1	43 (93.5%)	43 (93.5%)	0	3 (6.5%)
	46	3	40 (87%)	38 (82.6%)	2 (4.3%)	6 (13%)
	46	6	43 (93.5%)	36 (78.3%)	7 (15.2%)	3 (6.5%)
	46	12	44 (95.7%)	36 (78.3%)	8 (17.4%)	2 (4.3%)
	46	24	44 (95.7%)	35 (76.1%)	9 (19.6%)	2 (4.3%)
Secondary Glaucoma						
	7	1	6 (85.7%)	6 (85.7%)	0	1 (14.3%)
	7	3	6 (85.7%)	6 (85.7%)	0	1 (14.3%)
	7	6	6 (85.7%)	6 (85.7%)	0	1 (14.3%)
	7	12	5 (71.4%)	4 (57.1%)	1 (14.3%)	2 (28.6%)
	7	24	4 (57.1%)	4 (57.1%)	0	3 (42.9%)

Table 2. Post-operative results

SUM, summary; N, number.

#### Results

A total of 53 eyes (of 53 patients) were recruited in this study. The mean age was  $55.53\pm11.54$  years (range, 20-78) and 24 of them were men. The mean pre-operative IOP was  $28.23\pm11.05$  mmHg, at 1, 7 days, 1, 3, 6, 12 and 24 months after trabeculocanalectomy, and the mean IOP was  $11.46\pm4.51$ ,  $12.48\pm3.48$ ,  $14.77\pm3.98$ ,  $16.77\pm4.92$ ,  $17.08\pm4.50$ ,  $16.86\pm3.34$ , and  $17.52\pm3.14$  mmHg, respectively. The difference between the mean baseline IOP and IOP at each follow-up point was statistically significant (*F*=46.871, *P*<0.001, **Figure 2**).

The total success rate in the entire study population was 90.6% at 2 years after surgery,

including the complete success rate 75.1% and the conditional success rate 15.1% (**Table 2**).

BCVA at 2 year post-operatively was 0.2 (0~3), which showed no significant difference compared with baseline (Z=-1.223, P=0.221). According to IBAGS, 10 (18.9%) eyes' blebs were graded as E1H1 1 week postoperatively. One month after the operation, 2 (3.8%) eyes' blebs were graded as E0H1. At 3 months post-operatively, all patients had no obvious blebs (E0H0) (**Figure 3**). Intraoperative complications included hyphema in 15 eyes (28.3%), which was controlled by oppression hemostasis with a viscoelastic agent. Four eyes (7.5%) had postoperative hyphema and 2 eyes (3.8%) had anterior chamber exudation, which was absorbed within 7 days after

conservative treatment. Three eyes (5.7%) had transiently elevated IOP in post-operative 1 month, which was controlled after topical use of glaucoma medications and acupuncture separation. No blebitis, shallow anterior chamber, choroidal detachment and endophthalmitis were observed.

Single factor analysis was conducted for failure 2 years post-operatively. Factors such as age, gender, glaucoma classification, pre-operative IOP, pre-operative BCVA, pre-medications number, previous operation history, were studied. All variables that were statistically significant at p<0.05 in single factor analysis were included in Logistic regression model. Logistic regression analysis ascertained that glaucoma classification was the significant impact factor (**Table 3**, p=0.008). In consideration of model robustness, gender, age and glaucoma classification were included in the model. The results suggested that patients with secondary glaucoma were more likely to undergo surgical failure after trabeculo-canalectomy.

**Table 3.** Logistic Regression Analysis of Factors influencingSurgical Success Rate at post-operative 2 Year

Factor	В	S.E.	Wald	DOF	Р	Exp (B)			
Glaucoma Classification	2.803	1.052	7.105	1	0.008	16.500			
Constant	-5.894	1.635	12.992	1	0.000	0.003			

B, the slope of the line; S.E, standard error; Wald, Wald test; DOF, degree of freedom; *P*, *p*-value; Exp (B), odds ratio.

### Discussion

Trabeculectomy is generally considered as the gold-standard surgical procedure for glaucoma patients with medically uncontrollable IOP. However, it is plagued by a major rate of intra- and postoperative complications, such as hypotony, bleb leakage and cataract development [9]. Previous studies have shown that scarring significantly affects the long-term success rate of trabeculectomy, which is the major cause of postoperative bleb failure. As a result, developing more efficient anti-scarring and 2028

non-bleb dependent surgical procedures has always been the focus to ophthalmologists. In this study, we conducted an analysis of the efficacy and safety of trabeculo-canalectomy which aims to improve aqueous outflow through conventional pathways and not to result in bleb formation.

We observed a significant reduction in IOP at 7 postoperative time points (Figure 2). The complete success rate of trabeculo-canalectomy at 1, 3, 6, 12 and 24 months was 92.5%, 86.8%, 94.3%, 92.5% and 90.6% respectively (Table 2), which showed good therapeutic effects compared with previous literature [10-12]. International and domestic studies reported that IOP drop rate of trabeculectomy combined with anti-metabolizing drugs or releasable sutures in PACG patients was 44-70% [13]. The success rate of trabeculectomy at 6 months postoperatively was 72%-91% [14] and 54-65% at 3 years postoperatively [15-17], which depends on follow-up time and the criteria used to define the successful outcome. In our study, no visible filtering blebs were observed in all eves 3 months post-operatively (Figure 3), which fully demonstrated the efficacy of internal Schlemm's canal drainage. Since trabeculo-canalectomy is non-bleb dependent, the success rate may not be affected by external wound healing, despite the long-term outcomes need more cases and further observation.

In previous literatures, a high incidence of postoperative complications was often reported, including but not limited to shallow anterior chamber, macular edema induced by low IOP, choroidal effusion, thin-walled bleb, and endophthalmitis caused by bleb leakage [17-21]. As is shown in our shallow anterior chamber, choroidal study, detachment or endophthalmitis were not observed, and there were 11 eyes (20.8%) with post-operative complications, such as hyphema, transiently elevated IOP. Overall, our surgical procedure reduced the incidence of postoperative complications, especially shallow anterior chamber. Additionally, no visible

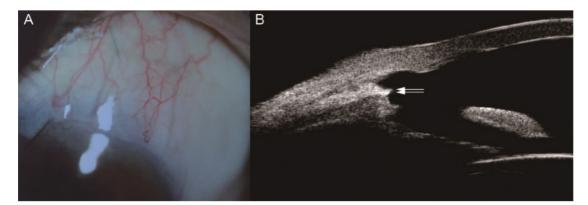

Figure 3. The Filtration Bleb of One PACG Patient 3 Months after Trabeculo-Canalectomy. A Anterior segment photograph of the filtration bleb; B Ultrasound biomicroscopy of the filtration bleb; PACG, Primary angle-closure glaucoma; White arrow, the inner wall of Schelemn's canal.

filtering blebs can avoid complications and discomfort associated with the filtering blebs. Fewer complications demonstrated the safety of our surgery.

Currently, the most common surgical techniques for glaucoma are filtering surgery and outflow channel surgery which focused on Schlemm's canal. A recent technique named canaloplasty, aimed at a circumferential catheterization with suture tensioning of Schlemm's canal, has also emerged as a safe and effective way to surgically treat POAG [22]. Liang et al [23] reported that the preliminary efficacy and safety of penetrating canaloplasty in PACG patients, that the quantified success rate was 95% (19/20), and the complete success rate was 90% (18/20) at 6 months. This modified canaloplasty was performed by making a window at the corneal-scleral bed. Aqueous was redirected to the opening of Schlemm's canal after the canaloplasty with intension sutures.

Though 360-degree catheterization of the Schlemm's canal was omitted in our study, our method also achieved satisfactory results with easier operative procedures. The most critical part of our procedure was accurately positioning Schlemn's canal. In the corneal grey-white border, the surgeon should first locate Schlemn's canal (**Figure 1A**), then deroofed its outer wall, along with adjacent trabecular meshwork (**Figure 1B-D**). After iridectomy, the scleral flap was tightly sutured with 10-0 nylon (**Figure 1E,F**), which aimed to avoid formation of external filtering blebs and restore the physiological outflow pathways of aqueous humor.

In addition, logistic regression analysis ascertained that patients with secondary glaucoma were more likely to undergo surgical failure (Table 3). In our study, uveitic glaucoma patients accounted for 6/7 of cases with secondary glaucoma (**Table 1**). The surgical interventions of glaucoma in uveitis have been reported challenging [24, 25] in some previous literatures, which may be due to that patients are often young, on complex medication, with intraocular scarring [26-29] and some develop superimposed steroid-induced glaucoma. Furthermore, the cutting ends of Schlemm's canal may be more prone to the occurrence of adhesion and closure. Therefore, adequate anti-inflammatory therapy combined with the application of antimetabolic drugs was often needed.

There are several limitations to this research. Firstly, the subjects included in this study were only Chinese, thus limiting the conclusions applicable to other ethnic groups. In addition, a few patients with bilateral PACG were included in this research, which might lead to statistical bias. Further randomized controlled trials are needed to compare the efficacy and safety of our new method with traditional trabeculectomy.

#### Conclusions

A target IOP around 21 mmHg is easily achievable with this procedure, with or without the use of topical medications. Trabeculo-canalectomy is an effective and safe procedure to lower IOP in patients affected by Glaucoma. Its advantages include better success rate, no bleb formation, easier follow-up and better safety profile compared with trabeculectomy mentioned in the literature, which currently is the gold standard in glaucoma surgery.

## **Competing Interests**

The authors have declared that no competing interest exists.

#### References

- Dang Y, Mu Y, Wang K, Xu K, Zhu Y, Luo B, et al. Papaverine inhibits lipopolysaccharide-induced microglial activation by suppressing NF-κB signaling pathway. Drug Design, Development and Therapy. 2016.
- Levin LA, Crowe ME, Quigley HA, Lasker IIoA, Glaucomatous Neurodegeneration P. Neuroprotection for glaucoma: Requirements for clinical translation. Exp Eye Res. 2017; 157: 34-7.
- Cairns JE. Trabeculectomy. Preliminary report of a new method. 1968; 66: 673-9.
- Singab AAS, Mohammed OA, Saleem MIH, Abozaid MA. A Comparative Study: The Use of Collagen Implant versus Mitomycin-C in Combined Trabeculotomy and Trabeculectomy for Treatment of Primary Congenital Glaucoma. J Ophthalmol. 2017; 2017: 9241459.
- Landers J, Martin K, Sarkies N, Bourne R, Watson P. A twenty-year follow-up study of trabeculectomy: risk factors and outcomes. Ophthalmology. 2012; 119: 694-702.
- Gedde SJ, Schiffman JC, Feuer WJ, Herndon LW, Brandt JD, Budenz DL, et al. Treatment outcomes in the Tube Versus Trabeculectomy (TVT) study after five years of follow-up. Am J Ophthalmol. 2012; 153: 789-803 e2.
- Harvey BJ, Khaimi MA. A review of canaloplasty. Saudi J Ophthalmol. 2011; 25: 329-36.
- Cantor LB, Mantravadi A, WuDunn D, Swamynathan K, Cortes A. Morphologic classification of filtering blebs after glaucoma filtration surgery: the Indiana Bleb Appearance Grading Scale. J Glaucoma. 2003; 12: 266-71.
- Patel HY, Danesh-Meyer HV. Incidence and management of cataract after glaucoma surgery. Curr Opin Ophthalmol. 24: 15-20.
- Okeke CO, Miller-Ellis E, Rojas M, Trabectome Study G. Trabectome success factors. Medicine (Baltimore). 2017; 96: e7061.
- Loewen RT, Roy P, Parikh HA, Dang Y, Schuman JS, Loewen NA. Impact of a Glaucoma Severity Index on Results of Trabectome Surgery: Larger Pressure Reduction in More Severe Glaucoma. PLoS One. 2016; 11: e0151926.
- 12. Yildirim Y, Kar T, Duzgun E, Sagdic SK, Ayata A, Unal MH. Evaluation of the long-term results of trabectome surgery. Int Ophthalmol. 2016; 36: 719-26.
- Tham CCY, Kwong YYY, Baig N, Leung DYL, Li FCH, Lam DSC. Phacoemulsification versus Trabeculectomy in Medically Uncontrolled Chronic Angle-Closure Glaucoma without Cataract. Ophthalmology. 120: 62-7.
- Song BJ, Ramanathan M, Morales E, Law SK, Caprioli J. Trabeculectomy and Combined Phacoemulsification-Trabeculectomy: Outcomes and Risk Factors for Failure in Primary Angle Closure Glaucoma. Journal of Glaucoma. 2016; 25: 1.
- Tsai HY, Liu CJ, Cheng C-Y. Combined trabeculectomy and cataract extraction versus trabeculectomy alone in primary angle-closure glaucoma. Br J Ophthalmol. 93: 943-8.
- 16. Lindemann F, Plange N, Kuerten D, Schimitzek H, Koutsonas A. Three-Year Follow-Up of Trabeculectomy with 5-Fluorouracil. Ophthalmic Research.
- Panarelli JF, Banitt MR, Gedde SJ, Shi W, Feuer WJ. A Retrospective Comparison of Primary Baerveldt Implantation versus Trabeculectomy with Mitomycin C. Ophthalmology. 2015; 123: 789.
- Thederan L, Grehn F, Klink T. [Comparison of canaloplasty with trabeculectomy]. 2014; 231: 256-61.
- Garris WJ, Le C, Zurakowski D, Ayyala RS. Comparison of surgical outcomes between canaloplasty and trabeculectomy with mitomycin C at 2-year follow-up: A longitudinal cohort study. 2018; 66: 66-70.
- Maheshwari D, Kanduri S, Kadar MA, Ramakrishnan R, Pillai MR. Midterm outcome of mitomycin C augmented trabeculectomy in open angle glaucoma versus angle closure glaucoma. Indian J Ophthalmol. 2019; 67: 1080-4.

- Tan Y-L, Tsou P-F, Tan GS, Perera SA, Ho C-L, Wong TT, et al. Postoperative complications after glaucoma surgery for primary angle-closure glaucoma vs primary open-angle glaucoma. Arch Ophthalmol. 2011; 129: 987-92.
- Kodomskoi L, Kotliar K, Schröder AC, Weiss M, Hille K. Suture-Probe Canaloplasty as an Alternative to Canaloplasty Using the iTrack Microcatheter. Journal of Glaucoma. 2019.
- Cheng HH, Hu C, Meng JY, Zhang SD, Lin SG, Bao JY, et al. Preliminary efficacy of penetrating canaloplasty in primary angle-closure glaucoma. Zhonghua Yan Ke Za Zhi. 2019; 55: 448-53.
- Chhabra R, Tan SZ, Au L, Spencer AF, Fenerty CH, Jones NP. Long-Term Outcomes and Complications of Baerveldt Glaucoma Drainage Implants in Adults with Glaucoma Secondary to Uveitis. Ocul Immunol Inflamm. 2019; 27: 1322-9.
- Tan SZ, Walkden A, Au L. One-year result of XEN45 implant for glaucoma: efficacy, safety, and postoperative management. Eye (Lond). 2018; 32: 324-32.
- Lewis RA. Ab interno approach to the subconjunctival space using a collagen glaucoma stent. J Cataract Refract Surg. 2014; 40: 1301-6.
- 27. Sng CCA, Barton K. Mechanism and management of angle closure in uveitis. Curr Opin Ophthalmol. 2015; 26: 121-7.
- Sng CCA, Ang M, Barton K. Uveitis and glaucoma: new insights in the pathogenesis and treatment. Prog Brain Res. 2015; 221: 243-69.
  Yeo TK, Ho SL, Lim WK, Teoh SC. Causes of visual loss associated with uveitis
- Yeo TK, Ho SL, Lim WK, Teoh SC. Causes of visual loss associated with uveitis in a singapore tertiary eye center. Ocul Immunol Inflamm. 2013; 21: 264-9.