

review

Target motion management in breast cancer radiation therapy

Elham Piruzan¹, Naser Vosoughi¹, Seied Rabi Mahdavi^{2,3}, Leila Khalafi^{2,3}, Hojjat Mahani⁴

¹ Department of Energy Engineering, Sharif University of Technology, Tehran, Iran

² Radiation Biology Research Center, Iran University of Medical Sciences, Tehran, Iran

³ Department of Medical Physics, Iran University of Medical Sciences, Tehran, Iran

⁴ Radiation Applications Research School, Nuclear Science and Technology Research Institute, Tehran, Iran

Radiol Oncol 2021; 55(4): 393-408.

Received 10 June 2021

Accepted 4 August 2021

Correspondence to: Hojjat Mahani, Ph.D., Radiation Applications Research School, Nuclear Science and Technology Research Institute, Tehran, Iran. E-mail: hmahani@aeoi.org.ir

Disclosure: No potential conflicts of interest were disclosed.

This is an open access article under the CC BY-NC-ND license (<http://creativecommons.org/licenses/by-nc-nd/4.0/>).

Background. Over the last two decades, breast cancer remains the main cause of cancer deaths in women. To treat this type of cancer, radiation therapy (RT) has proved to be efficient. RT for breast cancer is, however, challenged by intrafractional motion caused by respiration. The problem is more severe for the left-sided breast cancer due to the proximity to the heart as an organ-at-risk. While particle therapy results in superior dose characteristics than conventional RT, due to the physics of particle interactions in the body, particle therapy is more sensitive to target motion.

Conclusions. This review highlights current and emerging strategies for the management of intrafractional target motion in breast cancer treatment with an emphasis on particle therapy, as a modern RT technique. There are major challenges associated with transferring real-time motion monitoring technologies from photon to particles beams. Surface imaging would be the dominant imaging modality for real-time intrafractional motion monitoring for breast cancer. The magnetic resonance imaging (MRI) guidance and ultra high dose rate (FLASH)-RT seem to be state-of-the-art approaches to deal with 4D RT for breast cancer.

Key words: breast cancer; target motion; particle therapy; intrafractional movement

Introduction

Breast cancer is the second most common cancer worldwide.¹⁻⁴ Radiation therapy (RT) is proved to be efficient for breast cancer treatment.⁵⁻⁷ Breast cancer RT is mainly categorized into whole-breast irradiation (WBI) and partial-breast irradiation (PBI), each consisting of a variety of techniques.^{6,8} Although the principal goal of breast cancer RT is to damage tumor while sparing normal tissues, superior treatment outcome is hampered by some uncertainties such as organ motion. Target motion imposes a negative impact on breast cancer RT, particularly for the left-sided breast. Organ motion is generally categorized into three types: (1) pa-

tient motion, (2) interfractional motion occurring between the fractions, and (3) intrafractional motion referring to all involuntary movements during a treatment fraction. Examples of the latter include respiration cycle, heart beating, muscle relaxation/tension, bowel, and rectal/bladder filling. As the intrafractional motion follows approximately a systemic pattern in an intrafractional motion always increases the apparent size of the target resulting in a larger irradiated volume. It, in turn, increases secondary cancer risk, as well. Owing to the importance of breast cancer, several techniques are introduced to address the problem of respiratory-induced target movement.⁹ It should be also noted that for the right-sided breast cancer, the manage-

ment of target motion is not regular mainly due to the larger distance between the heart and the target compared to the left-sided cases. In contrast to lung RT, few studies are focusing on tumor motion management in breast RT. In addition, the literature about addressing breast tumor motion in particle therapy is also sparse. The problem is more challenging in particle therapy than conventional RT mainly due to stricter accuracy requirements and thus mandates special considerations.¹⁰ It should also be noted that this review covers only the external-beam RT techniques for breast cancer. To this end, this literature review aims at providing an overview of current intrafractional target motion management techniques for breast cancer irradiation, highlighting the gaps, and finally presenting future directions in the field of interest.

Literature search strategy

To conduct a comprehensive literature review, all English full-text records indexed in both Scopus and/or PubMed were searched and considered. The published year was limited between 1990 and 2021 to ensure the inclusion of all recent publications. The following keywords were used: “intrafraction”, “intra-fraction”, “intrafractional”, “intra-fractional”, “breast cancer”, “radiotherapy”, “radiation therapy”, “proton therapy”, “proton beam therapy”, “motion”, “particle therapy”, “and respiration”, “prone”, or “supine”. Four identification, screening, eligibility, and inclusion steps were then followed. The selection criteria were as follows: (1) monitoring intrafractional target motion in breast cancer treatment and (2) irradiating moving target in breast cancer treatment. However, some identified articles were excluded since they were either duplicated or irrelevant. Of them, 106 articles fulfilled the inclusion criteria. No specific additional filter was applied. Moreover, additional 45 original articles, reviews, and books were also considered as they were applicable to breast cancer and/or they provided general information on target motion monitoring and management techniques in RT.

The nature and extent of target motion in breast cancer

Breast subjects to intrafractional movement caused by both baseline shift and respiration and therefore breast cancer RT is always challenged by target mo-

tion.⁶ Usually, the amount of breast motion ranges from 1 mm to more than 20 mm displacement in some cases.^{6,11-15} Moreover, studies reported that this motion tends to be non-linear (*i.e.*, it peruses semi-circles rather than a straight line) for many tumors.¹⁶ Most of the tumors (~78%) in the breast move with less than 10 mm peak-to-peak displacement.¹⁶ Smith *et al.* showed the maximum range of intrafractional variation of central lung distance (CLD), as the best predictor of setup uncertainties, for any patient on the day, is 2.5 mm. Maximum changes of lung and heart area during treatment are 270 mm² and 360 mm², respectively.¹⁷ Saliou *et al.* showed that using CLD, mean setup errors are estimated to be 3.8 mm and 3.2 mm for systematic and random errors, respectively. In addition, the breast moves during respiration with a motion amount of 0.8-10 mm in the anterior-posterior (AP) direction.^{18,19} Latifi *et al.* reported the respiratory-induced fiducial motion, based on the mean change in the fiducial's center of mass, was 0.8 ± 0.6 mm with a range of 0-2.2 mm.²⁰ Qi *et al.* estimated that respiratory-induced heart displacement for the left-sided breast irradiation results in variations in dose delivered to the heart up to 39%.²¹ The discrepancy between the reported motion extents arises from several factors such as obesity, body mass index (BMI), the accuracy of the measurement technique, patient stress, the direction of the breast motion measurement, and patient age. It is shown that the target motion extent is more considerable in the AP direction compared to the right-left (RL) and craniocaudal (CC) directions.²²⁻²⁵

Motion monitoring techniques in breast cancer RT

Surface imaging

A promising solution for intrafractional motion monitoring in the chest wall irradiation and breast cancer RT is optical surface imaging.²⁶ Using three optical cameras and light projectors, the 3D map of a patient's topography is generated and allows visualization of the patient in any position or gantry angle (Figure 1).²⁷

Surface imaging provides mobile target monitoring in the case of breast irradiation. Surface imaging is characterized by easy utilization and high temporal frequency without further radiation dose to the patient.²⁶ It can be matched with a variety of RT techniques (for example, breath-hold and respiratory gating) to reduce setup uncertainties

during delivery, which can lead to a reduction in target margins and nearby sparing. Several studies have shown that surface guidance for intrafractional monitoring was mainly utilized for breast breath-hold RT.^{28,29} Additional benefits of surface imaging include (1) reducing interfractional setup error, (2) monitoring intrafractional motion, and (3) using less invasive patient fixation than other immobilization techniques, and more comfortability of patient as well.³⁰ However, surface guidance comes with some limitations. The visibility of the patient's skin surface for surface imaging is essential. Therefore, there is a compromise between surface imaging ability and the degree of immobilization. Also, any obstacle on the skin can lead to impossible reflectivity and restricting the function of surface imaging. An important limitation of surface imaging relevance to target localization is insufficient adaption between the external and internal surfaces. However, in breast cancer RT in which the external surface is the target surface, this problem becomes less important.²⁶ Nonetheless, surface-guided RT (SGRT) technology enables adaptive radiation therapy (ART) in which a motion history related to the patient is applied to perform narrower margins in the next following treatment fractions. Current applications of real-time surface imaging rely on breath-hold, respiratory gating, and tumor tracking deliveries.³¹

Internal/external markers combined with real-time imaging

Accessibility of the breast (compared to deep organs such as liver or prostate) and typically shallow-seated targets, facilitate the application of internal markers.³² Additionally, breast motion is well characterized by external markers.³³ Internal/external markers result in superior performance compared to the surgical clips in terms of both accuracy and detectability on kilovoltage (kV) images.³⁴ Organ displacement and real-time localization during beam delivery can be directly evaluated by employing external surrogate and/or internal radio-opaque fiducial markers. The fiducial marker tracking technique was first introduced for conventional RT and later for particle therapy.³² Target motion tracking using internal markers is usually combined with more than two fluoroscopic imaging examinations. The fiducial markers are implanted near to or inside of the target. Markers (or surgical clips) are usually made from high-Z material such as gold, platinum, carbon-coated zirconium oxide to be visible in X-ray images.³⁵

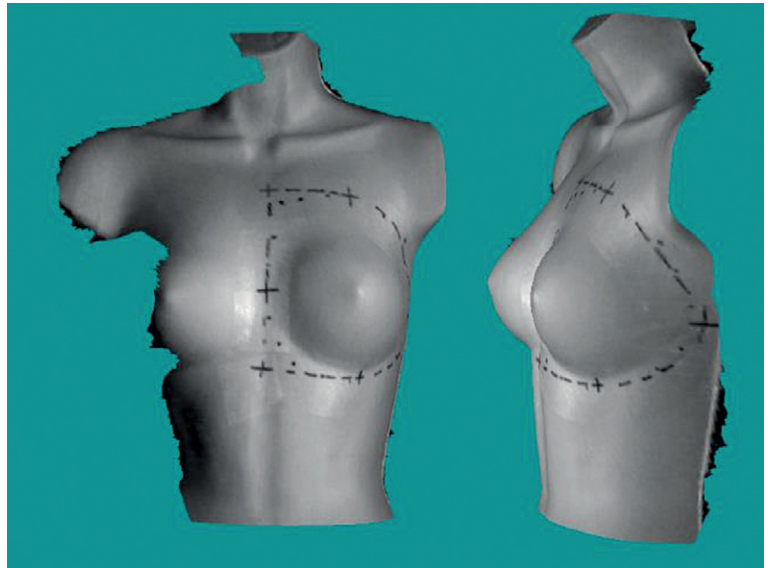

FIGURE 1. Anterior (left) and lateral (right) views of 3D surface images of the target left-sided breast using a 3D surface camera. With permission.²⁷

Using markers for motion monitoring in breast cancer, Kinoshita *et al.* showed the median range of respiratory motion is 1.0 ± 0.6 mm, 1.3 ± 0.5 mm, and 2.6 ± 1.4 mm for the RL, CC, and AP directions, respectively. The range of motion was the largest in the AP direction in all cases.^{23,36-38} In a work by Korreman *et al.*, it was reported that variability in motion patterns for target and surrogate using an internally placed gold marker and a reflective marker implanted on the chest wall can be considerable.^{39,40} However, the difference between the surrogate marker position and the real tumor position in breast cancer is not a shortcoming as of other organs, mainly due to a good correlation between tumor displacement and that of the markers.

While fiducial markers find a wide range of applications in breast cancer due to the existing well signal correlation between tumor site and marker location, their usage is hampered by (1) the invasive nature of marker implantation, (2) possible displacement of the markers even more than few millimeters for tumor volumes far from the skin, (3) lack of volumetric information about anatomy deformations close to organ-at-risks (OARs), and (4) ionizing radiation imaging needed to localize them. Marker displacement from the implanted place, tumor deformation, and tumefaction of surrounding tissues are common reasons leading to such positional error^{41,42} Artifacts in computed tomography (CT) images caused by high-Z fiducial markers are also problematic.⁴³ Electromagnetic

transducers/transponders (ET) are alternatives to high-Z internal markers providing continuous real-time 3D localization of the target without radiation imaging.²⁶ The Calypso system detects the fiducial marker location in real-time without X-ray imaging.⁴⁴ Commonly, three transponders with a variety of resonance frequencies (300-500 kHz) are placed in or close to the tumor. While the implementation techniques for ET are feasible and safe, they cannot be standalone. Several works indicate that interfractional variations of transponder location are significant and therefore hybrid real-time monitoring, for example, real-time tumor tracking is recommended.^{45,46}

4D CT imaging

4D CT provides a high spatial and temporal resolution image of the thorax region during the planning phase to construct the breathing modeling used for managing respiration-induced motion. In other words, 4D CT enables 4D treatment planning. In 4D CT, the respiration cycle is first monitored by an external indicator such as real-time position management (RPM) system followed by dividing the cycle into several gates. Richter *et al.* showed motion amplitude of the chest in the 4D CT scanning is about 1.8 ± 0.9 mm and target coverage was decreased by $< 5\%$, caused by breathing motion.⁴⁷ 4D CT imaging/respiratory-correlated CT procedure is a promising solution for obtaining a time-resolved CT image at the cost of a substantial increase in radiation dose.⁴⁸⁻⁵³

Chan *et al.* showed a better estimation of the real amount of heart in the radiation field is possible using 4D CT imaging of the patient with breast cancer.⁵⁴ Qi *et al.* assessed respiration-induced heart motion by proposing two indices, the maximum heart depth (MHD) and the depth of the left ascending aorta (DLAD) extracted from the 4D CT dataset. They showed the dosimetric variation of the heart is highly correlated with these two metrics in gated RT for the left-sided breast cancer. Larger respiration-induced heart displacements (nearly 1 cm) are observed based on 4D CT scans. Also, a mean maximal dose to the left ventricle reduced from 49.14 (3D conformal RT (CRT)) to 33.97 Gy (intensity-modulated RT (IMRT)) when 4D CT imaging is used. The findings illustrated the potential use of 4D CT-based planning for cardiac sparing.²¹ In a similar work, Yue *et al.* showed the changes (the difference between 4D and conventional plans) in D95, D90, V100, V95, and V90 of the target volume were -5.4%, -3.1%, -13.4%, -5.1%, and

-3.2%, respectively.¹² In addition, V100 decreases from 81.8% in the conventional plan to 74.9% in 4D CT-based planning.¹² For evaluating cardiac sparing in tangential breast IMRT, Mahmoudzadeh *et al.* modeled the breathing-induced motion with deformable registration using 4D CT imaging in RT simulation in order to calculate accumulated heart dose for robust optimized and clinical plans.⁵⁵ Compared to the regular CT, the main drawback of 4D CT imaging for RT is the added radiation dose to the patient. The extra dose from the 4D CT imaging can be compensated by a substantial reduction of the RT dose to the OARs.⁵⁵

4D and cine MR imaging

Recently, 4D magnetic resonance imaging (MRI) has been used to estimate respiratory motion variations and as a procedure to complement and support 4D CT enabling 4D RT planning and simulation.⁵⁶ Owing to superior soft-tissue contrast and radiation-free imaging features, MRI allows frequent multiple data acquisitions than CT. Due to limited time resolution associated with true 4D MRI, 2D cine-MRI is suggested.⁵⁷ Individualization of planning target volume (PTV) margin based on cine MRI data in the simulation seems to be a promising solution for the intrafractional motion problem.⁵⁸ Respiratory-correlated 4D MRI has attained more interest as an alternative to 4D CT for the measurement of respiratory motion.⁵⁹ Cai *et al.* presented the feasibility of 4D MRI using an image-based respiratory surrogate in the planning phase.⁶⁰ They investigated the accuracy of 4D MRI for motion measurement using 4D phantoms, for example, XCAT in terms of stability. Moreover, motion tracks can be estimated based on 4D MRI and 2D cine-MRI with an acceptable difference in motion amplitude up to -0.3 ± 0.5 mm.⁶⁰ 4D MRI provides an estimation of the respiratory motion for the two human subjects as much as 0.88 and 1.32 cm.⁶⁰ Also, Hu *et al.* showed a respiratory amplitude-based system to guide 4D MRI image acquisition is more robust to control irregular breathing compared to phase-based ones.⁶¹

Oar *et al.* performed a comparison between 4D CT and 4D MRI data quality based on the amplitude of motion in abdominal RT planning.⁵² Motion uncertainty due to respiratory was estimated to be less than 0.2 mm in both the 4D CT and the ground truth; the median amplitude of motion was 11.2 mm and 10.1 mm for 4D CT and 4D MRI, respectively.⁶² Paganelli *et al.* showed that the 4D MRI sequence enables describing organ motion and re-

duction of safety margins in RT planning.⁶³ Hurst *et al.* developed and optimized 4D MRI based on respiratory triggering using an external surrogate for abdominal tumors.⁶⁴ They concluded that any irregularity in patient breathing significantly affects 4D MRI performance. In addition, irregular and slow breathing rates deteriorate 4D MRI efficiency. A limitation of 4D MRI is, however, being sensitive to the change of breathing pattern between the preparation and acquisition periods. In addition, low temporal resolution is another limiting factor resulting in frequent scanner halts when breathing is irregular.⁶¹ Long scan time is also uncomfortable for the patients. However, a reduction in acquisition time in a high field 4D MRI scanner is expected.⁶⁴

Gantry-mounted X-ray imaging

Gantry-mounted X-ray imaging refers to those X-ray imaging modalities mounted on the treatment gantry allowing monoscopic and stereoscopic X-ray imaging. Portal imaging using electronic portal imaging devices (EPID) is a popular example of gantry-mounted imaging. Beam's eye view (BEV) portal imaging also enables real-time target motion tracking. Portal imaging is acquired with the help of the therapeutic megavoltage (MV) beam. Recently, gantry-mounted kV X-ray radiographic/fluoroscopic imaging is also available by either kV X-ray tubes or reduction of linac beam energy from MV to kV ranges.⁴⁷ The Vero, ExcaTrac, and CyberKnife systems offer stereoscopic imaging using two kV sources coupled with two flat-panel detectors.²⁶

The acquisition of portal imaging is proved to be fast as well as easy to use in order to measure patient movement during breast cancer RT.⁶⁵ Richer *et al.* presented that tracking breast motion in EPID results in patient-specific maximum motion amplitude of from 0.8 to 2.2 mm, 1.5 mm on average.²⁵ In another work, respiratory motion during daily treatment on the CLD was investigated by EPID. The results of their work showed that intrafractional variation in each patient during treatment day was minimal. The daily maximum range for any patient was 0.25 cm.¹⁷ For evaluating intrafractional and interfractional motion in breast cancer RT using EPID, Kron *et al.* concluded that the largest variation is in the CC direction with 1.3 ± 0.4 mm and 2.6 ± 1.3 mm for intrafractional and interfractional motions, respectively.⁶⁵ In a recent study based upon stereoscopic imaging enabled by the Cyberknife machine, Hoekstra *et al.* evaluated the effect of baseline and breathing motion on

PTV margins for accelerated PBI (APBI) irradiation. They showed that the PTV margin depends on the treatment time.⁶⁶ However, poor image quality because of dominant Compton scattering in MV beams remains a major problem in portal imaging. Furthermore, according to the AAPM Task Group 75 report, a significant disadvantage of kV imaging-based motion monitoring is the extra dose to the patient, particularly at the skin surface.⁶⁷ Depending on the imaging technique, a typical dose of 1–3 mGy per image is delivered in any kV imaging.²⁶

Ultrasound imaging

Rapid imaging along with no ionizing radiation makes ultrasound (US) imaging suitable for estimating intrafractional motion during the planning and simulation phases. The real-time US is also of interest in breast imaging mainly due to the lack of bony structures and also easy accessibility of the organ.^{26,68} 4D US provides almost real-time 3D rendered image data and is considered as a basis of multidimensional imaging of the breast.⁶⁸ In addition, 3D/4D US of the breast provides diagnostic information of the coronal plane.⁶⁸

US imaging typically provides good soft-tissue contrast and therefore allows contouring breast tumors. Furthermore, imaging artifact limits the application of real-time US imaging.⁶⁸⁻⁷⁰ Because of its manual operation, the image quality is also user-dependent as well.⁶⁸ Despite well-established applications of US in diagnostics, target delineation, and pre-treatment localization, the use of real-time US imaging for intrafractional motion estimation and mitigation for breast cancer is limited and there is no commercially available system. The only commercial US system is Clarity Autoscan (Elekta) for monitoring intrafractional motion²⁶ that is approved specifically for prostate and/or prostate bed RT. However, Wong *et al.* applied the Clarity system to breast imaging to evaluate the error between the Clarity and pre-treatment CT images and observed that the errors are clinically insignificant.⁷¹ However, in the era of surface imaging, the US methods cannot hold great advantages over ultrasound techniques for estimating breast intrafractional motion.⁷²

Motion mitigation techniques in breast cancer RT

In the previous section, the main motion monitoring techniques of breast target were presented. The

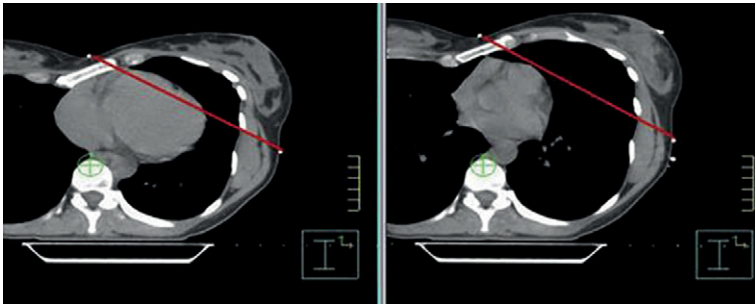

FIGURE 2. Heart position on axial CT slices of the same patient with breast cancer at free-breathing (left) and deep-inspiration breath-hold (DIBH) (right). The red line indicates the tangential treatment field border for whole-breast irradiation (WBI). With permission.⁷⁵

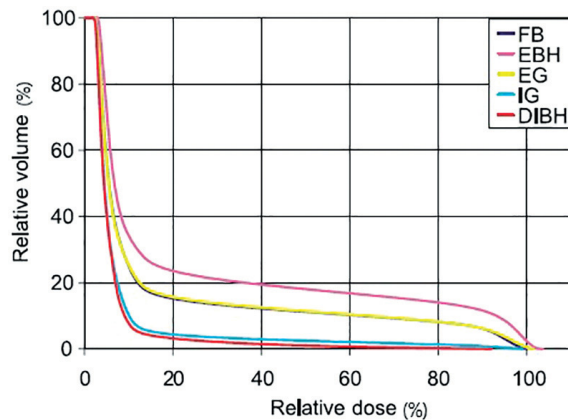

FIGURE 3. Comparison of whole heart dose-volume histogram in breathing adaptive radiotherapy for the same left-sided breast cancer patient for free-breathing (FB), end-expiration breath-hold (EBH), end-expiration gating (EG), end inspiration gating (IG), and DIBH plans. With permission.⁷⁶

next step in the RT workflow is to assist the irradiation of mobile targets with motion monitoring data. Common irradiation approaches addressing the respiration-induced intrafractional motion in breast cancer treatment include breath-hold, respiratory gating, and real-time tumor tracking techniques. The influence of intrafractional target motion is of particular concern in APBI due to high doses per fraction, particularly for target volumes close to inhomogeneities (*i.e.*, skin or chest wall).^{73,33} Therefore, motion mitigation techniques have to be perused in such treatment options.

Breath-hold

Breath-hold techniques refer to the management of target motion from the patient side. The deep-

inspiration breath-hold (DIBH) method is a practical and easy-to-use solution for breast cancer RT.⁶ During inhalation, the diaphragm moves the heart posteriorly and inferiorly away from the breast leading to a potential reduction of both heart and lung toxicities.¹⁶ As illustrated in Figures 2 and 3, the major role of DIBH in motion-addressed breast cancer RT is increasing the distance between tumor volume and the heart leading to less dose to the heart and therefore a lower rate of toxicity.⁷⁴⁻⁷⁶ DIBH is always linked to the beam gating to repeatedly on and off the irradiation beam based upon the patient respiratory cycle.

The DIBH for breast cancer RT is mostly employed in two manners: (1) moderate DIBH and (2) voluntary DIBH (vDIBH).^{76,77} The former is also known as active breathing control (ABC) in the literature.⁷⁹ ABC uses special devices to control airflow during the respiratory cycle^{77,78}, while in vDIBH the patient is partially freely breathing. A decrease in the mean heart dose and the left artery dose to about 67% and 73%, respectively, is observed when using the ABC for breast cancer RT.⁷⁶ In addition, the ABC devices allow a reduction in setup uncertainties to less than 2 mm.⁷⁶ The vDIBH is sometimes used in conjunction with respiratory motion monitoring to capture breath function at certain points in the breathing period. As for the ABC, the vDIBH decreases the time for RT simulation and daily setup.^{76,79} In contrast to ABC, vDIBH offers more patient comfort while it is also inexpensive.^{75,79} Recently, the DIBH treatment using volumetric-modulated arc therapy (VMAT) is utilized for a patient with the left-sided breast cancer to irradiate both whole breast and regional node with superior target coverage and good cardiac sparing.^{80,81}

Fassi *et al.* investigated target position reproducibility in the left-sided breast irradiation with DIBH using multiple optical control points. They compared the performance of optical surface imaging with that of the RPM-based methods and showed that the use of multiple surface fiducials leads to improved target and surface reproducibility.⁸² Betgen *et al.* reported a systematic interfractional translation up to 5 mm and intrafractional errors of about 1.4 mm during voluntary DIBH using 3D surface imaging in patients with the left-sided breast cancer.⁸³ Borst *et al.* quantified the influence of breathing with DIBH in breast cancer RT. The percentage of the left ventricle (LV) irradiated volume was 28% and 71% for DIBH and free-breathing (FB), respectively.⁸⁴

Respiratory gating

An efficient method of dealing with moving targets is to gate the radiation field. Respiratory gating refers to the management of target motion during treatment by rapid beam switching within the breathing cycle synchronized with an internal/external tracking system. Respiratory gating is usually implemented in two fashions: phase-based and amplitude-based gating. The former is accomplished by defining a set of phases (gates) over a complete breathing cycle. The irradiation beam is on in only one or few gates. In contrast, the latter is performed by setting a threshold value on the amplitude of the respiratory signal. Once the respiration signal falls below the predefined threshold, the irradiation beam is on. In a small gating window, the phase-based gating method can result in missing the tumor caused by interfractional position variations.

In contrast to the DIBH, the patient freely breathes while being irradiated with the therapeutic beam in respiratory-gated RT. Therefore, more patient comfort is obtained with respiratory gating.^{85,86} Korreman *et al.* highlighted the dosimetric advantages of free-breathing gated breast cancer RT over vDIBH in terms of cardiopulmonary dose sparing.⁷³ Giraud *et al.* conducted a multicenter prospective study to compare respiratory-gated RT with conventional CRT for patients with breast cancer. They observed a significant reduction in lungs and cardiac toxicities when using the respiratory gating method.⁸⁷ Also, Qi *et al.* reported that the median heart volume receiving at least 50% of the maximum dose was decreased from 19.2% for free-breathing to 2.8% for end-inspiration gating. A substantial coronary artery volume sparing patients with the left-sided breast cancer was also observed. In addition, for both the right- and left-sided breast cancers, the median lung volume receiving 50% of the prescribed target dose reduced from 45.6% for free-breathing to 29.5% for inspiration gating.²¹

Respiratory gating results in two clinical benefits: (1) acceptable levels of target dose conformity and (2) OARs/normal tissues sparing. There are, however, several challenges associated with respiratory gating mandating further researches. First, time latency at the gating process has a result in underdosage and overdosage of proximal tissue. Thus, a successful gating process needs to minimize time latency during the gating window. Another challenge is a long treatment time by respiratory gating. The longer treatment time is in-

convenient for the patients and can result in respiratory pattern variation, such as shift motion.³¹ Another noticeable challenge for gated IMRT delivery is an increase in delivery time. The low efficiency of gated IMRT, as a product of the IMRT efficiency (20% to 30%) and the gating duty cycle (20% to 30%), results in a 10 to 25-fold increase in delivery time than conventional CRT treatments.⁸⁸

To obtain benefits of the respiratory gating method, higher temporal resolution, higher soft-tissue contrast, and lower radiation exposure imaging techniques in the RT planning are mandated.⁶⁷ In some cases, however, motion occurs within the gate window, called residual motion.⁸⁸ Therefore, there is always a compromise between the amount of residual motion and the duty cycle to search for optimal gating parameters.⁸⁹ As heart dose automatically leads to an increase in cardiac mortality⁹⁰, a key question in respiratory gating is, therefore, the selection of optimal gating window parameters. Many studies have proved that the end of inspiration is optimal in terms of heart and lung tissue sparing in the left-sided breast cancer RT.^{74,21} While the absolute lung volume irradiated is largest in respiratory-gated breast RT, the relative lung volume is smallest in the inspiration phases. Thus, the inspiration phases are optimal for beam gating in breast cancer RT by providing the longest distance between the breast and heart and also minimizing the lung density.⁷⁴ Although not implemented yet, respiratory gating based on the data from real-time cine MRI data would be a solution for online motion mitigation.

Real-time tumor tracking

Real-time tumor tracking is generally performed by either robotic radiosurgery, dynamic multi-leaf collimators (DMLCs), or couch movement.⁹¹ Owing to the benefits of stereotactic body RT (SBRT), Cyberknife APBI can be considered as a real-time tumor tracking mitigating the intrafractional respiratory motion.⁹² Methods like kV/MV radiographic imaging with and without markers, US imaging, portal imaging through EPID, kV/MV imaging are real-time tumor tracking methods. A combination of imaging methods with DMLCs (called dynamic IMRT) results in a solution for real-time tumor tracking.⁹³

In breast cancer RT, real-time tumor tracking results in a substantial reduction in the volume of the heart receiving a high radiation dose.^{93,94} Continues portal imaging during RT has shown promising results for estimating intrafractional chest wall mo-

tion of patients with breast cancer by providing time-resolved visualization of the internal organ from BEV.⁹⁵ As an estimate, Hijal *et al.* showed the irradiated volume of the heart of 30 Gy (V30) is 0.03% and 1.14%, and the mean heart dose is 1.35 Gy and 2.22 Gy, for real-time 3D CRT and static 3D CRT, respectively.⁹⁶ Leonardo *et al.* showed that real-time tumor tracking leads to significant heart sparing in a prone position in APBI and provides a daily precision treatment while reducing clinical target volume (CTV) to PTV margin.⁹³ In addition, in patients with abnormal anatomies as the significant volume of the heart may be irradiated, real-time tumor tracking would be useful to avoid extreme doses.⁹⁷

MLC tracking has been successfully performed for IMRT and VMAT deliveries to address intra-fractional target motion.⁹⁸⁻¹⁰⁰ Dynamic IMRT enables dynamically reshaping the treatment field in the BEV based on the actually recorded target motion.¹⁰¹ Furthermore, real-time tumor tracking with IMRT delivery resulted in better cardiopulmonary sparing and improved target coverage for breast cancer treatment.^{102,103} While the dynamic IMRT provides a highly conformal dose distribution, it is usually challenged by the interplay effect that occurs in the time between leaf and the target motions. The interplay effect automatically leads to motion artifacts in dose distributions.^{104,105} Synchronization of real-time tumor tracking based on two sets of fluoroscopy and IMRT delivery is also feasible but at the expense of non-negligible skin surface dose.¹⁰⁶ Real-time tumor tracking could also result in a percentage depth dose of 58% (at 5 cm) of the peak dose for long IMRT treatments.²⁶ In SGRT-based tumor tracking, beam-on and beam-off delays might play a role and vary between the SGRT system and beam delivery.²⁶ Smaller PTV margins are usually appropriate for patients with breast cancer who are actively monitored with surface imaging during RT.¹⁰⁷ Hamming *et al.* showed that SGRT data correlated well with CBCT data in patients with breast cancer.¹⁰⁸ In their study, the left-sided breast cancer was monitored continuously to maintain positional errors within 5 mm with SGRT.¹⁰⁸ The combination of real-time surface-guided DIBH is also successfully implemented in patients with breast cancer, resulting in a reliable and stable DIBH treatment.¹⁰⁹

However, some concerns associated with real-time tumor tracking are the resource-intensive nature of delivery and also imposing the amount of additional radiation dose.¹¹⁰ According to the Report of AAPM Task Group 75⁶⁷, a typical in-

room kV cone-beam CT of the chest (commonly used in the case of breast cancer RT) leads to a maximum skin dose of 85.4 mGy. Real-time CBCT breast imaging results in a dose of 2 mGy and 12 mGy per scan for the right- and left-sided breast cancers, respectively.¹¹⁰ Liu *et al.* showed that using 4D CBCT, PTV margin would be substantially reduced compared to kV CBCT treatments.¹¹¹ Real-time imaging during treatment increases RT irradiation time while the patient lies on the couch.⁶⁷ Real-time tumor tracking increases the complexity of the radiotherapy planning and delivery process, mandating rigid quality assurance at every level for precision and safe treatment.¹⁰¹ Furthermore, the time delay between the real tumor position and the beam positioning system is a major challenge in real-time tumor tracking.¹⁶ Besides, cycle-to-cycle fluctuations in the breathing cycle of the patient add complexity to the problem to some extent.¹¹² However, adaptive filter algorithms are proposed to predict tumor position in advance.¹¹³

The choice between prone and supine positions

Patient positioning (*i.e.*, supine or prone positions) plays a considerable role in motion mitigation techniques in patients with breast cancer.¹¹⁴ Prone position refers to hanging the breast tissue under its weight through a hole at the bottom of the couch. Prone position improves separation between tumor and OARs as heart and lung for some patients. In addition, the prone position results in fewer respiration movements when compared to the supine position. Furthermore, some prone boards allow regional node irradiation, as well. However, the prone positioning is dependent on the position of the original tumor. In addition, patient setup variations can be significantly larger in prone positioning resulting in an increased interfractional variation.¹¹⁵ In contrast, supine positioning is more common for staff and ease of setup. It can match nodal field to chest wall fields if this requires. Nonetheless, there is a lack of skin-sparing in women with large or pendulous breasts. Therefore, breast support by other devices is sometimes required to anteriorly position the breast away from the heart, lung, and abdomen. Referring to Figure 4, it is proven that the prone setup is more optimal for sparing lung volume compared to the supine position.^{115,116}

Because of a significant decrease in irradiated lung volume and even irradiated heart volume in 87% of all patients with the left-sided breast cancer, the prone position outperforms the supine

setup by exhibiting improved dose homogeneity and fewer toxicities. Morrow *et al.* showed that the respiratory motion of the chest wall substantially decreases from 2.3 ± 0.9 mm to -0.1 ± 0.4 mm in supine and prone positions, respectively. They also showed that the prone positioning of patients for breast irradiation reduces the error introduced by intrafractional respiratory motion.¹¹⁶ Veldeman *et al.* reported the 2-year better cosmetic outcome of prone positioning in comparison with supine positioning in large-breast patients.¹¹⁷ To summarize, while supine positioning is the ease of setup, it is suboptimal in terms of lung and heart doses in some cases.¹¹⁷

Target motion considerations in particle therapy

Particle therapy offers promising treatment outcomes and efforts have been continued to become a mature method for breast cancer treatment. Particle therapy commonly refers to the use of light/heavy charged particles such as protons, carbon-ions and helium-ions for cancer treatment. While active scanning and intensity-modulated proton therapy (IMPT) have become increasingly used in proton therapy, a great number of clinical researches are still published in passive scattering particle therapy (PSPT).^{10,118} Compared to photon beam RT, particle beams are more sensitive to in-line geometrical and density changes.^{32,37,119} It is because of the particle interaction mechanism inside of the body.³² In the monitoring of target motion benefiting from implanted surrogates, the high-Z internal markers can significantly alter dose distribution in particle therapy, and therefore thin (less than 0.5 mm in thickness) and low-Z materials, such as carbon-coated zirconium oxide clips, are preferred.¹²⁰ The degree of such an impact on charged particle dose distribution depends on the marker material, its position in the treatment field, and its thickness.¹²⁰ Similarly, Landry *et al.* showed that electromagnetic monitoring suffers from substantial distortions which bounded their utilization in a particle therapy.¹²¹

Breath-hold particle therapy is also an intrafractional motion mitigation technique in breast patients. However, in spot scanning beam delivery, the breath-hold technique cannot significantly reduce the heart dose mainly due to the so-called interplay effect.^{5,6} Respiratory gating is also successfully translated into particle therapy to address the problem of the mobile target in breast cancer treat-

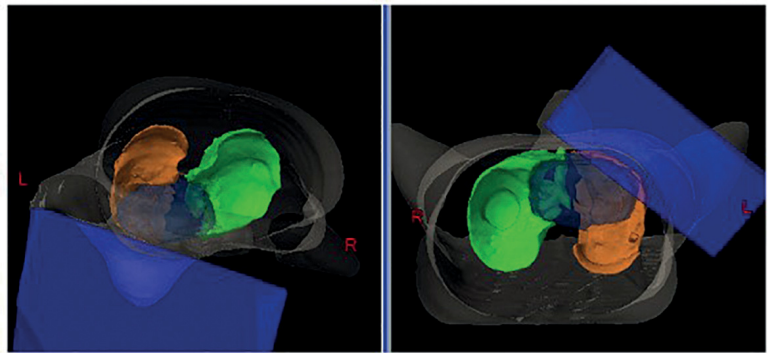

FIGURE 4. Comparison of cardiac sparing in prone (left) and supine (right) positions. The virtual blue box illustrates the in-field volume of the heart and lung by the Eclipse TPS. With permission.¹¹⁵

ment.³⁷ Respiratory gating can be considered as a direct solution to the problem of dose degradation due to target motion as well as less dependency on the properties of the irradiation system. Similar to photon beams, respiratory gating for particle therapy faces two major challenges: (1) time latency that leads to over- and underdosage of the tumor and nearby tissues and (2) treatment prolongation that causes respiratory pattern variation.^{32,122}

Intrafractional target motion management in active scanning particle therapy is hampered by the interplay effect. The interplay effect (interplay between intrafractional target motion and the beam spot position) is however approached by a new generation of particle accelerators, called Cyclinacs, enabling 4D spot scanning in particle therapy.¹²³ In a comparative study by Flejmer *et al.*, respiratory gating proton therapy resulted in a reduction factor of 1.6 (from 0.5 Gy(relative biological effectiveness (RBE)) to 0.3 Gy(RBE)) in mean heart dose in the left-sided breast cancer compared to free-breathing proton therapy.¹²⁴ Siebenthal *et al.* studied the translation of 4D MRI from conventional RT to particle therapy to evaluate motion sensitivity and assess the residual motion under different gating techniques.¹²⁵

Patel *et al.* compared the dosimetric performance of photon and proton deliveries with and without DIBH.¹²⁶ They showed passively scattered proton beam delivery without DIBH results in slightly superior performance compared to the pencil-beam scanning during DBIH in terms of key metrics for avoidance structures. This is probably due to the interplay effect that exists in scanning deliveries. Another key conclusion of their study is that the cardiopulmonary toxicities in motion-managed particle therapy are not as high as those of photon therapy in breast cancer treatment. In another com-

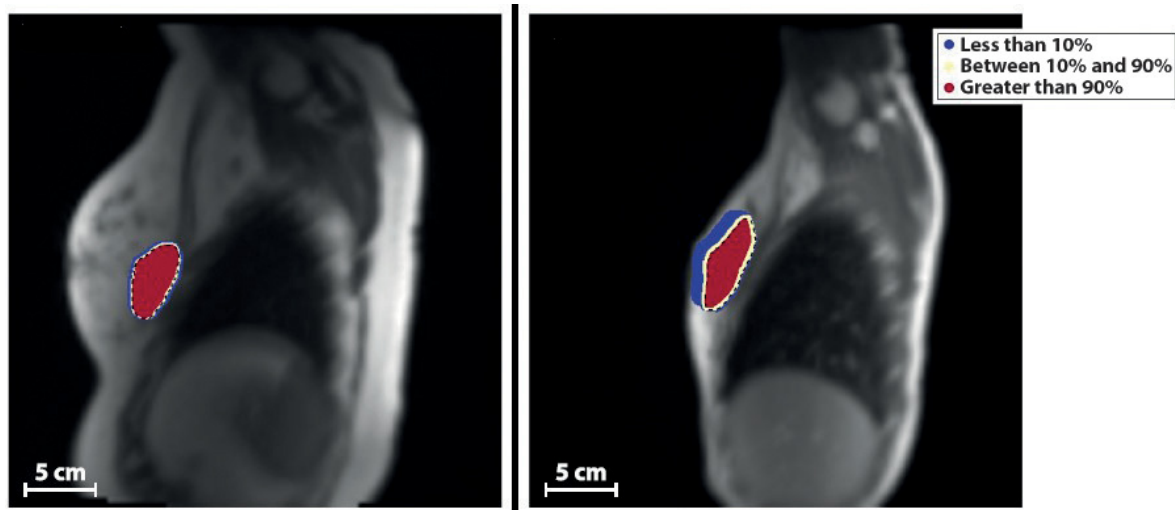

FIGURE 5. Heat map of fractional time that the surgical cavity occupies a given position during the MR-guided accelerated partial-breast irradiation (APBI) for two different patients with small (left) and large (right) displacements during the treatment delivery. With permission.¹⁵⁸

parative study, Mondal *et al.* observed a significant dose reduction with proton DIBH compared to photon DIBH in terms of cardiac and pulmonary toxicities for WBI.¹²⁷

The real-time tumor tracking approach for particle therapy is not well clinically available when compared to advance in-room imaging techniques in conventional photon beam therapy. Since particle therapy is much more sensitive to target motion when compared to conventional photon therapy, a combination of several motion mitigation techniques would be most beneficial.¹²⁸ Though most studies are centered on WBI, the influence of target size, location, breast size, and breathing cycle period is not well understood in APBI with particle beams. The effectiveness of respiratory gating for intrafractional target motion management for left-sided proton APBI needs to be also investigated. In addition, studies should be conducted to assess the impact of prone *versus* supine positions on the therapeutic outcome in terms of cardiopulmonary sparing, especially for thick or pendulous breasts.

Future directions

MRI guidance

MRI guidance is considered the future of image-guided RT (IGRT).¹²⁹ Real-time MR imaging is also safe in terms of radiation doses.¹³⁰ The state-of-the-art MR-linac integration in SBRT can provide tracking of the respiratory motion during the treatment

fraction. A present limitation of an integrated MR-RT gantry is the high installation cost that limits its use in clinical practices. Acharya *et al.* determined intrafractional motion and evaluated delivered dose *versus* planned dose.¹³¹ They demonstrated the mean difference of less than 1% between the planned and delivered dose using MR guidance for APBI delivery (Figure 5). They showed that a reduction in the PTV margin leads to a significant reduction in V50 and V100 for ipsilateral breast cancer MR-guided RT. When no additional PTV margin is applied, the mean cavity displacement in the AP and SI directions reaches 0.6 mm.¹³¹

Nachbar *et al.* in 2019, studied first-in-human APBI performed at a 1.5 T MR-linac for breast cancer using 7-beam IMRT delivery. Additionally, they have also investigated the influence of interactions of the secondary electrons with magnetic field on out-of-field dose.¹³² Individualization of PTV margin based on cine MRI data from the simulation is also a possible motion mitigation method.¹³³ Although not yet implemented, real-time cine MRI-based beam gating seems also to be a promising solution.¹³³ Despite several advantages of MRI guidance, an open question, however, is a dose uncertainty observed in air-tissue interfaces where secondary electrons slightly contribute to total proton dose delivery.¹³³ Electron return and electron stream effects are two main concerns in treatment planning for a hybrid MR-linac delivery.¹³³ Although some existing challenges such as the selection of suitable coils and the above issues for breast cancer remain,

the first breast cancer was successfully treated with a hybrid MR-linac machine using an APBI technique.¹³³ Additionally, the magnetic field has a little negative impact on skin dose in APBI relative to WBI due to the use of smaller fields.¹³⁴

Artificial intelligence in 4D RT

Artificial intelligence (AI) offers a set of key applications in RT workflow, including image segmentation (target and OAR delineation), image registration, radiomics, treatment response assessment/prediction, and tumor tracking. An interesting study showed that using single radiography, a whole 4D data is feasible to predict tumor movement during the treatment fraction using a deep convolutional neural network (DCNN).^{135,136} Another role of AI in 4D RT is to create synthetic 4D CT from the 4D MRI dataset in MR-only treatment planning.¹³⁵ Chen *et al.* pointed out the usefulness of a deep U-net-based approach that synthesizes on-treatment CT-like images with accurate numbers from both planning CT and on-treatment CBCT. Based on their results, the proposed U-net can increase the accuracy of the CT number of CBCT, which makes possible further quantitative tools of CBCT, such as dose calculation and adaptive treatment planning.¹³⁷ The uses of AI in dynamic/4D breast imaging, image registration, and automatic cancer diagnosis are attracting a lot of attention.¹³⁸⁻¹⁴⁰

Rescanning for particle therapy

The rescanning (repainting) approach is proved to be effective in managing motion-induced dose uncertainty in actively scanned particle therapy to address the interplay effect.¹⁴¹ However, some repainting methods mandate monitoring patient breathing to provide respiration parameters like period and rate.¹⁴² For large target movements (> 5 mm), a combination of the repainting techniques with, for example, respiratory gating and breath-hold techniques lead to a superior outcome in terms of target dose uniformity. It should be mentioned that repainting techniques do not eliminate the use of safety margins entirely covering the target along with its movement extent. A potential pitfall of the repainting approach is a significant increase in total irradiation time.¹⁴²⁻¹⁴⁴ Figure 6 shows the respiratory-correlated layered repainting method.³² An iso-energy layer is irradiated in the gating window. The gating window is then divided into three portions, and therefore the number of rescanning is three.³² While this method is proposed to be applied

for lung cancer, its usefulness and applications in APBI are sparse and mandate extra researches.

Robust treatment planning

The term “robust treatment planning” refers to the incorporation of CTV-to-PTV margins into the optimization function during inverse treatment planning in IMRT techniques. The concept of robust treatment planning for breast cancer IMRT is utilized via RayStation TPS, as the sole TPS supporting robust optimization for IMRT.^{54,145-147} Though, studies are shown that internal margin (IM) cannot be entirely eliminated in robust treatment planning.⁵³ Due to some uncertainties in particle therapy, for example, range uncertainty, the definition of simple PTV in particle therapy is suboptimal. Therefore, the role of robust optimization is to effectively address the tumor motion and uncertainties in RT, particularly in particle therapy.¹⁴⁵ Robust planning using VMAT delivery for a moving target in the breast generated clinically acceptable plans and was confirmed by real patient CBCT data.¹⁴⁷ Not directly applied for intrafractional motion management, the robust optimization for intensity-modulated proton therapy was used to address residual setup errors.¹⁴⁸

Ultra high dose rate (FLASH) radiotherapy

FLASH-RT refers to ultra high dose RT with treatment time shorter than 0.1 s enabling excellent intrafractional motion management.¹⁴⁹ While maintaining local tumor control, FLASH-RT reduces normal tissue toxicity. Despite few clinical devices with the capability to deliver ultra-high dose rates, a lot of preclinical studies confirm the effectiveness of this paradigm-shifting technique.¹⁵⁰ In 2019, the first patient with T-cell lymphoma was successfully treated using FLASH-RT with the superior outcome on normal skin and the tumor.¹⁵¹ Despite some technical challenges ahead, the combination of proton therapy (superior conformity) and FLASH-RT (shorter treatment time) can be a viable option for the treatment of breast cancer considering the intrafractional movements.

Conclusions

In this review, a comprehensive overview of the current and the state-of-the-art intrafractional target motion management in breast cancer RT was presented. Particularly, target motion considera-

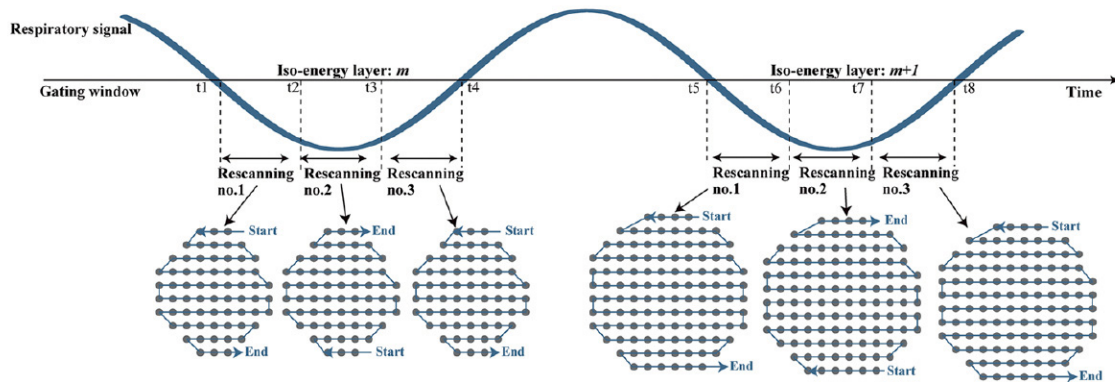

FIGURE 6. Schematics of iso-layered repainting in active scanning particle therapy. Three rescanning is applied within each respiration cycle. The middle rescanning (no. 2) has a reverse scheme as the scanning starts from the bottom and ends at the top. With permission.³³

tion for particle therapy for breast cancer is highlighted. Several techniques available for monitoring intrafractional target movements such as surface imaging, kV/MV imaging with and without markers, 4D CT, 4D MRI, and the real-time US are discussed. Future perspectives for mitigating intrafractional motion, for example, MR guidance, and FLASH-RT are also highlighted. Almost all of the available remedies are directly applicable to breast cancer, mainly since it is an easily accessible organ. However, the SGRT technique seems to be the dominant motion-managed RT strategy for breast cancer. The problem of intrafractional target motion is more challenging in particle therapy, and therefore further research and development efforts still need to be performed to take the full advantages of the presented methods and to address the open questions in technical and clinical issues related to irradiation of mobile targets seated in the breast.

References

- Lin YL. Reirradiation of recurrent breast cancer with proton beam therapy: a case report and literature review. *World J Clin Oncol* 2019; **10**: 256-68. doi: 10.5306/wjco.v10.i7.256
- Momenimovahed Z, Salehiniya H. Epidemiological characteristics of and risk factors for breast cancer in the world. *Breast Cancer (Dove Med Press)* 2019; **11**: 151-64. doi: 10.2147/BCTT.S176070
- The American Cancer Society. *Cancer facts and statistics*. [cited 2021 May 15]. Available at: <https://www.cancer.org/research/cancer-facts-statistics/>
- Bray F, Ferlay J, Soerjomataram I, Siegel RL, Torre LA, Jemal A. Global cancer statistics GLOBOCAN estimates of incidence and mortality worldwide for 36 cancers in 185 countries. *CA Cancer J Clin* 2018; **68**: 394-424. doi: 10.3322/caac.21492
- Kunheri B, Vijaykumar DK. *Management of early stage breast cancer*. Singapore: Springer Nature; 2021.
- Bellon JR, Wong JS, MacDonald SM, Ho AY. *Radiation therapy techniques and treatment planning for breast cancer*. 1st edition. Switzerland: Springer International Publishing; 2016.
- Fadavi P, Nafissi N, Mahdavi SR, Jafarnejadi B, Javadinia SA. Outcome of hypofractionated breast irradiation and intraoperative electron boost in early breast cancer: a randomized non-inferiority clinical trial. *Cancer Rep (Hoboken)* 2021; e1376. doi: 10.1002/cnr2.1376
- Haydaroglu A, Ozyigit G. *Principles and practice of modern radiotherapy techniques in breast cancer*. New York: Springer Science & Business Media; 2013.
- Lagerwaard FJ, Van Sornsens de Koste JR, Nijssen-Visser MR, Schuchhard-Schipper RH, Oei SS, Munne A, et al. Multiple "slow" CT scans for incorporating lung tumor mobility in radiotherapy planning. *Int J Radiat Oncol Biol Phys* 2001; **51**: 932-7. doi: 10.1016/s0360-3016(01)01716-3
- Mohan R, Grosshans D. Proton therapy – present and future. *Adv Drug Deliv Rev* 2016; **109**: 26-44. doi: 10.1016/j.addr.2016.11.006
- AAPM Report No. 91. *The management of respiratory motion in radiation oncology. Report of AAPM Task Group 76*. The American Association of Physicists in Medicine; 2006.
- Yue NJ, Li X, Beriwal S, Heron DE, Sontag MR, Saiful Huq M. The intrafraction motion-induced dosimetric impacts in breast 3D radiation treatment: a 4DCT based study. *Med Phys* 2007; **34**: 2789-800. doi: 10.1118/1.2739815
- De Rose F, Cozzi L, Meattini I, Fogliata A, Franceschini D, Franzese C, et al. The potential role of intensity-modulated proton therapy in the regional nodal irradiation of breast cancer: a treatment planning study. *Clin Oncol* 2020; **32**: 26-34. doi: 10.1016/j.clon.2019.07.016
- Reitz D, Carl G, Schönecker S, Pazos M, Freislederer P, Niyazi M, et al. Real-time intrafraction motion management in breast cancer radiotherapy: analysis of 2028 treatment sessions. *Radiat Oncol* 2018; **13**: 128. doi: 10.1186/s13014-018-1072-4
- George R, Keall PJ, Kini VR, Vedam SS, Siebers JV, Wu Q, et al. Quantifying the effect of intrafraction motion during breast IMRT planning and dose delivery. *Med Phys* 2003; **30**: 552-62. doi: 10.1118/1.1543151
- Keall PJ, Mageras GS, Balter JM, Emery RS, Forster KM, Jiang SB, et al. The management of respiratory motion in radiation oncology report of AAPM Task Group 76. *Med Phys* 2006; **33**: 3874-900. doi: 10.1118/1.2349696
- Smith RP, Bloch P, Harris EE, McDonough J, Sarkar A, Kassaei A, et al. Analysis of interfractional and intrafractional variation during tangential breast irradiation with an electronic portal imaging device. *Int J Radiat Oncol Biol Phys* 2005; **62**: 373-8. doi: 10.1016/j.ijrobp.2004.10.022
- Saliou MG, Giraud P, Simon L, Fournier-Bidoz N, Fouquet A, Dendal R, et al. Radiotherapy for breast cancer: respiratory and set-up uncertainties. *Cancer Radiother* 2005; **9**: 414-21. doi: 10.1016/j.canrad.2005.09.003

19. Böhmer D, Feyer P, Harder C, Korner M, Sternemann M, Dinges S, et al. Verification of set-up deviations in patients with breast cancer using portal imaging in clinical practice. *Strahlenther Onkol* 1998; **174**(Suppl 2): 36-9. PMID: 9810336.
20. Latifi K, Forster K, Harris E. Evaluation of fiducial marker migration and respiratory-induced motion for image-guided radiotherapy in whole breast irradiation. *Cancer Res* 2009; **69**(24 Suppl): 744S. doi: 10.1158/0008-5472.SABCS-09-4113
21. Qi XS, Hu A, Wang K, Newman F, Crosby M, Hu B, et al. Respiration induced heart motion and indications of gated delivery for left-sided breast irradiation. *Int J Radiat Oncol Biol Phys* 2012; **82**: 1605-11. doi: 10.1016/j.ijrobp.2011.01.042
22. Fein D, McGee KP, Schultheiss TE, Fowble BL, Hanks GE. Intrafraction and interfractional reproducibility of tangential breast fields: a prospective on-line portal imaging study. *Int J Radiat Oncol Biol Phys* 1996; **34**: 733-40. doi: 10.1016/0360-3016(95)02037-3
23. Kinoshita R, Shimizu S, Taguchi H, Katoh N, Fujino M, Onimaru R, et al. Three-dimensional intrafractional motion of breast during tangential breast irradiation monitored with high-sampling frequency using a real-time tumor-tracking radiotherapy system. *Int J Radiat Oncol Biol Phys* 2008; **70**: 931-4. doi: 10.1016/j.ijrobp.2007.10.003
24. Seppenwoolde Y, Shirato H, Kitamura K, Shimizu Sh, Van Herk M, Lebesque JV, et al. Precise and real-time measurement of 3D tumor motion in lung due to breathing and heartbeat, measured during radiotherapy. *Int J Radiat Oncol Biol Phys* 2002; **53**: 882-34. doi: 10.1016/s0360-3016(02)02803-1
25. Jones S, Fitzgerald R, Owen R, Ramsay J. Quantifying intra- and interfractional motion in breast radiotherapy. *J Med Radiat Sci* 2015; **62**: 40-6. doi: 10.1002/jmrs.61
26. Bertholet J, Knopf A, Eiben B, McClelland J, Grimwood A, Harris E, et al. Real-time intrafraction motion monitoring in external beam radiotherapy. *Phys Med Biol* 2019; **64**: 1-34. doi: 10.1088/1361-6560/ab2ba8
27. Djajaputra D, Li Sh. Real-time 3D surface-image-guided beam setup in radiotherapy of breast cancer. *Med Phys* 2005; **32**: 65-75. doi: 10.1118/1.1828251
28. Tang X, Zagar TM, Bair E, Jones EL, Fried D, Zhang L, et al. Clinical experience with 3-dimensional surface matching-based deep inspiration breath hold for left-sided breast cancer radiation therapy. *Pract Radiat Oncol* 2014; **4**: e151-8. doi: 10.1016/j.pro.2013.05.004
29. Ma Z, Zhang W, Su Y, Liu P, Pan Y, Zhang G, et al. Optical surface management system for patient positioning in interfractional breast cancer radiotherapy. *Biomed Res Int* 2018; **3**: 1-8. doi: 10.1155/2018/6415497
30. Hoisak JDP, Pawlicki T. The role of optical surface imaging systems in radiation therapy. *Semin Radiat Oncol* 2018; **28**: 185-93. doi: 10.1016/j.semradonc.2018.02.003
31. Freisleder P, Kügele M, Öllers M, Swinnen A, Sauer TO, Bert C, et al. Recent advances in surface guided radiation therapy. *Radiat Oncol* 2020; **15**: 187. doi: 10.1186/s13014-020-01629-w
32. Mori S, Knopf AC, Umegaki K. Motion management in particle therapy. *Med Phys* 2018; **45**: e994-e1010. doi: 10.1002/mp.12679
33. Quirk S, Conroy L, Smith WL. Accounting for respiratory motion in partial breast intensity modulated radiotherapy during treatment planning: A new patient selection metric. *Eur J Cancer* 2014; **50**: 1872-9. doi: 10.1016/j.ejca.2014.04.016
34. Yue NJ, Goyal Sh, Kim LH, Khan A, Haffty BG. Patterns of intrafractional motion and uncertainties of treatment setup reference systems in accelerated partial breast irradiation for right- and left-sided breast cancer. *Pract Radiat Oncol* 2014; **4**: 6-12. doi: 10.1016/j.pro.2012.12.003
35. Habermehl D, Henkner K, Ecker S, Jakel O, Debus J, Combs SE. Evaluation of different fiducial markers for image-guided radiotherapy and particle therapy. *J Radiat Res* 2013; **54**: 161-8. doi: 10.1093/jrr/rrt071
36. Spadea MF, Baroni G, Riboldi M, Tagaste B, Garibaldi C, Orecchia R, et al. Patient set-up verification by infrared optical localization and body surface sensing in breast radiation therapy. *Radiother Oncol* 2006; **79**: 170-8. doi: 10.1016/j.radonc.2006.02.011
37. Minohara S, Kanai T, Endo M, Noda K, Kanazawa M. Respiratory gated irradiation system for heavy-ion radiotherapy. *Int J Radiat Oncol Biol Phys* 2000; **47**: 1097-103. doi: 10.1016/S0360-3016(00)00524-1
38. Juhler Nøttrup T, Korreman SS, Pedersen AN, Aarup LR, Nystrom H, Olsen M, et al. Intrafraction and interfraction breathing variations during curative radiotherapy for lung cancer. *Radiother Oncol* 2007; **84**: 40-8. doi: 10.1016/j.radonc.2007.05.026
39. Korreman SS. Motion in radiotherapy: Photon therapy. *Phys Med Biol* 2012; **57**: R161-91. doi: 10.1088/0031-9155/57/23/R161
40. Bert C, Durante M. Motion in radiotherapy: particle therapy. *Phys Med Biol* 2011; **56**: R113-44. doi: 10.1088/0031-9155/56/16/R01
41. Shirato H, Suzuki K, Sharp GC, Fujita K, Onimaru R, Fujino M, et al. Speed and amplitude of lung tumor motion precisely detected in four-dimensional setup and in real-time tumor-tracking radiotherapy. *Int J Radiat Oncol Biol Phys* 2006; **64**: 1229-36. doi: 10.1016/j.ijrobp.2005.11.016
42. Nicholet AM, Brock KK, Lockwood GA, Moseley DJ, Rosewall T, Warde PR, et al. A magnetic resonance imaging study of prostate deformation relative to implanted gold fiducial markers. *Int J Radiat Oncol Biol Phys* 2007; **67**: 48-56. doi: 10.1016/j.ijrobp.2006.08.021
43. Schlosser J, Salisbury K, Hristov D. Telerobotic system concept for real-time soft tissue imaging during radiotherapy beam delivery. *Med Phys* 2010; **37**: 6357-67. doi: 10.1118/1.3515457
44. Balter JM, Wright JN, Newell LJ, Friemel B, Dimmer S, Cheng Y, et al. Accuracy of a wireless localization system for radiotherapy. *Int J Radiat Oncol Biol Phys* 2005; **61**: 933-7. doi: 10.1016/j.ijrobp.2004.11.009
45. Braide K, Lindencrona U, Welinder K, Gøtstedt J, Ståhl I, Pettersson N, et al. Clinical feasibility and positional stability of an implanted wired transmitter in a novel electromagnetic positioning system for prostate cancer radiotherapy. *Radiother Oncol* 2018; **128**: 336-42. doi: 10.1016/j.radonc.2018.05.031
46. Vanhanen A, Syrén H, Kapanen M. Localization accuracy of two electromagnetic tracking systems in prostate cancer radiotherapy: a comparison with fiducial marker based kilovoltage imaging. *Phys Med* 2018; **56**: 10-8. doi: 10.1016/j.ejmp.2018.11.007
47. Richter A, Sweeney R, Baier K, Flentje M, Guckenberger M. Effect of breathing motion in radiotherapy of breast cancer: 4D dose calculation and motion tracking via EPID. *Strahlenther Onkol* 2009; **185**: 425-30. doi: 10.1007/s00066-009-1980-1
48. Vedam SS, Kini VR, Keall PJ, Ramakrishnan V, Mohan R. Quantifying the predictability of diaphragm motion during respiration with a noninvasive external marker. *Med Phys* 2003; **30**: 505-13. doi: 10.1118/1.1558675
49. Ford EC, Mageras GS, Yorke E, Ling CC. Respiration-correlated spiral CT: a method of measuring respiratory-induced anatomic motion for radiation treatment planning. *Med Phys* 2003; **30**: 88-97. doi: 10.1118/1.1531177
50. Low DA, Nystrom M, Kalinin E, Parikh P, Dempsey JF, Bradley JD, et al. A method for the reconstruction of four-dimensional synchronized CT scans acquired during free breathing. *Med Phys* 2003; **30**: 1254-63. doi: 10.1118/1.1576230
51. Keall PJ, Starkschall G, Shukla H, Forster KM, Ortiz V, Stevens CW, et al. Acquiring 4D thoracic CT scans using a multislice helical method. *Phys Med Biol* 2004; **49**: 2053-67. doi: 10.1088/0031-9155/49/10/015
52. Rietze E, Chen GT, Doppke KP, Pan T, Choi NC, Willett CG. 4D computed tomography for treatment planning. *Int J Radiat Oncol Biol Phys* 2003; **57**: S232-3. doi: 10.1016/S0360-3016(03)01055-1
53. Ruysscher DD, Sterpin E, Haustermans K, Depuydt T. Tumor movement in proton therapy: solutions and remaining questions: a review. *Cancers* 2015; **7**: 1143-53. doi: 10.3390/cancers7030829
54. Chan TC, Mahmoudzadeh H, Purdie TG. A robust-CVaR optimization approach with 1602 application to breast cancer therapy. *Eur J Oper Res* 2014; **238**: 876-85. doi: 10.1016/j.ejor.2014.04.038
55. Mahmoudzadeh H, Lee J, Chan T C, Purdie TG. Robust optimization methods for cardiac sparing in tangential breast IMRT. *Med Phys* 2015; **42**: 2212-22. doi: 10.1118/1.4916092
56. Meschini G, Vai A, Paganelli Ch, Molinelli S, Fontana G, Pella A, et al. Virtual 4DCT from 4DMRI for the management of respiratory motion in carbon ion therapy of abdominal tumors. *Med Phys* 2019; **47**: 909-16. doi: 10.1002/mp.13992
57. Hugo GD, Rosu M. Advances in 4D radiation therapy for managing respiration: part I – 4D imaging. *Z Med Phys* 2012; **22**: 258-71. doi: 10.1016/j.zemedi.2012.06.009

58. Koerkamp MLG, Vasmel JE, Russell NS, Shaitelman SF, Anandadas CN, Currey A, et al. Optimizing MR-guided radiotherapy for breast cancer patients. *Front Oncol* 2020; **10**: 1107. doi: 10.3389/fonc.2020.01107
59. Stemkens B, Paulson ES, Tijssen RHN. Nuts and bolts of 4D-MRI for radiotherapy. *Phys Med Biol* 2018; **63**: 21TR01. doi: 10.1088/1361-6560/aae56d
60. Cai J, Chang Zh, Wang Zh, Segars WP, Yin FF. Four-dimensional magnetic resonance imaging (4D-MRI) using image-based respiratory surrogate: a feasibility study. *Med Phys* 2011; **38**: 6384-94. doi: 10.1118/1.3658737
61. Hu Y, Caruthers Sh.D, Low DA, Parikh PJ, Mutic S. Respiratory amplitude guided 4-dimensional magnetic resonance imaging. *Int J Radiation Oncol Biol Phys* 2012; **86**: 198-204. doi: 10.1016/j.ijrobp.2012.12.014
62. Oar A, Liney G, Rai R, Deshpande Sh, Pan L, Johnston M, et al. Comparison of four dimensional computed tomography and magnetic resonance imaging in abdominal radiotherapy planning. *Phys Imag Radiat Oncol* 2018; **7**: 70-5. doi: 10.1016/j.phro.2018.09.004
63. Paganelli Ch, Summers P, Bellomi M, Baroni G, Riboldi M. Liver 4DMRI: a retrospective image-based sorting method. *Med Phys* 2015; **42**: 4814-21. doi: 10.1118/1.4927252
64. Glide-Hurst CK, Joshua PK, To D, Hu Y, Kadbi M, Nielsen T, et al. Four dimensional magnetic resonance imaging optimization and implementation for magnetic resonance imaging simulation. *Pract Radiat Oncol* 2015; **5**: 433-42. doi: 10.1016/j.prro.2015.06.006
65. Kron T, Lee Ch, Perera F, Yu E. Evaluation of intra- and inter-fraction motion in breast radiotherapy using electronic portal cine imaging. *Technol Cancer Res Treat* 2004; **3**: 443-9. doi: 10.1177/153303460400300505
66. Hoekstra N, Habraken S, Swaak-Kragten A, Hoogeman M. Intrafraction motion during partial breast irradiation depends on treatment time. *Radiation Oncol* 2021; **159**: 176-82. doi: 10.1016/j.radonc.2021.03.029
67. Murphy MJ, Balter J, Balter S, BenComo JA, Das UJ, Jiang SB, et al. The management of imaging dose during image-guided radiotherapy: Report of the AAPM Task Group 75. *Med Phys* 2007; **34**: 4041-63. doi: 10.1118/1.2775667
68. Weismann Ch, Mayr Ch, Egger H, Auer A. Breast sonography – 2D, 3D, 4D ultrasound or elastography? *Breast Care* 2011; **6**: 98-103. doi: 10.1159/000327504
69. Huang Q, Zeng Zh. A review on real-time 3D ultrasound imaging technology. *Biomed Res Int* 2017; **2017**: 1-20. doi: 10.1155/2017/6027029
70. Acar Ph, Battle L, Dulac Y, Peyre M, Dubourdieu H, Hascoet S, et al. Real-time three-dimensional fetal echocardiography using a new transabdominal xMATRIX array transducer. *Arch Cardiovasc Dis* 2014; **107**: 4-9. doi: 10.1016/j.acvd.2013.10.003
71. Wong Ph, Muanza Th, Reynard E, Robert K, Barker J, Sultanem Kh. Use of three-dimensional ultrasound in the detection of breast tumor bed displacement during radiotherapy. *Int J Radiat Oncol Biol Phys* 2011; **79**: 39-45. doi: 10.1016/j.ijrobp.2009.10.023
72. O'Shea T, Bamber J, Fontanarosa D, van der Meer S, Verhaegen F, Harris E. Review of ultrasound image guidance in external beam radiotherapy part II: intra-fraction motion management and novel applications. *Phys Med Biol* 2016; **61**: R90-137. doi: 10.1088/0031-9155/61/8/R90
73. Korreman SS, Pedersen AN, Nottrup TJ, Specht L, Nystrom H. Breathing adapted radiotherapy for breast cancer: comparison of free-breathing gating with the breath-hold technique. *Radiation Oncol* 2005; **76**: 311-8. doi: 10.1016/j.radonc.2005.07.009
74. Zagar TM, Kaidar-Person O, Tang X, Jones EE, Matney J, Das SK, et al. Utility of deep inspiration breath-hold for left-sided breast radiation therapy in preventing early cardiac perfusion defects: a prospective study. *Int J Radiat Oncol Biol Phys* 2017; **97**: 903-9. doi: 10.1016/j.ijrobp.2016.12.017
75. Macrie BD, Donnelly ED, Hayes JP, Gopalakrishnan M, Philip RT, Reczek J, et al. A cost-effective technique for cardiac sparing with deep inspiration-breath hold (DIBH). *Phys Med* 2015; **31**: 733-7. doi: 10.1016/j.ejmp.2015.06.006
76. Bergom C, Currey A, Desai N, Tai A, Strauss JB. Deep inspiration breath hold: techniques and advantages for cardiac sparing during breast cancer irradiation. *Front Oncol* 2018; **8**: 87. doi: 10.3389/fonc.2018.00087
77. Wong JW, Sharpe MB, Jaffray DA, Kini VR, Robertson JM, Stromberg JS, et al. The use of active breathing control ABC to reduce margin for breathing motion. *Int J Radiat Oncol Biol Phys* 1999; **4**: 911-9. doi: 10.1016/S0360-3016(99)00056-5
78. Remouchamps V, Letts N, Vicini FA, Sharpe MB, Kestin LL, Chen PY, et al. Initial clinical experience with deep inspiration breath-hold using an active breathing control (ABC) device in the treatment of patients with left-sided breast cancer using external beam irradiation. *Int J Radiat Oncol Biol Phys* 2003; **56**: 704-15. doi: 10.1016/S0360-3016(03)00010-5
79. Bartlett FR, Colgan RM, Carr K, Donovan EM, McNair HA, Locke I, et al. The UK Heart Spare Study: randomized evaluation of voluntary deep-inspiration breath-hold in women undergoing breast radiotherapy. *Radiation Oncol* 2013; **108**: 242-7. doi: 10.1016/j.radonc.2013.04.021
80. Holt E, Mantel A, Cokelek M, MBIostat MT, Jassal S, Law M, et al. Volumetric arc therapy: a viable option for right-sided breast with comprehensive regional nodal irradiation in conjunction with deep inspiration breath hold. *J Med Imag and Radiat Sci* 2021; **52**: 223-37. doi: 10.1016/j.jmir.2021.02.007
81. Zhang W, Li R, You D, Su Y, Dong W, Ma Z. Dosimetry and feasibility studies of volumetric modulated arc therapy with deep inspiration breath-hold using optical surface management system for left-Sided breast cancer patients. *Front Oncol* 2020; **10**: 1711. doi: 10.3389/fonc.2020.01711
82. Fassi A, Ivaldi GB, de Fatis PT, Liotta M, Meaglia I, Porcu P, et al. Target position reproducibility in left breast irradiation with deep inspiration breath-hold using multiple optical surface control points. *J Appl Clin Med Phys* 2018; **19**: 35-43. doi: 10.1002/acm2.12321
83. Betgen A, Alderliesten T, Sonke J-J, van Vliet-Vroegindewij C, Bartelink H, Remeijer P. Assessment of set-up variability during deep inspiration breath-hold radiotherapy for breast cancer patients by 3D-surface imaging. *Radiation Oncol* 2013; **106**: 225-30. doi: 10.1016/j.radonc.2012.12.016
84. Borst GR, Sonke JJ, den Hollander S, Betgen A, Remeijer P, van Giersbergen A, et al. Clinical results of image-guided deep inspiration breath hold breast irradiation. *Int J Radiat Oncol Biol Phys* 2010; **78**: 1345-51. doi: 10.1016/j.ijrobp.2009.10.006
85. Yoganathan SA, Maria Das KJ, Agarwal A, Kumar S. Magnitude, impact and management of respiration-induced target motion in radiotherapy treatment: a comprehensive review. *J Med Phys* 2017; **42**: 101-15. doi: 10.4103/jmp.JMP_22_17
86. Keall PJ, Kini VR, Vedam SS, Mohan R. Motion adaptive x-ray therapy: a feasibility study. *Phys Med Biol* 2001; **46**: 1-10. doi: 10.1088/0031-9155/46/1/301
87. Giraud P, Djadi-Prat J, Morelle M, Pourel N, Durdux C, Carrie C, et al. Contribution of respiratory gating techniques for optimization of breast cancer radiotherapy. *Cancer Invest* 2012; **30**: 323-30. doi: 10.3109/07357907.2012.657818
88. Berbeco RI, Nishioka S, Shirato H, Chen GT, Jiang SB. Residual motion of lung tumors in gated radiotherapy with external respiratory motion gates. *Phys Med Biol* 2005; **50**: 3655-67. doi: 10.1088/0031-9155/50/16/001
89. Vedam SS, Keall PJ, Kini V, Mohan R. Determining parameters for respiration gated radiotherapy. *Med Phys* 2001; **28**: 2139-46. doi: 10.1118/1.1406524
90. Gagliardi G, Lax I, Soderstrom S, Gyenes G, Rutqvist LE. Prediction of excess risk of long-term cardiac mortality after radiotherapy of stage I breast cancer. *Radiat Oncol* 1998; **46**: 63-71. doi: 10.1016/S0167-8140(97)00167-9
91. Laaksoma M, Sarudis S, Rossi M, Lehtonen T, Pehkonen J, Remes J, et al. AlignRT® and Catalyst™ in whole-breast radiotherapy with DIBH: is IGRT still needed? *J Appl Clin Med Phys* 2019; **20**: 97-104. doi: 10.1002/acm2.12553
92. Lozza L, Fariselli L, Sandri M, Rampa M, Pinzi V, De Santis MC, et al. Partial breast irradiation with CyberKnife after breast conserving surgery: a pilot study in early breast cancer. *Radiat Oncol* 2018; **13**: 49. doi: 10.1186/s13014-018-0991-4
93. Leonard CE, Tallhammer M, Johnson T, Hunter K, Howell K, Kercher J, et al. Clinical experience with image-guided radiotherapy in an accelerated partial breast intensity-modulated radiotherapy protocol. *Int J Radiat Oncol Biol Phys* 2010; **76**: 528-34. doi: 10.1016/j.ijrobp.2009.02.001
94. Bourland JD. *Image-guided radiation therapy*. 1st edition. New York: CRC Press; 2020.
95. Thomsen MS, Harrov U, Fledelius W, Poulsen PR. Inter- and intra-fraction geometric errors in daily image-guided radiotherapy of free-breathing breast cancer patients measured with continuous portal imaging. *Acta Oncologica* 2014; **53**: 802-8. doi: 10.3109/0284186X.2014.905700

96. Hijal T, Founier-Bidoz N, Castro-Pena P, Kirova YM, Zefkili S, Bollet MA, et al. Simultaneous integrated boost in breast conservative treatment of cancer: a dosimetric comparison of helical tomotherapy and three-dimensional conformal radiotherapy. *Radiother Oncol* 2010; **94**: 300-6. doi: 10.1016/j.radonc.2009.12.043
97. Hlavka A, Vanasek J, Odrzaka K, Stuk J, Dolezel M, Ulyrch V, et al. Tumor bed radiotherapy in women following breast conserving surgery for breast cancer-safety margin with/without image guidance. *Oncol Lett* 2018; **15**: 6009-14. doi: 10.3892/ol.2018.8083
98. Fast MF, Nill S, Bedford JL, Oelfke U. Dynamic tumor tracking using the Elekta Agility MLC. *Med Phys* 2014; **41**: 111719. doi: 10.1118/1.4899175
99. Lemanski C, Thariat J, Ampil FL, Bose S, Vock J, Davis R, et al. Image-guided radiotherapy for cardiac sparing in patients with left-sided breast cancer. *Front Oncol* 2014; **4**: 1-5. doi: 10.3389/fonc.2014.00257
100. Uhl M, Sterzing F, Habl G, Schubert K, Hof H, Debus J, et al. Breast cancer and funnel chest. Comparing helical tomotherapy and three-dimensional conformal radiotherapy with regard to the shape of pectus excavatum. *Strahlenther Onkol* 2012; **188**: 127-35. doi: 10.1007/s00066-011-0022-y
101. Cherry P, Duxbury A. *Practical radiotherapy physics and equipment*, 2nd edition. New York: John Wiley & Sons; 2009.
102. Latifi K, Pritz J, Zhang GG, Moros EG, Harris EER. Fiducial-based image-guided radiotherapy for whole breast irradiation. *J Radiat Oncol* 2013; **2**: 185-90. doi: 10.1007/s13566-013-0102-y
103. Gupta T, Narayan CA. Image-guided radiation therapy: physician's perspectives. *J Med Phys* 2012; **37**: 174-82. doi: 10.4103/0971-6203.103602
104. Yang JN, Mackie TR, Reckwerdt P, Deasy JO, Thomadsen BR. An investigation of tomotherapy beam delivery. *Med Phys* 1997; **24**: 425-36. doi: 10.1118/1.597909
105. Yu CX, Jaffray DA, Wong JW. The effects of intrafraction organ motion on the delivery of dynamic intensity modulation. *Phys Med Biol* 1998; **43**: 91-104. doi: 10.1088/0031-9155/43/1/006
106. Shirato H, Oita M, Fujita K, Watanabe Y, Miyasaka K. Feasibility of synchronization of real-time tumor-tracking radiotherapy and intensity-modulated radiotherapy from viewpoint of excessive dose from fluoroscopy. *Int J Radiat Oncol Biol Phys* 2004; **60**: 335-41. doi: 10.1016/j.ijrobp.2004.04.028
107. Wiant DB, Wentworth S, Maurer JM, Vanderstraeten CL, Terrell JA, Sintay BJ. Surface imaging-based analysis of intrafraction motion for breast radiotherapy patients. *J App Clin Med Phys* 2014; **15**: 147-59. doi: 10.1120/jacmp.v15i6.4957
108. Hamming VC, Visser C, Batin E, McDermott LN, Busz DM, Both S, et al. Evaluation of a 3D surface imaging system for deep inspiration breath-hold patient positioning and intra-fraction monitoring. *Radiat Oncol* 2019; **14**: 125. doi: 10.1186/s13014-019-1329-6
109. Reitz D, Walter F, Schönecker S, Freislederer P, Pazos M, Niyazi M, et al. Stability and reproducibility of 6013 deep inspiration breath-holds in left-sided breast Cancer. *Radiat Oncol* 2020; **15**: 121. doi: 10.1186/s13014-020-01572-w
110. Donovan EM, Castellano I, Eagle S, Harris E. Clinical implementation of kilovoltage cone beam CT for the verification of sequential and integrated photon boost treatments for breast cancer patients. *Br J Radiol* 2012; **85**: e1051-e7. doi: 10.1259/bjr/28845176
111. Liu WS, Wang BW, Tzeng YD, Tsai MH, Pan CP. The role of 4-dimensional cone beam computerized tomography in breast cancer radiation therapy preliminary report. *Int J Radiat Oncol Biol Phys* 2016; **96**: e23. doi: 10.1016/j.ijrobp.2016.06.6
112. Ozhasoglu C, Murphy MJ. Issues in respiratory motion compensation during external-beam radiotherapy. *Int J Radiat Oncol Biol Phys* 2002; **52**: 1389-99. doi: 10.1016/s0360-3016(01)02789-4
113. Sharp GC, Jiang SB, Shimizu S, Shirato H. Prediction of respiratory tumour motion for real-time image-guided radiotherapy. *Phys Med Biol* 2004; **49**: 425-40. doi: 10.1088/0031-9155/49/3/006
114. Stegman LD, Beal KP, Hunt MA, Fornier MN, McCormick B. Long-term clinical outcomes of whole-breast irradiation delivered in the prone position. *Int J Radiat Oncol Biol Phys* 2007; **68**: 73-81. doi: 10.1016/j.ijrobp.2006.11.054
115. Lymberis SC, deWynngaert JK, Parhar P, Chhabra AM, Fenton-Kerimian M, Chang J, et al. Prospective assessment of optimal individual position (prone versus supine) for breast radiotherapy: volumetric and dosimetric correlations in 100 patients. *Int J Radiat Oncol Biol Phys* 2012; **84**: 902-9. doi: 10.1016/j.ijrobp.2012.01.040
116. Morrow NV, Stepaniak C, White J, Wilson F, Li XA. Intra- and interfraction variations for prone breast irradiation: an indication for image-guided radiotherapy. *Int J Radiat Oncol Biol Phys* 2007; **69**: 910-7. doi: 10.1016/j.ijrobp.2007.06.056
117. Veldeman L, Schiettecatte K, De Sutter C, Monten C, Greveling A. The 2-year cosmetic outcome of a randomized trial comparing prone and supine whole-breast irradiation in large-breasted women. *Int J Radiat Oncol Biol Phys* 2016; **95**: 1210-7. doi: 10.1016/j.ijrobp.2016.03.003
118. Piruzan E, Vosoughi N, Mahani H. Development and validation of an optimal GATE model for double scattering proton beam delivery. *J Instrum* 2021; **16**: 02022. doi: 10.1088/1748-0221/16/02/P02022
119. Galland-Girodet S, Pashtan IM, MacDonald S, Ancukiewicz M, Hirsch AE, Kachnic LA, et al. Long-term cosmetic outcomes and toxicities of proton beam therapy compared to photon-based 3-dimensional conformal accelerated partial breast irradiation: a phase 1 trial. *Int J Radiat Oncol Biol Phys* 2014; **90**: 493-500. doi: 10.1016/j.ijrobp.2014.04.008
120. Habermehl D, Henkner K, Ecker S, Jakel O, Debus J, Combs SE, et al. Evaluation of different fiducial markers for image-guided radiotherapy and particle therapy. *J Radiat Res* 2013; **54**: i61-8. doi: 10.1093/jrr/rrt071
121. Landry G, Hua C. Current state and future applications of radiological image guidance for particle therapy. *Med Phys* 2018; **45**: e1086-95. doi: 10.1002/mp.12744
122. Steidl P, Haberer T, Durante M, Bert C. Gating delays for two respiratory motion sensors in scanned particle radiation therapy. *Phys Med Biol* 2013; **58**: N295-302. doi: 10.1088/0031-9155/58/21/n295
123. Kubiak T. Particle therapy of moving targets—the strategies for tumour motion monitoring and moving targets irradiation. *Br J Radiol* 2016; **89**: 20150275. doi: 10.1259/bjr.20150275
124. Flejmer AM, Edvardsson A, Dohlmar F, Josefsson D, Nilsson M, Witt Nyström P, et al. Respiratory gating for proton beam scanning versus photon 3D-CRT for breast cancer radiotherapy. *Acta Oncol* 2016; **55**: 577-83. doi: 10.3109/0284186X.2015.1120883
125. von Siebenthal M, Szekeley G, Gamper U, Boesiger P, Lomax A, Cattin Ph. 4D MR imaging of respiratory organ motion and its variability. *Phys Med Biol* 2007; **52**: 1547-64. doi: 10.1088/0031-9155/52/6/001
126. Patel SA, Lu HM, Nyamwanda JA, Jimenez RB, Taghian AG, MacDonald SM, et al. Postmastectomy radiation therapy technique and cardiopulmonary sparing: a dosimetric comparative analysis between photons and protons with free breathing versus deep inspiration breath hold. *Pract Radiat Oncol* 2017; **7**: e377-84. doi: 10.1016/j.proro.2017.06.006
127. Mondal D, Jhawar SR, Millevoi R, Haffty BG, Parikh RR. Proton versus photon breath-hold radiation for left-sided breast cancer after breast-conserving surgery: a dosimetric comparison. *Int J Part Ther* 2020; **7**: 24-33. doi: 10.14338/IJPT-20-00026.1
128. MacKay RI. Image guidance for proton therapy. *Clin Oncol* 2018; **30**: 293-8. doi: 10.1016/j.clon.2018.02.004
129. Corradini S, Alongi F, Andratschke N, Belka C, Boldrini L, Cellini F, et al. MR-guidance in clinical reality: current treatment challenges and future perspectives. *Radiat Oncol* 2019; **14**: 92. doi: 10.1186/s13014-019-1308-y
130. Oborn BM, Dowdell S, Metcalfe PE, Crozier S, Mohan R, Keall PJ. Future of medical physics: real-time MRI-guided proton therapy. *Med Phys* 2017; **44**: e77-e90. doi: 10.1002/mp.12371
131. Acharya S, Fischer-Valuck BW, Mazur TR, Curcuru A, Sona K, Kashani R, et al. Magnetic resonance image guided radiation therapy for external beam accelerated partial-breast irradiation: evaluation of delivered dose and intrafractional cavity motion. *Int J Radiat Oncol Biol Phys* 2016; **96**: 785-92. doi: 10.1016/j.ijrobp.2016.08.006
132. Nachbar M, Mönnich D, Boeke S, Gani C, Weidner N, Heinrich V, et al. Partial breast irradiation with the 1.5 T MR-linac: first patient treatment and analysis of electron return and stream effects. *Radiother Oncol* 2020; **145**: 30-5. doi: 10.1016/j.radonc.2019.11.025
133. Koerkamp MLG, Vasmel JE, Russell NS, Shaitelman SF, Anandadas CN, Currey A, et al. Optimizing MR-guided radiotherapy for breast cancer patients. *Front Oncol* 2020; **10**: 1-13. doi: 10.3389/fonc.2020.01107

134. van Heijst TC, den Hartogh MD, Lagendijk JJ, van den Bongard HJ, van Asselen B. MR-guided breast radiotherapy: feasibility and magnetic-field impact on skin dose. *Phys Med Biol* 2013; **58**: 5917-30. doi:10.1088/0031-9155/58/17/5917
135. Sahiner B, Pezeshk A, Hadjiiski LM, Wang X, Drukker K, Cha KH, et al. Deep learning in medical imaging and radiation therapy. *Med Phys* 2018; **46**: e1-e36. doi: 10.1002/mp.13264
136. Wang C, Zhu X, Hong JC, Zheng D. Artificial intelligence in radiotherapy treatment planning: present and future. *Technol Cancer Res Treat* 2019; **18**: 1-11. doi: 10.1177/1533033819873922
137. Chen L, Liang X, Shen C, Jiang S, Wang J. Synthetic CT generation from CBCT images via deep learning. *Med Phys* 2020; **47**: 1115-25. doi: 10.1002/mp.13978
138. Hickman SE, Baxter GC, Gilbert FJ. Adoption of artificial intelligence in breast imaging: evaluation, ethical constraints and limitations. *Br J Cancer* 2021; **125**: 15-22. doi: 10.1038/s41416-021-01333-w
139. Hayton PM, Brad M, Smith SM, Moore N. A non-rigid registration algorithm for dynamic breast MR images. *Artif Intell* 1999; **114**: 125-56. doi: 10.1016/S0004-3702(99)00073-9
140. Sechopoulos I, Teuwena J, Mann R. Artificial intelligence for breast cancer detection in mammography and digital breast tomosynthesis: state of the art. *Semin Cancer Biol* 2021; **72**: 214-25. doi: 10.1016/j.semcancer.2020.06.002
141. Zenklusen SM, Pedroni E, Meer D. A study on repainting strategies for treating moderately moving targets with proton pencil beam scanning at the new Gantry 2 at PSI. *Phys Med Biol* 2010; **55**: 5103-21. doi: 10.1088/0031-9155/55/17/014
142. Seco J, Robertson D, Trofimov A, Paganetti H. Breathing interplay effects during proton beam scanning: simulation and statistical analysis. *Phys Med Biol* 2009; **54**: N283-94. doi: 10.1088/0031-9155/54/14/N01
143. Phillips MH, Pedroni E, Blattmann H, Boehringer T, Coray A, Scheib S. Effects of respiratory motion on dose uniformity with a charged particle scanning method. *Med Phys Biol* 1992; **37**: 223-34. doi: 10.1088/0031-9155/37/1/016
144. Rietzel E, Bert CH. Respiratory motion management in particle therapy. *Med Phys* 2010; **37**: 449-60. doi: 10.1118/1.3250856
145. Unkelbach J, Alber M, Bangert M, Bokrantz R, Chan TCY, Deasy JO, et al. Robust radiotherapy planning. *Phys Med Biol* 2018; **63**: 22TR02. doi: 10.1088/1361-6560/aae659
146. Byrne M, Hu Y, Archibald-Heeren B. Evaluation of RayStation robust optimization for superficial target coverage with setup variation in breast IMRT. *Australas Phys Eng Sci Med* 2016; **39**: 705-16. doi: 10.1007/s13246-016-0466-6
147. Dunlop A, Colgan R, Kirby A, Ranger A, Blasiak-Wal I. Evaluation of organ motion-based robust optimisation for VMAT planning for breast and internal mammary chain radiotherapy. *Clin Transl Radiat Oncol* 2019; **16**: 60-6. doi: 10.1016/j.ctro.2019.04.004
148. Liang X, Mailhot Vega RB, Li Z, Zheng D, Mendenhall N, Bradley JA. Dosimetric consequences of image guidance techniques on robust optimized intensity-modulated proton therapy for treatment of breast cancer. *Radiat Oncol* 2020; **15**: 47. doi: 10.1186/s13014-020-01495-6
149. Wilson JD, Hammond EM, Higgins GS, Petersson K. Ultra high dose rate (FLASH) radiotherapy: silver bullet or fool's gold? *Front Oncol* 2020; **9**: 1563. doi: 10.3389/fonc.2019.01563
150. Symonds P, Jones GDD. FLASH radiotherapy: the next technological advance in radiation therapy? *Clin Oncol* 2019; **31**: 405-6. doi: 10.1016/j.clon.2019.05.011
151. Bourhis J, Sozzi WJ, Gonçalves Jorge P, Gaide O, Bailat C, Duclos F, et al. Treatment of a first patient with FLASH-radiotherapy. *Radiother Oncol* 2019; **139**: 18-22. doi: 10.1016/j.radonc.2019.06.019