








## REVIEW ARTICLE

# A systematic review of the histopathologic survey on skin biopsies in patients with Corona Virus Disease 2019 (COVID-19) who developed virus or drug-related mucocutaneous manifestations

Niloufar Najar Nobari<sup>1</sup>  | Farnoosh Seirafianpour<sup>2</sup>  |  
Milad Dodangeh<sup>2</sup>  | Afsaneh Sadeghzadeh-Bazargan<sup>1</sup>  | Elham Behrangi<sup>1</sup>  |  
Samaneh Mozafarpour<sup>3</sup>  | Azadeh Goodarzi<sup>1</sup> 

<sup>1</sup>Department of Dermatology, Rasool Akram Medical Complex, Iran University of Medical Sciences (IUMS), Tehran, Iran

<sup>2</sup>Student Research Committee, School of Medicine, Iran University of Medical Sciences, Tehran, Iran

<sup>3</sup>Department of Dermatology, Skin Disease and Leishmaniasis Research Center, Isfahan University of Medical Sciences, Isfahan, Iran

## Correspondence

Azadeh Goodarzi, Niayesh Street, Sattarkhan Avenue, Rasool Akram Medical Complex, Tehran, Iran.

Emails: goodarzi.a@iums.ac.ir and azadeh\_goodarzi1984@yahoo.com

## Abstract

The mucocutaneous manifestations of Corona Virus Disease 2019 (COVID-19) logically may reflect systemic visceral involvements. These findings are visible and easy to approach like biopsies for exact histopathologic evaluations. This systematic review was conducted to collect the mucocutaneous histopathologic data of COVID-19 patients for future investigations and interpretations. The COVID-19 dermatology resource of the Centre of Evidence-Based Dermatology (CEBD) at the University of Nottingham, PubMed, Scopus, Google Scholar and Medscape was searched for relevant English articles published by June 3, 2020. This review included 31 articles, involving 459 patients. The common primary virus-related mucocutaneous manifestations are easy to approach in the course of COVID-19. The authors of this study supposed dermatopathological findings as the predictors of the nature of potential systemic involvements and outcomes of COVID-19. Scrutinizing these findings can help with adopting more effective therapeutic and management strategies; nevertheless, this review found the severity and time of onset of symptoms not to be associated with the laboratory and histopathological findings. Deterioration of clinical conditions and laboratory tests was also not related to the histopathological findings. It is recommended that meta-analyses be conducted in the future to detail on these data for having more comprehensive and better conclusion.

## KEYWORDS

biopsy, coronavirus, COVID-19, cutaneous, dermatology, histopathology, mucocutaneous, pathology, SARS-CoV-2, skin, systematic review

Niloufar Najar Nobari and Farnoosh Seirafianpour are co-first authors in this article.

**Abbreviations:** ARDS, Acute Respiratory Distress Syndrome; CEBD, Centre of Evidence-Based Dermatology; COVID-19, Corona Virus Disease 2019; RBC, Red Blood Cell.

© 2021 John Wiley & Sons A/S. Published by John Wiley & Sons Ltd.

## 1 | INTRODUCTION

COVID-19 has just appeared in the world and has caused various symptoms in patients. These symptoms include skin manifestations. These skin symptoms may be caused by viruses or drug reactions taken by the patient during the illness. COVID-19 was found to cause storms in viral-host immune interactions and affect the skin and visceral compartments. Mucocutaneous manifestations can reflect pathologic events such as internal organ involvements during infection with SARS-CoV-2 as in the case of many other systemic disorders. As in the case of other viral disorders, SARS-CoV-2 can frequently cause morbilliform, exanthematous, maculopapular or urticarial eruption, which is quite expectable in adults,<sup>1-8</sup> infants and children.<sup>9,10</sup> The other skin manifestations included dermatitis herpetiformis, varicella-like exanthem, pityriasis rosea and petechiae<sup>11-14</sup> as well as mucosal involvements such as aphthous ulcers or conjunctivitis.<sup>1,15</sup> The abnormal primary cutaneous manifestations in viral disorders frequently reported in COVID-19 patients include "COVID toes" as acral vasculopathic rashes that clinically resemble chilblains or perniosis,<sup>16-19</sup> acral and digital ischaemia,<sup>20-22</sup> papulosquamous eruption,<sup>23</sup> petechiae<sup>24</sup> and livedo reticularis.<sup>25</sup> These manifestations suggest a coronavirus pathomechanism that differs from that of similar respiratory-associated viruses, as this virus is not limited to few organs and the virus-related consequences can involve almost all vital organs. The potentially exclusive skin manifestations of COVID-19 such as thrombotic vasculopathy or vasculitis<sup>19-22</sup> can involve visceral tissues and cause acute respiratory distress syndrome (ARDS) and organ failure. Also, the drugs used to treat COVID-19 could have several side effects, such as mucocutaneous drug reactions; morbilliform/exanthematous maculopapular rashes, urticarial eruptions and AGEP are most types of skin drug reactions that are usually managed by steroids during few days.<sup>26</sup> Hydroxychloroquine and lopinavir/ritonavir are the most prevalent used drugs with the highest skin adverse reaction.<sup>26</sup> So, mucocutaneous drug reactions should be considered in any prescription treatment.

Therefore, skin biopsies play a key role in better understanding the events during COVID-19. Despite its great value, the skin biopsy cannot be performed in all COVID-19 patients with the primary cutaneous eruption.<sup>27</sup>

Mucocutaneous eruptions can help clinically predict the main histopathologic patterns of the rashes, not in all patients with SARS-CoV-2. Broadening knowledge about mucocutaneous manifestations in COVID-19 patients is crucial given the reported skin rashes in approximately 20% of these patients before, during or after their infection.<sup>20</sup> The histopathologic features of the cutaneous manifestations can predict the nature of systemic involvements and COVID-19 outcomes. The early detection of these symptoms can also help early diagnose COVID-19 and increase the survival rate.

This systematic review was conducted to determine the correlations of clinical manifestations with courses of COVID-19 and skin eruption in patients with COVID-19 and primary skin eruptions by

collecting their biopsies and histopathologic data. This study was intended to collect previous studies in this field to gain a clearer understanding of general and individual pathologic pictures during the infection. This systematic review was performed according to the PRISMA (Preferred Reporting Items for Systematic Reviews and Meta-Analyses) statement. And, the PICO of this study was as follows: Population: humans with COVID-19, Intervention and comparator: Histopathologic evaluations and skin biopsy of COVID-19 patients who had primary cutaneous and mucosal eruptions, Outcomes: Early recognition of COVID-19 patients to better treatment of COVID-19 patients.

## 2 | ELIGIBILITY CRITERIA

The inclusion criteria comprised all English articles on primary cutaneous and mucosal eruptions induced by COVID-19 in patients undergoing histopathologic evaluations and skin biopsy. The population-intervention-comparator-outcomes-study design (PICOS) framework was used to identify eligible cases in this systematic review. Details of the criteria established a priori were as follows: Population: humans with COVID-19, (there were no restrictions on age, gender or other demographics), Intervention and comparator: Histopathologic evaluations and skin biopsy of COVID-19 patients who had primary cutaneous and mucosal eruptions, Outcomes: Early recognition of COVID-19 patients to better treatment of COVID-19 patients.

Exclusion criteria were reviews, animal studies, COVID-19 articles without mucocutaneous manifestations, COVID-19 articles with mucocutaneous manifestation without a histopathological biopsy.

## 3 | DATABASES AND SEARCH STRATEGY

PubMed, Scopus, Google Scholar, Medscape and the COVID-19 dermatology resource of the CEBD at the University of Nottingham (<https://www.nottingham.ac.uk/>), that is the link of skin manifestations of coronavirus, were searched for the articles published by June 3, 2020 using the following terms: "COVID-19" OR "severe acute respiratory syndrome coronavirus 2" AND "Skin " OR "Mucosa" OR "Cutaneous" OR "Skin Manifestations" OR "Dermatology" OR "Pathology" OR "Histopathology" OR "Histopathologic" OR "Histology" OR "Biopsy."

## 4 | DATA EXTRACTION PROCESS

Endnote® X9 (Clarivate Analytics, Philadelphia, USA) was used for study screening and data extraction. Reviewers assigned each study to the inclusion and exclusion groups. They read the titles and abstracts, and if doubted, have evaluated the full text. Then they read the full text for the inclusion process. Disagreement situations regarding the inclusion process resolved through dialogue,

and no necessity for a third-party involvement occurred. In Figure 1, PRISMA flow diagram was shown.

Finally, the interpretation of data is the experts' interpretation, which is achieved through discussion with each other. The experts were professors of dermatology and dermatopathology who have published numerous articles on COVID-19 and have worked together for many years.

## 5 | DATA EXTRACTION

Reviewers extracted data, filled a pre-designed spreadsheet containing the following information for each study: the article title, Case characteristics, COVID-19 signs and symptoms, Laboratory tests, COVID-19 PCR, Cutaneous manifestations, Cutaneous symptoms, Distribution, Time of onset the cutaneous symptoms, New drugs during previous 2 weeks, Time of resolution of the skin symptoms and the result of the Skin biopsy.

## 6 | QUALITY ASSESSMENT

MD and FS used two risk assessment tools for the studies that include in this study. The first risk bias assessment tool used in this study was the Risk of Bias in Non-randomized Studies of Interventions (ROBINS-I),<sup>28</sup> which is a list of seven domains. The first two domains of ROBINS-1 are about the selection of participants. The third

domain is about classification. The other four domains address issues after the start of interventions: biases due to deviations from intended interventions, missing data, measurement of outcomes and selection of the reported result. The second tool that we used for the methodological quality and synthesis of the case reports and case series was a new bias assessment tool that was suggested by Murad et al.<sup>29</sup>

The bias assessment tool has four domains of Selection, Ascertainment, Causality and Reporting. The tool also has eight questions that each question has one score. MD and FS separately examined 31 articles that were included in the systematic review study. Disagreement situations regarding the inclusion process resolved through dialogue and no necessity for a third-party involvement occurred.

## 7 | STUDY SELECTION

Out of 248 articles screened based on the inclusion criteria, 49 were found eligible and their titles and abstracts reviewed by two dermatologists. 31 articles, including 459 patients, were ultimately selected and their full texts investigated for the sake of data entry in the systematic review. A study by Carreras-Presas, Carmen et al, entitled "Oral vesiculobullous lesions associated with SARS-CoV-2 infection" and by Angelo Valerio Marzano et al, entitled "Varicella-like exanthem as a specific COVID-19-associated skin manifestation: multicenter case series of 22 patients," which included the data of

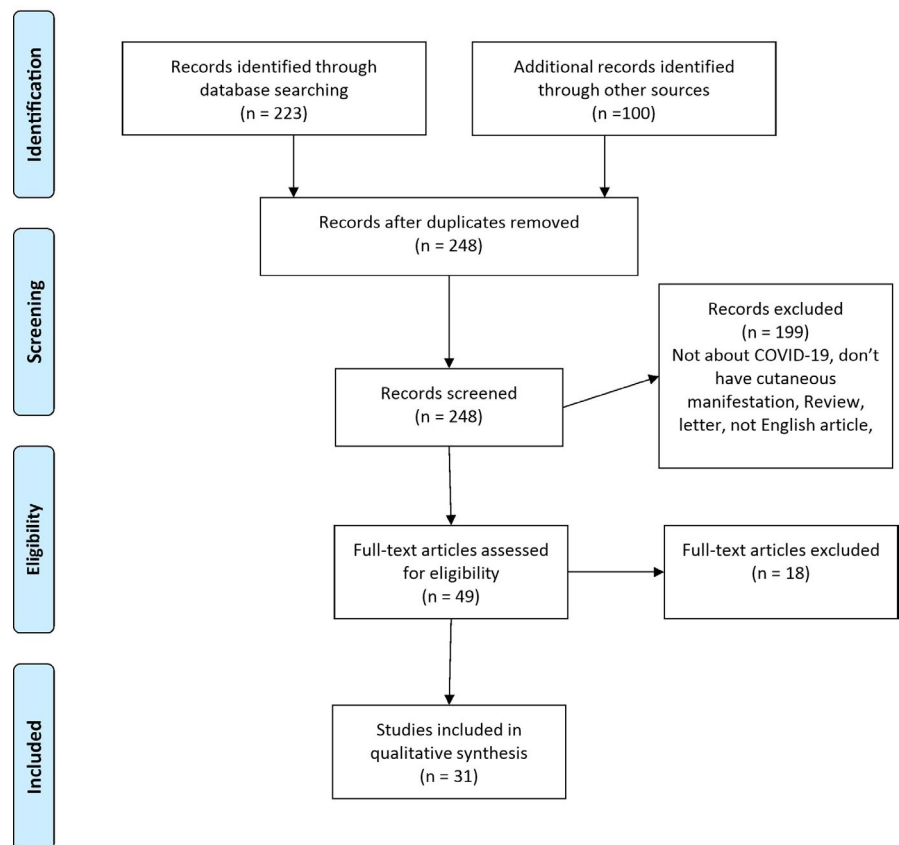

FIGURE 1 PRISMA flow diagram

TABLE 1 Histopathologic findings in COVID-19 patients with mucocutaneous manifestations

Reference	Title	Case characteristics	COVID-19 signs and symptoms	Lab tests	COVID-19 PCR	Cutaneous manifestations
1	A clinicopathological study of 8 patients with COVID-19 pneumonia and a late-onset exanthema	58-year-old male	NM	Lymphopenia, neutrophilia, eosinophilia elevated D-dimer and CRP and liver enzymes	Positive	Coalescent, erythematous-violaceous, maculopapules
		84-year-old female	NM	Lymphopenia and elevated D-dimer and CRP	Negative	Coalescent erythematous, maculopapules
		82-year-old female	NM	Lymphopenia and elevated D-dimer and CRP	Positive	Ill-defined erythematous patches
		68-year-old female	NM	Lymphopenia and elevated D-dimer and C-reactive protein	Positive	Ill-defined erythematous patches
		51-year-old male	NM	Lymphopenia and elevated D-dimer and CRP	Positive	Coalescent erythematous macules
		88-year-old male	NM	Lymphopenia and elevated D-dimer and CRP	Positive	Coalescent erythematous maculopapules
		69-year-old female	NM	Lymphopenia and elevated D-dimer and CRP	Positive	Coalescent erythematous maculopapules, pustules, desquamation
		78-year-old male	NM	Lymphopenia and elevated D-dimer and CRP	Positive	Ill-defined erythematous patches
2	Acral cutaneous lesions in the Time of COVID-19	14 cases: 11 children and 3 young adults, 6 males and 8 females	Only in three cases cough and fever preceded the onset of the lesions 3 weeks before	Normal	Negative	Acral eruption of erythematous-violaceous papules and macules, with possible bullous evolution, or digital swelling. Two children developed erythematous-papular targetoid lesions on the hands and elbows after few days
3	Acral purpuric lesions (Erythema multiforme type) associated with thrombotic vasculopathy in a child during the COVID-19 pandemic	12-year-old boy	None	Normal	Negative	Haemorrhagic purpuric eruption and vesicular blisters

Cutaneous symptoms	Distribution	Time of onset the cutaneous symptoms (Compared to other symptoms)	New drugs during previous 2 weeks	Time of the lesion resolution	Skin biopsy
NM	Generalized	29 days after	None	12 days	Subcorneal pustules, spongiosis, papillary oedema, dense perivascular and interstitial neutrophilic infiltrate with moderate presence of eosinophils, erythrocyte extravasation, fibrin thrombi, melanophages
NM	Trunk, flexures	12 days after	Hydroxychloroquine, lopinavir/ritonavir, ceftriaxone	11 days	Subcorneal pustules, spongiosis, papillary oedema, moderate perivascular and interstitial neutrophilic infiltrate with discrete presence of eosinophils, erythrocyte extravasation, focal fibrin thrombi
NM	Trunk, flexures	29 days after	Fosfomycin	16 days ongoing	Intraepidermal pustules, spongiosis, discrete perivascular and interstitial neutrophilic infiltrate with scarce presence of eosinophils
NM	Trunk, flexures	28 days after	Metamizole, linezolid, piperacillin-tazobactam, amiodarone	9 days	Subcorneal pustules, spongiosis, papillary oedema, discrete perivascular and interstitial neutrophilic infiltrate with scarce presence of eosinophils
NM	Trunk, proximal extremities	29 days after	None	10 days	Focal spongiosis, exocytosis of neutrophils, discrete, perivascular and interstitial neutrophilic infiltrate with discrete presence of eosinophils, focal fibrin thrombi, focal basal layer vacuolar degeneration
NM	Trunk, extremities, face,	31 days after	Furosemide	12 days	Subcorneal pustules, spongiosis, presence of necrotic keratinocytes, papillary oedema, discrete perivascular and interstitial neutrophilic infiltrate with scarce presence of eosinophils, melanophages
NM	Trunk, flexures, face face	33 days after	None	15 days ongoing	Subcorneal pustules, spongiosis, papillary oedema, moderate perivascular and interstitial neutrophilic infiltrate with discrete presence of eosinophils
NM	Trunk	30 days after	Piperacillin-tazobactam, meropenem, linezolid	8 days ongoing	Spongiosis, discrete perivascular and interstitial neutrophilic infiltrate with scarce presence of eosinophils
Mild pruritus	8 cases on the feet, 4 cases on the hand, and 2 cases on both sites	3 weeks before in three cases	None	14–28 days	Acral lesions: diffuse dense lymphoid infiltrate of the superficial and deep dermis, as well as hypodermis, with a prevalent perivascular pattern, and signs of endothelial activation, targetoid lesions of the elbows: mild superficial perivascular dermatitis.
Pruritus	Heels of both feet	4 days after	None	NM	Partial epidermal necrosis and perivascular lymphoid infiltrate in superficial and deep dermis. In addition, some capillaries in papillary dermis showed images of microthrombi, with extravasation of red blood cells. Vasculitic changes were present in relation to the lymphoid component but not in the thrombotic one.

(Continues)

TABLE 1 (Continued)

Reference	Title	Case characteristics	COVID-19 signs and symptoms	Lab tests	COVID-19 PCR	Cutaneous manifestations
4	Acro-ischæmia in hospitalized COVID-19 patients	Three cases	Atypical bilateral pneumonia	Elevated D-dimer in all patients, elevated fibrinogen in two patients	Positive	Rounded reddish-purple plaques, measuring between 0.5–1 cm, sharply defined, with no retiform borders
5	Cutaneous lesions in a patient with COVID-19: are they related?	57-year-old female	Fever (39°C) lasting for 4 days, and dry cough	NM	Positive	Diffuse fixed erythematous blanching maculopapular lesion with burning sensation over the palms
6	Chilblains is a common cutaneous finding during the COVID-19 pandemic: a retrospective nationwide study from France	277 patients, 129 men and 130 women	Fever ( $n = 48$ ), Respiratory symptoms ( $n = 44$ ), Anosmia/ageusia ( $n = 18$ ), Digestive symptoms ( $n = 16$ ) in total 103 patients	NM	25 cases were positive	Morbiliform lesions ( $n = 25$ ), Acral lesions ( $n = 142$ ), Chilblains ( $n = 106$ ), Dyshidrosis-like ( $n = 20$ ), other ( $n = 16$ ), Vesicular lesions ( $n = 41$ ): Vesicles/Varicella-like, Acral dyshidrosis-like, Livedo reticularis ( $n = 4$ ), Urticarial lesions ( $n = 26$ ), Petechial lesions ( $n = 7$ ), eczema-like, angiomatous, annular lesions ( $n = 41$ )
7	Chilblains in children in the setting of COVID-19 pandemic	22 cases, 13 men and 9 women	Mild respiratory symptoms (cough, rhinorrhea) ( $n = 9$ ), gastrointestinal complaints (abdominal pain and diarrhoea) ( $n = 2$ )	Coagulation studies ( $n = 18$ ), haemogram ( $n = 10$ ), serum chemistry ( $n = 4$ ), lupus anticoagulant ( $n = 1$ ) was normal. D-dimer level ( $n = 16$ ) was elevated in one case.	Positive in one case	Erythematous to purpuric macules and violaceous swellings, dark ischaemic areas with superficial blisters, concomitant erythema multiforme in 4 cases
8	Chilblain-like lesions in children following suspected COVID-19 infection	: 11-year-old girl	Intermittent fever	Blood tests were normal	Negative	Erythematous and dusky 5–15 mm plaques
9	Clinical and histopathological study of skin dermatoses in patients affected by COVID-19 infection in the Northern part of Italy	A hospitalized patient  old male	Fever, sore throat, and cough  Fever, sore throat, and cough	NM  NM	NM  NM	Exanthema  Papular erythematous exanthema

Cutaneous symptoms	Distribution	Time of onset the cutaneous symptoms (Compared to other symptoms)	New drugs during previous 2 weeks	Time of the lesion resolution	Skin biopsy
NM	Toes, soles	At the same time	NM	14 days	Ischaemic necrosis affecting the epidermis and dermis with signs of re-epithelialization with no evidence of vasculitis or microthrombi
NM	Limbs and trunk	2 days before	Paracetamol	9 days	Slight spongiosis, basal cell vacuolation and mild perivascular lymphocytic infiltrate (c). PCR on whole-skin biopsy specimen was negative for SARS-CoV-2.
NM NM	Trunk, limbs, face, Feet, Hands, Diffuse, Acral	NM	NM	NM	Biopsy of 3 chilblain-like lesions showed a lichenoid dermatitis with a perivascular and eccrine mononuclear infiltrate, and vascular microthrombi in 2 cases.
Pruritus (n = 9), pain or tenderness (n = 7)	Toes, feet, fingers and hands	1 to 28 days before	Oral analgesics, oral antihistamines. For associated erythema multiforme: Topical corticosteroids and a short course of oral steroids	3–5 weeks after their onset	Acral lesions (4 from the feet, 2 from the toes) in 6 patients: superficial and deep angiocentric and eccrinotropic lymphocytic infiltrate, papillary dermal oedema, vacuolar degeneration of the basal layer and lymphocytic exocytosis to the epidermis and acrosyringia, lymphocytic vasculopathy, mild dermal and perieccrine mucinosis, lymphocytic eccrine hidradenitis, vascular ectasia, red cell extravasation and focal thrombosis in papillary and reticular dermis capillaries
Pain, swelling	Left foot and toes	20 days before	NM	Until now	Dense lymphocytic perivascular cuffing and periadnexal infiltration, vasculitis in small- to medium-sized vessels with endothelial cell swelling and red blood cell extravasation, fibrin thrombus in superficial capillary vessels
NM	Trunk and limbs	NM	Same time	NM	Perivascular spongiotic dermatitis with exocytosis along with a large nest of Langerhans cells and a dense perivascular lymphocytic infiltration eosinophilic rich around the swollen blood vessels with extravasated erythrocytes
NM	Trunk	NM	Same time	NM	oedematous dermis with many eosinophils, Cuffs of lymphocytes around blood vessels in a lymphocytic vasculitis histopathological pattern were observed

(Continues)

TABLE 1 (Continued)

Reference	Title	Case characteristics	COVID-19 signs and symptoms	Lab tests	COVID-19 PCR	Cutaneous manifestations
10	Cutaneous Clinico-Pathological Findings in Three COVID-19-Positive Patients Observed in the Metropolitan Area of Milan, Italy	59-year-old female	Bilateral interstitial pneumonia	Elevated CRP	Positive	Widespread erythematous macules
		89-year-old female	Fever and cough	A mild increase in fibrinogen and transaminases	Positive	Exanthem
		57-year-old male	Fever, headache, cough and arthralgia	NM	Positive	Widespread pruritic eruption of erythematous macules and papules
11	Clustered Cases of Acral Perniosis: Clinical Features, Histopathology and Relationship to COVID-19	6 cases; 3 boys and 3 girls (under 18 years old)	Rhinorrhea, congestion, sore throat and fever (n = 2)	Normal	Negative	Violaceous macules and dusky, purpuric plaques, superficial bullae and focal haemorrhagic crust and livedo reticularis (reticulated erythema)
12	Complement associated microvascular injury and thrombosis in the pathogenesis of severe COVID-19 infection: A report of five cases	32 years old male	Fever and cough and dyspnoea, acute respiratory failure	Elevated D-dimer, INR, CH50, C3, C4	NM	Retiform purpura with extensive surrounding inflammation
		66-year-old female	Fever, cough, diarrhoea, chest pain	Thrombocytopenia, elevated D-dimer	NM	Dusky purpuric patches
		40-year-old female	Dry cough, fever, myalgia, diarrhoea, and progressive dyspnoea	Elevated D-dimer and INR	Positive	Purpuric reticulated eruptions consistent with livedo racemosa



Cutaneous symptoms	Distribution	Time of onset the cutaneous symptoms (Compared to other symptoms)	New drugs during previous 2 weeks	Time of the lesion resolution	Skin biopsy
None	Arms, trunk and lower limbs	Three days after admission	Lopinavir-ritonavir, heparin and levofloxacin	5 days	Superficial perivascular dermatitis with slight lymphocytic exocytosis, small thrombus in a vessel of mid dermis. Swollen thrombosed vessels with neutrophils, eosinophils and nuclear debris were patchy distributed in the dermis.
NM	Trunk and arms	NM	Ceftriaxone and azithromycin	8 days	Superficial and deep perivascular dermatitis with cuffs of lymphocytes surrounding blood vessels in a vasculitic pattern, extravasated red blood cells from damaged vessels in the mid dermis
NM	Widespread	2 days after systemic symptoms	Levofloxacin and hydroxychloroquine	10 days	Superficial perivascular vesicular dermatitis, focal acantholytic suprabasal clefts, dyskeratotic and ballooning herpes-like keratinocytes, patchy band-like infiltration with occasional necrotic keratinocytes and minimal lymphocytic satellitosis. In the dermis, the vessels were swollen, with dense lymphocyte infiltration, mixed with rare eosinophils. Within the epidermis, a nest of Langerhans cells was also observed.
Pruritus, tenderness and swelling	Toes, heels, soles and feet and flexor surfaces of the forearms and hands	NM	NM	NM	Superficial and deep lymphocytic infiltrate that also abuts the junctional zone, with vacuolar change and purpura, haemorrhagic parakeratosis in the stratum corneum. Dense infiltration of perivascular and perieccrine and intramural lymphocytes intramural lymphocytes, no evidence of thrombosis in the vessels. Direct immunofluorescence was negative
Mentioned	Buttocks	4 days after intubation	Hydroxychloroquine, azithromycin, remdesivir	NM	Thrombogenic vasculopathy accompanied by extensive necrosis of the epidermis and adnexal structures, including the eccrine coil, interstitial and perivascular neutrophilia with prominent leukocytoclasia, extensive deposition of C5b-9 within the microvasculature
NM	Palms and soles bilaterally	1 day after intubation	Hydroxychloroquine, enoxaparin	NM	Superficial vascular ectasia and an occlusive arterial thrombus within the deeper reticular dermis in the absence of inflammation. Extensive vascular deposits of C5b-9, C3d and C4d. A biopsy of normal-appearing deltoid skin also showed conspicuous microvascular deposits of C5b-9.
NM	Chest, legs and arms	NM	NM	NM	Modest perivascular lymphocytic infiltrate in the superficial dermis along with deeper-seated small thrombi within rare venules of the deep dermis, no vasculitis. Significant vascular deposits of C5b-9 and C4d. A biopsy of normal deltoid skin showed microvascular deposits of C5b-9 throughout the dermis.

(Continues)

TABLE 1 (Continued)

Reference	Title	Case characteristics	COVID-19 signs and symptoms	Lab tests	COVID-19 PCR	Cutaneous manifestations
13	Dermatologic findings in two patients with COVID-19	60-year-old male	Low-grade fever, myalgia, fatigue and a mild cough	NM	Positive	Scattered erythematous maculescoalescing into papules. One week after recovery of systemic symptoms, small round purpuric macules were seen in the formerly involved areas
14	Digitate Papulosquamous Eruption Associated with Severe Acute Respiratory Syndrome Coronavirus2 Infection	An elderly patient	Fatigue, fever and dyspnoea	NM	Positive	Squamous and erythematous papules and patches
15	Erythema multiforme-like eruption in patients with COVID-19 infection: clinical and histological findings	4 females	NM	Elevated CRP and D-dimer, Decreased lymphocyte count	NM	Erythematoviolaceous patches with a dusky centre, and a pseudovesicle in the middle, palatal macules and petechiae
16	Cutaneous manifestations in COVID-19: a first perspective. Safety concerns of clinical images and skin biopsies	32-years-old female	NM	NM	NM	Urticiform rash
17	Coronavirus (COVID-19) infection-induced chilblains: a case report with histopathological findings	23-year-old male	Low-grade fever and a dry cough	All lab tests were normal	Positive	Violaceous and infiltrated plaques

Cutaneous symptoms	Distribution	Time of onset the cutaneous symptoms (Compared to other symptoms)	New drugs during previous 2 weeks	Time of the lesion resolution	Skin biopsy
None	Back, flanks, groyne, lower extremities	3 days before	NM	NM	Mild perivascular infiltrate of predominantly mononuclear cells surrounding the superficial blood vessels. The epidermis showed scattered foci of hydropic changes along with minimal acanthosis, slight spongiosis and foci of parakeratosis.
NM	Trunk and thighs, upper arms, shoulders	One day after hospital admission	NM	7 days	Foci of spongiosis with focal parakeratosis in the epidermis and a few rounded spongiotic vesicles containing aggregates of lymphocytes and Langerhans cells, moderate lymphohistiocytic infiltrate was present in the superficial dermis and papillary dermal oedema.
NM	Upper trunk, face, limbs, oral mucosa	19.5 days after	Systemic corticosteroids	2–3 weeks	Normal basket-weave stratum corneum, and mild to moderate spongiosis in epidermis, dilated vessels filled with neutrophils, extravasation of red blood cells, and lymphocytic perivascular and interstitial infiltrate in the dermis. Basal vacuolar changes with interface dermatitis and lymphocytic exocytosis.
NM	NM	6 days after the onset of other symptoms	Hydroxychloroquine, azithromycin and oral antihistamines	5 days	Perivascular infiltrate of lymphocytes, some eosinophils and upper dermal oedema
Painful	Toes and lateral feet	3 days before	NM	NM	Superficial and deep lichenoid, perivascular and perieccrine infiltrate of lymphocytes with occasional plasma cells, vacuolar alteration along the basal layer of the epidermis with scattered singly necrotic (apoptotic) keratinocytes in the superficial layers of the epidermis. The basement membrane zone was smudged with papillary dermal fibrin. The infiltrate was dense and lichenoid in the papillary and superficial reticular dermis, and the deeper dermis had a tightly cuffed, perivascular and perieccrine distribution. Some nuclear debris was present, but no neutrophils were identified. The venules surrounded by the lymphoplasmacytic infiltrate had plump endothelial cells. Notably no intraluminal fibrin thrombi were identified, and no fibrin was identified within venule walls. Direct immunofluorescence was negative.

(Continues)

TABLE 1 (Continued)

Reference	Title	Case characteristics	COVID-19 signs and symptoms	Lab tests	COVID-19 PCR	Cutaneous manifestations
18	A late-onset widespread skin rash in a previous COVID-19 infected patient: viral or multidrug effect?	47-year-old male	Syncope	Leukocytosis	Positive	Multiple, raised erythematous wheals, alone or in cluster, some of them with central purple hyperpigmentation
19	Histologic features of long-lasting chilblain-like lesions in a paediatric COVID-19 patient	16-year-old boy	Dysgeusia and mild diarrhoea	Normal	Positive	Erythematooedematous, partially eroded, macules and plaques
20	Novel outbreak of acral lesions in times of COVID-19: A description of 74 cases from a tertiary university hospital in Spain	74 patients, 42 men and 32 women	Cough Fever Asthenia, myalgia Diarrhoea, nausea, vomiting Dyspnoea Anosmia, ageusia	NM	NM	Erythematous papules (76.4%), Purpuric macules (40.54%), Both (16.21%), Erosion (10.8%), Swelling (16.21%)
21	Petechial Skin Rash Associated with Severe Acute Respiratory Syndrome Coronavirus 2 Infection	48-year-old male	Fever, pleuritic chest pain and shortness of breath	Lymphopenia, elevated level of CRP and D-dimer	Positive	Confluent erythematous macules, papules and petechiae
22	Acute urticaria with pyrexia as the first manifestations of a COVID-19 infection	60-year-old female	Fever and dry cough	Mild lymphopenia and increased liver enzymes (SGOT, SGPT, LDH, GGT three times normal)	NM	Urticarial eruption
23	SARS-CoV-2 infection presenting as a febrile rash	39-year-old male	High grade fever	Normal	Positive	Erythematous and oedematous non-pruritic annular fixed plaques
24	Skin manifestations of COVID-19	68-year-old male	NM	NM	NM	Morbiliform rash, purpura, ulcerated, purpuric plaque with retiform livedoid borders

Cutaneous symptoms	Distribution	Time of onset the cutaneous symptoms (Compared to other symptoms)	New drugs during previous 2 weeks	Time of the lesion resolution	Skin biopsy
Pruritus	Head, trunk and upper arms	4 days after hospitalization	Ceftriaxone, lopinavir/ritonavir, hydroxychloroquine, enoxaparin, intravenous steroid and antihistamine agent	7 days	Orthokeratotic hyperkeratosis, spongiosis, focal vacuolar degeneration of basal keratinocytes and focal lymphocytic exocytosis. Slight inflammatory lymphomononuclear infiltrate of superficial dermis with minimal perivascular neutrophilic component was observed, with occasional aspects of vessel wall damage.
Asymptomatic	Dorsal aspects of the finger and toe	20 days before	NM	Several weeks after the first symptoms	Oedema of the papillary dermis, superficial and deep lymphocytic infiltrate in a perivascular and strong perieccrine pattern; no signs of endothelial damage.
Pruritus (32.4%) Pain (27%)	Hands and Feet	NM	NM	NM	Lymphocytic perivascular and perieccrine infiltrate with no vascular occlusion or intravascular thrombi. Direct immunofluorescence study was negative.
Pruritus	Buttocks, popliteal fossae, proximal thighs, abdomen	3 days after	Hydroxychloroquine, lopinavir-ritonavir and azithromycin, loratadine and topical steroid	5 days	Superficial perivascular lymphocytic infiltrate with abundant red cell extravasation and focal papillary oedema, along with focal parakeratosis and isolated dyskeratotic cells. No features of thrombotic vasculopathy
NM	Anterior and posterior trunk	5 days after	None	NM	Slight vacuolar-type interface dermatitis with occasional necrotic keratinocytes. No eosinophils were encountered. These histological alterations were compatible with an erythema multiforme-like pattern
None	NM	Concomitant with fever	Hydroxychloroquine	One week after symptoms	Superficial perivascular infiltrate of lymphocytes without eosinophils, papillary dermal oedema, subtle epidermal spongiosis, mild lymphocyte exocytosis, lichenoid and vacuolar interface dermatitis with occasional dyskeratotic keratinocytes in the basal layer, no virally induced cytopathic alterations or intranuclear inclusions, negative DIF
NM	Trunk, acral, buttocks	NM	NM	NM	Groups of apoptotic keratinocytes in the epidermis, suggestive of a viral exanthem and thrombotic vasculopathy

(Continues)

TABLE 1 (Continued)

Reference	Title	Case characteristics	COVID-19 signs and symptoms	Lab tests	COVID-19 PCR	Cutaneous manifestations
25	Cutaneous small-vessel vasculitis secondary to COVID-19 infection: A case report	83-year-old female	Sore throat, malaise and nausea one month ago	Elevated level of CRP, and LDH	PCR was negative but serological qualitative rapid testing for SARS-COV-2 was positive for IgM and IgG antibodies	Purple palpable papules and serohaematic blisters
26	Thrombotic occlusive vasculopathy in skin biopsy from a livedoid lesion of a COVID-19 patient	61-year-old male	Severe bilateral pneumonia complicated with diabetic ketoacidosis	Increased fibrinogen and D-dimer levels and leucopenia	Negative	Livedoid purplish retiform and roundish patches and purple ischaemic sites
27	Unique skin manifestations of COVID-19: Is drug eruption specific to COVID-19?	52-year-old female	Fever, cough, chills, fatigue, and shortness of breath	High white blood cell count with lymphocytopenia and increased neutrophils, high C-reactive protein, and normal LDH	Positive	Well-demarcated infiltrated erythema lesions and erosions
28	Clinical and histological characterization of vesicular COVID-19 rashes: A prospective study in a tertiary care hospital	24 patients, 6 men and 18 women	10 patients (41.7%)	NM	Positive	Diffuse ( $n = 18$ ) small papules, vesicles and pustules, with varying sizes, Although clustered at some points  Localized ( $n = 6$ ) monomorphic vesicles and pustules
29	Histological pattern in Covid-19 induced viral rash	67-year-old female	Progressive dyspnoea and fever	NM	Positive	Erythematous confluent rash, with undefined margins, bleaching

Cutaneous symptoms	Distribution	Time of onset the cutaneous symptoms (Compared to other symptoms)	New drugs during previous 2 weeks	Time of the lesion resolution	Skin biopsy
NM	Lower legs, feet and toes	5 days before	Prednisone	10 days later	Leukocytoclastic vasculitis (LCV) affecting dermal vessels, accompanied by extravasation of red cells, basal epidermal layer necrosis, dermal perivascular neutrophil infiltration and fibrin deposition.
NM	Fingertips and in both, volar and dorsal areas of both feet and hands	Same time	Low molecular weight heparin	17 days	dilated blood vessels In the papillary dermis, most of them filled with hyaline thrombi and few with a mild neutrophilic component surrounding them. In some areas, larger arterial vessels located in the dermohypodermal interface showed focal fibrinoid necrosis surrounded by a scarce neutrophilic infiltrate. Orcein staining demonstrated that the larger vessel was an artery. Sweat gland necrosis, secretory portion of the eccrine sweat coil, with preserved eccrine ducts.
Pruritus	Trunk, limbs and oral mucosa (lips and buccal mucosa)	2 days after	Cefcapene pivoxil hydrochloride hydrate, loxoprofen sodium hydrate, oral prednisolone, ampicillin/sulbactam, clarithromycin, levofloxacin	NM	First biopsy before hospital admission: slight liquefaction with perivascular and periadnexal mixed cell infiltrations from the papillary dermis to the deep subcutaneous tissue. Deep lymphocytic infiltrations are not typical for drug eruptions, second biopsy after admission: interface changes with liquefaction and perivascular mixed cell infiltrations including histiocytes and neutrophils in the papillary dermis
NM	Head, trunk, arm, leg, palms/soles	11.1% before, 16.6% same time, 72.2% 13 day after	Lopinavir/ritonavir (n = 5), hydroxychloroquine (n = 6), and azithromycin (n = 2) (for all patients)	NM	Intraepidermal vesicle containing scattered multinucleated and ballooned keratinocytes, with mild acantholysis. A deeper section of the vesicle reveals more extensive damage, with epidermal detachment and confluent keratinocyte necrosis. The vesicle contains fibrinoid material with acute inflammation.
NM	Trunk	13–14 day after	NM	NM	NM
Pruritus	Neck, trunk, back, and proximal portions of upper and lower limbs	30 days after	Hydroxychloroquine, omeprazole, piperacillin/tazobactam, remdesivir and enoxaparine	NM	Slight superficial perivascular lymphocytic infiltrate, extremely dilated vessel in the papillary and middermis.

(Continues)

TABLE 1 (Continued)

Reference	Title	Case characteristics	COVID-19 signs and symptoms	Lab tests	COVID-19 PCR	Cutaneous manifestations
30	Acute Generalized Exanthematous Pustulosis with Erythema Multiforme-Like lesions in a COVID-19 woman	70-year-old female	Pneumonia	NM	NM	Eruption on an erythematous-oedematous base, with scattered pinhead-sized pustules and scales, targetoid lesions studded with small pustules.
31	Drug-induced vasculitis in a patient with COVID-19	57-year-old female	Nonproductive cough and intermittent	Elevated D-dimer level	Positive	Pink tored maculopapular exanthema

CRP, C-reactive protein; NM, Not mentioned.

skin biopsies and nonspecific viral infection patterns, did not describe microscopic histopathologic features.

## 8 | STUDY CHARACTERISTICS

Details of the 459 patients presented in "Table 1" include their clinical presentation of mucocutaneous involvements and other COVID-19-related signs and symptoms and the histopathologic features of their biopsies.<sup>19,23,24,27,30-56</sup> Of the 459 patients in this study, 215 were male, 221 were female and 23 genders were not reported. Patients' age ranged from two to 100 years old. In a 69-year-old woman of "A clinicopathological study of eight patients with COVID-19 pneumonia and a late-onset exanthema," Coalescent erythematous maculopapules, pustules, desquamation were recorded 33 days after other symptoms, and in the case of "Chilblains in children in the setting of COVID-19 pandemic," skin symptoms were recorded 28 days before other symptoms. These two cases are the fastest and latest skin symptoms in the 459 cases studied in this systematic review.

## 9 | RISK OF BIAS AND APPLICABILITY

The study mostly had a high/unclear risk of bias in each domain. In the selection section, most case report studies that include in the systematic review have few cases, and it does not provide scoring capability in this section. But on the other hand, in the report section, the vast majority of studies had good results. And they got a good score.

In general, the risk of bias of articles was generally unclear. So, more research and article in this field will help to have better conclusions.

## 10 | RESULTS OF INDIVIDUAL STUDIES

Based on studies, atypical features were reported in the histopathologic examinations of the patients with morbilliform or exanthematous rashes.<sup>57</sup> The histopathological similarity between viral and drug-induced exanthems lies in observing superficial vacuolar interface lichenoid dermatitis and superficial perivascular lymphocyte-rich infiltrates without epidermal changes except for mild spongiosis in both cases. Although dyskeratosis is more in favour of the drugs, it was reported in COVID-19 induced morbilliform eruption.<sup>57</sup> Morbilliform eruption in COVID-19 patients with ballooning multinucleated cells and dyskeratotic cells can therefore mimic eczema herpeticum or Grover's disease.<sup>27</sup> Purpuric maculopapular and vesicular rashes also suggest spongiotic dermatitis and dense perivascular lympho eosinophilic infiltrates, swollen blood vessels, RBC extravasation, exocytosis in inflammatory cells and a large nest of Langerhans cells.<sup>27</sup> Moreover, lymphocytic cuffs around blood vessels and lymphocytic vasculitis were reported in papular erythematous exanthema.<sup>27</sup> In addition, histopathologic examinations revealed intravascular microthrombosis and superficial perivascular spongiotic dermatitis with intraepidermal nests of Langerhans cells in severe macular haemorrhagic eruptions.<sup>27</sup> The virus interactions with immune-induced histopathologic changes can therefore cause these cytopathic effects and create unique features in skin biopsies.

The findings obtained from the skin biopsies are as follows:

- Similar histopathologic findings, including maculopapular, purpuric, urticarial and Gianotti-like exanthems, as lymphocytic perivascular and eosinophilic infiltrates and papillary dermal oedema.<sup>58</sup>
- Pauci-inflammatory thrombotic vasculopathy with extensive epidermal and adnexal necrosis, for example, eccrine gland



Cutaneous symptoms	Distribution	Time of onset the cutaneous symptoms (Compared to other symptoms)	New drugs during previous 2 weeks	Time of the lesion resolution	Skin biopsy
NM	Face, trunk and upper limbs, buttocks, thighs and legs	3 days after	Lopinavir/ritonavir and hydroxychloroquine, oral prednisone	NM	Subcorneal pustule with mild focal acanthosis and spongiosis, neutrophilic exocytosis, sparse keratinocyte necrosis, and a perivascular lymphocytic infiltrate with rare neutrophils and eosinophils, consistent with AGEP
Pruritic and painful	Trunk and extremities	2 days before	Amoxicillin, ibuprofen and metamizole, intravenous bolus of prednisolone, antihistamines	9 days	Vasculitis

coils, significant interstitial and perivascular neutrophilic and leukocytoclastic (secondary vasculitis) and purpuric lesions were observed in patients with severe COVID-19 using immunohistochemical staining resulting in C5b-9 deposition in the microvasculature. Alternative, lectin and MBL-associated serine protease pathways were therefore recommended for complement activation, and narsoplimab and eculizumab can be beneficial in the patients.<sup>19</sup>

- Livedoid and necrotic lesions suggested histopathologic alterations such as ketoacidotic coma bullae with necrosis of eccrine sweat glands or eccrine coil sparing the duct, extensive thrombosis and fibrinoid necrosis.<sup>51</sup>
- Superficial perivascular lymphocytic infiltrates with frequent RBC extravasation, papillary dermal oedema, focal parakeratosis and scattered dyskeratotic cells and no evidence of thrombotic vasculopathy were observed in petechiae.<sup>24</sup>
- Pernio/chilblain-like rashes suggested superficial and deep lichenoid and perivascular infiltrates and perieccrine lymphocytic involvements with few plasma cells and scattered single keratinocytes without thrombotic vasculopathy and papillary dermal oedema.<sup>51</sup> Marked papillary dermal oedema was observed in COVID-19 patients with chilblains in contrast to those with chilblain-like lesions.<sup>64</sup> The result of the direct immunofluorescence test was also negative in these lesions.<sup>59</sup>
- Papulosquamous eruption is associated with diffuse mild epidermal spongiosis and spongiotic vesicles; aggregation of lymphocytes and Langerhans cells, mild papillary dermal oedema with dermal lymphohistiocytic infiltrates.<sup>23</sup>

It is thoroughly recommended that further studies be conducted using the coagulation profiles of retiform purpura, cyanosis, skin bullae, livedoid vasculopathy and necrotic skin ulceration.<sup>19,51,57</sup>

In autopsies, usually inflammatory immune-mediated or iatrogenic histologic findings are more prominent than viral cytopathic effects and to somehow comparable with skin biopsies that are the confirmatory data regarding focussing more on the immunomodulatory strategies for disease control.<sup>60,61</sup>

## 11 | DISCUSSION

The multi-organ manifestations of COVID-19 include skin involvements as a major one, which is caused by inflammation and vascular damage in most cases. Research suggests skin lesions are mainly caused by viraemia<sup>1,2,8,27,57</sup> and drug-associated reactions,<sup>44,56,62-64</sup> and the occurrence, severity and type of skin lesions are not significantly related to the symptoms, severity and course of COVID-19. They can, however, reflect events in the invisible parts of the body and constitute a diagnostic and predictive tool for previous, concomitant and future consequences, which were discussed in this systematic review. In case of emergence of skin lesions without routine clinical symptoms such as fever and cough, the diagnosis can only be performed based on a positive PCR test or a history of contact with suspected/infected individuals. Furthermore, skin manifestations may occur several weeks after the improvement of clinical symptoms. Skin biopsies should be therefore performed in suspected patients with mucocutaneous manifestations to rule out improbable causes.<sup>1,57</sup> COVID-related specific comorbidities especially its mucocutaneous manifestations and major dermatologic considerations are of among most important hot topics in pandemic area and in the field of dermatology,<sup>65-68</sup> in our best knowledge although up to our search finished there were few systematic reviews about dermatology and COVID-19 but not any relapsed systematic review in the field of dermatopathology and COVID-19, existed.<sup>69-75</sup>

Laboratory tests showed lymphopenia and elevated CRP and D-dimer levels to be the most frequent findings in the patients. The other laboratory findings in peripheral blood counts included leukocytosis, eosinophilia and thrombocytopenia. Slight increases were also observed in liver enzymes and blood fibrinogen levels in some patients, while laboratory findings were normal or unreported in a small group of patients. Moreover, most patients were positive for PCR and only a few were negative.

The most common skin manifestations in the COVID-19 patients, though highly varying, included maculopapular lesions, persistent erythematous plaques and erythematous patches with indistinct margins. Maculopapular lesions and erythematous or purple plaques were reported in the urethra, especially in children and adolescents, sometimes with blood blisters or swollen fingers. Chilblains and dyshidrosis were also reported in the urethra, and thyroid nodules were targeted in children. The other skin findings included morbilliform rashes, livedo reticularis and urticarial, and the skin lesions were associated with burning, itching and pain in some cases.

The skin lesions mostly lay on the upper extremity and end and acral areas, respectively. Generalized involvement of the body, head, face and buttocks was also observed in these patients.

Although the skin lesions mostly emerged several days to one month after the onset of COVID-19, their emergence coincided with the onset of COVID-19 in a small number of patients and preceded it by a few days/months in some others (a few weeks on average).

After the onset of COVID-19 or skin symptoms, the patients were treated with medications such as antihistamines, painkillers, antibiotics, hydroxychloroquine and other antiviral drugs.

Despite the self-healing of most of the skin lesions within 2–3 weeks, they persisted in a small number of patients until later in follow-up periods.

The most frequent histopathological findings included dense perivascular and interstitial neutrophilic infiltrates with the moderate presence of eosinophils, subcorneal pustules, spongiosis, papillary dermal oedema, focal vacuolar degeneration of the basal layer, necrotic keratinocytes, fibrin thrombi, vasculitis and RBC extravasation.

No relationships were observed among the time of onset of symptoms, the severity of symptoms, laboratory findings and histopathological findings in the patients. The pathological findings in the patients with mild clinical manifestations resembled those in the patients with severe skin involvements. It is noteworthy at the time of skin lesions and pathological findings that histological findings in early biopsies at the time of skin lesions show more evidence of spongiosis, nonspecific infiltration around the dermal arteries or subcorneal posture if in prolonged biopsies show more evidence of lichenoid changes associated with vasculitis or vasculopathy. The histopathological findings were not associated with laboratory disorders and deterioration of clinical conditions in the patients. Paying attention to the emergence of unjustified skin lesions during the COVID-19 pandemic is crucial given the occurrence of skin lesions

before the onset of other symptoms of COVID-19 in a large number of patients.

The authors of this study in overall focussed on the disease pathomechanism, the effects of multi-potential drugs on COVID-19<sup>19</sup> and COVID-related specific comorbidities especially its mucocutaneous manifestations and significant dermatologic considerations in the pandemic area.<sup>66–68</sup> In conclusion, the visible skin rashes which about 20% of COVID-19 patients may break out before, during or after their infection are feasible to approach. Gaining more knowledge about the symptoms and the associated pathomechanisms can help increase the survival rate in the patients. Differentiating viraemia from medications as the potential causes of cutaneous manifestations is crucial in managing the patients. Skin lesions can occur from before the onset of the disease to three weeks after. The results of the present review, which was performed to use cutaneous histopathologic findings as predictors of the nature of comorbid systemic involvements and COVID-19 outcomes, are summarized as follows:

- Fever, cough and respiratory symptoms constituted the most frequent clinical manifestations in the COVID patients with skin rashes.
- Laboratory tests showed lymphopenia and elevated CRP and D-dimer levels to be the most frequent findings in the patients.
- The most common skin manifestations in the patients included maculopapular lesions, persistent erythematous plaques and erythematous patches with indistinct margins. The skin lesions mostly lay on the upper extremity and end and acral areas, respectively.
- The lesions emerged in most of the patients several days to one month after the onset of COVID-19 symptoms.
- The medications used for treating the skin lesions mainly included antihistamines, painkillers, antibiotics, hydroxychloroquine and other antiviral drugs, and their majority healed within 2–3 weeks.
- The most frequent histopathological findings included dense perivascular and interstitial neutrophilic infiltrates with moderate presence of eosinophils, subcorneal pustules, spongiosis, papillary dermal oedema, focal vacuolar degeneration of the basal layer, necrotic keratinocytes, fibrin thrombi, vasculitis and RBC extravasation.

No relationships were observed among the time of onset of symptoms, severity of symptoms, laboratory findings and histopathological findings, and deterioration of clinical condition and laboratory tests were not associated with the histopathological findings in the patients. It is recommended that meta-analyses be conducted in the future to clarify these data for having more comprehensive and better conclusion.

Skin biopsy in the cutaneous manifestations of COVID-19 was found essential for investigating their causes and different dimensions of COVID-19. It is recommended that infection of patients with acute cutaneous manifestations with COVID-19 be investigated in areas affected by the pandemic.

In this review, we had several limitations. One of the limitations of this study is just the inclusion of English studies in it, and the

reviews exclusively based on English-language reports are at higher risk of bias. The second limitation of this study is the limitation of numbers of previous studies. For a better conclusion, it is better to publish more researches in this field.

## ACKNOWLEDGEMENTS

The authors would like to express their gratitude to the authorities of Rasool Akram Medical Complex Clinical Research Development Center (RCRDC), Iran University of Medical Sciences, for its technical and editorial assist.

## CONFLICT OF INTEREST

None declared.

## AUTHORS' CONTRIBUTIONS








NNN and AG performed the research; NNN, AG and FS designed, searched and wrote the study; ASB, EB and SM edited the paper; AG, MD and FS revised the paper; MD and FS implemented the quality assessment. AG submitted the paper.

All authors have read and approved the final manuscript and guarantee the accuracy of the manuscript. All members of this research team reviewed the manuscript and data and assume full responsibility for the content.

## DATA AVAILABILITY STATEMENT

Data is available in the text and table. As this paper is a review article.

## ORCID

Niloufar Najar Nobari  <https://orcid.org/0000-0002-4245-1980>  
 Farnoosh Seirafianpour  <https://orcid.org/0000-0003-3794-6206>  
 Milad Dodangeh  <https://orcid.org/0000-0001-6974-7346>  
 Afsaneh Sadeghzadeh-Bazargan  <https://orcid.org/0000-0003-1102-6241>  
 Elham Behrangi  <https://orcid.org/0000-0002-6545-3460>  
 Samaneh Mozafarpour  <https://orcid.org/0000-0001-9417-4295>  
 Azadeh Goodarzi  <https://orcid.org/0000-0002-1249-4429>

## REFERENCES

- Galván Casas C, Catala A, Carretero Hernández G, et al. Classification of the cutaneous manifestations of COVID-19: a rapid prospective nationwide consensus study in Spain with 375 cases. *Br J Dermatol*. 2020;183(1):71-77.
- Mahe A, Birckel E, Krieger S, Merklen C, Bottlaender L. A distinctive skin rash associated with Coronavirus Disease 2019. *J Eur Acad Dermatol Venerol*. 2020;34:e246-e247.
- Hunt M, Koziatek C. A Case of COVID-19 pneumonia in a young male with full body rash as a presenting symptom. *Clin Pract Cases Emerg Med*. 2020;4(2):219-221.
- Najarani DJ. Morbilliform exanthem associated with COVID-19. *JAAD Case Rep*. 2020;6(6):493-494.
- Hoening LJ, Pereira FA. Eruption as a clinical manifestation of COVID-19: Photographs of a patient. *Clin in Dermatol*. 2020;38:502-505.
- Amatore F, Macagno N, Mailhe M, et al. SARS-CoV-2 infection presenting as a febrile rash. *J Eur Acad Dermatol Venerol*. 2020;34(7):e304-e306.
- Henry D, Ackerman M, Sancelme E, Finon A, Esteve E. Urticarial eruption in COVID-19 infection. *J Eur Acad Dermatol Venerol*. 2020;34(6):e244-e245.
- Quintana-Castanedo L, Feito-Rodríguez M, Valero-López I, Chiloeches-Fernández C, Sendagorta-Cudós E, Herranz-Pinto P. Urticarial exanthem as early diagnostic clue for COVID-19 infection. *JAAD Case Rep*. 2020;6(6):498-499.
- Chen Y, Peng H, Wang L, et al. Infants born to mothers with a new coronavirus (COVID-19). *Front Pediatr*. 2020;8:104.
- Morey-Olivé M, Espiau M, Mercadal-Hally M, Lera-Carballo E, García-Patos V. Cutaneous manifestations in the current pandemic of coronavirus infection disease (COVID 2019). *An Pediatr*. 2020;92(6):374-375.
- Marzano AV, Genovese G, Fabbrocini G, et al. Varicella-like exanthem as a specific COVID-19-associated skin manifestation: Multicenter case series of 22 patients. *J Am Acad Dermatol*. 2020;83(1):280-285.
- Genovese G, Colonna C, Marzano AV. Varicella-like exanthem associated with COVID-19 in an 8-year-old girl: a diagnostic clue? *Pediatr Dermatol*. 2020;37(3):435-436.
- Jimenez-Cauhe J, Ortega-Quijano D, Prieto-Barrios M, Moreno-Arrones OM, Fernandez-Nieto D. Reply to "COVID-19 can present with a rash and be mistaken for dengue": petechial rash in a patient with COVID-19 infection. *J Am Acad Dermatol*. 2020;83(2):e141-e142.
- Joob B, Wiwanitkit V. COVID-19 can present with a rash and be mistaken for dengue. *J Am Acad Dermatol*. 2020;82(5):e177.
- Wu P, Liang L, Chen C, Nie S. A child confirmed COVID-19 with only symptoms of conjunctivitis and eyelid dermatitis. *Clin Exp Ophthalmol*. 2020;258(7):1565-1566.
- Alramthan A, Aldaraji W. Two cases of COVID-19 presenting with a clinical picture resembling chilblains: first report from the Middle East. *Clin Exp Ophthalmol*. 2020;45(6):746-748.
- Landa N, Mendieta-Eckert M, Fonda-Pascual P, Aguirre T. Chilblain-like lesions on feet and hands during the COVID-19 pandemic. *Int J Dermatol*. 2020;59(6):739-743.
- Piccolo V, Neri I, Filippeschi C, et al. Chilblain-like lesions during COVID-19 epidemic: a preliminary study on 63 patients. *J Eur Acad Dermatol Venerol*. 2020;34(7):e291-e293.
- Magro C, Mulvey JJ, Berlin D, et al. Complement associated microvascular injury and thrombosis in the pathogenesis of severe COVID-19 infection: a report of five cases. *Transl Res*. 2020;220:1-13.
- Recalcati S, Barbagallo T, Frasin LA, et al. Acral cutaneous lesions in the time of COVID-19. *J Eur Acad Dermatol Venerol*. 2020;34(8):e346-e347.
- Mazzotta F, Troccoli T. Acute acro-ischemia in the child at the time of COVID-19. *Eur J Pediatr Dermatol*. 2020;30(2):71-74.
- Zhang Y, Xiao M, Zhang S, et al. Coagulopathy and antiphospholipid antibodies in patients with Covid-19. *New Engl J Med*. 2020;382(17):e38.
- Sanchez A, Sohler P, Benganem S, et al. Digitate papulosquamous eruption associated with severe acute respiratory syndrome coronavirus 2 infection. *JAMA Dermatol*. 2020;156(7):819-820.
- Diaz-Guimaraens B, Dominguez-Santas M, Suarez-Valle A, et al. Petechial skin rash associated with severe acute respiratory syndrome coronavirus 2 infection. *JAMA Dermatol*. 2020;156:820-822.
- Manalo IF, Smith MK, Cheeley J, Jacobs R. A dermatologic manifestation of COVID-19: transient livedo reticularis. *J Am Acad Dermatol*. 2020;83(2):700.
- Najar Nobari N, Seirafianpour F, Mashayekhi F, Goodarzi A. A systematic review on treatment-related mucocutaneous reactions in COVID-19 patients. *Dermatol Ther*. 2021;34(1):e14662.
- Gianotti R, Zerbi P, Dodiuk-Gad RP. Clinical and histopathological study of skin dermatoses in patients affected by COVID-19 infection in the Northern part of Italy. *J Dermatol Sci*. 2020;98(2):141-143.

28. Sterne JA, Hernán MA, Reeves BC, et al. ROBINS-I: a tool for assessing risk of bias in non-randomised studies of interventions. *Br Med J*. 2016;355:i4919.
29. Murad MH, Sultan S, Haffar S, Bazerbachi F. Methodological quality and synthesis of case series and case reports. *BMJ Evid Based Med*. 2018;23(2):60-63.
30. Herrero-Moyano M, Capusan T, Andreu-Barasoain M, et al. A clinicopathological study of 8 patients with COVID-19 pneumonia and a late-onset exanthema. *J Eur Acad Dermatol Venereol*. 2020;34(9):e460-e464.
31. Recalcati S, Barbagallo T, Frasin LA, et al. Acral cutaneous lesions in the time of COVID-19. *J Eur Acad Dermatol Venereol*. 2020;34(8):e346-e347.
32. García-Gil MF, García García M, Monte Serrano J, Prieto-Torres L, Ara-Martín M. Acral purpuric lesions (erythema multiforme type) associated with thrombotic vasculopathy in a child during the COVID-19 pandemic. *J Eur Acad Dermatol Venereol*. 2020;34(9):e443-e445.
33. Suarez-Valle A, Fernandez-Nieto D, Diaz-Guimaraens B, Dominguez-Santas M, Carretero I, Perez-Garcia B. Acro-ischaemia in hospitalized COVID-19 patients. *J Eur Acad Dermatol Venereol*. 2020;34(9):e455-e457.
34. Ahouach B, Harent S, Ullmer A, et al. Cutaneous lesions in a patient with COVID-19: are they related? *Br J Dermatol*. 2020;183(2):e31.
35. de Masson A, Bouaziz JD, Sulimovic L, et al. Chilblains is a common cutaneous finding during the COVID-19 pandemic: a retrospective nationwide study from France. *J Am Acad Dermatol*. 2020;83(2):667-670.
36. Andina D, Noguera-Morel L, Bascuas-Arribas M, et al. Chilblains in children in the setting of COVID-19 pandemic. *Pediatr Dermatol*. 2020;37(3):406-411.
37. Colonna C, Monzani NA, Rocchi A, Gianotti R, Boggio F, Gelmetti C. Chilblain-like lesions in children following suspected COVID-19 infection. *Pediatr Dermatol*. 2020;37(3):437-440.
38. Gianotti R, Veraldi S, Recalcati S, et al. Cutaneous clinicopathological findings in three COVID-19-positive patients observed in the metropolitan area of Milan, Italy. *Acta Derm Venereol*. 2020;100(8):adv00124.
39. Cordero KM, Reynolds SD, Wattier R, McCalmont TH. Clustered cases of acral pernio: clinical features, histopathology, and relationship to COVID-19. *Pediatric Dermatol*. 2020;37(3):419-423.
40. Rivera-Oyola R, Koschitzky M, Printy R, et al. Dermatologic findings in 2 patients with COVID-19. *JAAD Case Rep*. 2020;6(6):537-539.
41. Jimenez-Cauhe J, Ortega-Quijano D, Carretero-Barrio I, et al. Erythema multiforme-like eruption in patients with COVID-19 infection: clinical and histological findings. *Clin Exp Dermatol*. 2020;45(7):892-895.
42. Recalcati S. Cutaneous manifestations in COVID-19: a first perspective. *J Eur Acad Dermatol Venereol*. 2020;34(5):e212-e213.
43. Kolivras A, Dehavay F, Delplace D, et al. Coronavirus (COVID-19) infection-induced chilblains: a case report with histopathologic findings. *JAAD Case Rep*. 2020;6(6):489-492.
44. Skroza N, Bernardini N, Balduzzi V, et al. A late-onset widespread skin rash in a previous COVID-19-infected patient: viral or multi-drug effect? *J Eur Acad Dermatol Venereol*. 2020;34(9):e438-e439.
45. Locatelli AG, Robustelli Test E, Vezzoli P, et al. Histologic features of long-lasting chilblain-like lesions in a paediatric COVID-19 patient. *J Eur Acad Dermatol Venereol*. 2020;34(8):e365-e368.
46. Saenz Aguirre A, De la Torre Gomar FJ, Rosés-Gibert P, et al. Novel outbreak of acral lesions in times of COVID-19: a description of 74 cases from a tertiary university hospital in Spain. *Clin Expl Dermatol*. 2020;45(8):1065-1067.
47. Van Damme C, Berlingin E, Saussez S, Accaputo O. Acute urticaria with pyrexia as the first manifestations of a COVID-19 infection. *J Eur Acad Dermatol Venereol*. 2020;34(7):e300-e301.
48. Amatore F, Macagno N, Mailhe M, et al. SARS-CoV-2 infection presenting as a febrile rash. *J Eur Acad Dermatol Venereol*. 2020;34(7):e304-e306.
49. Young S, Fernandez AP. Skin manifestations of COVID-19. *Clev Clin J Med*. 2020. <https://doi.org/10.3949/ccjm.87a.ccc031>. Online ahead of print.
50. Mayor-Ibarguren A, Feito-Rodriguez M, Quintana Castanedo L, et al. Cutaneous small vessel vasculitis secondary to COVID-19 infection: a case report. *J Eur Acad Dermatol Venereol*. 2020;34(10):e541-e542.
51. Llamas-Velasco M, Muñoz-Hernández P, Lázaro-González J, et al. Thrombotic occlusive vasculopathy in a skin biopsy from a livedoid lesion of a patient with COVID-19. *Br J Dermatol*. 2020;183(3):591-593.
52. Sakaida T, Tanimoto I, Matsubara A, Nakamura M, Morita A. Unique skin manifestations of COVID-19: is drug eruption specific to COVID-19? *J Dermatol Sci*. 2020;99(1):62-64.
53. Fernandez-Nieto D, Ortega-Quijano D, Jimenez-Cauhe J, et al. Clinical and histological characterization of vesicular COVID-19 rashes: a prospective study in a tertiary care hospital. *Clin Exp Dermatol*. 2020;45(7):872-875.
54. Zengarini C, Orioni G, Cascavilla A, et al. Histological pattern in COVID-19-induced viral rash. *J Eur Acad Dermatol Venereol*. 2020;34(9):e453-e454.
55. Robustelli Test E, Vezzoli P, Carugno A, et al. Acute generalized exanthematous pustulosis with erythema multiforme-like lesions in a COVID-19 woman. *J Eur Acad Dermatol Venereol*. 2020;34(9):e457-e459.
56. Vanegas Ramirez A, Efe D, Fischer M. Drug-induced vasculitis in a patient with COVID-19. *J Eur Acad Dermatol Venereol*. 2020;34(8):e361-e362.
57. Young S, Fernandez AP. Skin manifestations of COVID-19. *Clev Clin J Med*. 2020. Online ahead of print.
58. Estébanez A, Pérez-Santiago L, Silva E, Guillen-Climent S, García-Vázquez A, Ramón MD. Cutaneous manifestations in COVID-19: a new contribution. *J Eur Acad Dermatol Venereol*. 2020;34:e250-e251.
59. Gianotti R, Recalcati S, Fantini F, et al. Histopathological study of a broad spectrum of skin dermatoses in patients affected or highly suspected of infection by COVID-19 in the Northern Part of Italy: analysis of the many faces of the viral-induced skin diseases in previous and new reported cases. *Am J dermatopathol*. 2020;42(8):564-570.
60. Hanley B, Lucas SB, Youd E, Swift B, Osborn M. Autopsy in suspected COVID-19 cases. *J Clin Pathol*. 2020;73(5):239-242.
61. Xu Z, Shi L, Wang Y, et al. Pathological findings of COVID-19 associated with acute respiratory distress syndrome. *Lancet Respir Med*. 2020;8(4):420-422.
62. Robustelli Test E, Vezzoli P, Carugno A, et al. Acute generalized exanthematous pustulosis with erythema multiforme-like lesions induced by Hydroxychloroquine in a woman with coronavirus disease 2019 (COVID-19). *J Eur Acad Dermatol Venereol*. 2019;2020:e457-e459.
63. Türsen Ü, Türsen B, Lotti T. Cutaneous side-effects of the potential COVID-19 drugs. *Dermatol Ther*. 2020;33(4):e13476.
64. Litaïem N, Hajlaoui K, Karray M, Slouma M, Zeglaoui F. Acute generalized exanthematous pustulosis after COVID-19 treatment with hydroxychloroquine. *Dermatol Ther*. 2020;33(4):e13565.
65. Seirafianpour F, Mozafarpour S, Fattahi N, Sadeghzadeh-Bazargan A, Hanifiha M, Goodarzi A. Treatment of COVID-19 with pentoxifylline: Could it be a potential adjuvant therapy? *Dermatol Ther*. 2020;33(4):e13733.
66. Seirafianpour F, Sodagar S, Pour Mohammad A, et al. Cutaneous manifestations and considerations in COVID-19 pandemic: a systematic review. *Dermatol Ther*. 2020;33:e13986.

67. Nobari NN, Goodarzi A. Patients with specific skin disorders who are affected by COVID-19: what do experiences say about management strategies? A systematic review. *Dermatol Ther.* 2020;33:e13867.
68. Mohamadi MM, Goodarzi A, Aryannejad A, et al. Geriatric challenges in the new coronavirus disease-19 (COVID-19) pandemic: a systematic review. *Med J Islam Repub Iran.* 2020;34(1):841-848.
69. Kooranifar S, Sadeghipour A, Riahi T, Goodarzi A, Tabrizi S, Davoody N. Histopathologic survey on lung necropsy specimens of 15 patients who died from COVID-19: a large study from Iran with a high rate of anthracosis. *Med J Islam Repub Iran.* 2021;35(1):481-490.
70. Mohamadi M, Fattahi N, Goodarzi A, et al. A comprehensive review on COVID-19 infection and comorbidities of various organs. *Acta Med Iran.* 2021;59(1):4-14.
71. Najar Nobari N, Montazer F, Seirafianpour F, Nikkhah F, Aryanian Z, Goodarzi Z. Histopathologic changes and cellular events of organs systems in COVID-19. *J Cell Mol Anesth.* 2021;6(1):81-88.
72. Atefi NS, Behrangi E, Mozafarpour S, Seirafianpour F, Peighambari S, Goodarzi A. N-acetylcysteine and coronavirus disease 2019: May it work as a beneficial preventive and adjuvant therapy? A comprehensive review study. *J Res Med Sci.* 2020;25:109.
73. Sadeghzadeh-Bazargan A, Behrangi E, Goodarzi A. Systemic retinoids in the COVID-19 era – are they helpful, safe, or harmful? A comprehensive systematized review. *Iran. J Dermatol.* 2020; 23(Suppl. 1 (COVID-19)):9-12.
74. Sadeghzadeh-Bazargan A, Behrangi E, Goodarzi A. Cytokine storm and probable role of immunoregulatory drugs in COVID-19: a comprehensive review. *Iranian. J Dermatol.* 2020;23(Suppl:1 (COVID-19)):13-18.
75. Sadeghzadeh-Bazargan A, Rezaei M, Najar Nobari N, Mozafarpour S, Goodarzi A. Skin manifestations as potential symptoms of diffuse vascular injury in critical COVID-19 patients. *J Cutan Pathol.* 2021. <https://doi.org/10.1111/cup.14059>. Online ahead of print.

**How to cite this article:** Najar Nobari N, Seirafianpour F, Dodangeh M, et al. A systematic review of the histopathologic survey on skin biopsies in patients with Corona Virus Disease 2019 (COVID-19) who developed virus or drug-related mucocutaneous manifestations. *Exp Dermatol.* 2021;30:1233–1253. <https://doi.org/10.1111/exd.14384>