



Incorporating PSMA-Targeting Theranostics Into Personalized Prostate Cancer Treatment: a Multidisciplinary Perspective

Thomas S. C. Ng¹, Xin Gao², Keyan Salari³, Dimitar V. Zlatev³, Pedram Heidari¹ and Sophia C. Kamran^{4*}

¹ Division of Nuclear Medicine and Molecular Imaging, Department of Radiology, Massachusetts General Hospital, Harvard Medical School, Boston, MA, United States, ² Division of Hematology and Oncology, Department of Medicine, Massachusetts General Hospital, Harvard Medical School, Boston, MA, United States, ³ Department of Urology, Massachusetts General Hospital, Harvard Medical School, Boston, MA, United States, ⁴ Department of Radiation Oncology, Massachusetts General Hospital, Harvard Medical School, Boston, MA, United States

OPEN ACCESS

Edited by:

Trevor Royce, University of North Carolina at Chapel Hill, United States

Reviewed by:

Luca Faustino Valle, University of California, Los Angeles, United States Simon Spohn, University of Freiburg Medical Center, Germany

> ***Correspondence:** Sophia C. Kamran skamran@mgh.harvard.edu

Specialty section:

This article was submitted to Cancer Imaging and Image-directed Interventions, a section of the journal Frontiers in Oncology

> Received: 08 June 2021 Accepted: 12 July 2021 Published: 28 July 2021

Citation:

Ng TSC, Gao X, Salari K, Zlatev DV, Heidari P and Kamran SC (2021) Incorporating PSMA-Targeting Theranostics Into Personalized Prostate Cancer Treatment: a Multidisciplinary Perspective. Front. Oncol. 11:722277. doi: 10.3389/fonc.2021.722277 Recent developments in prostate-specific membrane antigen (PSMA) targeted diagnostic imaging and therapeutics (theranostics) promise to advance the management of primary, biochemically recurrent, and metastatic prostate cancer. In order to maximize the clinical impact of PSMA-targeted theranostics, a coordinated approach between the clinical stakeholders involved in prostate cancer management is required. Here, we present a vision for multidisciplinary use of PSMA theranostics from the viewpoints of nuclear radiology, medical oncology, urology, and radiation oncology. We review the currently available and forthcoming PSMA-based imaging and therapeutics and examine current and potential impacts on prostate cancer management from early localized disease to advanced treatment-refractory disease. Finally, we highlight the clinical and research opportunities related to PSMA-targeted theranostics and describe the importance of multidisciplinary collaboration in this space.

Keywords: PSMA, PET, prostate cancer, radiation, theranostics, therapy, molecular imaging

INTRODUCTION

Prostate cancer is the second most common malignancy in men and the fifth leading cause of cancer-related death worldwide (1). Localized indolent disease has a good prognosis; however, advanced localized, recurrent and metastatic disease often portend poor outcomes (1, 2). Prostate-specific membrane antigen (PSMA) is increasingly appreciated as a promising imaging and therapeutic target for prostate cancer (3). As these agents become FDA-approved and clinically available, opportunities and challenges will arise to incorporate them appropriately into the management armamentarium for prostate cancer. Success in this endeavor will require coordination and collaboration among the clinical stakeholders in prostate cancer management, including imaging physicians, medical oncologists, urologists and radiation oncologists. In this review, we provide a multidisciplinary viewpoint of how PSMA-targeting agents will advance clinical management of prostate cancer. We outline the PSMA-targeted agents for imaging and

1

therapy and their roles in the management of both localized and metastatic disease. Finally, we identify opportunities for crossspecialty collaboration to advance the utility of PSMA-targeted agents for prostate cancer management.

PSMA: A PROMISING IMAGING/ THERAPEUTIC TARGET

PSMA is expressed at 100–1000-fold higher levels in prostate cancer compared to healthy prostate tissue, and importantly, shows highest expression in high-grade and castration-resistant prostate cancer (3, 4). Multiple studies have demonstrated correlation between PSMA expression and prostate cancer aggressiveness (5), Gleason score (6), metastatic potential (7) and castration resistance (8, 9), suggesting that PSMA is a promising imaging/therapeutic target.

PSMA-TARGETED IMAGING AGENTS

The first FDA-approved molecular imaging agent developed to target PSMA was the radiolabeled monoclonal antibody indium-111 (¹¹¹In)-capromab pendetide (ProstaScint) for single-photon emission computed tomography (SPECT) imaging detection of sites of biochemical recurrence (10). Clinical adoption of ProstaScint has remained low due to the relatively poor resolution of SPECT imaging as well as limited sensitivity due to an unfavorable biodistribution and the antibody targeting an intracellular epitope of PSMA (11–13).

Several SPECT-imaging agents targeting PSMA were developed after ProstaScint, including agents labeled with 99m Tc (14–16) and 123 I (17). However, more recent attention has been focused on positron emission tomography (PET) agents, which offer higher sensitivity and spatial resolution compared to SPECT (4, 18).

The pharmacokinetics of small molecules with their fast clearance and good tumor penetration results in a high tumor to background ratio (19). These properties make them ideal as imaging agents. Table 1 lists the most common PSMAtargeting small molecule agents that are actively used in trials and clinically worldwide. At the time of writing, two of these agents, ⁶⁸Ga-PSMA-11 and ¹⁸F-DCFPyL, have been FDA-approved (but awaiting CMS approval). Beyond favorable imaging profiles (20), these agents have been demonstrated in multiple retrospective and prospective studies to be superior compared to standard cross-sectional imaging, (CT/MRI) (21, 22) nuclear medicine assays (bone scintigraphy) (23, 24), ¹⁸F-fluciclovine (25-29), ¹¹C-choline PET/CT (30, 31), and other modalities (32, 33) for characterizing disease burden across the spectrum of the disease (Figure 1). Applications include the localized disease setting for both intraprostatic localization and staging (34-36), detection of lesions during biochemical recurrence (22, 37), and for stratification and treatment monitoring in

metastatic disease (38). Furthermore, PSMA-targeted imaging has shown synergy with other modalities such as multiparametric prostate MRI (39, 40) and FDG-PET for improved characterization of disease burden (41) and image guidance for bone biopsies (42).

ROLE OF PSMA IMAGING IN LOCALIZED DISEASE

Accurate staging is critical for risk stratification and treatment decisions. Surgery and radiation therapy are curative treatments for localized disease, offer potential cure for biochemically recurrent disease (i.e., salvage radiotherapy or salvage prostatectomy), and can offer durable control in the oligometastatic disease setting. To the extent PSMA imaging can identify micrometastatic disease and reclassify clinical stage, patient selection for local therapies can be expected to improve. Further, the success of radiation largely centers on accurate identification and encompassing of disease within a radiation field in the setting of localized or salvage radiation, or to precisely target disease with stereotactic ablative radiation therapy (SABR) for patients with oligometastatic prostate cancer. Conventional imaging has low sensitivity and low specificity for detection of prostate cancer spread. Thus, PSMA imaging is being explored to determine its role in early stage disease, including for accurate assessment of intraprostatic tumor burden, with higher PSMA uptake previously shown to be associated with histological identification of focal lesions (39, 43, 44). This can guide focal SABR escalation at these sites (45, 46).

High-Risk Disease

Early data exploring the role of PSMA PET/CT in high-risk disease suggest that it can lead to changes in treatment decisions. The proPSMA trial recruited men with high-risk localized prostate cancer randomized to either conventional imaging or PSMA PET/CT as first-line imaging, followed by second-line cross-over imaging for patients with fewer than three distant metastases (21). PSMA PET/CT as first-line imaging led to change in management in 28% of patients (compared to 15% following conventional imaging), half of which comprised a change in surgical or radiotherapy technique. In patients who underwent second-line imaging, PSMA PET/CT similarly led to a change in management in 25% of patients, compared to only 5% following conventional imaging. A separate retrospective study of 138 prostate cancer patients who underwent ⁶⁸Ga-PSMA-PET/CT imaging at initial diagnosis evaluated the number and anatomical location of PSMA-positive lymph nodes (47). Overall, 441 PSMA-positive lymph node metastases were identified (most frequently of which were internal iliac lymph nodes [25%]). The PSMA-positive lymph nodes were mapped onto a CT planning scan and the standard pelvic radiotherapy fields were overlaid on top for comparison. Extending the cranial border of the pelvic field from L5/S1 to L4/L5 increased accuracy of covering potentially involved nodes. Another recent study used

TABLE 1 Clinically relevant PSMA-targeted imaging and radio-therapeutic agents (Active at the time of revi	ew).
--	------

Agent name	Current use	Radioisotope	Target backbone	Notes	Clinical Trials for lesion detection	Therapy- based clinical trials
PSMA-11	Diagnostic	⁶⁸ Ga, ¹⁸ F	Urea	FDA-approved in 2020, but unclear if there will be reimbursement currently. Kit-based formulation also available.	NCT04846894	NCT04279561 (Androgen receptor inhibitors)
					NCT04831541	NCT03977610 (ADT)
					NCT04462926	NCT04264208 (brachytherapy)
					NCT04216134 NCT04483414	NCT03949517 (HIFU, HDR)
					NCT04147494	(Salvage radiotherapy)
					NCT04279561 NCT04179968 NCT03809078 (Surgical guidance) NCT03396874 NCT03187990 NCT03429244 NCT04176497 NCT03756077 NCT03762759	NCT04086966 (RT planning)
PSMA-617	Diagnostic and Therapy	⁶⁸ Ga, ⁶⁴ Cu, ¹⁷⁷ Lu, ²²⁵ Ac, ⁴⁴ Sc	Urea	Improved binding affinity and internalization into cells compared to PSMA-11.	NCT04796467	NCT04597411 (225Ac) NCT03805594
						(¹⁷⁷ Lu + pembro) NCT04430192 NCT03780075 NCT04343885 NCT03874884 NCT04663997 NCT03454750 NCT03454750
THP-PSMA	Diagnostic	⁶⁸ Ga	Urea	Kit-based formulation, but lower tumor uptake compared to PSMA-11	NCT04158817	
PSMA-I&T	Diagnostic and Therapy	⁶⁸ Ga, ¹⁷⁷ Lu	Urea	Similar performance characteristics as PSMA-11 and PSMA-617		NCT04188587 NCT04297410 NCT04443062
PSMA-I&S	Diagnostic	^{99m} Tc	Urea	SPECT agent	NCT04832958 NCT04857502 NCT03857113	
¹⁸ F -DCFBC ¹⁸ F -DCFPyL	Diagnostic Diagnostic	¹⁸ F ¹⁸ F	Urea Urea	Poor blood pool clearance FDA-approved in 2021, but unclear if there will be reimbursement currently. Similar performance as PSMA-11. Disease detection rate	NCT03739684	NCT04457245 (RT)
				of 59-66% and change in management of 63.9%.	NCT03800784	NCT04461509 (HIFU)
					NCT03793543	NCT03253744 (SBRT)
					NCT03824275	NCT03972657 (antiCD28)
					NCT04727736	NCT03525288 (RT)
					NCT04390880 NCT03232164 NCT03585114 NCT03160794	
					NCT03173924	

(Continued)

Agent name	Current use	Radioisotope	Target backbone	Notes	Clinical Trials for lesion detection	Therapy- based clinical trials
					NCT02420977	
					NCT03594760	
					NCT03976843	
					NCT03392181	
					NCT04017104	
					NCT04700332	
					NCT04266392	
					NCT03718260	
					NCT03619655	
					NCT03860987	
					NCT04030338	
¹⁸ F -PSMA-	Diagnostic	¹⁸ F	Urea	Reduced renal and increased hepatobiliary excretion compared to	NCT04487847	
1007				other agents, but also increased benign tissue uptake	NCT04239742	
					NCT03876912	
					NCT04794777	
FrhPSMA-7	Diagnostic	¹⁸ F, ¹⁷⁷ Lu	Urea	Radio hybrid. Low bladder retention, Disease detection rate of	NCT04186819	
	and			71% at low PSA levels.	NCT04186845	
	Therapy					
CTT1057	Diagnostic	¹⁸ F	Phosphoramidate	Irreversible binding to PSMA, lower radiation dose to kidneys and salivary glands compared to urea agents. Potentially higher tumor-to-background ratio.	NCT03822871	
J591	Therapy	²²⁵ Ac, ¹⁷⁷ Lu	Monoclonal			NCT04576871
0001	morapy	710, Eu	antibody			NCT04506567
						NCT00859781
Rosopatamab	Therapy	¹⁷⁷ Lu	Monoclonal			NCT04876651
		20	antibody			

ADT, androgen deprivation therapy; HDR, high dose radiation; HIFU, high intensity frequency ultrasound; RT, Radiation therapy; SBRT, stereotactic body radiation therapy.

data from two prospective trials with PSMA PET/CT imaging in high-risk individuals with cN0M0 disease per conventional imaging to develop a nomogram to help identify high-risk patients who might benefit from the addition of a PSMA PET/ CT (48).

Localized Salvage Therapy

Biochemical recurrence after radical prostatectomy or primary radiation can potentially be cured with localized salvage therapy such as pelvic-targeted radiation or salvage prostatectomy (49). Biochemical recurrence can now be detected at earlier PSA

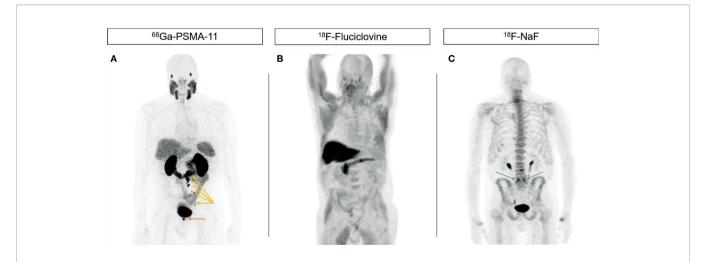

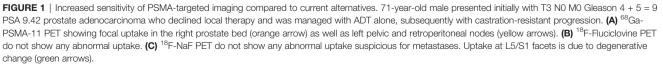

values, with the definition of failure at 0.2 ng/mL (50). At these low PSA levels, conventional imaging has poor sensitivity for detecting sites of recurrence. PSMA imaging has been shown to be more sensitive in this setting in multiple prospective studies (27, 37, 51–53). The enhanced detection of local and distant lesions with PSMA-targeted imaging has ramifications for treatment planning, including choice of localized *vs.* systemic therapy. For example, a study in 79 radio-recurrent patients using ¹⁸F-DCFPyL PET/CT not only showed superior disease detection compared to conventional imaging (87% *vs.* 67% overall, 30% *vs.* 15% for identifying distant metastases), but changed the proposed management in 43% of patients (54). However, it currently remains unknown whether these changes in management are appropriate or will improve overall disease outcomes.

Oligometastatic Disease

The role of surgery and radiation therapy is evolving in the management of low-burden metastatic disease, also known as oligometastatic disease. Early data suggest that aggressive radiation targeted at metastatic lesions may improve outcomes (55-57). PSMA imaging may contribute to increased detection of metastatic disease and thus increased number of patients classified as oligometastatic prostate cancer. A phase II trial evaluating use of metastasis-directed therapy (MDT) to PSMA-defined oligorecurrent prostate cancer demonstrated that, of 37 patients undergoing MDT (stereotactic ablative body radiotherapy [SABR] or surgery), 22% were rendered biochemically disease-free (58). The ORIOLE trial, a randomized phase 2 trial, evaluated men with 1-3 lesions defined on conventional imaging, randomizing to standard-of-care treatment versus SABR to all detectable lesions. Patients who underwent SABR also had PSMA PET/CT at baseline and day 180. Overall, 16/36 SABR patients had 1 or more PSMA-positive lesions that were not included as part of the SABR-directed therapy. Of those who had no untreated lesions, the proportion with progression at 6 months was 1/19 (5%) compared to 6/16 (38%) with any untreated lesion. Men who had all PSMA-positive lesions treated were less likely to have new lesions at 6 months (3 of 19, 15.8% versus 10 of 16, 62.5%, p=0.006) (59). Taken together, these data support that aggressive metastasis-directed treatment to all PSMA PET-avid lesions may be curative in a subset of patients with low-burden metastatic disease.

Surgical Guidance With PSMA-Imaging

Molecular imaging approaches are increasingly being adopted for surgical guidance (60). Pelvic lymph node dissection (PLND) is the standard approach for nodal staging or management of local lymphatic metastases (61). PSMA-targeted radiolabeled and fluorescent probes are being tested for identifying lymph node metastases intraoperatively during PLND, for confirming appropriate surgical margins, and for correlation with pathological assessment (62–65). These approaches may improve surgical outcomes by increasing the likelihood that all clinically significant disease is resected at the time of surgery.

THERAPEUTIC ROLE OF PSMA IN METASTATIC DISEASE

PSMA-Targeted Radioligand Therapy

Systemically delivered radiotherapies already play a key role in metastatic prostate cancer management, especially with the use of ²²³Radium for management of osseous lesions (66). PSMAtargeted radiotherapies are poised to offer an even more impactful alternative, being effective for both PSMA-expressing bone and soft tissue metastases (67). To date, the most tested PSMA-targeted agent is ¹⁷⁷Lu-PSMA-617, among other agents outlined in Table 1, with several clinical studies showing significant treatment response, both by imaging and PSA monitoring (68-70). The largest randomized phase III trial comparing ¹⁷⁷Lu PSMA-617 to standard of care alone in 831 patients with advanced metastatic castration-resistant prostate cancer (mCRPC) (VISION) demonstrated that ¹⁷⁷Lu PSMA-617 significantly improves overall survival (OS, median, 15.3 vs. 11.3 months) and progression-free survival (rPFS, median, 8.7 vs. 3.4 months) in patients with PSMA-positive mCRPC (71, 72). Based on the promising results of this trial, regulatory approval for this agent is expected to be imminent. Another randomized phase II trial (TheraP) demonstrated that ¹⁷⁷Lu PSMA-617 compared with cabazitaxel in men with mCRPC led to a higher PSA response and fewer grade 3 or 4 adverse effects (73). Several studies have also extended the use of these agents for management of micrometastases in the setting of localized disease (74) and oligometastases (75). Correlation with PSMA imaging is key for patient stratification since patients with high PSMA expression level and low tumor heterogeneity show better outcomes (76, 77).

PSMA radioligand therapy is an area of active investigation, with most notable areas focused on testing various choices of radionuclides and ligands to improve outcomes and reduce toxicity (78). For instance, several radiopharmaceuticals have been engineered to enable radiolabeling of the same ligand using both imaging and therapeutic radionuclides, allowing an accurate pharmacokinetic readout using imaging prior to radioligand therapy (75) (4). Other areas of investigation focus on the development of therapeutic agents with more favorable pharmacokinetics for therapeutic payload delivery such as antibody constructs with longer biological half-lives and different organ toxicity profiles (79, 80). Additionally, the optimal choice of radionuclides is also being assessed. Commonly used radionuclides including ¹⁷⁷Lu and ⁹⁰Y for PSMA-therapy predominantly exert their cytotoxic actions via beta particle emission, with spatial range of action on the order of mm. Alpha particles, such a 225 Ac or 209 Pb, can confer higher linear energy transfer (up to 20x) compared to beta particles, but act on a shorter spatial range (81). ²²⁵Ac-PSMA-617 alone or in tandem with ¹⁷⁷Lu-PSMA-617 have been studied clinically, with promising results (82). Auger emitters, which impart high energy at a shorter range than alpha particles, may also be useful in the setting of micro-metastases (83). Further preclinical and clinical studies are needed to understand and optimize the interplay between these design parameters, and their effects on efficacy.

PSMA-Targeted Bispecific Agents

Multiple PSMA-targeted bispecific molecules have advanced to early phase clinical evaluation in patients with mCRPC. These antibody-derived bispecific molecules bind to PSMA and a Tcell-specific antigen such as CD3 or CD28, resulting in activation of T-cell response to PSMA-expressing prostate cancer cells. PSMA-targeted bispecific agents are being developed as monotherapies and in combination with immune checkpoint inhibitors.

Pasotuxizumab (AMG 212) is a bispecific T-cell engager (BiTE) engineered to engage PSMA and CD3 and demonstrated reasonable tolerability, immunogenicity, and clinical activity in a phase 1 dose-escalation study in mCRPC patients (84). PSA declines \geq 50% (PSA₅₀) occurred in 29% and 19% of patients treated with subcutaneous and intravenous dosing, respectively, including 2 long-term responders (11-17 months to tumor progression). Pasotuxizumab was limited by a short half-life, and a half-life extended anti-PSMA x CD3 BiTE acapatamab (AMG 160) was developed for further clinical evaluation. Preliminary results from the phase 1 study of acapatamab in heavily pretreated mCRPC patients showed promising activity and manageable toxicity (85). PSA₅₀ responses were seen in 34% of evaluable patients, including a patient who previously progressed on lutetium-PSMA therapy. Cytokine release syndrome (CRS) was observed in 91% of patients, but most cases were grade 1-2 and decreased in severity after cycle 1. Combination therapy with anti-PD-1 immune checkpoint inhibitors, abiraterone, or enzalutamide is planned (85, 86).

HPN424 is a PSMA-targeting T-cell engager with three binding domains: anti-PSMA, anti-CD3, and anti-albumin for half-life extension (87). Preliminary results from the phase 1/2 study of HPN424 in mCRPC patients demonstrated PSA₅₀ responses in 3 (5%) patients. In the highest fixed dose cohort evaluated to date, 3 of 7 patients had PSA declines and 1 patient had a confirmed partial response by RECIST. CRS events occurred in 63% of patients, with 4% of patients experiencing grade 3 CRS. The study continues in dose escalation.

Additional PSMA-targeted bispecific agents are entering the clinical setting. REGN5678 is a first-in-class human IgG4-based bispecific engineered to target PSMA and the T-cell costimulatory receptor CD28, and will be evaluated in a phase 1/2 first-in-human study as monotherapy and in combination with the anti-PD-1 antibody cemiplimab (88). TNB-585 and CCW702 are anti-PSMA x CD3 bispecific agents entering phase 1 evaluation (89, 90).

PSMA-Targeted CAR-T

Chimeric antigen receptor (CAR) T cell therapies are a powerful class of genetically-engineered T cells with synthetic receptors that redirect their specificity, function, and metabolism, and represent a major advancement in the treatment of certain refractory hematologic malignancies (91). Prostate cancer serves as an attractive target for evaluation of CAR-T therapy in solid tumors due to the relative specificity of PSMA as target antigen. An early generation PSMA-targeted CAR-T was evaluated in a small phase 1 study that reported clinical partial responses in 2 of 5 mCRPC patients, with PSA declines of 50% and 70% (92). A second generation PSMA-targeted CAR-T demonstrated evidence of cytokine activation and prolonged stable disease for >6 months in 2 of 7 patients dosed (93).

More modern CAR-T therapies are now entering clinical evaluation for mCRPC patients, with some reporting very preliminary results to date. CART-PSMA-TGFBRDN cells involving autologous T cells engineered to express a dominant negative form of TGF β RII and a CAR with specificity to PSMA reported PSA₅₀ decreases in 2 of 3 patients with one-month follow-up, including a patient with >95% PSA decline (94). However, one patient developed grade 2 CRS that progressed to fatal encephalopathy and multi-organ failure despite aggressive immunosuppressive therapy. A second CART-PSMA-TGFβRdn study has reported early results with PSA₅₀ decline in 1 of 10 patients (98% decline) and PSA₃₀ decline in 3 additional patients (95). Grade 2+ CRS was seen in 5 of 7 patients treated at higher dose. However, the therapy was associated with lethal neurotoxicity and sepsis. P-PSMA-101 is an autologous CAR-T product being evaluated in the U.S. (NCT04249947), while several PSMA-targeted CAR-T products are in clinical trials in China (NCT04053062, NCT04768608, NCT04429451). PSMA-imaging has also been harnessed as a means to track CAR-T trafficking (96).

PSMA-Targeted Antibody-Drug Conjugates

Antibody-drug conjugates (ADCs) comprise a monoclonal antibody binding to a target antigen that is highly specific to tumor cells, a synthetic linker domain, and a potent cytotoxic chemotherapy payload (97). ADCs can deliver chemotherapeutics in a more targeted manner to tumor cells, while sparing normal cells. PSMA represents a rationale target for the development of ADCs.

MLN2704, PSMA ADC, and MEDI3726 are three PSMAtargeted ADCs that have undergone clinical investigation to date. MLN2704 is comprised of a de-immunized anti-PSMA monoclonal antibody (J591) with high affinity to the external domain of PSMA complexed via a thiopentanoate linker to maytansinoid-1, a potent anti-microtubule chemotherapeutic (98). PSMA ADC is a fully human immunoglobulin G1 anti-PSMA monoclonal antibody complexed to the anti-mitotic agent monomethyl auristatin E via a valine-citrulline linker, which is more stable than thiol linkers in plasma (99). MEDI3726 is comprised of J591 conjugated to the DNA cross-linking agent pyrrolobenzodiazepine (100). These PSMA-targeted ADCs have been evaluated in separate early phase clinical trials in mCRPC patients, with MLN2704 and PSMA ADC treatments associated with PSA₅₀ response in 8% and 14% of patients, respectively, while MEDI3726 reported a modest 12% composite response rate involving radiographic, PSA₅₀, and circulating tumor cell (CTC) responses. However, these PSMA-targeted ADCs have been limited by neuropathy, skin toxicities, and cytopenias. Nonetheless, the clinical studies further validate PSMA as a therapeutic target in mCRPC, and future development of ADCs may focus on improving synthetic linkers that limit deconjugation of the chemotherapeutic payload outside of the tumor microenvironment.

MULTIDISCIPLINARY OPPORTUNITIES AND CHALLENGES IN THE ERA OF PSMA-TARGETED PROSTATE CANCER MANAGEMENT

PSMA-targeted imaging and therapy are poised to play key roles in the management of prostate cancer. Evaluation of their clinical utility will require high-level evidence from prospective clinical studies (101). Precision medicine principles guided by theranostics should be incorporated in the design of these trials, and will require collaboration across radiology/nuclear medicine, urology, medical and radiation oncology. Standardized acquisition methods, and interpretation criteria of PSMA-based imaging exams, such as with recently proposed criteria like the PROMISE staging system (102) or PSMA-RADS (103) will be paramount in this regard. In addition, collaborative efforts at

REFERENCES

- 1. Rawla P. Epidemiology of Prostate Cancer. World J Oncol (2019) 10(2):63– 89. doi: 10.14740/wjon1191
- La Manna F, Karkampouna S, Zoni E, De Menna M, Hensel J, Thalmann GN, et al. Metastases in Prostate Cancer. *Cold Spring Harb Perspect Med* (2018) 9(3):a033688. doi: 10.1101/cshperspect.a033688
- Chang SS. Overview of Prostate-Specific Membrane Antigen. Rev Urol (2004) 6 Suppl 10(Suppl 10):S13–S8.
- Lawhn-Heath C, Salavati A, Behr SC, Rowe SP, Calais J, Fendler WP, et al. Prostate-Specific Membrane Antigen PET in Prostate Cancer. *Radiology* (2021) 299(2):248–60. doi: 10.1148/radiol.2021202771
- Gao J, Zhang C, Zhang Q, Fu Y, Zhao X, Chen M, et al. Diagnostic Performance of 68Ga-PSMA PET/CT for Identification of Aggressive Cribriform Morphology in Prostate Cancer With Whole-Mount Sections. *Eur J Nucl Med Mol Imaging* (2019) 46(7):1531–41. doi: 10.1007/s00259-019-04320-9
- Ross JS, Sheehan CE, Fisher HA, Kaufman RPJr., Kaur P, Gray K, et al. Correlation of Primary Tumor Prostate-Specific Membrane Antigen Expression With Disease Recurrence in Prostate Cancer. *Clin Cancer Res* (2003) 9(17):6357–62.
- Koerber SA, Boesch J, Kratochwil C, Schlampp I, Ristau J, Winter E, et al. Predicting the Risk of Metastases by PSMA-PET/CT-Evaluation of 335 Men With Treatment-Naïve Prostate Carcinoma. *Cancers (Basel)* (2021) 13 (7):1508. doi: 10.3390/cancers13071508
- Thang SP, Violet J, Sandhu S, Iravani A, Akhurst T, Kong G, et al. Poor Outcomes for Patients With Metastatic Castration-Resistant Prostate Cancer With Low Prostate-Specific Membrane Antigen (PSMA) Expression Deemed Ineligible for (177)Lu-Labelled PSMA Radioligand Therapy. Eur Urol Oncol (2019) 2(6):670–6. doi: 10.1016/j.euo.2018.11.007
- Fourquet A, Aveline C, Cussenot O, Créhange G, Montravers F, Talbot JN, et al. (68)Ga-PSMA-11 PET/CT in Restaging Castration-Resistant Nonmetastatic Prostate Cancer: Detection Rate, Impact on Patients' Disease Management and Adequacy of Impact. *Sci Rep* (2020) 10(1):2104. doi: 10.1038/s41598-020-58975-8
- Taneja SS. ProstaScint(R) Scan: Contemporary Use in Clinical Practice. *Rev* Urol (2004) 6 Suppl 10(Suppl 10):S19–28.
- Schwarzenboeck SM, Rauscher I, Bluemel C, Fendler WP, Rowe SP, Pomper MG, et al. PSMA Ligands for PET Imaging of Prostate Cancer. J Nucl Med (2017) 58(10):1545–52. doi: 10.2967/jnumed.117.191031

both pre-clinical and clinical levels to examine combination treatments involving the different PSMA-targeting modalities are vital to understanding their optimal role in the treatment armamentarium for prostate cancer.

In summary, exciting opportunities abound with the multiple PSMA-targeted imaging and therapy agents in the clinical pipeline. Collaboration across the different clinical disciplines in the prostate cancer management team will be crucial to maximize the potential of these agents.

AUTHOR CONTRIBUTIONS

All authors contributed to the article and approved the submitted version.

FUNDING

This work is supported in part by a Thrall Innovation Grant from the Department of Radiology, Massachusetts General Hospital (TN) and 1K08CA249047-01(PH).

- Rauscher I, Maurer T, Souvatzoglou M, Beer AJ, Vag T, Wirtz M, et al. Intrapatient Comparison of 1111n-PSMA I&T SPECT/CT and Hybrid 68ga-HBED-CC PSMA PET in Patients With Early Recurrent Prostate Cancer. *Clin Nucl Med* (2016) 41(9):e397-402. doi: 10.1097/ rlu.000000000001273
- Wallitt KL, Khan SR, Dubash S, Tam HH, Khan S, Barwick TD. Clinical PET Imaging in Prostate Cancer. *Radiographics* (2017) 37(5):1512–36. doi: 10.1148/rg.2017170035
- Urbán S, Meyer C, Dahlbom M, Farkas I, Sipka G, Besenyi Z, et al. Radiation Dosimetry of Tc99m-PSMA I&S: A Single-Center Prospective Study. J Nucl Med (2020) jnumed.120.253476. doi: 10.2967/jnumed.120.253476
- Vats K, Agrawal K, Sharma R, Sarma HD, Satpati D, Dash A. Preparation and Clinical Translation of 99mtc-PSMA-11 for SPECT Imaging of Prostate Cancer. *MedChemComm* (2019) 10(12):2111–7. doi: 10.1039/C9MD00401G
- Osborne J, Akhtar NH, Vallabhajosula S, Nikolopoulou A, Maresca KP, Hillier SM, et al. Tc-99m Labeled Small-Molecule Inhibitors of Prostate-Specific Membrane Antigen (PSMA): New Molecular Imaging Probes to Detect Metastatic Prostate Adenocarcinoma (PC). J Clin Oncol (2012) 30 (5_suppl):173–. doi: 10.1200/jco.2012.30.5_suppl.173
- Hillier S, Kern A, Maresca K, Marquis J, Eckelman W, Joyal J, et al. I-123-MIP-1072, a Small-Molecule Inhibitor of Prostate-Specific Membrane Antigen, Is Effective at Monitoring Tumor Response to Taxane Therapy. *J Nucl Med: Off Publication Soc Nucl Med* (2011) 52:1087–93. doi: 10.2967/ jnumed.110.086751
- Rahbar K, Afshar-Oromieh A, Jadvar H, Ahmadzadehfar H. PSMA Theranostics: Current Status and Future Directions. *Mol Imaging* (2018) 17:1536012118776068. doi: 10.1177/1536012118776068
- Wittrup KD, Thurber GM, Schmidt MM, Rhoden JJ. Chapter Ten Practical Theoretic Guidance for the Design of Tumor-Targeting Agents. In: Wittrup KD, Verdine GL, eds. *Methods Enzymol*, vol. 503. San Diego: Academic Press (2012). p. 255–68.
- Rauscher I, Krönke M, König M, Gafita A, Maurer T, Horn T, et al. Matched-Pair Comparison of (68)Ga-PSMA-11 PET/CT and (18)F-PSMA-1007 PET/CT: Frequency of Pitfalls and Detection Efficacy in Biochemical Recurrence After Radical Prostatectomy. J Nucl Med (2020) 61(1):51–7. doi: 10.2967/jnumed.119.229187
- 21. Hofman MS, Lawrentschuk N, Francis RJ, Tang C, Vela I, Thomas P, et al. Prostate-Specific Membrane Antigen PET-CT in Patients With High-Risk Prostate Cancer Before Curative-Intent Surgery or Radiotherapy

(proPSMA): A Prospective, Randomised, Multicentre Study. *Lancet* (2020) 395(10231):1208–16. doi: 10.1016/s0140-6736(20)30314-7

- 22. Sawicki LM, Kirchner J, Buddensieck C, Antke C, Ullrich T, Schimmöller L, et al. Prospective Comparison of Whole-Body MRI and (68)Ga-PSMA PET/ CT for the Detection of Biochemical Recurrence of Prostate Cancer After Radical Prostatectomy. *Eur J Nucl Med Mol Imaging* (2019) 46(7):1542–50. doi: 10.1007/s00259-019-04308-5
- Acar E, Bekiş R, Polack B. Comparison of Bone Uptake in Bone Scan and Ga-68 PSMA PET/CT Images in Patients With Prostate Cancer. Curr Med Imaging Rev (2019) 15(6):589–94. doi: 10.2174/1573405615666190225155254
- Simsek DH, Sanli Y, Civan C, Engin MN, Isik EG, Ozkan ZG, et al. Does Bone Scintigraphy Still Have a Role in the Era of 68 Ga-PSMA PET/CT in Prostate Cancer? Ann Nucl Med (2020) 34(7):476–85. doi: 10.1007/s12149-020-01474-7
- Tan N, Oyoyo U, Bavadian N, Ferguson N, Mukkamala A, Calais J, et al. PSMA-Targeted Radiotracers Versus 18F Fluciclovine for the Detection of Prostate Cancer Biochemical Recurrence After Definitive Therapy: A Systematic Review and Meta-Analysis. *Radiology* (2020) 296(1):44–55. doi: 10.1148/radiol.2020191689
- Turkbey B, Choyke PL. 18F-Fluciclovine PET or PSMA PET for Prostate Cancer Imaging? Nat Rev Urol (2020) 17(1):9–10. doi: 10.1038/s41585-019-0255-6
- Pernthaler B, Kulnik R, Gstettner C, Salamon S, Aigner RM. Kvaternik H. A Prospective Head-To-Head Comparison of 18F-Fluciclovine With 68ga-PSMA-11 in Biochemical Recurrence of Prostate Cancer in PET/CT. *Clin Nucl Med* (2019) 44(10):e566–e73. doi: 10.1097/rlu.000000000002703
- Calais J, Fendler WP, Herrmann K, Eiber M, Ceci F. Comparison of (68)Ga-PSMA-11 and (18)F-Fluciclovine PET/CT in a Case Series of 10 Patients With Prostate Cancer Recurrence. J Nucl Med (2018) 59(5):789–94. doi: 10.2967/jnumed.117.203257
- 29. Savir-Baruch B, Choyke PL, Rowe SP, Schuster DM, Subramaniam RM, Jadvar H. Role of 18F-Fluciclovine and Prostate-Specific Membrane Antigen PET/CT in Guiding Management of Oligometastatic Prostate Cancer: AJR Expert Panel Narrative Review. Am J Roentgenol (2021) 216(4):851–9. doi: 10.2214/AJR.20.24711
- Treglia G, Pereira Mestre R, Ferrari M, Bosetti DG, Pascale M, Oikonomou E, et al. Radiolabelled Choline Versus PSMA PET/CT in Prostate Cancer Restaging: A Meta-Analysis. Am J Nucl Med Mol Imaging (2019) 9(2):127–39.
- 31. Moghul M, Somani B, Lane T, Vasdev N, Chaplin B, Peedell C, et al. Detection Rates of Recurrent Prostate Cancer: (68)Gallium (Ga)-Labelled Prostate-Specific Membrane Antigen Versus Choline PET/CT Scans. A Systematic Review. *Ther Adv Urol* (2019) 11:1756287218815793. doi: 10.1177/1756287218815793
- 32. Regula N, Kostaras V, Johansson S, Trampal C, Lindström E, Lubberink M, et al. Comparison of 68Ga-PSMA-11 PET/CT With 11C-Acetate PET/CT in Re-Staging of Prostate Cancer Relapse. *Sci Rep* (2020) 10(1):4993. doi: 10.1038/s41598-020-61910-6
- Piccardo A, Paparo F, Puntoni M, Righi S, Bottoni G, Bacigalupo L, et al. 64cucl2 PET/CT in Prostate Cancer Relapse. J Nucl Med (2018) 59(3):444– 51. doi: 10.2967/jnumed.117.195628
- Hicks RM, Simko JP, Westphalen AC, Nguyen HG, Greene KL, Zhang L, et al. Diagnostic Accuracy of 68Ga-PSMA-11 PET/MRI Compared With Multiparametric MRI in the Detection of Prostate Cancer. *Radiology* (2018) 289(3):730–7. doi: 10.1148/radiol.2018180788
- Muehlematter UJ, Burger IA, Becker AS, Schawkat K, Hötker AM, Reiner CS, et al. Diagnostic Accuracy of Multiparametric MRI Versus 68Ga-PSMA-11 PET/MRI for Extracapsular Extension and Seminal Vesicle Invasion in Patients With Prostate Cancer. *Radiology* (2019) 293(2):350–8. doi: 10.1148/ radiol.2019190687
- 36. Zhao J, Mangarova DB, Brangsch J, Kader A, Hamm B, Brenner W, et al. Correlation Between Intraprostatic PSMA Uptake and MRI PI-RADS of [(68)Ga]Ga-PSMA-11 PET/MRI in Patients With Prostate Cancer: Comparison of PI-RADS Version 2.0 and PI-RADS Version 2.1. Cancers (Basel) (2020) 12(12):3523. doi: 10.3390/cancers12123523
- Fendler WP, Calais J, Eiber M, Flavell RR, Mishoe A, Feng FY, et al. Assessment of 68Ga-PSMA-11 PET Accuracy in Localizing Recurrent Prostate Cancer: A Prospective Single-Arm Clinical Trial. *JAMA Oncol* (2019) 5(6):856–63. doi: 10.1001/jamaoncol.2019.0096

- Kuten J, Sarid D, Yossepowitch O, Mabjeesh NJ, Even-Sapir E. [(68)Ga]Ga-PSMA-11 PET/CT for Monitoring Response to Treatment in Metastatic Prostate Cancer: Is There Any Added Value Over Standard Follow-Up? *EJNMMI Res* (2019) 9(1):84. doi: 10.1186/s13550-019-0554-1
- Spohn S, Jaegle C, Fassbender TF, Sprave T, Gkika E, Nicolay NH, et al. Intraindividual Comparison Between 68Ga-PSMA-PET/CT and mpMRI for Intraprostatic Tumor Delineation in Patients With Primary Prostate Cancer: A Retrospective Analysis in 101 Patients. *Eur J Nucl Med Mol Imaging* (2020) 47(12):2796–803. doi: 10.1007/s00259-020-04827-6
- Murthy V, Sonni I, Jariwala N, Juarez R, Reiter RE, Raman SS, et al. The Role of PSMA PET/CT and PET/MRI in the Initial Staging of Prostate Cancer. *Eur Urol Focus* (2021) 7(2):258–66. doi: 10.1016/j.euf.2021.01.016
- Zukotynski KA, Jadvar H, Cho SY, Kim CK, Cline K, Emmenegger U, et al. FDG and PSMA PET in Metastatic Castration-Resistant Prostate Cancer (mCRPC). J Clin Oncol (2020) 38(6_suppl):23-. doi: 10.1200/ JCO.2020.38.6_suppl.23
- de Jong AC, Smits M, van Riet J, Fütterer JJ, Brabander T, Hamberg P, et al. (68)Ga-PSMA-Guided Bone Biopsies for Molecular Diagnostics in Patients With Metastatic Prostate Cancer. J Nucl Med (2020) 61(11):1607–14. doi: 10.2967/jnumed.119.241109
- Rahbar K, Weckesser M, Huss S, Semjonow A, Breyholz HJ, Schrader AJ, et al. Correlation of Intraprostatic Tumor Extent With ⁶⁸Ga-PSMA Distribution in Patients With Prostate Cancer. J Nucl Med (2016) 57 (4):563–7. doi: 10.2967/jnumed.115.169243
- 44. Kostyszyn D, Fechter T, Bartl N, Grosu AL, Gratzke C, Sigle A, et al. Intraprostatic Tumour Segmentation on PSMA-PET Images in Patients With Primary Prostate Cancer With a Convolutional Neural Network. J Nucl Med (2020) 62(6):823–8. doi: 10.2967/jnumed.120.254623
- 45. Zamboglou C, Thomann B, Koubar K, Bronsert P, Krauss T, Rischke HC, et al. Focal Dose Escalation for Prostate Cancer Using (68)Ga-HBED-CC PSMA PET/CT and MRI: A Planning Study Based on Histology Reference. *Radiat Oncol* (2018) 13(1):81. doi: 10.1186/s13014-018-1036-8
- 46. Zschaeck S, Wust P, Beck M, Wlodarczyk W, Kaul D, Rogasch J, et al. Intermediate-Term Outcome After PSMA-PET Guided High-Dose Radiotherapy of Recurrent High-Risk Prostate Cancer Patients. *Radiat* Oncol (2017) 12(1):140. doi: 10.1186/s13014-017-0877-x
- Onal C, Ozyigit G, Guler OC, Hurmuz P, Torun N, Tuncel M, et al. Role of 68-Ga-PSMA-PET/CT in Pelvic Radiotherapy Field Definitions for Lymph Node Coverage in Prostate Cancer Patients. *Radiother Oncol: J Eur Soc Ther Radiol Oncol* (2020) 151:222–7. doi: 10.1016/j.radonc. 2020.08.021
- 48. Ma TM, Gafita A, Shabsovich D, Juarez J, Grogan TR, Thin P, et al. Identifying the Best Candidates for Prostate-Specific Membrane Antigen Positron Emission Tomography/Computed Tomography as the Primary Staging Approach Among Men With High-Risk Prostate Cancer and Negative Conventional Imaging. *Eur Urol Oncol* (2021) S2588-9311(21) 00030-4. doi: 10.1016/j.euo.2021.01.006
- 49. Vale CL, Fisher D, Kneebone A, Parker C, Pearse M, Richaud P, et al. Adjuvant or Early Salvage Radiotherapy for the Treatment of Localised and Locally Advanced Prostate Cancer: A Prospectively Planned Systematic Review and Meta-Analysis of Aggregate Data. *Lancet* (2020) 396 (10260):1422–31. doi: 10.1016/s0140-6736(20)31952-8
- Lowrance W, Breau RH, Chou R, Chapin BF, Crispino T, dreicer R, et al. Advanced Prostate Cancer: AUA/ASTRO/SUO Guideline PART I. J Urol (2021) 205(14):14–21. doi: 10.1097/JU.00000000001375
- 51. Song H, Harrison C, Duan H, Guja K, Hatami N, Franc BL, et al. Prospective Evaluation of (18)F-DCFPyL PET/CT in Biochemically Recurrent Prostate Cancer in an Academic Center: A Focus on Disease Localization and Changes in Management. J Nucl Med (2020) 61(4):546–51. doi: 10.2967/ jnumed.119.231654
- 52. Emmett L, Tang R, Nandurkar R, Hruby G, Roach P, Watts JA, et al. 3-Year Freedom From Progression After (68)Ga-PSMA PET/CT-Triaged Management in Men With Biochemical Recurrence After Radical Prostatectomy: Results of a Prospective Multicenter Trial. J Nucl Med (2020) 61(6):866–72. doi: 10.2967/jnumed.119.235028
- 53. Koschel S, Taubman K, Sutherland T, Yap K, Chao M, Guerrieri M, et al. Patterns of Disease Detection Using [(18)F]DCFPyL PET/CT Imaging in Patients With Detectable PSA Post Prostatectomy Being Considered for

Salvage Radiotherapy: A Prospective Trial. *Eur J Nucl Med Mol Imaging* (2021). doi: 10.1007/s00259-021-05354-8

- 54. Liu W, Zukotynski K, Emmett L, Chung HT, Chung P, Wolfson R, et al. A Prospective Study of 18F-DCFPyL PSMA PET/CT Restaging in Recurrent Prostate Cancer Following Primary External Beam Radiotherapy or Brachytherapy. Int J Radiat Oncol Biol Phys (2020) 106(3):546–55. doi: 10.1016/j.ijrobp.2019.11.001
- 55. Palma DA, Olson R, Harrow S, Gaede S, Louie AV, Haasbeek C, et al. Stereotactic Ablative Radiotherapy Versus Standard of Care Palliative Treatment in Patients With Oligometastatic Cancers (SABR-COMET): A Randomised, Phase 2, Open-Label Trial. Lancet (2019) 393(10185):2051–8. doi: 10.1016/s0140-6736(18)32487-5
- Kamran SC, Zietman AL. Curing Metastatic Disease With Ablative Radiation Therapy: Separating Truth From Wish. Int J Radiat Oncol Biol Phys (2020) 107(3):433–6. doi: 10.1016/j.ijrobp.2020.02.468
- Kamran SC, Efstathiou JA. Current State of Personalized Genitourinary Cancer Radiotherapy in the Era of Precision Medicine. *Front Oncol* (2021) 11:675311. doi: 10.3389/fonc.2021.675311
- Glicksman RM, Metser U, Vines D, Valliant J, Liu Z, Chung PW, et al. Curative-Intent Metastasis-Directed Therapies for Molecularly-Defined Oligorecurrent Prostate Cancer: A Prospective Phase II Trial Testing the Oligometastasis Hypothesis. *Eur Urol* (2021) S0302-2838(21)00151-2. doi: 10.1016/j.eururo.2021.02.031
- 59. Phillips R, Shi WY, Deek M, Radwan N, Lim SJ, Antonarakis ES, et al. Outcomes of Observation vs Stereotactic Ablative Radiation for Oligometastatic Prostate Cancer: The ORIOLE Phase 2 Randomized Clinical Trial. JAMA Oncol (2020) 6(5):650–9. doi: 10.1001/ jamaoncol.2020.0147
- Solomon SB, Cornelis F. Interventional Molecular Imaging. J Nucl Med (2016) 57(4):493–6. doi: 10.2967/jnumed.115.161190
- Bianchi L, Gandaglia G, Fossati N, Suardi N, Moschini M, Cucchiara V, et al. Pelvic Lymph Node Dissection in Prostate Cancer: Indications, Extent and Tailored Approaches. Urologia (2017) 84(1):9–19. doi: 10.5301/uro.5000139
- Maurer T, Graefen M, van der Poel H, Hamdy F, Briganti A, Eiber M, et al. Prostate-Specific Membrane Antigen-Guided Surgery. J Nucl Med (2020) 61 (1):6–12. doi: 10.2967/jnumed.119.232330
- 63. Jilg CA, Reichel K, Stoykow C, Rischke HC, Bartholomä M, Drendel V, et al. Results From Extended Lymphadenectomies With [1111n]PSMA-617 for Intraoperative Detection of PSMA-PET/CT-Positive Nodal Metastatic Prostate Cancer. *EJNMMI Res* (2020) 10(1):17. doi: 10.1186/s13550-020-0598-2
- 64. Derks YHW, Löwik DWPM, Sedelaar JPM, Gotthardt M, Boerman OC, Rijpkema M, et al. PSMA-Targeting Agents for Radio- and Fluorescence-Guided Prostate Cancer Surgery. *Theranostics* (2019) 9(23):6824–39. doi: 10.7150/thno.36739
- 65. van Leeuwen FWB, van Oosterom MN, Meershoek P, van Leeuwen PJ, Berliner C, van der Poel HG, et al. Minimal-Invasive Robot-Assisted Image-Guided Resection of Prostate-Specific Membrane Antigen–Positive Lymph Nodes in Recurrent Prostate Cancer. *Clin Nucl Med* (2019) 44(7):580–1. doi: 10.1097/RLU.000000000002600
- 66. Parker C, Nilsson S, Heinrich D, Helle SI, O'Sullivan JM, Fosså SD, et al. Alpha Emitter Radium-223 and Survival in Metastatic Prostate Cancer. *New Engl J Med* (2013) 369(3):213–23. doi: 10.1056/NEJMoa1213755
- Herrmann K, Schwaiger M, Lewis JS, Solomon SB, McNeil BJ, Baumann M, et al. Radiotheranostics: A Roadmap for Future Development. *Lancet Oncol* (2020) 21(3):e146–e56. doi: 10.1016/S1470-2045(19)30821-6
- Sun M, Niaz MO, Nelson A, Skafida M, Niaz MJ. Review of 177Lu-PSMA-617 in Patients With Metastatic Castration-Resistant Prostate Cancer. *Cureus* (2020) 12(6):e8921. doi: 10.7759/cureus.8921
- Privé BM, Peters SMB, Muselaers CHJ, van Oort IM, Janssen MJR, Sedelaar JPM, et al. Lutetium-177-PSMA-617 in Low-Volume Hormone-Sensitive Metastatic Prostate Cancer: A Prospective Pilot Study. *Clin Cancer Res* (2021) 27(13):3595–601. doi: 10.1158/1078-0432.Ccr-20-4298
- Rasul S, Hacker M, Kretschmer-Chott E, Leisser A, Grubmüller B, Kramer G, et al. Clinical Outcome of Standardized 177Lu-PSMA-617 Therapy in Metastatic Prostate Cancer Patients Receiving 7400 MBq Every 4 Weeks. *Eur J Nucl Med Mol Imaging* (2020) 47(3):713–20. doi: 10.1007/s00259-019-04584-1

- Sartor O, de Bono J, Chi KN, Fizazi K, Herrmann K, Rahbar K, et al. Lutetium-177–PSMA-617 for Metastatic Castration-Resistant Prostate Cancer. New Engl J Med (2021). doi: 10.1056/NEJMoa2107322
- Sartor AO, Morris MJ, Messman R, Krause BJ. VISION: An International, Prospective, Open-Label, Multicenter, Randomized Phase III Study of 177Lu-PSMA-617 in the Treatment of Patients With Progressive PSMA-Positive Metastatic Castration-Resistant Prostate Cancer (mCRPC). J Clin Oncol (2020) 38(6_suppl):TPS259–TPS. doi: 10.1200/JCO. 2020.38.6_suppl.TPS259
- Hofman MS, Emmett L, Violet J, YZ A, Lawrence NJ, Stockler M, et al. TheraP: A Randomized Phase 2 Trial of (177) Lu-PSMA-617 Theranostic Treatment vs Cabazitaxel in Progressive Metastatic Castration-Resistant Prostate Cancer (Clinical Trial Protocol ANZUP 1603). *BJU Int* (2019) 124 Suppl 1:5–13. doi: 10.1111/bju.14876
- 74. Dhiantravan N, Violet J, Eapen R, Alghazo O, Scalzo M, Jackson P, et al. Clinical Trial Protocol for LuTectomy: A Single-Arm Study of the Dosimetry, Safety, and Potential Benefit of «Sup<177«/Sup<Lu-PSMA-617 Prior to Prostatectomy. *Eur Urol Focus* (2021) 7(2):234–7. doi: 10.1016/ j.euf.2020.09.021
- Privé BM, Janssen MJR, van Oort IM, Muselaers CHJ, Jonker MA, de Groot M, et al. Lutetium-177-PSMA-I&T as Metastases Directed Therapy in Oligometastatic Hormone Sensitive Prostate Cancer, a Randomized Controlled Trial. *BMC Cancer* (2020) 20(1):884. doi: 10.1186/s12885-020-07386-z
- 76. Prasad V, Huang K, Prasad S, Makowski MR, Czech N, Brenner W. In Comparison to PSA, Interim Ga-68-PSMA PET/CT Response Evaluation Based on Modified RECIST 1.1 After 2nd Cycle Is Better Predictor of Overall Survival of Prostate Cancer Patients Treated With 177lu-PSMA. *Front Oncol* (2021) 11:578093. doi: 10.3389/fonc.2021.578093
- 77. Seifert R, Kessel K, Schlack K, Weber M, Herrmann K, Spanke M, et al. PSMA PET Total Tumor Volume Predicts Outcome of Patients With Advanced Prostate Cancer Receiving [(177)Lu]Lu-PSMA-617 Radioligand Therapy in a Bicentric Analysis. *Eur J Nucl Med Mol Imaging* (2021) 48 (4):1200–10. doi: 10.1007/s00259-020-05040-1
- Czerwińska M, Bilewicz A, Kruszewski M, Wegierek-Ciuk A, Lankoff A. Targeted Radionuclide Therapy of Prostate Cancer-From Basic Research to Clinical Perspectives. *Molecules* (2020) 25(7):1743. doi: 10.3390/ molecules25071743
- Bander NH, Milowsky MI, Nanus DM, Kostakoglu L, Vallabhajosula S, Goldsmith SJ. Phase I Trial of 177Lutetium-Labeled J591, a Monoclonal Antibody to Prostate-Specific Membrane Antigen, in Patients With Androgen-Independent Prostate Cancer. J Clin Oncol (2005) 23(21):4591– 601. doi: 10.1200/jco.2005.05.160
- Nauseef JT, Bander NH, Tagawa ST. Emerging Prostate-Specific Membrane Antigen-Based Therapeutics: Small Molecules, Antibodies, and Beyond. *Eur* Urol Focus (2021) 7(2):254–7. doi: 10.1016/j.euf.2021.02.006
- Kratochwil C, Haberkorn U, Giesel FL. 225Ac-PSMA-617 for Therapy of Prostate Cancer. Semin Nucl Med (2020) 50(2):133–40. doi: 10.1053/ j.semnuclmed.2020.02.004
- Khreish F, Ebert N, Ries M, Maus S, Rosar F, Bohnenberger H, et al. (225) Ac-PSMA-617/(177)Lu-PSMA-617 Tandem Therapy of Metastatic Castration-Resistant Prostate Cancer: Pilot Experience. *Eur J Nucl Med Mol Imaging* (2020) 47(3):721–8. doi: 10.1007/s00259-019-04612-0
- Shen CJ, Minn I, Hobbs RF, Chen Y, Josefsson A, Brummet M, et al. Auger Radiopharmaceutical Therapy Targeting Prostate-Specific Membrane Antigen in a Micrometastatic Model of Prostate Cancer. *Theranostics* (2020) 10(7):2888–96. doi: 10.7150/thno.38882
- Hummel HD, Kufer P, Grüllich C, Seggewiss-Bernhardt R, Deschler-Baier B, Chatterjee M, et al. Pasotuxizumab, a BiTE([®]) Immune Therapy for Castration-Resistant Prostate Cancer: Phase I, Dose-Escalation Study Findings. *Immunotherapy* (2021) 13(2):125–41. doi: 10.2217/imt-2020-0256
- 85. Tran B, Horvath L, Dorff T, Rettig M, Lolkema MP, Machiels J, et al. Results From a Phase I Study of AMG 160, a Half-Life Extended (HLE), PSMA-Targeted, Bispecific T-Cell Engager (BiTE[®]) Immune Therapy for Metastatic Castration-Resistant Prostate Cancer (mCRPC). Ann Oncol (2020) 31 (suppl_4):S507–49. doi: 10.1016/annonc/annonc275
- Subudhi SK, Siddiqui BA, Maly JJ, Nandagopal L, Lam ET, Whang YE, et al. Safety and Efficacy of AMG 160, a Half-Life Extended BiTE Immune

Therapy Targeting Prostate-Specific Membrane Antigen (PSMA), and Other Therapies for Metastatic Castration-Resistant Prostate Cancer (mCRPC). *J Clin Oncol* (2021) 39(suppl 15; abstr TPS5088). doi: 10.1200/JCO. 2021.39.15_suppl.TPS5088

- de Bono JS, Fong L, Beer TM, Gao X, Geynisman DM, Burris HA, et al. Results of an Ongoing Phase 1/2a Dose Escalation Study of HPN424, a Tri-Specific Half-Life Extended PSMA-Targeting T-Cell Engager, in Patients With Metastatic Castration-Resistant Prostate Cancer (mCRPC). J Clin Oncol (2021) 39(suppl 15; abstr 5013). doi: 10.1200/JCO.2021.39.15_ suppl.5013
- Zhang J, Stein MN, Kelly WK, Tsao CK, Falchook GS, Xu Y, et al. A Phase I/ II Study of REGN5678 (Anti-PSMAxCD28, a Costimulatory Bispecific Antibody) With Cemiplimab (Anti-PD-1) in Patients With Metastatic Castration-Resistant Prostate Cancer. J Clin Oncol (2021) 39(suppl 6; abstr TPS174). doi: 10.1200/JCO.2021.39.6_suppl.TPS174
- Buelow B, Dalvi P, Dang K, Patel A, Johal K, Pham D, et al. TNB585.001: A Multicenter, Phase 1, Open-Label, Dose-Escalation and Expansion Study of Tnb-585, a Bispecific T-Cell Engager Targeting PSMA in Subjects With Metastatic Castrate Resistant Prostate Cancer. J Clin Oncol (2021) 39(suppl 15; abstr TPS5092). doi: 10.1200/JCO.2021.39.15_suppl.TPS5092
- Markowski MC, Kilari D, Eisenberger MA, McKay RR, Dreicer R, Trikha M, et al. Phase I Study of CCW702, a Bispecific Small Molecule-Antibody Conjugate Targeting PSMA and CD3 in Patients With Metastatic Castration-Resistant Prostate Cancer (mCRPC). J Clin Oncol (2021) 39 (suppl 15; abstr TPS5094). doi: 10.1200/JCO.2021.39.15_suppl.TPS5094
- June CH, Sadelain M. Chimeric Antigen Receptor Therapy. New Engl J Med (2018) 379(1):64–73. doi: 10.1056/NEJMra1706169
- 92. Junghans RP, Ma Q, Rathore R, Gomes EM, Bais AJ, Lo AS, et al. Phase I Trial of Anti-PSMA Designer CAR-T Cells in Prostate Cancer: Possible Role for Interacting Interleukin 2-T Cell Pharmacodynamics as a Determinant of Clinical Response. *Prostate* (2016) 76(14):1257–70. doi: 10.1002/pros.23214
- 93. Slovin SF, Wang X, Hullings M, Arauz G, Bartido S, Lewis JS, et al. Chimeric Antigen Receptor (CAR+) Modified T Cells Targeting Prostate Specific Membrane Antigen (PSMA) in Patients (Pts) With Castrate Metastatic Prostate Cancer (CMPC). *J Clin Oncol* (2013) 31(suppl; abstr TPS3115). doi: 10.1200/jco.2013.31.15_suppl.tps3115
- 94. Carabasi MH, McKean M, Stein MN, Schweizer MT, Luke JJ, Narayan V, et al. PSMA Targeted Armored Chimeric Antigen Receptor (CAR) T-Cells in Patients With Advanced mCRPC: A Phase I Experience. J Clin Oncol (2021) 39(suppl 15; abstr 2534). doi: 10.1200/JCO.2021.39.15_ suppl.2534
- 95. Narayan V, Barber-Rotenberg J, Fraietta J, Hwang WT, Lacey SF, Plesa G, et al. A Phase I Clinical Trial of PSMA-Directed/Tgfβ-Insensitive CAR-T Cells in Metastatic Castration-Resistant Prostate Cancer. J Clin Oncol (2021) 39(suppl 6; abstr 125). doi: 10.1200/JCO.2021.39.6_suppl.125
- 96. Minn I, Huss DJ, Ahn H-H, Chinn TM, Park A, Jones J, et al. Imaging CAR T Cell Therapy With PSMA-Targeted Positron Emission Tomography. Sci Adv (2019) 5(7):eaaw5096-eaaw. doi: 10.1126/ sciadv.aaw5096

- Beck A, Goetsch L, Dumontet C, Corvaïa N. Strategies and Challenges for the Next Generation of Antibody–Drug Conjugates. *Nat Rev Drug Discovery* (2017) 16(5):315–37. doi: 10.1038/nrd.2016.268
- Milowsky MI, Galsky MD, Morris MJ, Crona DJ, George DJ, Dreicer R, et al. Phase 1/2 Multiple Ascending Dose Trial of the Prostate-Specific Membrane Antigen-Targeted Antibody Drug Conjugate MLN2704 in Metastatic Castration-Resistant Prostate Cancer. Urol Oncol (2016) 34(12):530 e15– e21. doi: 10.1016/j.urolonc.2016.07.005
- 99. Petrylak DP, Vogelzang NJ, Chatta K, Fleming MT, Smith DC, Appleman LJ, et al. PSMA ADC Monotherapy in Patients With Progressive Metastatic Castration-Resistant Prostate Cancer Following Abiraterone and/or Enzalutamide: Efficacy and Safety in Open-Label Single-Arm Phase 2 Study. Prostate (2020) 80(1):99–108. doi: 10.1002/pros.23922
- 100. de Bono JS, Fleming MT, Wang JS, Cathomas R, Miralles MS, Bothos J, et al. Phase I Study of MEDI3726: A Prostate-Specific Membrane Antigen-Targeted Antibody–Drug Conjugate, in Patients With mCRPC After Failure of Abiraterone or Enzalutamide. *Clin Cancer Res* (2021) 27 (13):3602–9. doi: 10.1158/1078-0432.ccr-20-4528
- 101. Shaygan B, Zukotynski K, Bénard F, Ménard C, Sistani G, Bauman G, et al. Canadian Urological Association Best Practice Report: Prostate-Specific Membrane Antigen Positron Emission Tomography/Computed Tomography (PSMA PET/CT) and PET/magnetic Resonance (MR) in Prostate Cancer. Can Urol Assoc J (2021) 15(6):162–72. doi: 10.5489/ cuaj.7268
- 102. Eiber M, Herrmann K, Calais J, Hadaschik B, Giesel FL, Hartenbach M, et al. Prostate Cancer Molecular Imaging Standardized Evaluation (PROMISE): Proposed miTNM Classification for the Interpretation of PSMA-Ligand PET/CT. J Nucl Med (2018) 59(3):469–78. doi: 10.2967/jnumed.117.198119
- 103. Rowe SP, Pienta KJ, Pomper MG, Gorin MA. PSMA-RADS Version 1.0: A Step Towards Standardizing the Interpretation and Reporting of PSMA-Targeted PET Imaging Studies. *Eur Urol* (2018) 73(4):485–7. doi: 10.1016/ j.eururo.2017.10.027

Conflict of Interest: The authors declare that the research was conducted in the absence of any commercial or financial relationships that could be construed as a potential conflict of interest.

Publisher's Note: All claims expressed in this article are solely those of the authors and do not necessarily represent those of their affiliated organizations, or those of the publisher, the editors and the reviewers. Any product that may be evaluated in this article, or claim that may be made by its manufacturer, is not guaranteed or endorsed by the publisher.

Copyright © 2021 Ng, Gao, Salari, Zlatev, Heidari and Kamran. This is an openaccess article distributed under the terms of the Creative Commons Attribution License (CC BY). The use, distribution or reproduction in other forums is permitted, provided the original author(s) and the copyright owner(s) are credited and that the original publication in this journal is cited, in accordance with accepted academic practice. No use, distribution or reproduction is permitted which does not comply with these terms.