Research Article

Impact of Unilateral Orbital Radiotherapy on the Structure and Function of Bilateral Human Meibomian Gland

Di Chen (b,¹ Xiaowei Liu (b,¹ Ying Li (b,¹ Hui Guan (b,² and Fuquan Zhang (b²

¹Department of Ophthalmology, Peking Union Medical College Hospital,

Chinese Academy of Medical Sciences & Peking Union Medical College, Beijing 100005, China ²Department of Radiotherapy, Peking Union Medical College Hospital,

Chinese Academy of Medical Sciences & Peking Union Medical College, Beijing 100005, China

Correspondence should be addressed to Xiaowei Liu; waynepumch@163.com

Received 29 May 2018; Accepted 30 August 2018; Published 25 October 2018

Academic Editor: Mário Monteiro

Copyright © 2018 Di Chen et al. This is an open access article distributed under the Creative Commons Attribution License, which permits unrestricted use, distribution, and reproduction in any medium, provided the original work is properly cited.

Background. Radiotherapy (RT) has widely been used to treat ocular tumors, yet the impact of orbital radiation to the meibomian gland has rarely been studied. Our study aims at evaluating the bilateral meibomian gland structure and function 12 months after unilateral orbital RT in patients with ocular tumors. *Methods*. An observational case-control study. A total of 10 eyes 12 months after unilateral orbital RT, 10 contralateral eyes, and 10 normal controls were enrolled. Meibomian gland loss (MGL), lipid layer thickness (LLT), tear film breakup time (TBUT), Schirmer I test, and cornea fluorescein staining were measured. Ocular Surface Disease Index (OSDI) of the RT patients was assessed and compared with normal controls. *Results*. The cumulative median radiotherapy dosage for the patients was 45 (range: 30, 70) Gy. The OSDI score of the patients was significantly greater than the normal controls (22.92 (range: 10.42, 37.50) vs 6.25 (range: 2.08, 10.42), $p \le 0.001$. Significant differences of upper MGL, lower MGL, LLT, and TBUT were found between the diseased eyes and normal controls (37.79% (range: 12.87, 92.41) vs 12.63% (range: 6.13, 42.34), p = 0.007; 61.31% (range: 44.67, 87.98) vs 15.53% (range: 7.65, 45.13), $p \le 0.001$; 40 ICU (range: 23, 100) vs 81.5 ICU (range: 54, 100), p = 0.007; 3.5 s (range: 2, 8) vs 6.5 s (range: 5, 10), p = 0.002). The upper MGL and TBUT of the contralateral eyes were also considerably damaged compared with normal controls. Lower eyelid MGL and cornea staining score of the diseased eye were significantly correlated with radiation dosage (r = 0.913 and 0.680; p = 0.001 and 0.044, respectively). *Conclusion*. Orbital radiotherapy could cause significant damage to the meibomian gland structure and function, not only the diseased eyes but also the contralateral eyes.

1. Background

Meibomian gland is a large sebaceous gland located in the eyelids and responsible for the lipid layer of tear film [1]. Damage to the meibomian gland could cause tear film instability, tear hyperosmolarity, and eventually evaporative dry eye, jeopardizing ocular surface health [2]. Multiple factors could affect meibomian gland function, including aging, deficiency of sex hormones notably androgens, other systemic conditions such as Sjogren's syndrome, psoriasis, and hypertension [3–6]. Besides, the meibomian gland is also vulnerable to external pathological factors due to its superficial location, such as trauma, ocular surgeries, and chemical burns [7–9]. However, the radiation damage of the meibomian gland has rarely been evaluated.

Radiation has been widely used to treat tumor patients, including ocular malignancies [10]. Even though there are effective shielding and precise radiation localization techniques available, orbital radiotherapy (RT) can still induce normal tissue damage and functional impairment, such as cataract, retinopathy, keratopathy, and dry eye [11, 12]. Our study aims at revealing the morphological and functional changes of the bilateral meibomian gland after unilateral orbital RT.

2. Methods

2.1. Study Population. This observational case-control study was conducted at the Department of Ophthalmology in the Peking Union Medical College Hospital. The patients after orbital RT and normal controls were enrolled between April 1,

2016, and March 31, 2017, in our facility. This study adhered to the tenets of the Declaration of Helsinki and was approved by the Institutional Review Board of Peking Union Medical College Hospital. Informed consents were obtained from all subjects.

The RT group included patients who were 12 months after the last session of unilateral orbital RT due to ocular tumors. Exclusion criteria included (1) patients aged less than 18 years old, (2) previous meibomian gland surgery or trauma, (3) meibomian gland or lacrimal gland carcinoma, and (4) bilateral orbital RT. Normal controls were sex- and age-matched participants who did not have any clinical signs or symptoms of ocular surface diseases and were not using any eye drops. Both eyes of the RT patients and the left eye of the normal controls were selected for evaluation.

2.2. Study Protocol. All subjects completed the Ocular Surface Disease Index (OSDI) questionnaire that contains 12 items and scores a range of 0 (no symptoms) to 100 (severe symptoms) points [13]. Clinical measurements were performed in the following order to minimize the effects of the previous test: (1) lipid layer thickness (LLT), (2) tear film breakup time (TBUT), (3) corneal fluorescein staining, (4) Schirmer I test, and (5) meibography.

2.3. Subject Examination. (1) LipiView® II Ocular Surface Interferometer (TearScience Inc, Morrisville, North Carolina, USA) was used to measure the LLT and take the meibography as described [14]. The unit of LLT is interferometry color units (ICU) based on the observed mean interference colors. (2) TBUT was measured 3 times consecutively under slit-lamp biomicroscopy after sodium fluorescein staining, and the median value was recorded. Fluorescein-impregnated paper strip (Tianjin Jingming New Technological Development Co, Ltd, China) was moisturized with saline and then gently applied to the tarsal plate of the lower eyelids for ocular surface staining. (3) Corneal staining was scored according to the NEI/industry grading system (range, 0-15) [15]. (4) Schirmer I test was observed for 5 minutes without anesthesia by a sterile Schirmer test strip (Tianjin Jingming New Technological Development Co, Ltd, China). (5) Meibomian gland loss (MGL, %) was defined as the ratio of the meibomian gland dropout area to the total area outlined by the polygon selection tool of ImageJ (1.47v, National Institutes of Health, Bethesda, Maryland, USA). The total area of the meibomian gland was defined as follows: the proximal border was estimated to be where the glands would have ended in normal MG morphology, the distal border was the actual ending of the glands, the nasal border was defined as the tear punctum, and the temporal border was defined to be the most visible tarsal conjunctiva of the everted lid [16]. All the examinations and MGL calculations were done by one experienced ophthalmologist (D. Chen) who did not know the patient previous medical history at the time of measurement.

2.4. Statistical Analysis. SPSS version 17.0 (SPSS, Inc, Chicago, Illinois, USA) was applied for the statistical analysis. Due to the small sample size of the study, all values were described as median (ranges), and nonparametric tests were used. The alpha level for all tests was 0.05, and the tests were two-tailed. The Mann–Whitney test was used for the comparison between the RT patients and the normal controls. The Wilcoxon rank test was used for the comparison between the diseased eyes and contralateral eyes. Spearman rank correlation analysis was applied to measure the degree of association between the RT dosage and ocular surface parameters. *p* value < 0.05 was considered statistically significant.

3. Results

3.1. Demographics. A total of thirty eyes (10 diseased eyes, 10 contralateral eyes, and 10 normal eyes) were enrolled. The median age of the RT and control group was 46 (range: 33, 79) and 46 (range: 35, 79) respectively (p = 0.971). The sex distribution was identical in both groups (6 males, 4 females).

3.2. Radiotherapy Regimen of the Patients. The RT details are summarized in Table 1. All of these RT patients had biopsy-proven tumor diagnosis. Six out of the ten patients received RT due to stage IE conjunctival mucosa-associated lymphoid tissue lymphoma (MALToma), two due to ocular lymphoma, and the other two due to eyelid basal cell carcinoma. External-beam radiation was delivered in daily doses of 1.8 to 2.0 Gy, and the cumulative median RT dosage was 45 (range: 30, 70) Gy.

3.3. Comparison of Meibomian Gland Structure and Function between the RT Eye, Contralateral Eye, and Normal Controls. Both the upper and lower MGL of the diseased eyes were substantially greater than the contralateral eyes and normal controls. The LLT and TBUT of the diseased eyes were also significantly different than the normal controls (p = 0.007 and 0.002, respectively) (Table 2). In addition to the diseased eyes, RT also caused significant changes of the upper meibomian gland and TBUT of the contralateral eyes compared with normal controls (both p = 0.019). No significant differences of the Schirmer I test and cornea staining score were found among these groups. The OSDI score of the RT patients was significantly greater than the normal controls (22.92 (range: 10.42, 37.50) vs 6.25 (range: 2.08, 10.42), $p \le 0.001$).

Diffuse MGL was found in both eyelids of the diseased eye 12 months after RT (Figures 1(a) and 1(b)), compared with normal controls (Figures 1(e) and 1(f)). The upper and lower meibomian gland loss of the contralateral eyes were relatively mild with more obvious changes of the upper eyelid (Figures 1(c) and 1(d)). One patient (33-year-old female) with right conjunctival MALToma visited our clinic before and three days after RT. Part of the meibography of the diseased eye was blocked by conjunctival tumor before radiotherapy (Figure 2(a)), while the contralateral eye appeared quite normal then (Figure 2(b)). We noticed that the meibomian gland of her both eyes shrank to a linear configuration three days after RT (Figures 2(c) and 2(d)).

| Patient no. | Sex | Age | Diagnosis | RT beam type | RT dosage (Gy) | RT technique | RT area |
|-------------|-----|-----|-----------------------------|-----------------|----------------|---------------------------|---------|
| 1 | М | 79 | MALToma | 6 MV photons | 45 | Tomotherapy | L |
| 2 | Μ | 47 | Eyelid basal cell carcinoma | 5 MeV electron | 70 | Conventional radiotherapy | R |
| 3 | F | 53 | MALToma | 8 MeV electrons | 30 | Conventional radiotherapy | R |
| 4 | F | 33 | MALToma | 6 MV photons | 45 | Tomotherapy | L |
| 5 | М | 72 | MALToma | 6 MV photons | 50 | Tomotherapy | R |
| 6 | М | 45 | Eyelid basal cell carcinoma | 7 MeV electrons | 50 | Conventional radiotherapy | L |
| 7 | М | 46 | MALToma | 6 MV photons | 45 | Tomotherapy | R |
| 8 | F | 42 | Ocular lymphoma | 6 MeV electrons | 60 | Conventional radiotherapy | R |
| 9 | Μ | 61 | Ocular lymphoma | 6 MV photons | 40 | Tomotherapy | L |
| 10 | F | 38 | MALToma | 6 MV photons | 40 | Tomotherapy | R |

TABLE 1: Radiotherapy details of patients undergoing RT.

M: male; F: female; RT: radiotherapy; MALToma: mucosa-associated lymphoid tissue lymphoma; R: right orbital area; L: left orbital area.

TABLE 2: Comparison of the meibomian gland structure and function between the RT and control group.

| | Diseased eyes $(n = 10)$ | Contralateral eyes $(n = 10)$ | Normal controls $(n = 10)$ | p ¹ value | p^2 value | p^3 value |
|-----------------------|--------------------------|-------------------------------|----------------------------|----------------------|-------------|-------------|
| Upper MGL | 37.79 (12.87, 92.41) | 25.54 (15.87, 45.47) | 12.63 (6.13, 42.34) | 0.022 | 0.007 | 0.019 |
| Lower MGL | 61.31 (44.67, 87.98) | 24.37 (11.94, 49.01) | 15.53 (7.65, 45.13) | 0.005 | ≤0.001 | 0.089 |
| LLT | 40 (23, 100) | 68 (12, 100) | 81.5 (54, 100) | 0.114 | 0.007 | 0.280 |
| TBUT | 3.5 (2, 8) | 4.5 (2, 10) | 6.5 (5, 10) | 0.041 | 0.002 | 0.019 |
| Schirmer I test | 9 (5, 12) | 10.5 (2, 16) | 12 (2, 15) | 0.280 | 0.089 | 0.083 |
| Cornea staining score | 1 (0, 3) | 0 (0, 4) | 0 (0, 1) | 0.564 | 0.075 | 0.315 |

All values are described as median (ranges). p^1 : diseased eyes vs contralateral eyes, Wilcoxon rank sum test; p^2 : diseased eyes vs normal controls, Mann–Whitney test; p^3 : contralateral eyes vs normal controls, Mann–Whitney test. p values less than 0.05 are considered significant and highlighted in bold. RT: radiotherapy; MGL: meibomian gland loss; LLT: lipid layer thickness; TBUT: tear film breakup time.

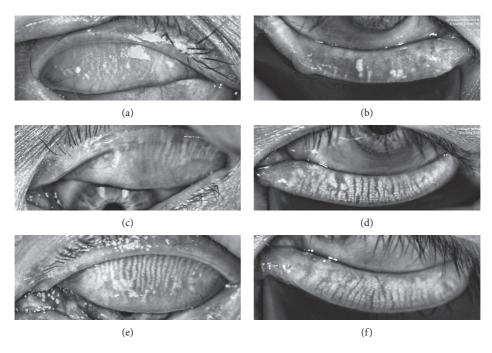

FIGURE 1: Bilateral meibomian gland loss 12 months after unilateral radiotherapy. Meibography shows the upper and lower meibomian gland loss in the diseased eye (a, b) and contralateral eye (c, d) of a 46-year-old male 12 months after unilateral radiotherapy due to right conjunctival MALToma and relatively normal meibomian gland of the left eye of a 52-year-old male control (e, f). MALToma: mucosa-associated lymphoid tissue lymphoma.

However, most of the meibomian gland reappeared 12 months later with more prominent MGL in the diseased eye (Figure 2(e)) and mild MGL in the contralateral eye (Figure 2(f)).

3.4. Correlation of RT Dosage and MGL. Correlation analyses between RT dosage and ocular surface objective measurements are summarized in Table 3. The lower MGL of the diseased eyes showed a significant positive correlation

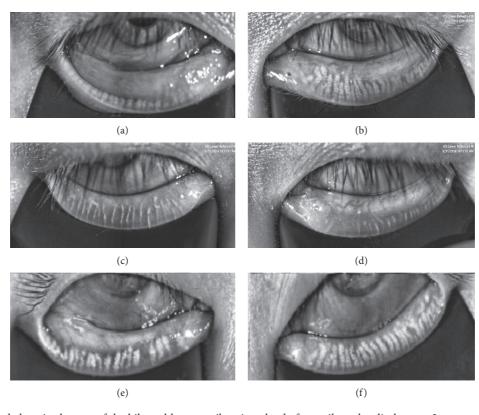

FIGURE 2: Acute and chronic changes of the bilateral lower meibomian gland after unilateral radiotherapy. Lower eyelid meibography of both eyes of a 33-year-old female with right conjunctival MALToma before (a, b), 3 days after (c, d), and 1 year (e, f) after right orbital radiotherapy. The changes of the meibomian gland structure of the diseased eye are shown in (a), (c), and (e), while the contralateral eye in (b), (d), and (f). Part of the meibography was blocked by the conjunctival tumor (*) before radiotherapy (a). Prominent meibomian gland structure recovered 12 months after radiotherapy with more prominent meibomian gland loss in the diseased eye (e) and mild meibomian gland loss in the contralateral eye (f). MALToma: mucosa-associated lymphoid tissue lymphoma.

with RT dosage (p = 0.001), though no significant correlations were found between the MGL of the contralateral eyes with the RT dosage. In the diseased eye group, cornea surface staining also showed a significant positive correlation with RT dosage (p = 0.044). However, this correlation was not found in the contralateral eyes either.

4. Discussion

Previous studies have revealed multiple side effects of orbital RT, including cataract, keratitis, macular edema, radioinduced retinopathy, and dry eye, yet rare has been reported about the toxicity of RT on the meibomian gland [10, 17, 18]. Karp et al. have reported meibomian gland atrophy induced by radiation through histological analysis, and one recently published study also discussed radiationinduced meibomian gland damage [19, 20]. However, our study compared bilateral meibomian gland damage with normal controls induced by unilateral RT. Besides, our study measured both upper and lower MGL and can serve as a complement to Woo's study which only assessed the lower MGL [20]. Also, since we noticed radiation-induced meibomian gland damage might change with time; our study evaluated patients who were exactly 12 months after RT, while Woo's study assessed patients with a wider range

TABLE 3: Correlation analysis between the RT dosage and ocular surface parameters (Spearman rank correlation).

| | Diseased eyes | | Contralateral eyes | | |
|-----------------------------|---------------|-------|-----------------------|-------|--|
| | r | Р | r | P | |
| RT vs upper MGL | 0.285 | 0.457 | -0.207 | 0.594 | |
| RT vs lower MGL | 0.913 | 0.001 | -0.659 | 0.054 | |
| RT vs LLT | 0.080 | 0.838 | 0.477 | 0.194 | |
| RT vs TBUT | 0.233 | 0.546 | 0.538 | 0.135 | |
| RT vs Schirmer I test | 0.449 | 0.226 | 0.420 | 0.260 | |
| RT vs cornea staining score | 0.680 | 0.044 | 0.609 | 0.081 | |

r: correlation coefficient. *p* values less than 0.05 are considered significant and highlighted in bold. RT: radiotherapy dosage; MGL: meibomian gland loss; LLT: lipid layer thickness; TBUT: tear film breakup time.

(3–70 months after RT) [20]. Such disparity of follow-up time might explain the different findings between our study and Woo's study.

The meibomian gland is a large holocrine sebaceous gland that requires constant renewal and differentiation of meibomian gland acinar cells [1, 21]. This means meibomian gland acinar cells are metabolically highly active, which makes them more sensitive to radiation. Besides, the meibomian gland is a superficial tissue located in the eyelid tarsal plate, and this location also makes it more vulnerable to radiation. Ionizing radiation could cause normal tissue injury through multiple mechanisms, involving the generation of reactive oxygen species and subsequent proinflammatory processes, innate immune responses, and DNA damage [22–25]. Radiation-induced long-lived free radicals are thought to cause progressive damage to normal tissues. More recent molecular studies suggest that depletion of tissue stem cells and progenitor cells by radiation could lead to much greater cell loss and tissue damage [26, 27].

Scattered radiation beams might explain the contralateral gland damage, especially the photon beams used in tomotherapy [28]. Upper MGL of the contralateral eyes was found significantly greater than normal controls, but not the lower MGL. Several studies have shown that lower MGL is more prominent than upper MGL in normal subjects [16, 29, 30]. This relative obvious MGL of the lower eyelid in normal population might attenuate the effect caused by RT. Besides, the relatively higher nose bridge adjacent the lower eyelid might block certain irradiative electrons to the lower meibomian gland. These changes suggest more effective protection measures that should be taken for the contralateral eyes during unilateral orbital RT.

We also noticed the linear configuration of the meibomian gland of both eyes three days after RT and its "recovery" 12 months later in one case. To our best knowledge, this phenomenon has never been reported before, and it might be explained by following mechanisms. The meibomian gland is embedded in tarsus connective tissue [31, 32]. The orbicularis muscle, located on the external side of the tarsal plate, generates compression against the meibomian gland and promotes the flow of meibum to the lid margin [1, 33]. Considering soft tissue edema is a common sequela of RT [34], and radiation might cause the edema of tarsus connective tissue and orbicularis muscle, thus compressing the meibomian gland to a linear configuration. As the edema gradually resolves with time, the meibomian gland might return to its "normal" appearance. Besides, the possibility of the meibomian gland acini regeneration cannot be excluded. Such meibomian gland reappearance might worth further exploring for the future stem cell research. The dramatic alteration of the meibomian gland in the contralateral eye further demonstrates that the radiation beam could affect the contralateral eyes, even though the RT is intended to be unilateral. It also implies the meibomian gland loss caused by RT might change with time.

The meibomian gland is the main source of lipid for the human tear film that prevents it against evaporation, and thus meibomian gland damage could impair tear film stability [1]. With the significant loss of the meibomian gland, the patients after RT showed significant shorter TBUT of both eyes and reported much higher OSDI scores than the controls. It has been proved that tear film characteristics are significantly correlated to MGL, and the lower eyelid meibomian gland may play a more vital role in it [3, 14, 35]. Thus, it is not surprising to find the significant decrease of LLT in the diseased eyes and no change in the contralateral eyes, considering the different impact of RT on the lower MGL between these two groups.

The effect of radiation on the meibomian gland seems to be dose-dependent, which indicates appropriate balance of the efficacy, and toxicity should be obtained for the orbital RT. Possible therapeutic strategies include anti-inflammatory agents, inhibitors of proinflammatory cytokines, and stem cell mobilizers. [36–39]. The efficacy of these strategies on the meibomian gland needs more evidence, since little is known about the pathogenesis of orbital RT on the meibomian gland.

Last, some limitations in this study should be considered. First, the sample size is relatively small due to the difficulty of recruiting appropriate patients. Second, our study did not compare the patients before and after RT. The patients might have meibomian gland dysfunction before RT treatment, which may affect the meibomian gland structure. Only two patients received meibography examination before RT, and one of them is shown in Figure 2. Further perspective study could be designed to confirm our conclusions and test the efficacy of possible preventive strategies.

Overall, our study found prominent damages of the bilateral meibomian gland in patients 12 months after unilateral orbital RT. Such meibomian gland damage might impair ocular surface health, thus more effective protection measures should be taken to minimize this underestimated side effect of orbital radiotherapy.

Abbreviations

- RT: Radiotherapy
- MGL: Meibomian gland loss
- LLT: Lipid layer thickness
- TBUT: Tear film breakup time
- OSDI: Ocular surface disease index
- ICU: Interferometry color units.

Data Availability

The data used to support the findings of this study are available from the corresponding author upon request.

Ethical Approval

This study adhered to the tenets of the Declaration of Helsinki and was approved by the Institutional Review Board of Peking Union Medical College Hospital.

Consent

Consents for publication were obtained from all participants.

Conflicts of Interest

The authors declare that they have no conflicts of interest.

Authors' Contributions

X. L. and Y. L. designed the study and recruited subjects. D. C. performed the examinations, analyzed data, and wrote the paper. H. G. and F. Z. collected and analyzed data. All authors reviewed the manuscript.

Acknowledgments

The authors would like to appreciate Dr. Shang Li for his help during the follow-up of participants. This study was supported by the commissioned project of Development Center for Medical Science and Technology, National Health and Family Planning Commission of China (W2015MGD004).

References

- E. Knop, N. Knop, T. Millar, H. Obata, and D. A. Sullivan, "The international workshop on meibomian gland dysfunction: report of the subcommittee on anatomy, physiology, and pathophysiology of the meibomian gland," *Investigative Opthalmology & Visual Science*, vol. 52, no. 4, pp. 1938–1978, 2011.
- [2] K. K. Nichols, G. N. Foulks, A. J. Bron et al., "The international workshop on meibomian gland dysfunction: executive summary," *Investigative Opthalmology & Visual Science*, vol. 52, no. 4, pp. 1922–1929, 2011.
- [3] R. Arita, K. Itoh, K. Inoue, and S. Amano, "Noncontact infrared meibography to document age-related changes of the meibomian glands in a normal population," *Ophthalmology*, vol. 115, no. 5, pp. 911–915, 2008.
- [4] A. Schroder, D. B. Abrar, U. Hampel, M. Schicht, F. Paulsen, and F. Garreis, "In vitro effects of sex hormones in human meibomian gland epithelial cells," *Experimental Eye Research*, vol. 151, pp. 190–202, 2016.
- [5] T. Suzuki, Y. Minami, A. Komuro, N. Yokoi, and S. Kinoshita, "Meibomian gland physiology in pre- and postmenopausal women," *Investigative Opthalmology & Visual Science*, vol. 58, no. 2, pp. 763–771, 2017.
- [6] J. J. Siak, L. Tong, W. L. Wong et al., "Prevalence and risk factors of meibomian gland dysfunction: the Singapore Malay eye study," *Cornea*, vol. 31, no. 11, pp. 1223–1228, 2012.
- [7] H. Sagara, T. Sekiryu, H. Noji, M. Ogasawara, Y. Sugano, and H. Horikiri, "Meibomian gland loss due to trabeculectomy," *Japanese Journal of Ophthalmology*, vol. 58, no. 4, pp. 334–341, 2014.
- [8] S. Mizoguchi, H. Iwanishi, M. Kokado et al., "Ocular surface alkali injury damages meibomian glands in mice," *Ocular Surface*, vol. 15, no. 4, pp. 713–722, 2017.
- [9] C. Busse, C. Hartley, C. Kafarnik, and M. Pivetta, "Ocular alkaline injury in four dogs-presentation, treatment, and follow-up: a case series," *Veterinary Ophthalmology*, vol. 18, no. 2, pp. 127–134, 2015.
- [10] J. S. Goda, L. W. Le, N. J. Lapperriere et al., "Localized orbital mucosa-associated lymphoma tissue lymphoma managed with primary radiation therapy: efficacy and toxicity," *International Journal of Radiation Oncology***Biology***Physics*, vol. 81, no. 4, pp. e659–e666, 2011.
- [11] V. Gregoire, W. De Neve, A. Eisbruch, N. Lee, D. Van Den Weyngaert, and D. Van Gestel, "Intensitymodulated radiation therapy for head and neck carcinoma," *Oncologist*, vol. 12, no. 5, pp. 555–564, 2007.
- [12] K. S. Chao, G. Ozyigit, and W. L. Thorsdad, "Toxicity profile of intensity-modulated radiation therapy for head and neck carcinoma and potential role of amifostine," *Seminars in Oncology*, vol. 30, no. 18, pp. 101–108, 2003.
- [13] R. M. Schiffman, M. D. Christianson, G. Jacobsen, J. D. Hirsch, and B. L. Reis, "Reliability and validity of the ocular surface disease Index," *Archives of Ophthalmology*, vol. 118, no. 5, pp. 615–621, 2000.

- [14] Y. Eom, J. S. Lee, S. Y. Kang, H. M. Kim, and J. S. Song, "Correlation between quantitative measurements of tear film lipid layer thickness and meibomian gland loss in patients with obstructive meibomian gland dysfunction and normal controls," *American Journal of Ophthalmology*, vol. 155, no. 6, pp. 1104–1110, 2013.
- [15] M. A. Lemp, "Report of the national eye institute/industry workshop on clinical trials in dry eyes," *CLAO Journal*, vol. 21, no. 4, pp. 221–232, 1995.
- [16] H. Pult and B. H. Riede-Pult, "Non-contact meibography: keep it simple but effective," *Contact Lens and Anterior Eye*, vol. 35, no. 2, pp. 77–80, 2012.
- [17] S. M. Kharod, M. P. Herman, C. G. Morris, J. Lightsey, W. M. Mendenhall, and N. P. Mendenhall, "Radiotherapy in the management of orbital lymphoma: a single institution's experience over 4 decades," *American Journal of Clinical Oncology*, vol. 41, no. 1, pp. 100–106, 2018.
- [18] T. W. Bolek, H. M. Moyses, R. B. Marcus Jr. et al., "Radiotherapy in the management of orbital lymphoma," *International Journal of Radiation Oncology***Biology***Physics*, vol. 44, no. 1, pp. 31–36, 1999.
- [19] L. A. Karp, B. W. Streeten, and D. G. Cogan, "Radiationinduced atrophy of the Meibomian gland," *Archives of Ophthalmology*, vol. 97, no. 2, pp. 303–305, 1979.
- [20] Y. J. Woo, J. Ko, Y. W. Ji, T. I. Kim, and J. S. Yoon, "Meibomian gland dysfunction associated with periocular radiotherapy," *Cornea*, vol. 36, no. 12, pp. 1486–1491, 2017.
- [21] D. A. Sullivan, Y. Liu, W. R. Kam et al., "Serum-induced differentiation of human meibomian gland epithelial cells," *Investigative Opthalmology & Visual Science*, vol. 55, no. 6, pp. 3866–3877, 2014.
- [22] A. Acheva, G. Schettino, and K. M. Prise, "Pro-inflammatory signaling in a 3D organotypic skin model after low LET irradiation-NF-kappaB, COX-2 activation, and impact on cell differentiation," *Frontiers in Immunology*, vol. 8, p. 82, 2017.
- [23] J. H. Kim, K. A. Jenrow, and S. L. Brown, "Mechanisms of radiation-induced normal tissue toxicity and implications for future clinical trials," *Radiation Oncology Journal*, vol. 32, no. 3, pp. 103–115, 2014.
- [24] Y. Su, J. A. Meador, C. R. Geard, and A. S. Balajee, "Analysis of ionizing radiation-induced DNA damage and repair in threedimensional human skin model system," *Experimental Dermatology*, vol. 19, no. 8, pp. e16–e22, 2010.
- [25] E. A. Ahmed, D. Agay, G. Schrock, M. Drouet, V. Meineke, and H. Scherthan, "Persistent DNA damage after high dose in vivo gamma exposure of minipig skin," *PLoS One*, vol. 7, no. 6, Article ID e39521, 2012.
- [26] W. Hur and S. K. Yoon, "Molecular pathogenesis of radiationinduced cell toxicity in stem cells," *International Journal of Molecular Sciences*, vol. 18, no. 12, p. 2749, 2017.
- [27] B. Meyer, M. R. Fabbrizi, S. Raj, C. L. Zobel, D. E. Hallahan, and G. G. Sharma, "Histone H3 lysine 9 acetylation obstructs ATM activation and promotes ionizing radiation sensitivity in normal stem cells," *Stem Cell Reports*, vol. 7, no. 6, pp. 1013–1022, 2016.
- [28] P. Bloch and R. Wallace, "Computer generated scatter dose distributions for 6-MV radiotherapy photon beams," *Medical Physics*, vol. 6, no. 2, pp. 149–152, 1979.
- [29] L. C. McCann, A. Tomlinson, E. I. Pearce, and C. Diaper, "Tear and meibomian gland function in blepharitis and normals," *Eye & Contact Lens: Science & Clinical Practice*, vol. 35, no. 4, pp. 203–208, 2009.
- [30] S. Srinivasan, K. Menzies, L. Sorbara, and L. Jones, "Infrared imaging of meibomian gland structure using a novel

keratograph," Optometry and Vision Science, vol. 89, no. 5, pp. 788–794, 2012.

- [31] J. V. Jester, N. Nicolaides, and R. E. Smith, "Meibomian gland studies: histologic and ultrastructural investigations," *Investigative Ophthalmology & Visual Science*, vol. 20, no. 4, pp. 537–547, 1981.
- [32] H. Kakizaki, T. Nakano, H. Ikeda, D. Selva, and I. Leibovitch, "Tarsal elastic fiber distribution: an anatomic study," *Oph-thalmic Plastic & Reconstructive Surgery*, vol. 27, no. 2, pp. 128-129, 2011.
- [33] R. G. Linton, D. H. Curnow, and W. J. Riley, "The meibomian glands: an investigation into the secretion and some aspects of the physiology," *British Journal of Ophthalmology*, vol. 45, no. 11, pp. 718–723, 1961.
- [34] M. L. Richardson, G. C. Zink-Brody, R. M. Patten, W. J. Koh, and E. U. Conrad, "MR characterization of post-irradiation soft tissue edema," *Skeletal Radiology*, vol. 25, no. 6, pp. 537–543, 1996.
- [35] H. Pult, B. H. Riede-Pult, and J. J. Nichols, "Relation between upper and lower lids' meibomian gland morphology, tear film, and dry eye," *Optometry and Vision Science*, vol. 89, no. 3, pp. E310–E315, 2012.
- [36] S. Delanian, R. Porcher, S. Balla-Mekias, and J. L. Lefaix, "Randomized, placebo-controlled trial of combined pentoxifylline and tocopherol for regression of superficial radiationinduced fibrosis," *Journal of Clinical Oncology*, vol. 21, no. 13, pp. 2545–2550, 2003.
- [37] V. K. Singh and L. A. Beattie, "Seed TM: vitamin E: tocopherols and tocotrienols as potential radiation countermeasures," *Journal of Radiation Research*, vol. 54, no. 6, pp. 973–988, 2013.
- [38] J. Wang, M. Boerma, Q. Fu, A. Kulkarni, L. M. Fink, and M. Hauer-Jensen, "Simvastatin ameliorates radiation enteropathy development after localized, fractionated irradiation by a protein C-independent mechanism," *International Journal of Radiation Oncology***Biology***Physics*, vol. 68, no. 5, pp. 1483–1490, 2007.
- [39] I. M. Lombaert, P. K. Wierenga, T. Kok, H. H. Kampinga, G. deHaan, and R. P. Coppes, "Mobilization of bone marrow stem cells by granulocyte colony-stimulating factor ameliorates radiation-induced damage to salivary glands," *Clinical Cancer Research*, vol. 12, no. 6, pp. 1804–1812, 2006.