

SURGICAL NEUROLOGY INTERNATIONAL

SNI: Spine

OPEN ACCESS

For entire Editorial Board visit : http://www.surgicalneurologyint.com Nancy E. Epstein, MD Winthrop Hospital, Mineola, NY, USA

Case Report

Cervicothoracic syringomyelia caused by cervical spinal stenosis: Case report and literature review

Mohamed Badri, Ghassen Gader, Kamel Bahri, Ihsen Zammel

Department of Neurosurgery, Faculty of medicine of Tunis, El Manar-Tunis University, Burns and Trauma Center, Ben Arous, Tunisia

 $E-mail: Mohamed\ Badri\ -\ badri.med@gmail.com; *Ghassen\ Gader\ -\ gastghagad@yahoo.fr; Kamel\ Bahri\ -\ kamelbahri@yahoo.com; lhsen\ Zammel\ -\ ihsenzammel@gmail.com$

*Corresponding author

Received: 22 September 17

Accepted: 08 October 17

Published: 06 December 17

Abstract

Background: Syringomyelia is commonly associated with Chiari malformations, spinal trauma, arachnoiditis, or tumors. However, rarely, cervical canal stenosis is implicated in intramedullary cavitations.

Case Discription: Here, we report the case of a 60-year-old male patient who presented with loss of pain and temperature sensation in upper extremities associated with a spastic tetraparesis. On magnetic resonance imaging, the patient was found to have syringomyelia extending from C1 to Th3. Following posterior decompressive surgery, the syrinx resolved along with the patient's neurological complaints.

Conclusion: Here, the authors presented a case and reviewed the literature regarding how cervical spinal stenosis may contribute to cervical or thoracic syringomyelia.

Key Words: Cervical canal stenosis, surgery, syringomyelia

Access this article online Website: www.surgicalneurologyint.com DOI: 10.4103/sni.sni_350_17 Quick Response Code:

INTRODUCTION

Syringomyelia is characterized by a cystic, fluid-filled cavity presenting inside the spinal cord. [11] The various etiologies of syringomyelia include craniovertebral junction abnormalities (e.g. Chiari malformation, basilar invagination), meningitis, intramedullary tumors, hemorrhagic, and/or posttraumatic spinal injuries. [4]

However, rarely has cervical spinal stenosis/spondylosis contributed to the formation of a cervicothoracic syrinx.^[5,6,11] Here, we present a case of cervical canal stenosis resulting in C1–T3 syrinx formation, and provide a literature review.

CASE DESCRIPTION

A 60-year-old male presented with a 1-year history of a traumatic, increasing radicular pain and loss of pain and temperature in the upper extremities, accompanied by a severe and spastic tetraparesis. Neurological examination

revealed mainly spastic tetraparesis and syringomyelic syndrome in the upper limbs. The cervical magnetic resonance imaging (MRI) on T2-weighted studies showed circumferential spondylotic (cervical spondylosis and osteophytes, and posteriorly by ligament flavum hypertrophy) compression at the C3/C4, C4/C5, and C5/C6 levels [Figure 1a]. MRI on T1-WI has also revealed a cervicothoracic syringomyelia extending from C1 to T3 [Figure 1b].

This is an open access article distributed under the terms of the Creative Commons Attribution-NonCommercial-ShareAlike 3.0 License, which allows others to remix, tweak, and build upon the work non-commercially, as long as the author is credited and the new creations are licensed under the identical terms.

For reprints contact: reprints@medknow.com

How to cite this article: Badri M, Gader G, Bahri K, Zammel I. Cervicothoracic syringomyelia caused by cervical spinal stenosis: Case report and literature review. Surg Neurol Int 2017;8:288.

http://surgicalneurologyint.com/Cervicothoracic-syringomyelia-caused-by-cervical-spinal-stenosis:-Case-report-and-literature-review/

Table 1: Literature review of syringomyelia secondary to spinal cord compression

Author	Year	Age	Sondylosis level	Proposed mechanism	Treatment	Clinical follow-up	Radiological follow-up
Rebai et al.[11]	2002	70	NA	Spondylosis C2-C6	Decompressive laminectomy C1-C6	Improved	Resolution
Kimura et al.[6]	2004	64	C4-C5; C6-C7	Spondylosis	C4-5 and C6-C7 dissectomy + cage	Improved	Resolution
Butteriss et al.[1]	2006	70	C5-C6	Spondylosis	No treatment		
Landi et al.[9]	2013	66	C3-T1 syrinx, spondylosis		4-level laminectomy and posterior fusion	Mildimprovement	Increased syrinx
Venkata et al.[13]	2014	53	C4-C6 spondylosis		C3-C4 laminectomy for holocord syrinx	6 months improved	Resolution
Our case	2017	60	Cord Compression C3-C6 spondylosis		C2-C6 laminectomy	Symptoms improved	Reduced Syrinx

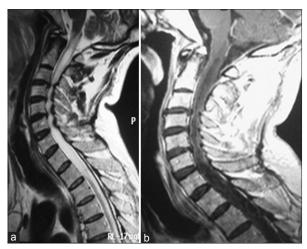

Figure 1: (a) Preoperative sagittal T2-WI MRI showing stenosis of the cervical spine. (b) Sagittal T1-WI MRI reveling a syringomyelia as a central spinal cord hyporintensity extended from C1 to T3

Following a C2–C6 cervical laminectomy, the patient fully recovered. The MRI obtained six months postoperatively showed complete regression of the prior syrinx [Figure 2].

DISCUSSION

Syringomyelia is associated with numerous different pathologies, including spinal trauma, Chiari malformation or other craniocervical anomalies, meningitis, but rarely, cervical spondylosis.

Etiologies of syrinx with cervical spondylosis

Theories leading to syrinx formation secondary to cervical spondylosis include ischemia, [13] microtrauma (resulting in myelomalacia and cavitation), [3] a sloshing effect secondary to a local block in cerebrospinal flow, [6] and dissociation of pressure above and below the block leading to transmural fluid movement. [7]

Treatment options for cervicothoracic syrinx

Although there are various treatment options for cervical-thoracic syrinx due to Chiari malformations (e.g., foramen magnum decompression and syringosubarachnoid shunt), there are no established procedure for dealing with syrinxes due to cervical spondylosis with immediate regression of the intramedullary cavitation and symptoms [Table 1].^[2,8]

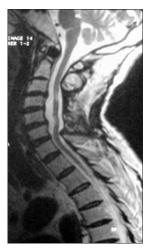

Figure 2:TI WI MRI at 6 months postoperative showing resolution of the syrinx

The regression of the syringomyelic cavity in our patient, and in other reports, is that the relief of epidural compression is the main element in the pathophysiology of the formation of syrinx.^[10,12]

CONCLUSION

Cervicothoracic syringomyelia attributed to cervical spondylosisis is rare. Here, surgical decompression, consisting of a C2–C6 laminectomy, addressing circumferential spondylotic changes resulted in the regression of symptoms and complete radiological resolution of the syrinx.

Declaration of patient consent

The authors certify that they have obtained all appropriate patient consent forms. In the form the patient has given her consent for her images and other clinical information to be reported in the journal. The patient understands that name and initial will not be published and due efforts will be made to conceal identity, but anonymity cannot be guaranteed.

Financial support and sponsorship None.

Conflicts of interest

There are no conflicts of interest.

REFERENCES

- Butteriss DJ, Birchall D. A Case of Syringomyelia Associated with Cervical Spondylosis. Br | Radiol 2006;79:123-5.
- Chang, HS, Nejo T, Yoshida S, Oya S, Matsui T. Increased Flow Signal in Compressed Segments of the Spinal Cord in Patients with Cervical Spondylotic Myelopathy. Spine 2014;39:2136-42.
- Elliott NSJ, Bertram CD, Martin BA, Brodbelt AR. Syringomyelia: A Review of the Biomechanics. J Fluids Structures 2013;40:1-24.
- Greitz D. Unraveling the Riddle of Syringomyelia. Neurosurg Rev 2006;29:251-4.
- Kato N, Tanaka T, Nagashima H, Arai T, Hasegawa Y, Tani S. Syrinx Disappearance Following Laminoplasty in Cervical Canal Stenosis Associated with Chiari Malformation: Case Report. Neurol Med Chir 2010;50:172-4.
- Kimura R, Park YS, Nakase H, Sakaki T. Syringomyelia Caused by Cervical Spondylosis. Acta Neurochir 2004;146:175-8.
- 7. Klekamp J. The Pathophysiology of Syringomyelia-historical Overview and

- Current Concept. Acta Neurochir 2002;144:649-64.
- Klekamp J. Surgical treatment of multilevel cervical spondylosis in patients with or without a history of syringomyelia. Eur Spine J 2017;26:948-57.
- Landi A, Nigro L, Marotta N, Mancarella C, Donnarumma P, Delfini R. Syringomyelia Associated with Cervical Spondylosis. World J Clin Cases 2013;1:111-5.
- Levine DN. The Pathogenesis of Syringomyelia Associated with Lesions at the Foramen Magnum: A Critical Review of Existing Theories and Proposal of a New Hypothesis. J Neurol Sci 2004;220:3-21.
- Rebai R, Boudawara MZ, Ben Yahia M, Mhiri C. Syringomyelobulbia Associated with Cervical Spondylosis. Pathophysiology and Therapeutic Implications. Neurochirurgie 2002;48:120-3.
- Tortora F, Napoli M, Caranci F, Cirillo M, Pepe D, Cirillo S. Spontaneous Regression of Syringomyelia in a Young Patient with Chiari Type I Malformation. J Neuroradiol 2012;25:593-7.
- Venkata SSB, Arimappamagan A, Lafazanos S, Pruthi N. Syringomyelia Secondary to Cervical Spondylosis: Case Report and Review of Literature. Journal of Neurosciences in Rural Practice 2014;5(Suppl 1):S78.