A rare cause of sudden chest pain and dyspnea A CARE-compliant case report of Chilaiditi syndrome

Yanling Xu, MD^{a,b}, Qi Wang, MM^a, Guangping Meng, MM^a, Dapeng Li, MM^c, Zhiming Ma, MM^d, Peng Gao, MD^a, Jie Zhang, MD^a, Qun Zhang, MM^{a,e,*}, Zhenzhong Su, MD^{a,*}

Abstract

Rationale: Chilaiditi syndrome is a rare disorder characterized by a broad spectrum of (gastro-intestinal) symptoms caused by interposition of a segment of bowel between the liver and the diaphragm. Most cases present with abdominal symptoms and the morbidity tend to increase with age.

Patient concerns: Here we present a rare case of Chilaiditi syndrome. An elderly postmenopausal woman developed unresolved postoperative respiratory symptoms and chest pain. Chest auscultation revealed considerable attenuation of respiratory sounds. She showed postoperative increase in D-dimer level and sudden onset of dyspnea.

Diagnoses: Considering the presence of atelectasis in the middle and lower lobes of the right lung, bedside fiberoptic bronchoscopy was performed immediately to rule out bronchial phlegm embolism. However, no phlegm embolism was found in the left lung, and a small amount of yellow–white mucus was seen in the upper lobe of the right lung. Due to external pressure, the lumen of the middle and lower lobes of the right lung was obviously narrowed.

Interventions: The patient was placed in a semi-sitting position and a tube was passed through the anus to decompress the intestinal cavity; in addition, she received potassium supplementation.

Outcomes: The patient's symptoms improved markedly. Chest and semi-supine abdominal plain radiographs showed enhanced lung markings, shadows in the left lower lung lobes, elevation of the right diaphragm, and small amount of pneumoperitoneum. The patient recovered after 5 days of continuous treatment and was discharged.

Lessons: Emergency computed tomographic pulmonary angiography may facilitate the diagnosis of Chilaiditi syndrome, especially in the postoperative setting. Occurrence of Chilaiditi syndrome in this patient was likely associated with surgical factors. Appropriate investigations and clear identification of etiology are essential for successful treatment.

Abbreviation: CTPA = computed tomographic pulmonary angiography.

Keywords: chest pain, Chilaiditi syndrome, dyspnea

Editor: Maya Saranathan.

This work was supported in part by a grant from Provincial Natural Science Foundation of Jilin (#3D517R953429).

Written informed consent was obtained from the patient for publication of the case.

The authors have no conflicts of interest to disclose.

All data generated or analyzed during this study are included in this published article [and its supplementary information files].

^a Department of Respiratory Medicine, ^b Department of Geriatrics and General Medicine, ^c Departments of Respiratory Medicine, Affiliated Hospital of Jilin Medical University, Jilin, Jilin 132000, ^d Department of Gastrointestinal Nutrition and Hernia Surgery, ^e Department of Critical Care Medicine, The Second Affiliated Hospital of Jilin University, Changchun, Jilin 130041, China.

^{*} Correspondence: Zhenzhong Su, Qun Zhang, Department of Respiratory Medicine, The Second Affiliated Hospital of Jilin University, 218 Ziqiang Street, Nanguan District, Changchun, Jilin 130041, China (e-mails: su_zhenzhong@163.com, zhangquncn@163.com).

Copyright © 2020 the Author(s). Published by Wolters Kluwer Health, Inc. This is an open access article distributed under the Creative Commons Attribution License 4.0 (CCBY), which permits unrestricted use, distribution, and reproduction in any medium, provided the original work is properly cited.

How to cite this article: Xu Y, Wang Q, Meng G, Li D, Ma Z, Gao P, Zhang J, Zhang Q, Su Z. A rare cause of sudden chest pain and dyspnea: A CAREcompliant case report of Chilaiditi syndrome. Medicine 2020;99:20(e20220).

Received: 20 March 2019 / Received in final form: 20 February 2020 / Accepted: 8 April 2020

http://dx.doi.org/10.1097/MD.000000000020220

1. Introduction

Chilaiditi syndrome is characterized by hepato-diaphragmatic interposition of the bowel, which typically involves the transverse colon. The estimated global morbidity rate is 0.025% to 0.28%.^[1] Chilaiditi syndrome was first reported by the Greek scholar Demetrius Chilaiditi in 1910.^[2] It refers to the interposition of the colon through the anterior hepatic space or the posterior hepatic space between the liver and the diaphragm. The condition may be caused by congenital or acquired liver descent and abnormal location.^[3] For example, abnormal development of hepatic ligaments and/or hepatic lobes or cirrhotic atrophy of hepatic lobes may enlarge the hepatic diaphragm space and cause displacement of the transverse colon into the hepatic diaphragm space. Because of the relative lack of awareness of this disease, it is liable to be misdiagnosed as pulmonary embolism. Here we report a case of interpositional colon syndrome that presented as postoperative acute chest pain and dyspnea. Appropriate^[3] investigations facilitated prompt diagnosis and treatment.

Medicir

2. Case report

A 66-year-old woman with cervical squamous cell carcinoma was admitted to the department of gynecology on October 16, 2018. Preoperative chest computed tomography showed no abnormal-

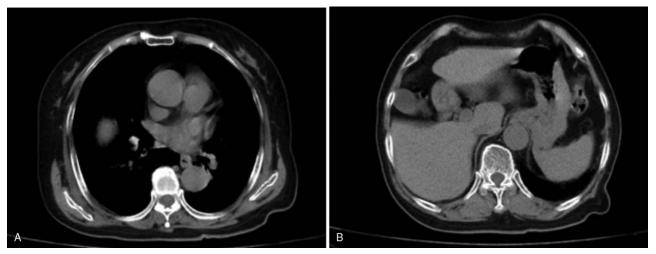

Figure 1. Preoperative CT shows no abnormality of diaphragm or colon (A and B).

ity of diaphragm or colon (Fig. 1A and B). On the second day after the operation, the patient had no abdominal distension and was asked to get out of bed as a preventive measure against thrombosis. At 19:00 hours on the same day, the patient developed acute right chest pain and dyspnea; there was no nausea or vomiting. Her percutaneous oxygen saturation showed a progressive decrease with a minimum level of 75%. Chest auscultation revealed considerable attenuation of respiratory sounds. The results of arterial blood gas analysis were: PO₂ 43 mm Hg; PCO₂ 39 mm Hg; D-dimer 1.13 µg/mL; K⁺ 3.19 mmol/L; Ca²⁺ 1.97 mmol/L; P 0.58 mmol/L; Mg²⁺ 0.70 mmol/L. Postoperative increase in D-dimer level and sudden development of dyspnea in an elderly postmenopausal woman with tumor was highly suspicious of pulmonary embolism; therefore, emergency computed tomographic pulmonary angiography (CTPA) was performed. However, no signs of pulmonary embolism, thrombosis in the leg veins, or patchy lung consolidation were observed (Fig. 2A and B). At the same time, there was upward displacement of the diaphragm along with left-sided shift of the mediastinum (Fig. 2C); in addition, the colon was found located between the liver and the diaphragm (Fig. 2D). Considering the presence of atelectasis in the middle and lower lobes of the right lung, bedside fiberoptic bronchoscopy was performed immediately to rule out bronchial phlegm embolism. However, no phlegm embolism was found in the left lung, and a small amount of yellow-white mucus was seen in the upper lobe of the right lung. Due to external pressure, the lumen of the middle and lower lobes of the right lung was obviously narrowed. Based on the patient's symptoms and the results of CTPA, the diagnosis of Chilaiditi syndrome was established. Written informed consent of the patient was obtained for publication of this case report. This case study was approved by the ethics committee of The Second Affiliated Hospital of Jilin University.

The patient was placed in a semi-sitting position and a tube was passed through the anus to decompress the intestinal cavity; in addition, she received potassium supplementation. The patient's symptoms improved markedly from October 21, 2018. Bedside chest and semi-supine abdominal plain radiographs (Fig. 3A and B) showed enhanced lung markings, shadows in the left lower lung lobes, elevation of the right diaphragm, and small amount of pneumoperitoneum. Her serum K^+ level was 4.0 mmol/L. The patient recovered after 5 days of continuous treatment and was discharged.

We also performed a literature search for similar case reports using the term Chilaiditi syndrome, and identified 13 other cases of Chilaiditi syndrome (mean age of patients: 56.4 years, 8 males, and 5 females). These cases were reported from America, Egypt, China, India, Turkey, Italy, Singapore, and Japan.^[4–13] The clinical features ranged from lack of symptoms to abdominal pain, flatulence, decreased appetite, nausea, vomiting, constipation, dyspnoea, and chest pain (Table 1).

3. Discussion

Chilaiditi syndrome or subphrenic interposition of the colon is a rare condition with a predilection for male (male to female ratio, 4:1).^[1] Chilaiditi syndrome is incidentally detected in 0.025% to 0.28% of chest and abdominal plain films^[14,15] and 1.18% to 2.4% of abdominal computed tomography scans.^[15] The main radiological sign is appearance of intra-abdominal free air. In this case, CT examination of the chest revealed the presence of this disease. Conditions that lead to enlarged right subdiaphragmatic space or hypermobility of the intestines may cause Chilaiditi syndrome. Various factors may predispose to Chilaiditi syndrome including diaphragmatic, intestinal, hepatic, and other factors. In addition, iatrogenic factors may also lead to Chilaiditi syndrome.^[14,16] A previous study suggested that abdominal pain with subphrenic free air may not always suggest surgical emergency. A combination of physical examination and imaging assessment may help arrive at a correct diagnosis and avoid unnecessary surgery.^[17] In the case report by Gad et al, Chilaiditi syndrome was diagnosed by computed tomography; in addition, the authors highlighted the importance of physical examination in assessing patients with apparent air under the diaphragm.^[10]

In our patient, the condition was related to gynecological operation. The clinical symptoms of Chilaiditi syndrome are associated with respiratory and digestive systems such as abdominal pain, constipation, vomiting, respiratory distress, anorexia, volvulus, or intestinal obstruction. One patient developed intestinal perforation. Conservative management is

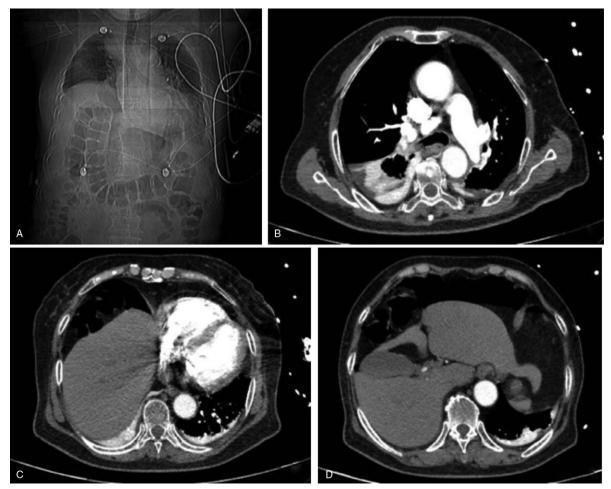

Figure 2. CT showing no signs of pulmonary embolism, leg vein thrombosis, or patchy lung consolidation (A and B). There is upward displacement of the diaphragm along with left-sided shift of the mediastinum (C). The colon is seen located between the liver and the diaphragm (D).

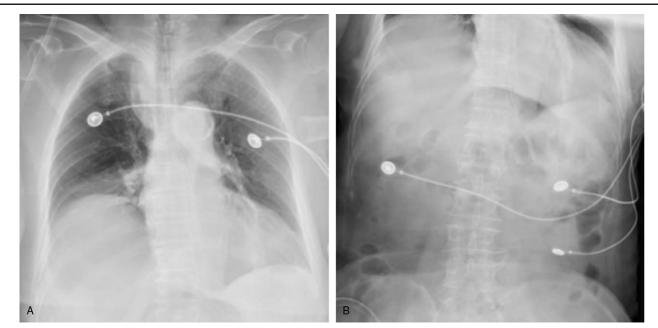

Figure 3. Chest (A) and semi-supine abdominal plain (B) radiographs showing enhanced lung markings, shadows in the left lower lung lobes, elevation of the right diaphragm, and mild pneumoperitoneum.

Summary of published case reports of Chilaiditi syndrome.

| Author | Country | Clinical characteristics | Male/female | Age (yr) | Imaging method |
|-------------------------------------|-----------|-------------------------------------------------------------------------------------------------------------------------------------------------------|-------------|----------|---------------------------------|
| Kathawa et al 2019 ^[11] | America | Pneumoperitoneum | Female | 88 | Chest radiograph; CT |
| Gad et al 2018 ^[10] | Egypt | Pneumoperitoneum | Male | 49 | Chest radiograph; CT |
| Zhang et al 2017 ^[13] | China | Right-sided flank pain | Male | 62 | Chest radiograph; CT |
| Mistry et al 2017 ^[12] | India | Dyspnea, right hypochondrium pain | Male | 67 | Chest radiograph; ultrasound |
| | | Asymptomatic | Male | 19 | Chest radiograph |
| | | Severe pain in the upper abdomen | Female | 42 | Chest radiograph; ultrasound |
| | | Abdominal pain in the right upper quadrant, distension, constipation, vomiting, and occasional pain in right lower abdomen and umbilical region | Female | 65 | Chest radiograph; CT |
| Chen et al 2016 ^[17] | Turkey | Intermittent upper abdominal pain and constipation | Male | 8 | Chest radiograph; CT |
| Guerra et al 2016 ^[5] | Italy | Crampy, upper abdominal pain | Male | 69 | Chest radiograph; CT |
| Tan et al 2016 ^[21] | Singapore | Dyspnoea | Male | 78 | Chest radiograph; CT |
| Watanabe et al 2015 ^[9] | Japan | Right-sided Bochdalek hernia | Female | 65 | CT |
| Antonacci et al 2011 ^[7] | Italy | Dyspnea and large bowel obstruction | Male | 58 | Chest radiograph; CT |
| Messina et al 2008 ^[8] | Italy | Dyspnea | Female | 63 | Chest radiograph; CT |

CT = computed tomography.

often sufficient in children with symptomatic Chilaiditi syndrome.^[18] The precise etiopathogenetic mechanism of Chilaiditi syndrome is not clear,^[19] and it is mainly associated with congenital and acquired factors. The diagnosis of Chilaiditi syndrome seems to be relatively straightforward because the interposition of the colon (the so-called Chilaiditi sign) is observable on chest films, abdominal plain films, or B-ultrasound; however, this sign can be present temporarily or permanently.^[20] Previous case reports suggest that Chilaiditi syndrome may appear at any age; dyspnoea and upper abdominal plain are commonly reported initial symptoms. Chest radiograph and CT are helpful in the diagnosis.^[4–13]

The treatment strategy for Chilaiditi syndrome mainly includes conservative management with nasogastric decompression, administration of stool softeners and enemas, and intravenous fluids. Conservative treatment is the first choice for most patients, unless the condition occurs in a surgical setting. Our patient was also conservatively treated. This treatment has been shown to be effective.

Our patient did not exhibit a chronic disease course; she developed postoperative acute dyspnea and right chest pain. Pulmonary embolism (PTE) was highly suspected based on the history of surgery, dyspnea, chest pain, and elevated D-dimer level. However, for patients with unresolved respiratory symptoms and chest pain, emergency CTPA can facilitate accurate diagnosis, especially in patients after operation.

4. Conclusion

In conclusion, we present a rare case of Chilaiditi syndrome and highlight the key aspects of diagnosis and treatment. Maintenance of electrolyte balance, physical activity, and consumption of high-fiber diet help promote intestinal peristalsis and resolve the symptoms. Emergency CTPA may facilitate the diagnosis of Chilaiditi syndrome, especially in the postoperative setting. In addition, we believe that the occurrence of Chilaiditi syndrome in this patient was associated with surgical factors. Finally, appropriate investigations and clear etiology are essential for successful treatment.

Author contributions

Conceptualization: Yanling Xu, Zhenzhong Su.

- Data curation: Yanling Xu, Qi Wang, Guangping Meng, Dapeng Li, Zhiming Ma, Peng Gao, Jie Zhang, Qun Zhang, Zhenzhong Su.
- Funding acquisition: Yanling Xu, Zhenzhong Su.
- Investigation: Yanling Xu, Qi Wang, Dapeng Li, Zhiming Ma, Peng Gao, Jie Zhang, Qun Zhang, Zhenzhong Su.
- Methodology: Zhenzhong Su.
- Project administration: Yanling Xu.
- Resources: Qi Wang, Guangping Meng, Dapeng Li, Zhiming Ma, Peng Gao, Jie Zhang, Qun Zhang.
- Supervision: Yanling Xu, Zhenzhong Su.
- Validation: Yanling Xu, Qi Wang, Guangping Meng, Dapeng Li, Zhiming Ma, Peng Gao, Jie Zhang, Qun Zhang, Zhenzhong Su.
- Visualization: Yanling Xu, Qi Wang, Guangping Meng, Dapeng Li, Zhiming Ma, Peng Gao, Jie Zhang, Qun Zhang, Zhenzhong Su.
- Writing original draft: Yanling Xu, Qi Wang, Guangping Meng, Dapeng Li.
- Writing review & editing: Yanling Xu, Qi Wang, Guangping Meng, Dapeng Li, Zhiming Ma, Peng Gao, Jie Zhang, Qun Zhang, Zhenzhong Su.

References

- Moaven O, Hodin RA. Chilaiditi syndrome: a rare entity with important differential diagnoses. Gastroenterol Hepatol (N Y) 2012;8:276–8.
- [2] Chilaiditi D. Zurfrage der hepatoptose und ptoseimallgemeinen im anschluss an drei f€alle von tempor€arer, partiellerleberverlagerung. Fortschr Geb Rontgenstr 1910;16:173–208.
- [3] Singh H, Hidayat RA, Chugh JC, et al. Suprahepatic interposition of colon (Chilaiditi syndrome) and congenital hemihypertrophy. An unusual association. Clin Pediatr (Phila) 1989;28:541–2.
- [4] Evrengul H, Yuksel S, Orpak S, et al. Chilaiditi syndrome. J Pediatr 2016;173:260.
- [5] Guerra F, Sacchetti R. Chilaiditi syndrome. An uncommon cause of crampy, upper abdominal pain. Ann Hepatol 2016;15:773–4.
- [6] Tan TS, Tan JS. Chilaiditi syndrome: an uncommon cause of dyspnoea. Br J Hosp Med (Lond) 2019;80:55.

- [7] Antonacci N, Di Saverio S, Biscardi A, et al. Dyspnea and large bowel obstruction: a misleading Chilaiditi syndrome. Am J Surg 2011;202: e45–7.
- [8] Messina M, Paolucci E, Casoni G, et al. A case of severe dyspnea and an unusual bronchoscopy: the Chilaiditi syndrome. Respiration 2008; 76:216–7.
- [9] Watanabe M, Ishibashi O, Watanabe M, et al. Complicated adult rightsided Bochdalek hernia with Chilaiditi's syndrome: a case report. Surg Case Rep 2015;1:95.
- [10] Gad MM, Al-Husseini MJ, Salahia S, et al. Chilaiditi syndrome a rare case of pneumoperitoneum in the emergency department: a case report. J Med Case Rep 2018;12:263.
- [11] Kathawa J, George K, Piper M. Chilaiditi syndrome is a rare disease with features that resemble pneumoperitoneum. Clin Gastroenterol Hepatol 2019;17:A30.
- [12] Mistry KA, Bhoil R, Kumar N, et al. Significance of Chilaiditi sign and Chilaiditi syndrome. Emerg Nurse 2017;25:26–31.
- [13] Zhang R, Tan J, Zhang G, et al. Chilaiditi syndrome with an unusual radiographic image: a crescent-shaped liver. Dig Liver Dis 2017;49:452.

- [14] Aldoss IT, Abuzetun JY, Nusair M, et al. Chilaiditi syndrome complicated by cecal perforation. South Med J 2009;102:841–3.
- [15] Farkas R, Moalem J, Hammond J. Chilaiditi's sign in a blunt trauma patient: a case report and review of the literature. J Trauma 2008;65:1540–2.
- [16] Platz TA, Barker M, Carlo J, et al. Chilaiditi syndrome an interesting complication in a bariatric surgery patient. Surg Obes Relat Dis 2006;2:57–8. discussion 59–60.
- [17] Chen SY, Chen NF, Lu CS. Chilaiditi syndrome. QJM 2016;109:625-6.
- [18] Saber AA, Boros MJ. Chilaiditi's syndrome: what should every surgeon know? Am Surg 2005;71:261–3.
- [19] Hountis P, Chounti M. Chilaiditi's sign or syndrome? Diagnostic question in two patients with concurrent cardiovascular diseases. Monaldi Arch Chest Dis 2017;87:775.
- [20] Uygungul E, Uygungul D, Ayrik C, et al. Chilaiditi sign: why are clinical findings more important in ED? Am J Emerg Med 2015;33:733e731– e732.
- [21] Tan TS, Ng YZk, Badowski C, et al. Assays to study consequences of cytoplasmic intermediate filament mutations: the case of epidermal keratins. Methods Enzymol 2016;568:219–53.