

Original paper

## Diagnostic accuracy and prognostic value of lung ultrasound in coronavirus disease (COVID-19)

Javid Azadbakht<sup>1,A,B,D,F</sup>, Maryam Saffari<sup>1,A,B,F</sup>, Hamidreza Talarie<sup>1,A,B,C,F</sup>, Mahsa Masjedi Esfahani<sup>1,A,B,C,D,E,F</sup>,  
Mahdi Barzegar<sup>2,3,A,C,D,E</sup>

<sup>1</sup>Department of Radiology, Faculty of Medicine, Kashan University of Medical Sciences, Kashan, Iran

<sup>2</sup>Department of Neurology, School of Medicine, Isfahan University of Medical Sciences, Isfahan, Iran

<sup>3</sup>Isfahan Neurosciences Research Centre, Alzahra Research Institute, Isfahan University of Medical Sciences, Isfahan, Iran

### Abstract

**Purpose:** This study aimed to assess the correlation between lung ultrasound (LUS) and computed tomography (CT) findings and the predictability of LUS scores to anticipate disease characteristics, lab data, clinical severity, and mortality in patients with COVID-19.

**Material and methods:** Fifty consecutive hospitalized PCR-confirmed COVID-19 patients who underwent chest CT scan and LUS on the first day of admission were enrolled. The LUS score was calculated based on the presence, severity, and distribution of parenchymal abnormalities in 14 regions.

**Results:** The participants' mean age was  $54.60 \pm 19.93$  years, and 26 (52%) were female. All patients had CT and LUS findings typical of COVID-19. The mean value of CT and LUS severity scores were  $11.80 \pm 3.89$  (ranging from 2 to 20) and  $13.74 \pm 6.43$  (ranging from 1 to 29), respectively. The LUS score was significantly higher in females ( $p = 0.016$ ), and patients with dyspnoea ( $p = 0.048$ ), HTN ( $p = 0.034$ ), immunodeficiency ( $p = 0.034$ ), room air  $\text{SpO}_2 \leq 93$  ( $p = 0.02$ ), and pleural effusion ( $p = 0.036$ ). LUS findings were strongly correlated with CT scan results regarding lesion type, distribution, and severity in a region-by-region fashion (92-100% agreement). An LUS score of 14 or higher was predictive of room air  $\text{SpO}_2 \leq 93$  and ICU admission, while an LUS score  $\geq 12$  was predictive of death ( $p = 0.011$ ,  $0.023$ , and  $0.003$ , respectively).

**Conclusions:** Our results suggested that LUS can be used as a valuable tool for detecting COVID-19 pneumonia and determining high-risk hospitalized patients, helping to triage and stratify high-risk patients, which waives the need to undertake irradiating chest CT and reduces the burden of overworked CT department staff.

**Key words:** lung ultrasound, computed tomography scan, coronavirus, COVID-19.

### Introduction

The recent pneumonia outbreak originating from Wuhan, China in December 2019 is caused by the SARS-CoV-2 virus, and the resultant infection is known as new coronavirus disease (COVID-19) [1]. As of 20 July 2021, more than 190 million confirmed COVID-19 cases have been

reported by the World Health Organization (WHO), claiming a death count of above 4 million [2].

Diagnosis of COVID-19 is confirmed by a real-time reverse transcription-polymerase chain reaction (RT-PCR) assay. Novel coronavirus-induced pneumonia (NCP), the main pathological feature of COVID-19, being responsible for respiratory failure and death in COVID-19

### Correspondence address:

Mahsa Masjedi Esfahani, Department of Radiology, Faculty of Medicine, Kashan University of Medical Sciences, Kashan, Iran, e-mail: [mahsami141@gmail.com](mailto:mahsami141@gmail.com)

### Authors' contribution:

A Study design · B Data collection · C Statistical analysis · D Data interpretation · E Manuscript preparation · F Literature search · G Funds collection

patients, is mainly identified by imaging [3]. Computed tomography (CT) has been the most widely recommended imaging method for screening suspected patients of COVID-19. It typically shows bilateral basal and peripheral pulmonary lesions [4,5]. However, it has downsides that cannot be overlooked, including the need for decontaminating equipment with each use, high price, and radiation exposure.

In recent years there has been growing interest in using lung ultrasound (LUS) as a bedside and easily reproducible imaging modality for identifying lung abnormalities. It is also a safe, non-ionizing, accurate, and not costly diagnostic tool. Several studies have shown the high accuracy of LUS in detecting bacterial and viral pneumonia and acute respiratory distress syndrome [6-8]. It has been suggested that LUS is a sensitive and relatively specific test to diagnose COVID-19 and to determine its outcome in all ages and during pregnancy [9,10]. It is more sensitive than a chest radiograph, without X-ray base imaging drawbacks and limitations, and offering portability and ease of sterilization [11-15]. Some studies showed that LUS findings are consistent with CT scan results and can be used interchangeably for COVID-19 diagnosis.

In the present study, we aimed to investigate the accuracy of LUS to diagnose COVID-19 and to determine its outcome. LUS-CT agreement in scoring lung abnormalities was also assessed.

## Material and methods

### Participants

This cross-sectional, observational study was carried out on 50 RRT-PCR-confirmed COVID-19 patients referring to our tertiary teaching health centre from 21 September to 21 October 2020. Demographic data and relevant medical history of patients, including age, sex, and comorbidities (diabetes mellitus [DM], hypertension [HTN], cardiovascular disease [CVD], cerebrovascular accident [CVA], cancer, and immunodeficiency) were extracted from electronic and paper records in an encrypted manner. Lab data (including haemogram, C-reactive protein [CRP], erythrocyte sedimentation rate [ESR], and lactate dehydrogenase [LDH]), and COVID-19-related symptoms (including fever, fatigue, dyspnoea, cough, myalgia, nausea, vomiting, diarrhoea, loss of consciousness, and sore throat) were also recorded. All patients underwent detailed and systematic LUS and chest CT exam on the first day of admission. The study was approved by the regional bioethics committee, and written informed consent was obtained from all subjects before enrolment.

### Chest computed tomography acquisition/interpretation

All chest CT scans were performed in maximum inspiration tolerated by the patients, with the patient centred

inside the CT gantry in a supine position, with raised arms. No contrast medium was administered. All chest CT scans were performed using a 16-slice multidetector scanner (Toshiba Alexion, TSX-034A, Canon, Japan). CT parameters were as follows: tube voltage of 120 kVp; tube current of 100-120 mAS with automatic exposure control; Pitch factor of 1-1.5; slice thickness of 1.0-3.0 mm; reconstruction interval of 1.0-3.0 mm; and a sharp reconstruction kernel (lung kernel).

All CT images were independently reviewed by 2 competent radiologists, experienced in thoracic imaging (with 7 and 6 years of experience), blinded to the patients' clinical condition and LUS findings. The CT images were evaluated on lung (width, 1500 HU; level, -600 HU) and mediastinal (width, 400 HU; level, 40 HU) windows, and were interpreted and reported according to the Fleischner Society Glossary [16]. Radiologists assigned a score (from 0 to 5) to any lobe of either lung of each patient, based on the extension of airspace opacities [17,18] as follows: Score 0 no lobar involvement; score 1 - < 5% lobar involvement; score 2 - 5-25% involvement; score 3 - 25-50% involvement; score 4 - 50-75% involvement; and score 5 - 75% or greater involvement. The CT severity score for each patient was defined as the sum of all these scores, ranging from 0 to 25, with a higher score indicating greater severity. Moreover, the presence of pleural effusion in each side, regardless of its volume, was determined.

### Lung ultrasound acquisition/interpretation

LUS was performed by a trained radiology resident blinded to clinical data and CT findings, according to the international guidelines for the indications of LUS in COVID-19 patients [19]. We made 2 minor modifications to the mentioned guideline according to what was recommended in an article commentary [20]. Instead of the inter-nipple line, the upper margin of the 4<sup>th</sup> costal cartilage was set as a landmark to separate upper and middle regions. The T10 vertebra was also considered the landmark for posterior lower regions instead of the so-called curtain sign (Figure 1).

Cine loops from each area were saved in an encoded form, not recognized by interpreters (the same 2 radiologists who analysed the CT images). Patients underwent an LUS exam using a linear transducer, with a frequency of 7-8 MHz; a single focal point was set on the pleural line [21] in an intercostal approach to cover the most expansive lung area possible with a single scan. Three possible abnormalities were considered and scored [19]: (i) single or multiple foci of non-confluent (skipped) B-line (score: 1), (ii) diffuse confluent B lines (score: 2), and (iii) parenchymal consolidations with air or fluid bronchograms causing pleural interruption (score: 3). Non-confluent (skipped) and confluent B lines were differentiated based on Szabo *et al.* [21]. Each region's scores were reported and analysed separately.



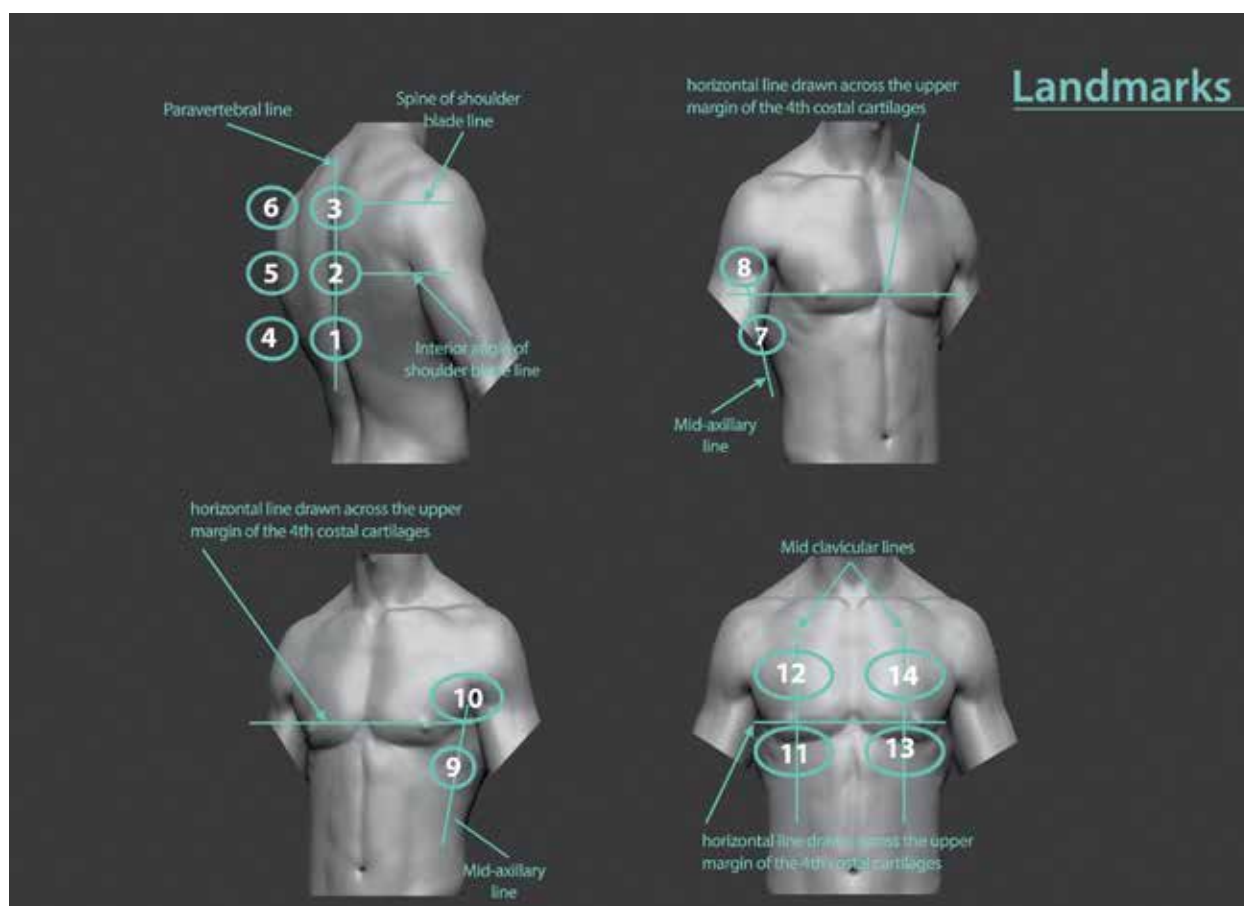

**Figure 1.** Schematic presentation of recommended sequenced lung ultrasound examination, which was followed in our study. 1: right posterior lower, 2: right posterior middle, 3: right posterior upper, 4: left posterior lower, 5: left posterior middle, 6: left posterior upper, 7: right lateral lower, 8: right lateral upper, 9: left lateral lower, 10: left lateral upper, 11: right anterior lower, 12: right anterior upper, 13: left anterior lower, 14: left anterior upper

CT scan was considered as the gold standard modality of diagnosis, and LUS images were compared to CT findings to test their accuracy. CT/LUS findings were considered compatible in accordance with the following [22]: normal CT correlating with normal LUS, ground-glass opacity (GGO), interlobular septal thickening, or crazy paving pattern in CT with B-line (of any type) in LUS, and consolidation in CT with consolidation in LUS.

### Statistical analysis

We presented data as mean  $\pm$  standard deviation (SD) or median (interquartile range [IQR]) for continuous variables and frequency (%) for categorical variables. We used the independent sample t-test to compare the means of normally distributed continuous variables. A  $\chi^2$  test was used to analyse differences among categorical variables. Pearson correlation was used to find association between continuous variables. The model performance was assessed using the area under the curve (AUC) of the receiver-operating characteristics and measures of diagnostic accuracy, such as sensitivity and specificity. The optimal cut-off point of the model was determined using the Youden index, calculated as (sensitivity + specificity - 1) [23]. Data were analysed by SPSS v. 22.0 (IBM Inc., Chicago, Ill.,

USA), and the significance level was defined as a *p*-value of 0.05 or lower.

### Results

This was a cross-sectional, observational study conducted in a tertiary care teaching referral centre on 50 RT-PCR-confirmed hospitalized patients with a mean age of 54.60  $\pm$  19.93 years, 26 (52%) of whom were female. Demographic, clinical, and laboratory data are shown in Table 1. The most common comorbidities recorded were hypertension (34%) and diabetes mellitus (26%), and participants most frequently presented on-admission with dyspnoea (70%), fever (64%), and myalgia (64%). The mean value of CT and LUS severity scores (CT-SS and LUS-SS) were 11.80  $\pm$  3.89 (ranging from 2 to 20) and 13.74  $\pm$  6.43 (ranging from 1 to 29), respectively. LUS-SS was significantly higher in females (*p* = 0.016), and in patients with dyspnoea (0.048), HTN (*p* = 0.034), immunodeficiency (*p* = 0.034), room air SpO<sub>2</sub>  $\leq$  93 (*p* = 0.02), and pleural effusion in LUS (*p* = 0.036). LUS-SS positively correlated with age (*r* = 0.427, *p* = 0.002), ESR (*r* = 0.530, *p* = 0.000), and WBC count (*r* = 0.285, *p* = 0.045), and negatively correlated with oxygen saturation in room air (*r* = -0.405, *p* = 0.004).

**Table 1.** Demographic, historical, clinical, and laboratory findings

Variable		n (%)	US	CT	Poor outcome			
					Yes	No		
Demographic	Sex	Male	24 (48)	11.50 ± 6.34	10.75 ± 3.23	5 (20.8)	19 (79.2)	
		Female	26 (52)	15.81 ± 5.90	12.77 ± 4.24	7 (26.9)	19 (73.1)	
		p-value	–	0.016	0.066	0.614		
	Age	Mean ± SD	54.60 ± 19.93	–	–	64.58 ± 18.98	51.45 ± 19.40	
		r (p-value)	–	0.427 (0.002)	0.268 (0.060)	0.045		
Comorbidities	DM	Yes	13 (26)	16.61 ± 6.20	14.23 ± 4.47	5 (38.5)	8 (61.5)	
		No	37 (74)	12.73 ± 6.29	10.95 ± 3.32	7 (18.9)	30 (81.1)	
		p-value	–	0.060	0.007	0.156		
	HTN	Yes	17 (34)	16.41 ± 6.23	12.24 ± 3.80	5 (29.4)	12 (70.6)	
		No	33 (66)	12.36 ± 6.18	11.58 ± 3.97	7 (21.2)	26 (78.8)	
		p-value	–	0.034	0.575	0.520		
	CVD	Yes	6 (12)	18.00 ± 4.15	12.83 ± 4.26	2 (33.3)	4 (66.7)	
		No	44 (88)	13.16 ± 6.50	11.66 ± 3.86	10 (22.7)	34 (77.3)	
		p-value	–	0.084	0.493	0.568		
	CVA	Yes	1 (2)	–	–	1 (100.0)	0	
		No	49 (98)	–	–	11 (22.4)	38 (77.6)	
		p-value	–	–	–	0.240		
	Cancer	Yes	2 (4)	17.50 ± 9.19	16.00 ± 0.00	2 (100.0)	0	
		No	48 (96)	13.58 ± 6.38	11.63 ± 3.87	10 (20.8)	38 (79.2)	
		p-value	–	0.405	0.120	0.054		
	Immunodeficiency	Yes	3 (6)	21.33 ± 9.29	16.67 ± 1.15	2 (66.7)	1 (33.3)	
		No	47 (94)	13.25 ± 6.03	11.49 ± 3.79	10 (21.3)	37 (78.7)	
		p-value	–	0.034	0.024	0.139		
	Symptoms	Fever	Yes	32 (64)	13.31 ± 6.87	11.47 ± 3.88	8 (25.0)	24 (75.0)
			No	18 (36)	14.50 ± 5.68	12.39 ± 3.94	4 (22.4)	14 (77.8)
			p-value	–	0.537	0.427	0.825	
Rash		Yes	0	–	–	–	–	
		No	50 (100)	–	–	–	–	
		p-value	–	–	–	–		
Fatigue		Yes	17 (34)	14.41 ± 5.46	12.24 ± 3.68	3 (17.6)	14 (82.4)	
		No	33 (66)	13.39 ± 6.94	11.58 ± 4.02	9 (27.3)	24 (72.7)	
		p-value	–	0.601	0.575	0.450		
Myalgia		Yes	32 (64)	12.81 ± 5.96	11.78 ± 4.05	9 (28.1)	23 (71.9)	
		No	18 (36)	15.39 ± 7.08	11.83 ± 3.68	3 (16.7)	15 (83.3)	
		p-value	–	0.177	0.964	0.362		
Chest pain		Yes	6 (12)	10.50 ± 6.38	9.50 ± 2.17	1 (16.7)	5 (83.3)	
		No	44 (88)	14.18 ± 6.39	12.11 ± 3.98	11 (25.0)	33 (75.0)	
		p-value	–	0.192	0.123	1.000		
Dyspnoea	Yes	35 (70)	14.91 ± 6.01	11.66 ± 3.88	8 (22.9)	27 (77.1)		
	No	15 (30)	11.00 ± 6.76	12.13 ± 4.01	4 (26.7)	11 (73.3)		
	p-value	–	0.048	0.696	0.773			

Table 1. Cont.

Variable		<i>n</i> (%)	US	CT	Poor outcome		
					Yes	No	
Symptoms	Cough	Yes	30 (60)	13.60 ± 6.47	12.00 ± 3.82	7 (23.3)	23 (76.7)
		No	20 (40)	13.95 ± 6.55	11.50 ± 4.06	5 (25.0)	15 (75.0)
		<i>p</i> -value	–	0.853	0.660	0.892	
	Sputum	Yes	7 (14)	12.43 ± 5.91	10.14 ± 5.01	2 (28.6)	5 (71.4)
		No	43 (86)	13.95 ± 6.56	12.07 ± 3.67	10 (23.3)	33 (76.7)
		<i>p</i> -value	–	0.566	0.227	0.760	
	Sore throat	Yes	7 (14)	12.83 ± 6.36	12.00 ± 2.65	1 (14.3)	6 (85.7)
		No	43 (86)	13.88 ± 6.51	11.77 ± 4.08	11 (25.6)	32 (74.4)
		<i>p</i> -value	–	0.700	0.885	0.516	
	Anorexia	Yes	7 (14)	11.28 ± 4.75	11.71 ± 3.86	1 (14.3)	6 (85.7)
		No	43 (86)	14.14 ± 6.63	11.81 ± 3.94	11 (25.6)	32 (74.4)
		<i>p</i> -value	–	0.281	0.951	0.516	
	Nausea	Yes	11 (22)	16.36 ± 7.66	13.36 ± 3.23	2 (18.2)	9 (81.8)
		No	39 (78)	13.00 ± 5.95	11.36 ± 3.98	10 (25.6)	29 (74.4)
		<i>p</i> -value	–	0.127	0.132	0.609	
	Vomiting	Yes	8 (16)	17.00 ± 8.05	13.00 ± 3.12	1 (12.5)	7 (87.5)
		No	42 (84)	13.12 ± 5.99	11.57 ± 3.98	11 (26.2)	31 (73.8)
		<i>p</i> -value	–	0.119	0.346	0.406	
	Diarrhoea	Yes	7 (14)	15.14 ± 7.77	14.00 ± 4.58	1 (14.3)	6 (85.7)
		No	43 (86)	13.51 ± 6.27	11.44 ± 3.70	11 (25.6)	32 (74.4)
		<i>p</i> -value	–	0.540	0.107	0.516	
Loss of consciousness	Yes	0	–	–	–	–	
	No	50 (100)	–	–	–	–	
	<i>p</i> -value	–	–	–	–		
Haemoptysis	Yes	1 (2)	–	–	0	1 (100.0)	
	No	49 (98)	–	–	12 (24.5)	37 (75.5)	
	<i>p</i> -value	–	–	–	1.000		
Laboratory	WBC	Median (Q1-Q3)	6.15 (4.30-8.35)	–	–	5.65 (3.87-10.62)	6.15 (4.45-7.90)
		<i>r</i> ( <i>p</i> -value)	–	0.285 (0.045)	0.093 (0.520)	0.973	
	LYMPH	Median (Q1-Q3)	22.9 (17.65-38)	–	–	21.2 (10.92-42.25)	23.6 (18-35.37)
		<i>r</i> ( <i>p</i> -value)	–	–0.214 (0.135)	–0.285 (0.045)	0.691	
	NEUT	Median (Q1-Q3)	69.65 (55.75-78.6)	–	–	61.55 (47.45-82.12)	70 (59.75-78.15)
		<i>r</i> ( <i>p</i> -value)	–	0.021 (0.883)	0.116 (0.420)	0.699	
	PLT	Median (Q1-Q3)	169 (135.75-287.25)	–	–	145 (50.5-209.25)	190.5 (150.75-319.75)
		<i>r</i> ( <i>p</i> -value)	–	–0.003 (0.986)	0.211 (0.141)	0.022	
	AST	Median (Q1-Q3)	31.5 (22.75-40)	–	–	34 (22.5-58.25)	31.5 (22.75-40)
		<i>r</i> ( <i>p</i> -value)	–	–0.087 (0.603)	–0.060 (0.718)	0.420	
	ALT	Median (Q1-Q3)	23 (17-33)	–	–	20.5 (17-27.5)	26.5 (17.75-33)
		<i>r</i> ( <i>p</i> -value)	–	–0.115 (0.493)	0.083 (0.620)	0.419	
	ALKP	Median (Q1-Q3)	180.5 (143-228.5)	–	–	189.5 (145-227.25)	177.5 (143-229.25)
		<i>r</i> ( <i>p</i> -value)	–	0.292 (0.076)	–0.150 (0.369)	0.774	
	CRP	Median (Q1-Q3)	50.5 (16.5-109.25)	–	–	76.5 (37.5-183.5)	44 (13.5-103.75)
		<i>r</i> ( <i>p</i> -value)	–	0.198 (0.167)	0.263 (0.065)	0.146	

Table 1. Cont.

Variable			n (%)	US	CT	Poor outcome	
						Yes	No
Laboratory	ESR	Median (Q1-Q3)	28 (16.0-51.5)	–	–	54.5 (19.25-85.25)	26 (14.5-41.25)
		r (p-value)	–	0.530 (0.000)	0.518 (0.000)	0.041	
	LDH	Median (Q1-Q3)	554 (435.5-780.0)	–	–	664 (504-924)	500.5 (413.5-725.25)
		r (p-value)	–	0.358 (0.016)	0.364 (0.014)	0.072	
Clinical	SpO <sub>2</sub>	≤ 93	22 (44)	16.09 ± 5.91	13.77 ± 3.49	8 (36.4)	14 (63.6)
		> 93	28 (56)	11.89 ± 6.32	10.25 ± 3.50	4 (14.3)	24 (85.7)
		p-value	–	0.020	0.001	0.139	
		Median (Q1-Q3)	94 (91-96)	–	–	89.5 (88-94)	95 (92-96)
		r (p-value)	–	–0.405 (0.004)	–0.549 (0.000)	0.009	
Imaging	Pleural effusion	Yes	9 (18)	17.78 ± 5.02	14.00 ± 5.02	5 (55.6)	4 (44.4)
		No	41 (82)	12.85 ± 6.42	11.32 ± 3.48	7 (17.1)	34 (82.9)
		p-value	–	0.036	0.060	0.014	

ALKP – alkaline phosphatase, ALT – alanine aminotransferase, AST – aspartate aminotransferase, CRP – C-reactive protein, CT – computed tomography, CVA – cerebrovascular accident, CVD – cardiovascular disease, DM – diabetes mellitus, ESR – erythrocyte sedimentation rate, HTN – hypertension, LDH – lactate dehydrogenase, LYMPH – lymphocyte count, NEUT – neutrophil count, PLT – platelet, US – ultrasound, WBC – white blood cell count.  
 Poor outcome represents ICU admission or deceation in hospital course.

Table 2. Time interval between onset of symptoms and lung ultrasound (US)/CT imaging

TI		n (%)	Most common finding (%) / mostly involving
TI between symptom onset and CT (day)	< 3	32 (64)	NL (50.7)/RPU, LPU
	3-7	10 (20)	GGO/ST/CP (67.8)/RPM
	> 7	8 (16)	GGO/ST/CP (55.4)/RPL
TI between symptom onset and US (day)	< 3	29 (58)	NL (47.8)/LPM
	3-7	9 (18)	Multi B (64.4)/LAL
	> 7	12 (24)	Multi B (63.7)/RPL
TI between CT and US (day)	Median (IQR)	1 (0-2)	

CP – crazy paving pattern, GGO – ground glass opacity, LAL – left anterior lower, LPM – left posterior middle, LPU – left posterior upper, Multi B – not-clustered multifocal skipped B-lines, RPL – right posterior lower, RPM – right posterior middle, RPU – right posterior upper, ST – septal thickening

We found a negative correlation between CT-SS and lymphocyte count ( $r = -0.285, p = 0.045$ ) and oxygen saturation in room air ( $r = -0.549, p = 0.000$ ), while there was a positive correlation between CT-SS and ESR ( $r = 0.518, p = 0.000$ ) and LDH ( $r = 0.364, p = 0.014$ ). SpO<sub>2</sub> ≤ 93 was significantly associated with higher CT-SS ( $p = 0.001$ ). Among all clinical and para-clinical features, advanced age ( $p = 0.045$ ), lower platelet count ( $p = 0.022$ ), higher ESR ( $p = 0.041$ ), lower room air SpO<sub>2</sub> ( $p = 0.009$ ), and pleural effusion ( $p = 0.014$ ) were correlated with a dismal prognosis.

The time intervals between the onset of COVID-19 attributable symptoms and LUS and CT scan performing are summarized in Table 2.

All patients had CT and LUS findings typical of COVID-19 [13,24-28]. Normal ultrasonography exam was only found in 22% (11/50) of posterior right lower

regions (Table 3). LUS findings perfectly matched chest CT scan features both in terms of lesion type and lesion distribution, with a strong agreement between 2 modalities on a region-by-region basis (ranging from minimum LUS-CT match of 92% in anterior left lower regions to maximum LUS-CT match of 100% in the anterior right lower, posterior right middle, and posterior left upper regions). LUS-SS score also showed a moderate uphill correlation with CT-SS ( $r = 0.497, p = 0.000$ ).

As shown in Table 4, ICU admission was required in 11 (22%) patients. Five (10%) patients eventually died of COVID-19. The area under the ROC curve (AUC) was calculated to predict COVID-19-related mortality. The best predictive cut-offs for LUS-SS and CT-SS are listed in Table 5. LUS-SS ≥ 14 and CT-SS ≥ 10 were predictive of room air SpO<sub>2</sub> of ≤ 93 with AUC of 0.705 ( $p = 0.011$ ) and 0.764 ( $p = 0.001$ ), respectively. LUS-SS of 12 or higher



**Table 3.** Lung ultrasound (US) features in standardized regions and chest computed tomography (CT) findings in corresponded areas

Region	US						CT			CT/LUS match (%)
	NL	Single B	Multi B	Clust B	Confl B	Cons.	NL	GGO ST/CP	Cons.	
RAU	22	1	15	10	4	1	26	24	0	96
RAL	20	1	16	8	5	3	24	24	2	100
RLU	16	5	13	8	13	3	19	24	9	98
RLL	12	4	14	12	9	6	15	28	10	96
RPU	24	6	10	5	5	2	29	19	2	98
RPM	18	3	17	9	5	2	18	29	6	100
RPL	11	6	18	5	11	7	12	28	14	98
LAU	12	0	12	11	20	2	24	22	4	94
LAL	15	2	15	8	10	7	25	22	4	92
LLU	19	1	9	4	19	3	25	21	4	98
LLL	15	1	11	5	16	8	18	25	7	96
LPU	26	5	10	6	4	5	32	15	3	100
LPM	24	1	13	8	6	5	26	21	6	96
LPL	19	1	14	8	10	6	22	26	6	98
In total	253	37	187	107	137	61	315	328	77	
Score	13.74 ± 6.43 (1-29)*						11.80 ± 3.89 (2-20)*			
Correlation of US and CT	0.497 (0.000)**									

CP – crazy paving pattern, GGO – ground glass opacity, LAL – left anterior lower, LAU – left anterior upper, LLL – left lateral lower, LLU – left lateral upper, LPM – left posterior middle, LPL – left posterior lower, LPU – left posterior upper, Q1-Q3 – quartile 1 to quartile 3, RAL – right anterior lower, RAU – right anterior upper, RLL – right lateral lower, RLU – right lateral upper, RPM – right posterior middle, RPL – right posterior lower, RPU – right posterior upper, TI – time interval, ST – septal thickening

\*Mean ± SD (*p*-value), \*\**r* (*p*-value).

**Table 4.** Patient outcomes and lung ultrasound and computed tomography (CT) scores

Outcome		<i>n</i> (%)	US	CT
Admission in ICU	Yes	11 (22)	17.09 ± 5.77	14.27 ± 3.52
	No	39 (78)	12.79 ± 6.36	11.10 ± 3.73
	<i>p</i> -value	–	0.049	0.015
Death	Yes	5 (10)	18.80 ± 4.32	11.80 ± 3.56
	No	45 (90)	13.18 ± 6.42	11.80 ± 3.96
	<i>p</i> -value	–	0.063	1.000

ICU – intensive care unit, US – ultrasound examination

**Table 5.** Suggested cut-offs for computed tomography (CT) and lung ultrasound (LUS) severity scores to predict patients' in-hospital outcome

		Cut-off	Sensitivity	Specificity	AUC	<i>p</i> -value	95% CI
SpO <sub>2</sub> ≤ 93	US	14	68.18	78.57	0.705	0.011	(0.559-0.825)
	CT	10	81.82	64.29	0.764	0.0001	(0.622-0.872)
Admission in ICU	US	12	81.82	56.41	0.707	0.023	(0.562-0.827)
	CT	14	63.64	82.05	0.738	0.008	(0.594-0.852)
Death	US	12	100	53.33	0.760	0.003	(0.618-0.869)
	CT	–	–	–	0.513	0.930	(0.368-0.657)

According to calculated *p*-values, CT severity score was unable to predict death; likewise, LUS score could not predict intensive care unit admission.

was predictive of ICU admission and death with an AUC of 0.707 (*p* = 0.023) and 0.760 (*p* = 0.003); however, CT-SS of 14 or higher was predictive of ICU admission with an AUC of 0.738 (*p* = 0.008) (Figure 2). No discriminatory CT-SS cut-off was found to predict mortality.

## Discussion

Our study suggested that LUS can be a promising technique for identifying COVID-19 and determining its outcome in hospitalized patients; similarly, a recent re-



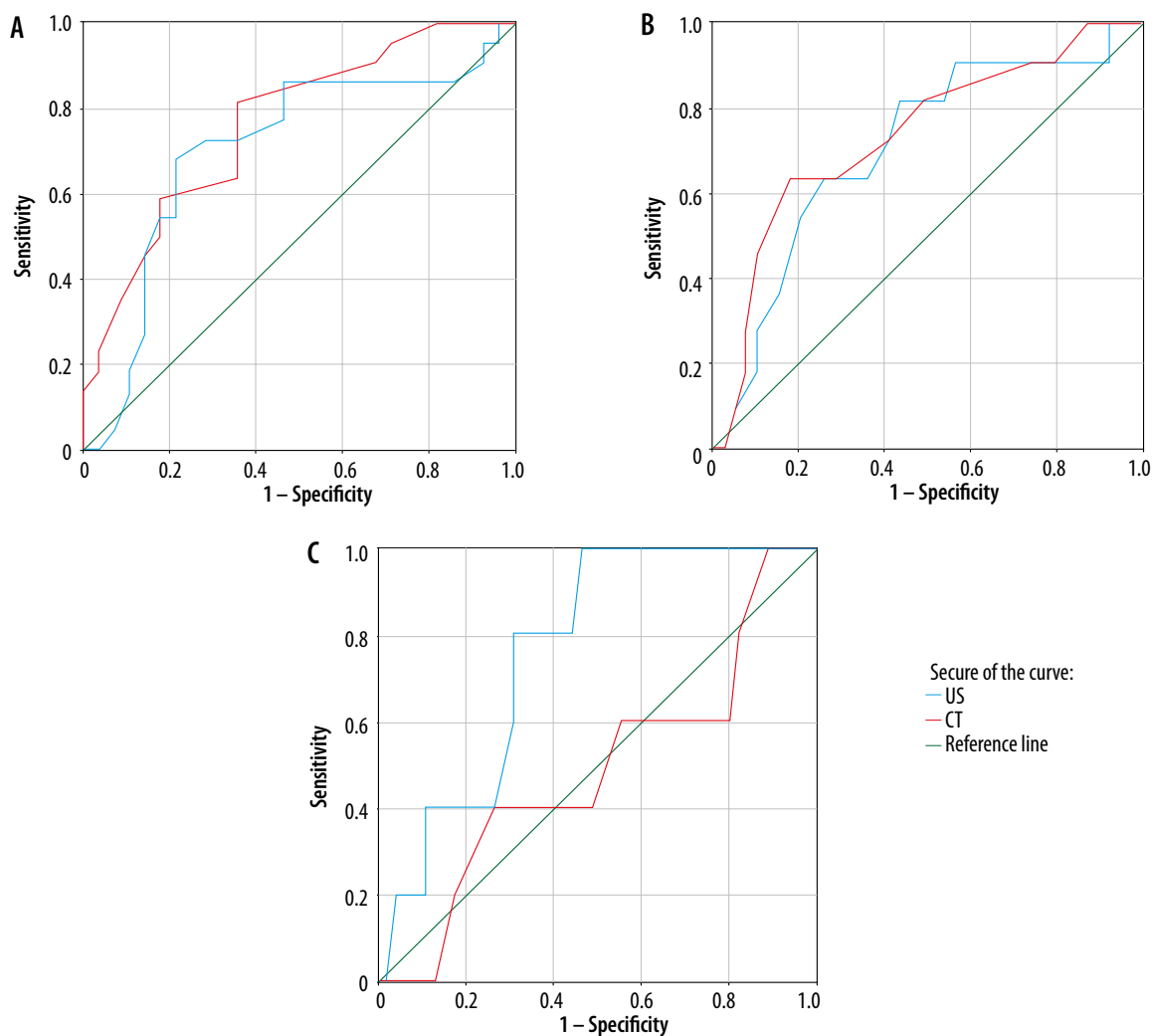

**Figure 2.** ROC curves for patients with SpO<sub>2</sub> > 93 (A), intensive care unit (ICU)-admitted patients (B), and deceased patients (C) according to computed tomography (CT) and lung ultrasound (US) scores

view article stated that LUS can help to detect and stage pulmonary involvement in COVID-19 pneumonia [29]. In another study, authors proposed a clinicoradiological scoring system and claimed that it may help to not only give a quantitative measure of lung involvement, but also to identify the probability of SARS-COV-2 pneumonia [30]. The pathological pattern in LUS was consistent with CT features and confidently discernible. Therefore, LUS and chest CT scan can be used interchangeably to identify lung abnormalities in confirmed patients with COVID-19.

Chest CT scan is the primary imaging modality for the diagnosis of COVID-19 pneumonia. The most common chest CT features in COVID-19 patients were bilateral basilar and peripheral lesions, more frequently patchy, wedge-shaped, with a pleural base, and of ground-glass opacity. Reportedly, the most frequently involved lobe is the lower right, followed by the left upper and left lower lobes [24,25]. Pleural effusion is a rare feature in COVID-19 patients. Similar findings were observed in our study (Figure 3).

Most patients in our study showed right posterior lower and left posterior lower involvement, and multifocal bilateral B-lines were the most encountered abnormalities (Figure 4). These are consistent with a systematic review on 122 COVID-19 patients, which demonstrated that multifocal/multilobar B-lines are common lung abnormalities discernible in LUS, with an estimated prevalence of 0.94-100% [31]. LUS can identify the pathologies affecting the ratio between soft tissue and air in the peripheral lung [32]. The peripheral lung parenchyma is mainly occupied by air and reflects ultrasound waves by the specular visceral pleural plane. Scattered ultrasound waves lead to repercussions of the pleural line horizontally (A-lines), a feature that is impaired when the soft tissue-to-air ratio in subpleural lung parenchyma changes. Thus, LUS can detect alterations between tissue and air segments leading to localized vertical artifacts (B lines) [33]. Occasional B-lines (up to 2) can be seen in normal lungs (commonly at the bases). They are considered significant if 3 or more B-lines are seen in a single image between 2 ribs [34]. There is good consistency between B lines in LUS and





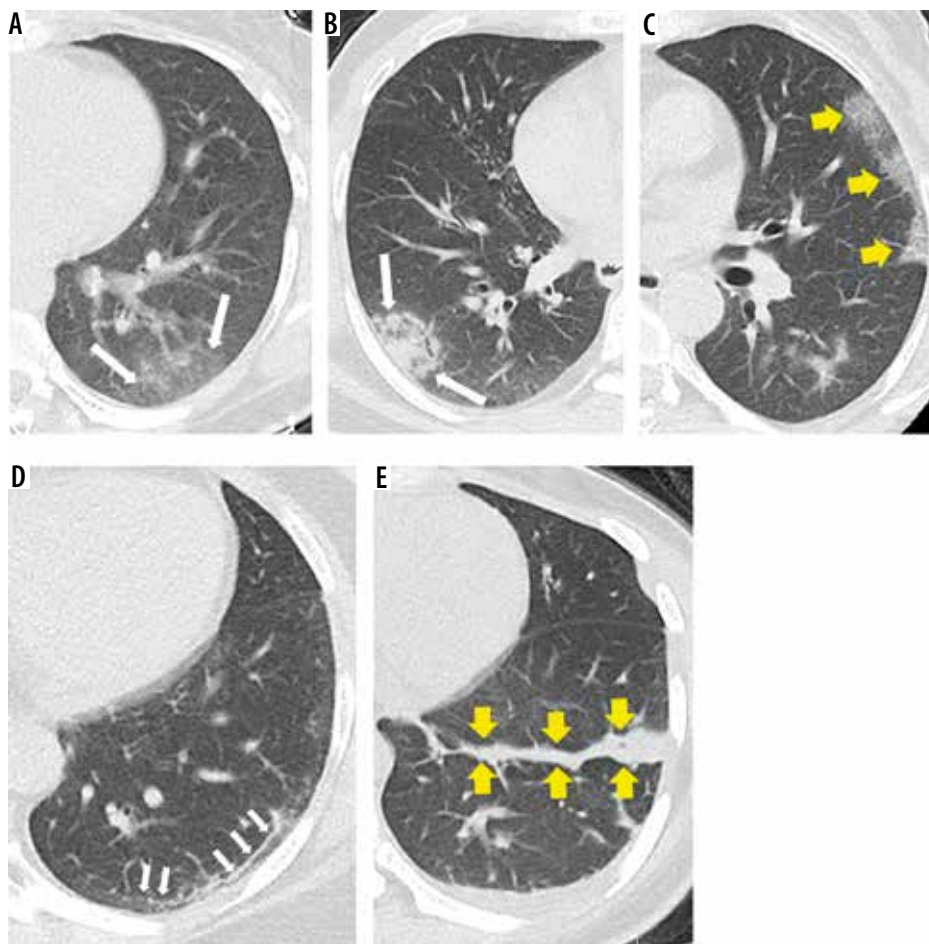

**Figure 3.** Computed tomography findings in different patients with COVID-19. **A)** Peripheral patch of ground glass opacity (GGO) (arrows) with bronchovascular structures visible within. **B)** Peripheral patch of consolidation (arrows) obscuring bronchovascular structures passing through it. **C)** Peripheral lung involvement with crazy paving pattern (arrows) with interlobular septal thickening interlacing a GGO background. **D)** Patient imaged 16 days after symptom onset showing subpleural line (atelectasis) in left lower lobe (arrows). This patient was imaged 2 weeks earlier and then had GGO at same region. **E)** Patient imaged 20 days after symptom onset, showing fibrotic cord in left lower lobe (arrows)

chest CT features in COVID-19 patients [14]. Therefore, interstitial involvement depicted as B-pattern can be used for COVID-19 diagnosis, obviating the need to undergo a time-consuming irradiating CT scan.

To assess the changes of CT and LUS findings in our patients over different stages of the disease, we determined the time interval between onset of symptoms and performing LUS. Patients who underwent LUS and CT scan within 3 days after onset of symptoms had normal lung imaging. Within 3 days of onset of initial symptoms, patients referred to our clinic had GGO/septal thickening/crazy paving pattern in CT and multifocal skipped B-line artifacts in LUS. The time between symptoms onset and performing LUS/CT in 3 patients was more than 2 weeks, 2 of them had only an atelectatic line in lower lobes, and 1 had normal LUS with fibrotic cord in the right lower lobe (Figure 3). These findings broadly support other works that studied the pneumonia timeline in imaging [18,26].

There was a significant correlation between LUS findings and advanced age and female gender, which is con-

sistent with an investigation by Lichter *et al.*, who found an association between age and LUS-SS [35]. However, in contrast to previous studies [35], no significant association between LUS-SS and COVID-19-related symptoms (except for dyspnoea) and comorbidities (except for HTN and immunodeficiency) was observed.

There was a significant correlation between the LUS-SS and  $SpO_2$ . LUS-SS predicted the mortality among COVID-19 patients with an AUC of 0.787 and a score of 15. In a prospective cohort study by Rubio-Gracia *et al.* on 130 hospitalized patients, an LUS-SS of  $\geq 22$  had a sensitivity of 76.9% and specificity of 62.1%, with an AUC of 0.693 to predict ICU admission or mortality [36]. Another study included 180 COVID-19 patients who were admitted to the emergency department. An LUS-SS of  $\geq 26$  had the highest specificity (90%) and AUC to predict mortality [37]. Lichter *et al.* assessed 120 patients within the first 24 h of admission and reported an LUS-SS cut-off of 18 for determining mortality or the need for mechanical ventilation [35]. Our study, similarly to all the aforementioned studies, found a strong predictive value for LUS-SS to predict ICU



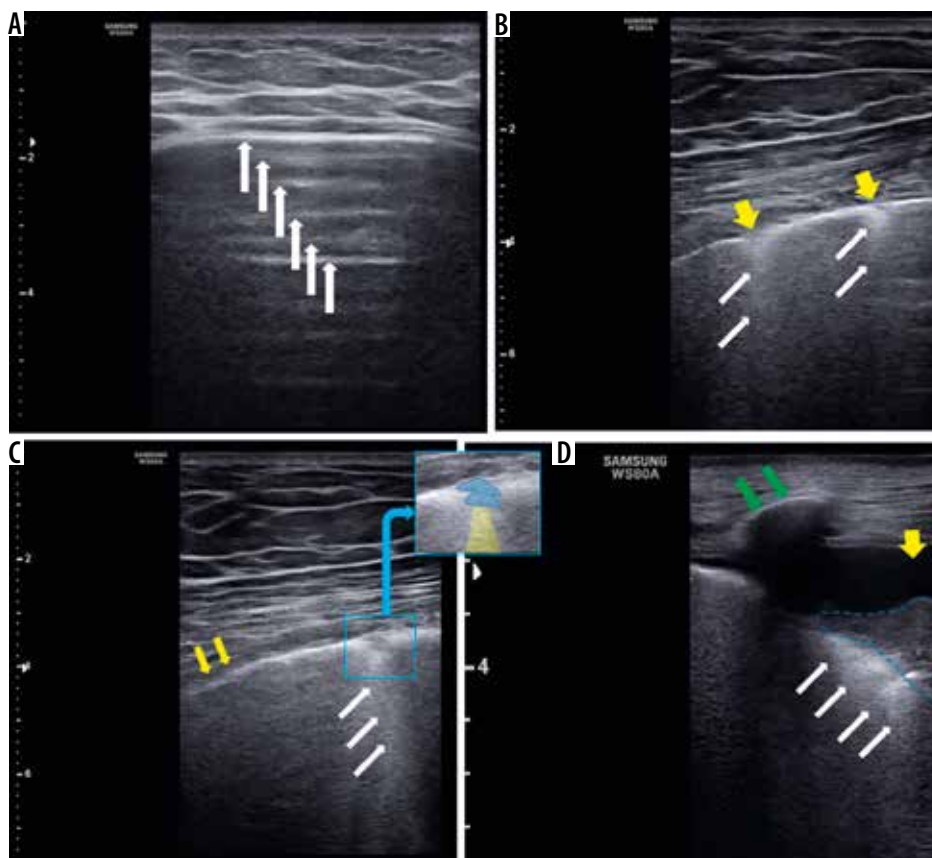

**Figure 4.** Lung ultrasound findings in different patients with COVID-19. **A)** A-lines which are representative of normal reverberation artifacts (white arrow) going deep from the pleural line indicating normal aeration of the lung. **B)** Multiple skipped (non-confluent) B-lines (white arrows) correlating with moderate lung aeration loss. Note overlying pleural line interruptions (yellow arrows). **C)** Small patch of consolidation (highlighted in blue in small insert), which corresponds to complete aeration loss, casting a single band of B-line deeply (white arrows, highlighted in yellow in insert), which is representative of a focus of reverberation artifact through mild oedema in interlobular septa or alveoli correlating with mild aeration loss at the deep border of consolidative patch. **D)** Lung consolidation (outline with dashed blue line, complete air loss), surrounded by confluent B-lines (white arrows) correlating with severe lung aeration loss. Yellow arrow indicates pleural effusion, and green arrow shows rib with its shadow underneath

admission and mortality. Additionally, LUS was significantly matched with chest CT scan, which adds more value to this potentially diagnostic alternative to replace the current imaging modality of choice (CT scan) in daily practice. It is worth noting that LUS brings about the advantage of evaluating heart and IVC extending the field of view, readily, and in one session, which is of great importance in patients with no clinical improvement over admission course or those with clinical deterioration, and it may reveal confounding conditions (e.g. new-onset heart failure) [38]. In a recent study, Marrazota *et al.* concluded that a simple combination of transthoracic echocardiography and LUS can unravel many cardiopulmonary complications that potentially follow COVID-19 pneumonia [39].

Our study has some limitations. It was conducted in just 1 tertiary COVID-19 care centre, mostly providing care for hospitalized patients with severe forms of infection. Therefore, overestimating the severity of clinical and para-clinical findings is possible. High-frequency probes can increase the sensitivity of lesion detection and reduce the false-negative rate; but by decreased penetration (especially in obese patients), it may make it harder to confidently assess subpleural lung at least in regions with thicker

overlying subcutaneous fat. By excluding obese patients from our study, we overcame this problem. We implemented a 7-8 MHz linear transducer, in contrast to many previous studies that used lower frequency transducers. Air molecules serve as strong ultrasonic beam reflectors, and as a result, the major advantage of a curved transducer (deeper penetration) would be ineffective in this context. However, in consolidative lesions, ultrasound waves penetrate deeper, and a low-frequency transducer may provide additional data on parenchyma deep to airless regions. Future studies may compare the accuracy of low-frequency transducers for detecting lesions in COVID-19 pneumonia with that of linear high-frequency probes, and their additive diagnostic value in this regard. Our study sample was small, but comparable to previous studies and larger than many of them.

## Conclusions

Our findings show that LUS features are strongly consistent with CT findings in COVID-19 hospitalized patients. Moreover, we found LUS-SS cut-offs to be strongly predictive of room air SpO<sub>2</sub> ≤ 93, ICU admission, and

death. Therefore, LUS may be considered a useful tool for COVID-19 diagnosis and predicting the risk of mortality in hospitalized patients, stratifying high-risk patients early on, and leading to a more reasonable resource allocation.

## Conflicts of interest

The authors report no conflict of interest.

## References

- Zhu N, Zhang D, Wang W, et al. A novel coronavirus from patients with pneumonia in China, 2019. *N Engl J Med* 2020; 382: 727-733.
- World Health Organization. Situation reports. Weekly epidemiological update – 2 February 2021. Available at: <https://www.who.int/emergencies/diseases/novel-coronavirus-2019/situation-reports> (Accessed: 09.02.2021).
- Jin YH, Cai L, Cheng ZS, et al. A rapid advice guideline for the diagnosis and treatment of 2019 novel coronavirus (2019-nCoV) infected pneumonia (standard version). *Mil Med Res* 2020; 7: 4.
- Kanne JP, Little BP, Chung JH, et al. Essentials for radiologists on COVID-19: an update – radiology scientific expert panel. *Radiology* 2020; 296: E113-E114.
- National Health Commission of the people's Republic of China. Diagnosis and treatment of novel coronavirus pneumonia. 2020.
- Lichtenstein D, Malbrain ML. Lung ultrasound in the critically ill (LUCI): a translational discipline. *Anaesthesiol Intensive Ther* 2017; 49: 430-436.
- Bass CM, Sajed DR, Adedipe AA, West TE. Pulmonary ultrasound and pulse oximetry versus chest radiography and arterial blood gas analysis for the diagnosis of acute respiratory distress syndrome: a pilot study. *Crit Care* 2015; 19: 282.
- Testa A, Soldati G, Copetti R, et al. Early recognition of the 2009 pandemic influenza A (H1N1) pneumonia by chest ultrasound. *Crit Care* 2012; 16: R30.
- Denina M, Scolfaro C, Silvestro E, et al. Lung ultrasound in children with COVID-19. *Pediatrics* 2020; 146: e20201157.
- Kalafat E, Yaprak E, Cinar G, et al. Lung ultrasound and computed tomographic findings in pregnant woman with COVID-19. *Ultrasound Obstet Gynecol* 2020; 55: 835-837.
- Mayo P, Copetti R, Feller-Kopman D, et al. Thoracic ultrasonography: a narrative review. *Intensive Care Med* 2019; 45: 1200-1211.
- Pagano A, Numis FG, Visone G, et al. Lung ultrasound for diagnosis of pneumonia in emergency department. *Internal Emerg Med* 2015; 10: 851-854.
- Huang Y, Wang S, Liu Y, et al. A preliminary study on the ultrasonic manifestations of peripulmonary lesions of non-critical novel coronavirus pneumonia (COVID-19). Available at SSRN: <https://ssrn.com/abstract=3544750> or <http://dx.doi.org/10.2139/ssrn.3544750>.
- Poggiali E, Dacrema A, Bastoni D, et al. Can lung US help critical care clinicians in the early diagnosis of novel coronavirus (COVID-19) pneumonia? *Radiology* 2020; 295: E6.
- Feng X, Tao X, Zeng L, et al. Application of pulmonary ultrasound in the diagnosis of COVID-19 pneumonia in neonates. *Zhonghua Er Ke Za Zhi* 2020; 58: 347-350.
- Hansell DM, Bankier AA, MacMahon H, et al. Fleischner Society: glossary of terms for thoracic imaging. *Radiology* 2008; 246: 697-722.
- Chang YC, Yu CJ, Chang SC, et al. Pulmonary sequelae in convalescent patients after severe acute respiratory syndrome: evaluation with thin-section CT. *Radiology* 2005; 236: 1067-1075.
- Pan F, Ye T, Sun P, et al. Time course of lung changes on chest CT during recovery from 2019 novel coronavirus (COVID-19) pneumonia. *Radiology* 2020; 295: 715-721.
- Soldati G, Smargiassi A, Inchingolo R, et al. Proposal for international standardization of the use of lung ultrasound for patients with COVID-19: a simple, quantitative, reproducible method. *J Ultrasound Med* 2020; 39: 1413-1419.
- Dogra N. A breach in the protocol: a new lung ultrasound protocol able to predict worsening in patients affected by severe acute respiratory syndrome coronavirus 2 pneumonia. *J Ultrasound Med* 2021; 40: 2261.
- Soldati G, Smargiassi A, Inchingolo R, et al. Is there a role for lung ultrasound during the COVID-19 pandemic? *J Ultrasound Med* 2020; 39: 1459-1462.
- Istvan-Adorjan A, Ágoston G, Varga A, et al. Pathophysiological background and clinical practice of lung ultrasound in COVID-19 patients: a short review. *Anatol J Cardiol* 2020; 24: 76-80.
- Fluss R, Faraggi D, Reiser B. Estimation of the Youden Index and its associated cutoff point. *Biom J* 2005; 47: 458-472.
- Yoon SH, Lee KH, Kim JY, et al. Chest radiographic and CT findings of the 2019 novel coronavirus disease (COVID-19): analysis of nine patients treated in Korea. *Korean J Radiol* 2020; 21: 494-500.
- Bernheim A, Mei X, Huang M, et al. CT imaging features of 2019 novel coronavirus (2019-nCoV). *Radiology* 2020; 295: 200463.
- Fiala M. Ultrasound in COVID-19: a timeline of ultrasound findings in relation to CT. *Clin Radiol* 2020; 75: 553-554.
- Peng QY, Wang XT, Zhang LN; Group CCCUS. Findings of lung ultrasonography of novel corona virus pneumonia during the 2019-2020 epidemic. *Intensive Care Med* 2020; 46: 849-850.
- Volpicelli G, Gargani L. Sonographic signs and patterns of COVID-19 pneumonia. *Ultrasound J* 2020; 12: 22.
- Musa MJ, Yousef M, Adam M, et al. The role of lung ultrasound before and during the COVID-19 pandemic: a review article. *Curr Med Imaging* 2022; 18: 593-603.
- Lombardi FA, Franchini R, Morello R, et al. A new standard scoring for interstitial pneumonia based on quantitative analysis of ultrasonographic data: a study on COVID-19 patients. *Respir Med* 2021; 189: 106644.
- Mohamed MF, Al-Shokri S, Yousef Z, et al. Frequency of abnormalities detected by point-of-care lung ultrasound in symptomatic COVID-19 patients: systematic review and meta-analysis. *Am J Trop Med Hyg* 2020; 103: 815-821.
- Soldati G, Smargiassi A, Inchingolo R, et al. Lung ultrasonography may provide an indirect estimation of lung porosity and airspace geometry. *Respiration* 2014; 88: 458-468.

33. Demi M, Prediletto R, Soldati G, Demi L. Physical mechanisms providing clinical information from ultrasound lung images: hypotheses and early confirmations. *IEEE Trans Ultrason Ferroelectr Freq Control* 2020; 67: 612-623.
34. Bhoil R, Ahluwalia A, Chopra R, et al. Signs and lines in lung ultrasound. *J Ultrasonography* 2021; 21: e225.
35. Lichter Y, Topilsky Y, Taieb P, et al. Lung ultrasound predicts clinical course and outcomes in COVID-19 patients. *Intensive Care Med* 2020; 46: 1873-1883.
36. Rubio-Gracia J, Giménez-López I, Garcés-Horna V, et al. Point-of-care lung ultrasound assessment for risk stratification and therapy guiding in COVID-19 patients. A prospective non-interventional study. *Eur Respir J* 2021; 58: 2004283.
37. de Alencar JCG, Marchini JFM, Marino LO, et al. Lung ultrasound score predicts outcomes in COVID-19 patients admitted to the emergency department. *Ann Intensive Care* 2021; 11: 6.
38. Flor N, Cogliati C. Monitoring COVID-19 patients in an internal medical ward: chest radiography, chest CT or POCUS? *Intern Emerg Med* 2022; 17: 597-598.
39. Marazzato J, De Ponti R, Verdecchia P, et al. Combined use of electrocardiography and ultrasound to detect cardiac and pulmonary involvement after recovery from COVID-19 pneumonia: a case series. *J Cardiovasc Dev Dis* 2021; 8: 133.