



Intravoxel Incoherent Motion Model in Differentiating the Pathological Grades of Esophageal Carcinoma: Comparison of Mono-Exponential and Bi-Exponential Fit Model

Nian Liu^{1†}, Xiongxiong Yang^{2†}, Lixing Lei¹, Ke Pan¹, Qianqian Liu¹ and Xiaohua Huang^{1*}

¹ Department of Radiology, Affiliated Hospital of North Sichuan Medical College, Nanchong, China, ² Department of Radiology, Nanchong Hospital of Traditional Chinese Medicine, Nanchong, China

OPEN ACCESS

Edited by:

Lu Yang, Sichuan University, China

Reviewed by:

Jiayu Sun, Sichuan University, China Yongshu Lan, Affiliated Hospital of Southwest Medical University, China

*Correspondence:

Xiaohua Huang 15082797553@163.com

[†]These authors have contributed equally to this work

Specialty section:

This article was submitted to Cancer Imaging and Image-directed Interventions, a section of the journal Frontiers in Oncology

Received: 04 November 2020 Accepted: 15 March 2021 Published: 12 April 2021

Citation:

Liu N, Yang X, Lei L, Pan K, Liu Q and Huang X (2021) Intravoxel Incoherent Motion Model in Differentiating the Pathological Grades of Esophageal Carcinoma: Comparison of Mono-Exponential and Bi-Exponential Fit Model. Front. Oncol. 11:625891. doi: 10.3389/fonc.2021.625891 **Purpose:** To compare the diagnostic efficiency of the mono-exponential model and biexponential model deriving from intravoxel incoherent motion diffusion-weighted imaging (IVIM-DWI) in differentiating the pathological grade of esophageal squamous cell carcinoma (ESCC).

Methods: Fifty-four patients with ESCC were divided into three groups of poorlydifferentiated (PD), moderately-differentiated (MD), and well-differentiated (WD), and underwent the IVIM-DWI scan. Mono-exponential (D_{mono} , D^*_{mono} , and f_{mono}) and biexponential fit parameters (D_{bi} , D^*_{bi} , and f_{bi}) were calculated using the IVIM data for the tumors. Mean parameter values of three groups were compared using a one-way ANOVA followed by *post hoc* tests. The receiver operating characteristic curve was drawn for differentiating pathological grade of ESCC. Correlations between pathological grades and IVIM parameters were analyzed.

Results: There were significant differences in f_{mono} and f_{bi} among the PD, MD and WD ESCC groups (all p<0.05). The f_{mono} were 0.32 ± 0.07, 0.23 ± 0.08, and 0.16 ± 0.05, respectively, and the f_{bi} were 0.35 ± 0.08, 0.26 ± 0.10, and 0.18 ± 0.07, respectively. There was a significant difference in the D_{mono} between the WD and the PD group (1.48 ± 0.51* 10⁻³ mm²/s versus 1.05 ± 0.44*10⁻³ mm²/s, p<0.05), but there was no significant difference between the WD and MD groups, MD and PD groups (all p>0.05). The D*_{mono}, D_{bi}, and D*_{bi} showed no significant difference among the three groups (all p>0.05). The D*_{mono}, D_{bi}, and D*_{bi} showed no significant difference among the three groups (all p>0.05). The area under the curve (AUC) of D_{mono}, f_{mono} and f_{bi} in differentiating WD from PD ESCC were 0.764, 0.961 and 0.932, and the sensitivity and specificity were 92.9% and 60%, 92.9% and 90%, 85.7% and 100%, respectively. The AUC of f_{mono} and f_{bi} in differentiating MD from WD ESCC were 0.746 and 0.740, and the sensitivity and specificity were 65% and 85%, 80% and 60%, respectively. The pathologically differentiated grade was correlated with all IVIM parameters (all p<0.05).

1

Conclusions: The mono-exponential IVIM model is superior to the bi-exponential IVIM model in differentiating pathological grades of ESCC, which may be a promising imaging method to predict pathological grades of ESCC.

Keywords: esophageal squamous cell carcinoma, intravoxel incoherent motion, bi-exponential model, diffusionweighted imaging, pathological grade, mono-exponential model

INTRODUCTION

Diffusion-weighted imaging (DWI) is a quantitative technology for evaluating the water motion of tissues without injecting contrast agents (1). It is a mono-compartmental model of water diffusion, and signal attenuation is mono-exponential as a function of b value in traditional DWI (2, 3). Subsequently, le Bihan et al. (4) proposed a bi-exponential mathematical model that can surpass the traditional mono-compartmental model to quantify the effect of intravoxel incoherent motion (IVIM). IVIM-DWI has the advantage of separate evaluation of diffusion and perfusion changes in tissues (4). At present, the IVIM-DWI has been used to evaluate the pathological or blood perfusion status in the brain (5, 6) and abdominal organs (7-11). However, few studies (12-14) have been performed regarding the diagnosis and pathological grade of esophageal carcinoma with MRI, because conventional MRI is limited in its ability to resolve the early esophageal cancer. As the constant progress achieved in this field, IVIM-DWI demonstrated the potential value for the diagnosis and pathological grade of esophageal carcinoma (12, 14, 15).

Despite these promising studies, the accuracy and reliability of IVIM parameters are still challenged by a variety of fitting methods, such as the full fitting and segmented fitting method (16-19). The bi-exponential IVIM model adopts the full fitting method to reflect the organizational information of multicomponent perfusion (3, 18). The mono-exponential IVIM model estimates IVIM parameters by the segmented fitting method, which was a classical IVIM model and different from the traditional DWI of mono-exponential diffusion model (3, 17, 18). The mono-exponential IVIM model is only suitable for the tissues with few perfusion components (3). Previous studies (17, 18) have suggested the accuracy and reliability of the monoexponential IVIM model with segmented fitting are superior to the bi-exponential IVIM model with full fitting in the liver and the pancreas, but the full fitting method provided a better fit at very low and low b-values in the liver (18). Different fitting models have a different application for tissue components, especially for the prediction of different pathological differentiated tissues (20-22). To date, no studies have evaluated the different fitting models of IVIM-DWI for esophageal carcinoma. Therefore, it is still unclear whether the

mono-exponential fit model or bi-exponential fit model in IVIM is suitable for esophageal carcinoma.

Therefore, the purpose of the present study is to determine whether the bi-exponential or mono-exponential fit model of IVIM can be used to distinguish the pathological grade of esophageal squamous cell carcinoma (ESCC), and which fitting model is more suitable for the pathological grade of ESCC.

MATERIALS AND METHODS

Study Population

The study was approved by the ethics committee of the Affiliated Hospital of North Sichuan Medical College. Written informed consent was obtained from each participant. From January 2016 to February 2018, 68 consecutive patients with ESCC were enrolled in the present study according to the following inclusion criteria: patients with ESCC were confirmed by endoscopic pathology; and patients have not undergone any treatment for this disease before, such as radiotherapy, chemotherapy, and surgery; and MRI scan and IVIM-DWI were performed using the same magnetic resonance instrument. Fourteen patients were excluded, and the exclusion criteria were as follows: the patients had contraindications to MRI, or patients had a greater area of internal necrosis caused by lesions, or the images had severe motion artifacts. Finally, 54 cases of ESCC were included in this study.

The degree of pathological differentiation of the tumors was divided into poorly-differentiated (PD), moderately-differentiated (MD), and well-differentiated (WD) ESCC groups, and the T stage of tumors and tumor location (upper, middle, and lower esophagus) were determined according to the seventh edition guidelines of American Joint Committee on Cancer Stage (23).

MR Imaging Techniques

MRI was performed using a 3.0T magnetic resonance instrument (Discovery MR 750, GE Medical Systems, Waukesha, WI, U.S.A.) with 32-channel phased-array body coil. Before the examination, patients were asked to fast for six hours and conduct shallow slow breath training, and to remove all metal objects. The patients were in a supine position and did not swallow during the examination. Patients were placed foot first, and supine with arms extended above their heads. The shimming was adopted to reduce gas interference before IVIM-DWI scanning. The respiratory-triggered technique and saturation suppression technology were used to avoid motion artifacts and guarantee the image quality of IVIM-DWI scans. The

Abbreviations: IVIM, intravoxel incoherent motion; DWI, diffusion-weighted imaging; ESCC, esophageal squamous cell carcinoma; PD, poorly-differentiated; MD, moderately-differentiated; WD, well-differentiated; D, true diffusion coefficient; D*, pseudo-diffusion coefficient; f, pseudo diffusion fraction; mono, mono-exponential fitting; bi, bi-exponential fitting; T2WI, T2-weighted imaging; ROC, Receiver Operating Curve; AUC, area under curve.

scanning parameters of IVIM-DWI are as follows: repetition time =6315.8 ms, echo time =58.2 ms, the thickness of layer 4 mm, interlay spacing 1.0 mm, the field of view =34 cm×34 cm, and matrix = 96×128 . The ten b values were 0, 30, 50, 80, 150, 200, 400, 600, 800, $1000s/mm^2$, respectively. The corresponding number of excitations were 2, 2, 2, 2, 2, 2, 2, 2, 4, 6, 8, respectively. The total scan time of IVIM-DWI was about 8 minutes.

Other sequences, such as the axial acquisition with volume acceleration-flexible T1-weighted imaging, respiratory-triggered axial propeller T2-weighted imaging (T2WI) with fat suppression, and axial single-shot fast spin-echo T2WI were also performed as routine work.

Measurement and Calculation of Data

All the IVIM-DWI data were sent to GE Advantage Windows 4.5 Workstation for processing, using FuncTool software to obtain the ADC map in post-processing. IVIM-DWI and MADC maps were obtained after the images of adjacent fat, bone and gas were removed based on the definition of the diagnostic threshold. The region of interest (ROI) was drawn on the solid tumor components per MR image and three consecutive sections were selected by T2WI imaging for the measurement. Three ROIs were drawn on each section. Meanwhile, identification of a selection of the representative tumor tissue for ROI positioning was defined with the most cellularity part, and ROI was placed to cover as much of the solid part of the tumors as possible and to avoid cystic degeneration, necrosis, hemorrhage, and normal vessels to the greatest extent (12). The areas of ROI ranged from 53 mm² to 55 mm². Then, the software automatically generated the true diffusion coefficient (D) map, pseudo-diffusion coefficient (D*) map, and pseudo diffusion fraction (f) map and the corresponding parameters derived from the IVIM model. The deriving parameters of the mono-exponential model include D_{mono} , D^*_{mono} , and f_{mono} , and the deriving parameters of the bi-exponential model include D_{bi}, D*_{bi}, and f_{bi}. It was measured by radiologists with 5 years of experience, and the average values of each parameter were taken.

IVIM parameters have a variety of calculation methods, including the Levenberg-Marquardt algorithm, segmentation constrained, bayesian probability, etc (16, 24). The Monoexponential model used the segmentation constrained algorithm, and the bi-exponential model was fitted by nonlinear least-square based on the Levenberg-Marquardt algorithm (18). The mono-exponential model in IVIM adopted the method of asymptotic fitting, which can be obtained by using the fit equation [1] (18, 25):

$$Sb/S0 = f \times \exp^{(-bD^*)} + (1-f) \times \exp^{(-bD)}$$
[1]

Sb is the signal intensity under a given b value, S0 is the signal intensity without diffusion weighting. The *D* represents the true diffusion coefficient, D^* represents the pseudo-diffusion coefficient, and *f* represents the microvascular volume fraction.

The mono-exponential model IVIM-derived parameters used the segmentation constrained algorithm, which is divided into a high b-value part (usually b> 200 s/mm²) and a relatively low bvalue part (usually b< 200 s/mm²) (18). When the b-value is large (>200 s/mm⁻²), since D^* is significantly greater than D, the effects of D^* on the signal attenuation can be ignored (4, 25, 26). So Eq. [1] can be simplified as follows:

$$Sb/S0 = (1-f) \times \exp^{(-bD)}$$
[2]

The curve of the high b-value data is considered as monoexponential decay by equation [2], and the D value can be acquired with a simple linear fitting by equation [2]. The fitted curve was then extrapolated to get the intercept at b = 0. The f value was given through equation f= (S0-Sb)/S0 by the ratio of the intercept to the DWI data point at b = 0 (27). After substituting D and f value into the Equation [1] (26), D* values can be derived from the mono-exponential model with segmented fitting b-values.

The bi-exponential IVIM model is a full fitting of DWI signals to the bi-exponential function (18, 19, 28, 29). All b values are used to calculate IVIM parameters at the same time. First, high b values are used to calculate D values using Eq. [1]. Then, we fitted Sb for low b values using Eq. [1] after removing the effects of D value, and the f and D* simultaneously were obtained (28).

Statistical Analysis

Statistical analyses were performed by SPSS22.0 software (Chicago, IL, USA) and MedCalc software Version 18.11 (MedCalcsoftware, Ostend, Belgium). Quantitative data were expressed in terms of mean \pm standard deviation (⁻x \pm SD). The Shapiro-Wilks test was used to test the normality of distributions. If the data was a normal distribution, analysis of variance (ANOVA) was used to test the significant difference of IVIM parameters among three groups, and then post hoc with the least significant difference test was used. If the data was not a normal distribution, the Kruskal-Wallis test was used. Spearman's rank correlation was used to analyze the correlation between IVIM parameters and pathological grade. Receiver Operating Curve (ROC) was drawn to evaluate the diagnostic efficiency of each parameter and to determine the diagnostic threshold value for the grading of ESCC. If the AUC is ranged from 0.5 to 0.7, then it is regarded as a low diagnostic value. If the AUC is ranged from 0.7 to 0.9, it is regarded as a moderate diagnostic value. If the AUC is greater than 0.9, it is regarded as a high diagnostic value. The two-tailed p-value less than 0.05 is considered statistically significant.

RESULTS

General Characteristics of Patients

There were 54 patients with diagnosed ESCC (forty-three men and 11 women; mean age, 62.59 ± 6.65 years; age range, 49-76 years). There were 14 PD, 20 MD, and 20 WD ESCC by pathologically differentiated grade. There were 25 cases in stage T3, and 29 in stage T4. The tumors were located in the lower esophagus in 14 cases, the middle esophagus in 35, and the upper esophagus in 5.

The Differences Between Mono-Exponential and Bi-Exponential Fitting Model Parameters Distinguishing the Pathological Grade of ESCC

The ANOVA tests showed that there were significant differences in D_{mono} , f_{mono} , and f_{bi} among the WD group, MD group, and PD group (all p<0.05), whereas there was no difference in D^*_{mono} , D_{bi} , and D^*_{bi} (all p>0.05). Detailed results were shown in **Table 1**.

For the mono-exponential fit parameters, there were significant differences in f_{mono} among the PD, MD, and WD groups (0.32 ± 0.07, 0.23 ± 0.08, and 0.16 ± 0.05, respectively; all p<0.05; **Figure 1**). A significant difference was found in the D_{mono} between the WD and the PD group (1.48 ± 0.51* 10⁻³ mm²/s versus 1.05 ± 0.44*10⁻³ mm²/s, p<0.05; **Figure 1**), but no significant difference was found between the WD and MD groups, MD and PD groups (1.48 ± 0.51* 10⁻³ mm²/s versus 1.22 ± 0.39*10⁻³ mm²/s, 1.22 ± 0.39*10⁻³ mm²/s versus 1.05 ± 0.44*10⁻³ mm²/s, respectively; all p>0.05).

For the bi-exponential fit parameters, there were significant differences in f_{bi} among the PD, MD, and WD ESCC groups $(0.35 \pm 0.08, 0.26 \pm 0.10, \text{ and } 0.18 \pm 0.07, \text{ respectively; all p<0.05}).$

The Diagnostic Efficacy Between the Two Models for the Pathological Grade of ESCC

The area under curve (AUC) values of D_{mono} , f_{mono} , and f_{bi} in differentiating WD from PD ESCC were 0.764, 0.961, and 0.932 (**Figure 2**). The sensitivity of D_{mono} , f_{mono} , and f_{bi} was 92.9%, 92.9%, and 85.7%, and specificity was 60%, 90%, and 100%, respectively. The AUC value of f_{mono} and f_{bi} in differentiating MD from PD ESCC were 0.839 and 0.757 (**Figure 2**). The sensitivity of f_{mono} and f_{bi} was 78.6% and 85.7%, and specificity was 80% and 70%, respectively. The AUC of f_{mono} and f_{bi} in differentiating MD from WD from WD ESCC were 0.746 and 0.740 (**Figure 2**). The sensitivity of f_{mono} and f_{bi} were 65% and 80%, and specificity was 85% and 60%, respectively. The AUC, sensitivity, specificity, and cut-off values of D_{mono} , f_{mono} , and f_{bi} for differentiating pathological grade of ESCC were listed in **Table 2**.

Correlations Between Mono-Exponential, Bi-Exponential Model Parameters, and Pathological Grade

For the mono-exponential model parameters, the pathologically differentiated grade correlated positively with the D_{mono} (r= 0.370, p=0.006) and D^*_{mono} (r= 0.278, p= 0.042), and correlated negatively with f_{mono} values (r= -0.679, p< 0.001).

For the bi-exponential model parameters, the pathologically differentiated grade correlated positively with the D_{bi} (r= 0.489, p=0.001), D^*_{bi} (r= 0.321, p= 0.018), and correlated negatively with f_{bi} values (r= -0.619, p< 0.001).

DISCUSSION

The present study evaluated the pathologically differentiated grade of ESCC by comparing the mono-exponential model and bi-exponential model in the post-processing of IVIM-DWI. The results demonstrated that the mono-exponential model parameters showed higher diagnostic value than the biexponential model parameters in differentiating pathologically grade of ESCC. Both the mono-exponential and bi-exponential fit parameter values correlated with pathologically differentiated grades. This finding provides a basis for the application of the IVIM-DWI model in the pathologically differentiated grade of ESCC. In our study, the mono-exponential model of IVIM was different from the traditional DWI model, and the traditional DWI with mono b value in these previous studies (4, 30-32) were used to detect the degree and direction of limitation in the in vivo water molecules movement. For reasons that capillary perfusion and the diffusion associated with microcirculation perfusion have a great effect on signal attenuation (4, 27), ADC of traditional mono-exponential diffusion model cannot reflect the diffusion of in vivo water molecules exactly and properly (33, 34). Previous studies (34-36) indicated that the IVIM-DWI model has higher accuracy than the traditional DWI with mono b value in the diagnosis of esophageal carcinoma. Therefore, our study compares the mono-exponential IVIM model and biexponential IVIM model parameters in differentiating the pathologically differentiated grade of ESCC rather than

Model parameters	WD (n=20) Mean ± SD	MD (n=20) Mean ± SD	PD (n=14) Mean ± SD	Post-hoc by LSD			
				ANOVA p value	PD vs WD p value	PD vs MD p value	MD vs WI p value
Mono-exponential IVIM mode	I						
D _{momo} (10 ⁻³ mm ² /s)	1.48 ± 0.51	1.22 ± 0.39	1.05 ± 0.44	0.031*	0.010*	0.277	0.090
D* _{mono} (10 ⁻² mm ² /s)	2.65 ± 1.96	1.88 ± 1.26	1.25 ± 0.56	0.147	NA	NA	NA
f _{mono}	0.16 ± 0.05	0.23 ± 0.08	0.32 ± 0.07	<0.001***	<0.001***	<0.001***	< 0.001***
Bi-exponential IVIM model							
D _{bi} (10 ⁻³ mm ² /s)	1.33 ± 0.54	1.17 ± 0.51	0.91 ± 0.45	0.065	NA	NA	NA
D* _{bi} (10 ⁻² mm ² /s)	2.82 ± 1.63	2.21 ± 1.41	1.67 ± 0.78	0.059	NA	NA	NA
f _{bi}	0.18 ± 0.07	0.26 ± 0.10	0.35 ± 0.08	<0.001***	<0.001***	0.005**	0.003**

*P < 0.05, **P < 0.01, ***P < 0.001.

ESCC, esophageal squamous cell carcinoma; IVIM, intravoxel incoherent motion; D*, pseudo-diffusion coefficient; D, true diffusion coefficient; f, pseudo diffusion fraction; mono, monoexponential fitting model; bi, bi-exponential fitting model; LSD, least significant difference; WD,well-differentiated; MD, moderately-differentiated; PD, poorly-differentiated.

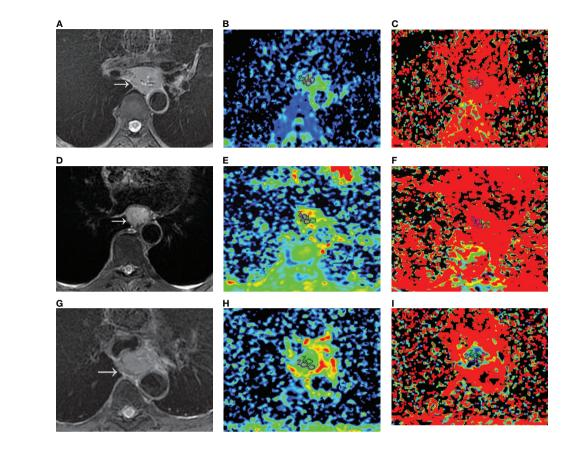

FIGURE 1 | D_{mono} and f_{mono} values derived from mono-exponential IVIM-DWI of ESCC with different pathologically differentiated grades. **(A–C)** PD ESCC in a 48-year-old man. The regions of interest are selected by **(A)** T2-weighted image and drawn on **(B)** D_{mono} map (0.958×10⁻³ mm²/s) and **(C)** f_{mono} map (0.381×100%). **(D–F)** MD ESCC in a 64-year-old man. The regions of interest are selected by **(D)** T2-weighted image and drawn on **(E)** D_{mono} map (1.450×10⁻³ mm²/s) and **(F)** f_{mono} map (0.290×100%). **(G–I)** WD ESCC in a 61-year-old man. The regions of interest are selected by **(G)** T2-weighted image and drawn on **(H)** D_{mono} map (1.54×10⁻³ mm²/s) and **(I)** f_{mono} map (0.120×100%). IVIM, intravoxel incoherent motion; DWI, diffusion-weighted imaging; ESCC, esophageal squamous cell carcinoma; PD, poorly-differentiated; MD, moderately-differentiated; WD, well-differentiated; D, true diffusion coefficient; f, pseudo diffusion fraction.

comparing the IVIM-DWI model and traditional monoexponential DWI. These will help clinicians find a better fitting model for the pathologically differentiated grade of ESCC, and provide a reference for the selection of the optimal IVIM fitting model for tumor staging and evaluating prognosis.

In the present study, we found that the fmono and Dmono value of mono-exponential IVIM model have higher diagnostic performance for differentiation of ESCC, whereas the biexponential IVIM model only had f_{bi} values. One of the possible reasons is that the mono-exponential model used the segmentation constrained algorithm, and the bi-exponential model used a full fitting based on the Levenberg-Marquardt algorithm. Though both the two fitting methods have similar repeatability (17). Previous studies (18, 19) have proved that the mono-exponential fitting model demonstrated a more accurate estimation of D in signal prediction for high b-values in the abdomen relative to the bi-exponential fitting model, but tending to underestimate D* (18). The bi-exponential fitting model should allow more flexibility and provided a better fit and a more accurate estimation of D* at low b-values (18), so it is possible to produce results closer to the true physiological value

of IVIM parameters. Therefore, the different fitting methods of the two models in our study may explain the difference. The second possibility is that the mono-exponential IVIM model may detect one or a few perfusion components, while the biexponential IVIM model reflects the organizational information of multi-component perfusion (3). A collection of vessels with similar physiological properties can be usually regarded as one perfusion component, such as vascular size, blood flow velocity, and vascular spatial configuration (3, 37). Therefore, it can be inferred that the mono-exponential IVIM model could more truly reflect the perfusion component and diffusion information of esophageal carcinoma, and the mono-exponential IVIM model may be more suitable for predicting the pathological grade of ESCC.

It is noteworthy that both the f_{mono} and f_{bi} can help differentiate PD, MD, and WD ESCC. The mean f_{mono} and f_{bi} values decreased gradually from the PD group to the WD group. The f_{mono} and f_{bi} were correlated negatively with the pathologically differentiated grade of ESCC. The previous study (12) supported our results, and they also reported that the f value was a gradually decreasing trend from the PD group to the WD

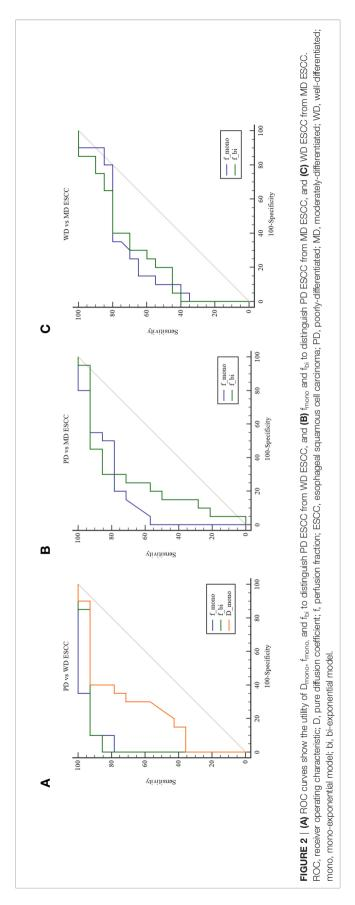

TABLE 2 | The diagnostic efficacy between the two models for the pathological grade of ESCC.

Differentiations	Variable	Cut-off value	AUC	Sensitivity	Specificity
PD vs WD					
	D _{mono}	1.26*10 ⁻³ mm ² /s	0.764	0.929	0.600
	f _{mono}	0.214	0.961	0.929	0.900
	f _{bi}	0.289	0.932	0.857	1.000
PD vs MD					
	f _{mono}	0.301	0.839	0.786	0.800
	f _{bi}	0.312	0.757	0.857	0.700
WD vs MD					
	f _{mono}	0.193	0.746	0.650	0.850
	f _{bi}	0.208	0.740	0.800	0.600

ESCC, esophageal squamous cell carcinoma; D, true diffusion coefficient; f, pseudo diffusion fraction; mono, mono-exponential fitting model; bi, bi-exponential fitting model; PD, poorly-differentiated; MD, moderately-differentiated; WD, well-differentiated.

group. Still, f values showed no statistical difference among the three groups. The f value represents microcapillary perfusion and reflects the vascularity in tissue, which is helpful to assess the pathological differentiation grade of the tumor (28, 38). The f value was positively correlated with microvessel density (39). Previous studies (40, 41) have reported that the microvessel density of moderately- or well-differentiated esophageal carcinoma was lower than that of poorly-differentiated esophageal carcinoma. These findings further support our study. Therefore, both the f_{mono} and f_{bi} can be used in differentiated eSCC.

Our study also demonstrated that both the D*mono and D*bi were not statistically significant in differentiating the PD, MD, and WD ESCC, which was similar to previous studies (12, 42). Previous studies (3, 16, 27, 43) have shown that the D* often suffers from high variance and standard deviation, which can obscure or misinterpret pathologies in clinical applications. The parameter variance of the IVIM model is easy to be disturbed by many factors (16, 44). For example, they are susceptible to four major factors (3, 17, 45, 46), such as the noise in DWI, the different b values, the fitting techniques or model, and the artifact of cardiac and breathing motions. However, there is no uniform standard for the selection of b values in clinical practice so far. So long as the distribution of b values is reasonable, the parameters of the IVIM model may be no longer affected by b values (7, 45). At the same time, we avoided and excluded the artifacts of cardiac and breathing motions by respiratory gating and shimming. Also, the D* value is associated with blood flow velocity and vascular length (3). The blood supply of the esophageal tumors varies greatly, which is mainly related to the anatomical location of the esophagus (12) and may influence the perfusion of the tumor. Therefore, D* was not useful for the evaluation of the pathological differentiation grade of ESCC.

In our study, the pathologically differentiated grade of ESCC was correlated negatively with the f_{mono} and f_{bi} and correlated positively with the D_{mono} , D^*_{mono} , D_{bi} , and D^*_{bi} , which indicated that the parameters derived from IVIM-DWI could well reflect the differentiation grade of esophageal carcinoma. The lower the degree of tumor differentiation pathologically, the larger the cell

IVIM in Differentiating Esophageal Carcinoma

atypia and the tumor cell density (28). With the lower the degree of differentiation of esophageal carcinoma, the increase of tumor cell density will lead to a more limited spread and finally lead to the decrease of D value (28). The differentiation grade of ESCC is an important prognostic indicator (47, 48), and it is also one of the indicators to choose the best therapeutic alternative (49, 50). Therefore, IVIM-DWI could be a promising and non-invasive imaging method in predicting the pathological grade of ESCC.

There are several limitations to this study. First, the sample size was relatively small, especially in the poorly differentiated ESCC. And the sample lack T1 and T2 stage ESCC, because most patients don't have any symptoms until the T3 or T4 stage. We will enlarge the sample size to analyze the correlation between the two IVIM models and the stage in the further. Second, we did not compare mono-exponential IVIM and bi-exponential IVIM models between different pathological types of esophageal cancers, but samples containing only ESCC eliminated other confounding factors for the findings. Therefore, we need larger different pathological types of sample size in further studies. Third, the correlation between the tumor's location and two IVIM models were not investigated. Fourth, the accuracy of the parameters may differ according to the different b-value ranges for target lesions. But the analysis of signal intensities averages over an ROI approach and segmented fitting method combined with the reasonable b value distributions could lead to considerable improvement in accuracy (17, 45). Finally, esophageal peristalsis or glandular secretion can cause signal decay, which may be difficult to differentiate from perfusion effects (15). Though we ask the patient not to swallow during the examination and use the respiratory-triggered and saturation suppression technique, these issues need to be considered when interpreting our findings. Despite these limitations, the present study depicted the difference between mono-exponential IVIM and bi-exponential IVIM fitting models in the evaluation of pathological differentiation grade of ESCC.

CONCLUSION

In conclusion, the f_{mono} derived from mono-exponential IVIM-DWI shows higher diagnostic performance than f_{bi} derived from bi-exponential IVIM-DWI in differentiating WD, MD, and PD

REFERENCES

- Sun H, Liu K, Liu H, Ji Z, Yan Y, Jiang L, et al. Comparison of bi-exponential and mono-exponential models of diffusion-weighted imaging for detecting active sacroiliitis in ankylosing spondylitis. *Acta Radiol* (2018) 59:468–77. doi: 10.1177/0284185117722811
- Le Bihan D. Intravoxel incoherent motion perfusion MR imaging: a wake-up call. *Radiology* (2008) 249:748–52. doi: 10.1148/radiol.2493081301
- Kuai ZX, Liu WY, Zhu YM. Effect of multiple perfusion components on pseudo-diffusion coefficient in intravoxel incoherent motion imaging. *Phys Med Biol* (2017) 62:8197–209. doi: 10.1088/1361-6560/aa8d0c
- Le Bihan D, Breton E, Lallemand D, Aubin ML, Vignaud J, Laval-Jeantet M. Separation of diffusion and perfusion in intravoxel incoherent motion MR imaging. *Radiology* (1988) 168:497–505. doi: 10.1148/radiology. 168.2.3393671

ESCC, and D_{mono} derived from mono-exponential IVIM-DWI can distinguish PD from WD ESCC. The mono-exponential fit parameters derived from IVIM are superior to the bi-exponential fit parameters in differentiating pathologically differentiated grades of ESCC, which may be a promising non-invasive imaging method to predict the pathological grade of ESCC. The findings may help to select an appropriate fitting model for the application of IVIM in ESCC and improve the diagnostic accuracy.

DATA AVAILABILITY STATEMENT

The raw data supporting the conclusions of this article will be made available by the authors, without undue reservation.

ETHICS STATEMENT

The studies involving human participants were reviewed and approved by Affiliated Hospital of North Sichuan Medical College. The patients/participants provided their written informed consent to participate in this study.

AUTHOR CONTRIBUTIONS

NL, XY and LL collected the cases and analyzed the data. KP and QL performed the MRI scan. NL and XY wrote the manuscript, and XH made substantial contributions to the conception and revised the manuscript. All authors contributed to the article and approved the submitted version.

FUNDING

This study was supported by the Bureau of Science & Technology and Intellectual Property Nanchong City (NO. 19SXHZ0429, XH), and the Science and Technology Development Plan of North Sichuan Medical College (No. CBY14-A-ZD06, NL).

- Wu WC, Yang SC, Chen YF, Tseng HM, My PC. Simultaneous assessment of cerebral blood volume and diffusion heterogeneity using hybrid IVIM and DK MR imaging: initial experience with brain tumors. *Eur Radiol* (2017) 27:306– 14. doi: 10.1007/s00330-016-4272-z
- Federau C, Wintermark M, Christensen S, Mlynash M, Marcellus DG, Zhu G, et al. Collateral blood flow measurement with intravoxel incoherent motion perfusion imaging in hyperacute brain stroke. *Neurology* (2019) 92:e2462– 2462e2471. doi: 10.1212/WNL.00000000007538
- Koh DM, Collins DJ, Orton MR. Intravoxel incoherent motion in body diffusion-weighted MRI: reality and challenges. *AJR Am J Roentgenol* (2011) 196:1351–61. doi: 10.2214/AJR.10.5515
- Klauss M, Mayer P, Maier-Hein K, Laun FB, Mehrabi A, Kauczor HU, et al. IVIM-diffusion-MRI for the differentiation of solid benign and malign hypervascular liver lesions-Evaluation with two different MR scanners. *Eur J Radiol* (2016) 85:1289–94. doi: 10.1016/j.ejrad.2016.04.011

- Taimouri V, Afacan O, Perez-Rossello JM, Callahan MJ, Mulkern RV, Warfield SK, et al. Spatially constrained incoherent motion method improves diffusion-weighted MRI signal decay analysis in the liver and spleen. *Med Phys* (2015) 42:1895–903. doi: 10.1118/1.4915495
- Mao W, Zhou J, Zeng M, Ding Y, Qu L, Chen C, et al. Chronic kidney disease: Pathological and functional evaluation with intravoxel incoherent motion diffusion-weighted imaging. J Magn Reson Imaging (2018) 47:1251–9. doi: 10.1002/jmri.25861
- 11. Kim B, Lee SS, Sung YS, Cheong H, Byun JH, Kim HJ, et al. Intravoxel incoherent motion diffusion-weighted imaging of the pancreas: Characterization of benign and malignant pancreatic pathologies. J Magn Reson Imaging (2017) 45:260–9. doi: 10.1002/jmri.25334
- Zhu S, Wei Y, Gao F, Li L, Liu Y, Huang Z, et al. Esophageal carcinoma: Intravoxel incoherent motion diffusion-weighted MRI parameters and histopathological correlations. *J Magn Reson Imaging* (2019) 49:253–61. doi: 10.1002/jmri.26172
- Yamada I, Hikishima K, Miyasaka N, Kawano T, Tokairin Y, Ito E, et al. Esophageal carcinoma: ex vivo evaluation with diffusion-tensor MR imaging and tractography at 7 T. *Radiology* (2014) 272:164–73. doi: 10.1148/ radiol.14132170
- Kumbasar B. Carcinoma of esophagus: radiologic diagnosis and staging. Eur J Radiol (2002) 42:170–80. doi: 10.1016/s0720-048x(02)00030-x
- Huang YC, Chen TW, Zhang XM, Zeng NL, Li R, Tang YL, et al. Intravoxel incoherent motion diffusion-weighted imaging of resectable oesophageal squamous cell carcinoma: association with tumour stage. *Br J Radiol* (2018) 91:20170421. doi: 10.1259/bjr.20170421
- Orton MR, Collins DJ, Koh DM, Leach MO. Improved intravoxel incoherent motion analysis of diffusion weighted imaging by data driven Bayesian modeling. *Magn Reson Med* (2014) 71:411–20. doi: 10.1002/mrm.24649
- Park HJ, Sung YS, Lee SS, Lee Y, Cheong H, Kim YJ, et al. Intravoxel incoherent motion diffusion-weighted MRI of the abdomen: The effect of fitting algorithms on the accuracy and reliability of the parameters. J Magn Reson Imaging (2017) 45:1637–47. doi: 10.1002/jmri.25535
- Chevallier O, Zhou N, Cercueil JP, He J, Loffroy R, Wáng Y. Comparison of tri-exponential decay versus bi-exponential decay and full fitting versus segmented fitting for modeling liver intravoxel incoherent motion diffusion MRI. NMR Biomed (2019) 32:e4155. doi: 10.1002/nbm.4155
- Cercueil JP, Petit JM, Nougaret S, Soyer P, Fohlen A, Pierredon-Foulongne MA, et al. Intravoxel incoherent motion diffusion-weighted imaging in the liver: comparison of mono-, bi- and tri-exponential modelling at 3.0-T. *Eur Radiol* (2015) 25:1541–50. doi: 10.1007/s00330-014-3554-6
- van Baalen S, Leemans A, Dik P, Lilien MR, Ten Haken B, Froeling M. Intravoxel incoherent motion modeling in the kidneys: Comparison of mono-, bi-, and triexponential fit. *J Magn Reson Imaging* (2017) 46:228–39. doi: 10.1002/jmri.25519
- Barbieri S, Donati OF, Froehlich JM, Thoeny HC. Impact of the calculation algorithm on biexponential fitting of diffusion-weighted MRI in upper abdominal organs. *Magn Reson Med* (2016) 75:2175–84. doi: 10.1002/ mrm.25765
- Gurney-Champion OJ, Collins DJ, Wetscherek A, Rata M, Klaassen R, van Laarhoven H, et al. Principal component analysis fosr fast and model-free denoising of multi b-value diffusion-weighted MR images. *Phys Med Biol* (2019) 64:105015. doi: 10.1088/1361-6560/ab1786
- 23. Edge SB, Byrd DR, Compton CC. *AJCC cancer staging manual. 7th edn.* Chicago: American Joint Committee on Cancer. (2010)
- 24. Iima M, Yano K, Kataoka M, Umehana M, Murata K, Kanao S, et al. Quantitative non-Gaussian diffusion and intravoxel incoherent motion magnetic resonance imaging: differentiation of malignant and benign breast lesions. *Invest Radiol* (2015) 50:205–11. doi: 10.1097/RLI.000000000000094
- Hayashi T, Miyati T, Takahashi J, Fukuzawa K, Sakai H, Tano M, et al. Diffusion analysis with triexponential function in liver cirrhosis. *J Magn Reson Imaging* (2013) 38:148–53. doi: 10.1002/jmri.23966
- Luciani A, Vignaud A, Cavet M, Nhieu JT, Mallat A, Ruel L, et al. Liver cirrhosis: intravoxel incoherent motion MR imaging-pilot study. *Radiology* (2008) 249:891–9. doi: 10.1148/radiol.2493080080
- 27. Dyvorne HA, Galea N, Nevers T, Fiel MI, Carpenter D, Wong E, et al. Diffusion-weighted imaging of the liver with multiple b values: effect of diffusion gradient polarity and breathing acquisition on image quality and

intravoxel incoherent motion parameters-a pilot study. *Radiology* (2013) 266:920-9. doi: 10.1148/radiol.12120686

- Ma W, Zhang G, Ren J, Pan Q, Wen D, Zhong J, et al. Quantitative parameters of intravoxel incoherent motion diffusion weighted imaging (IVIM-DWI): potential application in predicting pathological grades of pancreatic ductal adenocarcinoma. *Quant Imaging Med Surg* (2018) 8:301–10. doi: 10.21037/ qims.2018.04.08
- Yan R, Haopeng P, Xiaoyuan F, Jinsong W, Jiawen Z, Chengjun Y, et al. Non-Gaussian diffusion MR imaging of glioma: comparisons of multiple diffusion parameters and correlation with histologic grade and MIB-1 (Ki-67 labeling) index. *Neuroradiology* (2016) 58:121–32. doi: 10.1007/s00234-015-1606-5
- Song Y, Yoon YC, Chong Y, Seo SW, Choi YL, Sohn I, et al. Diagnostic performance of conventional MRI parameters and apparent diffusion coefficient values in differentiating between benign and malignant softtissue tumours. *Clin Radiol* (2017) 72:691.e1–691.e10. doi: 10.1016/ j.crad.2017.02.003
- Ding Y, Tan Q, Mao W, Dai C, Hu X, Hou J, et al. Differentiating between malignant and benign renal tumors: do IVIM and diffusion kurtosis imaging perform better than DWI. *Eur Radiol* (2019) 29:6930–9. doi: 10.1007/s00330-019-06240-6
- 32. Ding Y, Zeng M, Rao S, Chen C, Fu C, Zhou J. Comparison of Biexponential and Monoexponential Model of Diffusion-Weighted Imaging for Distinguishing between Common Renal Cell Carcinoma and Fat Poor Angiomyolipoma. Korean J Radiol (2016) 17:853–63. doi: 10.3348/ kjr.2016.17.6.853
- Dijkstra H, Baron P, Kappert P, Oudkerk M, Sijens PE. Effects of microperfusion in hepatic diffusion weighted imaging. *Eur Radiol* (2012) 22:891–9. doi: 10.1007/s00330-011-2313-1
- Sukstanskii AL, Yablonskiy DA. Effects of restricted diffusion on MR signal formation. J Magn Reson (2002) 157:92–105. doi: 10.1006/jmre.2002.2582
- Cheng B, Yu J. Predictive value of diffusion-weighted MR imaging in early response to chemoradiotherapy of esophageal cancer: a meta-analysis. *Dis Esophagus* (2019) 32:1–6. doi: 10.1093/dote/doy065
- 36. Zhang JL, Sigmund EE, Chandarana H, Rusinek H, Chen Q, Vivier PH, et al. Variability of renal apparent diffusion coefficients: limitations of the monoexponential model for diffusion quantification. *Radiology* (2010) 254:783–92. doi: 10.1148/radiol.09090891
- 37. Moteki T, Horikoshi H. Evaluation of noncirrhotic hepatic parenchyma with and without significant portal vein stenosis using diffusion-weighted echoplanar MR on the basis of multiple-perfusion-components theory. *Magn Reson Imaging* (2011) 29:64–73. doi: 10.1016/j.mri.2010.07.008
- Le Bihan D. Diffusion, confusion and functional MRI. Neuroimage (2012) 62:1131-6. doi: 10.1016/j.neuroimage.2011.09.058
- Lee HJ, Rha SY, Chung YE, Shim HS, Kim YJ, Hur J, et al. Tumor perfusionrelated parameter of diffusion-weighted magnetic resonance imaging: correlation with histological microvessel density. *Magn Reson Med* (2014) 71:1554–8. doi: 10.1002/mrm.24810
- 40. Yang X, Zhai N, Sun M, Zhao Z, Yang J, Chen K, et al. Influence of lymphatic endothelial cells on proliferation and invasiveness of esophageal carcinoma cells *in vitro* and lymphangiogenesis *in vivo*. *Med Oncol* (2015) 32:222. doi: 10.1007/s12032-015-0662-3
- Inoue K, Ozeki Y, Suganuma T, Sugiura Y, Tanaka S. Vascular endothelial growth factor expression in primary esophageal squamous cell carcinoma. Association with angiogenesis and tumor progression. *Cancer* (1997) 79:206– 13. doi: 10.1002/(sici)1097-0142(19970115)79:2<206::aid-cncr2>3.0.co;2-i
- 42. Zheng H, Ren W, Pan X, Zhang Q, Liu B, Liu S, et al. Role of intravoxel incoherent motion MRI in early assessment of the response of esophageal squamous cell carcinoma to chemoradiotherapy: A pilot study. J Magn Reson Imaging (2018) 48:349–58. doi: 10.1002/jmri.25934
- 43. Wurnig MC, Donati OF, Ulbrich E, Filli L, Kenkel D, Thoeny HC, et al. Systematic analysis of the intravoxel incoherent motion threshold separating perfusion and diffusion effects: Proposal of a standardized algorithm. *Magn Reson Med* (2015) 74:1414–22. doi: 10.1002/mrm.25506
- 44. Barbieri S, Donati OF, Froehlich JM, Thoeny HC. Comparison of Intravoxel Incoherent Motion Parameters across MR Imagers and Field Strengths: Evaluation in Upper Abdominal Organs. *Radiology* (2016) 279:784–94. doi: 10.1148/radiol.2015151244

- Lemke A, Stieltjes B, Schad LR, Laun FB. Toward an optimal distribution of b values for intravoxel incoherent motion imaging. *Magn Reson Imaging* (2011) 29:766–76. doi: 10.1016/j.mri.2011.03.004
- 46. Pang Y, Turkbey B, Bernardo M, Kruecker J, Kadoury S, Merino MJ, et al. Intravoxel incoherent motion MR imaging for prostate cancer: an evaluation of perfusion fraction and diffusion coefficient derived from different b-value combinations. *Magn Reson Med* (2013) 69:553–62. doi: 10.1002/mrm.24277
- Kyriazanos ID, Tachibana M, Shibakita M, Yoshimura H, Kinugasa S, Dhar DK, et al. Pattern of recurrence after extended esophagectomy for squamous cell carcinoma of the esophagus. *Hepatogastroenterology* (2003) 50:115–20.
- Wang Y, Bai G, Guo L, Chen W. Associations Between Apparent Diffusion Coefficient Value With Pathological Type, Histologic Grade, and Presence of Lymph Node Metastases of Esophageal Carcinoma. *Technol Cancer Res Treat* (2019) 18:1533033819892254. doi: 10.1177/1533033819892254
- 49. Salem ME, Puccini A, Xiu J, Raghavan D, Lenz HJ, Korn WM, et al. Comparative Molecular Analyses of Esophageal Squamous Cell Carcinoma,

Esophageal Adenocarcinoma, and Gastric Adenocarcinoma. Oncologist (2018) 23:1319-27. doi: 10.1634/theoncologist.2018-0143

 Arnold M, Soerjomataram I, Ferlay J, Forman D. Global incidence of oesophageal cancer by histological subtype in 2012. *Gut* (2015) 64:381–7. doi: 10.1136/gutjnl-2014-308124

Conflict of Interest: The authors declare that the research was conducted in the absence of any commercial or financial relationships that could be construed as a potential conflict of interest.

Copyright © 2021 Liu, Yang, Lei, Pan, Liu and Huang. This is an open-access article distributed under the terms of the Creative Commons Attribution License (CC BY). The use, distribution or reproduction in other forums is permitted, provided the original author(s) and the copyright owner(s) are credited and that the original publication in this journal is cited, in accordance with accepted academic practice. No use, distribution or reproduction is permitted which does not comply with these terms.