

Journal of Surgical Case Reports, 2019;12, 1–3

doi: 10.1093/jscr/rjz350 Case Report

CASE REPORT Cholecystitis and hemobilia

Jessica K. Staszak¹, David Buechner², and Ryan A. Helmick^{1,3,*}

¹Department of Surgery, University of Tennessee Health Science Center, Memphis, TN 38163, USA, ²Department of Interventional Radiology, Memphis Radiological Professional Corp, University of Tennessee Health Science Center, Memphis, TN 38163, USA, and ³James D Eason Transplant Institute at Methodist University Hospital, Memphis, TN 38104, USA

*Correspondence address: James D. Eason Transplant Institute at Methodist University Hospital, University of Tennessee Health Science Center, 1211 Union Avenue, Suite 340, Memphis, TN 38104, USA. Tel: +1-901-478-9183; E-mail: rhelmick@uthsc.edu

Abstract

Hemobilia, or hemorrhage into the biliary system, is an unusual cause of gastrointestinal bleeding most commonly seen in accidental or iatrogenic trauma. We present the rare case of a 43-year-old gentleman who presents with an intrahepatic pseudoaneurysm caused by cholecystitis. The management of the hemobilia was technically challenging requiring multiple interventional procedures. We review the pathophysiology and treatment strategies for this rare case of gastrointestinal hemorrhage.

INTRODUCTION

Hemobilia is a rare but increasingly recognized phenomenon whereby a patient experiences hemorrhage into the biliary system. Three large series looking at the causes of hemobilia identify trauma as the by far most common etiology, with a shift over recent years from accidental trauma to iatrogenic. [1] Vascular malformations account for only about 10% of hemobilia reports, with hepatic artery aneurysms being the most common of these etiologies. As infectious causes of hepatic artery aneurysm have been on the decline due to improvements in antibiotics and early detection, this etiology is similarly less commonly identified.

CASE REPORT

A 43-year-old male with history of myocardial infarction and hypertension presented with 1 month of right upper quadrant pain, nausea and vomiting. His initial imaging and lab work indicated cholestasis without evidence of acute cholecystitis. He had an incidental finding of an intrahepatic arterial pseudoaneurysm in segment 4b, just superior to the gallbladder fossa. Over the next 24 hours, his white blood cell count and total bilirubin dramatically increased, and endoscopic retrograde cholangiopancreatography (ERCP) with stent placement was performed urgently for worsening cholangitis. An uneventful laparoscopic cholecystectomy was performed the next day. On postoperative day 2, his hemoglobin dropped to 5.8 g/dL, and the patient suffered both hematemesis and melena. Computed tomography (CT) of the abdomen showed there was no postoperative fluid within the gallbladder fossa, precluding any surgical bleeding. Upper endoscopy identified blood coming from the ampulla of Vater and ERCP demonstrated clots within the common bile duct. He proceeded urgently to interventional radiology for embolization, which was complicated by the tortuous nature of his hepatic artery. Onyx (a liquid nonadhesive embolic agent comprised of Ethylene Vinyl alcohol) injection of the artery occluded the feeding vessel but did not fill the pseudoaneurysm cavity. The patient stabilized temporarily but had ongoing bleeding, presumably from a backfill bleeding phenomenon like a type II endoleak. Injection of the hepatic artery pseudoaneurysm with Onyx under CT guidance was ultimately successful at stopping the bleeding entirely.

Received: September 27, 2019. Accepted: October 31, 2019

Published by Oxford University Press and JSCR Publishing Ltd. © The Author(s) 2019.

This is an Open Access article distributed under the terms of the Creative Commons Attribution Non-Commercial License (http://creativecommons.org/ licenses/by-nc/4.0/), which permits non-commercial re-use, distribution, and reproduction in any medium, provided the original work is properly cited. For commercial re-use, please contact journals.permissions@oup.com

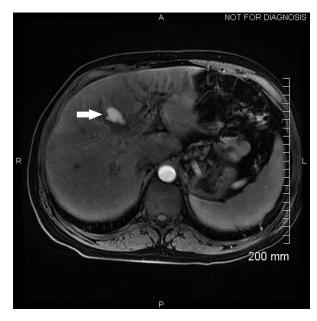

Figure 1: MRI showing the hepatic artery pseudoaneurysm.

DISCUSSION

Hemobilia, as seen on this patient's ERCP, can result from a variety of pathologies though is usually a result of instrumentation of the biliary tract and injury to a nearby vessel [2]. In this case, a hepatic artery pseudoaneurysm formed during his severe cholecystitis, as seen on his MRCP at presentation (Fig. 1). MRI of the abdomen with MRI cholangiogram demonstrated cholelithiasis and pericholecystic edema consistent with cholecystitis. In addition, a 2.6 cm pseudoaneurysm was identified superior to the gallbladder along posterior margins of segment 4A. This is best appreciated on the arterial sampling phase of the liver acquisition with volume acceleration sequence (GE medical systems; Milwaukee, Wisconsin). While pseudoaneurysm due to cholecystitis is rare, the treatment is the same as for any other life-threatening hemorrhage due to arterial fistula to the biliary system, hepatic angiography and transcatheter arterial embolization [2, 3] (Fig. 2). The classic presentation of hemobilia is described by Quinke's triad: right upper quadrant pain, jaundice and gastrointestinal bleeding, with all three present in only 25-33% of cases [4].

The pathophysiology of hepatic or cystic artery pseudoaneurysm in the setting of cholecystitis is largely unknown; however, one hypothesis suggests that the presence of bile in the inflamed tissues after cholecystectomy causes breakdown of blood vessel wall, subsequent blood leak and formation of a sac, particularly in the presence of an undetected iatrogenic injury. Slow oozing from a minor injury typically remains clinically silent or results in melena that resolves spontaneously [5]. When this occurs preoperatively, it is most likely due to severe inflammation in the gallbladder bed.

Appropriate work-up for any gastrointestinal bleed begins with localization. In this case, the patient had both hematemesis and melena indicating a likely upper source. Esophagogastroduodenoscopy (EGD) is the next step that allows for both diagnosis and potential treatment of a bleeding vessel, ulcer or area of oozing. When blood is seen coming from the ampulla, concern for hemobilia arises [6]. A recent publication from the University of California illustrates the role of the advanced endoscopist as an alternate first-line therapy for hemobilia when found

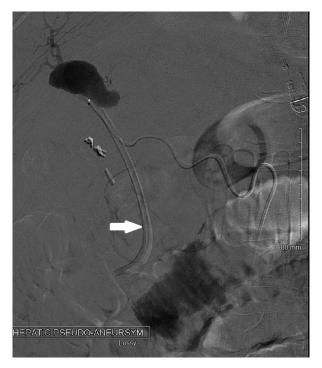

Figure 2: Angiography showing the hepatic artery pseudoaneurysm filling, with the arrow pointing to the catheter used for embolization.

on EGD or ERCP, using described hemostatic techniques such as epinephrine injection, mono- or bi-polar coagulation, fibrin sealants, hemoclips or others [4].

A variety of embolic material choices are available when interventional radiologists perform transcatheter arterial embolization techniques to treat hemobilia. In a 2012 study by Marynissen *et al.*, with a small cohort of patients (n = 12), the most common choice was micro coils, followed by a mixture of enburylate and ethiodized oil, and particles mixed with micro coils. They had a 100% success rate, with minimal complication. The most common complications are related to groin access techniques, with some reversible hepatic ischemia and transient rise of transaminases [7].

In summary, when a patient presents with either upper or lower gastrointestinal bleeding and current or recent biliary pathology, the correct action is to stabilize the patient and pursue localization with clinical, endoscopic and imaging techniques. It is important though to keep in mind the rarer possibilities of hemobilia and hepatic artery pseudoaneurysm.

CONFLICT OF INTEREST STATEMENT.

None declared.

REFERENCES

- Yopp A. Hemobilia and bilhemia. In: Blumgart's Surgery of the Liver, Pancreas and Biliary Tract [Internet], Editors William R. Jarnagin MD and Leslie H. Blumgart MD. Elsevier, Published Philadelphia, PA 2012, 1832–844.e2. https://linkinghub. elsevier.com/retrieve/pii/B9781437714548001053 (18 September 2019, date last accessed).
- Cathcart S, Birk JW, Tadros M, Hemobilia SM. An uncommon but notable cause of upper gastrointestinal bleeding. J Clin Gastroenterol 2017;51:796–804.

- 3. Chin MW, Enns R. Hemobilia. Curr Gastroenterol Rep 2010;12:121–9.
- Berry R, Han J, Girotra M, Tabibian JH. Hemobilia: perspective and role of the advanced endoscopist. *Gastroenterol Res Pract* 2018;2018:3670739.
- Gachabayov M, Kubachev K, Mityushin S, Zarkua N. Recurrent hemobilia due to right hepatic artery Pseudoaneurysm. Clin Med Res 2017;15:96–9.
- Savides TJ, Jensen DM. Gastrointestinal bleeding. In: Sleisenger and Fordtran's Gastrointestinal and Liver Disease [Internet]. 10th ed. Editors Mark Feldman

MD, Lawrence S. Friedman MD, and Lawrence J. Brandt, MD. Philadelphia, PA: Elsevier/Saunders, 2016, 297–335.e10. https://www-clinicalkey-com.ezproxy. uthsc.edu/#!/content/book/3-s2.0-B978145574692700020X (19 September 2019, date last accessed).

 Marynissen T, Maleux G, Heye S, Vaninbroukx J, Laleman W, Cassiman D, et al. Transcatheter arterial embolization for iatrogenic hemobilia is a safe and effective procedure: case series and review of the literature. *Eur J Gastroenterol Hepatol* 2012;24: 905–9.