



Successful Outcome After Intralesional Curettage for Spindle Cell Hemangioma of Fibula in an Infant: A Case Report

Tao Han^{1†}, Rufa Wang^{2†} and Xiaoguang Zhou^{3*}

¹ Department of Burns and Plastic Surgery, Children's Hospital of Nanjing Medical University, Nanjing, China, ² Department of Orthopedic Surgery, Children's Hospital of Nanjing Medical University, Nanjing, China, ³ Neonatal Medical Center, Children's Hospital of Nanjing Medical University, Nanjing, China

OPEN ACCESS

Edited by:

Gunadi, Gadjah Mada University, Indonesia

Reviewed by:

Hery Poerwosusanta, Universitas Lambung Mangkurat, Indonesia Dian Adi Syahputra, Syiah Kuala University, Indonesia

*Correspondence:

Xiaoguang Zhou zxgnch@sina.com

[†]These authors have contributed equally to this work and share first authorship

Specialty section:

This article was submitted to Pediatric Surgery, a section of the journal Frontiers in Pediatrics

Received: 31 August 2021 Accepted: 27 September 2021 Published: 04 November 2021

Citation:

Han T, Wang R and Zhou X (2021) Successful Outcome After Intralesional Curettage for Spindle Cell Hemangioma of Fibula in an Infant: A Case Report. Front. Pediatr. 9:767927. doi: 10.3389/fped.2021.767927 Spindle cell hemangioma (SCH), a non-neoplastic reactive vascular lesion, rarely locates in bones. We herein report a successful case of intralesional curettage for an infant with SCH of fibula. An 11-month-old boy was admitted to our center with a painless mass in the right proximal calf. Preoperative digital radiograph demonstrated a massive vascular lesion with an irregular bone destruction of proximal fibula. The lesion was removed via the intralesional curettage approach and pathologically diagnosed as SCH. The patient gained bone structure recovery of right proximal fibula. Two years after the surgery, he experienced no local recurrence. For the management of SCH of fibula with partial bone destruction, we suggest early-stage intralesional curettage as its safety and effectiveness.

Keywords: spindle cell hemangioma, intralesional curettage, outcome, vascular lesions, fibula

INTRODUCTION

Spindle cell hemangioma (SCH), characterized by cavernous blood vessels and spindle cell proliferation, has recently been considered as a non-neoplastic reactive vascular lesion (1, 2). SCH often occurs at early age with high risk of recurrence after surgery due to its uncertain border with surrounding tissue. It commonly arises in the dermal or subcutaneous tissue of the distal extremities (3, 4). Reports on SCH cases involving bone are rare, most of which focus on histopathological description, but lack sufficient clinical and follow-up data (5, 6). Herein, we present a case of SCH in proximal fibula that was managed successfully by intralesional curettage and, moreover, discuss its clinical characteristics and long-term surgical outcome.

CASE REPORT

An 11-month-old boy patient presented to our center with a 2-month history of painless mass in the right proximal calf. The mass had been noted to be slowly enlarging in 3 weeks after presentation. No significant symptom was found in this patient. Initial workup performed included radiograph, three-dimensional CT (3d CT) reconstruction, and MRI. Radiographs of the right tibia and fibula indicated an irregular bone destruction of proximal fibula (**Figures 1A,B**), and the lytic bone destruction was confirmed by 3d CT reconstruction (**Figures 1C,D**). MRI revealed a massive vascular tumor with surrounding soft tissue hyperplasia and involvement of the proximal fibular epiphyseal plate (**Figures 1E,F**).

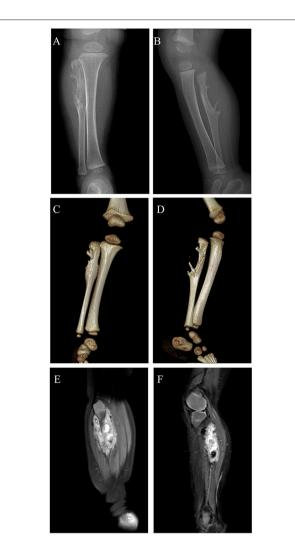

FIGURE 1 | Digital radiograph preoperatively: **(A,B)** Radiographs of the right tibia and fibula showing an irregular bone destruction of proximal fibula; **(C,D)** 3d CT reconstruction demonstrating lytic bone destruction of right proximal fibula; **(E,F)** MRI revealing a massive vascular tumor with surrounding soft tissue hyperplasia and involvement of the proximal fibular epiphyseal plate.

Considering partial bony structure of proximal fibula was normal, intralesional curettage was performed on the right proximal fibula under general anesthesia. After lesion exposure, a 4.02×0.0 -cm-sized vascular mass was identified with extension to proximal fibular. Gross examination showed a reddish spongious solid mass, containing topical hemorrhage, partial thrombosis, and irregular bone destruction (Figure 2A). With protection of common peroneal nerve and peripheral vessels, complete curettage of lesion was performed to normal periosteum of fibular (Figures 2B,C). Histologically, the lesion was characterized by the fissure-like vessel lumens lined with flattened endothelial cells among the spindle cells (Figure 3A). The spindle-shaped cells arranged in fascicular pattern in solid area, with similar cell morphology and no atypia (Figures 3B,C). Immunohistochemically, the endothelial cells lining the vessel spaces stained positive for CD31, CD34, and ERG (Figures 3D-F). Therefore, with standard of international society for study of vascular anomalies (ISSVA) classification (7), the diagnosis of spindle cell hemangioma was made in this patient according to the clinical and histopathologic manifestations. On postoperative follow-up, this patient was asymptomatic without any evidence of recurrence. Two years after this surgery, he returned to hospital for outpatient review. Radiographs showed the reformation of the cortex of the proximal fibula (Figures 4A,B), and both uniform bone mineral density and continuous cortical of right proximal fibula were confirmed by 3d CT reconstruction (Figures 4C,D). Besides, MRI demonstrated remarkable regression of lesion without any signs of tumor growth through the fibula (Figures 4E,F).

DISCUSSION

This case is rare in comparison with majority of reported SCH cases and merits discussion on following points: location of lesion, selection of surgical intervention, histopathologic characteristics, and long-term postoperative follow-up. SCH is a benign vascular lesion which generally locates in the subcutis at the distal extremities and presents as solitary and multifocal masses. It also can be associated with several clinical syndromes,

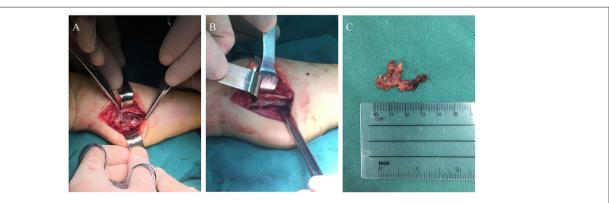

FIGURE 2 | The photograph during the surgery: (A) Intraoperative image of the surgical finding of a vascular mass attached to proximal fibula; (B) Complete curettage of lesion to normal fibular surface; (C) Macroscopic appearance of the excised lesion.

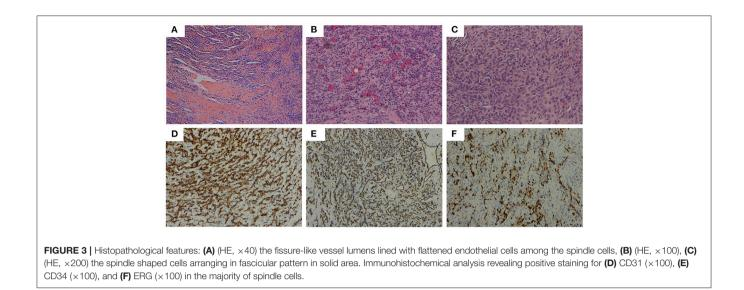

among which Maffucci syndrome is the most common (8, 9). In several uncommon cases, SCHs have been found in lips, nasal passage, temporal muscle, and even in lungs and spleen (2, 10–13). In comparison, the reported cases of SCH arising in bones are even more unusual so far (14–16). In our case, a solitary lesion of SCH involved the proximal fibula with surrounding soft tissue hyperplasia, while the superficial skin and tissues were normal.

To date, the main treatment choice for fibular tumor is segmental or subperiosteal resection, in case of local recurrence at surgical site (17–19). Wide excision for clear margin has always been first choice for SCHs, and repeated surgical resection is performed if a recurrence occurs (3, 20). However, given that preoperative digital radiograph indicated that the vascular mass on fibula was solitary, and part of both cortex and cancellous fibula were not involved, intralesional curettage was selected as the surgical intervention in this case for achieving the maximum retention of healthy bony structure. During the operation, complete curettage was performed to the normal fibular surface without residual lesion.

The histologic appearance in this case consisted of the fissurelike vessel lumens lined with flattened endothelial cells among the spindle cells, which arranged in fascicular pattern in solid area. CD31, CD34, and ERG, as vascular endothelial markers, were reported positive expression in various kinds of vascular tumors. In this case, immunohistochemical analysis revealed positive staining for CD31, CD34, and ERG in the majority of spindle cells, consistent with the diagnosis of SCH (21, 22). Metastasis of SCH is rare, although local recurrence may occur (20, 23). On the most recent imaging examination, 2 years after the initial surgery, our patient was still disease free and found to experience entire reformation of bone structure of the right proximal fibula. This indicates the safety and effectiveness of intralesional curettage for the management of this case.

In conclusion, for SCH of fibula with partial bone destruction, intralesional curettage renders a safe and efficient intervention at early stage. Meanwhile, our study was limited by lacking further evaluation for treatment approaches owing to small sample size.

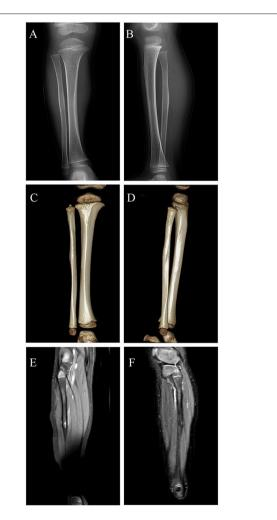

FIGURE 4 | Digital radiograph at 2 years postoperatively: **(A,B)** Radiographs showing reformation of the cortex of the proximal fibula; **(C,D)** 3d CT reconstruction demonstrating both uniform bone mineral density and continuous cortical of right proximal fibula; **(E,F)** MRI revealing remarkable regression of lesion without evidence of local recurrence.

Long-time and consistent follow-up could establish the efficacy of our management.

DATA AVAILABILITY STATEMENT

The original contributions presented in the study are included in the article/supplementary material, further inquiries can be directed to the corresponding author.

ETHICS STATEMENT

The studies involving human participants were reviewed and approved by the Ethics Committee of the Children's Hospital

REFERENCES

- Tosios KI, Gouveris I, Sklavounou A, Koutlas IG. Spindle cell hemangioma (hemangioendothelioma) of the head and neck: case report of an unusual (or underdiagnosed) tumor. Oral Surg Oral Med Oral Pathol Oral Radiol Endod. (2008) 105:216–21. doi: 10.1016/j.tripleo.2007.03.005
- Gao BQ, Zhou DK, Qian XH, Zhang W, Ying LX, Wang WL. Spindle cell hemangioma of the spleen: A case report. *Medicine (Baltimore)*. (2019) 98:e14555. doi: 10.1097/MD.000000000014555
- 3. Liu H, Rao Y, Gu H, Yang X, Hu L, Sun Y, et al. Characteristic appearance of spindle cell hemangiomatosis, often misdiagnosed as venous malformation: A retrospective study of 11 cases. *J Dermatol.* (2020) 47:1424–31. doi: 10.1111/1346-8138.15571
- Marusic Z, Billings SD. Histopathology of spindle cell vascular tumors. Surg Pathol Clin. (2017) 10:345–66. doi: 10.1016/j.path.2017.01.006
- Maclean FM, Schatz J, McCarthy SW, Scolyer RA, Stalley P, Bonar SF. Epithelioid and spindle cell haemangioma of bone. *Skeletal Radiol.* (2007) 36:S50–7. doi: 10.1007/s00256-006-0135-z
- Vijayan S, Naik M, Rao S, Hameed S. Spindle cell hemangioma of femur. Clin Cancer Invest J. (2015) 4:469–72. doi: 10.4103/2278-0513.148979
- Miller DD, Gupta A. Histopathology of vascular anomalies: update based on the revised 2014 ISSVA classification. *Semin Cutan Med Surg.* (2016) 35:137–46. doi: 10.12788/j.sder.2016.053
- Lekwuttikarn R, Chang J, Teng JMC. Successful treatment of spindle cell hemangiomas in a patient with Maffucci syndrome and review of literatures. *Dermatol Ther.* (2019) 32:e12919. doi: 10.1111/dth.12919
- Gupta V, Mridha AR, Khaitan BK. Unsatisfactory response to sirolimus in Maffucci syndrome-associated spindle cell hemangiomas. *Dermatol Ther.* (2019) 32:e12851. doi: 10.1111/dth.12851
- Murakami K, Yamamoto K, Sugiura T, Kirita T. Spindle cell hemangioma in the mucosa of the upper lip: a case report and review of the literature. *Case Rep Dent.* (2018) 2018:1370701. doi: 10.1155/2018/1370701
- Tastemel Ozturk T, Suslu AE, Kavuncuoglu A, Gumeler E, Kosemehmetoglu K, Yalcin B. Spindle cell hemangioma of nasal passage and ethmoidal sinus in a 4-month old infant. Arch Argent Pediatr. (2021) 119:e36– 40. doi: 10.5546/aap.2021.eng.e36
- Minagawa T, Yamao T, Shioya R. Spindle cell hemangioendothelioma of the temporal muscle resected with zygomatic osteotomy: a case report of an unusual intramuscular lesion mimicking sarcoma. *Case Rep Surg.* (2011) 2011:481654. doi: 10.1155/2011/481654
- Duqing X, Zhaohong W, Gefei W. Multiple spindle cell hemangiomas in both lungs: a rare case report and review of the literature. *J Cardiothorac Surg.* (2019) 14:86. doi: 10.1186/s13019-019-0906-y
- Vaseenon T, Saengsin J, Pattamapaspong N, Settakorn J, Pruksakorn D. spindle cell hemangioma of the midfoot: a case report. J Orthop Case Rep. (2017) 7:75–9. doi: 10.13107/jocr.2250-0685.904
- 15. Hakozaki M, Tajino T, Watanabe K, Yamada H, Kikuchi S, Hojo H, et al. Intraosseous spindle cell hemangioma of the calcaneus: a case

of Nanjing Medical University. Written informed consent to participate in this study was provided by the participants' legal guardian/next of kin. Written informed consent was obtained from the minor(s)' legal guardian/next of kin for the publication of any potentially identifiable images or data included in this article.

AUTHOR CONTRIBUTIONS

XZ revised the manuscript and approved the final manuscript as submitted. RW performed the surgery and conducted the data analyses. TH wrote sections of the article and edited the figures. TH and RW contribute to this work equally. All authors read and approved the final manuscript.

report and review of the literature. Ann Diagn Pathol. (2012) 16:369–73. doi: 10.1016/j.anndiagpath.2012.01.005

- Tsukamoto S, Honoki K, Shimada K, Fujii H, Kido A, Takano M, et al. Periosteal spindle cell hemangioma of the fibula: a case report. *Skeletal Radiol.* (2013) 42:1165–8. doi: 10.1007/s00256-013-1603-x
- Guo C, Zhang X, Gao F, Wang L, Sun T. Surgical management of proximal fibular tumors: risk factors for recurrence and complications. *J Int Med Res.* (2018) 46:1884–92. doi: 10.1177/03000605187 62677
- Mostafa MF. Subperiosteal resection of fibular aneurysmal bone cyst. Eur J Orthop Surg Traumatol. (2015) 25:443–50. doi: 10.1007/s00590-014-1527-8
- Erler K, Demiralp B, Ozdemir MT, Basbozkurt M. Treatment of proximal fibular tumors with en bloc resection. *Knee.* (2004) 11:489–96. doi: 10.1016/j.knee.2003.10.005
- Perkins P, Weiss SW. Spindle cell hemangioendothelioma. An analysis of 78 cases with reassessment of its pathogenesis and biologic behavior. *Am J Surg Pathol.* (1996) 20:1196–204. doi: 10.1097/00000478-199610000-00004
- Sheehan M, Roumpf SO, Summerlin DJ, Billings SD. Spindle cell hemangioma: report of a case presenting in the oral cavity. *J Cutan Pathol.* (2007) 34:797–800. doi: 10.1111/j.1600-0560.2006.00708.x
- Chavva S, Priya MH, Garlapati K, Reddy GS, Gannepalli A. Rare case of spindle cell haemangioma. J Clin Diagn Res. (2015) 9:ZD19– 21. doi: 10.7860/JCDR/2015/11998.6080
- Patel SV, Bass FD, Niemi WJ, Pressman MM. Spindle cell hemangioendothelioma: a case presentation and literature review of a rare lower extremity tumor. J Foot Ankle Surg. (1996) 35:309–11. doi: 10.1016/s1067-2516(96)80079-2

Conflict of Interest: The authors declare that the research was conducted in the absence of any commercial or financial relationships that could be construed as a potential conflict of interest.

Publisher's Note: All claims expressed in this article are solely those of the authors and do not necessarily represent those of their affiliated organizations, or those of the publisher, the editors and the reviewers. Any product that may be evaluated in this article, or claim that may be made by its manufacturer, is not guaranteed or endorsed by the publisher.

Copyright © 2021 Han, Wang and Zhou. This is an open-access article distributed under the terms of the Creative Commons Attribution License (CC BY). The use, distribution or reproduction in other forums is permitted, provided the original author(s) and the copyright owner(s) are credited and that the original publication in this journal is cited, in accordance with accepted academic practice. No use, distribution or reproduction is permitted which does not comply with these terms.