# **RESEARCH ARTICLE**

# Retrospective evaluation of labetalol as antihypertensive agent in dogs

Francesco Zublena<sup>\*</sup>, Chiara De Gennaro and Federico Corletto

# Abstract

**Background:** To evaluate the effect on arterial blood pressure (ABP) of labetalol infusion as treatment for perioperative non nociceptive acute hypertension in dogs. The clinical records of dogs receiving intra or postoperative labetalol infusion were retrospectively reviewed. Invasive systolic (SAP), mean (MAP) and diastolic (DAP) arterial pressure and heart rate (HR) before labetalol infusion (T0) and 15, 30, 45 and 60 min (T1, T2, T3 and T4 respectively) after infusion were retrieved. The dose rate of labetalol infusion and use of concurrently administered drugs that could have potentially affected ABP and/or HR were also recorded. ANOVA for repeated measures and Dunnett's multiple comparison test were used to determine the effect of labetalol on ABP and HR. Differences were considered significant when p < 0.05.

**Results:** A total of 20 dogs met the inclusion criteria, and hypertension was documented after craniotomy (12/20), adrenalectomy (4/20) and other procedures (4/20). Five dogs received labetalol intraoperatively, 14 postoperatively, and 1 during the surgical procedure and recovery. Median infusion duration and rate were 463 (60-2120) minutes and 1.1 (0.2–3.4) mg/kg/h respectively. Median loading dose was 0.2 (0.2–0.4) mg/kg. Labetalol produced a significant decrease in SAP and DAP at all time points compared to T0 (p < 0.05), while the effect was not significant at T1 for MAP (p = 0.0519). Median maximum MAP decrease was 31 (20–90) mmHg. Heart rate did not increase significantly during treatment (p = 0.2454). Acepromazine given before or during labetalol treatment did not reduce significantly ABP (p = 0.735).

**Conclusions:** Labetalol produced a reliable and titratable decrease in ABP with non significant increase in HR.

Keywords: Labetalol, Arterial blood pressure, Dog, Craniotomy, Pheochromocytoma

# Background

Labetalol hydrochloride (AH 5158) is a combined alphaand beta-adrenergic blocking drug [1, 2]. It competitively antagonises the effect of both alpha ( $\alpha_1$ ) and beta ( $\beta_1$ and  $\beta_2$ ) adrenergic stimulation by catecholamines and sympathetic nerves. This is a significant advantage when treating acute hypertension, as  $\beta$ - blockade alone leaves  $\alpha$ -receptors catecholamine stimulation unopposed, with consequent compensatory increase of systemic vascular resistance. Similarly,  $\alpha$ - blockade alone generally results in compensatory tachycardia. Labetalol decreases arterial

\* Correspondence: francesco.zublena@dwr.co.uk Department of Veterinary Anaesthesia, Dick White Referrals, Six Mile Bottom, Station Farm, London Road, Six Mile Bottom, CB8 0UH Cambridgeshire, UK blood pressure (ABP) and systemic vascular resistance, without significantly affecting cardiac output [3, 4]. The degree of  $\alpha$ - blockade compared to the  $\beta$ - blocking effect has been investigated. Labetalol appears to be 4 times more potent in inhibiting  $\beta$ -adrenoceptors in anaesthetized dogs [2] and 3 to 7 times in humans [5]. A direct, non-adrenergic, vasodilator effect of labetalol has also been postulated in dogs [6].

Labetalol is a mixture of four stereoisomers present in

equal proportion (RR, SR, SS, and RS). They block ad-

renergic receptors to varying degree, and the overall effect mostly depends on the combined action of RR and

SR stereoisomers, which are potent antagonists of  $\beta$ - and



**Open Access** 



<sup>©</sup> The Author(s). 2020 **Open Access** This article is licensed under a Creative Commons Attribution 4.0 International License, which permits use, sharing, adaptation, distribution and reproduction in any medium or format, as long as you give appropriate credit to the original author(s) and the source, provide a link to the Creative Commons licence, and indicate if changes were made. The images or other third party material in this article are included in the article's Creative Commons licence, unless indicated otherwise in a credit line to the material. If material is not included in the article's Creative Commons licence and your intended use is not permitted by statutory regulation or exceeds the permitted use, you will need to obtain permission directly from the copyright holder. To view a copy of this licence, visit http://creativecommons.org/licenses/by/4.0/. The Creative Commons Public Domain Dedication waiver (http://creativecommons.org/publicdomain/zero/1.0/) applies to the data made available in this article, unless otherwise stated in a credit line to the data.

 $\alpha_1$  receptors respectively, while the activity of the other two stereoisomers is negligible [7, 8].

The effect of labetalol and other anti-hypertensive agents has been compared, demonstrating comparable efficacy and side effects profile to  $\beta$ -adrenergic blockers [9]. Labetalol is 2–10 times less potent than phentolamine in blocking  $\alpha$ -adrenoceptors and 5–18 times less potent than propranolol in blocking  $\beta$ -adrenoceptors in dogs [2].

In human medicine labetalol is effective in reducing blood pressure in the short and long-term period, and the onset of effect during a continuous infusion is rapid and controlled [10, 11].

Systemic hypertension is a well-recognized complication during and after intracranial surgery in both humans and dogs, with an incidence of up to 57% reported in human medicine [12] and 52% in dogs [13]. Overzealous treatment of hypotension with vasopressors, pain induced sympathetic stimulation, fluid overload and a direct effect of brain manipulation have all been proposed as possible causes [14]. The common underlying mechanism appears to be sympathetic activation [15]. Hypertension after craniotomy can increase intracranial pressure, promote intracranial haemorrhage and cerebral oedema [16].

Adrenalectomy is also a surgical procedure carrying a significant risk of severe intra and postoperative hypertension in humans and dogs [17, 18]. Adrenalectomy is the treatment of choice for pheochromocytoma, a rare functional endocrine tumour of the adrenal medullary chromaffin cells, characterised by excessive release of catecholamines, resulting in haemodynamic instability and fluctuations of ABP and heart rate (HR) during anaesthesia [19].

To date, all published literature describing use of labetalol in dogs is limited to experimental models. Studies in anaesthetized dogs demonstrated the hypotensive effect of labetalol at the dose of 0.1 to 15 mg/kg intravenously [6, 20], and that a bolus of 100 mg followed by a constant rate infusion (CRI) of 30 mg/min produces a significative reduction in mean arterial pressure (MAP) without affecting intracranial pressure in experimental dogs weighing 27–33 kg [21]. Intravenous administration at doses of 0.1 to 3 mg/kg in anaesthetized dogs produced a dose-dependent reduction in blood pressure and myocardial contractility [2].

The aim of this manuscript is to report our experience using labetalol to control intra and postoperative hypertension in dogs in a clinical setting.

# Methods

Dogs receiving labetalol during hospitalisation between 2012 and 2017 were identified, searching the practice management system, and case records reviewed retrospectively, if the owner had not declined use of clinical data for research and educational purpose on the general consent form. Animals were included in this retrospective study if a hypertensive episode was documented either during surgery or in the immediate post-operative period, and was treated with labetalol (Labetalol Hydrochloride, Focus Pharmaceuticals, England). Dogs were excluded if medical records were incomplete or unclear, if blood pressure was not measured invasively, or if length of infusion was shorter than 60 min.

Data including signalment, procedure performed, HR, invasive ABP, body temperature, concomitant administration of drugs potentially affecting systemic or intracranial pressure (analgesics, acepromazine, dexmedetomidine, glycopyrrolate, steroids and mannitol) and postoperative analgesia were recorded on a spreadsheet. Precalibrated pressure transducers zeroed at the level of the heart (tip of the shoulder) were used to measure invasive blood pressure. They were sterilised between uses and regularly checked against a manometer.

The following information were collected for the period of labetalol administration, using a multiparameter monitor (PM-9000Vet, Mindray, UK; MostCare Up, Vygon, UK; and Beneview, Mindray, UK): systolic (SAP), MAP and diastolic (DAP) arterial pressure, HR and temperature at the time CRI of labetalol was started (defined as T0), the initial infusion rate and, if any, the loading dose of labetalol; SAP, MAP, DAP, HR and labetalol administration rate 15, 30, 45 and 60 min after infusion started (T1, T2, T3 and T4 respectively). Duration of labetalol infusion, the maximum and minimum infusion rate, the total amount administered, and the steps made to reduce it were also evaluated.

Due to the retrospective nature of the study, the decision of using labetalol to decrease ABP was completely at the anaesthetist's discretion, both in terms of threshold for intervention and target value. The aim was to maintain MAP below 140 mmHg, as this was considered the value above which autoregulation is likely impaired. Intermittent positive pressure ventilation was used during anaesthesia to maintain normocarbia in all dogs. At the end of the procedure, once spontaneous breathing resumed, animals were transferred to the intensive care unit (ICU) and their vital parameters, including invasive ABP, were monitored continuously and treated as indicated by clinical condition. Postoperative analgesia was assessed every 2 h in all cases by a trained veterinary nurse or veterinary surgeon using the Short-Form of the Glasgow Composite Pain Scale, as per standard operating procedures in our practice [22]. Methadone was administered (0.2 mg/kg, IV or IM) either at fixed intervals of 4 h or as dictated by the assessment.

Monitoring of anaesthesia during surgery was performed by either an anaesthesia specialist or a resident, while data during the recovery phase were collected by a trained nurse, as part of the standard monitoring in our ICU. In all cases, use of labetalol was under the direct supervision of a senior anaesthetist.

All data were analysed using a commercially available statistical software program (Prism 8.0.1 for macOS, GraphPad Software, San Diego, California). Mixed effect ANOVA and a post hoc Dunnett's multiple comparison test were used to analyse measured cardiovascular variables over time, before and during labetalol administration at different time points. The impact of acepromazine administration on blood pressure was assessed using Mann Whitney test. Results are expressed as mean (standard deviation) or median (range), according to the nature of the data and normality, tested using D'Agostino and Pearson Omnibus test. Differences were considered significant when p < 0.05.

# Results

A total of 33 records of cases that received labetalol as part of the intra and/or post-operative management, were retrieved and analysed. Three cases were excluded due to incomplete records, one because of poor record keeping and nine because labetalol was infused for less than one hour. Twenty dogs were included in the study (Fig. 1). Breeds are presented in Table 1. Median weight was 27.6 (7.4–59.5) kg and median age 118 (25–180) months. Twelve (60%) patients underwent craniotomy for intracranial tumour removal or biopsy, 4 (20%) had adrenalectomy for excision of pheochromocytoma and the other 4 (20%) had an anaesthetic for gastric dilatation volvulus, liver lobectomy, trauma and cholecystectomy, respectively. An adrenal mass was found intraoperatively in the latter.

Pre-anaesthetic stabilization of the animal included administration of corticosteroids or other antiinflammatory drugs, analgesics, antiemetics, antimicrobials, fluid therapy, anti-epileptic drugs and hyperosmolar agents, such as mannitol. One dog with pheochromocytoma received phenoxybenzamine treatment before surgery.

In case of intracranial surgery, according to the course of procedure and the intraoperative findings, mannitol  $(0.5 \pm 0.01 \text{ mg/kg})$  was also administered (12/12 cases); 5 of them received phenobarbital (3.3  $\pm$  1.7 mg/kg), and in 2 dogs dexamethasone  $(0.13 \pm 0.01 \text{ mg/kg})$  was added to the other two drugs. In two cases transient intraoperative hypotension was treated with colloids (gelatins, 1.2 ml/kg bolus and 2 ml/kg/h). Intraoperative analgesia was achieved administering an infusion of dexmedetomidine  $(0.71 \pm 0.27 \text{ mcg/kg/h})$ , lidocaine  $(1.5 \pm 0.7 \text{ mg/kg/h})$ , an intravenous opioid (fentanyl 3.4 mcg/kg, alfentanil 40.2 ± 16.5 mcg/kg/h, and methadone 0.19  $\pm$  0.05 mg/kg or 0.1 mg/kg/h), or an epidural block in some cases of abdominal surgery (L-bupivacaine and morphine, 0.8  $\pm$  0.3 and 0.13  $\pm$ 0.05 mg/kg).

Average labetalol infusion rate was 1.1 (0.2–3.4) mg/ kg/h and in 9 cases (45%) a loading dose of 0.2 (0.2–0.4) mg/kg IV was administered. Arterial blood pressure was continuously monitored during labetalol administration, and the dose of labetalol CRI was reduced by sequential steps in case of response, while it was increased if a greater decrease of blood pressure was deemed necessary.

Five (25%) animals received labetalol only intraoperatively, 14 (70%) postoperatively, and 1 (5%) received

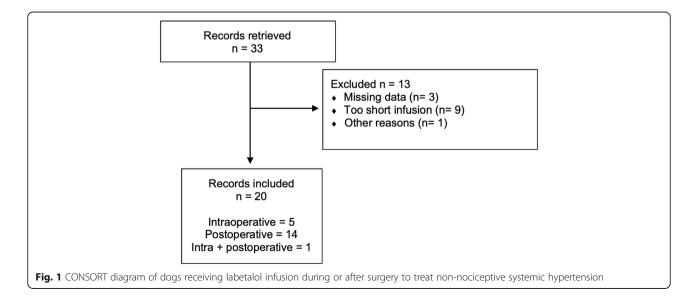

Table 1 Other drugs administered that may have affected blood pressure

Case	Breed	Weight (Kg)	Age (months)	Procedure	Analgesia	Other drugs that may affect blood pressure	
1	Springer Spaniel cross	16.1	111	Craniotomy	DEX CRI	ACP, MAN, SEV	
2	Flat-Coated Retriever	31	25	Craniotomy	DEX CRI	PRO CRI, MAN	
3	Newfoundland	59.5	103	Craniotomy	DEX CRI, MET	MAN, ACP	
4	Miniature Dachshund	7.4	132	Craniotomy	DEX CRI, MET, fentanyl, PAR	PRO CRI, MAN	
5	Cross breed	13	144	Craniotomy	DEX CRI, MET, PAR	MAN	
6	Border Terrier	12.4	132	Craniotomy	DEX CRI, MET, PAR	MAN, ACP, PHE	
7	Boxer	24.2	74	Craniotomy	DEX CRI, MET	MAN, ACP, SEV	
8	Cross breed	27.6	142	Adrenalectomy	Alfentanil CRI	SEV	
9	Labrador	23	128	Adrenalectomy	MET		
10	Stabyhoun	26	106	Craniotomy	DEX CRI, MET, PAR	MAN, ACP, PHE	
11	Cross breed	45.4	84	Craniotomy	MET	MAN, PHE	
12	German Shepherd	32.5	147	Craniotomy	MET, PAR	MAN, ACP, PHE	
13	Husky cross	33	125	Adrenalectomy	Epidural block (morphine + I-bupivacaine),	ACP, SEV, gelatins, phenoxybenzamine	
14	Labrador	34.1	109	Adrenalectomy	Alfentanil and LID CRI	ISO, gelatins	
15	Labrador	28.2	82	Craniotomy	DEX CRI, MET, PAR	MAN, ACP, PHE, furosemide	
16	Border Terrier	8.2	180	Cholecystectomy (adrenal mass)	Epidural block (morphine + l-bupivacaine)		
17	Staffordshire Bull Terrier	21.4	144	Craniotomy	DEX CRI	MAN	
18	Border Collie	23.8	150	Liver lobectomy	Epidural block (morphine + l-bupivacaine), MET, firocoxib		
19	Flat-coated Retriever	45	84	Gastric dilatation and volvulus	LID CRI, MET, PAR		
20	Bloodhound	50	31	Trauma management	MET CRI, meloxicam		

DEX Dexmedetomidine, CRI Constant rate infusion, ACP Acepromazine, MAN Mannitol, SEV Sevoflurane, ISO Isoflurane, PRO Propofol, MET Methadone, PAR Paracetamol, PHE Phenobarbital, LID Lidocaine

the infusion during the surgical procedure and recovery. Median infusion duration was 463 (60-2120)

minutes.

The animals in which labetalol was infused intraoperatively were anaesthetized with isoflurane (1/6, mean end-tidal concentration 1.2%), sevoflurane (3/6, 2.2  $\pm$  0.24%), or propofol (2/6, 16.9  $\pm$  1.1 mg/kg/h).

Systolic arterial pressure decrease was significant at all time point compared to T0; reduction of MAP was not significant 15 min after the infusion started, while it was at T2, T3 and T4. Diastolic arterial pressure reduction was significant at all time points. The effect of labetalol treatment on HR was not significant (p = 0.2454) (Fig. 2). Results are reported in Table 2.

In 6/20 dogs (30%) labetalol infusion rate was halved once, in 4 (20%) twice, in 3 (15%) three times, and 4 and 5 steps reductions were made in one case each; in the

remaining cases, infusion rate was kept constant. Maximum and minimum median infusion rates were 2.0 (0.5–3.6) and 0.8 (0.1-2.0) mg/kg/h respectively.

Ten (50%) dogs received acepromazine IV before and/ or during the infusion (mean dose  $9.2 \pm 3.7 \text{ mcg/kg}$ ), and in 5 cases the drug was administered prior to labetalol in the attempt to control ABP. Maximum MAP decrease was 27.5 (10–90) and 35 (14–55) mmHg in labetalol treated dogs who received acepromazine and those who did not, respectively. The difference was not significant (p = 0.735).

# Discussion

This retrospective study documents the efficacy of labetalol infusion as treatment for naturally occurring acute hypertension in dogs, during and after surgery.

Perioperative hypertension is much less common than hypotension, but its consequences can be severe and its

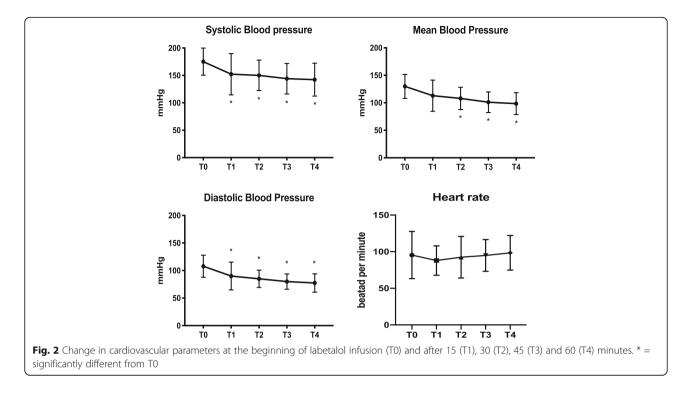

treatment challenging, in particular when the cause is not nociception. No general consensus or guidelines exists about the definition or thresholds of perioperative hypertension in veterinary medicine, but it is generally accepted to try to maintain blood pressure within the range of autoregulation (MAP between 60 mmHg and 140 mmHg) [23].

In human medicine hypertension is associated with worse surgical outcome, increased risk of myocardial ischemia, cerebrovascular accidents, bleeding, increased duration of hospitalization, and pulmonary oedema in presence of cardiac disease [24, 25]. For these reasons, treatment is recommended when elevation of ABP is greater than 20% compared to baseline [26]. In the acute

 Table 2
 Effect of labetalol infusion on cardiovascular

 parameters, reported as mean (± SD)

· ·					
	TO	T1	T2	Т3	T4
SAP	175 (±25)	152 (±38)	150 (±28)	144 (±28)	142 (±30)
	p=0.0019	p=0.0041	p=0.0079	p = 0.0009	p = 0.0002
MAP	130 (±22)	113 (±28)	108 (±20)	101 (±19)	98 (±20)
	p=0.0001	p=0.0519	p=0.0048	p=0.0004	p < 0.0001
DAP	108 (±20)	90 (±25)	85 (±16)	80 (±14)	77 (±17)
	p < 0.0001	p=0.0263	p=0.0017	p < 0.0001	p < 0.0001
HR	95 (±35) p=0.2454	88 (±20)	93 (±28)	95 (±22)	98 (±24)

Thep value in the first column indicates the overall ANOVA p value, while the p values reported under the other columns indicate the post hoc p values in comparison with TO. SAP Systolic arterial pressure, *MAP* Mean arterial pressure, *DAP* Diastolic arterial pressure, *HR* Heart rate, *TO* Beginning of the labetalol infusion; T1, T2, T3, T4: 15, 30, 45 and 60 min after the start of the infusion, respectively

setting, the treatment goal is to rapidly decrease blood pressure by no more than 25% [27], considering also the nature of the surgery, patients' comorbidities, and risks of treatment.

The ideal agent for treatment of hypertensive emergencies should be rapid acting, predictable, easily titrated, safe and inexpensive. Intravenous infusions of antihypertensive medications present the advantage of a rapid effect, with controlled and steady lowering of blood pressure, with rapid cessation upon discontinuation of infusion [26]. When treating hypertension, it is important to rule out causes such as nociception, light plane of anaesthesia, iatrogenic causes (drugs administration, intravascular volume overload from excessive intraoperative fluid therapy), hypercarbia, and hypoxemia [28]. Nociception was considered to be unlikely as a possible cause of hypertension in the cases considered in this study prior to starting labetalol infusion, because the increases in HR and respiratory rate (during anaesthesia fighting the ventilator) that frequently accompany the higher blood pressure were not seen, and therapeutic doses of analgesics were administered. Intraoperative monitoring (expired anaesthetic agent, clinical assessment of depth of anaesthesia, capnography, pulse oximetry) were also routinely used to rule out other possible causes of hypertension. Although subjective sensitivity cannot be ruled out, the rate of fluid therapy  $(3.4 \pm$ 1.5 ml/kg/h) was provided according to one of the current guidelines [29], making fluid overload extremely unlikely.

Heart rate was only slightly and not significantly (p = 0.2454) increased during labetalol therapy, as expected from its reversible antagonism activity at both  $\alpha$ - and  $\beta$ - adrenoceptor [30]. This is in agreement with studies in humans and experimental dogs [3, 9, 20], and it is a considerable advantage, as compensatory tachycardia can delay the antihypertensive effect and increase myocardial oxygen consumption [31].

Sixty percent of the cases enrolled in our study underwent craniotomy to remove an intracranial mass; in accordance with both human and veterinary reports, this is the most frequent perioperative scenario in which treatment of hypertension is likely required [13, 14]. Hypertension, arbitrarily defined as  $SAP \ge 190 \text{ mmHg and/or}$ DAP 100 mmHg on 2 consecutive readings [32], significantly increases morbidity after this type of procedure as it is considered to predispose to intracranial haemorrhage, although a causative effect has not been fully demonstrated [15]. An acute increase in blood pressure may also damage the blood brain barrier and increase cerebrovascular permeability, predisposing to cerebral oedema [33, 34]. In an animal model, labetalol was effective in decreasing acute intracranial haemorrhage after ischemic stroke without significant systemic hypotension [35]. The effect of labetalol on cerebral blood flow is insignificant and autoregulation is preserved; the  $\alpha$ -blocking action may prevent the sympathetic vasoconstriction of larger cerebral arteries that can compromise blood flow during a fall in blood pressure [36, 37]. Vasoconstriction of small arterioles represents a protective mechanism against overperfusion during hypertension, and vasodilation without concomitant reduction in blood pressure can contribute to worsen brain injury [38].

Hypertension after craniotomy was experienced mainly in the early postoperative period in this study; this is a complication frequently reported in humans after craniotomy [12]. It often begins 10–20 min after surgery and may last up to 4 h and, despite the cause not being well understood, it is thought to be related to increased sympathetic tone and vasoactive substances release [39]. Labetalol has been demonstrated to be effective in reducing post-craniotomy emergence hypertension, causing effective reduction in blood pressure without affecting cerebral blood flow autoregulation [40, 41]. Its action is quick after bolus administration, with onset of action of 10-20 s and peak effect after 5 min [42]. Since intravenous labetalol does not produce a significant reduction in cerebral blood flow and it is easily titrated to effect, it may be the anti-hypertensive treatment of choice in patients who also have cerebrovascular disease, considering also the fact that it does not directly affect intracranial pressure [21, 40].

In the cases examined, ABP reduction was gradual, smooth and controlled, with no undesired brisk falls and no transient hypotension, in agreement with results in humans after craniotomy, where labetalol had a predictable positive effect on haemodynamic, the stability of which is paramount in situations where cerebral flow autoregulation may be impaired [41].

Although the number of dogs was small, partly because of the low incidence of pheochromocytoma in dogs, labetalol was also effective in controlling acute hypertension during adrenalectomy in 4/5 cases, while in another one the effect was not deemed satisfactory. Surgical resection of pheochromocytomas carries a high risk of cardiovascular instability, with marked acute increases in ABP and HR due to secretion of catecholamines during induction of anaesthesia and tumour manipulation [43]. The aims of perioperative management are to prevent an acute hypertensive crisis in the operating room and then to minimize catecholamineinduced haemodynamic changes during anaesthesia and surgery. Calcium channel blockers, adrenergic receptors antagonist and magnesium sulfate are commonly used to prevent rapid changes of ABP [44]. Case reports describe the satisfactory use of labetalol before, during and after surgery in humans, with rapid and dose-related fall in blood pressure without reflex tachycardia and without significant reduction in heart rate [45, 46].

One of the dogs with pheochromocytoma presented a marked increase in SAP, MAP and DAP at the first measurement after labetalol infusion started (T1), then the parameters gradually decreased over time; in other two an initial decrease was noticed, then the pressure increased (T2) before decreasing again. A paradoxical hypertensive effect of labetalol has been reported in patients with pheochromocytoma. It has been suggested that the weak  $\alpha$ -blockade may trigger a paradoxical increase of vascular resistance following  $\beta$ -blockade [47, 48]. For this reason, despite many successful reports of its use in this setting, the use of labetalol as a sole agent may not be the best option in treating intraoperative hypertension associated with pheochromocytoma in humans [49]. It remains to be established whether administration of long acting  $\alpha$ -adrenoceptor blockers before surgery, commonly used to prepare dogs to pheochromocytoma removal, may reduce the risk of this event.

Acepromazine was administered in 10 (50%) patients at variable dose between 5 and 16 mcg/kg; in 5 dogs it was administered as first line treatment to control hypertension, in 4 dogs during labetalol infusion, and 1 dog received it in premedication. Interestingly this drug did not appear to have a significant effect on ABP control strategy. Acepromazine decreases blood pressure blocking vascular  $\alpha$ -adrenergic receptors, with consequent vasodilation and decrease in systemic vascular resistance, making it unpopular for the management of unstable patients or those at increased anaesthetic risk [50]. Acepromazine in premedication impacts the vasopressor response of dogs to isoflurane, making them more likely to become hypotensive during anaesthesia, and it may interfere with treatments aimed at restoring normotension [51]. Despite this important side effects, it was never effective in controlling hypertension in our cases. The block of  $\alpha_1$  receptor alone is probably not potent enough to control the effect of catecholamine release in these cases, or a higher dose may be needed to achieve the desired effect.

The main limitation of this study is its retrospective nature. Intra and postoperative pharmacological managements were not standardized, although type and dose of anaesthetic and vasoactive agents were similar between cases, and this may have influenced the response of the patients to labetalol. Labetalol dose was not standardized; therefore, it is not possible to characterise a dose-effect relationship, yet we have provided a dosing range that may be helpful when treating hypertension. The blood pressure value at which labetalol was started was also decided by the attending anaesthetist and is possible that response to treatment may also depend on severity of hypertension; higher values may take longer to improve, and the 60 min timeframe considered can be insufficient for a satisfactory drug effect. Patients in this study received a number of medications potentially affecting ABP, such as acepromazine, dexmedetomidine, steroids and mannitol, and it is possible that different results may have been obtained with the use of labetalol alone. On the other hand, the fact that labetalol effect was consistent and predictable across such a variety of conditions and concurrent medications, both in awake and anaesthetized dogs is remarkable and highly indicative of the titrability and efficacy of this drug in dogs. A prospective study is however warranted to further confirm our preliminary results.

# Conclusions

Labetalol was effective in decreasing ABP in dogs experiencing acute intra or postoperative hypertension. Furthermore, prospective studies are needed to better elucidate the potential role of labetalol in the treatment of hypertension.

## Abbreviations

ABP: Arterial blood pressure; SAP: Systolic arterial pressure; MAP: Mean arterial pressure; DAP: Diastolic arterial pressure; HR: Heart rate

### Acknowledgements

Not applicable.

# Authors' contributions

FZ: data collection, writing of the manuscript; FC: study design, statistical analysis of data, electronic art design, critical revision of the manuscript; CDG: critical revision of the manuscript. All authors approved the final manuscript for publication

# Funding

No third parts or funding was received in connection with this study.

### Ethics approval and consent to participate

Not applicable, retrospective records review.

#### Consent for publication

Not applicable.

#### Availability of data and materials

The datasets generated and/or analysed during the current study are not publicly available due but are available from the corresponding author upon request.

### **Competing interests**

The authors declare that they have no competing interests.

# Received: 29 January 2020 Accepted: 13 July 2020 Published online: 24 July 2020

## References

- 1. Collier JG, Dawnay NAH, Nachev CH, Robinson BF. Clinical investigation of an antagonist at  $\alpha$  and  $\beta$  adrenoceptors AH 5158. Br J Pharmac. 1972;44: 286–93.
- Farmer JB, Kennedy I, Levy GP, Marshall RJ. Pharmacology of AH 5158; a drug which blocks both α- and β-adrenoceptors. Br J Pharmacology. 1972; 45:660–75.
- Mehta J, Cohn JN. Hemodynamic effects of labetalol, an alpha and beta adrenergic blocking agent, in hypertensive subjects. Circulation. 1977;55: 370–5.
- Richards DA, Prichard BNC. Clinical pharmacology of labetalol. Br J Clin Pharmac. 1979;8:89–93.
- 5. Richards DA, Tuckman J, Prichard PNC. Assessment of  $\alpha$  and  $\beta$  adrenoceptor blocking actions of labetalol. Br J Clin Pharmacol. 1976;3: 849–55.
- Dage RC, Hsieh CP. Direct vasodilation by labetalol in anaesthetized dogs. Br J Pharmac. 1980;70:287–93.
- Brittain RT, Drew GM, Levy GP. The α- and β- adrenoceptor blocking potencies of labetalol and its individual stereoisomers in anaesthetized dogs and in isolated tissues. Br J Pharmac. 1982;77:105–14.
- Riva E, Mennini T, Latini R. The α- and β-adrenoceptor blocking activities of labetalol and its RR-SR (50: 50) stereoisomers. Br J Pharmacol. 1991;104:823–8.
- Prichard BNC, Richards DA. Comparison of labetalol with other antihypertensive drugs. Br J Clin Pharmacol. 1982;13:415–475.
- Stern N, Teicher A, Rosenthal T. The treatment of hypertension by labetalol, a new alpha- and beta-adrenoreceptor blocking agent. Clin Cardiol. 1982;5: 125–30.
- 11. Lebel M, Langlois S, Belleau LJ, Grose JH. Labetalol infusion in hypertensive emergencies. Clin Pharmacol Ther. 1985;37:615–8.
- Magni G, La Rosa I, Gimignani S, Melillo G, Imperiale C, Rosa G. Early postoperative complications after intracranial surgery. J Neurosurg Anesthesiol. 2007;19(4):229–34.
- Marquez Grados F, Vettorato E, Corletto F. Sevoflurane with opioid or dexmedetomidine infusions in dogs undergoing intracranial surgery: a retrospective observational study. J Vet Sci. 2020;21(1):e8.
- Rabelo NN, Silveira Filho LJ, Santos dos Passos G, Araujo Dias Junior LA, Pereira CU, Araujo Dias LA, Figueiredo EG. Acute arterial hypertension in patients undergoing neurosurgery. Arq Bras Neurocir. 2016;35(4):296–303.
- Olsen KS, Pedersen CB, Madsen JB, Ravn LI, Schifter S. Vasoactive modulators during and after craniotomy: relation to postoperative hypertension. J Neurosurg Anesthesiol. 2002 Jul;14(3):171–9.
- Basali A, Mascha EJ, Kalfas I, Schubert A. Relation between perioperative hypertension and intracranial hemorrhage after craniotomy. Anesthesiology. 2000;93:48–54.

- 17. Ramakrishna H. Pheochromocytoma resection: current concepts in anesthetic management. J Anaesthesiol Clin Pharmacol. 2015;31(3):317–23.
- Barrera JS, Bernard F, Ehrhart EJ, Withrow SJ, Monnet E. Evaluation of risk factors for outcome associated with adrenal gland tumors with or without invasion of the caudal vena cava and treated via adrenalectomy in dogs: 86 cases (1993–2009). J Am Vet Med Assoc. 2013;242(12):1715–21.
- Herrera MA, Mehl ML, Kass PH, Pascoe PJ, Feldman EC, Nelson RW. Predictive factors and the effect of phenoxybenzamine on outcome in dogs undergoing adrenalectomy for pheochromocytoma. J Vet Intern Med. 2008; 22:1333–9.
- Gustafson C, Ahlgren I, Aronsen K-F, Rosberg B. Haemodynamic effects of labetalol-induced hypotension in the anaesthetized dog. Br J Anaesth. 1981; 53:585–90.
- Van Aken H, Puchstein C, Schweppe ML, Heinecke A. Effect of labetalol on intracranial pressure in dogs with and without intracranial hypertension. Acta anaesthesiol Scand. 1982;26:615–19.
- Reid J, Nolan AM, Hughes JML, Lascelles D, Pawson P, Scott EM. Development of the short-form Glasgow Composite Measure Pain Scale (CMPS-SF) and derivation of an analgesic intervention score. Anim Welf. 2007;16(S):97–104.
- Chambers D, Huang C, Matthews G. Arterial system. In: Chambers D, Huang C, Matthews G, editors. Basic physiology for anaesthetists, 2nd ed. Cambridge University Press; 2019. pp. 148–54.
- 24. Samson RH. Periprocedural hypertension: current concepts in management for the vascular surgeon. Vasc Endovasc Sur. 2004;38(4):361–6.
- Reich DL, Bennett-Guerrero E, Bodian CA, Hossain S, Winfree W, Krol M. Intraoperative tachycardia and hypertension are independently associated with adverse outcome in noncardiac surgery of long duration. Anesth Analg. 2002;95:273–7.
- Varon J, Marik PE. Perioperative hypertension management. Vasc Health Risk Manag. 2008;4(3):615–27.
- Chobanian AV, Bakris GL, Black HR, Cushman WC, Green LA, Izzo JL Jr, Jones DW, Materson BJ, Oparil S, Wright JT Jr, Roccella EJ, National High Blood Pressure Education Program Coordinating Committee. The seventh report of the joint national committee on prevention, detection, evaluation, and treatment of high blood pressure: the JNC 7 report. JAMA. 2003;289(19): 2560–72.
- Paix AD, Runciman WB, Horan BF, Chapman MJ, Currie M. Crisis management during anaesthesia: hypertension. Qual Saf Health Care. 2005; 14:12–8.
- Davis H, Jensen T, Johnson A, Knowles, Meyer R, Rucinsky R, Shafford H. 2013 AAHA/AAFP fluid therapy guidelines for dogs and cats. J Am Anim Hosp Assoc. 2013;49:149–59.
- White CB, Udwadia BP. Beta-adrenoceptors on the human dorsal hand vein and the effects of propranolol and practolol on venous sensitivity to noradrenaline. Br J Clin Pharmacol. 1975;2:99–105.
- Kedem J, Sonn J, Scheinowitz M, Weiss HR. Relationship between local oxygen consumption and local and external cardiac work: effect of tachycardia. Cardiovasc Res. 1989;23(12):1043–52.
- Goldberg ME, Larijani GE. Perioperative hypertension. Pharmacotherapy. 1998;18:911–4.
- Forster A, Van Horn K, Marshall LF, Shapiro HM. Anesthetic effects on bloodbrain barrier function during acute arterial hypertension. Anesthesiology. 1978;49(1):26–30.
- MacKenzie ET, Strandgaard S, Graham DI, Jones JV, Harper AM, Farrar JK. Effects of acutely induced hypertension in cats on pial arteriolar caliber, local cerebral blood flow, and the blood-brain barrier. Circ Res. 1976;39(1):33–41.
- Fagan SC, Bowes MP, Lyden PD, Zivin JA. Acute hypertension promotes hemorrhagic transformation in a rabbit embolic stroke model: effect of labetalol. Exp Neurol. 1998;150(1):153–8.
- Pearson RM, Griffith DNM, Woollard M, James IM, Havard CWH. Comparison of effects on cerebral blood flow of rapid reduction in systemic arterial pressure by diazoxide and labetalol in hypertensive patients: preliminary findings. Br J Clin Pharmacol. 1979;8(2):1955–1985.
- Olsen KS, Svendsen LB, Larsen FS, Paulson OB. Effect of labetalol on cerebral blood flow, oxygen metabolism and autoregulation in healthy humans. Br J Anaesth. 1995;75:51–4.
- Belfort MA, Tooke-Miller C, Allen JC Jr, Dizon-Townson D, Varner MA. Labetalol decreases cerebral perfusion pressures without negatively affecting cerebral blood flow in hypertensive gravidas. Hypertens Pregnancy. 2002;21(3):185–97.

- Olsen KS, Pedersen CB, Madsen JB, Ravn LI, Schifter S. Vasoactive modulators during and after craniotomy: relation to postoperative hypertension. J Neurosurg Anesthesiol. 2002;14(3):171–9.
- Puchstein C, Van Aken H, Hidding J, Anger C, Lawin P. Treatment of hypertension with labetalol in neurosurgical practice. Influence of labetalol on cerebral perfusion pressure in dogs without and with intracranial mass lesions. Acta Neurochir (Wien). 1983;67:283–90.
- Dubois M, Caputy A, MacCosbe P, Lea D, Duma C. Cerebral blood flow measurements during blood pressure control with intravenous labetalol following craniotomy. J Neurosurg Anesthesiol. 1992;4(3):176–81.
- 42. Kross RA, Ferri E, Leung D, Pratila M, Broad C, Veronesi M, Melendez JA. A Comparative study between a calcium channel blocker (Nicardipine) and a combined  $\alpha$   $\beta$ -blocker (Labetalol) for the control of emergence hypertension during craniotomy for tumor surgery. Anesth Analg. 2000; 91(4):904–9.
- Bruynzeel H, Feelders RA, Groenland THN, van den Meiracker AH, van Eijck CHJ, Lange JF, de Herder WW, Kazemier G. Risk factors for hemodynamic instability during surgery for pheochromocytoma. J Clin Endocrinol Metab. 2010;95(2):678–85.
- 44. Connor D, Boumphrey S. Perioperative care of phaeochromocytoma. BJA Educ. 2016;16(5):153–8.
- 45. Kaufman L. Use of labetalol during hypotensive anaesthesia and in the management of pheochromocytoma. Br J Clin Pharmac. 1979;8:2295–2325.
- 46. Van Hasselt G, MacKenzie I, Edwards JC. Use of vecuronium and labetalol in patients with phaeochromocytoma. Anaesthesia. 1984;39(9):942–3.
- Chung PC, Li AH, Lin CC, Yang MW. Elevated vascular resistance after labetalol during resection of a pheochromocytoma (Brief report). Can J Anesth. 2002;49(2):148–50.
- Briggs RS, Birtwell AJ, Pohl JE. Hypertensive response to labetalol in phaeochromocytoma. Lancet. 1978;1(8072):1045–6.
- Pacak K. Preoperative management of the pheochromocytoma patient. J Clin Endocrinol Metab. 2007;92(11):4069–79.
- Monteiro ER, Coelho K, Bressan TF, Simoes CR, Monteiro BS. Effects of acepromazine-morphine and acepromazine-methadone premedication on the minimum alveolar concentration of isoflurane in dogs. Vet Anaesth Analg. 2016;43(1):27–4.
- Sinclair MD, Dyson DH. The impact of acepromazine on the efficacy of crystalloid, dextran or ephedrine treatment in hypotensive dogs under isoflurane anesthesia. Vet Anaesth Analg. 2012;39:563–73.

# **Publisher's Note**

Springer Nature remains neutral with regard to jurisdictional claims in published maps and institutional affiliations.

### Ready to submit your research? Choose BMC and benefit from:

- fast, convenient online submission
- thorough peer review by experienced researchers in your field
- rapid publication on acceptance
- support for research data, including large and complex data types
- gold Open Access which fosters wider collaboration and increased citations
- maximum visibility for your research: over 100M website views per year

### At BMC, research is always in progress.

Learn more biomedcentral.com/submissions

