

Atypical facial pustular folliculitis by *Klebsiella pneumoniae*: a case report

Mario Valenti,^{1,2} Andrea Cortese,^{1,2} Paola Facheris,^{1,2} Francesco Sacrini,² Alessandra Narcisi,² Antonio Costanzo,^{1,2} Luca Mancini²

¹Department of Biomedical Sciences, Humanitas University, Pieve Emanuele (MI); ²Dermatology Unit, IRCCS Humanitas Research Hospital, Rozzano (MI), Italy

Abstract

Rarely, the gram-negative bacteria *Klebsiella pneumoniae* causes skin infections that are frequently challenging to identify. We present a case of an atypical presentation of this specific disease in terms of its site, lack of risk factors, and length of illness.

Correspondence: Mario Valenti, Department of Biomedical Sciences, Humanitas University, Pieve Emanuele (MI), Italy. E-mail: mario.valenti@hunimed.eu

Key words: Klebsiella pneumoniae; pustular folliculitis; facial dermatitis.

Conflict of interest: MV has been a consultant and/or speaker for Sanofi, Leo Pharma, Eli Lilly, Boehringer; AN has served on advisory boards, received honoraria for lectures and research grants from Almirall, Abbvie, Leo Pharma, Celgene, Eli Lilly, Jannsen, Novartis, Sanofi-Genzyme, Amgen and Boehringer Ingelheim; AC has served on advisory boards, member, consultant and has received fees and speaker's honoraria or has participated in clinical trials for Abbvie, Almirall, Biogen, Leo Pharma, Lilly, Janssen, Novartis, Pfizer, Sanofi-Genzyme and UCB-Pharma. The other authors declare no potential conflict of interest.

Funding: none.

Availability of data and materials: data and materials are available from the corresponding author upon request.

Consent for publication: the patient gave his consent for the publication of this article and any accompanying images.

Received: 3 May 2023. Accepted: 1 July 2023.

This work is licensed under a Creative Commons Attribution-NonCommercial 4.0 International License (CC BY-NC 4.0).

©Copyright: the Author(s), 2023 Licensee PAGEPress, Italy Dermatology Reports 2024; 16:9720 doi:10.4081/dr.2023.9720

Publisher's note: all claims expressed in this article are solely those of the authors and do not necessarily represent those of their affiliated organizations, or those of the publisher, the editors and the reviewers. Any product that may be evaluated in this article or claim that may be made by its manufacturer is not guaranteed or endorsed by the publisher.

Introduction

The primary source of transmission for *Klebsiella pneumoniae* (KP) is the human population, and the carrier rates of KP in the community range from one to six percent in the nasopharynx. Klebsiella species are only rarely carried on the skin. An atypical presentation of this disease is presented in this study. The atypical presentation is characterized by the absence of risk factors, the length of illness, and the location of the infection.

Case Report

A 68-year-old male patient from Ethiopia working as a green-grocer at a public outdoor market came to our attention for a 5-year history of facial dermatitis with an exacerbation that occurred in the last year. There were no comorbidities and past medical history was negative. The patient's general conditions were good and he did not refer any other symptoms such as diarrhea, fever or headache. Furthermore, blood count, creatinine, transaminases, alkaline phosphatase, gamma-glutamyltransferase, lipids profile and glucose were all in the normal ranges. The patient had already been treated during the previous year with topical and oral metronidazole in the suspicion of acne rosacea, but with only partial and temporary benefit. Differential diagnoses also included drug eruption, but this hypothesis was ruled out since the patient did not report the use of any drug in the recent past.

Physical examination showed multiple nodules, pustules and crusts diffuse to the forehead, nose, cheeks and chin (Figure 1). Based on the clinical presentation, we suspected a pustular folliculitis and we started a 3-weeks cycle of antiseptic therapy with topical benzalkonium chloride solution and sulfur-salicylic cream, combined with an empiric topical antibiotic therapy with gentamycin cream that partially reduced the number of crusts. Considering the incomplete resolution, we performed a 5 mm punch skin biopsy from the left cheek.

The histological exam showed a mixed perifollicular and intrafollicular inflammatory infiltrate, rich in granulocytes, and with pustules formation. A moderate number of eosinophils and foci of dermal necrosis with slight fibrosis were present. No granuloma formation was reported. Diffused bacterial colonies and demodex folliculorum were present. The histological findings were consistent with the pustular folliculitis hypothesis. Cultural examination performed from a skin biopsy specimen turned positive for KP, a gram-negative bacterium that usually affects the lungs. The antibiogram revealed a susceptibility to the combination of amoxicillin and clavulanic acid, thus we decided to introduce an oral therapy with a dose of 875/125 mg bid.

After one week, there was a partial clinical improvement and, in consideration of a susceptibility of the bacterium also to gen-



tamycin assessed though a second swab, we associated gentamycin cream 0.1% bid for another week. After one week of this combined antibiotic therapy, we reached an almost complete clinical resolution (Figure 2). Serum creatinine was measured weekly during the course of the treatment, revealing no alterations of renal function. After three months, the patient came back to our institute for a follow up visit. The physical examination did not show any recrudescence of the clinics.

Discussion

Humans are the primary reservoir for KP and carrier rates of KP in the community range from 1 to 6 percent in the nasopharynx; Klebsiella species are rarely carried on the skin. 1 Cutaneous infections caused by KP are reported mostly in individuals with impaired host defenses (e.g., diabetes mellitus, alcoholism, malignancy, hepatobiliary disease, chronic obstructive pulmonary disease, glucocorticoid therapy, and renal failure).^{2,3} In these cases, KP can cause very severe necrotizing fasciitis (NF), a life-threatening condition that is more diffused in some Asiatic countries.4 NFs caused by KP often lead to limbs amputation or to a septic status with 60% of mortality rate. An emerging public health problem is related to the recent diffusion of multidrug-resistant KP's strains with increasing difficulties in managing the pulmonary, urinary tract or skin infections caused by this pathogen.⁵ In literature, there are only few data on possible professional exposures as risk factors for this infection, as illustrated by a report of food handlers who developed KP central nervous system infections.6

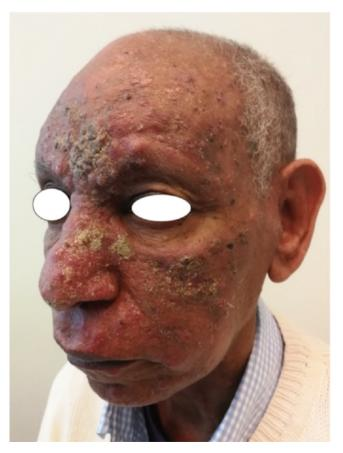

Figure 1. Clinical presentation with multiple nodules, pustules and crusts widespread at forehead, nose, cheeks and chin.

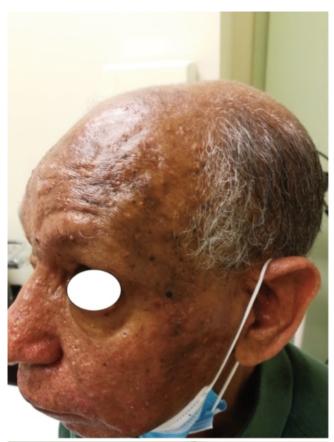

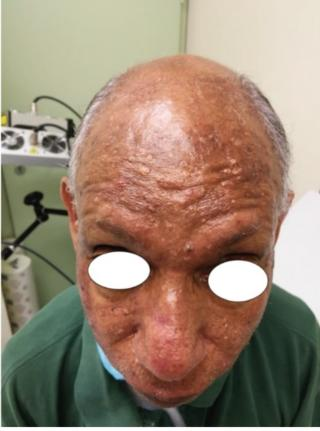

Figure 2. Subtotal clinical resolution after one week of combined topical and systemic antibiotic therapy.





Conclusions

Our case is peculiar because of the atypical localization of the infection, the long duration of the disease and the total lack of predisposing conditions. It can be considered an unusual facial pustular folliculitis caused by KP. We believe it is important to share this rare presentation and treatment of a KP cutaneous infection, in order to improve the diagnostic abilities and the management of this uncommon etiological agent of skin infectious disease.

References

- Podschun R, Ullmann U. Klebsiella spp. as nosocomial pathogens: epidemiology, taxonomy, typing methods, and pathogenicity factors. Clin Microbiol Rev 1998;11:589-603.
- 2. Hu T, Wang M, Chen W, et al. The clinical characteristic and

- outcome of skin and soft tissue infection in immunosuppressive patients with nephrotic syndrome. Clin Exp Nephrol 2020.
- Kim HS, Chang YJ, Chung CH. Klebsiella pneumoniae necrotizing fasciitis on the upper lip in a patient with uncontrolled diabetes. Arch Craniofac Surg 2020;21:127-31.
- Rahim GR, Gupta N, Maheshwari P, Singh MP. Monomicrobial Klebsiella pneumoniae necrotizing fasciitis: an emerging life-threatening entity. Clin Microbiol Infect 2019;25:316-23.
- 5. Bassetti M, Righi E, Carnelutti A, et al. Multidrug-resistant Klebsiella pneumoniae: challenges for treatment, prevention and infection control. Expert Rev Anti Infect Ther 2018;16:749-61.
- 6. Habib AG, Tambyah PA. Community-acquired Klebsiella pneumoniae central nervous system infections in adults in Singapore. Eur J Clin Microbiol Infect Dis 2003;22:486-8.

