#### **CASE REPORT**



# Expanding the etiologic spectrum of spastic ataxia syndrome: chronic infection with human T lymphotropic virus type 1

Karolina af Edhom<sup>1</sup> · Christer Lidman<sup>2</sup> · Tobias Granberg<sup>3,4</sup> · Graham P. Taylor<sup>5</sup> · Martin Paucar<sup>4,6</sup>

Received: 12 July 2020 / Revised: 8 November 2020 / Accepted: 2 December 2020 © The Author(s) 2021

#### Abstract

Human T-lymphotropic virus type-1 (HTLV-1) is a neglected infection most often associated with an indolent process. However, a subset of HTLV-1 seropositive patients face the risk to develop life-threatening T-cell lymphoma/leukemia, or the highly disabling and incurable HTLV1-associated myelopathy/tropical spastic paraparesis (HAM/TSP). Over the years, other complications to HTLV-1 have been proposed and debated intensely. One of these, although rare, associations include cerebellar ataxia occurring most often in Japanese patients with manifest HAM/TSP. Here we present a HTLV-1 seropositive patient from the Middle East featuring a slowly progressive cerebellar syndrome with cerebellar atrophy but not evidence of spastic paraparesis. In addition, this patient suffered from autoimmune conditions such as Sjögren's syndrome and vitiligo which are putatively associated with HTLV-1.

Keywords Ataxia · HTLV-1 · Proviral load

Infection with human T cell lymphotropic virus type 1 (HTLV-1) is in most cases indolent; however, some patients develop adult T cell leukemia, associated with poor prognosis, or the

 Martin Paucar martin.paucar-arce@sll.se
Karolina af Edhom karolina.afedholm-arvidsson@sll.se

Christer Lidman christer.lidman@ki.se

Tobias Granberg tobias.granberg@ki.se

Graham P. Taylor g.p.taylor@imperial.ac.uk

- <sup>1</sup> Department of Neurology, Danderyd's Hospital, Stockholm, Sweden
- <sup>2</sup> Department of Infectious Diseases, Karolinska University Hospital, Stockholm, Sweden
- <sup>3</sup> Department of Neuroradiology, Karolinska University Hospital, Stockholm, Sweden
- <sup>4</sup> Department of Clinical Neuroscience, Karolinska Institutet, Stockholm, Sweden
- <sup>5</sup> Section of Virology, Department of Infectious Disease Imperial College London, London, UK
- <sup>6</sup> Department of Neurology, Karolinska University Hospital, Stockholm, Sweden

highly disabling and incurable HTLV-1-associated myelopathy/tropical spastic paraparesis (HAM/TSP) (Verdonck et al. 2007; Cooper et al. 2009). HTLV-1 is an endemic infection in Southern Japan, Iran, South America, the Caribbean basin, West Africa, and among aborigines in Australia (Verdonck et al. 2007). There are no established biomarkers to predict complications in HTLV-1; however, the percentage of peripheral blood mononuclear cells (PBMCs) harboring the provirus, called proviral load (PVL), and beta-2 microglobulin (\u03b2M) in serum are surrogate biomarkers. Associations with neurological syndromes other than HAM/TSP have been claimed, including neuropathy, motor neuron disease (Araujo et al. 2019), as well as cerebellar ataxia (Iwasaki 1990; Kira et al. 1993; Gracia et al. 1995; e-1 to e-6). In the majority of reported cases, ataxia occurred in Japanese patients with HAM/TSP (Iwasaki 1990; Iwanaga 1993; Kira et al. 1993; e1, e-2, e-4, e-6). Here, we present an Iranian HTLV-1 positive patient with a cerebellar syndrome, elevated B2M in serum, and elevated neopterin and CXCL10 in cerebrospinal fluid (CSF).

## **Case presentation**

Written consent was obtained for this case report, approved by the Ethics Committee in Stockholm. A 68-year-old woman from Mashhad, Iran, was referred for a progressive

movement disorder. Onset of neurological symptoms was at age 59, 6 years before HTLV-1 infection was diagnosed as a result of contact tracing. The patient reported insidious onset of gait difficulties, obstipation, and urinary urgency. During follow-up, falls started to occur motivating the use of a walker. Her comorbidities consisted of hypertension, fibromyalgia, right shoulder impingement, asthma, Sjögren's syndrome, vitiligo, tremor, and a history of surgery for ileus. Examination at age 62 revealed postural and action hand tremor, dysmetria, axial difficulties, and inability to perform tandem gait. The patient had brisk patellar reflexes (3+), normal Achilles reflexes, and absence of Babinski's sign. In addition, her muscle tone, strength, and sensation to touch and pin prick were normal. Vibration sense in her malleoli and proprioception were impaired with subsequent abnormal Romberg's test; the retropulsion test was normal. Her altering hand movements were irregular; bradykinesia was absent. The patient also displayed hypermetric saccades. Her Scale for the Assessment and Rating of Ataxia score rose from 7.5 to 9.5 and Instituto de Pesquisa Clinica Evandro Chagas HAM disability scale, from 8 to 10, over 5 years.

Neuroimaging demonstrated cerebellar atrophy (Fig. 1) but not evidence of widespread white matter abnormalities (WMA); lumbar spondylosis was evident, but there were no abnormalities in the spinal cord. Electromyography, electroneurography, sensory (SEP), and motor-evoked potentials (MEP) were normal except for incidental carpal tunnel syndrome.

The most common genetic ataxias, syphilis, Lyme's and Whipple's disease, and autoimmune ataxias were ruled out (Supplementary document). Thus, onconeuronal antibodies, antibodies for celiac disease, and against GAD were absent. PVL in blood was initially 0.54% and 1.4% when repeated whereas serum  $\beta$ 2M increased from 2.5 to 4.4 mg/L (ref < 2.0) over 4 years. In the CSF, white cell count, albumin concentration, and neurofilament light protein (NfL) concentration were normal, with no malignant cells, protein 14-3-3 or oligoclonal bands. However, CSF PVL (4 HTLV DNA copies/15 cells), neopterin 3.7 pg/mL (reference 2–3 pg/mL), and CXCL10 249.1 pg/mL (reference 115–160.8 pg/mL) were high.

Computed tomography of her chest and abdomen showed an enlarged thyroid gland but the patient was euthyroid; a biopsy aspirate demonstrated colloid cells only. Mammography was initially normal but at age 68, she was diagnosed with a breast tumor treated with surgery and chemotherapy. Oral steroids were given with chemotherapy, but this did not alleviate the patient's motor symptoms.

## Discussion

So far, 20 HTLV-1 seropositive patients displaying ataxia have been reported, mostly in Japan. All but two had manifest HAM/TSP, which suggests that pyramidal signs may overshadow subtle cerebellar signs and nystagmus (Kira et al. 1993). Only in three cases, cerebellar signs preceded pyramidal signs (e3, e4, e7). In our case, urgency, obstipation, hyperreflexia, and impaired vibration suggest an incipient myelopathy even though she does not have spastic paraparesis. Ataxia among HTLV-1-positive patients is associated with variable cerebellar atrophy (40% of cases) and rarely with WMA, pontocerebellar, or spinal cord atrophy (Kira et al. 1993 e-2–e-6).

**Fig. 1** Neuroimaging in a HTLV-1-positive patient with ataxia. Brain magnetic resonance imaging of the reported patient at age 62 years of age showing diffuse subtle atrophy of the cerebellar hemispheres and vermis. Top row: axial T2-weighted (left and middle) and T2-weighted fluidattenuated inversion recovery (right). Bottom row: coronal T2-weighted (left and middle) and sagittal T1-weighted (right) images

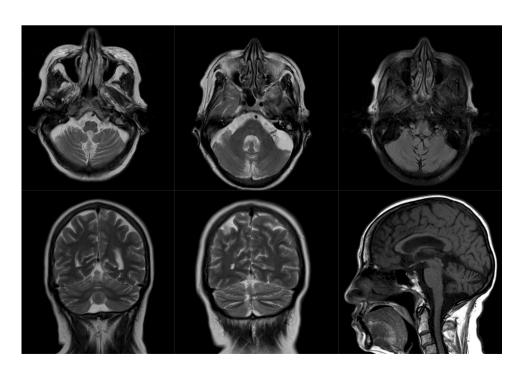

Insidious onset, slow course, and long latency between ataxia onset and diagnosis of breast cancer (9 years) argue strongly against paraneoplastic cerebellar degeneration (PCD). Furthermore, absence of onconeuronal antibodies and the pattern of CSF alterations add support to the exclusion of PCD.

 $\beta$ 2M is elevated in some hematological malignancies and renal impairment but is also used as a surrogate marker for HAM/TSP (e-7). In this case,  $\beta$ 2M and PVL increased during follow-up and PVL in the CSF was high. Of note, determining PVL in the CSF is challenging due to the low number of leukocytes in CSF.

Importantly, neurological complications are associated with high PVL (> 1 HTLV DNA copy per 100 PBMC, > 1%). β2M is a component of the major histocompatibility complex class 1 and a key element in immediate immune response. As a consequence of the inflammatory reaction, chronic inflammation of the nervous system may occur in predisposed individuals, leading to permanent neurological dysfunction. The pattern of interleukin elevation in the CSF has been reported in HAM/TSP patients with very slow progression (Sato et al. 2018). Clinical stratification with patterns of neopterin and CXCL10 predict response to treatment with steroids (Sato et al. 2018). Thus, very slow progression and mild elevations of neopterin and CXCL10 may explain the lack of benefit for treatment with oral steroid, albeit at a lower dosage than used in HAM/TSP, in our case. Raised serum  $\beta$ 2M and HTLV-1 PVL > 1% in blood and higher in CSF, as well as elevated concentrations of neopterin and CXCL10 in CSF support the notion of a putative association between cerebellar ataxia and HTLV-1. Our findings have to be replicated in other ataxia and spastic ataxia cases associated with HTLV-1; in addition, more neuropathological studies are warranted in order to characterize the neuroanatomic correlations to motor dysfunction.

## **Appendix:** Authors

Name	Location	Role	Contribution
Karolina af Edholm, MD	Danderyd's Hos- pital, Stockholm	Author	Analysis and interpretation of data, drafting and revising the manuscript
Christer Lidman, MD, PhD	Karolinska Uni- versity Hospital and Karolinska Institutet, Stock- holm	Author	Patient care, inter- pretation of clini- cal data; revising the manuscript
Tobias Granberg, MD, PhD	Karolinska Uni- versity Hospital and Karolinska Institutet, Stock- holm	Author	Interpretation of neuroimaging data; revising the manuscript

Name	Location	Role	Contribution
Graham Taylor, MD, DSc	Section of Virol- ogy, Department of Infectious Disease, Impe- rial College London, United Kingdom	Author	Interpretation of clinical data; selected CSF analyses, drafting and revising the manuscript
Martin Paucar, MD, PhD	Karolinska Uni- versity Hospital and Karolinska Institutet, Stock- holm	Author	Study concept and design; patient care, interpreta- tion of clinical data; drafting and revising the manuscript

**Supplementary Information** The online version contains supplementary material available at https://doi.org/10.1007/s13365-020-00932-2.Acknowledgments The authors are grateful to the patient for her kind participation for this report, to Dr Carolina Rosadas de Oliveira and Dr Claire Greiller, Imperial College London for performing HTLV related CSF analyses.

**Funding** Open Access funding provided by Karolinska Institute MP's and TG's research is supported by Region Stockholm.

**Open Access** This article is licensed under a Creative Commons Attribution 4.0 International License, which permits use, sharing, adaptation, distribution and reproduction in any medium or format, as long as you give appropriate credit to the original author(s) and the source, provide a link to the Creative Commons licence, and indicate if changes were made. The images or other third party material in this article are included in the article's Creative Commons licence, unless indicated otherwise in a credit line to the material. If material is not included in the article's Creative Commons licence and your intended use is not permitted by statutory regulation or exceeds the permitted use, you will need to obtain permission directly from the copyright holder. To view a copy of this licence, visit http://creativecommons.org/licenses/by/4.0/.

#### References

- Araujo AQC, Wedemann D (2019) HTLV-1 Associated Neurological Complex. What is Hidden below the Water?. AIDS Rev 21(4):211–217
- Cooper SA, van der Loeff MS, Taylor GP (2009) The neurology of HTLV-1 infection. Pract Neurol 9(1):16–26
- Gracia F, Castillo LC, Larreategui M et al (1995) Relation between human T-lymphotropic virus type I and neurologic diseases in Panama: 1985–1990. J Acquir Immune Defic Syndr Hum Retrovirol 10(2):192–197
- Iwanaga K, Mori K (1993) A case of HTLV-I associated myelopathy with flutter-like oscillation. Rinsho Shinkeigaku 33(1):83–85
- Iwasaki Y (1990) Pathology of chronic myelopathy associated with HTLV-1 infection (HAM/TSP). J Neurol Sci 96(1):103–123
- Kira J, Goto I, Otsuka M et al (1993) Chronic progressive spinocerebellar syndrome associated with antibodies to human T-lymphotropic virus type I: clinico-virological and magnetic resonance imaging studies. J Neurol Sci 115(1):111–116
- Sato T, Yagishita N, Tamaki K et al (2018) Proposal of classification criteria for HTLV-1-associated myelopathy/tropical spastic paraparesis disease activity. Front Microbiol 9:1651

Verdonck K, González E, Van Dooren S et al (2007) Human T-lymphotropic virus 1: recent knowledge about an ancient infection. Lancet Infect Dis 7(4):266–281

**Publisher's Note** Springer Nature remains neutral with regard to jurisdictional claims in published maps and institutional affiliations.