



Article Genotype-Phenotype Correlations in *RP1*-Associated Retinal Dystrophies: A Multi-Center Cohort Study in JAPAN

Kei Mizobuchi ^{1,*}[®], Takaaki Hayashi ^{1,2}[®], Noriko Oishi ³, Daiki Kubota ³, Shuhei Kameya ³, Koichiro Higasa ⁴, Takuma Futami ⁵, Hiroyuki Kondo ⁵[®], Katsuhiro Hosono ⁶, Kentaro Kurata ⁶, Yoshihiro Hotta ⁶[®], Kazutoshi Yoshitake ⁷, Takeshi Iwata ⁷[®], Tomokazu Matsuura ⁸ and Tadashi Nakano ¹

- ¹ Department of Ophthalmology, The Jikei University School of Medicine, 3-19-18, Nishi-shimbashi, Minato-ku, Tokyo 105-8471, Japan; taka@jikei.ac.jp (T.H.); tnakano@jikei.ac.jp (T.N.)
- ² Department of Ophthalmology, Katsushika Medical Center, The Jikei University School of Medicine, 6-41-2 Aoto, Katsushika-ku, Tokyo 125-8506, Japan
- ³ Department of Ophthalmology, Nippon Medical School Chiba Hokusoh Hospital, 1715 Kamagari, Inzai, Chiba 270-1694, Japan; oishinoriko@nms.ac.jp (N.O.); 4d.freewill27@gmail.com (D.K.); shuheik@nms.ac.jp (S.K.)
- ⁴ Department of Genome Analysis, Institute of Biomedical Science, Kansai Medical University, 2-5-1 Shinmachi, Hirakata, Osaka 573-1010, Japan; higasa@genome.med.kyoto-u.ac.jp
- ⁵ Department of Ophthalmology, University of Occupational and Environmental Health, 1-1, Iseigaoka, Yahatanishi-ku Kitakyushu-shi, Fu-kuoka 807-8555, Japan; futataku_uoeh@yahoo.co.jp (T.F.); kondohi@med.uoeh-u.ac.jp (H.K.)
- ⁶ Department of Ophthalmology, Hamamatsu University School of Medicine, 1-20-1, Handayama, Higashi-ku, Shizuoka, Hamamatsu 431-3192, Japan; hosono@hama-med.ac.jp (K.H.); 41222975@hama-med.ac.jp (K.K.); hotta@hama-med.ac.jp (Y.H.)
- National Institute of Sensory Organs, National Hospital Organization Tokyo Medical Center, 2-5-1 Higashigaoka, Meguro-ku, Tokyo 152-8902, Japan; yoshitake.kazutoshi@kankakuki.go.jp (K.Y.); takeshi.iwata@kankakuki.go.jp (T.I.)
- ³ Department of Laboratory Medicine, The Jikei University School of Medicine, 3-19-18, Nishi-shimbashi, Minato-ku, Tokyo 105-8471, Japan; matsuurat@jikei.ac.jp
- * Correspondence: kei10151202@icloud.com; Tel.: +81-3-3433-1111

Abstract: Background: Little is known about genotype-phenotype correlations of RP1-associated retinal dystrophies in the Japanese population. We aimed to investigate the genetic spectrum of RP1 variants and provide a detailed description of the clinical findings in Japanese patients. Methods: In total, 607 patients with inherited retinal diseases were examined using whole-exome/whole-genome sequencing (WES/WGS). PCR-based screening for an Alu element insertion (c.4052_4053ins328/ p.Tyr1352AlafsTer9) was performed in 18 patients with autosomal-recessive (AR)-retinitis pigmentosa (RP) or AR-cone dystrophy (COD)/cone-rod dystrophy (CORD), including seven patients with heterozygous RP1 variants identified by WES/WGS analysis, and 11 early onset AR-RP patients, in whom no pathogenic variant was identified. We clinically examined 25 patients (23 families) with pathogenic RP1 variants, including five patients (five families) with autosomal-dominant (AD)-RP, 13 patients (11 families) with AR-RP, and seven patients (seven families) with AR-COD/CORD. Results: We identified 18 pathogenic RP1 variants, including seven novel variants. Interestingly, the Alu element insertion was the most frequent variant (32.0%, 16/50 alleles). The clinical findings revealed that the age at onset and disease progression occurred significantly earlier and faster in AR-RP patients compared to AD-RP or AR-COD/CORD patients. Conclusions: Our results suggest a genotype-phenotype correlation between variant types/locations and phenotypes (AD-RP, AR-RP, and AR-COD/CORD), and the Alu element insertion was the most major variant in Japanese patients with RP1-associated retinal dystrophies.

Keywords: *RP1* gene; next generation sequencing; retinitis pigmentosa; cone-rod dystrophy; inherited retinal disease



Citation: Mizobuchi, K.; Hayashi, T.; Oishi, N.; Kubota, D.; Kameya, S.; Higasa, K.; Futami, T.; Kondo, H.; Hosono, K.; Kurata, K.; et al. Genotype-Phenotype Correlations in *RP1*-Associated Retinal Dystrophies: A Multi-Center Cohort Study in JAPAN. *J. Clin. Med.* **2021**, *10*, 2265. https://doi.org/10.3390/ jcm10112265

Academic Editor: Yoko Ozawa

Received: 17 April 2021 Accepted: 21 May 2021 Published: 24 May 2021

Publisher's Note: MDPI stays neutral with regard to jurisdictional claims in published maps and institutional affiliations.



Copyright: © 2021 by the authors. Licensee MDPI, Basel, Switzerland. This article is an open access article distributed under the terms and conditions of the Creative Commons Attribution (CC BY) license (https:// creativecommons.org/licenses/by/ 4.0/).

1. Introduction

Retinitis pigmentosa (RP) is a heterogeneous group of inherited retinal disease characterized by night blindness, progressive visual field loss, and eventually loss of visual acuity. RP can be classified into non-syndromic and syndromic RP [1]. The inheritance pattern of non-syndromic RP shows autosomal dominant (AD), autosomal recessive (AR), X-linked, sporadic/isolated, mitochondrial, and digenic inheritance [2-4]. To date, over 80 genes has been reported as cause of non-syndromic RP. The genes associated with RP play various important roles including phototransduction cascade, vitamin A metabolism, structural or cytoskeletal, signaling, cell-cell interaction/synaptic interaction, RNA intron-splicing factors, trafficking of intracellular proteins, maintenance of cilia/ciliated cells, pH regulation, phagocytosis, and yet unknown function [5]. The retinitis pigmentosa 1 (RP1) gene consists of 4 exons and encodes a 2156-amino-acid photoreceptor-specific microtubule-associated protein containing two doublecortin (DCX) domains (amino acid residues 36 to 118 and 154 to 233) [6,7], via which the RP1 protein interacts with microtubules [8]. In addition, the RP1 protein contains a region homologous with the Drosophila melanogaster bifocal (BIF) protein (amino acid residues 486 to 635), which is required for normal photoreceptor morphogenesis [6]. The RP1 protein is localized on the connecting cilium and axoneme of both rod and cone photoreceptors [9,10], and is involved in the transport of proteins between the inner and outer segments of photoreceptors, cilial structure maintenance, and stabilization of disc membranes in the outer segment [9,11]. The RP1 gene is one of eight causative genes, including BEST1, NR2E3, NRL, RDH12, RHO, RPE65, and SAG, all of which have been associated with both AD-RP and AR-RP [12,13]. The prevalence of AD-RP and AR-RP associated with RP1 is approximately 5.5% of all AD-RP and 4.5% of all AR-RP in European populations [14,15]. In the AD-RP phenotype, all truncated *RP1* variants are located within a defined hotspot region in exon 4 between amino residues 500 and 1053 [16,17]. In contrast, most biallelic variants, which are located around the N- or C-terminals of the *RP1* gene, are associated with the AR-RP phenotype [18]. Patients with AR-RP generally exhibit much more severe phenotypes than patients with AD-RP [19]. A recent study revealed that an Alu element insertion, leading to the c.4052_4053ins328 (p.Tyr1352AlafsTer9) variant, has been frequently found in Japanese patients with hereditary retinal degenerations, demonstrating that 6 of the 331 patients (1.8%, 12/662 alleles) had the Alu element insertion homozygously [20]. However, clinical phenotypes of the hereditary retinal degenerations have not been determined in that study [20]. More recent studies have reported the clinical and genetic features associated with the Alu element insertion in Japanese patients with AR-RP [20–22]. In addition, the RP1 gene has been reported as a cause of the ARcone dystrophy (COD)/cone-rod dystrophy (CORD) phenotype [20,23–25]. Verbakel et al. reported detailed clinical findings of 11 patients with AR-COD/CORD [25]. However, little is known about the longitudinal findings of patients with AR-COD/CORD, and the genotype–phenotype correlations in *RP1*-associated retinal dystrophies in the Japanese population. Therefore, we aimed to clarify the genotype-phenotype correlations and describe the detailed clinical findings of RP1-associated retinal dystrophies.

2. Materials and Methods

2.1. Ethics Statement

The study protocol was approved by the Institutional Review Boards of The Jikei University School of Medicine (approval number, 24–231 6997), Nippon Medical School Chiba Hokusoh Hospital (approval number, 27–02), Hamamatsu University School of Medicine (approval number, 14–040), University of Occupational and Environmental Health (approval number, H29–03), and the National Hospital Organization Tokyo Medical Center (approval number, R18–029). The protocol adhered to the tenets of the Declaration of Helsinki, and informed consent was obtained from the participants.

2.2. Molecular Genetic Study

2.2.1. Next-Generation Sequencing

We studied a total of 607 patients with inherited retinal diseases (IRDs) from 440 families, including 475 patients from 344 families at The Jikei University Hospital, 100 patients from 67 families at Nippon Medical School Chiba Hokusoh Hospital, 23 patients from 22 families at University of Occupational and Environmental Health Hospital, and 9 patients from 7 families at Hamamatsu University Hospital, who underwent whole-exome sequencing (WES) or whole-genome sequencing (WGS) analysis. Details of the WES and WGS methodologies have been described previously [26–31]. We evaluated the pathogenicity of the obtained *RP1* variants according to the frequency using the Human Gene Mutation Database Professional (HGMD, http://www.hgmd.cf.ac.uk/, accessed on January, 2020), Genome Aggregation Database (gnomAD, https://gnomad.broadinstitute.org/, accessed on 29 October 2020), inheritance pattern, phenotype, and American College of Medical Genetics standards (ACMG) criteria.

2.2.2. Screening for Alu Element Insertion

The *Alu* element insertion could not be efficiently detected by the exon capture process of WES. Therefore, after WES/WGS analysis, we performed polymerase chain reaction (PCR)-based screening for the *Alu* element insertion in 18 patients from 18 families with AR-RP or AR-COD/CORD who carried heterozygous *RP1* variants identified by WES/WGS analysis, and 11 patients with early onset AR-RP from 9 families, in whom no pathogenic variant was identified by WES analysis. The following primer set was used for the detection of *Alu* element insertion: exon 4 forward primer 5'-TGTGCTCAAAAGGA-GAACCATAC-3' and reverse primer 5'-TCCTGAAACTTCCTTAGTGAAC-3'. The *Alu* element insertion was confirmed by size differences (expected sizes of the *Alu* element insertion and a wild type are 675 bp and 347 bp, respectively) in PCR products on electrophoresis.

2.3. Clinical Examinations

We performed comprehensive ophthalmic examinations, including decimal bestcorrected visual acuity (BCVA) measurement, fundus photography, fluorescein angiography (FA), fundus autofluorescence imaging (FAF) using a Spectralis HRA (Heidelberg Engineering, Heidelberg, Germany) and/or Optos 200Tx/California Ultra-widefield Retinal Imaging System (Optos, Dunfermline, UK), optical coherence tomography (OCT; Carl Zeiss Meditec AG, Dublin, CA, USA), and Goldmann perimetry (GP; Haag Streit, Bern, Switzerland). The visual field areas of I-4e and V-4e isopters were measured using FIJI/ImageJ software (available at https://fiji.sc, accessed on 1 December 2019). Full-field electroretinography (ERG) was recorded in accordance with the protocols of the International Society for Clinical Electrophysiology of Vision [32] by using a built-in light-emitting diode electrode (LE-4000; Tomey, Nagoya, Japan) or a Ganzfeld dome with an EOG-ERG Ganzfeld stimulator (Electrophysiology system; LACE Elettronica). The detailed procedure and ERG conditions have been reported previously [33–36]. Macular function was evaluated by multifocal ERG (LE-4100, Tomey, Nagoya, Japan), as previously described [37,38]. In the multifocal ERG system, the visual stimuli consist of 61 hexagonal elements with an overall subtense of approximately 50°.

2.4. Statistical Analysis

Statistical analyses were performed using IBM SPSS Statistics version 27.0 (IBM Corp, Armonk, NY, USA). The Bonferroni test was used to determine the significance of differences in the age at onset between phenotypes. Decimal BCVA was converted to logarithm of the minimum angle of resolution (logMAR) units for statistical analysis. The BCVA of counting fingers, hand motions, and light perception were converted to 2.0, 2.4, and 2.7 logMAR units, respectively [39]. Spearman's rank correlation coefficient was used to evaluate the relationships between logMAR BCVA and age, and between the visual field areas of I-4e and V-4e isopters and age in patients with AR-RP. Kaplan–Meier survival

curves with the log-rank test were used to compare survival experiences (in terms of logMAR BCVA and the visual field areas of I-4e and V-4e isopters) between patients with AR-RP and AD-RP. *p*-values <0.05 were considered statistically significant.

3. Results

3.1. Molecular Genetic Findings

We identified 24 rare *RP1* variants in 38 patients from 36 families, including 18 pathogenic variants, with 11 known variants [c.1498_1499delAT, (p.Met500ValfsTer7), c.2029C > T, (p.Arg677Ter), c.2032C > T, (p.Gln678Ter), c.2116G > C, (p.Gly706Arg), c.2377delA, (p.Arg793GlufsTer55), c.2599A > T, (p.Lys867Ter), c.2613dupA, (p.Arg872ThrfsTer2), c.3669C > A, (p.Cys1223Ter), *Alu* element insertion, c.4196delG, (p.Cys1399LeufsTer5), and c.5797C > T, (p.Arg1933Ter)] and seven novel variants [c.392G > A, (p.Arg131Gln), c.473T > G, (p.Val158Gly), c.2020dupA, (p.Ser676IlefsTer22), c.2557A > T (p.Lys853Ter), c.3843dupT, (p.Pro1282SerfsTer2), c.4400delC, (p.Ser1467PhefsTer5), and c.4591_4592delAG, (p.Arg1531AlafsTer12)] from 23 families and six non-pathogenic variants [c.2400A > T, (p.Lys800Asn), c.2894G > T, (p.Ser965Ile), c.2951A > G, (p.Asp984Gly), c.2960G > A, (p.Cys987Tyr), c.3188A > G, (p.Gln1063Arg), c.5913C > A, (p.Asn1971Lys)] from 13 families (Figure 1 and Table 1). The six variants were "likely benign" or "uncertain significance" according to the ACMG and had inheritance inconsistencies.

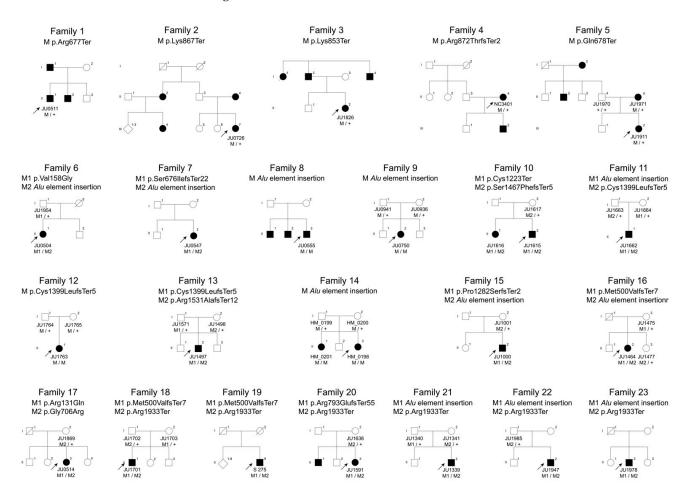

Figure 1. Pedigrees of the 23 Japanese families with *RP1*-associated retinal dystrophies. Five families (Families 1 to 5) with autosomal dominant retinitis pigmentosa (RP), 11 families (Families 6 to 16) with autosomal recessive RP and 7 families (Families 17 to 23) with autosomal recessive cone dystrophy/cone-rod dystrophy. Square boxes and circles indicate males and females, respectively. Filled symbols represent affected members, whereas unfilled symbols represent unaffected members. The plus sign denotes the wild-type allele, and the arrow indicates the proband of the family.

Family ID Patient ID/Affeceted Number	Nucleotide Change Protein Change	Zygosity	Classification	D1	dP SNP ID	Frequency in Database (%)			ACMG	Known
				Phenotype		HGVD	ТоММо	gnomAD	Classification Criteria	Novel
Family 1 JU0511/1	c.2029C > T (p.Arg677Ter)	Hetero	Exon 4 Class II	AD-RP	rs104894082	NR	NR	NR	Likely pathogenic (PM, PM2, PM4, PP3, PP4, PP5)	Known
Family 2 JU0726/1	c.2599A > T (p.Lys867Ter)	Hetero	Exon 4 Class II	AD-RP	NR	NR	NR	NR	Likely pathogenic (PM, PM2, PM4, PP3, PP4, PP5)	Novel
Family 3 JU1826/1	c.2557A > T (p.Lys853Ter)	Hetero	Exon 4 Class II	AD-RP	NR	NR	NR	NR	Likely pathogenic (PM1, PM2, PM4, PP4)	Knowr
Family 4 NC3401/1	c.2613dupA (p.Arg872ThrfsTer2)	Hetero	Exon 4 Class II	AD-RP	rs1449723475	NR	NR	NR	Likely pathogenic (PM1, PM2, PM4, PP3, PP4, PP5)	Knowr
Family 5 JU1911/1	c.2032C > T (p.Gln678Ter)	Hetero	Exon 4 Class II	AD-RP	rs878853328	NR	NR	0.000	Likely pathogenic (PM1,PM2, PM4, PP3, PP4, PP5)	Novel
Family 6	c.473T > G (p.Val158Gly)	Compound - hetero	Exon 2 Class I	AR-RP	NR	NR	NR	NR	Likely pathogenic (PM1, PM2, PM3, PP3)	Known
JU0504/1 _	c.4052_4053ins328 (p.Tyr1352AlafsTer9)	_ netero	Exon 4 Class III		rs775253277	NR	NR	NR	Pathogenic (PVS1, PM2, PM4, PP3)	Novel
Family	c.2020dupA (p.Ser676IlefsTer22)	Compound	Exon 4 Class II	AR-RP	NR	NR	NR	NR	Pathogenic (PVS1, PM2, PM3, PM4)	Knowr
7-JU0547/1 [–]	c.4052_4053ins328 (p.Tyr1352AlafsTer9)	- hetero	Exon 4 Class III		rs775253277	NR	NR	NR	Pathogenic (PVS1, PM2, PM4, PP3)	Knowr
Family 8 JU0555/1	c.4052_4053ins328 (p.Tyr1352AlafsTer9)	Homo	Exon 4 Class III	AR-RP	rs775253277	NR	NR	NR	Pathogenic (PVS1, PM2, PM4, PP3)	Knowr
Family 9 JU0750/1	c.4052_4053ins328 (p.Tyr1352AlafsTer9)	Homo	Exon 4 Class III	AR-RP	rs775253277	NR	NR	NR	Pathogenic (PVS1, PM2, PM4, PP3)	Knowr
Family 10 JU1615,	c.3669C > A (p.Cys1223Ter)	Compound - hetero	Exon 4 Class II	AR-RP	rs765129639	NR	0.000	0.000	Pathogenic (PVS1, PM2, PM4, PP1, PP3, PP5)	Novel
JU1616/2 -	c.4400delC (p.Ser1467PhefsTer5)		Exon 4 Class III		NR	NR	NR	NR	Pathogenic (PVS1, PM2, PM3, PM4, PP1)	Knowr
Family 11	c.4052_4053ins328 (p.Tyr1352AlafsTer9)	Compound	Exon 4 Class III	AR-RP	rs775253277	NR	NR	NR	Pathogenic (PVS1, PM2, PM4, PP3)	Knowr
JU1662/1 —	c.4196delG (p.Cys1399LeufsTer5)	hetero	Exon 4 Class III		rs762951570	NR	0.000	0.000	Pathogenic (PVS1, PM2, PM3, PM4, PP5)	Knowr
Family 12- JU1763/1	c.4196delG (p.Cys1399LeufsTer5)	Homo	Exon 4 Class III	AR-RP	rs762951570	NR	0.000	0.000	Pathogenic (PVS1, PM2, PM4, PP5)	Knowr
Family 13-	c.4196delG (p.Cys1399LeufsTer5)	Compound	Exon 4 Class III	AR-RP	rs762951570	NR	0.000	0.000	Pathogenic (PVS1, PM2, PM4, PP5)	Novel
JU1497/1 -	c.4591_4592delAG (p.Arg1531AlafsTer12)	hetero	Exon 4 Class III	2 HA INI	NR	NR	NR	NR	Pathogenic (PVS1, PM2, PM3, PM4)	Knowi

Table 1. Genetic findings of 23 Japanese families with pathogenic RP1 variants and 13 families with non-pathogenic RP1 variants.

Family ID	Nucleotide Change Protein Change	Zygosity	Classification		dP SNP ID	Frequency in Database (%)			ACMG	Kara
Patient ID/Affeceted Number				Phenotype		HGVD	ТоММо	gnomAD	Classification Criteria	Known Novel
Family 14 HM_0198, HM_0201/2	c.4052_4053ins328 (p.Tyr1352AlafsTer9)	Homo	Exon 4 Class III	AR-RP	rs775253277	NR	NR	NR	Pathogenic (PVS1, PM2, PM4, PP3)	Novel
Family 15	c.3843dupT (p.Pro1282SerfsTer2)	Compound	Exon 4 Class III	AR-RP	NR	NR	NR	NR	Pathogenic (PVS1, PM2, PM3, PM4)	Known
JU1000/1 -	c.4052_4053ins328 (p.Tyr1352AlafsTer9)	- hetero	Exon 4 Class III		rs775253277	NR	NR	NR	Pathogenic (PVS1, PM2, PM4, PP3)	Known
Family 16 JU1464/1	c.1498_1499delAT (p.Met500ValfsTer7)	Compound - hetero	Exon 4 Class II	AR-RP	rs765129639	NR	0.000	0.000	Pathogenic (PVS1, PM2, PM3, PM4, PP3, PP5)	Known
jerior, r _	c.4052_4053ins328 (p.Tyr1352AlafsTer9)		Exon 4 Class III		rs775253277	NR	NR	NR	Pathogenic (PVS1, PM2, PM4, PP3)	Novel
Family 17 JU0514/1 _	c.392G>A (p.Arg131Gln)	Compound - hetero	Exon 2 Class I	AR-COD/ CORD	rs752150870	0.002	0.003	0.000	Uncertain Significance (PM2, PM3, PP3)	Known
,	c.2116G > C (p.Gly706Arg)		Exon 4 Class II	COND	rs199879316	0.000	0.000	0.000	Uncertain Significance (PM2, PP5)	Known
Family 18 JU1701/1 _	c.1498_1499delAT (p.Met500ValfsTer7)	Compound – hetero	Exon 4 Class II	AR-COD/ CORD	rs765129639	NR	0.000	0.000	Pathogenic (PVS1, PM2, PM3, PM4, PP3, PP5)	Known
,01,01,1 _	c.5797C > T (p.Arg1933Ter)		Exon 4 Class IV	COND	rs118031911	0.003	0.003	0.000	Pathogenic (PVS1, PM2, PM3, PM4)	Known
Family 19 S275/1 _	c.1498_1499delAT (p.Met500ValfsTer7)	Compound - hetero	Exon 4 Class II	AR-COD/ CORD	rs765129639	NR	0.000	0.000	Pathogenic (PVS1, PM2, PM3, PM4, PP3, PP5)	Known
02/0/1	c.5797C > T (p.Arg1933Ter)	- 11010	Exon 4 Class IV		rs118031911	0.003	0.003	0.000	Pathogenic (PVS1, PM2, PM3, PM4)	Known
Family 20	c.2377delA (p.Arg793GlufsTer55)	Compound	Exon 4 Class II	AR-COD/	NR	NR	NR	NR	Pathogenic (PVS1, PM2, PM3, PM4)	Known
JU1591/1 -	c.5797C > T (p.Arg1933Ter)	- hetero	Exon 4 Class IV	CORD	rs118031911	0.003	0.003	0.000	Pathogenic (PVS1, PM2, PM3, PM4)	Known
	c.4052_4053ins328 (p.Tyr1352AlafsTer9)		Exon 4 Class III	AR-COD/	rs775253277	NR	NR	NR	Pathogenic (PVS1, PM2, PM3, PM4, PP3)	Known
Family 21 – JU1339/1	c.5797C > T (p.Arg1933Ter)	Compound hetero	Exon 4 Class IV	CORD	rs118031911	0.003	0.003	0.000	Pathogenic (PVS1, PM2, PM3, PM4)	Known
Family 22	c.4052_4053ins328 (p.Tyr1352AlafsTer9)	Compound	Exon 4 Class III	AR-COD/	rs775253277	NR	NR	NR	Pathogenic (PVS1, PM2, PM3, PM4, PP3)	Known
JU1947/1 -	c.5797C>T (p.Arg1933Ter)	- hetero	Exon 4 Class IV	CORD	rs118031911	0.003	0.003	0.000	Pathogenic (PVS1, PM2, PM3, PM4)	Known
Family 23	c.4052_4053ins328 (p.Tyr1352AlafsTer9)	Compound	Exon 4 Class III	AR-COD/	rs775253277	NR	NR	NR	Pathogenic (PVS1, PM2, PM3, PM4, PP3)	Known
JU1978/1 -	c.5797C > T (p.Arg1933Ter)	- hetero	Exon 4 Class IV	CORD	rs118031911	0.003	0.003	0.000	Pathogenic (PVS1, PM2, PM3, PM4)	Known
Family 24 JU1672/1	c.5913C > A (p.Asn1971Lys)	Hetero	Exon 4 Class IV	AD-RP	rs754290174	0.005	0.005	0.000	Likely benign (PM2, BP1, BP4)	Novel

Table 1. Cont.

(p.Arg1933Ter)

c.5797C > T

(p.Arg1933Ter)

c.5797C > T

(p.Arg1933Ter)

c.2960G > A

(p.Cys987Tyr)

c.2951A > G

(p.Asp984Gly)

Family ID

Patient

IU0518/1

Family 26

IU0616/1

Family 27

JU0523/1

Family 28

JU0525/1

Family 29

JU0553/1

Family 30

JU1791/1

Family 31

JU1942/1

Family 32

IU0565/1

Family 33

IU0632/1

Family 34

IU0830/1

Family 35

JU1191/1

ID/Affeceted Number Family 25

	Table 1. Cont.								
Nucleatide Channe	Zygosity		Phenotype	dP SNP ID	Frequency in Database (%)			ACMG	
Nucleotide Change Protein Change		Classification			HGVD	ТоММо	gnomAD	Classification Criteria	Known Novel
c.5913C > A (p.Asn1971Lys)	Hetero	Exon 4 Class IV	AD-RP	rs754290174	0.005	0.005	0.000	Likely benign (PM2, BP1, BP4)	Novel
c.3188A > G (p.Gln1063Arg)	Hetero	Exon 4 Class III	AD-RP	rs199550930	NR	NR	0.000	Likely benign (PM2, BP1, BP4)	Novel
c.5797C > T (p.Arg1933Ter)	Hetero	Exon 4 Class IV	AR-RP	rs118031911	0.003	0.003	0.000	Pathogenic (PVS1, PM2, PM3, PM4)	Known
c.2400A > T (p.Lys800Asn)	Hetero	Exon 4 Class II	AR-RP	NR	NR	NR	NR	Uncertain Significance (PM2, BP1)	Novel
c.2951A > G (p.Asp984Gly)	Hetero	Exon 4 Class II	AR-RP	rs200135800	0.003	0.005	0.000	Likely benign (PM2, PP5, BP1, BP4)	Known
c.2400A > T (p.Lys800Asn)	Hetero	Exon 4 Class II	AR-RP	NR	NR	NR	NR	Uncertain Significance (PM2, BP1)	Novel
c.5797C > T (p.Arg1933Ter)	Hetero	Exon 4 Class IV	AR-RP	rs118031911	0.003	0.003	0.000	Pathogenic (PVS1, PM2,	Known

rs118031911

rs118031911

rs747536867

rs200135800

0.003

0.003

0.000

0.003

0.003

0.003

0.001

0.005

0.000

0.000

0.000

0.000

Table 1 Cout

Likely benign Family 36 c 2894G > TExon 4 AR-COD/ rs201110322 (PM2, BP1, BP4, Hetero 0.042 0.040 0.005 Novel TU1955/1 (p.Ser965Ile) Class II CORD BP6) ACMG = the American College of Medical Genetics and Genomics, AD = autosomal dominant, AR = autosomal recessive, COD = cone dystrophy, Compound hetero=Compound heterozygous, CORD = cone-rod dystrophy, Hetero = heterozygous, Homo = homozygous, NR = not reported, db SNP, Single Nucleotide Polymorphism Database (https://www.ncbi.nlm.nih.gov/snp/, accessed on 1 June 2020); Gnom AD, Genome Aggregation Database (http://gnomad.broadinstitute.org, accessed on 1 October 2020), HGVD, Human Genetic Variation Database (http://www.hgvd.genome.med.kyoto-u.ac.jp/index.html, accessed 1 January 2020), ToMMo, The Tohoku Medical Megabank

AR-COD/

CORD

AR-COD/

CORD

AR-COD/

CORD

AR-COD/

CORD

3.1.1. Autosomal-Dominant Retinitis Pigmentosa

Class IV

Exon 4

Class IV

Exon 4

Class IV

Exon 4

Class II

Exon 4

Class II

Organization of Tohoku University (https://ijgvd.megabank.tohoku.ac.jp, accessed on 1 February 2021).

Hetero

Hetero

Hetero

Hetero

In the five families with AD-RP (Families 1 to 5), five different heterozygous variants were identified, including four known RP1 variants (p.Arg677Ter, p.Gln678Ter, p.Lys867Ter, and p.Arg872ThrfsTer2) and one novel variant (p.Lys853Ter). The novel variant (p.Lys853Ter) was determined as "likely pathogenic" according to the ACMG criteria. These five pathogenic variants were located within the hotspot region for AD-RP.

3.1.2. Autosomal-Recessive Retinitis Pigmentosa

In the 11 families with AR-RP (Families 6 to 16), nine different variants were identified, including four known RP1 variants (p.Met500ValfsTer7, p.Cys1223Ter, p.Cys1399LeufsTer5, and Alu element insertion) and five novel variants (p.Val158Gly, p.Ser676IlefsTer22, p.Pro1282SerfsTer2, p.Ser1467PhefsTer5, and p.Arg1531AlafsTer12). Of the five novel variants, the missense variant (p.Val158Gly) was considered as "likely pathogenic" according to the ACMG. Most pathogenic missense variants were located within the DCX domain or BIF region. The p.Val158Gly variant, which was identified in combination with Alu element insertion, was also located within the DCX domain. The remaining four novel variants, which were also identified in combination with reportedly pathogenic variants, were determined as "pathogenic" according to the ACMG criteria.

PM3, PM4) Pathogenic

(PVS1, PM2,

PM3, PM4) Pathogenic

(PVS1, PM2,

PM3, PM4)

Likely benign (PM2, BP1, BP4)

Likely benign

(PM2, PP5, BP1,

BP4)

Known

Known

Novel

Known

3.1.3. Autosomal-Recessive Cone Dystrophy/Cone-Rod Dystrophy

In the seven families with AR-COD/CORD (Families 17 to 23), four kinds of compound heterozygous variants [(p.Arg131Gln/p.Gly706Arg), (p.Met500ValfsTer7/p.Arg1933Ter), (p.Arg793GlufsTer55/p.Arg1933Ter), and (*Alu* element insertion/p.Arg1933Ter)] were identified. Of these, the variant (p.Arg131Gln) was a novel missense variant; the other five variants (p.Met500ValfsTer7, p.Gly706Arg, p.Arg793GlufsTer55, *Alu* element insertion, and p.Arg1933Ter) have been reported as pathogenic variants [40–43]. The variant (p.Arg131Gln) was considered as "uncertain significance" according to the ACMG; however, we concluded that the variant was pathogenic because of its identification in combination with reportedly pathogenic variants, co-segregation analysis confirmation, phenotype consistency, and the possibility of a hypomorphic variant due to its location outside the DCX domain.

3.1.4. Alu Element Insertion Analysis

The *Alu* element insertion was not always found by WES analysis. Therefore, we performed PCR-based screening for the *Alu* element insertion (Figure 2). The *Alu* element insertion was detected heterozygously in eight patients from eight families, including five families with AR-RP and three families with AR-COD/CORD, and homozygously in four patients from three families with AR-RP (Table 1 and Figure 2). The results revealed that the *Alu* element insertion was the most frequently observed pathogenic variant (32.0%, 16/50 alleles) in this study.

Marker JU0504 JU0547 JU0555 JU0750 JU1662 HM_0198 HM_0201 JU1000 JU1464 JU1339 JU1947 JU1978 Positive Negative Control Control

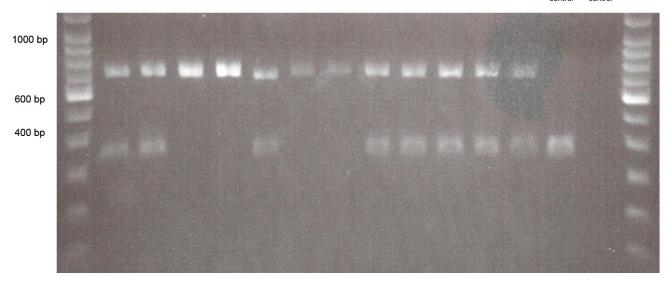

Figure 2. Results of the polymerase chain reaction-length polymorphism analysis for Alu element insertion.

The 2% gel photograph shows the results for wild-type, heterozygous, and homozygous states in patients with autosomal recessive (AR)-retinitis pigmentosa (RP), patients with AR-cone dystrophy (COD)/cone-rod dystrophy (CORD), and controls. *Alu* element insertion is detected heterozygously in eight patients, including five patients (JU0504, JU0547, JU1662, JU1000, and JU1464) in AR-RP and three patients (JU1339, JU1947, and JU1978) in AR-COD/CORD, and homozygously in four patients (JU0555, JU0750, HM_0198, and HM_0201) with AR-RP. Polymerase chain reaction products indicate lengths of 347 bp in the wild-type allele and 675 bp in the *Alu* insertion allele.

3.2. Clinical Findings

We investigated 25 patients from 23 families with *RP1*-associated retinal dystrophies, including five patients with AD-RP from five families, 13 patients with AR-RP from

11 families, and seven patients with AR-COD/CORD from seven families (Figure 1). Clinical characteristics of the 25 patients are summarized in Supplemental Table S1. All 25 patients did not exhibit other systemic findings such as, hearing loss, psychomotor developmental delay, and polydactyly.

3.2.1. Visual Acuity Assessment

The age at onset and clinical course of visual acuity in the three phenotypes (AD-RP, AR-RP, and AR-COD/CORD) are shown in Figure 3. The age at onset was significantly earlier in patients with AR-RP (6.92 ± 0.82 years; range, 3-12 years) than in patients with AD-RP (39.8 ± 7.37 years; range, 18-59 years) and AR-COD/CORD (45.7 ± 4.76 years; range, 34-65 years) (p < 0.001); however, there was no difference in the age at onset between patients with AD-RP and AR-COD/CORD (p = 0.508) (Figure 3A). Visual acuity started to worsen in patients with AR-RP around their 20s and reached severe visual dysfunction by their 40s; in contrast, good visual acuity was preserved in patients with AD-RP until their 50–60s (Figure 3B). Furthermore, visual acuity showed a tendency toward relative preservation in patients with AR-COD/CORD until their 50s, with subsequent deterioration and progressive macular atrophy (Figure 3B).

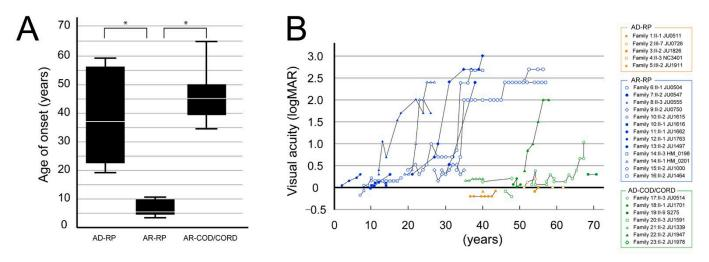

Figure 3. The age at onset and course of visual acuity findings are shown for the 3 phenotypes. (**A**) The graph shows the age at onset in patients with autosomal dominant (AD)-retinitis pigmentosa (RP), autosomal recessive (AR)-RP, and AR-cone dystrophy (COD)/cone-rod dystrophy (CORD). The age at onset significantly differed between patients with AR-RP and AD-RP (p < 0.001, Bonferroni test) and between patients with AR-RP and AR-COD/CORD (p < 0.001), but not between patients with AD-RP and AR-COD/CORD (p = 0.508). The asterisks indicate statistical significance (p-values < 0.05). (**B**) The graph shows the course of visual acuity in patients with AR-RP (in blue), AD-RP (in orange), and AR-COD/CORD (in green). Visual acuity starts to worsen in patients with AR-RP around their 20s and reaches severe visual dysfunction by their 40s; in contrast, good visual acuity is preserved in patients with AD-RP until their 50–60s. Furthermore, visual acuity shows a tendency toward relative preservation in patients with AR-COD/CORD until their 50s, with subsequent deterioration and progressive macular atrophy.

3.2.2. Visual Acuity and Visual Fields in Patients with Autosomal Recessive Retinitis Pigmentosa

Data from the left eyes (n = 13) of the 13 AR-RP patients were used for statistical analysis because of the significant correlations between visual acuity of the right and left eyes (r = 0.943, p < 0.001) and the visual-field areas of I-4e (r = 1.000, p < 0.001) and V-4e (r = 0.952, p < 0.001). Figure 4A showed the relationships between logMAR BCVA and the visual field areas of I-4e and V-4e isopters and age at the last examination. The logMAR BCVA significantly deteriorated with age (r = 0.844, p = 0.002), and started to worsen in the 20s, reaching to light perception around the 50s. The visual field areas of I-4e and

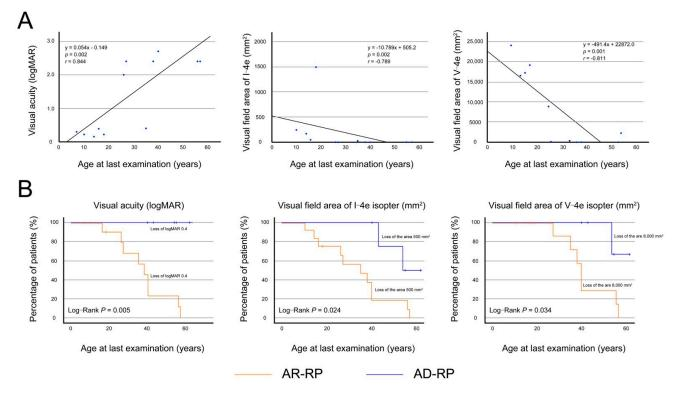

V-4e isopters also significantly deteriorated with age (r = -0.789, *p* = 0.002 and r = -0.811, *p* = 0.001), disappearing around the 50s.

Figure 4. Visual acuity and visual field areas in patients with autosomal recessive retinitis pigmentosa. (**A**) In the left eyes (n = 13) of the 13 patients with autosomal recessive retinitis pigmentosa, the graphs show scatter plots of the logarithm of the minimum angle of resolution (logMAR) best-corrected visual acuity (BCVA) and visual field areas of I-4e and V-4e isopters as a function of the age at last examination. There was significant correlation between the BCVA and age (r = 0.844, p = 0.002, Spearman's rank-order correlation), and between the visual field areas of I-4e and V-4e and age (r = -0.789, p = 0.002; r = -0.811, p = 0.001, respectively). Each graph indicates age-dependent deterioration, reaching to severe impairment around the 50s. (**B**) The graph shows the Kaplan–Meier survival curves, with log-rank tests, for visual acuity and visual field areas of I-4e and V-4e isopters in patients with autosomal recessive (AR)-retinitis pigmentosa (RP) and autosomal dominant (AD)-RP. The following cutoff points were used: BCVA ≤ 0.4 logMAR units (0.4 decimal units), I-4e isopter area ≤ 500 mm² (10°), and V-4e isopter area ≤ 8000 mm² (40°). Patients with AR-RP show significantly faster progression in the loss of visual acuity (p = 0.020) and visual field areas of I-4e isopters (p = 0.021) and visual field areas are relatively preserved in most patients with AD-RP until their 40s but are severely impaired in most patients with AR-RP.

Next, to compare the disease course of logMAR BCVA and visual field areas in patients with AR-RP and AD-RP, Kaplan–Meier survival curves were plotted with the following cut-offs: BCVA ≤ 0.4 logMAR (0.4 decimal units), I-4e isopter area $\leq 500 \text{ mm}^2$ (10°), and V-4e isopter area $\leq 8000 \text{ mm}^2$ (40°) (Figure 4B). Kaplan–Meier survival curve analysis with the log-rank test revealed that the progression in decreased visual acuity (p = 0.020) and loss of visual field areas of I-4e and V-4e isopters (p = 0.011; p = 0.024, respectively) were significantly faster in patients with AR-RP than in patients with AD-RP. The survival curves indicated that visual acuity and visual field areas were relatively preserved in most patients with AD-RP until their 40s but were severely impaired in most patients with AR-RP.

3.2.3. Multimodal Retinal Imaging in Each Phenotype

Multimodal retinal imaging and ERG findings of representative cases are shown in Figure 5 and Supplemental Figures S1 and S2.

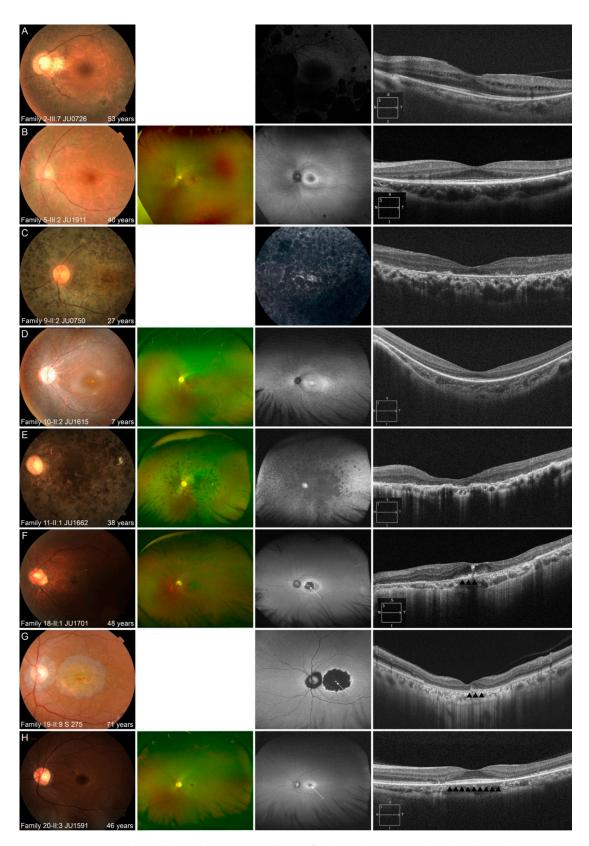

Figure 5. Representative multimodal retinal images are shown for the 3 phenotypes. (**A**,**B**) Multimodal retinal imaging of the left eye in 2 patients with autosomal dominant retinitis pigmentosa (RP) is shown. Fundus photography reveals retinal degeneration with/without pigmentation around arcade vessels (**A**,**B**). Fundus autofluorescence (FAF) reveals a normal appearance at the macular and hypo-autofluorescence (AF) corresponding to retinal degeneration and pigmentation (**A**),

and ring-shaped hyper-AF at the macular and hypo-AF at the nasal retina (**B**). Optical coherence tomography (OCT) reveals no abnormalities of the outer retinal layers, including the fovea, with the exception of the nasal and temporal retina (**A**,**B**). (**C**–**E**) Multimodal retinal imaging of the left eye of 3 patients with autosomal recessive (AR)-RP is shown. Fundus photography reveals retinal degeneration not only at peripheral retina, but also at the macular, even in a younger patient (**C**–**E**). FAF reveals diffuse hypo-AF, including the fovea, in an older patient (**C**,**E**) and hyper-AF at the macular with hypo-AF at the peripheral retina in a younger patient (**D**). OCT reveals a blurred ellipsoid zone (EZ) at the fovea and disruption of almost all outer retinal layers, including the EZ at other areas in a younger patient (**D**) and disruption of almost all outer retinal layers, including the EZ at the macular in older patients (**C**,**E**). (**F**–**H**) Multimodal retinal imaging of the left eye of 3 patients with AR cone dystrophy/cone-rod dystrophy is shown. Fundus photography reveals macular atrophy with foveal sparing (**F**–**H**). Ultra-widefield FAF reveals normal-AF at the preserved area (white arrow), with hypo-AF in the surrounding area (**F**); hyper-AF at the preserved area (white arrow) with hypo-AF in the surrounding area (**G**); and normal-AF at the preserved area (white arrow) with hyper-AF in the surrounding area (**G**); and normal-AF at the preserved area (white arrow) with hyper-AF in the surrounding area (**G**); and normal-AF at the preserved area (white arrow) with hyper-AF in the surrounding area (**H**). OCT reveals relatively preserved outer retinal layers including EZ at preserved area (black arrowheads) and disruption of almost all outer retinal layers, corresponding with macular atrophy (**F**,**G**) and no abnormalities of the outer retinal layers (black arrowheads), including the fovea, and disruption of almost all outer retinal layers, corresponding with macular atrophy (**H**).

In the five patients with AD-RP, fundus photography revealed milder retinal degeneration, represented by slight retinal degeneration around arcade vessels with/without pigmentation and normal appearance, than that in patients with AR-RP. FAF/FA also revealed that retinal degeneration, especially macular, was milder than that in patients with AR-RP. OCT also revealed that the outer retinal layers, including the ellipsoid zone (EZ), was preserved at fovea, and the length of the preserved EZ tended to be longer than that in patients with AR-RP.

In the 13 patients with AR-RP, fundus photography revealed retinal degeneration not only at the (mid) peripheral retina, but also at the macular, even in younger patients. These characteristics were also observed on FAF, which showed diffusely hypo-AF or hyperfluorescence at the posterior pole, including the fovea, in older patients, and hyper-AF at the macular, with/without hypo-AF at the peripheral retina, in younger patients. OCT revealed disruptive/blurred outer retinal layers, including the EZ at the fovea, even in younger patients. Patients with AR-RP were characterized by retinal degeneration in the peripheral retina, as well as in the macular, even in young patients, leading to severe retinal degeneration, including macular, in their 20's.

In the seven patients with AR-COD/CORD, the common characteristic findings were macular atrophy with foveal sparing, normal/hyper-AF at the fovea with hyper/hypo-AF in the surrounding area, relatively preserved outer retinal layers, including the EZ and retinal pigment epithelium (RPE), corresponding to the area of foveal sparing, and disruption of almost all outer retinal layers with RPE thinning, corresponding to macular atrophy on OCT. Multifocal ERG findings in one patient (Family 20-II:3 JU1591) showed preserved responses in the central areas of both eyes (Supplemental Figure S2), and indicated findings of macular atrophy with foveal sparing. In older patients, macular atrophy was enlarged, and the area of foveal sparing became smaller on multimodal retinal imaging. ERG was performed in six patients and revealed that cone and rod functions tended to deteriorate with age (Supplemental Figure S1).

One patient (Family 17-II:3 JU0514) showed progressive cone and rod dysfunction during the 22-year follow-up period. Fundus photography showed macular atrophy with foveal sparing at 46 years of age (Figure 6A), and gradual enlargement toward not only the mid-peripheral retina, but also the fovea, resulting in an increasingly smaller area of foveal sparing (Figure 6B–D). At 67 years of age, retinal atrophy presented at the posterior pole and peripheral retina, and the area of foveal sparing disappeared (Figure 6E). Ultrawidefield FAF and FA revealed hypo-AF within arcade vessels and hypo-fluorescence at the macular, with hyper-fluorescence in the surrounding area, indicating severe retinal atrophy (Figure 6D,E). OCT also revealed progressive thinning of the outer retinal layers and RPE, including the fovea (Figure 6D,E). Furthermore, ERG at 53 years of age showed within normal range in the b-waves of DA 0.01, approximately 40% and 70% of our controls [35]

in the a- and b-waves of DA 3.0, approximately 50% of the controls in the a- and b- waves of LA 3.0, and approximately 70% of the controls in the b-waves of LA 3.0 flicker. 14 years later, ERG revealed reduced to 10-15% of our controls [36] in the b-waves of DA 0.01 and the a- and b-waves of DA 3.0, 20% of the controls in the a- and b-waves of LA 3.0 and the b-waves of LA3.0 flicker (Figure 6F).

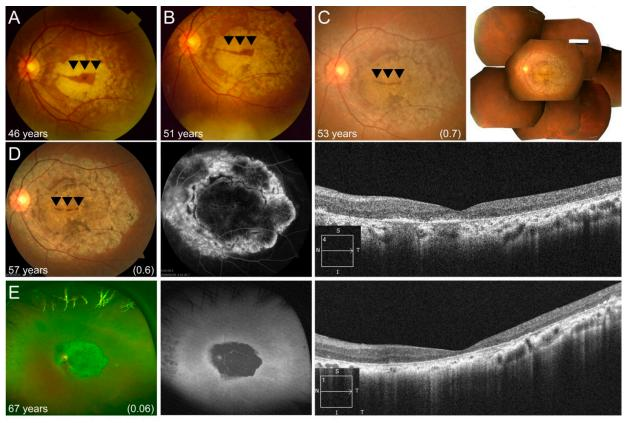

F

53 years

Rod (DA 0.01)

Standard flash

(DA 3.0)

Cone (LA 3.0)



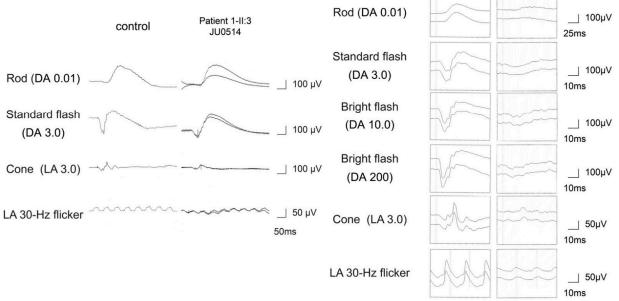

67 years

Patient 1-II:3

JU0514

control

Figure 6. Longitudinal findings of a patient (Family 17-II:3 JU0514) with autosomal recessive cone-rod dystrophy. Multimodal

retinal imaging findings of the left eye are shown at ages of 46, 51, 53, 57, and 67 years. Fundus photography shows macular atrophy with foveal sparing (arrowheads) at 46 years of age (**A**), and gradual enlargement toward not only the mid-peripheral retina, but also the fovea, resulting in an increasingly smaller area of foveal sparing (arrowheads) (**B**–**D**). At 67 years of age, retinal atrophy presented at the posterior pole and peripheral retina and the area of foveal sparing disappeared (**E**). Fundus autofluorescence and hypo-autofluorescence (AF) reveal hypo-AF within arcade vessels and hypo-fluorescence at the macular, with hyper-fluorescence surrounding the area, indicating severe retinal atrophy (**D**,**E**). OCT reveals progressive thinning of the outer retinal layers and retinal pigment epithelium, including the fovea (**D**,**E**). Full-field electroretinography (ERG) was performed at the ages of 53 and 67 years. ERG initially shows preserved rod responses and severely decreased cone responses (**F**). Fourteen years later, ERG reveals more progressive deterioration of rod responses than cone responses (**F**).

4. Discussion

Detailed genotype-phenotype correlations in *RP1*-associated retinal dystrophies had not been investigated in the Japanese population. In the present study, we described the clinical and genetic characteristics of 25 patients from 23 Japanese families with three different phenotypes (AD-RP, AR-RP, AR-COD/CORD), and 11 known and 7 novel variants were identified.

Genotype–phenotype correlations have been investigated in patients with *RP1* variants [14,18,44,45], and over 170 RP1 variants, including our 18 pathogenic variants, have been reported as causes of AR-RP, AD-RP, and AR-COD/CORD. In the AD-RP phenotype, all RP1 truncated variants located within the hotspot region express truncated proteins, suggesting a dominant-negative effect mechanism [16,17]. Five variants identified in our study were also located within the hotspot region (Table 1). Unlike AD-RP, the genetic characteristics of AR-RP are not simple. Generally, AR-RP is mostly caused by biallelic truncated variants outside the hotspot region, leading to a loss of RP1 function [18]. A recent study on Alu element insertion reported that 5 of 26 (19%) patients with AR-RP with heterozygous RP1 variants located outside the hotspot region had Alu element insertion in the other alleles, suggesting that Alu element insertion might be found in the other alleles in patients with AR-RP showing only heterozygous RP1 variants [21]. However, 17 truncated variants have also been located within the hotspot region in patients with AR-RP [14,15,25,41,43,46–48]. These truncated variants might underlie the loss of function responsible for AR-RP [44,49]. In the current study, one of five patients with AR-RP carried the heterozygous Alu element insertion, with the p.Met500ValfsTer7 variant, located within the hotspot region, in the other allele (Family 16-II:2 JU1464) (Figure 1). However, the patient's mother (Family 16-I:2 JU1475) was unaffected, consistent with AR inheritance. Furthermore, 10 missense variants, with 7 located within the DCX domain or BIF region, have also been associated with AR-RP [24,41,43,50–57]. Surprisingly, even some missense variants (p.Leu172Arg, p.Asp202Glu, p.Gly203Arg, and p.Phe227Val) located within the DCX domain in homozygous states have been reported as causes of AR-RP [50,52,54,58]. In the current study, we also identified compound heterozygous variants, consisting of Alu element insertion and the p.Val158Gly variant, located within DCX domain, in a patient with AR-RP (Family 6-II:1 JU0504). Collectively, these findings suggest that any type of rare variant in the *RP1* gene could have pathogenicity in patients with AR-RP.

The genetic characteristics of AR-COD/CORD are more complex than those of AD-RP and AR-RP. Previous studies have reported that functional hypomorphic variants (p.Phe180Cys, p.Val190Gly, and p.Arg1933Ter) in combination with pathogenic missense or truncated variants are associated with AR-COD/CORD [20,25]. Based on the current and previous studies, two genetic characteristics of the AR-COD/CORD phenotype are as follows: (1) homozygotes with the hypomorphic variant (p.Arg1933Ter) exhibit a normal phenotype, even at 80 years of age; [20] and (2) homozygous missense or truncated variants have never been identified in patients with AR-COD/CORD. To date, nine types of compound heterozygous variants, including our compound heterozygous variants (p.Arg131Gln/ p.Gly706Arg, p.Met500ValfsTer7/p.Arg1933Ter), have been identified in

18 patients with AR-COD/CORD, including a hypomorphic variant combined with a reportedly pathogenic variant found in patients with AR-RP [14,25,43,58]. However, a few cases contradict these genetic characteristics of the AR-COD/CORD phenotype [20,48]. For example, AR-RP phenotypes have been reported even in the presence of a hypomorphic variant in one allele [48,50,59]. This phenotypic variability could be explained by the presence of additional genetic modifier variants other than the *RP1* gene, or the presence of a variant within the non-coding regions in *RP1*. Furthermore, as in Bardet–Biedl syndrome [60], the pathomechanism could show oligogenicity, in which two or more recessive genes variants may lead to IRD phenotypes when the variants act together [61]. Consistent with this, a previous study on *RP1*-associated retinal dystrophies indicated oligogenicity in 28 patients with the RP1 variant (p.Arg1933Ter) in one allele, in whom two identified *EYS* variants were significantly enriched [20]. This result suggests that the co-localization of EYS and RP1 proteins plays a role in cilial structure maintenance and the stabilization of disc membranes in the outer segment [62].

AD-RP has been reported to show a milder phenotype than AR-RP [19]. Consistent with this, we found a younger age at onset and faster disease progression in patients with AR-RP than in patients with AD-RP (Figures 3 and 4). Furthermore, we focused on the time-to-central visual function loss in patients with AR-RP, revealing relatively preserved visual acuity and visual field areas in their 10s that started to worsen in their 20s, with a complete loss of visual function around their 50s (Figure 4). These results are supported by a recent study using adaptive optics that showed progressive macular involvement in patients with AR-RP, as well as age-dependent deterioration in preserved photoreceptor areas [22]. Thus, our study demonstrated that RP1-associated AR-RP exhibited early onset, severe and progressive visual impairment and seems to be one of the most severe forms of RP, indicating that promising early intervention will be needed to prevent the progression of vision loss in future. Regarding the AR-COD/CORD phenotype, it can be characterized as follows: late onset, initial bull's eye maculopathy with foveal sparing, and progression to macular atrophy with foveal involvement [25]. In the current study, the seven patients with AR-COD/CORD had clinical findings similar to these reported characteristics. Furthermore, these characteristics were observed in a patient who underwent longitudinal observation (Family 17-III:3 JU0514), which revealed an initial presence of macular atrophy with foveal sparing, with over 20 years required for the disappearance of the preserved area, and progressive degeneration not only at retina, but also at the RPE (Figure 5). Considering the results of previous studies and our study, changes in the retinal structure in patients with AR-COD/CORD are likely to be similar to those in central areolar choroidal dystrophy, in terms of macular atrophy with foveal sparing, even partially in older patients, and the presence of degeneration in the RPE and outer retinal layers. Regarding retinal function, we found varying degrees of cone and rod dysfunction, represented by macular dystrophy, COD, and CORD, and a tendency toward age-dependent deterioration in cone and rod function (Supplemental Figure S1). Interestingly, longitudinal observations in one patient (Family 17-III:3 JU0514) reveled a COD phenotype at 53 years of age, followed by a predominant progression in rod function, resulting in CORD (Figure 6). The ERG finding of little progression in cone function over a 20-year period might be consistent with the genetic characteristics of AR-COD/CORD with a hypomorphic variant in one allele.

The present study has a few limitations; namely, the small number of patients and the fact that they were recruited from only four institutions. Further studies with a large number of patients would provide more strength for the evidence obtained in our clinical and genetic findings.

5. Conclusions

We described the clinical and genetic characteristics of 25 Japanese patients with *RP1*-associated retinal dystrophies, in whom seven novel variants were identified. Our results suggest a genotype–phenotype correlation between variant types/locations and phenotypes (AD-RP, AR-RP, and AR-COD/CORD). The *Alu* element insertion was the

most frequently observed pathogenic variant (32.0%, 16/50 alleles) in our Japanese patients with *RP1*-associated retinal dystrophies. Our results have expanded the genetic spectrum and clinical profiles of *RP1*-associated retinal dystrophies.

Supplementary Materials: Supplementary materials can be found at https://www.mdpi.com/ article/10.3390/jcm10112265/s1, Supplemental Figure S1: Representative full-field electroretinography findings of patients with pathogenic *RP1* variants, Supplemental Figure S2: Multifocal electroretinographic findings in a patient (Family 20-II:3 JU1591) with autosomal recessive cone-rod dystrophy, and Supplemental Table S1: Clinical findings of patients with pathogenic *RP1*. Supplemental Table S1: Clinical findings of patients with pathogenic *RP1* variants.

Author Contributions: Conceptualization, K.M. and T.H.; methodology, T.H., S.K., K.H. (Koichiro Higasa), H.K., K.H. (Katsuhiro Hosono), Y.H., K.Y., and T.M.; validation, N.O., D.K., T.F., and K.K.; formal analysis, K.M.; investigation, T.H., S.K., H.K., K.H. (Koichiro Higasa)., and Y.H.; data curation, N.O., D.K., T.F., K.H., and K.K.; writing—original draft preparation, K.M.; writing—review and editing, T.H.; supervision, T.N.; project administration, K.M.; funding acquisition, T.H., Y.H., and T.I. All authors have read and agreed to the published version of the manuscript.

Funding: This work was supported in part by JSPS KAKENHI Grant Numbers 20K09825 to Y.H., 21K09756 to T.H., grant for Practical Research Project for Rare/Intractable Diseases from the Japan Agency for Medical Research and Development (AMED) to T.I. and The Jikei University Research Fund 2020 to T.H.

Institutional Review Board Statement: The study protocol was approved by the Institutional Review Boards of The Jikei University School of Medicine (approval number, 24–231 6997), Nippon Medical School Chiba Hokusoh Hospital (approval number, 27–02), Hamamatsu University School of Medicine (approval number, 14–040), University of Occupational and Environmental Health (approval number, H29–03), and the National Hospital Organization Tokyo Medical Center (approval number, R18–029). The protocol adhered to the tenets of the Declaration of Helsinki, and informed consent was obtained from the participants.

Informed Consent Statement: Informed consent was obtained from all subjects involved in the study. Written informed consent has been obtained from the patients to publish this paper.

Data Availability Statement: The imaging data are not publicly available due to their information that could compromise the patients' privacy. The data in graphs and tables that support the findings of this study are available from the corresponding author upon reasonable request.

Acknowledgments: The authors would like to thank the patients and their families for participating in this study.

Conflicts of Interest: The authors declare no conflict of interest regarding this study.

References

- 1. Bunker, C.H.; Berson, E.L.; Bromley, W.C.; Hayes, R.P.; Roderick, T.H. Prevalence of retinitis pigmentosa in Maine. *Am. J. Ophthalmol.* **1984**, *97*, 357–365. [CrossRef]
- Guillonneau, X.; Piriev, N.I.; Danciger, M.; Kozak, C.A.; Cideciyan, A.V.; Jacobson, S.G.; Farber, D.B. A nonsense mutation in a novel gene is associated with retinitis pigmentosa in a family linked to the RP1 locus. *Hum. Mol. Genet.* 1999, *8*, 1541–1546. [CrossRef] [PubMed]
- 3. Mansergh, F.C.; Millington-Ward, S.; Kennan, A.; Kiang, A.S.; Humphries, M.; Farrar, G.J.; Humphries, P.; Kenna, P.F. Retinitis pigmentosa and progressive sensorineural hearing loss caused by a C12258A mutation in the mitochondrial MTTS2 gene. *Am. J. Hum. Genet.* **1999**, *64*, 971–985. [CrossRef] [PubMed]
- 4. Rivolta, C.; Sharon, D.; DeAngelis, M.M.; Dryja, T.P. Retinitis pigmentosa and allied diseases: Numerous diseases, genes, and inheritance patterns. *Hum. Mol. Genet.* 2002, *11*, 1219–1227. [CrossRef] [PubMed]
- 5. Hartong, D.T.; Berson, E.L.; Dryja, T.P. Retinitis pigmentosa. Lancet 2006, 368, 1795–1809. [CrossRef]
- 6. Pierce, E.A.; Quinn, T.; Meehan, T.; McGee, T.L.; Berson, E.L.; Dryja, T.P. Mutations in a gene encoding a new oxygen-regulated photoreceptor protein cause dominant retinitis pigmentosa. *Nat. Genet.* **1999**, *22*, 248–254. [CrossRef] [PubMed]
- Sullivan, L.S.; Heckenlively, J.R.; Bowne, S.J.; Zuo, J.; Hide, W.A.; Gal, A.; Denton, M.; Inglehearn, C.F.; Blanton, S.H.; Daiger, S.P. Mutations in a novel retina-specific gene cause autosomal dominant retinitis pigmentosa. *Nat. Genet.* 1999, 22, 255–259. [CrossRef]
- Liu, Q.; Zuo, J.; Pierce, E.A. The retinitis pigmentosa 1 protein is a photoreceptor microtubule-associated protein. J. Neurosci. 2004, 24, 6427–6436. [CrossRef]

- Liu, Q.; Zhou, J.; Daiger, S.P.; Farber, D.B.; Heckenlively, J.R.; Smith, J.E.; Sullivan, L.S.; Zuo, J.; Milam, A.H.; Pierce, E.A. Identification and subcellular localization of the RP1 protein in human and mouse photoreceptors. *Invest. Ophthalmol. Vis. Sci.* 2002, 43, 22–32. [PubMed]
- Yamashita, T.; Liu, J.; Gao, J.; LeNoue, S.; Wang, C.; Kaminoh, J.; Bowne, S.J.; Sullivan, L.S.; Daiger, S.P.; Zhang, K.; et al. Essential and synergistic roles of RP1 and RP1L1 in rod photoreceptor axoneme and retinitis pigmentosa. *J. Neurosci.* 2009, 29, 9748–9760. [CrossRef]
- 11. Kaplan, M.W.; Iwata, R.T.; Sears, R.C. Lengths of immunolabeled ciliary microtubules in frog photoreceptor outer segments. *Exp. Eye Res.* **1987**, *44*, 623–632. [CrossRef]
- 12. Ran, X.; Cai, W.J.; Huang, X.F.; Liu, Q.; Lu, F.; Qu, J.; Wu, J.; Jin, Z.B. 'RetinoGenetics': A comprehensive mutation database for genes related to inherited retinal degeneration. *Database* **2014**, 2014. [CrossRef]
- 13. Verbakel, S.K.; van Huet, R.A.C.; Boon, C.J.F.; den Hollander, A.I.; Collin, R.W.J.; Klaver, C.C.W.; Hoyng, C.B.; Roepman, R.; Klevering, B.J. Non-syndromic retinitis pigmentosa. *Prog. Retin. Eye Res.* **2018**, *66*, 157–186. [CrossRef] [PubMed]
- 14. Avila-Fernandez, A.; Corton, M.; Nishiguchi, K.M.; Munoz-Sanz, N.; Benavides-Mori, B.; Blanco-Kelly, F.; Riveiro-Alvarez, R.; Garcia-Sandoval, B.; Rivolta, C.; Ayuso, C. Identification of an RP1 prevalent founder mutation and related phenotype in Spanish patients with early-onset autosomal recessive retinitis. *Ophthalmology* **2012**, *119*, 2616–2621. [CrossRef] [PubMed]
- 15. El Shamieh, S.; Boulanger-Scemama, E.; Lancelot, M.E.; Antonio, A.; Demontant, V.; Condroyer, C.; Letexier, M.; Saraiva, J.P.; Mohand-Said, S.; Sahel, J.A.; et al. Targeted next generation sequencing identifies novel mutations in RP1 as a relatively common cause of autosomal recessive rod-cone dystrophy. *Biomed. Res. Int.* **2015**, 2015, 485624. [CrossRef] [PubMed]
- 16. Berson, E.L.; Grimsby, J.L.; Adams, S.M.; McGee, T.L.; Sweklo, E.; Pierce, E.A.; Sandberg, M.A.; Dryja, T.P. Clinical features and mutations in patients with dominant retinitis pigmentosa-1 (RP1). *Investig. Ophthalmol. Vis. Sci.* 2001, 42, 2217–2224.
- 17. Liu, Q.; Collin, R.W.; Cremers, F.P.; den Hollander, A.I.; van den Born, L.I.; Pierce, E.A. Expression of wild-type Rp1 protein in Rp1 knock-in mice rescues the retinal degeneration phenotype. *PLoS ONE* **2012**, *7*, e43251. [CrossRef]
- Siemiatkowska, A.M.; Astuti, G.D.; Arimadyo, K.; den Hollander, A.I.; Faradz, S.M.; Cremers, F.P.; Collin, R.W. Identification of a novel nonsense mutation in RP1 that causes autosomal recessive retinitis pigmentosa in an Indonesian family. *Mol. Vis.* 2012, 18, 2411–2419.
- Lafont, E.L.; Manes, G.L.; Sénéchal, A.; Bocquet, B.A.; Coustès-Chazalette, D.; Baudoin, C.; Ksantini, M.; Bourien, J.R.M.; Devos, A.; Dollfus, H.L.N.; et al. Patients with Retinitis Pigmentosa due to RP1 Mutations Show Greater Severity in Recessive than in Dominant Cases. J. Clin. Exp. Ophthalmol. 2011. [CrossRef]
- Nikopoulos, K.; Cisarova, K.; Quinodoz, M.; Koskiniemi-Kuendig, H.; Miyake, N.; Farinelli, P.; Rehman, A.U.; Khan, M.I.; Prunotto, A.; Akiyama, M.; et al. A frequent variant in the Japanese population determines quasi-Mendelian inheritance of rare retinal ciliopathy. *Nat. Commun.* 2019, 10, 2884. [CrossRef]
- Nishiguchi, K.M.; Fujita, K.; Ikeda, Y.; Kunikata, H.; Koyanagi, Y.; Akiyama, M.; Abe, T.; Wada, Y.; Sonoda, K.H.; Nakazawa, T. A founder Alu insertion in RP1 gene in Japanese patients with retinitis pigmentosa. *Jpn. J. Ophthalmol.* 2020, 64, 346–350. [CrossRef] [PubMed]
- Ueno, S.; Koyanagi, Y.; Kominami, T.; Ito, Y.; Kawano, K.; Nishiguchi, K.M.; Rivolta, C.; Nakazawa, T.; Sonoda, K.H.; Terasaki, H. Clinical characteristics and high resolution retinal imaging of retinitis pigmentosa caused by RP1 gene variants. *Jpn. J. Ophthalmol.* 2020, 64, 485–496. [CrossRef]
- Liu, X.; Xiao, J.; Huang, H.; Guan, L.; Zhao, K.; Xu, Q.; Zhang, X.; Pan, X.; Gu, S.; Chen, Y.; et al. Molecular genetic testing in clinical diagnostic assessments that demonstrate correlations in patients with autosomal recessive inherited retinal dystrophy. *JAMA Ophthalmol.* 2015, *133*, 427–436. [CrossRef] [PubMed]
- Ellingford, J.M.; Barton, S.; Bhaskar, S.; O'Sullivan, J.; Williams, S.G.; Lamb, J.A.; Panda, B.; Sergouniotis, P.I.; Gillespie, R.L.; Daiger, S.P.; et al. Molecular findings from 537 individuals with inherited retinal disease. *J. Med. Genet.* 2016, 53, 761–767. [CrossRef] [PubMed]
- Verbakel, S.K.; van Huet, R.A.C.; den Hollander, A.I.; Geerlings, M.J.; Kersten, E.; Klevering, B.J.; Klaver, C.C.W.; Plomp, A.S.; Wesseling, N.L.; Bergen, A.A.B.; et al. Macular Dystrophy and Cone-Rod Dystrophy Caused by Mutations in the RP1 Gene: Extending the RP1 Disease Spectrum. *Invest. Ophthalmol. Vis. Sci.* 2019, 60, 1192–1203. [CrossRef] [PubMed]
- Katagiri, S.; Yoshitake, K.; Akahori, M.; Hayashi, T.; Furuno, M.; Nishino, J.; Ikeo, K.; Tsuneoka, H.; Iwata, T. Whole-exome sequencing identifies a novel ALMS1 mutation (p.Q2051X) in two Japanese brothers with Alstrom syndrome. *Mol. Vis.* 2013, 19, 2393–2406.
- Katagiri, S.; Akahori, M.; Sergeev, Y.; Yoshitake, K.; Ikeo, K.; Furuno, M.; Hayashi, T.; Kondo, M.; Ueno, S.; Tsunoda, K.; et al. Whole exome analysis identifies frequent CNGA1 mutations in Japanese population with autosomal recessive retinitis pigmentosa. *PLoS ONE* 2014, 9, e108721. [CrossRef] [PubMed]
- 28. Kubota, D.; Gocho, K.; Kikuchi, S.; Akeo, K.; Miura, M.; Yamaki, K.; Takahashi, H.; Kameya, S. CEP250 mutations associated with mild cone-rod dystrophy and sensorineural hearing loss in a Japanese family. *Ophthalmic Genet.* **2018**, 1–8. [CrossRef]
- 29. Katagiri, S.; Hayashi, T.; Nakamura, M.; Mizobuchi, K.; Gekka, T.; Komori, S.; Ueno, S.; Terasaki, H.; Sakuramoto, H.; Kuniyoshi, K.; et al. RDH5-Related Fundus Albipunctatus in a Large Japanese Cohort. *Investig. Ophthalmol. Vis. Sci.* 2020, *61*, 53. [CrossRef]
- Mizobuchi, K.; Hayashi, T.; Yoshitake, K.; Fujinami, K.; Tachibana, T.; Tsunoda, K.; Iwata, T.; Nakano, T. Novel homozygous CLN3 missense variant in isolated retinal dystrophy: A case report and electron microscopic findings. *Mol. Genet. Genom. Med.* 2020, e1308. [CrossRef]

- Hayashi, T.; Kameya, S.; Mizobuchi, K.; Kubota, D.; Kikuchi, S.; Yoshitake, K.; Mizota, A.; Murakami, A.; Iwata, T.; Nakano, T. Genetic defects of CHM and visual acuity outcome in 24 choroideremia patients from 16 Japanese families. *Sci. Rep.* 2020, 10, 15883. [CrossRef]
- 32. McCulloch, D.L.; Marmor, M.F.; Brigell, M.G.; Hamilton, R.; Holder, G.E.; Tzekov, R.; Bach, M. ISCEV Standard for full-field clinical electroretinography (2015 update). *Doc. Ophthalmol. Adv. Ophthalmol.* **2015**, *130*, 1–12. [CrossRef] [PubMed]
- Takeuchi, T.; Hayashi, T.; Bedell, M.; Zhang, K.; Yamada, H.; Tsuneoka, H. A novel haplotype with the R345W mutation in the *EFEMP1* gene associated with autosomal dominant drusen in a Japanese family. *Investig. Ophthalmol. Vis. Sci.* 2010, *51*, 1643–1650. [CrossRef] [PubMed]
- Katagiri, S.; Hosono, K.; Hayashi, T.; Kurata, K.; Mizobuchi, K.; Matsuura, T.; Yoshitake, K.; Iwata, T.; Nakano, T.; Hotta, Y. Early onset flecked retinal dystrophy associated with new compound heterozygous RPE65 variants. *Mol. Vis.* 2018, 24, 286–296. [PubMed]
- Kutsuma, T.; Katagiri, S.; Hayashi, T.; Yoshitake, K.; Iejima, D.; Gekka, T.; Kohzaki, K.; Mizobuchi, K.; Baba, Y.; Terauchi, R.; et al. Novel biallelic loss-of-function KCNV2 variants in cone dystrophy with supernormal rod responses. *Doc. Ophthalmol.* 2019. [CrossRef] [PubMed]
- 36. Ninomiya, W.; Mizobuchi, K.; Hayashi, T.; Okude, S.; Katagiri, S.; Kubo, A.; Masuhara, N.; Nakano, T. Electroretinographic abnormalities associated with pregabalin: A case report. *Doc. Ophthalmol.* **2020**. [CrossRef] [PubMed]
- 37. Kubota, D.; Matsumoto, K.; Hayashi, M.; Oishi, N.; Gocho, K.; Yamaki, K.; Kobayakawa, S.; Igarashi, T.; Takahashi, H.; Kameya, S. High-resolution photoreceptor imaging analysis of patients with autosomal dominant retinitis pigmentosa (adRP) caused by HK1 mutation. *Ophthalmic. Genet.* 2020, *41*, 629–638. [CrossRef] [PubMed]
- Kameya, S.; Fujinami, K.; Ueno, S.; Hayashi, T.; Kuniyoshi, K.; Ideta, R.; Kikuchi, S.; Kubota, D.; Yoshitake, K.; Katagiri, S.; et al. Phenotypical Characteristics of POC1B-Associated Retinopathy in Japanese Cohort: Cone Dystrophy with Normal Funduscopic Appearance. *Invest. Ophthalmol. Vis. Sci.* 2019, 60, 3432–3446. [CrossRef]
- Grover, S.; Fishman, G.A.; Alexander, K.R.; Anderson, R.J.; Derlacki, D.J. Visual acuity impairment in patients with retinitis pigmentosa. *Ophthalmology* 1996, 103, 1593–1600. [CrossRef]
- 40. Wang, J.; Zhang, V.W.; Feng, Y.; Tian, X.; Li, F.Y.; Truong, C.; Wang, G.; Chiang, P.W.; Lewis, R.A.; Wong, L.J. Dependable and efficient clinical utility of target capture-based deep sequencing in molecular diagnosis of retinitis pigmentosa. *Invest. Ophthalmol. Vis. Sci.* **2014**, *55*, 6213–6223. [CrossRef] [PubMed]
- Carss, K.J.; Arno, G.; Erwood, M.; Stephens, J.; Sanchis-Juan, A.; Hull, S.; Megy, K.; Grozeva, D.; Dewhurst, E.; Malka, S.; et al. Comprehensive Rare Variant Analysis via Whole-Genome Sequencing to Determine the Molecular Pathology of Inherited Retinal Disease. *Am. J. Hum. Genet.* 2017, 100, 75–90. [CrossRef] [PubMed]
- Kurata, K.; Hosono, K.; Hotta, Y. Clinical and genetic findings of a Japanese patient with RP1-related autosomal recessive retinitis pigmentosa. Doc. Ophthalmol. 2018, 137, 47–56. [CrossRef] [PubMed]
- Wang, P.; Li, S.; Sun, W.; Xiao, X.; Jia, X.; Liu, M.; Xu, L.; Long, Y.; Zhang, Q. An Ophthalmic Targeted Exome Sequencing Panel as a Powerful Tool to Identify Causative Mutations in Patients Suspected of Hereditary Eye Diseases. *Transl. Vis. Sci. Technol.* 2019, 8, 21. [CrossRef] [PubMed]
- Chen, L.J.; Lai, T.Y.; Tam, P.O.; Chiang, S.W.; Zhang, X.; Lam, S.; Lai, R.Y.; Lam, D.S.; Pang, C.P. Compound heterozygosity of two novel truncation mutations in RP1 causing autosomal recessive retinitis pigmentosa. *Investig. Ophthalmol. Vis. Sci.* 2010, 51, 2236–2242. [CrossRef] [PubMed]
- 45. Audo, I.; Mohand-Saïd, S.; Dhaenens, C.M.; Germain, A.; Orhan, E.; Antonio, A.; Hamel, C.; Sahel, J.A.; Bhattacharya, S.S.; Zeitz, C. RP1 and autosomal dominant rod-cone dystrophy: Novel mutations, a review of published variants, and genotype-phenotype correlation. *Hum. Mutat.* **2012**, *33*, 73–80. [CrossRef]
- 46. Singh, H.P.; Jalali, S.; Narayanan, R.; Kannabiran, C. Genetic analysis of Indian families with autosomal recessive retinitis pigmentosa by homozygosity screening. *Investig. Ophthalmol. Vis. Sci.* **2009**, *50*, 4065–4071. [CrossRef]
- Perez-Carro, R.; Corton, M.; Sanchez-Navarro, I.; Zurita, O.; Sanchez-Bolivar, N.; Sanchez-Alcudia, R.; Lelieveld, S.H.; Aller, E.; Lopez-Martinez, M.A.; Lopez-Molina, M.I.; et al. Panel-based NGS Reveals Novel Pathogenic Mutations in Autosomal Recessive Retinitis Pigmentosa. *Sci. Rep.* 2016, *6*, 19531. [CrossRef]
- Li, S.; Yang, M.; Liu, W.; Liu, Y.; Zhang, L.; Yang, Y.; Sundaresan, P.; Yang, Z.; Zhu, X. Targeted Next-Generation Sequencing Reveals Novel RP1 Mutations in Autosomal Recessive Retinitis Pigmentosa. *Genet. Test. Mol. Biomark.* 2018, 22, 109–114. [CrossRef]
- Riazuddin, S.A.; Zulfiqar, F.; Zhang, Q.; Sergeev, Y.V.; Qazi, Z.A.; Husnain, T.; Caruso, R.; Riazuddin, S.; Sieving, P.A.; Hejtmancik, J.F. Autosomal recessive retinitis pigmentosa is associated with mutations in RP1 in three consanguineous Pakistani families. *Investig. Ophthalmol. Vis. Sci.* 2005, 46, 2264–2270. [CrossRef]
- 50. Aldahmesh, M.A.; Safieh, L.A.; Alkuraya, H.; Al-Rajhi, A.; Shamseldin, H.; Hashem, M.; Alzahrani, F.; Khan, A.O.; Alqahtani, F.; Rahbeeni, Z.; et al. Molecular characterization of retinitis pigmentosa in Saudi Arabia. *Mol. Vis.* **2009**, *15*, 2464–2469.
- 51. Zhang, X.; Chen, L.J.; Law, J.P.; Lai, T.Y.; Chiang, S.W.; Tam, P.O.; Chu, K.Y.; Wang, N.; Zhang, M.; Pang, C.P. Differential pattern of RP1 mutations in retinitis pigmentosa. *Mol. Vis.* **2010**, *16*, 1353–1360.
- 52. Eisenberger, T.; Neuhaus, C.; Khan, A.O.; Decker, C.; Preising, M.N.; Friedburg, C.; Bieg, A.; Gliem, M.; Charbel Issa, P.; Holz, F.G.; et al. Increasing the yield in targeted next-generation sequencing by implicating CNV analysis, non-coding exons and the overall variant load: The example of retinal dystrophies. *PLoS ONE* **2013**, *8*, e78496. [CrossRef]

- 53. Xu, Y.; Guan, L.; Shen, T.; Zhang, J.; Xiao, X.; Jiang, H.; Li, S.; Yang, J.; Jia, X.; Yin, Y.; et al. Mutations of 60 known causative genes in 157 families with retinitis pigmentosa based on exome sequencing. *Hum. Genet.* **2014**, *133*, 1255–1271. [CrossRef] [PubMed]
- Beheshtian, M.; Saee Rad, S.; Babanejad, M.; Mohseni, M.; Hashemi, H.; Eshghabadi, A.; Hajizadeh, F.; Akbari, M.R.; Kahrizi, K.; Riazi Esfahani, M.; et al. Impact of whole exome sequencing among Iranian patients with autosomal recessive retinitis pigmentosa. *Arch. Iran. Med.* 2015, *18*, 776–785. [PubMed]
- Zhao, L.; Wang, F.; Wang, H.; Li, Y.; Alexander, S.; Wang, K.; Willoughby, C.E.; Zaneveld, J.E.; Jiang, L.; Soens, Z.T.; et al. Next-generation sequencing-based molecular diagnosis of 82 retinitis pigmentosa probands from Northern Ireland. *Hum. Genet.* 2015, 134, 217–230. [CrossRef]
- 56. Huang, L.; Zhang, Q.; Huang, X.; Qu, C.; Ma, S.; Mao, Y.; Yang, J.; Li, Y.; Li, Y.; Tan, C.; et al. Mutation screening in genes known to be responsible for Retinitis Pigmentosa in 98 Small Han Chinese Families. *Sci. Rep.* **2017**, *7*, 1948. [CrossRef] [PubMed]
- 57. Ezquerra-Inchausti, M.; Anasagasti, A.; Barandika, O.; Garay-Aramburu, G.; Galdós, M.; López de Munain, A.; Irigoyen, C.; Ruiz-Ederra, J. A new approach based on targeted pooled DNA sequencing identifies novel mutations in patients with Inherited Retinal Dystrophies. *Sci. Rep.* **2018**, *8*, 15457. [CrossRef]
- 58. Neveling, K.; Collin, R.W.; Gilissen, C.; van Huet, R.A.; Visser, L.; Kwint, M.P.; Gijsen, S.J.; Zonneveld, M.N.; Wieskamp, N.; de Ligt, J.; et al. Next-generation genetic testing for retinitis pigmentosa. *Hum. Mutat.* **2012**, *33*, 963–972. [CrossRef]
- Mendez-Vidal, C.; Bravo-Gil, N.; Gonzalez-Del Pozo, M.; Vela-Boza, A.; Dopazo, J.; Borrego, S.; Antinolo, G. Novel RP1 mutations and a recurrent BBS1 variant explain the co-existence of two distinct retinal phenotypes in the same pedigree. *BMC Genet.* 2014, 15, 143. [CrossRef]
- Leitch, C.C.; Zaghloul, N.A.; Davis, E.E.; Stoetzel, C.; Diaz-Font, A.; Rix, S.; Alfadhel, M.; Lewis, R.A.; Eyaid, W.; Banin, E.; et al. Hypomorphic mutations in syndromic encephalocele genes are associated with Bardet-Biedl syndrome. *Nat. Genet.* 2008, 40, 443–448. [CrossRef]
- 61. Badano, J.L.; Katsanis, N. Beyond Mendel: An evolving view of human genetic disease transmission. *Nat. Rev. Genet.* 2002, *3*, 779–789. [CrossRef] [PubMed]
- 62. Alfano, G.; Kruczek, P.M.; Shah, A.Z.; Kramarz, B.; Jeffery, G.; Zelhof, A.C.; Bhattacharya, S.S. EYS Is a Protein Associated with the Ciliary Axoneme in Rods and Cones. *PLoS ONE* **2016**, *11*, e0166397. [CrossRef] [PubMed]