RHEUMATOLOGY ADVANCES IN PRACTICE

Letter to the Editor (Case report)

Rheumatology Advances in Practice 2020;0:1–2 doi: 10.1093/rap/rkaa038

Ocular involvement in Behçet's disease: relevance of new diagnostic tools

Key message

 Spectral domain optical coherence tomography and optical coherence tomography angiography can be valuable for recognizing early retinal ischaemic changes in patients with Behcet's disease.

SIR, Ocular involvement in Behçet's disease (BD) is characterized by a relapsing non-granulomatous uveitis that can affect both the anterior and the posterior segment of the eye, often causing a decrease of visual acuity that can progress to blindness [1]. This takes place particularly when the recurrent inflammatory flares of the disease translate to damage of the posterior eye segment, leading to a permanent injury of the retinal vasculature [1]. The early identification of disease activity is still challenging, although its prompt recognition can decrease the risk of poor visual outcome [2]. Spectral domain optical coherence tomography (SD-OCT) and optical coherence tomography angiography (OCTA) could complement the nformation provided by the standard fluorescein angiography (FA).

Herein, we report the case of a 39-year-old Caucasian man with BD, who came to our department for his annual evaluation. The patient gave written informed consent for this case report. Seven years ago, he was diagnosed with BD based on the recurrence of oral and genital ulcers, skin lesions and a positive pathergy test. He also had an anterior right uveitis and an asymmetrical polyarthritis, currently deserving only a low-dose of methylprednisolone (4 mg/day). His medical history was otherwise unremarkable.

At current presentation, he reported that two episodes of transient bilateral scotomas had occurred 3 months before. His best-corrected visual acuity was 20/20 in the right eye (OD) and 20/25 in the left eye (OS). Both fundus examination and FA were normal. However, SD-OCT revealed a bilateral limited area of severe thinning of the retinal inner nuclear layer, indicating a partial collapse of the overlying retinal structures (Fig. 1A and B). Complementary information was provided by OCTA, which showed bilaterally an isolated ischaemia of the deep capillary plexus corresponding to the atrophic lesions detected by SD-OCT (Fig. 1C and D). These findings, documenting subtle ischaemic changes, were

consistent with the chronic evolution of a paracentral acute middle maculopathy. Therefore, AZA 100 mg/day (1.5 mg/kg/day) was added to the therapy, and we planned a tighter ocular follow-up aimed to identify further ocular disease progression.

The retinal capillary network is a multilayered structure, composed of the superficial, intermediate and deep capillary plexuses [3]. FA, the current reference method for the assessment of posterior ocular involvement in BD, allows only a two-dimensional study of the superficial retinal circulation, and frequently, the damage to retinal vessels limits the reliable assessment of disease activity [3]. SDOCT better defines the morphology of the retina, whereas OCTA can evaluate its superficial and deep circulation separately, simulating angiographic images [2, 4]. Through these techniques, we identified the ocular involvement of our patient, whose deep retinal capillary plexus was severely affected. Indeed, paracentral acute middle maculopathy, whose clinical course might be asymptomatic or characterized by transient or persistent paracentral scotomas, is caused by a focal ischaemia of the deep capillary plexus [5]. This disorder can be detected in eyes with compromised retinal arterial circulation in the absence of FA abnormalities as an isolated phenomenon or as the expression of an underlying systemic disease, as occurred in our patient [4, 5]. The posterior eye involvement is a prognostic factor of poor visual prognosis, especially in young men. In our patient, we added a dose of AZA apt to allow a better control of the disease, because our findings were the expression of a past ocular flare, probably responsible for the scotomas. In the subsequent 6 months, the patient did not experience further episodes of scotomas.

SD-OCT and OCTA, by yielding an in-depth investigation of retinal vascular pathologies, could allow us to identify unrecognized ocular BD cases. In fact, our SD-OCT and OCTA findings are in line with those of a recent study reporting that patients with a diagnosis of BD and without significant FA perfusion abnormalities did have significant damage of the deep capillary plexus [6]. It is conceivable that the ischaemia of the deep capillary plexus, situated in a watershed region of oxygen supply, might be an early expression of BD. This could also account for the progressive loss of vision observed in some patients with BD and negative FA findings and could possibly be useful screening tools for this condition [7]. Therefore, methods appropriate for exploring the retinal circulation more accurately might provide evidence for earlier stages of the disease.

Overall, the findings we obtained with SD-OCT and OCTA would suggest that the prevalence of ocular involvement might be higher than expected in BD. This might have implications for treatment, such as a lower

Fig. 1 Spectral domain optical coherence tomography and optical coherence tomography angiographic features of paracentral acute middle maculopathy

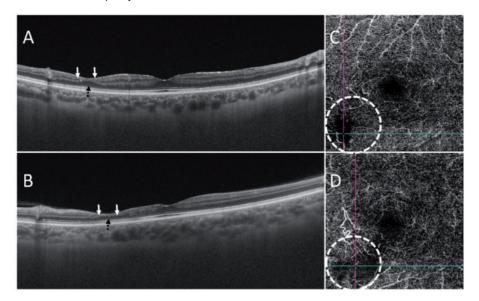

Spectral domain optical coherence tomography scan of the right (A) and left (B) eye reveals thinning of the inner nuclear layer (top arrows) and irregularity of the outer plexiform layer (bottom interrupted arrow). Optical coherence tomography angiography scan shows the corresponding area of non-perfused deep capillary plexus (dashed circle) in the right (C) and left (D) eye.

threshold for starting a therapy. In summary, the present case outlines that SD-OCT and OCTA can be of value in the evaluation and monitoring of BD patients. These techniques might provide a more comprehensive assessment of retinal inflammatory involvement, revealing subtle ischaemic changes that precede clinically overt ocular BD.

Funding: No specific funding was received from any bodies in the public, commercial or not-for-profit sectors to carry out the work described in this article.

Disclosure statement: The authors have declared no conflicts of interest.

Maria Giulia Tinti^{1,2} (b), Filippo Vaira³, Michele Inglese¹, Gaetano Serviddio², Salvatore De Cosmo¹, Daniela Marotto⁴ and Angelo De Cata¹

¹Unit of Internal Medicine, 'Casa Sollievo della Sofferenza' Hospital, IRCCS, San Giovanni Rotondo, ²Department of Medical and Surgical Sciences, University of Foggia, Foggia, ³Vaira Ophthalmology Clinic, Manfredonia and ⁴Rheumatology Unit, ATS Sardegna, 'P. Dettori' Hospital, Tempio Pausania, Italy Accepted 04 August 2020

Correspondence to: Maria Giulia Tinti, Unit of Internal Medicine, 'Casa Sollievo della Sofferenza' Hospital, IRCCS, Viale Cappuccini, 1, 71013 San Giovanni Rotondo, Italy. E-mail: mariagiulia.tinti@gmail.com

References

- 1 Deuter CME, Kötter I, Wallace GR et al. Behçet's disease: ocular effects and treatment. Prog Retin Eye Res 2008;27:111–36.
- 2 Dingerkus VLS, Munk MR, Brinkmann MP et al. Optical coherence tomography angiography (OCTA) as a new diagnostic tool in uveitis. J Ophthalmic Inflamm Infect 2019;9:10.
- 3 Campbell J, Zhang M, Hwang TS et al. Detailed vascular anatomy of the human retina by projection-resolved optical coherence tomography angiography. Sci Rep 2017;7: 42201
- 4 Sarraf D, Rahimy E, Fawzi AA et al. Paracentral acute middle maculopathy: a new variant of acute macular neuroretinopathy associated with retinal capillary ischemia. JAMA Ophthalmol 2013;131:1275–87.
- 5 Bakhoum MF, Freund KB, Dolz-Marco R et al. Paracentral acute middle maculopathy and the ischemic cascade associated with retinal vascular occlusion. Am J Ophthalmol 2018;195:143–53.
- 6 Raafat KA, Allam RSHM, Medhat BM. Optical coherence tomography angiography findings in patients with nonocular Behçet disease. Retina 2019;39:1607–12.
- 7 Emre S, Güven-Yılmaz S, Ulusoy MO, Ateş H. Optical coherence tomography angiography findings in Behcet patients. Int Ophthalmol 2019;39:2391–9.

2 https://academic.oup.com/rheumap