

Case Reports

Traumatic Hip Dislocation in an NCAA DI Football Player with Occult Sequelae: A Case Report

Daniel W Safford¹^a, Marisa Pontillo², Brian J Sennett²

¹ Department of Physical Therapy, Arcadia University; Good Shepherd Penn Partners, Penn Therapy & Fitness, ² Department of Orthopedic Surgery, University of Pennsylvania Health System

Keywords: return to sport, trauma, football, hip dislocation https://doi.org/10.26603/001c.28229

International Journal of Sports Physical Therapy

Vol. 16, Issue 5, 2021

Background and Purpose

American football generates the most sports-related injuries in the United States, with tackling as the leading injury mechanism. Overall injury rate at the collegiate level has been reported as 8.61 per 1,000 athlete exposures (AEs) – twice the rate of high school levels; competition injury rates are reported as high as 36.94/1000 AEs. Traumatic hip dislocation is an uncommon injury typically arising from high-energy axial impact with only 2-5.5% occurring during sports activities.

Case Description

A 22-year-old NCAA Division I football defensive back who experienced extreme left hip pain following contact with another player with his hip flexed during a game was diagnosed with a type 1 posterior hip dislocation, a grade 1 medial collateral ligament sprain with concomitant posterior thigh and hip muscle strains. Key impairments were limited left lower extremity motor performance, range of motion deficits, left hip pain, and diminished function and weight-bearing ability.

Outcomes

The athlete reintegrated into typical defensive back off-season training approximately four to five months post injury without restrictions, however presented with new anterior hip pain seven months post injury revealing occult sequelae requiring surgical intervention. He was able to return to full play the following football season.

Discussion

This case report describes the successful return to sport of a Division I football player who sustained a traumatic posterior hip dislocation and complicated course including surgical intervention secondary to associated sequelae.

Level of Evidence

5

BACKGROUND AND PURPOSE

American football generates the most sports-related injuries in the United States, with tackling as the leading injury mechanism.¹ Overall injury rate at the collegiate level has been reported as 8.61 per 1,000 athlete exposures (AEs) – twice the rate of high school levels;¹ competition injury rates are reported as high as 36.94/1000 AEs.² These injuries can be difficult to manage secondary to potential uncommon diagnoses, multiple concurrent diagnoses, and the paucity of literature describing management, especially regarding later phases of rehabilitation and return to sport criteria.

Traumatic hip dislocation is an uncommon injury typ-

Corresponding author:
 Daniel W Safford, ab PT, DPT, MAT, OCS, CSCS,
 Department of Physical Therapy, Arcadia University
 450 S Easton Road, Glenside, PA, USA 19038
 saffordd@arcadia.edu

ically arising from high-energy axial impact.^{3,4} The most common cause is motor vehicle accident accounting for between 70-84% of such injuries,^{4,5} followed by falls,⁴ with only 2-5.5% occurring during sports activities.⁵ Posterior dislocations have been reported to represent 85-92% of these injuries,^{3,5} generally occurring with the hip in a flexed and adducted position.⁴ Associated local compounding injuries may include acetabular, femoral, or pelvic fractures, femoral head cartilage damage, vascular or ligamentous injury, soft-tissue disruption, and neural involvement,³⁻⁶ all of which may negatively impact prognosis. Sequelae of posterior dislocations of particular concern are avascular necrosis (AVN) and post-traumatic arthritis, which have reported incidences as high as 40% and 55%, respectively. Higher rates are associated with increased severity of injury and delayed joint reduction (over 12 hours from injury).^{6,7}

Multiple classification systems exist for posterior hip dislocation. Two common systems are the Thompson-Epstein and Milford and Stewart classifications, based on radiologic and functional stability findings respectively (Appendix).⁴

Upon suspected hip dislocation, acquisition of anterior to posterior radiographic plain films is indicated to confirm the diagnosis.^{4,8,9} Some debate exists on whether oblique or Judet films are routine, however they help elucidate the presence of a posterior acetabular wall fracture which is the most common acetabular fracture in posterior dislocations.^{8,9}

In the absence of femoral neck and acetabular fractures, closed reduction is immediately indicated.^{3,8} If closed reduction is not possible, then open reduction is indicated.³ Following relocation, confirmatory repeat radiographs should be performed in conjunction with computed tomography to assess for femoral head integrity and intra-articular loose bodies.^{8–10} Magnetic resonance imaging (MRI) may be warranted to further assess for soft-tissue involvement.^{8–10} MRI has demonstrated limited ability to identify onset of avascular necrosis acutely, but may be effective and appropriate to be repeated at 6-12 weeks after injury.^{8,9} Arthroscopic intervention may be warranted pending severity of findings for capsular or labral involvement, intra-articular loose bodies, or chondral lesions.^{10,11}

Minimal description of conservative management and rehabilitation for football athletes following traumatic hip dislocation exists in the literature. Cooper et al.¹² reported the case of a professional running back who experienced a hip subluxation with posterior acetabular fracture with onset of aseptic necrosis identified by MRI six weeks after injury. He was able to return to play after after eight months of conservative management, however there is minimal detail presented in the report of said conservative care. Yates et al.⁵ described a single case of a high school football player that experienced a posterior hip dislocation who completed conservative care in five months and successfully completed the following football season. Philippon et al.¹³ reported on 14 cases of professional athletes that required arthroscopic intervention after hip dislocation (12 posterior), all of whom returned to full play. Of those cases, five were football players, and three of them did not undergo surgery until greater than 90 days after injury, implying failed conservative management. However, their conserva-

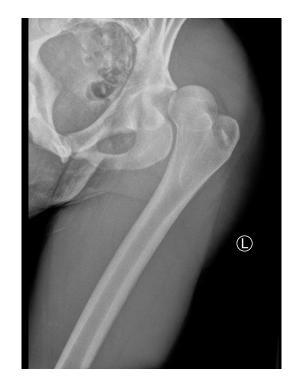

Figure 1A. Plain film radiograph of left hip demonstrating posterior dislocation

tive care course was not described. While a number of postsurgical hip dislocation rehabilitation protocols exist,^{14,15} the authors were unable to find any other published detailed rehabilitation progressions for football players post closed reduction hip dislocation.

CASE DESCRIPTION

The subject of this case is a 22-year-old NCAA Division I football defensive back who experienced extreme left hip pain following contact with another player with his hip flexed during an early season game. The subject was informed that data collected regarding the case would be submitted for publication.

The on-field medical team transported the subject to a nearby emergency room where plain film radiographs revealed a posterior left hip dislocation (Figures <u>1A-B</u>), negative for fracture, along with mild pre-existing femoral head CAM deformities bilaterally, thus, the diagnosis was consistent with a type 1 dislocation.

The left hip was reduced (Figures <u>2A-B</u>) and the subject was instructed to be non-weight-bearing on the left lower extremity with bilateral axillary crutches for two weeks, followed by adding 25% weightbearing each week thereafter to weight bearing as tolerated while maintaining standard posterior hip precautions (no hip flexion greater than 90°, no hip adduction, no hip internal rotation) for a total of six weeks. Magnetic resonance imaging was also performed of the left knee and findings indicated a "low grade" left medial collateral ligament sprain.

Three weeks after injury the subject had a chief complaint of ongoing limited function and left hip, knee, and posterior thigh pain. Primary personal goals were full re-

Range of Motion	Active Range of Motion, Left	Active Range of Motion, Right	Passive Range of Motion, Left	Passive Range of Motion, Right
Hip flexion			15-107°	0-120°
Hip External Rotation at 90°			30°	40°
Hip Internal Rotation at 90°			20°, painful	40°
Knee flexion	0-130°	0-137°		

Grey indicates not tested.

Table 2. Manual muscle test findings at initial examination.

Manual Muscle Test (out of 5)	Left	Right
Hip Extension	4-	5-
Hip Flexion	4-	4+
Hip Abduction	3+	4-
Hip External Rotation at 90°	4-	4
Knee Extension	4+	5
Knee Flexion	4+ painful	5

turn to sport without fear of repeated dislocation.

EXAMINATION

The subject presented to the clinic approximately three weeks after the injury ambulating with bilateral axillary crutches and apparently weight-bearing at approximately 75% on the left lower extremity (LLE), although he had been instructed to be no greater than 25% weight-bearing at that time. He reported 2/10 on the numeric pain rating scale (NPRS) at rest, located in the anterior left hip region, and 5/ 10 at worst with mild rotational movements in the left hip, knee, and posterior thigh. The subject demonstrated limited left lower extremity range of motion (ROM) and motor performance detailed in Tables 1 & 2.

The subject reported medial left knee pain with active end range left knee flexion, and had an empty endfeel secondary to pain with gentle left hip internal rotation, flexion, and extension. The subject presented with positive grade 1 left knee valgus stress test (mild pain, no gapping apparent), and tenderness to palpation in the left psoas, distal biceps femoris, and medial collateral ligament. Resisted left knee flexion reproduced the subject's posterior mid-thigh complaint. The subject's static right lower extremity balance was within normal limits, however the left was not tested in consideration of precautions. He presented with a positive trace left knee effusion as assessed by sweep test and recorded a 51/80 on the Lower Extremity Functional Scale. Dermatomal light touch was intact and deep tendon reflexes were 1+ throughout bilateral lower extremities.

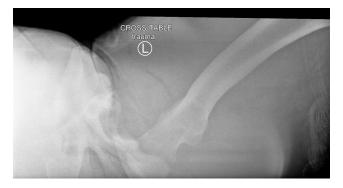

Figure 1B. Cross-table plain film radiograph of left hip following dislocation.

CLINICAL IMPRESSION

The subject presented with impaired left lower extremity motor performance, range of motion deficits, pain, and diminished function and weight-bearing ability consistent with status post traumatic posterior dislocation of the left hip, with secondary soft tissue injury around the hip joint, a grade 1 left MCL sprain, and a grade 1 hamstring strain.

INTERVENTION

The subject was progressed through a phased formal physical therapy program, averaging two visits per week over 14 weeks with multi-modal care including weekly consults

Goal	Interventions	End of Phase Status
Strengthen Left Lower Extremity Musculature	Clamshells and sidelying hip abduction with pillow between knees, supine bridging, hook lying hip adduction on ball – performed 2-3 sets to submaximal fatigue *posterior hip precautions observed with all exercises	 Normalized Gait Minimal to no pain at rest & with prescribed exer- cise Improved hip strength *Poor weight- bearing precautions adherence noted
Reduce Pain & Improve Tissue Quality	IASTM 4 & STM $^{\beta}$ to L knee flexors and L hip flexors, eccentric L knee flexion in prone	
Increase Weight Bearing Tolerance & Control	Weight shifts, protected leg press, partial squats overground, partial squats on tilt board, gait training with decreasing assistive device	
Aerobic Conditioning	Upright cycling – moderate intensity	
Upper Extremity Conditioning	Supervised seated upper extremity resistance exercise	

[¥]Instrument Assisted Soft Tissue Mobilization, ^βSoft Tissue Mobilization

with the team physician and the athletic department. Following the 14 weeks, full return to sport was facilitated by the athletic program's athletic training and strength and conditioning staff. Loading of the left hip and lower extremity was carefully controlled throughout the course of care utilizing rating of perceived exertion,^{16,17} percentage of pre-injury 1-repetition-maximum (1RM), and a rolling 1.1-1.2 acute to chronic workload ratio^{18–20} (ACWR) for prescribed resistance exercise, return to run, and plyometric activities.

ACUTE PHASE (0-6 WEEKS) (TABLE 3)

This phase emphasized pain reduction, appropriate healing of affected tissues, strengthening of LLE in protected ranges, and re-introduction of weight-bearing (WB) activity with normalization of gait. The subject was instructed by his physician to be non-weightbearing (NWB) on the LLE until two weeks post-reduction, and then to progress to weightbearing as tolerated (WBAT) at six weeks. The subject demonstrated poor adherence to WB precautions in nonclinical areas and was educated at evaluation and thereafter about appropriate percentage of WB. Posterior hip precautions were placed until six weeks post-reduction. Initial treatment included instrument-assisted soft tissue mobilization (IASTM) to the left hamstrings and medial knee region, and manual techniques to reduce left psoas spasm. Progressive resistance exercise (PRE) was prescribed in NWB positions emphasizing left hip external rotators and extensors while avoiding hip ROM precautions, and eccentric training of left knee flexor musculature. As precautions allowed, the subject was encouraged to begin WB with lateral shifting in standing and protected leg press activity, progressing to partial squatting on stable and unstable surfaces. Gait training was performed to normalize gait and progress from bilateral axillary crutch use to single crutch, and then no assistive device. Aerobic and upper extremity conditioning were achieved with progressive moderate intensity upright cycling and seated UE resistance exercise supervised by strength and conditioning staff. After six weeks the subject demonstrated normalized gait, normalized left hip ROM (hip flexion 0-115°, IR 30° at 90° flexion), reported minimal pain at rest and with prescribed activities, and demonstrated improved left hip motor performance, exhibited by hand-held dynamometer and manual muscle tests.

INTERMEDIATE PHASE 1 (6-10 WEEKS) (TABLE 4)

This phase emphasized progressive loading of the left lower extremity and reintroduction of non-contact impact activity. The subject performed progressive unilateral leg press beginning at 50% pre-injury 1-repetition-max (1RM), elevated conventional barbell deadlift of 50% pre-injury 1RM,

Goal	Intervention	End of Phase Status
Strengthen Left Lower Extremity Musculature	Unilateral leg press & elevated conventional barbell deadlift (50% pre- injury 1-repetition max), kettlebell goblet squats (<100lb) – 3 sets to 6-7 RPE [†] , 1.1-1.2 ACWR [‡] progression	 Multiple 5 min bouts of running without pain 60% preinjury 1-repetitionmax unilateral leg press & el-
Introduce Impact Activity	Elliptical & Pool Running x 2 weeks Return to run program (2min x2 at start) after successful pool running	 evated conventional deadlift Single leg stance on stable
Kinetic Chain Stability	Varied planks, physioball bridges, half-kneeling chops, sidestepping and kickbacks with bands – performed 2-3 sets to fatigue	surface with ball toss
Proprioceptive Training	Single leg stance on unstable surfaces, single leg stance with multi- directional rebounder ball toss – 3x30sec ea, 10-15 minutes per visit	

Table 4. Intermediate Phase 1, 6-10 Weeks, 2 visits per week

[†]Rating of Perceived Exertion, [‡]Acute to Chronic Workload Ratio

Table 5. Intermediate Phase 2	10-14 Weeks.	1-2 visits per week
Tuble 5. Interniculate I hase 2	, IO II MCCRD	I a visito per week

Goal	Intervention	End of Phase Status
Increase Plyometric Ability & Impact Activity Tolerance	Progressive double-leg to single-leg plyometrics (e.g., box jumps and lateral jumps – initiated at 12-inch height), progressive sprinting program	 Lateral single leg jumps with sprint start
Increase Agility with Non-Contact Sport- Specific Movement	Progression from single plane to multiplanar agilities (e.g., T and pro-agility drills) with incorporation of sport-specific movement and stimuli/cues Position-specific non-contact drills	 36-inch double leg box jumps Single leg stance on unstable sur- faces with pertur- bation 70% pre-injury 1RM PRE all non- Olympic lifts Sets of 40yd x 8 sprints Non-contact drills
Continue to Increase Hip Strength & Control	Continue progressive resistance exercise and increase perturbations during single leg stance activity	

and kettlebell goblet squats beginning at 20lb progressing up to 100lb by 10 weeks post-injury. He was prescribed progressive elliptical and pool running aerobic activity for two weeks, followed by initiation of a gradual return to run program beginning with two bouts of 2 minutes of running on the treadmill. Core and hip strengthening interventions included various planks, bridging with physioball, half-kneeling cable column chops, and sidestepping and kickbacks with elastic bands at the ankles. Gentle stretching was prescribed for the left hip flexors and knee flexors. Balance training was performed with single leg stance on unstable surfaces and multi-directional rebounder ball toss on stable surfaces. The subject was barred from performing plyometrics, Olympic lifts, and any agility activities. After 10 weeks the subject was able to asymptomatically perform multiple bouts of five minutes of easy pace running on treadmill and artificial turf, 60% preinjury 1RM elevated conventional deadlift and left single leg press, and single leg stance on stable surfaces with external perturbation.

INTERMEDIATE PHASE 2 (10-14 WEEKS) (TABLE 5)

This phase emphasized return to plyometric impact activity, agilities, and non-contact sport-specific movement. The subject was prescribed low-intensity single plane agilities without cutting movements, progressing to multiplanar tasks with greater intensity, such as T- and pro-agility style drills with integration of non-contact sport-specific movements. Low-intensity double leg plyometrics were initiated progressing to single leg plyometrics with an emphasis on left hip external rotation control. He initiated a progressive sprinting program during this phase, and performed varied single leg static balance exercises on unstable surfaces with external perturbations. At the end of this phase the subject was able to asymptomatically perform lateral single leg jumps into alternate direction sprint starts, 36-inch double leg box jumps, single leg stance on unstable surfaces with perturbation, 70% of pre-injury 1RM resistance exercise on all non-Olympic lifts (e.g., trap-bar deadlift, elevated conventional deadlift, barbell squat, kettlebell squat), sets of 8 x 40 yard sprints, and all non-contact drills prescribed.

RETURN TO SPORT PHASE

The subject completed the return to sport phase with the athletic training and strength and conditioning staff. Formal physical therapy care was ended since he had asymptomatically performed the majority of non-contact sport activity and his athletic program staff provided extensive monitoring and care to continue guiding his return to full participation. He successfully returned to a normal training schedule without restrictions for that point in the off-season.

OUTCOME

Three months following initial injury the subject was asymptomatically performing the majority of non-contact sport activity and training. He was restricted from contact, >80%1RM lower extremity PRE, and Olympic lifts (e.g., clean variations, snatch, jerk). Following a one to two week visit to home the subject returned and continued care with athletic training and strength and conditioning staff. He reintegrated into typical defensive back off-season training approximately four to five months post injury without restrictions.

At seven months post injury, the subject returned to his team physician with report of "pinching" in his anterior left hip with rotational agilities and movements. The physician noted normal strength and range of motion of the left hip, but positive clinical tests for acetabular or labral involvement. A magnetic resonance arthrogram was ordered, which revealed an osteochondral lesion of the superomedial femoral head with underlying intense subchondral marrow signal abnormality and overlying near-full to full thickness cartilage defect of 12x5 mm. There was additional full thickness cartilage delamination with chondral flap posterior and inferior to the osteochondral lesion of 6x6 mm along with a partial thickness, non-detached tear of the anterior labrum, which extended superiorly to the anterosuperior labrum (Figures 3A-B). Mild incipient subclinical avascular necrosis was identified in weightbearing regions of the femoral head.

In consideration of imaging results the subject was recommended the options of a trial of intra-articular corticosteroid injection with prescribed rest or surgical intervention including cartilaginous debridement. The subject selected the surgical option and underwent the surgical procedure almost immediately, which consisted of 10 to 2 o'clock left labral repair with cam osteoplasty and acetabular chondroplasty including; femoral head chondral debridement, iliofemoral capsular thermal plication, loose body removal with anterior inferior iliac spine decompression, and injection of plasma rich platelets and Supartz[™] (synthetic joint lubrication).

The subject successfully completed the initial post-surgical protocol at a third-party facility, passed the Vail Hip Sports Test,²¹ completed a transitional period of physical therapy at the collegiate facility, and was cleared for reintegration into sport approximately four months post operatively. He was able to return to full play in the following football season. Figure 4 details the full course from injury to return to sport the next season.

DISCUSSION

This case report describes the successful return to sport of a Division I football player who sustained a traumatic pos-

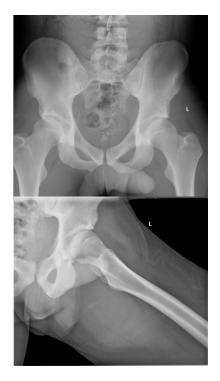

Figures 2A & 2B. Plain film radiographs of left hip and pelvis, anterior posterior view, and 'frog leg' position following successful reduction.

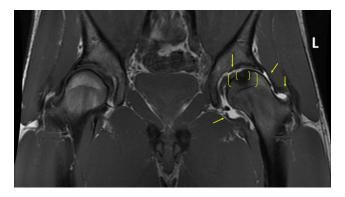

Figure 3A. Coronal T1 – eight months post-injury with subchondral marrow edema (large bracket), femoral head cartilage defect (small bracket), and inflammation throughout the joint capsule (arrows).

terior hip dislocation and complicated course secondary to associated sequelae. Avascular necrosis, chondral lesions, and local soft tissue injury are common sequelae following posterior dislocation,^{3–6} while AVN is often asymptomatic in its early stages. This subject denied pain symptoms throughout the rehabilitative process and may have experienced an asymptomatic onset. He was closely monitored by a multidisciplinary team including the Chief of Sports Medicine for the school's associated medical system; two experienced, board-certified physical therapists; the athletic training and strength and conditioning staff; along with coaches, teammates, and family. Thus, it would be surprising if the subject was experiencing symptoms without detection from this team. However, the subject was in a position of team leadership with inherent pressures to perform, demonstrated a consistently positive overall affect and strong work ethic, and was highly motivated. The subject did not report symptoms until they limited his activity – typical of elite athletes – and these psychosocial aspects speculatively may have contributed to a delayed report of onset.

Interestingly, the subject had idiopathic, pre-existing bilateral femoral cam deformities, with alpha angles of 60 degrees. Cam deformities have been noted to potentially contribute to likelihood of posterior dislocation,²² and may predispose an individual to a greater incidence of femoral acetabular impingement and labral tears that was later diagnosed in this subject.¹⁰ As such, the cam deformity was reduced during surgery via cam osteochondroplasty.

Magnetic Resonance Arthrogram is an appropriate imaging choice for this subject's presentation after return of symptoms.¹⁰ Similar patients should be referred to their physician upon recurrence or worsening of apparent intraarticular hip pain following posterior dislocation. In consideration of potential occult processes intermittent repeat imaging to examine for potential osteochondral and soft tissue pathology may be warranted in later stages of rehabilitation.

There is almost no published guidance available for conservative rehabilitation of football athletes following posterior hip dislocation. However, the authors were relatively confident that this subject was appropriately progressed using an algorithmic approach to loading based upon preinjury 1RM's with observance of consensus safe acute to chronic workload ratios^{18–20} for PRE and impact activity, in conjunction with consideration of expected tissue healing time and monitoring of subject symptom irritability. A case presented by Yates et al⁵ included a five-month rehabilitation progression initiated with primarily non-weightbearing progressive resistance exercise (PRE) followed by pool activity to protected squat and leg press training in the second month. That subject was progressed to functional training and low intensity plyometrics in the third month after injury. Running, sprinting, and agility activities were added the following month after demonstrating normalized hop testing. Criteria for release from formal care and return to sport included no pain or difficulty with exercise program and an 80 out of 80 on the Lower Extremity Functional Scale (LEFS). The conceptual progression described in this case report was in agreement with the case study by Yates et al,⁵ but certain aspects were at a higher level due to the nature of this subject's ability. A rolling acute to chronic workload ratio of 1.1-1.2^{20,23} was used for progression of PRE and impact activity. Impact was reintroduced using less than bodyweight aquatic therapy activities before double to single leg plyometric progressions.

Additionally, patients presenting with type 1 injuries⁴ without fracture with expedient closed reduction – as in this case – have a better prognosis.^{4,6,7} Dumont et al¹⁰ recommend a structured physical therapy rehabilitation program and that general return to play after 10 weeks is "reasonable" if the patient is asymptomatic. The subject in this case was cleared for return to sport more conservatively at greater than 14 weeks after injury. However, despite the op-

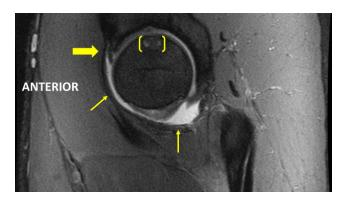

Figure 3B. magnetic resonance arthrogram, sagittal proton density weighted fat suppressed view, eight months post dislocation with femoral head cartilage lesion (bracket), anterior labral pathology (large arrow), and synovial inflammation (small arrows).

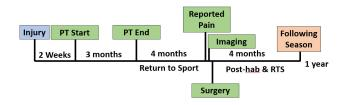

Figure 4. Timeline of entire case from initial injury to return to sport in the following season.

timistic initial prognosis, cautious and meticulously progressed management, and close multidisciplinary monitoring, the subject experienced common sequelae upon full return to activity requiring surgical intervention.

This report was limited by several factors. Minimal information was available regarding the subject's training during the approximately four-month period between ending the initial physical therapy course of care and discovery of occult sequelae leading to surgery. The subject's activity level outside of the clinical and athletic training environments is relatively unknown except based on subject report. Minimal information regarding post-operative care is available. The outcome of this report may not be generalizable to others secondary to the individual characteristics of this subject.

CONCLUSION

This case highlights the plan of care for a 22-year-old NCAA Division I football defensive back who sustained a traumatic posterior hip dislocation and required surgery to address occult sequelae discovered seven months after the injury. The subject was able to return to full play the following season demonstrating that return to play for an elite contactsport athlete following traumatic posterior hip dislocation is possible. CONFLICTS OF INTEREST

None

Submitted: November 25, 2020 CDT, Accepted: August 19, 2021 CDT



This is an open-access article distributed under the terms of the Creative Commons Attribution 4.0 International License (CCBY-NC-SA-4.0). View this license's legal deed at https://creativecommons.org/licenses/by-nc-sa/4.0 and legal code at https://creativecommons.org/licenses/by-nc-sa/4.0/legalcode for more information.

REFERENCES

1. Olson DE, Sikka RS, Hamilton A, Krohn A. Football injuries: current concepts. *Curr Sports Med Rep*. 2011;10(5):290-298. <u>doi:10.1249/JSR.0b013e31822d4</u> 029

2. Kerr ZY, Cortes N, Ambegaonkar JP, et al. he epidemiology of injuries in middle school football, 2015-2017: The advancing healthcare initiatives for underserved students project. *Am J Sports Med*. 2019;47(4):933-941. <u>doi:10.1177/0363546518825361</u>

3. Sanders S, Tejwani N, Egol KA. Traumatic hip dislocation--a review. *Bull NYU Hosp Jt Dis*. 2010;68(2):91-96.

4. Pallia CS, Scott RE, Chao DJ. Traumatic hip dislocation in athletes. *Curr Sports Med Rep*. 2002;1(6):338-345. <u>doi:10.1249/00149619-20021200</u> <u>0-00007</u>

5. Yates C, Bandy WD, Blasier RD. Traumatic dislocation of the hip in a high school football player. *Phys Ther.* 2008;88(6):780-788. <u>doi:10.2522/ptj.20070</u> 298

6. Kellam P, Ostrum RF. Systematic Review and Meta-Analysis of Avascular Necrosis and Posttraumatic Arthritis After Traumatic Hip Dislocation. *J Orthop Trauma*. 2016;30(1):10-16. <u>doi:10.1097/bot.00000000</u> <u>00000419</u>

7. Ahmed G, Shiraz S, Riaz M, Ibrahim T. Late versus early reduction in traumatic hip dislocations: a metaanalysis. *Eur J Orthop Surg Traumatol*. 2017;27(8):1109-1116. <u>doi:10.1007/s00590-017-198</u> <u>8-7</u>

8. Mandell JC, Marshall RA, Weaver MJ, Harris MB, Sodickson AD, Khurana B. Traumatic hip dislocation: what the orthopedic surgeon wants to know. *Radiographics*. 2017;37(7):2181-2201. <u>doi:10.1148/r</u> <u>g.2017170012</u>

9. Shindle MK, Ranawat AS, Kelly BT. Diagnosis and management of traumatic and atraumatic hip instability in the athletic patient. *Clin Sports Med*. 2006;25(2):309-326, ix-x. <u>doi:10.1016/j.csm.2005.12.0</u> 03

10. Dumont GD. Hip instability: current concepts and treatment option. *Clin Sports Med*. 2016;35(3):435-447. doi:10.1016/j.csm.2016.02.008

11. Begly JP, Robins B, Youm T. Arthroscopic Treatment of Traumatic Hip Dislocation. *J Am Acad Orthop Surg.* 2016;24(5):309-317. <u>doi:10.5435/jaaos-</u> <u>d-15-00088</u> 12. Cooper DE, Warren RF, Barnes R. Traumatic subluxation of the hip resulting in aseptic necrosis and chondrolysis in a professional football player. *Am J Sports Med.* 1991;19(3):322-324. doi:10.1177/036354 659101900319

13. Philippon MJ, Kuppersmith DA, Wolff AB, Briggs KK. Arthroscopic findings following traumatic hip dislocation in 14 professional athletes. *Arthroscopy*. 2009;25(2):169-174. doi:10.1016/j.arthro.2008.09.013

14. HSS Rehabilitation Department Sports Medicine. *Hip Dislocation Surgical Guidelines*. Center for Hip Pain and Preservation

15. University of Wisconsin Sports Medicine. Rehabilitation Guidelines for Surgical Hip Dislocation.

16. Arney BE, Glover R, Fusco A, et al. Comparison of RPE (rating of perceived exertion) scales for session RPE. *Int J Sports Physiol Perform*. 2019;14(7):994-996. doi:10.1123/ijspp.2018-0637

17. Gearhart RE, Goss FL, Lagally KM, Jakicic JM, Gallagher J, Robertson RJ. Standardized scaling procedures for rating perceived exertion during resistance exercise. *J Strength Cond Res.* 2001;15(3):320-325.

18. Hulin BT, Gabbett TJ, Lawson DW, Caputi P, Sampson JA. The acute:chronic workload ratio predicts injury: high chronic workload may decrease injury risk in elite rugby league players. *Br J Sports Med.* 2016;50(4):231-236. doi:10.1136/bjsports-201 <u>5-094817</u>

19. Weiss KJ, Allen SV, McGuigan MR, Whatman CS. The relationship between training load and injury in men's professional basketball. *Int J Sports Physiol Perform*. 2017;12(9):1238-1242. doi:10.1123/ijspp.201 <u>6-0726</u>

20. Gabbett TJ. The training-injury prevention paradox: should athletes be training smarter and harder? *Br J Sports Med.* 2016;50(5):273-280. doi:10.1 136/bjsports-2015-095788

21. Bolia I, Briggs KK, Locks R, Utsunomiya H, Philippon MJ. Association of hip strength with the hip sports test: a functional test to measure athlete's ability to return to sport activity after hip arthroscopy. *Orthopaedic Journal of Sports Medicine*. 2017;5(7_suppl6). doi:10.1177/2325967117s00426 22. Steppacher SD, Albers CE, Siebenrock KA, Tannast M, Ganz R. Femoroacetabular impingement predisposes to traumatic posterior hip dislocation. *Clin Orthop Relat Res.* 2013;471(6):1937-1943. <u>doi:1</u>0.1007/s11999-013-2863-4

23. Maupin D, Schram B, Canetti E, Orr R. The relationship between acute: chronic workload ratios and injury risk in sports: a systematic review. *Open Access J Sports Med.* 2020;11:51-75. doi:10.2147/oajsm.s231405

SUPPLEMENTARY MATERIALS

Appendix 1

Download: https://ijspt.scholasticahq.com/article/28229-traumatic-hip-dislocation-in-an-ncaa-di-football-player-withoccult-sequelae-a-case-report/attachment/70983.docx