



Case report 🦲



## Extensive drug resistant (XDR) Acinetobacter baumannii parappendicular-related infection in a hydrocephalus patient with ventriculoperitoneal shunt: a case report

#### Cucunawangsih Cucunawangsih, Akhil Deepak Vatvani, Kalis Waren

**Corresponding author:** Cucunawangsih Cucunawangsih, Faculty of Medicine, Universitas Pelita Harapan, Tangerang, Indonesia. cucunawangsih.fk@uph.edu

Received: 05 Jul 2020 - Accepted: 20 Jul 2020 - Published: 27 Jul 2020

Keywords: Neurosurgery, Acinetobacter baumanii, tigecycline

**Copyright:** Cucunawangsih Cucunawangsih et al. Pan African Medical Journal (ISSN: 1937-8688). This is an Open Access article distributed under the terms of the Creative Commons Attribution International 4.0 License (https://creativecommons.org/licenses/by/4.0/), which permits unrestricted use, distribution, and reproduction in any medium, provided the original work is properly cited.

**Cite this article:** Cucunawangsih Cucunawangsih et al. Extensive drug resistant (XDR) *Acinetobacter baumannii* parappendicular-related infection in a hydrocephalus patient with ventriculoperitoneal shunt: a case report. Pan African Medical Journal. 2020;36(218). 10.11604/pamj.2020.36.218.24822

Available online at: https://www.panafrican-med-journal.com//content/article/36/218/full

Extensive drug resistant (XDR) Acinetobacter baumannii parappendicular-related infection in a hydrocephalus patient with ventriculoperitoneal shunt: a case report

Cucunawangsih Cucunawangsih<sup>1,&</sup>, Akhil Deepak Vatvani<sup>2</sup>, Kalis Waren<sup>2</sup>

<sup>1</sup>Faculty of Medicine, Universitas Pelita Harapan, Tangerang, Indonesia, <sup>2</sup>Department of Microbiology, Faculty of Medicine, Universitas Pelita Harapan, Tangerang, Indonesia

#### \*Corresponding author

Cucunawangsih Cucunawangsih, Faculty of Medicine, Universitas Pelita Harapan, Tangerang, Indonesia

# Article 👌

### **Abstract**

Ventricular infection due to XDR-Acinetobacter baumanii (A. baumanii) is the most severe complication after neurosurgery which associated with high morbidity and mortality. Managing A. baumanii ventriculitis/shunt infection and multiple brain abscesses is challenging since its nature that tends to be pandrug resistant to all antibiotics used. Thus, we present the first such case with problems in administration based on the available data.

### Introduction

Malfunction of ventriculo peritoneal (VP) shunt or external ventricular drainage (EVD) insertion closely related with post-neurosurgical infection which leads to longer hospitalization stay, higher costs, morbidity and mortality rate [1,2]. A. baumannii has become an important hospital pathogen as its ability to tolerate drying and promote resistance to various classes of antibiotics [1, 3]. This makes it challenging in treating this organism. The effective treatment of intraventricular and intravenous tigecycline and/or colistin has been reported [1, 4, 5]. In this case, we present a severe case of ventriculitis and brain abscess XDR-A. baumannii post tumor removal and VP shunt implantation treated without intraventricular use of antibiotic.

### **Patient and observation**

A 15-year-old female patient came to our emergency department with complains of generalized abdominal pain and tenderness in the past two days along with fever, nausea, vomiting, diarrhea and generalized weakness. The patient had a history of germinoma two years ago that was treated using open tumor removal surgery, gamma knife radiosurgery and chemotherapy. VP shunt was also placed due to obstructive hydrocephalus. The patient was then sent for whole abdominal computed tomography (CT) scan and the result was suggestive for parappendicular



abscess along with free fluid in the pelvic cavity. Explorative laparotomy was then carried out which showed that there was a perforated appendix with pus around it. Post-surgery, the patient was diagnosed with sepsis. Head magnetic resonance imaging (MRI) was then carried out due to loss of consciousness and sepsis. MRI results were suggestive for ventriculitis, periventricular abscess and multiple cerebral abscesses. An EVD was carried out. Culture of cerebrospinal fluid (CSF) and peritoneal fluid on MacConkey (Figure 1) were both positive for A. baumannii (polymyxin B susceptibility was not tested) and were found to be resistant to 19 of the 20 drugs tested except for tigecycline (MIC =  $1\mu g/ml$ ) (Table 1). For this patient, meropenem 1g intravenous every 8 hours was started as empirical therapy. With this available data, a few days later antibiotic therapy was changed to intravenous tigecycline (100mg first then 50mg every 12 hours) without intraventricular administration. Repeated CSF culture still revealed XDR-A. baumnaii in which the patient did not show any significant clinical improvement and passed away after a while.

### Discussion

Acinetobacter baumanii opportunist is an gram-negative bacillus that is aerobic. pleomorphic, non-motile, catalase (+) and oxidative (-). It is one of the most common pathogens associated with hospital acquired infection, which has varied clinical presentation from bacteremia to post-neurosurgical infection [2, 3, 6]. This bacterium is able to ally multiple drug-resistant genes, resulting in carbapenem-resistant Acinetobacter baumannii (CRAB) to pandrug resistance which have emerged become a main pathogen among critically ill or impaired immunity individual [1, 6]. Neurosurgical patients with medical devices, such as VP shunt or EVD are highly at risk getting hospital-acquired meningitis or ventriculitis [7]. There was an increased incidence of intracranial postneurosurgical infection by A. baumanii, which has consequences in patient's management due to





fewer available antibiotics option [2, 6, 7]. Difficulties are strongly related to the regulation of the drugs, reporting of infections caused by these bacteria to clinical practice [4, 8]. Moreover, the increased resistance of A. baumannii against firstline antibiotics, which it makes challenging to cure commercially available potent using antibiotics [6, 9]. Due to the poor effectively of many intravenous antibiotics penetrate the bloodbrain barrier, intrathecal polymyxin B together with intravenous  $\beta$ -lactam or tigecycline become a choice therapy [1, 2, 4-6]. The effectiveness of combining therapeutic strategy with intraventricular colistin has produced favorable clinical outcomes, although it has not been well studied [1, 2]. The use of antibiotic combination, whether empirical or targeted, has not been proven. Therapeutic management using antibiotics usually unsuccessful; alone is hence internal/external devices are needed for removal followed by antibiotics administration [9].

In our case, the reason for using meropenem (1), it has been stated that MDR organisms' exhibit weakened virulence compared to other more susceptible pathogens of the same species (2), the pandrug organisms probably not indigenous patients using a long-term broad-spectrum antibiotics, whilst the definitive pathogen may not be isolated [9, 10]. High dose of meropenem have claimed successful eradication in some cases, but it was not sensitive for our patient along with a failed trial of complete meropenem therapy before starting tigecycline [7]. A case in China reported successful treated of XDR-A. baumanii ventriculitis using intravenous (100mg first and continued 50mg q12h) and intraventricular (2mg q12h) tigecycline with good clinical outcome [4]. Since, the use of polymixin B is inhibited commercially in our country, this led us use antibiotics systematically. Eventually, we have to meropenem and tigecycline without use intraventricular administration and our treatment did not lead to a good response. Culture of single or multiple CSF, shunt/drain and blood should be done as per-IDSA guideline for patients with ventriculoperitoneal shunt infection. Monitoring of CSF culture is also recommended to ensure that thev become negative. In patients with ventriculoperitoneal shunt infections, single or multiple CSF cultures, shunt/drain and blood must be performed according to per-IDSA guidelines. Monitoring CSF cultures is also recommended to confirm they become negative [9, 10]. In our case, multiple culture, CSF and hematology parameter were done in order to monitoring the outcome of patient. However, follow up culture still revealed with XDR-A. baumanii. Although tigecycline is safe to use and has successful eradication in numerous data, modes of combination therapy still have better results.

#### Conclusion

MDR/XDR-A. baumnaii is an important pathogen of hospital acquired infection with antibiotic option is limited. Therefore, management of A. baumannii intracranial infection is challenging for many physicians. It requires a combination of various routes and types of antibiotics in order to clear the infection.

### **Competing interests**

The authors declare no competing interests.

### **Authors' contributions**

Cucunawangsih analyzed and interpreted the patient data regarding microbiological, other result and did the proofreading, revising and validation of the article. Akhil Deepak Vatvani and Kalis Waren wrote the draft of manuscript. All the authors have read and agreed to the final manuscript.

### **Table and figure**

**Table 1**: antibiotic susceptibility of CSF andperitoneal fluid culture

**Figure 1**: the culture appearance of *Acinetobacter baumannii* colonies on MacConkey agar



### References

- Shrestha GS, Tamang S, Paneru HJ, Shrestha PS, Keyal N, Acharya SP *et al.* Colistin and tigecycline for management of external ventricular device-related ventriculitis due to multidrug-resistant Acinetobacter baumanii. J Neurosci Rural Pract. 2016;7(3): 450-452. PubMed | Google Scholar
- Chen FM, Deng X, Wang Z, Wang L, Wang K, Gao L. Treatment of severe ventriculitis caused by extensively drug-resistant Acinetobacter baumnaii by intraventricular lavage and administration of colistin. Infect Drug Resist. 2019;12: 241-247. PubMed | Google Scholar
- Viehman JA, Nguyen MH, Doi Y. Treatment option for carbapenem-resistant and extensively drug-resistant Acinetobacter baumanii infection. Drugs. 2014;74(12): 1315-1333. PubMed | Google Scholar
- 4. Liu Y, Pu Z, Zhao M. Case report of saccessful treatment of extensively drug-resistant Acinetobacter baumanii ventriculitis with intravenous plus intraventricular tigecycline. Antimicrob Agents Chemother. 2018;62(11): e01625-18. PubMed | Google Scholar

- Long W, Yuan J, Liu J, Liu J, Wu M, Chen X *et al.* Multidrug resistant brain abscess due to Acinetobacter baumanii ventriculitis cleared by intraventricular and intravenous tigecycline therapy: a case report and review of literature. Front Neurol. 2018;9: 518. PubMed| Google Scholar
- Howard A, O'Donoghue, Feeney A, Sleator RD. Acinetobacter baumanii: an emerging opportunistic pathogen. Virulence. 2012;3(3): 243-250. PubMed | Google Scholar
- Syed RA. Multi drug resistant Acinetobacter baumanii infection in post traumatic hydrocephalus: a case report. Merit Res J Med Med Sci. 2013;1(2): 14-17.
- Mahoney D, Porter D, Albur M. Successful treatment of multicompartmental cerebral ventriculitis caused by Acinetobacter baumanii. ID Cases. 2018;11: 1-2. PubMed| Google Scholar
- Demoz GT, Alebachew M, Legesse Y, Ayalneh B. Treatment of ventriculoperitoneal shunt infection and ventriculitis caused by Acinetobacter baumanii: a case report. J Med Case Rep. 2018;12(1): 141. PubMed| Google Scholar
- 10. Tunkel AR, Hasbun R, Bhimraj A, Byers K, Kaplan SL, Scheld WM *et al.* 2017 infectious diseases society of America's clinical practice guidelines for healthcare-associated ventriculitis and meningitis. CID. 2017;64(6): e43-e65. **PubMed | Google Scholar**



Table 1: antibiotic susceptibility of CSF and peritoneal fluid culture				
Antibiotics tested	CSF		Peritoneal fluid	
	SIR <sup>1</sup>	MIC <sup>2</sup>	SIR <sup>1</sup>	MIC <sup>2</sup>
Cefazolin	R	≥ 64	R	≥ 64
Cefoperazone*	R	NA	R	NA
Cefotaxime*	R	NA	R	NA
Ceftazidime	R	≥ 64	R	≥ 64
Ceftriaxone	R	≥ 64	R	≥ 64
Cefepime	R	≥ 64	R	≥ 64
Gentamicin	R	≥ 64	R	≥ 64
Amikacin	R	≥ 64	R	≥ 64
Ampicillin	R	≥ 32	R	≥ 32
Ampicillin/sulbactam	R	≥ 32	R	≥ 32
Cefoperazone/sulbactam*	R	NA	R	NA
Piperacillin/tazobactam	R	≥ 128	R	≥ 128
Trimethoprim/sulfamethoxazole	R	≥ 320	R	≥320
Aztreonam	R	≥ 64	R	≥ 64
Imipenem*	R	NA	R	NA
Meropenem	R	≥ 64	R	≥ 16
Fosfomycin*	R	NA	R	NA
Tigecycline	S	1	S	1
Ciprofloxacin	R	≥ 4	R	≥ 4
Levofloxacin*	R	NA	R	NA
<sup>1</sup> SIR = Sensitive/Intermediate/Resistant; <sup>2</sup> MIC = Minimum Inhibitory Concentration. MIC values expressed in $\mu$ g/ml; *Antibiotics susceptibility testing was done using disk diffusion method				

## Article 👌



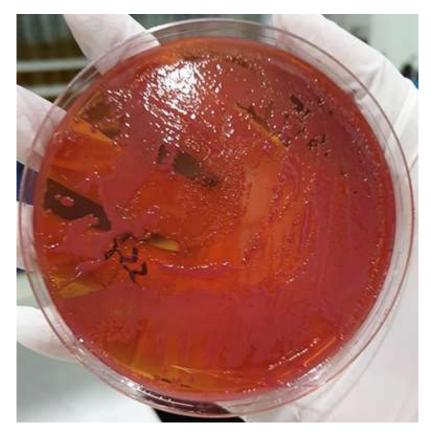

**Figure 1:** the culture appearance of *Acinetobacter baumannii* colonies on MacConkey agar