JKMS

Review Article Basic Medical Sciences

Check for updates

Complications of Nasopharyngeal Swabs and Safe Procedures for COVID-19 Testing Based on Anatomical Knowledge

Dai Hyun Kim ^(b),^{1,2} Dasom Kim ^(b),² Jee Won Moon ^(b),³ Sung-Won Chae ^(b),^{3*} and Im Joo Rhyu ^(b),^{2,4*}

¹Department of Dermatology, Korea University College of Medicine, Seoul, Korea ²Department of Anatomy, Korea University College of Medicine, Seoul, Korea ³Department of Otorhinolaryngology-Head and Neck Surgery, Korea University Guro Hospital, Korea University Medicine, Seoul, Korea ⁴Division of Brain Korea 21 Plus Program for Biomedical Science, Korea University College of Medicine, Seoul, Korea

ABSTRACT

Nasopharyngeal swabs have been widely to prevent the spread of coronavirus disease 2019 (COVID-19). Nasopharyngeal COVID-19 testing is a generally safe and well-tolerated procedure, but numerous complications have been reported in the media. Therefore, the present study aimed to review and document adverse events and suggest procedural references to minimize preventable but often underestimated risks. A total of 27 articles were selected for the review of 842 related documents in PubMed, Embase, and KoreaMed. The complications related to nasopharyngeal COVID-19 testing were reported to be rarely happened, ranging from 0.0012 to 0.026%. Frequently documented adverse events were retained swabs, epistaxis, and cerebrospinal fluid leakage, often associated with high-risk factors, including severe septal deviations, pre-existing skull base defects, and previous sinus or transsphenoidal pituitary surgery. Appropriate techniques based on sufficient anatomical knowledge are mandatory for clinicians to perform nasopharyngeal COVID-19 testing. The nasal floor can be predicted by the line between the nostril and external ear canal. For safe testing, the angle of swab insertion in the nasal passage should remain within 30° of the nasal floor. The swab was gently inserted along the nasal septum just above the nasal floor to the nasopharynx and remained on the nasopharynx for several seconds before removal. Forceful insertion should be attempted, and alternative examinations should be considered, especially in vulnerable patients. In conclusion, patients and clinicians should be aware of rare but possible complications and associated highrisk factors. The suggested procedural pearls enable more comfortable and safe nasopharyngeal COVID-19 testing for both clinicians and patients.

Keywords: Nasopharyngeal Swab; COVID-19 Testing; Complications; Procedural Reference; Risk Factors

INTRODUCTION

The nasopharyngeal swab and rapid antigen detection test or reverse transcriptionpolymerase chain reaction (RT-PCR) have been performed more than average of 600,000 and

OPEN ACCESS

Received: Feb 23, 2022 Accepted: Feb 25, 2022 Published online: Mar 10, 2022

Address for Correspondence:

Sung-Won Chae, MD, PhD

Department of Otorhinolaryngology-Head and Neck Surgery, Korea University Guro Hospital, Korea University Medicine, 148 Gurodong-ro, Guro-gu, Seoul 08308, Korea. Email: koreachae@gmail.com

Im Joo Rhyu, MD, PhD

Department of Anatomy, Korea University College of Medicine, 73 Goryeodae-ro, Seongbuk-gu, Seoul 02841, Korea. Email: irhyu@korea.ac.kr

*Sung-Won Chae and Im Joo Rhyu cocorresponded to this work.

© 2022 The Korean Academy of Medical Sciences.

This is an Open Access article distributed under the terms of the Creative Commons Attribution Non-Commercial License (https:// creativecommons.org/licenses/by-nc/4.0/) which permits unrestricted non-commercial use, distribution, and reproduction in any medium, provided the original work is properly cited.

ORCID iDs

Dai Hyun Kim D https://orcid.org/0000-0002-3546-2366 Dasom Kim D https://orcid.org/0000-0002-7817-3652

Generated by 🛟 xmlinkpres

JKMS

Jee Won Moon 厄

https://orcid.org/0000-0003-2307-1824 Sung-Won Chae https://orcid.org/0000-0001-6401-352X Im Joo Rhyu https://orcid.org/0000-0002-5558-6278

Funding

This research was supported by the Basic Science Research Program through the National Research Foundation of Korea (NRF), funded by the Korean Ministry of Science and ICT (MSIT) (grant No. 2020R1F1A1077244).

Disclosure

All authors have no potential conflicts of interest to disclose.

Author Contributions

Conceptualization: Rhyu IJ. Data curation: Rhyu IJ, Kim DH. Formal analysis: Rhyu IJ, Kim D. Funding acquisition: Rhyu IJ. Investigation: Kim DH, Kim D, Moon JW. Methodology: Rhyu IJ, Chae S, Kim DH. Validation: Rhyu IJ, Chae S, Kim DH. Visualization: Chae S, Moon JW. Writing - original draft: Kim DH. Writing review & editing: Rhyu IJ, Chae S. 3,000,000 times daily in South Korea¹ and USA,² respectively to detect both symptomatic and asymptomatic patients with coronavirus disease 2019 (COVID-19).³⁻⁶ The initial form of swab, Q-tip, was invented by a Polish-American Leo Gerstenzang to clean his child's ears in 1923.^{7,8} The swab gained popularity in the 1950s and is still widely being used in various modified forms from cleaning one's ear in daily lives to COVID-19 testing in quarantine facilities.

The trans-nasal approach to obtain the respiratory tract secretions in the nasopharynx has been regarded as the gold standard for optimal specimen collection of COVID-19 testing with RT-PCR.^{3,9} The examination can also be performed on the anterior nares, middle turbinate, and nasopharynx, but the sensitivity resulting from the specimen collected on the anterior nares and middle turbinates was significantly inferior compared with the results of the nasopharynx.^{3,10} The sensitivity of the rapid antigen detection test using a nasopharyngeal swab was higher than that of the anterior nasal swab often used in the self-performing screening test.⁶ Therefore, the robust trend to proceed with extensive nasopharyngeal COVID-19 testing is expected to continue considering the diagnostic accuracy and general perception that it is a safe and well-tolerated procedure.^{3,11,12}

However, numerous complications, from minor to even fatal ones, have been repetitively reported in the media^{13,14} and literatures^{3,11,12,15-36} although complications required further medical evaluation were rarely happened ranging from 0.0012%²⁴ to 0.026%.²⁰ In addition, excessive quarantine burden and stressful condition of the COVID-19 pandemic^{37,38} occasionally causes uncomfortable testing by the examiner who may not fully understand the nasopharyngeal anatomy or clinically cautious events related to nasopharyngeal swabs.^{11,39} In this study, a literature review of adverse events related to nasopharyngeal COVID-19 testing was performed to raise attention about rare but existing risks. Moreover, authors suggested the procedural references based on nasopharyngeal anatomy for more comfortable and safe nasopharyngeal COVID-19 testing.

COMPLICATIONS RELATED WITH NASOPHARYNGEAL COVID-19 TESTING

Data searches

The PubMed and Embase databases were searched for articles published between 2019 and 2022. KoreaMed was explored between 2010 and 2022 due to the relative shortage of products in the pilot search. The searched keywords included "nasopharyngeal swab," "nasopharynx swab," "nasal swab," "pernasal swab," "rhinopharyngeal swab," "pharyngeal swab," "nasopharyngeal test," "swab stick," "swabbing test," "complications," "safe," "safety," "COVID," "severe acute respiratory syndrome," "coronavirus," "2019nCoV," "nCoV2019" or "HCoV-19," and "NCOVID-19". The literature search focused on human studies and excluded animal experiments. Articles written in English or Korean were included in the database.

Study selection, data extraction, and assessment

A total of 314, 774, and 29 articles were extracted from the initial search through PubMed, Embase, and KoreaMed databases, respectively. After removing duplicate cases, 842 articles remained. The first author fully screened all abstracts and titles of the results to identify articles related to complications due to nasopharyngeal COVID-19 testing. Finally, 27 articles were selected for review.3,11,12,15-36,40,41

Documented complications associated with nasopharyngeal COVID-19 testing

All the researched complications due to nasopharyngeal COVID-19 testing were classified, and the related information is shown (**Table 1**). Retained swabs^{3,12,16-18,20,21,24,26,27,32,35} due to swab fracture during the examination and epistaxis^{3,12,17,24,28,32} were the frequently reported complications. Cerebrospinal fluid (CSF) leakage^{3,11,12,15,22,23,28-30,33,34,36} was a frequently documented serious adverse event requiring prompt attention and evaluation. Nasal septal abscess,^{3,12,17,19,25} and ethmoidal silent syndrome³¹ were also reported as related complications after nasopharyngeal swabbing.

Complications	References	Article type	No. of cases	Combined medical conditions	Evaluation & management
Retained swabs	De Luca et al., 202112,16	Case report	1	Swallowed swab in stomach	GI endoscopy
	Fabbris et al., 2021 ^{3,12,17}	Letter to editor	3	Retained in nasal cavity	Removal under endoscopic view
	Farina and Nelson, 2021 ¹⁸	Letter to editor	1	Swallowed swab in duodenum	GI endoscopy
	Föh et al., 2021 ^{3,12,20}	Letter to editor	2	Retained in nasal cavity, swallowed swab	Nasal endoscopy
	Gaffuri et al., 2021 ^{3,12,21}	Case report	1	Retained in choanal cavity	Flexible bronchoscopy
	Koskinen et al., 2021 <mark>24</mark>	Research letter	4	Retained in nasal cavity	Nasal endoscopy
	Molnár et al., 2021 <mark>26</mark>	Case report	1	Swallowed swab in stomach	GI endoscopy
	Mughal et al., 2020 3,12,27	Case report	1	Retained in nasal cavity	Nasal endoscopy
	Rigante et al., 2021 ³²	Case report	1	Retained behind the septal deviation, epistaxis	Nasal endoscopy, mini-septoplasty, removal of septal spur and swab
	Tümer and Ardıçlı, 2021 ³⁵	Letter to editor	1	Swallowed swab in duodenum	GI endoscopy
Epistaxis	Fabbris et al., 2021 3,12,17	Letter to editor	4	Rupture of a small artery of the olfactory area in one case	Nasal packing or surgical cauterization
	Koskinen et al., 2021 ²⁴	Research letter	4	Local or systemic infection, septum perforation, scarring	Anterior/posterior nasal packing, bipolar coagulation, anterior ethmoidal artery ligation, sphenopalatine artery embolization, local hemostatic, systemic antibiotic
	Ovenden et al., 2021 ²⁸	Case report	1	CSF leakage	Nasal endoscopy
	Rigante et al., 2021 ³²	Case report	1	Retained swab behind the underlying septal deviation	Nasal endoscopy, mini-septoplasty, removal of septal spur and swab
CSF leakage	Agamawi et al., 2021 ¹¹	Case report	1	Sphenoid injury	Endoscopic surgical repair with nasoseptal flap
	Alberola-Amores et al., 2021 ^{3,12,15}	Letter to editor	1	Cribriform plate injury, meningitis	Systemic antibiotics, corticosteroid
	Holmes and Allen, 2021 ²²	Case report	1	Pre-existing meningocele, cribriform plate injury, meningitis, ventriculitis	Systemic antibiotics, corticosteroid, endoscopic surgical repair, ventricul peritoneal shunt placement
	Knížek et al., 2021 23	Case report	1	Cribriform plate injury	Endoscopic surgical repair, systemic antibiotics
	Ovenden et al., 2021 ²⁸	Case report	1	Cribriform plate injury, epistaxis	Nasal endoscopy, conservative management
	Paquin et al., 2021 12,29	Case report	1	Pre-existing encephalocele, cribriform plate injury	Endoscopic surgical repair, bipolar cautery and free mucosal graft
	Rajah et al., 2021 ^{3,12,30}	Case report	1	Pre-existing encephalocele, sphenoid injury	Endoscopic skull base repair, excisio of encephalocele
	Samadian et al., 2021 ³³	Case report	1	Cribriform plate injury	Endoscopic surgical repair
	Sullivan et al., 2020 ^{3,12,34}	Case report	1	Underlying idiopathic intracranial hypertension, pre-existing encephalocele, cribriform plate injury	Endoscopic surgical repair with acellular human dermal matrix, reduction of the encephalocele
	Yilmaz et al., 2021 ³⁶	Case report	1	Past history of minor head trauma, cribriform plate injury	Endoscopic surgical repair with nasoseptal flap
Nasal septal or pharyngeal abscess	Fabbris et al., 2021 ^{3,12,17}	Letter to editor	1	Retained swab, epistaxis	Incision and drainage
	Fazekas et al., 2021 ¹⁹	Case report	1	Preseptal cellulitis, infraorbital abscess	Systemic antibiotics, corticosteroid
	Lapeyre et al., 2021 25	Case report	1	Underlying end stage renal disease, mastoiditis, osteitis, sepsis	Systemic antibiotics
Ethmoidal silent sinus syndrome	Ribeiro et al., 2022 ³¹	Case report	1	Turbinate fracture	Endoscopic surgical repair with parti resection of the left middle turbinate

Tables 1. Summary of previously reported adverse events related to coronavirus disease 2019 nasopharyngeal swab testing

GI = gastrointestinal, CSF = cerebrospinal fluid.

Retained swab

Retained swabs after nasopharyngeal COVID-19 testing have been frequently reported in the literature.^{3,12,16-18,20,21,24,26,27,32,35} Swabs for COVID-19 examination are intrinsically vulnerable to accidental fragmentation due to an inherent breakpoint mechanism for effective transfer to the transport vial, especially in uncooperative or sedated patients.¹² Moreover, accidental hard contact with nasal anatomical structures, including septal spurs and inferior and middle turbinates, are other risk factors for swab fracture.¹² Therefore, clinicians should remember related anatomical structures and check for the presence of structural anomalies including severe septal deviation before testing. Many cases of the retained swab could be managed with nasal endoscopic removal^{17,20,24,27} or sometimes retrieved with a bronchoscope.²¹ In addition, the swab fragments could be found in the gastrointestinal (GI) tract such as the stomach^{16,26} and duodenum,^{18,35} which requires GI endoscopy for retrieval. In one case, a fractured swab was found in the upper part of the nose behind the underlying severe septal deviation and was extracted after mini-septoplasty and septal spur removal.³² The possibility of foreign body ingestion or aspiration should be carefully inspected if the retained swab is not found in the endoscopic evaluation.¹²

Epistaxis

Epistaxis is one of the most common adverse events associated with nasopharyngeal COVID-19 testing. A total of sixteen cases of epistaxis were reported as a result of nasopharyngeal swab.^{3,12,17,24,28,32} Highly vascular nasal mucosa is prone to mechanical trauma by the swab and bleeding, especially in the circumstances of an inflamed upper respiratory tract in COVID-19 patients, an elderly person who takes anticoagulation medications, or a person with intranasal anatomical variations including septal deviations.^{3,12} Most of the cases were self-limiting or could be managed with nasal packing.^{3,12,17} However, potentially life threatening bleeds were also reported and additional procedures including bipolar coagulation, artery ligation, and embolization were required for proper hemostasis.²⁴ The anatomical area of epistaxis often determines the progress because most cases of anterior bleed could be easily managed with firm external nasal pressure; however, posterior bleeds frequently require endoscopic cauterization and packing.^{3,17,24} Clinicians should remember to screen risk factors, check the more comfortable side during nasal breathing prior to the procedure, and avoid forceful insertion in the presence of any resistance.^{3,17} In the presence of high-risk factors for bleeding, less invasive evaluation should be considered instead of performing a nasopharyngeal swab.¹²

CSF leakage

The CSF leakage resulting from iatrogenic skull base damage is a potentially fatal adverse event. It is commonly thought to be rare, but severe cases have been reportedly related to nasopharyngeal COVID-19 testing.^{11,15,22,23,28-30,33,34,36} Traumatic CSF leakage after nasopharyngeal COVID-19 testing is usually manifested as unilateral clear rhinorrhea, persistent headache, or salty or metallic taste postnasal drip within 48 hours after the procedure.^{11,22,29,30,33,34,36} The amount of rhinorrhea tends to increase with bending forward and Valsalva maneuver.^{11,22,29,30} The majority of CSF leakage originated from damage in the cribriform plate (**Fig. 1A**),^{15,22,23,28,29,33,34,36} and sometimes the sphenoid area.^{11,30} A beta-2-transferrin assay with the sample of rhinorrhea can confirm the diagnosis of CSF leakage.^{11,15,22,28,30,33,34} A beta-2-transferrin assay is a sensitive and specific diagnostic tool for CSF leakage because it is only found in CSF, perilymph, and vitreous humor.²² Computed tomography and/or magnetic resonance imaging are required to locate traumatic damage or sometimes pre-existing skull base defects with encephalocele^{29,30,34} or meningocele.²²

Patients who show CSF leakage should remain on strict bed rest, maintain head elevation to 30 degrees, and avoid blowing their nose, coughing, and performing strenuous exercise.²² CSF leakage can be treated with endoscopic surgical repair in most cases, but further management, including systemic antibiotics and corticosteroids, is required when meningitis is complicated.^{3,12,15,22} Clinicians should check for a history of septal deviations, pre-existing skull base defects, previous sinus or trans-sphenoidal pituitary surgery, and other possible concerns for a skull base injury before testing.^{3,11,34} After confirmation of the high-risk factors, alternative examinations such as modified nasopharyngeal swab through the trans-oral way or saliva swab should be considered to prevent potentially lethal complications.^{3,34,42,43} Clinicians should be educated about appropriate angles and depths of swab insertion before nasopharyngeal COVID-19 testing for safe procedures.

Other complications

The nasal septal or pharyngeal abscess could be due to nasopharyngeal COVID-19 testing.^{3,12,18,19,25} The infectious state could comorbid with cellulitis,¹⁹ mastoiditis, osteitis, and even aggravate to sepsis.²⁵ The treatment methods were incision and drainage¹⁷ and administration of systemic antibiotics.^{19,25} A single case of ethmoidal silent sinus syndrome was also documented after nasopharyngeal swab.³¹ Silent sinus syndrome is manifested as orbital floor depression, enophthalmos, hypoglobus, enlargement of middle nasal meatus, and facial asymmetry due to maxillary sinus atelectasis as a result of chronic obstruction of the sinus drainage.³¹ The traumatic etiology of silent sinus has been rarely documented.^{31,44}

PROCEDURAL REFERENCES FOR SAFE NASOPHARYNGEAL SWAB

Anatomy

Sufficient orientation or simple reminders of the anatomical background related to the procedure is expected to lower the possibility of adverse events demonstrated in the previous section. The important anatomical landmarks to remember are cribriform plate, anterior wall of the sphenoid sinus, anterior nasal spine, and nasal floor (**Fig. 1A**).⁴⁵ The angle of nasopharyngeal swab insertion into the nasal passage should be within 30°, a safe angle, from the nasal floor for safe testing (**Fig. 1A**). Upward swab insertion with angles greater

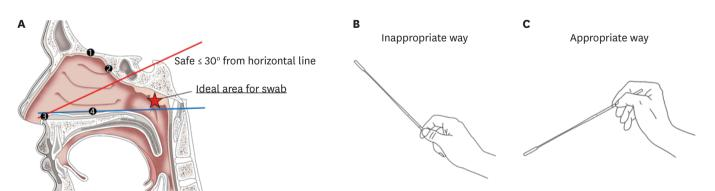

Fig. 1. Basic (A) anatomical and (B, C) procedural background information for a safe nasopharyngeal swab. (A) The blue horizontal line starts from the anterior nasal spine and ends on the external auditory canal. Nasopharyngeal swabs should be performed within 30° from the blue to redline. Clinicians should be cautious not to (B) hold the swab inappropriately and are recommended to (C) grip the swab appropriately. (B) The inappropriate way to hold the swab causes difficulty to enter the safety zone within 30° after passing the anterior nasal spine. 1: cribriform plate; 2: anterior wall of sphenoid sinus; 3: anterior nasal spine; 4: nasal floor.

Reproduced from the article of Mistry et al. (2021).45

than 30° not only results in inadequate sample collection but also can damage the skull base, including the cribriform plate and sphenoid, which can lead to CSF leakage.^{3,12,45} Clinicians could predict the horizontal plane of the nasal floor and full depth of insertion by the line and length between the nostril and the external ear canal, respectively.⁴⁵ Clinicians need to hold the swab in an appropriate way for safe insertion just above the nasal floor, which requires delicate pressing in the lower direction (**Fig. 1B and C**).

History taking and preparation for examination

Past or current medical history should be thoroughly investigated to avoid a preventable high-risk adverse event. The cautious medical history includes recent nasal trauma, surgery, significant septal deviation, chronic obstruction of the nasal passage, known skull base defects with or without encephalocele or meningocele, idiopathic intracranial hypertension, and severe coagulopathy.^{3,12,45,46}

Strict adherence to the respiratory and contact precautions, recommended by the Centers for Disease Control and Prevention (CDC), during the wearing of personal protective equipment (PPE) including a gown, gloves, a qualified respirator, and a face shield is essential.⁴⁶ All personal items and jewelry should be removed before testing.⁴⁷ First, clinicians should wear a protective gown and wash their hands. The next steps are putting on non-sterile gloves and a respirator with a grading of N95 or higher. Finally, the equipment of a face shield is followed for face and eye protection.^{46,47}

Procedure

Clinicians are recommended to ask their patients to take off their face masks and blow their nose to clear possible secretions that hinder effective swab insertion.⁴⁶ Tilting the head slightly backward has been recommended in some studies for a more accessible nasal passage^{30,46} but a safe and effective approach of nasopharyngeal swab does not seem to be significantly related to head extension.⁴⁵ Moreover, a head extension exposes the skull base to trauma if the clinician incorrectly performs the procedure.⁴⁵ Therefore, the recommended procedural steps start from requesting patients to gaze forward with the head positioned on a horizontal plane parallel to the floor.⁴⁷ Clinicians can predict the full depth of swab insertion by measuring the length between the nostril and the external ear canal (Fig. 2A). It is more ideal if the patient is comfortably seated with the back of their head against the headrest.^{47,48} Second, the swab is appropriately held (Fig. 1B and C) and inserted into the nostril 2 to 3 cm parallel to the nasal bridge until it reaches the anterior nasal spine (Fig. 2B). Raise the hand that holds the swab approximately 70° upward at the same position and gently insert the swab along the nasal septum just above the nasal floor to the target area, nasopharynx, considering the anatomical structures of the nasal cavity and its surroundings (Fig. 2C).^{24,45-48} The swab should be kept on the nasopharynx for several seconds and gently pulled back while rotating it within fingers (Fig. 2D).⁴⁶⁻⁴⁸ Forceful movement should be attempted, especially in patients at a high risk of possible complications.24

Handling of the specimen and undressing step

Samples collected on nasopharyngeal swabs were moved to collection tubes by breaking the swab at the groove. Sealed state and labeling should be checked, and surface disinfection should be performed.^{46,48} Taking off PPE is recommended to be observed by other personnel, if possible, to lower the possible risk of contamination.⁴⁶ The first step is to remove the gown and gloves, followed by cleansing hands with decontaminating agents, including alcoholbased solutions. Second, new gloves are worn, and the face shield is removed. Third, we put

JKMS

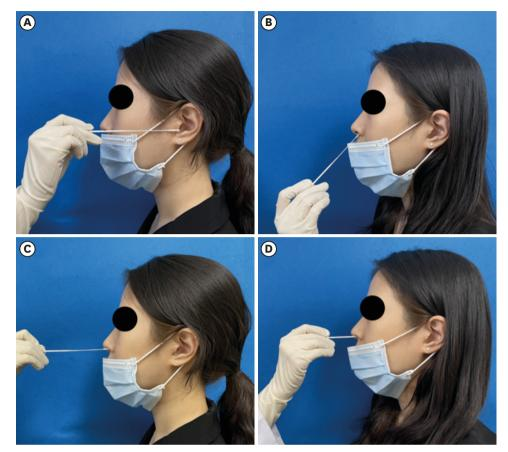

Fig. 2. The ideal procedural steps to obtain a nasopharyngeal swab specimen for coronavirus disease 2019 testing. (A) Before testing, the clinician can predict the full depth of insertion by measuring the length between the nostril and the external ear canal. (B) Insert the swab into the nostril no more than 3 cm parallel to the nasal bridge until reaching the anterior nasal spine. After passing the anterior nasal spine, (C) raise the hand that holds the swab about 70° upward and (D) delicately insert the swab along the nasal septum just above the nasal floor to the target area, nasopharynx. The swab should be stayed on the target area for several seconds and gently pull back the swab while rotating it within fingers, not making big circles with entire hands, to avoid excessive irritation (The pictures were demonstrated by the authors, Moon JW and Chae S with full agreement for publication).

on another pair of new gloves and remove the respirator. Finally, the gloves are removed, and hands are re-washed using decontaminating agents.⁴⁶

CONCLUSIONS

Our study reviewed the literature on possible complications and recommended procedural references for nasopharyngeal COVID-19 testing. Systemic education regarding high-risk factors and nasopharyngeal anatomical structures is expected to lower the incidence of adverse events. Nasopharyngeal swabs have been regarded as a safe and reliable screening tool for COVID-19^{3,48}; however, it is essential to have sufficient anatomical and clinical knowledge for not only accurate examination to minimize the virus spread, but also to protect patients from preventable but often underestimated risks.

REFERENCES

- Korea Disease Control and Prevention Agency (KDCA). COVID-19 vaccination and domestic outbreak status (as of 00:00 am, Feb 20, 2022). http://ncov.mohw.go.kr/tcmBoardView. do?brdId=3&brdGubun=31&dataGubun=&ncvContSeq=6406&contSeq=6406&board_ id=312&gubun=ALL. Updated February 20, 2022. Accessed February 20, 2022.
- 2. Centers for Disease Control and Prevention (CDC). United States COVID-19 Cases, Deaths, and Laboratory Testing (NAATs) by State, Territory, and Jurisdiction. https://covid.cdc.gov/covid-data-tracker/#cases_tests30day. Updated February 19, 2022. Accessed February 19, 2022.
- Clark JH, Pang S, Naclerio RM, Kashima M. Complications of nasal SARS-CoV-2 testing: a review. J Investig Med 2021;69(8):1399-403.
 PUBMED | CROSSREF
- 4. Liu R, Han H, Liu F, Lv Z, Wu K, Liu Y, et al. Positive rate of RT-PCR detection of SARS-CoV-2 infection in 4880 cases from one hospital in Wuhan, China, from Jan to Feb 2020. *Clin Chim Acta* 2020;505:172-5. PUBMED | CROSSREF
- Okoye GA, Kamara HI, Strobeck M, Mellman TA, Kwagyan J, Sullivan A, et al. Diagnostic accuracy of a rapid diagnostic test for the early detection of COVID-19. *J Clin Virol* 2022;147:105023.
 PUBMED | CROSSREF
- Wölfl-Duchek M, Bergmann F, Jorda A, Weber M, Müller M, Seitz T, et al. Sensitivity and specificity of SARS-CoV-2 rapid antigen detection tests using oral, anterior nasal, and nasopharyngeal swabs: a diagnostic accuracy study. *Microbiol Spectr* 2022;10(1):e0202921.
 PUBMED | CROSSREF
- 7. Barton RT. Q-tip otalgia. *JAMA* 1972;220(12):1619. PUBMED | CROSSREF
- Smith M, Darrat I, Seidman M. Otologic complications of cotton swab use: one institution's experience. Laryngoscope 2012;122(2):409-11.
 PUBMED | CROSSREF
- Bwire GM, Majigo MV, Njiro BJ, Mawazo A. Detection profile of SARS-CoV-2 using RT-PCR in different types of clinical specimens: a systematic review and meta-analysis. *J Med Virol* 2021;93(2):719-25.
 PUBMED | CROSSREF
- Lee RA, Herigon JC, Benedetti A, Pollock NR, Denkinger CM. Performance of saliva, oropharyngeal swabs, and nasal swabs for SARS-CoV-2 molecular detection: a systematic review and meta-analysis. *J Clin Microbiol* 2021;59(5):e02881-20.
 PUBMED | CROSSREF
- Agamawi YM, Namin A, Ducic Y. Cerebrospinal fluid leak from COVID-19 swab. *OTO Open* 2021;5(4):2473974X211059104.
 PUBMED | CROSSREF
- Hakimi AA, Goshtasbi K, Kuan EC. Complications associated with nasopharyngeal COVID-19 testing: an analysis of the MAUDE database and literature review. *Am J Rhinol Allergy* 2022;36(2):281-4.
 PUBMED | CROSSREF
- Forbes. Can painful complications arise after a Covid-19 nasal swab test? https://www.forbes.com/ sites/anuradhavaranasi/2021/04/29/can-painful-complications-arise-after-a-covid-19-nasal-swabtest/?sh=7574e69f2e49. Updated February 14, 2022. Accessed February 15, 2022.
- The New York Times. Must this swab go that far up your nose to test for Covid? https://www.nytimes. com/2021/11/18/world/swab-test-covid.html. Updated November 25, 2021. Accessed February 15, 2022.
- Alberola-Amores FJ, Valdeolivas-Urbelz E, Torregrosa-Ortiz M, Álvarez-Sauco M, Alom-Poveda J. Meningitis due to cerebrospinal fluid leak after nasal swab testing for COVID-19. *Eur J Neurol* 2021;28(11):e91-2.
 PUBMED | CROSSREF
- De Luca L, Maltoni S. Is naso-pharyngeal swab always safe for SARS-CoV-2 testing? An unusual, accidental foreign body swallowing. *Clin J Gastroenterol* 2021;14(1):44-7.

 PUBMED | CROSSREF
- Fabbris C, Cestaro W, Menegaldo A, Spinato G, Frezza D, Vijendren A, et al. Is oro/nasopharyngeal swab for SARS-CoV-2 detection a safe procedure? Complications observed among a case series of 4876 consecutive swabs. *Am J Otolaryngol* 2021;42(1):102758.
 PUBMED | CROSSREF
- Farina DA, Nelson KK. How deep is too deep? Gastrointestinal complication of COVID-19 deep nasal swab testing. *Endosc Int Open* 2021;9(11):E1841-2.
 PUBMED | CROSSREF

- Fazekas B, Fazekas B, Darraj E, Jayakumar D. Preseptal cellulitis and infraorbital abscess as a complication of a routine COVID-19 swab. *BMJ Case Rep* 2021;14(5):e241963.
 PUBMED | CROSSREF
- Föh B, Borsche M, Balck A, Taube S, Rupp J, Klein C, et al. Complications of nasal and pharyngeal swabs: a relevant challenge of the COVID-19 pandemic? *Eur Respir J* 2021;57(4):2004004.

 PUBMED I CROSSREF
- Gaffuri M, Capaccio P, Torretta S, Daga M, Zuccotti GV, Pignataro L. An unusual retained choanal foreign body: a possible complication of COVID-19 testing with nasopharyngeal swab. *Ear Nose Throat J.* Forthcoming 2021. DOI: 10.1177/0145561321993933.
- Holmes A, Allen B. Case report: an intracranial complication of COVID-19 nasopharyngeal swab. *Clin Pract Cases Emerg Med* 2021;5(3):341-4.
 PUBMED | CROSSREF
- Knížek Z, Michálek R, Vodicka J, Zdobinská P. Cribriform plate injury after nasal swab testing for COVID-19. *JAMA Otolaryngol Head Neck Surg* 2021;147(10):915-7.
- 24. Koskinen A, Tolvi M, Jauhiainen M, Kekäläinen E, Laulajainen-Hongisto A, Lamminmäki S. Complications of COVID-19 nasopharyngeal swab test. *JAMA Otolaryngol Head Neck Surg* 2021;147(7):672-4. PUBMED | CROSSREF
- Lapeyre M, Coupez E, Ghelis N, Dupuis C. Pharyngeal abscess: a rare complication of repeated nasopharyngeal swabs. *Intensive Care Med* 2021;47(5):612-3.
 PUBMED | CROSSREF
- 26. Molnár D, Zsigmond F, Helfferich F. Safety precautions for self-performed severe acute respiratory syndrome coronavirus 2 tests: a case of a swallowed swab. *Cureus* 2021;13(5):e15297.
 PUBMED | CROSSREF
- Mughal Z, Luff E, Okonkwo O, Hall CE. Test, test, test a complication of testing for coronavirus disease 2019 with nasal swabs. *J Laryngol Otol* 2020;134(7):646-9.
 PUBMED | CROSSREF
- Ovenden C, Bulshara V, Patel S, Vsykocil E, Valentine R, Psaltis A, et al. COVID-19 nasopharyngeal swab causing a traumatic cerebrospinal fluid leak. *ANZ J Surg* 2021;91(5):1021-2.

 PUBMED | CROSSREF
- Paquin R, Ryan L, Vale FL, Rutkowski M, Byrd JK. CSF leak after COVID-19 nasopharyngeal swab: a case report. *Laryngoscope* 2021;131(9):1927-9.
 PUBMED | CROSSREF
- 30. Rajah J, Lee J. CSF rhinorrhoea post COVID-19 swab: a case report and review of literature. *J Clin Neurosci* 2021;86:6-9.

PUBMED | CROSSREF

- Ribeiro SP, Loureiro RM, Gil JM, Dutra DL, Gomes RL, Daniel MM. Ethmoidal silent sinus syndrome after nasal swab test. *Neuroradiology* 2022;64(1):205-7.
 PUBMED | CROSSREF
- Rigante M, Picciotti PM, Parrilla C. A nasal complication of nasopharyngeal swab for reverse transcription polymerase chain reaction (RT-PCR) detection of SARS-CoV-2 mRNA. *Cureus* 2021;13(7):e16183.
 PUBMED | CROSSREF
- Samadian M, Maroufi SF, Taheri MS, Jafari A. CSF rhinorrhea after nasopharyngeal swab testing for COVID-19: a case report and review of literature. *Otolaryngol Case Rep* 2021;21:100370.
 PUBMED | CROSSREF
- Sullivan CB, Schwalje AT, Jensen M, Li L, Dlouhy BJ, Greenlee JD, et al. Cerebrospinal fluid leak after nasal swab testing for coronavirus disease 2019. *JAMA Otolaryngol Head Neck Surg* 2020;146(12):1179-81.
 PUBMED | CROSSREF
- Tümer M, Ardıçlı B. A fractured nasopharyngeal swab in the duodenum of a toddler: an unusual complication of preoperative COVID-19 testing. *Can J Anaesth* 2021;68(9):1450-1.
 PUBMED | CROSSREF
- Yılmaz M, Bahadır Z, Madendere B, Yüksel RT, Gökay H, Yiğitbaşı AA. A brief report: cerebrospinal fluid rhinorrhea after repetitive nasal swab testing for coronavirus disease 2019(COVID-19). *Otolaryngol Case Rep* 2021;20:100313.
 PUBMED | CROSSREF
- Cheong HS, Kwon KT, Hwang S, Kim SW, Chang HH, Park SY, et al. Workload of healthcare workers during the COVID-19 outbreak in Korea: a nationwide survey. *J Korean Med Sci* 2022;37(6):e49.
 PUBMED | CROSSREF

- Lee HA, Ahn MH, Byun S, Lee HK, Kweon YS, Chung S, et al. How COVID-19 affected healthcare workers in the hospital locked down due to early COVID-19 cases in Korea. *J Korean Med Sci* 2021;36(47):e325.
 PUBMED | CROSSREF
- Li L, Shim T, Zapanta PE. Optimization of COVID-19 testing accuracy with nasal anatomy education. *Am J Otolaryngol* 2021;42(1):102777.
 PUBMED | CROSSREF
- May J, Mason K, Patel P, Madden B. A challenging case of tracheal foreign body retrieval following COVID-19 swabbing. *Monaldi Arch Chest Dis*. Forthcoming 2021. DOI: 10.4081/monaldi.2021.2014.
 PUBMED | CROSSREF
- Roque M, Proudfoot K, Mathys V, Yu S, Krieger N, Gernon T, et al. A review of nasopharyngeal swab and saliva tests for SARS-CoV-2 infection: disease timelines, relative sensitivities, and test optimization. *J Surg Oncol* 2021;124(4):465-75.
 PUBMED | CROSSREF
- Butler-Laporte G, Lawandi A, Schiller I, Yao M, Dendukuri N, McDonald EG, et al. Comparison of saliva and nasopharyngeal swab nucleic acid amplification testing for detection of SARS-CoV-2: a systematic review and meta-analysis. *JAMA Intern Med* 2021;181(3):353-60.
 PUBMED | CROSSREF
- Matti E, Lizzio R, Spinozzi G, Ugolini S, Maiorano E, Benazzo M, et al. An alternative way to perform diagnostic nasopharyngeal swab for SARS-CoV-2 infection. *Am J Otolaryngol* 2021;42(2):102828.
 PUBMED | CROSSREF
- 44. Février E, Vandersteen C, Castillo L, Savoldelli C. Silent sinus syndrome: a traumatic case. J Stomatol Oral Maxillofac Surg 2017;118(3):187-90.
 PUBMED | CROSSREF
- 45. Mistry SG, Walker W, Earnshaw J, Cervin A. COVID-19 swab-related skull base injury. *Med J Aust* 2021;214(10):457-459.e1.
 PUBMED | CROSSREF
- 46. Marty FM, Chen K, Verrill KA. How to obtain a nasopharyngeal swab specimen. N Engl J Med 2020;382(22):e76.
 PUBMED | CROSSREF
- Di Maio P, Iocca O, Cavallero A, Giudice M. Performing the nasopharyngeal and oropharyngeal swab for 2019-novel coronavirus (SARS-CoV-2) safely: How to dress, undress, and technical notes. *Head Neck* 2020;42(7):1548-51.
 PUBMED | CROSSREF
- Petruzzi G, De Virgilio A, Pichi B, Mazzola F, Zocchi J, Mercante G, et al. COVID-19: nasal and oropharyngeal swab. *Head Neck* 2020;42(6):1303-4.
 PUBMED | CROSSREF