


Scleral Fixated Intraocular Lens in Aphakic Patient with Bilateral Microcornea and Microphthalmia

Nada N Alwohaibi 
Mohanna Y Aljindan
Fatimah N AIRashidi

Ophthalmology Department, King Fahad Hospital of the University, Khobar, Eastern Province, Kingdom of Saudi Arabia

Abstract: We are reporting a case of a 22-year-old lady with bilateral microphthalmia and microcornea, in which a modified technique for sutureless scleral fixated intraocular lens implantation provided a successful aphakic rehabilitation alternative with a good visual outcome and significant improvement in quality of life. Management of aphakia in microphthalmic eyes is challenging due to the anatomical abnormalities and limited literature on managing such cases. Visual rehabilitation for aphakia using contact lenses is limited by intolerance and poor lens fitting. Significant optical aberrations may limit aphakic spectacle use, further exacerbated in patients with nystagmus. Thus, secondary IOL implantation seems to be a reasonable rehabilitation alternative; however, it is surgically challenging in microphthalmic eyes.

Keywords: microphthalmos, microcornea, scleral fixation, secondary intraocular lens, glued intraocular lens, Yamane technique

Introduction

Microphthalmos is a developmental anomaly consisting of a smaller than normal eye, which can be isolated or associated with other ocular abnormalities such as congenital cataracts and nystagmus.¹

Management of cataract and aphakia in microphthalmic eyes represents a challenging task due to the anatomical abnormalities and limited resources in the literature on managing such cases.¹ Aphakic spectacles are limited by significant optical aberrations, which are further exacerbated in patients with nystagmus.¹ Thus, secondary IOL (intraocular lens) implantation seems to be a reasonable rehabilitation alternative; however, it is surgically challenging in microphthalmic eyes.¹

Here, we report a 22-year-old lady with bilateral microphthalmia and microcornea, in which secondary IOL implantation using sutureless scleral fixation technique with modification provided good visual outcome and patient's satisfaction.

Case Report

We are presenting a 22-year-old lady, with isolated bilateral microphthalmia and microcornea, associated with nystagmus and bilateral congenital cataract, for which she had undergone lensectomy at the age of two years, with resulting bilateral aphakia and secondary medically controlled glaucoma. The patient presented to our clinic seeking refractive correction, as she was dissatisfied with her thick aphakic glasses. She was intolerant to contact lenses as well, owing to her nystagmus and poor lens fitting.

Correspondence: Nada N Alwohaibi
Ophthalmology Department, King Fahad Hospital of the University, 6464 – Ad Dammam 34274 – 3153, Khobar, Kingdom of Saudi Arabia
Email Alwohaibinada@gmail.com

Mohanna Y Aljindan
Ophthalmology Department, King Fahad Hospital of the University, Khobar, Kingdom of Saudi Arabia
Email myaljindan@iau.edu.sa

Preoperatively, visual acuity, refraction, tonometry, slit-lamp biomicroscopy, dilated fundus exam, and brightness scan ultrasonography were performed. Biometry measurements using HofferQ formula were also obtained. The patient achieved a preoperative best-corrected visual acuity of 20/40 and 20/50 in the right and left eye, respectively. Her spectacle prescription was $+17.00 -1.00 \times 170$ in the right eye and $+16 -1.00 \times 180$ in the left eye, with an additional power of $+2.00D$ in both eyes. Her ophthalmic exam was significant for nystagmus, small eye, aphakia, and optic disc drusen bilaterally. Axial length measured 19.56 mm and 19.03 mm in the right and left eye, respectively. Her corneal diameter measured 9.9 mm and 9.7 mm, respectively. The decision to undergo secondary IOL implantation was made, and monofocal,

acrylic 3-piece IOLs were chosen. The lens has an optic diameter of 6.0 mm, a haptic-haptic diameter of 13 mm and a power of $+30.0D$ and $+29.0D$, in the right and left eye, respectively.

Using the Yamane technique (Figure 1A), a scleral fixated IOL was implanted in the right eye. A temporal corneal incision and paracentesis were created 90 degrees apart, and anterior vitrectomy was performed. The IOL was injected into the AC (anterior chamber). Two wide-lumen 30-gauge needles were inserted 180 degrees apart, 2 mm from the limbus at 12 and 6 o'clock positions. The haptics were introduced inside the lumen of both needles and externalized through the scleral tunnels. Cautery was applied to secure the haptics (Figure 1B). Peripheral iridotomy was performed. Two



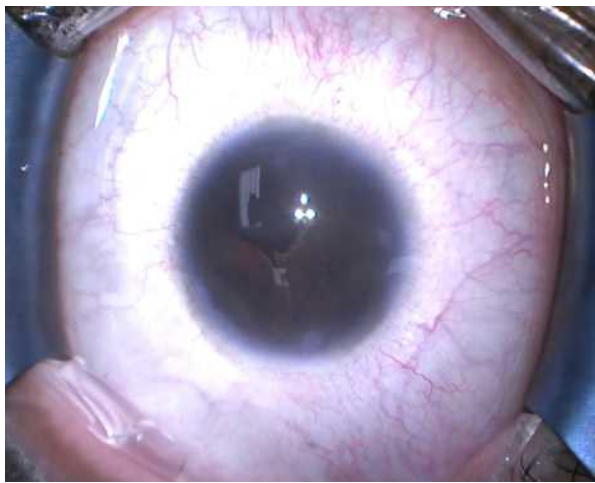

A



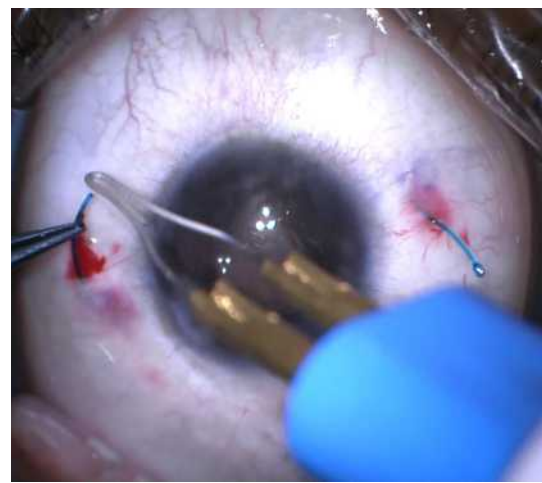

B



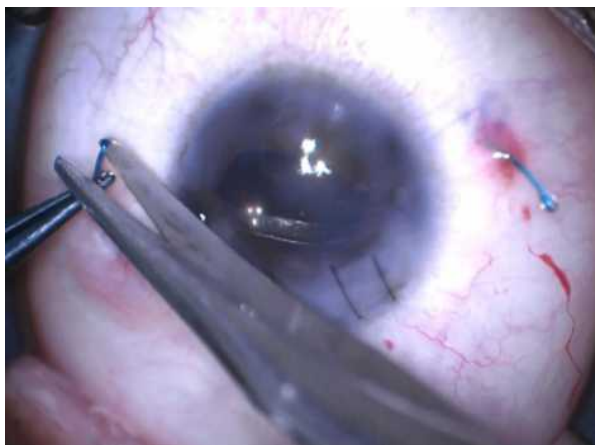

C



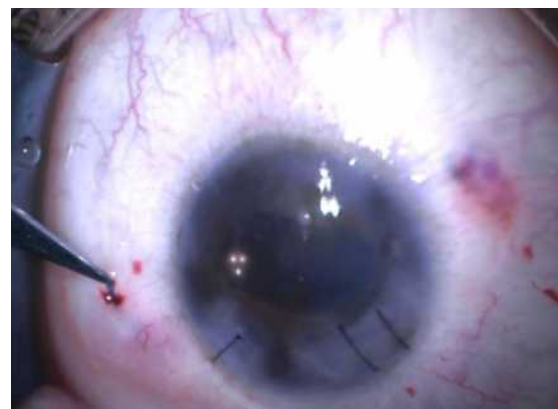

D

Figure 1 (A) scleral fixation using Yamane technique, (B) securing the haptics with cautery, (C) haptics trimming, (D) placing haptics in the scleral tunnel.

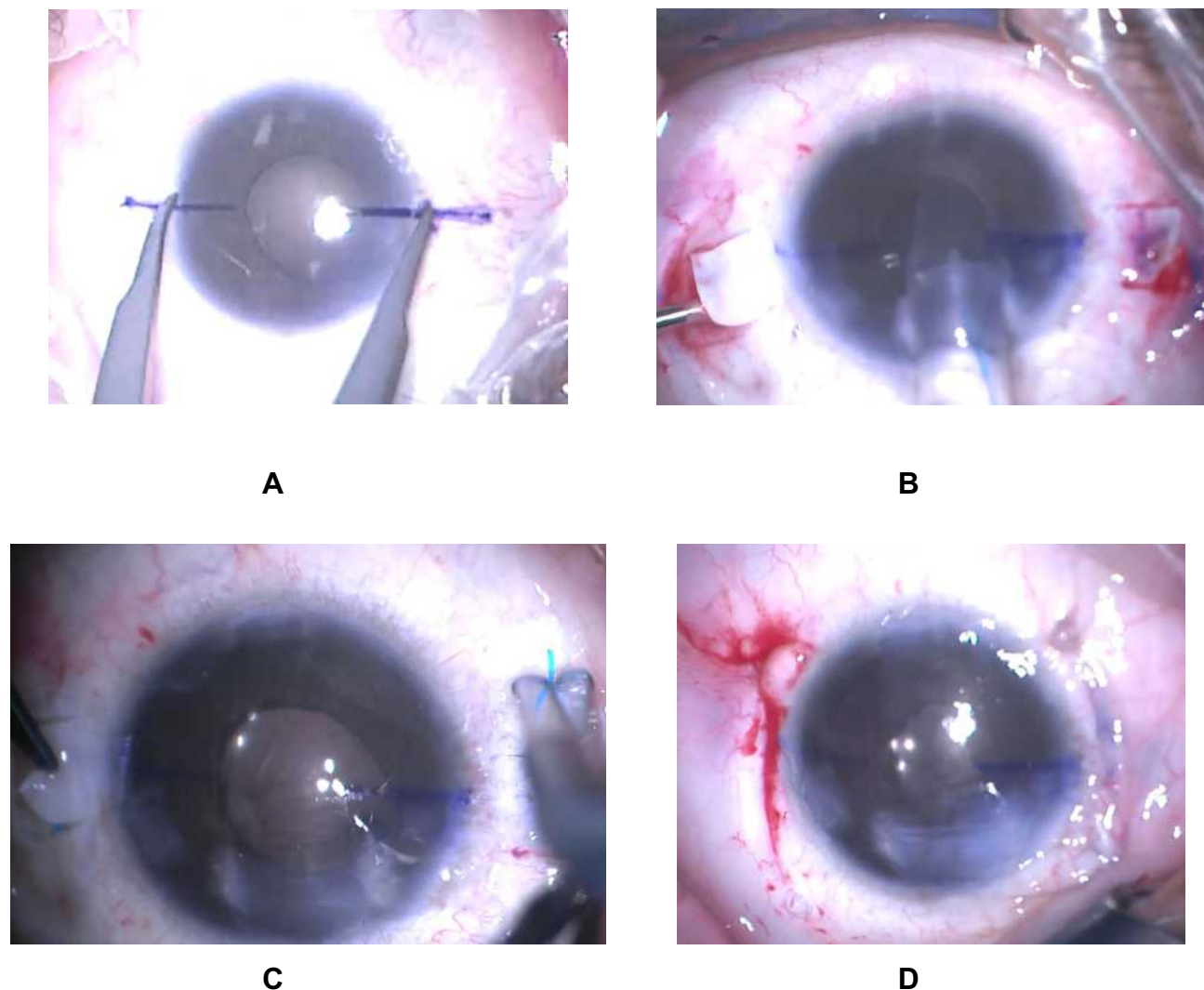

Figure 2 (A) scleral fixation using fibrin glue, (B) introducing IOL into the sulcus and externalizing the haptics through the flap, (C) haptics trimming, (D) scleral flaps and conjunctiva closed using fibrin glue.

milliliters of each haptic were trimmed (Figure 1C), and cautery was used again to form a button-like tip at the end of each haptic. The haptics were placed in the scleral tunnel using gentle manipulation (Figure 1D), and centration of the IOL was achieved.

A few months after the initial surgery, a glued scleral fixated IOL was implanted in the left eye (Figure 2A), where two scleral flaps were created 180 degrees apart, and the AC was entered through the flap, using a supersharp blade. A temporal corneal incision was created, anterior vitrectomy was performed, and an AC maintainer was inserted. The IOL was introduced into the sulcus. Using retinal forceps, haptics were grasped and externalized under scleral flaps (Figure 2B). Trimmed haptics were tucked into the scleral tunnels made at the

point of haptic externalization (Figure 2C), and scleral flaps and conjunctiva were closed using fibrin glue (Figure 2D).

One year postoperatively (Figures 3 and 4), the patient achieved uncorrected visual acuity of 20/30 in the right eye and 20/40 in the left eye. The patient was satisfied with the results and reported subjective improvement in her vision and quality of life.

Discussion

The International Clearinghouse for Birth Defects Monitoring Systems defined anophthalmia and microphthalmia as “apparently absent or small eyes”.² The term microphthalmia can be used to describe eyes with axial length two standard deviations below the age-

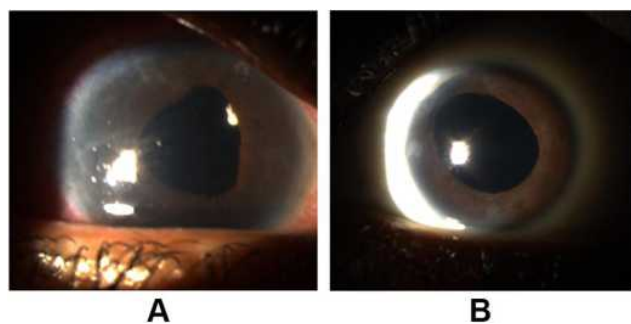

Figure 3 Postoperative anterior segment photos of the (A) right and (B) left eye.

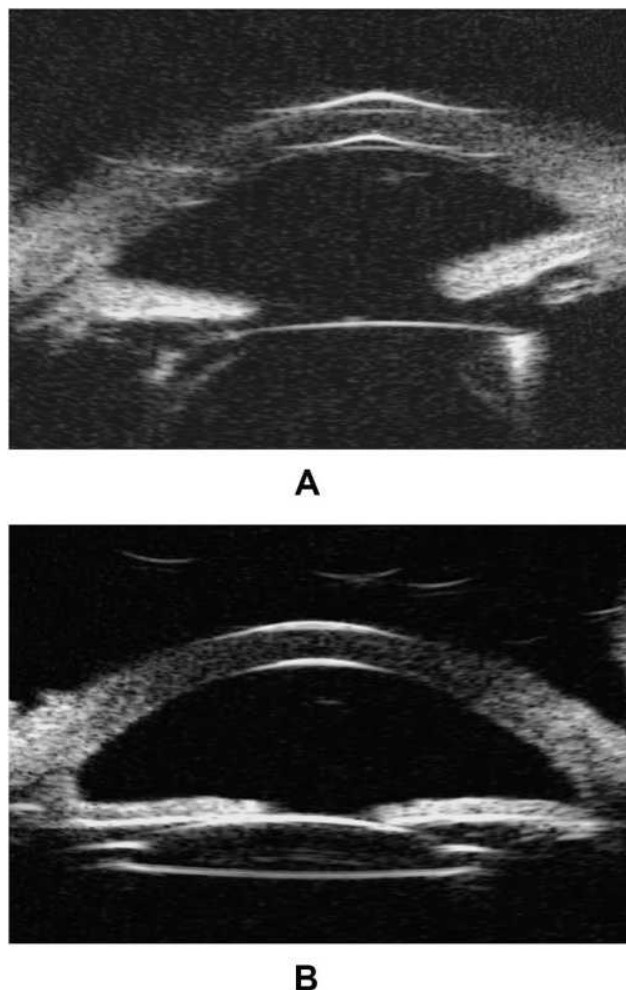

Figure 4 Ultrasound biomicroscopy of the (A) right and (B) left eye one year postoperatively.

adjusted mean, which is less than 21 mm in adult eyes.³ Microphthalmic eyes have a corneal diameter of less than 10 mm.²

Simple microphthalmia refers to a small eye that is structurally normal,³ while in complex microphthalmia,

associated anterior or posterior segment abnormalities or both are present.³ These may include sclerocornea, Peters anomaly, persistent primary vitreous, or retinal dysplasia.³ Other ocular abnormalities such as congenital cataract and nystagmus may be present, as well.¹

Patient's intolerance and poor fitting may limit the use of contact lenses for aphakic rehabilitation in microphthalmic eyes.¹ Furthermore, aphakic spectacles are limited by significant optical aberrations, especially in the presence of nystagmus,¹ while surgically challenging, secondary IOL appears to be a reasonable alternative.¹

Options for secondary IOL such as AC IOL, in the bag placement with or without capsular tension devices, or ciliary sulcus IOL in these small eyes are limited by insufficient capsular support, limited AC depth and volume, and white-to-white measurements.⁴ Sutured scleral fixation carries a risk of pseudophakodonesis, which may lead to retinal detachment (4.9%) and chronic macular edema (7.3%).⁵ Furthermore, in cases of microphthalmos, IOL power should be calculated preoperatively using theoretical and empirical IOL formulas, as postoperative refraction shows a hypermetropic tendency compared with the predicted refraction, which can be attributed to the short axial length in microphthalmic eyes.⁶

Kumar et al conducted a prospective case series to evaluate intraoperative modifications and visual outcomes following glued IOL implantation in 15 eyes with microcornea and concluded that glued IOL using modifications such as custom haptic trimming and 6 mm optic foldable IOLs are safe to implant in eyes with microcornea.⁷

However, in eyes with microphthalmos, scarce cases were reported in the literature concerning sutureless scleral fixation for secondary IOL implantation as an option for aphakic correction in adults' microphthalmic eyes with absent capsular support.

In this case, we report a 22-year-old lady with bilateral microphthalmia and microcornea, in which secondary IOL implantation provided a successful visual rehabilitation alternative for high hyperopia. Two different sutureless techniques with modification for scleral fixation were used for secondary IOL implantation in each eye, namely, Yamane technique and glued scleral fixation. Our patient showed a good visual outcome and significant improvement in her quality of life.

Abbreviations

IOL, intraocular lens; AC, anterior chamber.

Ethical Approval and Consent to Participate

No institutional approval was required to publish this case. The patient provided an informed written consent for this case to be published for educational and research purposes.

Disclosure

The authors report no conflicts of interest in this work.

References

1. Sinskey R, Amin P, Stoppel J. Intraocular lens implantation in microphthalmic patients. *J Cataract Refract Surg.* 1992;18(5):480–484. doi:10.1016/s0886-3350(13)80102-2
2. Tyl RW, Friedman MA, Schrader TJ, et al. International clearinghouse for birth defects monitoring systems, national birth defects prevention network, collaborative meeting, Friday, September 20, 2002, Atlanta, GA. *Reprod Toxicol.* 2003;17(1):117–136. doi:10.1016/s0890-6238(02)00096-5
3. Morrison D. National study of microphthalmia, anophthalmia, and coloboma (MAC) in Scotland: investigation of genetic aetiology. *J Med Genet.* 2002;39(1):16–22. doi:10.1136/jmg.39.1.16
4. Scharioth G, Prasad S, Georgalas I, Tataru C, Pavlidis M. Intermediate results of sutureless intrascleral posterior chamber intraocular lens fixation. *J Cataract Refract Surg.* 2010;36(2):254–259. doi:10.1016/j.jcrs.2009.09.024
5. McAllister A, Hirst L. Visual outcomes and complications of scleral-fixated posterior chamber intraocular lenses. *J Cataract Refract Surg.* 2011;37(7):1263–1269. doi:10.1016/j.jcrs.2011.02.023
6. Inatomi M, Ishii K, Koide R, Kora Y, Ozawa T. Intraocular lens power calculation for microphthalmos. *J Cataract Refract Surg.* 1997;23(8):1208–1212. doi:10.1016/s0886-3350(97)80317-3
7. Kumar D, Agarwal A, Sivangnanam S, Chandrasekar R, Agarwal A. Implantation of glued intraocular lenses in eyes with microcornea. *J Cataract Refract Surg.* 2015;41(2):327–333. doi:10.1016/j.jcrs.2014.05.039

International Medical Case Reports Journal

Dovepress

Publish your work in this journal

The International Medical Case Reports Journal is an international, peer-reviewed open-access journal publishing original case reports from all medical specialties. Previously unpublished medical posters are also accepted relating to any area of clinical or preclinical science. Submissions should not normally exceed 2,000 words or 4

published pages including figures, diagrams and references. The manuscript management system is completely online and includes a very quick and fair peer-review system, which is all easy to use. Visit <http://www.dovepress.com/testimonials.php> to read real quotes from published authors.

Submit your manuscript here: <https://www.dovepress.com/international-medical-case-reports-journal-journal>