

Review Article

Disseminated Histoplasmosis as AIDS-presentation. Case Report and Comprehensive Review of Current Literature

Paola Zanotti^{1*}, Claudia Chirico^{1*}, Maurizio Gulletta¹, Laura Ardighieri², Salvatore Casari³, Eugenia Quiros Roldan¹, Ilaria Izzo¹, Gabriele Pinsi⁴, Giovanni Lorenzin^{4,5}, Fabio Facchetti², Francesco Castelli¹ and Emanuele Focà¹.

¹ Department of Infectious and Tropical Diseases, University of Brescia and ASST Spedali Civili General Hospital, Brescia, Italy.

² Pathology Unit, University of Brescia and ASST Spedali Civili General Hospital, Brescia, Italy.

³ Unit of Infectious Diseases, Carlo Poma Hospital, Mantova.

⁴ Microbiology and Virology Unit, University of Brescia and ASST Spedali Civili General Hospital, Brescia, Italy.

⁵ Institute of Microbiology and Virology, Department of Biomedical, Surgical and Dental Sciences, University of Milan, Italy.

*These Authors equally contributed to this work.

Competing interests: The authors have declared that no competing interests exist.

Abstract. Progressive disseminated histoplasmosis (PDH) is an AIDS-defining illness with a high lethality rate if not promptly treated. The wide range of its possible clinical manifestations represents the main barrier to diagnosis in non-endemic countries. Here we present a case of PDH with haemophagocytic syndrome in a newly diagnosed HIV patient and a comprehensive review of disseminated histoplasmosis focused on epidemiology, clinical features, diagnostic tools and treatment options in HIV-infected patients.

Keywords: Disseminated histoplasmosis, HIV, AIDS, Histoplasma capsulatum.

Citation: Zanotti P., Chirico C., Gulletta M., Ardighieri L., Casari S., Quiros Roldan E., Izzo I., Pinsi G., Lorenzin G., Facchetti F., Castelli F., Focà E. Disseminated histoplasmosis as AIDS-presentation. Case report and comprehensive review of current literature. Mediterr J Hematol Infect Dis 2018, 10(1): e2018040, DOI: <u>http://dx.doi.org/10.4084/MJHID.2018.040</u>

Published: July 1, 2018

Received: March 23, 2018

Accepted: May 14, 2018

This is an Open Access article distributed under the terms of the Creative Commons Attribution License (<u>https://creativecommons.org/licenses/by-nc/4.0</u>), which permits unrestricted use, distribution, and reproduction in any medium, provided the original work is properly cited.

Correspondence to: Emanuele Focà MD, PhD. Department of Infectious and Tropical Diseases, Department of Clinical Experimental Sciences. The University of Brescia and Brescia Spedali Civili General Hospital. Piazzale Spedali Civili, 1, 25123 Brescia (Italy). E-mail: <u>emanuele.foca@unibs.it</u>

Introduction. Histoplasmosis is a mycosis resulting from the inhalation of the spores of the dimorphic fungus *Histoplasma spp*, which is a member of the family *Ajellomycetaceae*, a fungal group whose members may all cause systemic disease in otherwise healthy humans (*Blastomyces, Coccidioides, Paracoccidioides*).¹ Although only occasionally reported in the pre-HIV-infection era, it became a public health issue after the AIDS pandemic, being listed by Center for Diseases Control and Prevention (CDC) among the AIDS-defining illnesses in 1987.²

In the immunocompetent host, exposure to *Histoplasma* microconidia is usually responsible for a symptomless presentation or flu-like syndrome, as the spores are contained by alveolar macrophages and subsequently cleared by the activation of the adaptive immunity, especially the Th1 response. In the immunocompromised host, due to Th1 to Th2 shift, the pathogen can invade the bloodstream and spread to other organs and tissues, leading to progressive disseminated histoplasmosis (PDH), a fatal disease in untreated patients.^{3,4}

The PDH incidence in HIV patients peaked in 1992, and then gradually declined following the introduction of combined antiretroviral therapy (cART). It is currently a health issue especially in countries where cART is not widely available. In Europe, it is only sporadically reported,⁵ mainly in migrants from endemic areas.⁶

In the last years, in Italy, we observed an increase in the proportion of AIDS cases in migrants: they account now for more than 1/3 of the new HIV-infection diagnosis and, among them, the 68% comes from Africa and Latin America.⁷

We believe that it is important to raise the awareness of histoplasmosis also at our latitude, given the recent increase of the migratory fluxes from endemic countries and the high risk of fatal outcome associated with late diagnosis and treatment.

Here we will present a case of a newly diagnosed AIDS patient, previously suspected to have lymphoma with haemophagocytic syndrome. microbiological and histological Both examinations revealed disseminated histoplasmosis. Furthermore, we provide а comprehensive review of the current literature on histoplasmosis in HIV-infected patients focusing on epidemiological, clinical, diagnostic features and treatment options.

Case-Report. In February 2016, a 19-year-old woman coming from Ivory Coast was admitted to a peripheral hospital of our city for persistent fever. After she resulted positive for a screening HIV-Ab test, she was referred to the Infectious and Tropical Diseases Department. At admission she had deep asthenia, chills, fever (max 38.8°C), and tachycardia (110 bpm); examination revealed mono-lateral tonsillar hypertrophy and lymphadenopathy. submandibular Laboratory investigations showed pancytopenia (haemoglobin 8.7 g/dL - normal value 12.0-16.0 g/dL, white blood cells $3,050/\mu$ L -n.v. $4.00-10.80 \times 10^3/\mu$ L, platelets $80,000/\mu$ L - n.v. $130-400 \times 10^3/\mu$ L), increased lactate dehydrogenase (5,201 U/L - n.v. 136-234 U/L), increased levels of C Reactive Protein (63.3 mg/L - n.v. < 5.0 mg/L), and high ferritin and triglycerides serum levels (> 40,000 ng/mL and 440 mg/dL - n.v. 20-120 ng/mL and <150 mg/dL respectively). Baseline lymphocytes CD4+ T-cell count was 19 cell/µL and HIV-RNA was 1,787,000 cp/mL. In addition, the patient

resulted positive for EBV-DNA (1,297 cp/mL), CMV-DNA (266 cp/mL), and HBV-DNA (> 700,000,000 UI/mL), and for blood stool test. lymphoproliferative Suspecting a disorder evolving in haemophagocytic syndrome, a bone marrow biopsy was performed and steroid treatment was started. Consequently, we performed biopsies of the gut, lateral-cervical lymph node, and tonsil. Microscopical evaluation of hematoxylin and eosin (H&E) sections of the bone marrow showed prominent a lymphohistiocytic infiltrate with budding yeast inside macrophages, suggestive cells of histoplasmosis, which was confirmed by Grocott Methenamine Silver stain (GMS) and periodic acid-Schiff (PAS) stain. Antifungal treatment with liposomal Amphotericin B was started while steroid therapy was gradually reduced. She rapidly became afebrile and, in the following weeks, we observed a slow regression of symptoms. Histological examination of submandibular lymph node, tonsil and colic mucosa also confirmed the diagnosis (Figures 1, 2 and 3). Histoplasma spp serology was negative, while culture of bone marrow aspirate showed H. capsulatum growth. After three weeks of induction therapy, she continued on maintenance therapy with itraconazole. and cART with tenofovir/emtricitabine +dolutegravir was prescribed. The patient was referred to the Outpatient Clinic. She attended at the first followup visit ten days after the hospital discharge with improved clinical conditions and blood exams. However in April 2016 she returned to Ivory Coast and was re-linked to care in October 2016. At the

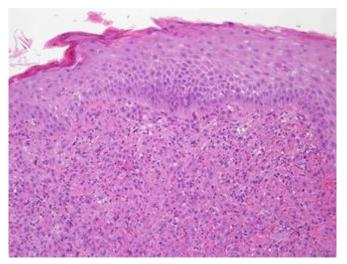

Figure 1. Representative section of the tonsil showing a prominent sub-epithelial histiocytic infiltrate (hematoxylin and eosin staining, 100X).

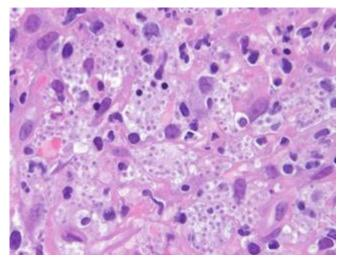

Figure 2. Tonsil. Cytomorphological details, showing foamy histiocytes containing intracytoplasmic yeasts(hematoxylin and eosin staining, 600X).

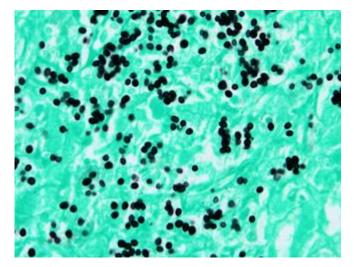

Figure 3. Tonsil. Grocott's methenamine silver (GMS) stain highlighting intracytoplasmatic fungal elements. (GMS staining, 600X).

time of the visit lymphocytes CD4+ T count was 29 cell/µL, HIV-RNA was 153,300 cp/mL and HBV DNA was 212,600,000 UI/mL. During her stay in Ivory Coast, she interrupted both therapy and histoplasmosis antiretroviral maintenance therapy; moreover, at the moment of the new visit she was pregnant and after proper counseling, she decided to carry on the pregnancy. Only antiretroviral therapy with tenofovir/emtricitabine + atazanavir/ritonavir was re-started and a close follow-up was scheduled. After three weeks she was admitted to the Intensive Care Unit (ICU) for internal abortion, complicated by septic shock. She was treated with wide spectrum antibiotic therapy (meropenem and without any microbiological vancomycin) isolation and she went through several transfusions and mechanical ventilation. Once stabilized, she

was transferred to our Department, she was febrile, pancytopenic and with a skin lesions on chest, suggestive of histoplasmosis her reactivation so that antifungal treatment with liposomal Amphotericin B was reintroduced. Bone marrow biopsy confirmed the suspect. The same antiretroviral therapy with dav tenofovir/emtricitabine +dolutegravir was reintroduced. In the following weeks, a slow progressive improvement of the conditions was observed, therefore she was transferred to a facility with proper social support and health assistance. At the time of the last visit in December 2017, the patient was asymptomatic and fully adherent with cART and histoplasmosis prophylaxis. Last CD4+ T-cell count was 150 cell/µL and a low-level viral load was detected for HIV and HBV (33 copies/mL and 95 UI/mL respectively).

Histoplasma Epidemiology. capsulatum is recognized as a pathogen with worldwide distribution, with many cases registered outside the historically known endemic areas of the Americas.^{8,9} Many countries of the American continent are considered highly endemic as revealed by outbreak reports and skin reactivity studies. In the United States, histoplasmin sensitivity ranges from 60% to 90% in Ohio and in the Mississippi river valley, while in Latin America the prevalence of *H. capsulatum* infection is reported as 50% in some Panama's areas, reaching 93% in specific places of Brazil as in Ilha do Governador, Rio de Janeiro.¹⁰ H. capsulatum is also endemic in Asia, where autochthonous cases have been reported since the seventies.¹¹ H. capsulatum var. duboisii has been isolated in Central and West areas of Africa and in Madagascar.¹² Sporadic cases of histoplasmosis have been reported in Europe, mainly in immigrants or travelers returning from endemic areas. Reports of autochthonous cases in Europe suggest the possible endemic presence in some European areas, such as the south of France and the Po river valley in Italy.^{13,14} Since the HIV/AIDS pandemic spread out, many cases of histoplasmosis have been reported in HIV-infected patients in locations with few previously reported cases. In endemic areas, such as Latin America, PDH is one of the most common causes of AIDSrelated deaths, however, it remains underestimated due to misdiagnosis and lack of first choice



- *Histoplasma spp.* is endemic in both North and South America and in Asia. *Histoplasma capsulatum var. duboisii* is mainly reported in central and South Africa and in Madagascar.
- Even if its incidence is under-reported, histoplasmosis represents one of the most common causes of AIDS-related deaths by a fungal infection.
- Histoplasmosis is only occasionally reported in Europe, especially in migrants or travelers from endemic areas; only a few autochthonous cases have been reported.

antifungal therapy.¹⁵ Fungal infections were estimated to be responsible of 47% of over 1,500,000 AIDS-related death in 2013, and, them, Histoplasma among was the third responsible pathogen, after Pneumocystis jiroveci and *Cryptococcus neoformans*.¹⁶ Some authors recently reported an increase in the diagnosis of histoplasmosis in **AIDS**-patients in Latin America.¹⁷ In some areas, the situation appears dramatic: histoplasmosis is one of the first causes of death in HIV-infected patients in French Guiana, with a lethality of more than 50%; in Fortaleza, Brazil, almost a half (43%) of hospitalized HIV-infected patients had PDH.⁶ In other known endemic areas, such as Africa, there is a lack of data about the incidence of PDH. A recent study estimated that targeting opportunistic fungal infections through diagnostic and therapeutic tools access could be a crucial factor in reducing AIDS-related deaths, saving more than a million lives over five years.¹⁶

In non-endemic areas as in Europe, most PDH cases are reported in HIV-infected migrants. From 1984 to 2004, 72 patients with HIV-associated histoplasmosis were reported in Europe, mostly observed in Italy; among them, 7 cases were autochthonous.¹⁸

Pathogenesis. H. capsulatum is a dimorphic fungus that displays different morphologies depending on environmental conditions: the mold in the soil and the budding yeast in the mammalian host. H. capsulatum infection is usually acquired through inhalation of microconidia aerosolized from environmental sites hosting the fungus. The saprophytic form seems to grow best in soils with a high nitrogen content associated with the presence of birds and bats guano. Some activities, such as demolition and construction works, archaeological and speleological works or poultry farming, have been associated with an increased risk of infection because they can lead to microconidia exposure. Infection with the yeast form via tissue transplant, laboratory accident or needle sharing has also been described.

After inhalation, the fungus reaches the alveolar space where it finds favorable temperature; there it turns into the pathogenic yeast form and begins his intracellular life in alveolar macrophages.¹⁹

In the absence of immune-compromising conditions, acute infection resolves with the development of cell-mediated immunity. An antigen-specific CD4+ T lymphocyte-mediated response leads to the formation of granulomas; this immune activation can contain the fungus and protect against reinfection, but it is not able to eradicate the pathogen. The development of specific cell-mediated immune response results in a delayed-type hypersensitivity reaction that can be induced by intradermal injection of fungal antigens (histoplasmin skin test).²⁰ In healthy individuals, the primary infection is usually asymptomatic or mild-symptomatic, resulting in a self-limiting and non-specific febrile syndrome with respiratory involvement. H. capsulatum establishes a long-lasting quiescent infection that can reactivate in case of immune system weakening, such as in advanced HIV infection, chemotherapy, immunosuppressive therapy for transplants or autoimmune diseases. Hostpathogen balance plays a crucial role in infection course; when cell-mediated immunity is compromised the fungus moves from the primary site to the whole body through the blood and lymph stream or within cells as macrophages but also dendritic cells and neutrophils, leading to disseminated disease.²¹ The main affected organs are liver, spleen, gastrointestinal tract, and bone marrow. In addition to the immune status of the host, other factors potentially involved in the evolution of Histoplasma infection are the number of organisms inhaled and the strains virulence.²²

Clinical Features. Histoplasmosis has a very heterogeneous clinical presentation, ranging from mild and self-limiting respiratory syndromes to disseminated forms with high lethality rate, depending on immune system conditions.¹⁹ In most cases, the infection is completely asymptomatic or may be associated with a non-



- *H. capsulatum* infection is acquired through the inhalation of the fungus microconidia aerosolized from soils contaminated by birds' or bats' guano.
- After inhalation, the pathogenic yeast form infects alveolar macrophages; in the immunocompetent host, the infection is contained by the development of cell-mediated immunity, with the formation of granulomas. In immunocompromised hosts, the fungus can spread through the blood or lymph stream leading to disseminated histoplasmosis.

specific syndrome characterized by fever, chills, cough and chest pain. Rheumatologic manifestations including arthritis, arthralgia, and *erythema nodosum* have also been described in a small percentage of cases.^{23,24} In endemic areas, peculiar forms of histoplasmosis have been described, such as ocular histoplasmosis with chorioretinal involvement and "histoplasmoma," a slow enlarging lung nodule.^{25,26}

In immunocompromised host, a deficit in immunity cellular can lead to fungus dissemination, massive organ involvement and severe systemic disease (PDH). PDH is usually diagnosed in the late stage of HIV infection; however, some rare cases have been reported in other conditions, such as hematologic patients^{27,28} and even in immune-competent individuals living in developing countries.²⁹ Mortality rate reaches 39% in endemic areas, such as Latin America¹⁰ but is even higher in non-endemic areas like Europe, where the disease is often misdiagnosed.⁸ PDH usually presents with persistent fever, deep asthenia, and weight loss; diarrhea and other digestive symptoms are often described since gastrointestinal tract is a frequent site of fungus dissemination. Reticuloendothelial system is the main organ affected in PDH with severity ranging from isolated lymphadenopathy, hepato- and spleno-megaly hemophagocytic to lymphohistiocytosis (HLH). HLH is a lifethreatening disease in which a massive immune stimulation results in macrophages activation and hemophagocytosis; it is a rapidly progressive syndrome with non-specific symptoms so that it can mimic many different etiologies: malaria (if patient has a recent history of travel in endemic areas),³⁰ sepsis, hepatic failure, hematologic disorders and malignancies among others.³¹ Fever, splenomegaly, deep pancytopenia, altered liver with hypertriglyceridemia, function hypofibrinogenemia and increased ferritin level are the main clinical diagnostic criteria.³² According to a recent review, 27 cases of HLH secondary to PDH were reported so far, with a mortality rate of 38%.³³ Up to 10% of patients with PDH may develop central nervous system

(CNS) involvement as a primary manifestation or relapsing disease.³⁴ Neurologic dissemination of the pathogen may occur as subacute or chronic meningitis, focal neurologic deficit and encephalitis.^{35,36} Skin involvement in PDH has been reported in up to 25% of AIDS patients.³⁷ Dermatologic findings are not specific: papules, plaques, and nodules are commonly described, usually affecting trunk and face. Mucosal involvement is often reported, especially as painful and infiltrated ulcers in oral mucosa.38 Other less common manifestations of PDH include endocrine syndromes, such as chronic adrenal insufficiency,³⁹ and myositis, of which only 4 cases were reported so far.40 In AIDS patients from endemic areas starting cART, a few cases of immune reconstitution inflammatory syndrome (IRIS) revealing PDH have been described: fever, weight loss, and lymphadenitis were the main symptoms in these reports.⁴¹

The recognition of PDH in AIDS may be challenging since most patients have other concomitant opportunistic infections, especially with CD4+ counts <150 cells/mL: those pneumocystosis, cryptococcosis, and mycobacteriosis are the main reported coinfections.⁴²

Diagnostic Tools. There are multiple methods for diagnosis of histoplasmosis including the histopathology or cytology, direct examination using specific fungal stains, cultures, Matrix-Assisted Laser Desorption/Ionization – Time Of Flight (MALDI-TOF), antigen detection. immunization determination, serological tests and molecular biology-based tests. Only hospitals with a dedicated mycology sector in their laboratory allow the most rapid and accurate diagnosis. It is worth noting that managing cultures of Histoplasma spp, as for other dimorphic fungi, requires a biosafety level 3 or 4 with class II or III cabinets, biological safety and laboratory personnel involved with Histoplasma cultures should use appropriate procedures to prevent exposure.

Each of the available tests is designed and

- In the immunocompetent host histoplasmosis is generally asymptomatic and self-limiting, otherwise, it may be responsible for non-specific symptoms as fever, cough, and chest pain.
- Immunocompromised individuals may develop disseminated histoplasmosis with multiple organ involvements. Clinical presentation is heterogeneous: high fever, asthenia along with gastrointestinal, neurological, and skin manifestation may be present; in untreated patients, mortality reaches the 39%.
- Disseminated histoplasmosis can lead to HLH, a life-threatening and rapidly evolving disease in which a massive immune stimulation results in macrophages activation and hemophagocytosis.
- IRIS after ART initiation has been described in AIDS patients from endemic areas

performed for specific histoplasmosis syndromes depending on the patient condition or level of immunosuppression, but all can be used to complete the diagnostic path. The diagnostic methods not only differ in sensibility and specificity but also in time-to-response, total cost, quality of the information, and have certain limitations that must be recognized if they are to be used correctly.

Histopathology. The diagnosis of histoplasmosis obtained through examination can be of histological cytological specimens.⁴³ or Histological specimens from tissue biopsies of different anatomical sites stained with H&E and special stains such as PAS and GMS can be used. Cytological specimens of bone marrow aspirates Giemsa.⁴⁴ fluids⁴⁵ stained with (ex. bronchoalveolar lavage) or tissues⁴⁶ (lung, lymph nodes, spleen, cutaneous lesions, etc.) can also be utilized.

There are two different forms of *H. capsulatum* causing human histoplasmosis; *H. capsulatum* var. *capsulatum* and *H. capsulatum* var. *duboisii* but the two are difficult to distinguish.

In H&E stains *H. capsulatum* is characterized by the presence of a clear space or artefactual halo, due to the retraction of basophilic cell cytoplasm from the cell wall. Budding yeasts, usually difficult to identify, are connected to a narrow base, a feature that helps the distinction of *H. capsulatum* from other fungi.^{47,48}

In specimen, it can be highlighted with different Romanowsky-type staining methods: stains. Giemsa, Wright-Giemsa stains, Grocott-Gömöri methenamine-silver (GMS), mucicarmine, periodic acid-Schiff (PAS) stains and Gram stains. GMS, PAS and mucicarmine are the most commonly used. GMS and PAS provide contrast to yeast cells showing black-colored and magentacolored intracellular or extracellular veasts respectively; at mucicarmine stain, the yeast forms are barely visible.

H. Capsulatum must be distinguished, in particular, from other fungi such as a small variant of *Blastomyces dermatitidis*, capsule-deficient Cryptococci, endospores of *Coccidioides spp.*, *Pneumocystis jirovecii*, and *Candida glabrata*.^{49,50}

H. capsulatum should also be distinguished from protozoa, like *Leishmania spp* (amastigotes), *Toxoplasma gondii* (bradyzoites) and *Trypanosoma cruzi* (amastigotes).

The patient histological reaction to *H*. *capsulatum* infection varies according to the severity and phase of the infection and the host's immune system. In the acute phase, subsequent to pulmonary infection, *H. capsulatum* may be seen within alveolar space and in the interstitium, inside macrophages. Usually, there is an associated lymphohistiocytic infiltrate with necrosis and vasculitis. The histopathologic picture resembles lymphomatoid granulomatosis, but scattered small granulomas with small yeasts in the parenchyma should suggest the diagnosis of histoplasmosis.⁵¹

In chronic pulmonary histoplasmosis, the most common host's reaction is a necrotizing granulomatous inflammation with a low number of organisms, resulting in nonviable (culturenegative) yeast. Special stains are needed to detect *Histoplasma* in this setting since it cannot usually be visualized on H&E.

In disseminated histoplasmosis, there is extensive tissue infiltration by organisms, and usually, the host's tissue reaction is poor, and it can be represented by a subtle inflammatory associated with extensive tissue necrosis.

It is important to remember that histoplasmosis can induce a variety of organ-site responses with unfamiliar or unusual histological patterns, and the diagnosis of histoplasmosis can be missed if the clinicians do not provide adequate clinical data.⁵² In particular, when evaluating tissue lesions from patients with profound immunodepression, histological tissues examination should include special histochemical stains for infectious agents.⁵³ *Microbiology*. <u>Microscopy</u>: The diagnosis of invasive histoplasmosis can be obtained through various direct examination methods. The major part of collected specimens can be freshly prepared on a wet mount and examined.^{54,55,56}

Direct microscopic examination of the clinical specimen is a simple but useful method to provide a rapid hint on the possible presence of fungal infection. The limit of microscopy is the low specificity due to the similarity between the different fungal species.^{57,58} H. capsulatum can be easily misidentified with B. dermatitidis, various Candida species. Cryptococcus gattii, Cryptococcus neoformans, Talaromyces marneffei, endospores of Coccidioides and species.59

<u>Culture methods:</u> *H. capsulatum* is a dimorphic fungus: at temperatures above 30 ° C, there is the yeast phase while in the cultures incubated at lower temperatures (25 °C) there is the development of mold phase. The yeast phase allows a fast growth of the isolate, with an average growth time of 5-7 days; the mold phase takes from 4 weeks to up to 12 weeks to grow.

The gold standard for the identification of the pathogen is the culture demonstrating the thermal dimorphism of the fungus from yeast to mold and vice versa.

Isolation from samples from the lower respiratory tract with bronchial and bronchoalveolar lavage (BAL) in cases of chronic pulmonary histoplasmosis has a sensitivity of 60-75%. In the case of disseminated histoplasmosis, isolation through blood culture is the most sensitive method while the sensitivity of bone marrow culture is 75%.

The use of MALDI-TOF technology is a method of direct identification of the colony of both the yeast phase and the mold phase, capable of providing rapid detection of *H. capsulatum* with excellent sensitivity, greatly reducing diagnosis times, but until now only a scarce data have been published so far.⁶¹

<u>Non-culture methods:</u> Many non-culture methods were developed in order to make a correct and rapid diagnosis of histoplasmosis. Other tests such as the research of beta-3-D-glucan or the Platelia test (Bio-Rad Laboratories, Redmond, WA) for *Aspergillus* can cross-react in case of histoplasmosis and are not to be considered specific.⁶²

<u>Antibody detection methods:</u> Most of these assays are based on the ability to search for antibodies to histoplasmin (HMIN). HMIN has three antigens. It is an extremely specific test (100%), but sensitivity is reduced (70-100%) depending on the type of infection and the patient's level of immune depression.

The complement fixation test is a more sensitive method (94.3%) but less specific (70%) than immunodiffusion; however, use of this test is of little help in immunocompromised or AIDS patients. A Semi-Quantitative Indirect Enzyme Immunoassay (EIA) testing for IgM and IgG against the *Histoplasma* polysaccharide antigen is available by Mira-Vista Diagnostics (Indianapolis, Indiana). It is validated on both serum and CSF; false negative results may result in some progressive or chronic cases, especially in immunocompromised patients. A western-blot test has recently been validated in Brazil, providing sensitive, specific, and faster results.⁶³

Antigen detection: Enzyme immunoassay is a quantitative test which detects the presence of Histoplasma polysaccharide with a reported sensibility of up to 95%. The antigen is present in larger quantities in the urine than in the serum and the sensitivity of the test increases in immunocompromised patients and in disseminated histoplasmosis. An indication of response to therapy is the decrease over time of the urinary antigen.64,65

An antigen-capture enzyme-linked immunosorbent assay (ELISA) to detect *H. capsulatum* antigenuria in immunocompromised has been validated and distributed by the CDC. Some other antigen-based tests for *Aspergillus* spp. have been proposed and showed promising accuracy on bronchoalveolar lavage fluid .^{66,67,68} <u>Molecular tools</u>: The absence of commercially available FDA-approved molecular tests has led to the development of multiple homemade solutions

from conventional PCR to semi-nested, nested, real-time, LAMP, and RCA.^{69,70,71,72}

Therapeutic and Preventive Approach. Guidelines from the CDC, the National Institutes of Health (NIH), and the HIV Medicine Association of the Infectious Diseases Society of America (IDSA) recommend treatment with intravenous (IV) liposomal amphotericin B (3 mg/kg daily) as induction treatment for at least 2 weeks, or up to a clinical improvement and a possibility of oral treatment.⁷³

Amphotericin B lipid complex and Amphotericin B deoxycholate may represent a less

- Microscopical examination of histological or cytological specimens with H&E and special stains such as PAS and GMS may lead to the identification of *Histoplasma spp*; the infection can be associated with a lymphohistiocytic infiltrate or a granulomatous response, which is more frequently observed in immunocompetent individuals.
- Serological tests include immunodiffusion (highly specific but low sensitive in immunocompromised patients) and complement fixation (sensitive but less specific due to possible cross reactions).
- Antigen detection tests are accurate but generally non-available in non-endemic countries.
- Identification from culture is still the gold standard for *Histoplasma spp.* diagnosis.

expensive alternative in patients with a low risk of nephropathy;⁷⁴ given the risk of nephrotoxicity and the high number of interaction with other compounds, the patient should be strictly monitored during induction therapy particularly for the renal function and electrolytes balance.

After induction therapy, the treatment should be prolonged with oral itraconazole (200 mg 3 times daily for three days and then 200 mg twice daily for at least 12 months).

Additionally, long-term suppressive therapy with itraconazole (200 mg daily) may be considered in permanently immunosuppressed patients and in patients with recurrent symptoms of PDH. Even though the timing of secondary prophylaxis is still unclear, few data suggest it should be prolonged for one year and until the CD4+ T-cell count reaches 150 cells/mm³ and the patient is on effective cART for at least six months.

Itraconazole 200 mg daily is also recommended as primary prophylaxis for HIV-infected patients with CD4+ T-cell counts <150 cells/mm³ living in highly endemic areas or with potential occupational exposure to the fungus.⁷⁵

Among other azoles, fluconazole at a dosage of 800 mg daily may be used as an alternative regimen in patients who can't be treated with itraconazole, but showed a lower effectiveness and a higher risk of developing resistance. In addition, the administration of posaconazole and voriconazole seems to be effective but current literature offers only a few experiences in the usage of these antimycotic agents. Echinocandins are not active against *Histoplasma spp* and should not be used.

In case of CNS involvement liposomal amphotericin B at a dosage of 5 mg/kg daily for 4 to 6 weeks should be used as initial therapy, followed by itraconazole at a dose of 200 mg 2 or 3 times daily for at least one year and until cerebrospinal fluid normalization. The cART should also be started as soon as possible, but in severe forms, it can be delayed since the resolution of the acute phase to prevent the potential development of IRIS.

There is a lack of data regarding the better antiretroviral regimen to administer in these patients; however, a high genetic barrier drugs, as well as unboosted regimens, should be preferred according to possible drug-drug interactions between antiretroviral and antifungal treatment. Protease inhibitor-based regimens may be chosen for their potency and high genetic barrier, but they are not free from interactions because of their boosting need (with ritonavir or cobicistat). The administration of the new class of integrase inhibitors guarantees a low risk of drug-drug interactions and a rapid viral load decline. Nonetheless, among them, raltegravir does not have a high genetic barrier, elvitegravir is boosted by cobicistat, and only a few data are available on dolutegravir, and all these drugs are less available in resource-limited countries.⁷⁶

Lastly, possible drug-drug interactions and adherence to cART should be strictly monitored by physicians.⁷⁷

Conclusions. PDH carries a poor prognosis, especially when the diagnosis is delayed; giving its rarity in non-endemic areas and the variety of its clinical presentation, along with the restricted range of sensitive tests in non-endemic countries it poses a real challenge to clinicians.

We are nowadays experiencing an increase in migratory flows from tropical areas, especially those where cART is not widely available. This phenomenon could raise the probability to encounter AIDS-related diseases previously only anecdotal at our latitude in the daily clinical practice.

In our case, the prompt diagnosis was possible only thanks to direct microscopy identification since serology was negative, due to the deep immunosuppression of the patient. Prognosis may be favorable when antifungal therapy and cART are promptly administered; the co-administration of steroid treatment may be necessary when associated with HLH or immunereconstitution syndrome. In our case, the adequate combined treatment (antifungal, antiretroviral and steroidal) allowed a good clinical outcome, also if the relapse after an early interruption of the secondary prophylaxis highlights the need of a prolonged course of antifungal maintenance therapy.

Early diagnosis remains crucial to guarantee the survival of the patients, and we believe that the improvement of surveillance on this disease represents the best tool to reach this endpoint also in non-endemic countries.

Key points:

- Patients with PDH should be treated with intravenous liposomal amphotericin B (3 mg/kg daily) as induction treatment for at least two weeks, followed by oral itraconazole (200 mg 3 times daily for three days and then 200 mg twice daily for a total of at least 12 months)
- The administration of itraconazole (200 mg daily) may be considered as secondary prophylaxis in permanently immunosuppressed patients, and as primary prophylaxis in permanently immunosuppressed patients living in endemic areas.
- Patients with of CNS involvement should be treated with liposomal amphotericin B at a dosage of 5 mg/kg daily for 4 to 6 weeks, followed by itraconazole at a dose of 200 mg 2 or 3 times daily for at least one year and until cerebrospinal fluid normalization.
- cART should be started as soon as possible monitoring the patients for the risk of drug-drug interaction, IRIS occurrence, and adherence to therapy.

TAKE HOME MESSAGES

- PDH should be considered in immunocompromised patients (particularly in HIV-infected ones) coming from endemic areas presenting with fever and multiple organ dysfunctions
- In Europe diagnosis is mainly histological as serological tests are not accurate in immunocompromised patients and antigen detection tests are not generally available
- Prognosis is poor, but reversible if treatment is promptly administered
- Liposomal amphotericin-B is the treatment of choice for the first two weeks, followed by Itraconazole as prolonged maintenance therapy

References:

- Köhler JR, Hube B, Puccia R, Casadevall A, Perfect JR. Fungi that Infect Humans. Microbiol Spectr. 2017 Jun;5(3). <u>https://doi.org/10.1128/microbiolspec.FUNK-0014-2016</u> PMid:28597822
- Subedee A, Van Sickels N. Hemophagocytic Syndrome in the Setting of AIDS and Disseminated Histoplasmosis: Case Report and a Review of Literature. J Int Assoc Provid AIDS Care. 2015 Sep-Oct;14(5):391-7. <u>https://doi.org/10.1177/2325957415570740</u> PMid:25670709
- Horwath MC, Fecher RA, Deepe GS Jr. Histoplasma capsulatum, lung infection and immunity. Future Microbiol. 2015;10(6):967-75. <u>https://doi.org/10.2217/fmb.15.25</u> PMid:26059620 PMCid:PMC4478585
- Jones JL, Hanson DL, Dworkin MS, Alderton DL, Fleming PL, Kaplan JE, Ward J Surveillance for AIDS-defining opportunistic illnesses, 1992-1997. MMWR CDC Surveill Summ. 1999 Apr 16;48(2):1-22. <u>https://doi.org/10.1001/archderm.135.8.897</u>
- Martin-Iguacel R, Kurtzhals J, Jouvion G, Nielsen SD, Llibre JM. Progressive disseminated histoplasmosis in the HIV population in Europe in the HAART era. Case report and literature review. Infection. 2014 Aug;42(4):611-20. <u>https://doi.org/10.1007/s15010-014-0611-7</u> PMid:24627267
- Daher EF, Silva GB Jr, Barros FA, Takeda CF, Mota RM, Ferreira MT, Oliveira SA, Martins JC, Araújo SM, Gutiérrez-Adrianzén OA. Clinical and laboratory features of disseminated histoplasmosis in HIV patients from Brazil. Trop Med Int Health. 2007 Sep;12(9):1108-15. <u>https://doi.org/10.1111/j.1365-3156.2007.01894.x</u> PMid:17875020
- Istituto Superiore di Sanità. Aggiornamento delle nuove diagnosi di infezione da HIV e dei casi di AIDS in Italia al 31 Dicembre 2016.
- Bahr NC, Antinori S, Wheat LJ, Sarosi GA. Histoplasmosis infections worldwide: thinking outside of the Ohio River valley. Curr Trop Med Rep. 2015 Jun 1;2(2):70-80. <u>https://doi.org/10.1007/s40475-015-0044-0</u> PMCid:PMC4535725



- Benedict K, Mody RK. Epidemiology of Histoplasmosis Outbreaks, United States, 1938-2013. Emerg Infect Dis. 2016 Mar;22(3):370-8. <u>https://doi.org/10.3201/eid2203.151117</u> PMid:26890817 PMCid:PMC4766901
- Colombo AL, Tobón A, Restrepo A, Queiroz-Telles F, Nucci M. Epidemiology of endemic systemic fungal infections in Latin America. Med Mycol. 2011 Nov;49(8):785-98. https://doi.org/10.3109/13693786.2011.577821
- Wang TL1, Cheah JS, Holmberg K. Case report and review of disseminated histoplasmosis in South-East Asia: clinical and epidemiological implications. Trop Med Int Health. 1996 Feb;1(1):35-42. <u>https://doi.org/10.1046/j.1365-3156.1996.d01-10.x</u> PMid:8673821
- Gugnani HC. Histoplasmosis in Africa: a review. Indian J Chest Dis Allied Sci. 2000 Oct-Dec;42(4):271-7. PMid:15597674
- Confalonieri M1, Nanetti A, Gandola L, Colavecchio A, Aiolfi S, Cannatelli G, Parigi P, Scartabellati A, Della Porta R, Mazzoni A. Histoplasmosis capsulati in Italy: autochthonous or imported? Eur J Epidemiol. 1994 Aug;10(4):435-9. PMid:7843347
- Ashbee HR, Evans EGV, Viviani MA, Dupont B, Chryssanthou E, Surmont I, et al. Histoplasmosis in Europe: report on an epidemiological survey from the European Confederation of Medical Mycology Working Group. Med Mycol. 2008;46:57–65. <u>https://doi.org/10.1080/13693780701591481</u> PMid:17885939
- Centers for Disease Control. Revision of the CDC Surveillance Case Definition of Acquired Immunodeficiency Syndrome. MMWR 1987; 36 (Suppl. No 36).
- Denning DW. Minimizing fungal disease deaths will allow the UNAIDS target of reducing annual AIDS deaths below 500 000 by 2020 to be realized. Philos Trans R Soc Lond B Biol Sci. 2016 Dec 5;371(1709).
- López Daneri GA, Arechavala A, Iovannitti CA, Mujica MT. Histoplasmosis diseminada en pacientes HIV/SIDA: Buenos Aires, 2009-2014. Medicina. 76. 2016; 332-337.

- 18. Antinori S1, Magni C, Nebuloni M, Parravicini C, Corbellino M, Sollima S, Galimberti L, Ridolfo AL, Wheat LJ. Histoplasmosis among human immunodeficiency virus-infected people in Europe: report of 4 cases and review of the literature. Medicine (Baltimore). 2006 Jan;85(1):22-36.
- https://doi.org/10.1097/01.md.0000199934.38120.d4 PMid:16523050
- Woods JP. Revisiting old friends: Developments in understanding 19. Histoplasma capsulatum pathogenesis. J Microbiol. 2016 Mar;54(3):265-76. https://doi.org/10.1007/s12275-016-6044-5 Mar;54(3):265-76. PMid:26920886
- 20. Woods JP1, Heinecke EL, Luecke JW, Maldonado E, Ng JZ, Retallack DM, Timmerman MM. Pathogenesis of Histoplasma capsulatum. Semin Respir Infect. 2001 Jun;16(2):91-101. PMid:11521241
- 21. Taylor ML, Díaz S, González PA, Sosa AC, Toriello C. Relationship between pathogenesis and immune regulation mechanisms in histoplasmosis: a hypothetical approach. Rev Infect Dis. 1984 Nov-Dec;6(6):775-82. https://doi.org/10.1093/clinids/6.6.775 PMid:6240756
- 22. Sepúlveda VE, Williams CL1, Goldman WE2. Comparison of phylogenetically distinct Histoplasma strains reveals evolutionarily divergent virulence strategies. MBio. 2014 Jul 1;5(4):e01376-14. https://doi.org/10.1128/mBio.01376-14 PMCid:PMC4161242
- 23. Kauffman CA. Histoplasmosis: a clinical and laboratory update. Clin Microbiol Rev. 2007 Jan;20(1):115-32. https://doi.org/10.1128/CMR.00027-06 PMid:17223625 PMCid:PMC1797635
- 24. Sizemore TC. Rheumatologic manifestations of histoplasmosis: a review. Rheumatol Int. 2013 Dec;33(12):2963-5. https://doi.org/10.1007/s00296-013-2816-y PMid:23835880
- 25. Unis G, Pêgas KL, Severo LC. [Pulmonary histoplasmoma in Rio Grande do Sul]. Rev Soc Bras Med Trop. 2005 Jan-Feb;38(1):11-4. https://doi.org/10.1590/S0037-86822005000100003 PMid:15717088
- 26. Diaz RI, Sigler EJ, Rafieetary MR, Calzada JI. Ocular histoplasmosis syndrome. Surv Ophthalmol. 2015 Jul-Aug;60(4):279-95. https://doi.org/10.1016/j.survophthal.2015.02.005 PMid:25841248
- 27. Oliveira CC. Peripheral T-Cell Lymphoma in Mediastinum Lymph Nodes and Lung Associated to Histoplasmosis in a Patient with Chronic Lymphoid Leukemia/Small Lymphocytic Lymphoma. Mediterr J Hematol Infect Dis. 2017 Jun 20;9(1):e2017044. https://doi.org/10.4084/mjhid.2017.044 PMid:28698787 PMCid:PMC5499492
- 28. Garbee DD, Pierce SS, Manning J. Opportunistic Fungal Infections in Critical Care Units. Crit Care Nurs Clin North Am. 2017 Mar;29(1):67-79.
- https://doi.org/10.1016/j.cnc.2016.09.011 PMid:28160958
- De D, Nath UK. Disseminated Histoplasmosis in Immunocompetent Individuals- not a so Rare Entity, in India. Mediterr J Hematol Infect Dis. 2015 Apr 20;7(1):e2015028. https://doi.org/10.4084/mjhid.2015.028
- PMid:25960856 PMCid:PMC4418405 30. Focà E, Odolini S, Brianese N, Carosi G. Malaria and hiv in adults: when the parasite runs into the virus. Mediterr J Hematol Infect Dis. 2012;4(1):e2012032. https://doi.org/10.4084/mjhid.2012.032 PMid:22708047 PMCid:PMC3375742
- 31. Adenis A, Nacher M, Hanf M, Vantilcke V, Boukhari R, Blachet D, Demar M, Aznar C, Carme B, Couppie P. HIV-associated histoplasmosis early mortality and incidence trends: from neglect to priority. PLoS Negl Trop Dis. 2014 Aug 21;8(8):e3100. https://doi.org/10.1371/journal.pntd.0003100 PMid:25144374 PMCid:PMC4140672
- 32. Untanu RV, Akbar S, Graziano S, Vajpayee N. Histoplasmosis-Induced Hemophagocytic Lymphohistiocytosis in an Adult Patient: A Case Report and Review of the Literature. Case Rep Infect Dis. 2016;2016:1358742. https://doi.org/10.1155/2016/1358742
- 33. Henter JI, Horne A, Aricó M, Egeler RM, Filipovich AH, Imashuku S, Ladisch S, McClain K, Webb D, Winiarski J, Janka G. HLH-2004: Diagnostic and therapeutic guidelines for hemophagocytic lymphohistiocytosis. Pediatr Blood Cancer. 2007 Feb;48(2):124-31. https://doi.org/10.1002/pbc.21039 PMid:16937360
- 34. Townsend JL, Shanbhag S, Hancock J, Bowman K, Nijhawan AE. Histoplasmosis-Induced Hemophagocytic Syndrome: A Case Series and Review of the Literature. Open Forum Infect Dis. 2015 Apr 15;2(2):ofv055. https://doi.org/10.1093/ofid/ofv055



- 35. Nyalakonda H, Albuerne M, Suazo Hernandez LP, Sarria JC. Central Nervous System Histoplasmosis in Acquired Immunodeficiency Syndrome. Am J Med Sci. 2016 Feb;351(2):177-86. https://doi.org/10.1016/j.amjms.2015.11.016 PMid:26897273
- 36. Wheat LJ, Musial CE, Jenny-Avital E. Diagnosis and management of central nervous system histoplasmosis. Clin Infect Dis. 2005 Mar 15;40(6):844-52. https://doi.org/10.1086/427880 PMid:15736018
- 37. Soza GM, Patel M, Readinger A, Ryan C. Disseminated cutaneous histoplasmosis in newly diagnosed HIV. Proc (Bayl Univ Med Cent). 2016 Jan;29(1):50-1.36 Klein IP, Martins MA, Martins MD, Carrard VC. Diagnosis of HIV infection on the basis of histoplasmosis-related oral ulceration. Spec Care Dentist. 2016 Mar-Apr;36(2):99-103.
- 38. Koene RJ, Catanese J, Sarosi GA. Adrenal hypofunction from histoplasmosis: a literature review from 1971 to 2012. Infection. 2013 Aug;41(4):757-9.
- https://doi.org/10.1007/s15010-013-0486-z PMid:23771479 39. Nimitvilai S, Thammaprasert W, Vinyuvat S. Histoplasmosis myositis: a case report and literature review. Southeast Asian J Trop Med Public Health. 2015 Jul;46(4):738-42. PMid:26867394
- 40. Mambie A, Pasquet A, Melliez H, Bonne S, Blanc AL, Patoz P, Ajana F. A case of immune reconstitution inflammatory syndrome related to a disseminated histoplasmosis in an HIV-1 infected patient. AIDS. 2013 Aug 24;27(13):2170-2.

https://doi.org/10.1097/01.aids.0000432448.53110.e3 PMid:24384595

- 41. Silva TC, Treméa CM, Zara AL, Mendonça AF, Godoy CS, Costa CR, Souza LK, Silva MR. Prevalence and lethality among patients with histoplasmosis and AIDS in the Midwest Region of Brazil. Mycoses. 2017 Jan;60(1):59-65. https://doi.org/10.1111/myc.12551 PMid:27625302
- 42. Gupta N, Arora SK, Rajwanshi A, Nijhawan R, Srinivasan R. Histoplasmosis: cytodiagnosis and review of literature with special diagnosis differential emphasis on on cytomorphology. Cytopathology. 2010 Aug;21(4):240-4. https://doi.org/10.1111/j.1365-2303.2009.00693.x PMid:19843140
- 43. Qin L, Zhao L, Tan C, Chen XU, Yang Z, Mo W. A novel method of combining Periodic Acid Schiff staining with Wright-Giemsa staining to identify the pathogens Penicillium marneffei, Histoplasma capsulatum, Mucor and Leishmania donovani in bone marrow smears. Exp Ther Med. 2015 May;9(5):1950-1954. https://doi.org/10.3892/etm.2015.2357 PMid:26136921 PMCid:PMC4471769
- 44. Mukunyadzi P, Johnson M, Wyble JG, Scott M. Diagnosis of histoplasmosis in urine cytology: reactive urothelial changes, a diagnostic pitfall. Case report and literature review of urinary tract infections. Diagn Cytopathol. 2002 Apr;26(4):243-6. https://doi.org/10.1002/dc.10049 PMid:11933270
- Goldani LZ, Klock C, Diehl A, Monteiro AC, Maia AL. Histoplasmosis of the thyroid. J Clin Microbiol. 2000 2000 Oct;38(10):3890-1. PMid:11015430 PMCid:PMC87503
- 46 Koley S, Mandal RK, Khan K, Choudhary S, Banerjee S. Disseminated Cutaneous Histoplasmosis, an Initial Manifestation of HIV, Diagnosed with Fine Needle Aspiration Cytology. Indian J Dermatol. 2014 Mar;59(2):182-5. https://doi.org/10.4103/0019-5154.127681 PMid:24700939 PMCid:PMC3969680
- 47. Rajeshwari M, Xess I, Sharma MC, Jain D. Acid-Fastness of Histoplasma in Surgical Pathology Practice. J Pathol Transl Med. 2017 Sep;51(5):482-487. https://doi.org/10.4132/jptm.2017.07.11 PMid:28934824 PMCid:PMC5611531
- 48. Antinori S. Histoplasma capsulatum: more widespread than previously thought. Am J Trop Med Hyg. 2014 Jun;90(6):982-3. https://doi.org/10.4269/ajtmh.14-0175 PMid:24778192 PMCid:PMC4047757
- 49. Wheat LJ, Azar MM, Bahr NC, Spec A, Relich RF, Hage C. Histoplasmosis. Infect Dis Clin North Am. 2016 Mar;30(1):207-27. https://doi.org/10.1016/j.idc.2015.10.009 PMid:26897068
- 50. Guarner J, Brandt ME. Histopathologic diagnosis of fungal infections in the 21st century. Clin Microbiol Rev. 2011 Apr;24(2):247-80. https://doi.org/10.1128/CMR.00053-10 PMid:21482725 PMCid:PMC3122495
- 51. Mukhopadhyay S, Katzenstein AL. Biopsy findings in acute pulmonary histoplasmosis: unusual histologic features in 4 cases mimicking lymphomatoid granulomatosis. Am J Surg Pathol. 2010 Apr;34(4):541-6. https://doi.org/10.1097/PAS.0b013e3181d4388b

PMid:20351490

- 52. Ollague Sierra JE, Ollague Torres JM. New clinical and histological patterns of acute disseminated histoplasmosis in human immunodeficiency virus-positive patients with acquired immunodeficiency syndrome. Am J Dermatopathol. 2013 Apr;35(2):205-12. <u>https://doi.org/10.1097/DAD.0b013e31822fd00a</u> PMid:22157244
- 53. McLeod DS, Mortimer RH, Perry-Keene DA, Allworth A, Woods ML, Perry-Keene J, McBride WJ, Coulter C, Robson JM. Histoplasmosis in Australia: report of 16 cases and literature review. Medicine (Baltimore). 2011 Jan;90(1):61-8. https://doi.org/10.1097/MD.0b013e318206e499 PMid:21200187
- 54. Baddley JW, Sankara IR, Rodriquez JM, Pappas PG, Many WJ Jr. Histoplasmosis in HIV-infected patients in a southern regional medical center: poor prognosis in the era of highly active antiretroviral therapy. Diagn Microbiol Infect Dis. 2008 Oct;62(2):151-6. <u>https://doi.org/10.1016/j.diagmicrobio.2008.05.006</u> PMid:18597967
- 55. Couppié P, Aznar C, Carme B, Nacher M. American histoplasmosis in developing countries with a special focus on patients with HIV: diagnosis, treatment, and prognosis. Curr Opin Infect Dis. 2006 Oct;19(5):443-9.

https://doi.org/10.1097/01.qco.0000244049.15888.b9 PMid:16940867

- 56. Akpek G, Lee SM, Gagnon DR, Cooley TP, Wright DG. Bone marrow aspiration, biopsy, and culture in the evaluation of HIVinfected patients for invasive mycobacteria and histoplasma infections. Am J Hematol. 2001 Jun;67(2):100-6. <u>https://doi.org/10.1002/ajh.1086</u> PMid:11343381
- Nightingale SD, Parks JM, Pounders SM, Burns DK, Reynolds J, Hernandez JA. Disseminated histoplasmosis in patients with AIDS. South Med J. 1990Jun;83(6):624-30. https://doi.org/10.1097/00007611-199006000-00007 PMid:2356493
- Boyce KJ, Andrianopoulos A.Fungal dimorphism: the switch from hyphae to yeast is a specialized morphogenetic adaptation allowing colonization of a host. FEMS Microbiol Rev. 2015 Nov; 39(6):797-811. https://doi.org/10.1093/femsre/fuv035 PMid:26253139
- 59. Arango-Bustamante K, Restrepo A, Cano LE, de Bedout C, Tobón AM, González A. Diagnostic value of culture and serological tests in the diagnosis of histoplasmosis in HIV and non-HIV Colombian patients. Am J Trop Med Hyg. 2013 Nov;89(5):937-42. https://doi.org/10.4269/ajtmh.13-0117 PMid:24043688 PMCid:PMC3820340
- Prechter GC, Prakash UB. Bronchoscopy in the diagnosis of pulmonary histoplasmosis. Chest 1989; 95:1033. https://doi.org/10.1378/chest.95.5.1033
- Chalupová J, Raus M, Sedlářová M, Sebela M. Identification of fungal microorganisms by MALDI-TOF mass spectrometry. Biotechnol Adv. 2014 Jan-Feb;32(1):230-41. https://doi.org/10.1016/j.biotechadv.2013.11.002 PMid:24211254
- Powers-Fletcher MV, Hanson KE. Non-culture diagnostics in fungal disease. Infect Dis Clin North Am. 2016; 30(1): 37-49. <u>https://doi.org/10.1016/j.idc.2015.10.005</u> PMid:26897062
- Swartzentruber S, Rhodes L, Kurkjian K, Zahn M, Brandt ME, Connolly P, WheatLJ. Diagnosis of acute pulmonary histoplasmosis by antigen detection. Clin InfectDis. 2009 Dec 15;49(12):1878-82. https://doi.org/10.1086/648421 PMid:19911965
- 64. Scheel CM, Samayoa B, Herrera A, Lindsley MD, Benjamin L, Reed Y, Hart J, Lima S, Rivera BE, Raxcaco G, Chiller T, Arathoon E, Gómez BL. Development and evaluation of an enzyme-linked immunosorbent assay to detect Histoplasma capsulatum antigenuria in immunocompromised patients. Clin Vaccine Immunol. 2009 Jun;16(6):852-8. https://doi.org/10.1128/CVI.00066-09

PMid:19357311 PMCid:PMC2691040

65. Cloud JL, Bauman SK, Neary BP, Ludwig KG, Ashwood ER. Performance characteristics of a polyclonal enzyme immunoassay for the quantitation of Histoplasma antigen in human urine samples. Am J Clin Pathol. 2007Jul;128(1):18-22. https://doi.org/10.1309/Q7879TYDW5D93QK7 PMid:17580268

- 66. Theel ES, Harring JA, Dababneh AS, Rollins LO, Bestrom JE, Jespersen DJ. Reevaluation of commercial reagents for detection of Histoplasma capsulatum antigen in urine. J Clin Microbiol. 2015 Apr;53(4):1198-203. <u>https://doi.org/10.1128/JCM.03175-14</u> PMid:25631806 PMCid:PMC4365218
- 67. Theel ES, Jespersen DJ, Harring J, et al. Evaluation of an enzyme immunoassay for detection of Histoplasma capsulatum antigen from urine specimens. J Clin Microbiol 2013;51:3555. <u>https://doi.org/10.1128/JCM.01868-13</u> PMid:23966508 PMCid:PMC3889733
- Prattes J, Heldt S, Eigl S, Hoenigl M. Point of care testing for the diagnosis of fungal infections: are we there yet? Curr Fungal Infect Rep. 2016; 10: 43-50. <u>https://doi.org/10.1007/s12281-016-0254-5</u> PMid:27358661 PMCid:PMC4896970
- 69. Raja HA, Miller AN, Pearce CJ, Oberlies NH Fungal Identification Using Molecular Tools: A Primer for the Natural Products Research Community. 1 J Nat Prod. 2017 Mar 24;80(3):756-770. <u>https://doi.org/10.1021/acs.jnatprod.6b01085</u> PMid:28199101 PMCid:PMC5368684
- 70. Babady NE, Buckwalter SP, Hall L, Le Febre KM, Binnicker MJ, Wengenack NL.Detection of Blastomyces dermatitidis and Histoplasma capsulatum from culture isolates and clinical specimens by use of real-time PCR. J Clin Microbiol. 2011Sep;49(9):3204-8. <u>https://doi.org/10.1128/JCM.00673-11</u> PMid:21752970 PMCid:PMC3165572
- Bialek R, Cirera AC, Herrmann T, Aepinus C, Shearn-Bochsler VI, Legendre AM. Nested PCR assays for detection of Blastomyces dermatitidis DNA inparaffin-embedded canine tissue. J Clin Microbiol. 2003 Jan;41(1):205-8. https://doi.org/10.1128/JCM.41.1.205-208.2003

PMid:12517849 PMCid:PMC149559

- Molecular Identification of Fungi anuary 2010. Publisher: Springer ISBN: 978-3-642-05041-1
- 73. Panel on Opportunistic Infections in HIV-Infected Adults and Adolescents. Guidelines for the prevention and treatment of opportunistic infections in HIV-infected adults and adolescents: recommendations from the Centers for Disease Control and Prevention, the National Institutes of Health, and the HIV Medicine Association of the Infectious Diseases Society of America. Available at <u>http://aidsinfo.nih.gov/contentfiles/lvguidelines/adult_oi.pdf</u>. Accessed (25/07/2017)
- 74. Johnson PC, Wheat LJ, Cloud GA, Goldman M, Lancaster D, Bamberger DM, Powderly WG, Hafner R, Kauffman CA, Dismukes WE; U.S. National Institute of Allergy and Infectious Diseases Mycoses Study Group. Safety and efficacy of liposomal amphotericin B compared with conventional amphotericin B for induction therapy of histoplasmosis in patients with AIDS. Ann Intern Med. 2002 Jul 16;137(2):105-9.

https://doi.org/10.7326/0003-4819-137-2-200207160-00008 PMid:12118965

- 75. Goldman M, Zackin R, Fichtenbaum CJ, Skiest DJ, Koletar SL, Hafner R, Wheat LJ, Nyangweso PM, Yiannoutsos CT, Schnizlein-Bick CT, Owens S, Aberg JA; AIDS Clinical Trials Group A5038 Study Group. Safety of discontinuation of maintenance therapy for disseminated histoplasmosis after immunologic response to antiretroviral therapy. Clin Infect Dis. 2004 May 15;38(10):1485-9. https://doi.org/10.1086/420749 PMid:15156489
- 76. Consolidated Guidelines on the Use of Antiretroviral Drugs for Treating and Preventing HIV Infection: Recommendations for a Public Health Approach. Geneva: World Health Organization; 2013 Jun. http://www.who.int/hiv/pub/guidelines/arv2013/download/en/
- 77. Focà E, Odolini S, Sulis G, Calza S, Pietra V, Rodari P, Giorgetti PF, Noris A, Ouedraogo P, Simpore J, Pignatelli S, Castelli F. Clinical and immunological outcomes according to adherence to first-line HAART in a urban and rural cohortof HIV-infected patients in Burkina Faso, West Africa. BMC Infect Dis. 2014 Mar21;14:153. <u>https://doi.org/10.1186/1471-2334-14-153</u> PMid:24656065 PMCid:PMC3994430