

In Situ Distribution of HIV-Binding CCR5 and C-Type Lectin Receptors in the Human Endocervical Mucosa

Taha Hirbod, Tove Kaldensjö*, Kristina Broliden

Department of Medicine, Division of Infectious Diseases, Center for Molecular Medicine, Karolinska Institutet, Karolinska University Hospital, Stockholm, Sweden

Abstract

The endocervical mucosa is believed to be a primary site of HIV transmission. However, to date there is little known about the distribution of the HIV co-receptor CCR5 and the HIV-binding C-type lectin receptors, including Langerin, dendritic cell (DC)-specific intercellular adhesion molecule-grabbing non-integrin (DC-SIGN) and mannose receptor (MR) at this site. We therefore characterized the expression of these molecules in the endocervix of HIV seronegative women by computerized image analysis. Endocervical tissue biopsies were collected from women (n = 6) undergoing hysterectomy. All study individuals were diagnosed with benign and non-inflammatory diseases. CCR5+ CD4+ CD3+ T cells were found within or adjacent to the endocervical epithelium. The C-type lectin Langerin was expressed by intraepithelial CD1a+ CD4+ and CD11c+ CD4+ Langerhans cells, whereas DC-SIGN+ MR+ CD11c myeloid dendritic cells and MR+ CD68+ macrophages were localized in the submucosa of the endocervix. The previously defined immune effector cells including CD8+, CD56+, CD19+ and IgD+ cells were also found in the submucosa as well as occasional CD123+ BDCA-2+ plasmacytoid dendritic cells. Understanding the spatial distribution of potential HIV target cells and immune effector cells in relation to the endocervical canal forms a basis for deciphering the routes of HIV transmission events in humans as well as designing HIV-inhibiting compounds.

Citation: Hirbod T, Kaldensjö T, Broliden K (2011) In Situ Distribution of HIV-Binding CCR5 and C-Type Lectin Receptors in the Human Endocervical Mucosa. PLoS ONE 6(9): e25551. doi:10.1371/journal.pone.0025551

Editor: Xia Jin, University of Rochester, United States of America

Received June 28, 2011; Accepted September 7, 2011; Published September 30, 2011

Copyright: © 2011 Hirbod et al. This is an open-access article distributed under the terms of the Creative Commons Attribution License, which permits unrestricted use, distribution, and reproduction in any medium, provided the original author and source are credited.

Funding: This study was supported by grants from Vetenskapsrådet, SIDA and Stiftelsen Läkare mot AIDS. The funders had no role in study design, data collection and analysis, decision to publish, or preparation of the manuscript.

1

Competing Interests: The authors have declared that no competing interests exist.

* E-mail: tove.kaldensjo@ki.se

Introduction

The predominant route of human immunodeficiency virus (HIV) infection in women is across the genital mucosa through heterosexual transmission. However, the relative susceptibility of individual mucosal sites in the female genital tract to primary HIV transmission is unknown. The influence of hormones and sexually transmitted infections as well as the exposure to microbial antigens in the seminal plasma make the endocervical mucosa a complex immunological environment. The mechanical barrier formed by the single-layered columnar epithelium of the endocervix is, even when intact, less robust for preventing the invasion of pathogens than the multi-layered squamous epithelium of the vagina and ectocervix [1]. Although the mucus in the endocervical canal provides a medium for innate immune molecules and forms a physical barrier to invading pathogens [2], it is never totally impermeable. In an ex vivo organ culture model, both cell-bound HIV and virions were temporarily trapped by the cervical mucus but could also reach the epithelial surface and penetrate to mucosal target cells [3].

In vivo studies in rhesus macaques [4,5] and human vaginal explant studies [6] suggest that HIV target cells in the genital tract mucosa are CD4+ T cells, Langerhans cells (LCs), interstitial dendritic cells (DCs) and macrophages. In addition to conventional binding to the main receptor CD4 and the co-receptor CCR5; DCs, LCs and macrophages can bind HIV through other receptor pathways including C-type lectin receptors (CLRs) [7]. Little is known about the presence and distribution of HIV-binding CLRs such as the mannose receptor (MR) [8,9], the DC-specific intercellular adhesion molecule-grabbing non-integrin (DC-SIGN)

[10] and Langerin [11] in the human endocervix. The physiological role of these receptors when bound to HIV particles is dependent on the location, timing and concentration of the inoculum as well as on host inflammatory and hormonal factors. For example, HIV-binding to DC-SIGN impairs DC maturation, weakens T cell proliferation and mediates transmission of HIV to T cells [11] whereas immature LCs may form a barrier against HIV infection by efficiently capturing and degrading the virus through Langerin [12].

Previous studies of HIV or simian immunodeficiency virus (SIV) immune markers in the endocervical mucosa are limited and based on either flow cytometry of enzyme-digested tissues or cytobrush-obtained cervical specimens from humans [13,14,15], or immuno-histochemical staining on tissue samples derived from rhesus macaques [16] and humans [17,18,19]. However, the distribution of CCR5+ CD4+ T cells or of CLR expressing antigen-presenting cell subsets has not been described in human endocervical tissue. This study was therefore designed to characterize and define these HIV-binding receptors at the single cell level in the epithelial and submucosal compartments of the human endocervix.

Materials and Methods

Study population and sample collection

Written informed consent was obtained from all study subjects, and ethical approval was obtained from the Regional Ethical Review Board in Stockholm. Endocervical tissue samples were obtained from six women undergoing hysterectomy for non-malignant, non-inflammatory indications (leiomyomata and adenomyosis); mean age was 47.5 years (range 39–51 years). The

inclusion criteria were: HIV IgG seronegativity, no clinical symptoms of sexually transmitted infections during the prior three months and no use of hormonal therapy. The hysterectomy samples were immediately transported on ice to the pathology department, where a gynecological pathology specialist collected endocervical tissue samples. Menstrual cycle stage was determined by endometrial dating. Two study subjects were in the proliferative phase, two were in the secretory phase, and two had an inactive endometrium.

In situ detection of cellular markers by immunostaining

The endocervical tissue samples were snap frozen in liquid nitrogen within 30 minutes of surgical removal. As previously described [20,21], the cryopreserved tissue samples were sectioned to 8 µm, fixed in 2% formaldehyde, blocked for endogenous biotin (Biotin/Avidin Blocking Kit; Vector Laboratories, Burlingame, CA) and immunohistochemically stained. The following anti-human antibodies were used to detect the immune markers of interest: goat anti-Langerin (clone#: AF2088 diluted 1:250), mouse anti-DC-SIGN (clone#: 120507 diluted 1:500), goat anti-DLEC (BDCA-2 clone#: AF1376 diluted 1:25) (R&D Systems, Minneapolis, MN), mouse anti-CD4 (clone#: SK3 diluted 1:10), mouse-anti CD3 (clone#: SK7 diluted 1:10), mouse anti-CD8 (clone#: SK1 diluted 1:10), mouse anti-CD56 (clone#: MY31 diluted 1:500), mouse anti-CD19 (clone#: HIB19 diluted 1:500), mouse anti-MR (clone#: 19.2 diluted 1:700), mouse anti-CD11c (clone#: B-ly6 diluted 1:100), mouse anti-CD123 (clone#: 9F5 diluted 1:1000), mouse anti-CD123 (clone#: 7G3 diluted 1:10) (BD Pharmingen, Franklin Lakes, NJ), rat anti-CD4 (clone#: YNB46.1.8 diluted 1:100), mouse anti-CD1a (clone#: NA/1/34-HLK diluted 1:500) (Serotec, Düsseldorf, Germany), mouse anti-CD68 (clone#: EBM11 diluted 1:200) (DAKO, Stockholm, Sweden), goat anti-IgD (clone#: 2030-08 diluted 1:5000) (SouthernBiotech, Birmingham, AL) and mouse anti-CCR5 (clone#: MC-5 diluted 1:100) (kindly provided by Professor M. Mack from the University Clinic of Regensburg, Germany). Thereafter biotinylated secondary antibodies diluted 1:500 were added; rabbit antimouse, rabbit anti-goat (DAKO), goat anti-mouse (Caltag Laboratories, Invitrogen, Life Technologies Corporation, Carlsbad, CA, USA) or goat anti-rat (Vector laboratories). The staining reactions were developed brown by using diaminobenzidine tetrahydrochloride (DAB; Vector Laboratories), and nuclear counterstaining was performed with hematoxylin. Digital images were transferred from a DMR-X microscope (Leica, Wetzlar, Germany) into a computerized image analysis system, Quantimet, Q 550 IW (Leica Imaging Systems, Cambridge, UK). For one and double - fluorescent staining, endocervical tissue sections were stained as described above except that Alexa Flour 488 streptavidin (Invitrogen) or Alexa Flour 594 labeled streptavidin (Invitrogen) were used to visualize the cells of interest.

Fluorescently labeled cells were evaluated using the Qwin 550 software and a filter-free spectral confocal microscope (Leica TCS SP2 AOBS). Negative control staining consisted of irrelevant mouse, rat or goat IgG (DAKo).

Quantitative analysis

Expression of the investigated markers was analyzed in approximately $3\times10^6~\mu\mathrm{m}^2$ endocervical tissue per study individual by using the computerized image analysis system, Quantimet, Q 550 IW (Leica) and Adobe Photoshop CS3 (Adobe Systems Incorporated, San Jose, CA).

Results

Distribution of CD4+ and antigen-presenting cells in the human endocervix

CD4+ cells were organized within or in close proximity to the endocervical columnar epithelium in all study subjects (median: 0.012 positive cells/100 µm² [range: 0.006–0.027 positive cells/ 100 μm²]). Representative results are presented in Figure 1. CD11c+ cells (defined here as mucosal myeloid DCs) followed a similar distribution pattern and frequency as CD4+ cells (median: 0.013 positive cells/100 µm² [range: 0.007–0.024 positive cells/ 100 μm²]) (Figure 1). CD68+ cells (defined here as macrophages) were also present in both the intraepithelial and submucosal compartments, but not in the clustered distribution noted for CD4+ and CD11c+ cells (Figure 1). However, CD68+ cells were the most frequent of all cellular markers investigated in this endocervical tissue (median: 0.036 positive cells/100 µm² [range: 0.017-0.049 positive cells/100 µm²]), whereas CD1a+ cells (defined here as LCs), which were mainly located within the epithelium, were the least abundant (median: 0.002 positive cells/ $100 \, \mu \text{m}^2$ [range: 0.0004-0.014 positive cells/ $100 \, \mu \text{m}^2$]) (Figure 1). CD123+ cells were present in low frequencies and solely in the submucosal compartment (median: 0.007 positive cells/100 µm² [range: 0.003–0.011 positive cells/100 µm²]) (Figure 1).

CD4 was expressed on 40–52% of endocervical CD3+ T cells, but also on all detected CD1a+ and CD11c+ cells. Representative results are presented in figure 2. Although all CD1a+ LCs were CD11c+, merely 15% of CD11c+ cells expressed CD1a (Figure 2). CD4 was also expressed on 8% of CD123+ cells (Figure 2). Since CD123 is expressed by plasmacytoid DCs (pDCs) but may also be expressed by additional cell types, a supplementary pDC-specific marker, BDCA-2, was used. Only 17% of the CD123+ cells coexpressed BDCA-2 and could thus accurately be defined as pDCs (Figure 2). The CD123+BDCA-2+ cells expressed neither CD1a nor CD11c (data not shown).

CLRs and CCR5 are expressed in the human endocervix

Langerin+ cells were scarce (median: 0.009 positive cells/ 100 μ m² [range: 0.004–0.015 positive cells/100 μ m²]) and mainly located within the epithelium but also in the underlying submucosa. Representative results are presented in figure 3. Langerin was expressed on 45% of the CD11c+ cells, 4% of the CD4+ cells (Figure 3) and all detected endocervical CD1a+ cells but not on CD68+ cells (data not shown). MR was the most frequent CLR detected (median: 0.05 positive cells/100 µm² [range: 0.013–0.08 positive cells/100 µm²]). MR expressing cells were not detected in the epithelium; however, the CLR was present in the underlying submucosa as close as 30 µm from the epithelial surface (Figure 3). The distribution of DC-SIGN+ cells was similar to that of MR+ cells (as close as 50 µm from the epithelial surface) although less frequent (median: 0.009 positive cells/100 µm² [range: 0.005–0.028 positive cells/100 µm²]) (Figure 3). Moreover, in some study individuals certain parts of the columnar epithelium expressed a weak unspecific DC-SIGN staining. Both MR and DC-SIGN were frequently expressed on CD68+ cells (97% and 35%, respectively) and on CD11c+ cells (86% and 38%, respectively) (Figure 3), but not on CD1a+ cells (data not shown). CD1a+ cells did not express CCR5, whereas CCR5+CD4+ cells and CCR5+CD11c+ cells were apparent within and adjacent to the endocervical epithelium (Figure 3). Neither of the investigated CLRs was present on CD123+BDCA-2+ cells (data not shown).

Distribution of immune effector cells in the human endocervix

Effector cells with potential cytotoxic activity or antibody-dependent functional activity include CD8+ cells (here defined as cytotoxic T cells), CD56+ cells (defined as a subset of natural killer cells) and CD19+ cells (defined as B cells), respectively. The distribution of CD8+, CD56+, CD19+ and IgD+ cells was characterized (Figure 4), but the cells were not further quantified.

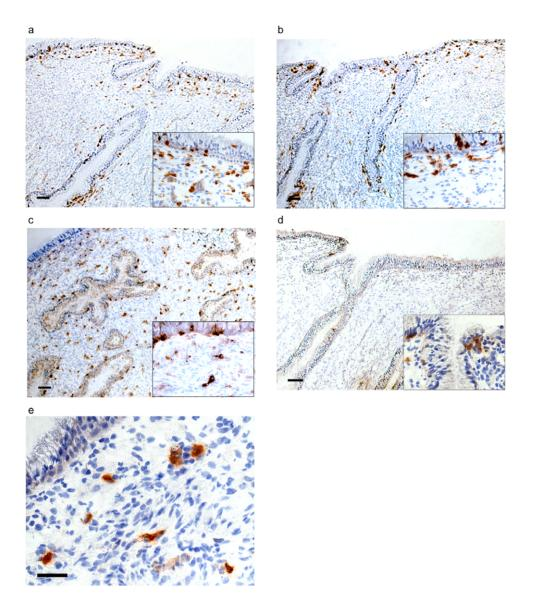

Figure 1. Distribution of CD4+ and antigen-presenting cells in the human endocervix. a: CD4+, Scale bar: 100 μm. Box depicts zoomed area proximal to columnar epithelium. b: CD11c+, Scale bar: 100 μm. Box depicts zoomed area proximal to columnar epithelium. c: CD68+, Scale bar: 100 μm. Box depicts zoomed area proximal to columnar epithelium. d: CD1a+, Scale bar: 100 μm. Box depicts zoomed area proximal to columnar epithelium. e: CD123+, Scale bar: 50 μm. doi:10.1371/journal.pone.0025551.g001

Like the distribution pattern of CD4+ and CD11c+ cells, CD8+ cells were located within or close to the endocervical epithelium. CD56+ cells were also detected both in the epithelium and the submucosa. In contrast, CD19+ cells as well as IgD producing cells were only seen in the submucosa (as close as 120 μm and 55 μm to the epithelial surface, respectively).

Discussion

Here, the presence of the potential HIV-binding receptors CCR5, Langerin, DC-SIGN and MR was visualized and their intraepithelial and/or submucosal localization in the human endocervix was demonstrated at the single cell level. These studies thereby complement previous data on the distribution of HIV receptors in human ectocervix [22] and endometrium [23]. Our present data from non-inflamed endocervical tissue indicate that Langerin+ cells are located in the single-cell layered epithelium in

direct contact with the endocervical canal and could thus be accessible for HIV-binding and transmission. Furthermore, CCR5+ cells were seen in the endocervical epithelium and submucosa, corresponding to results from the human endometrium [23] and vaginal submucosa of rhesus macaques [24]. DC-SIGN+ and MR+ cells, although absent from the epithelial layer, were superficially located in the submucosa where other cell populations relevant for effector immune functions were found.

The relative contributions of human endocervical CD4+ T cells and antigen-presenting cells to initial HIV transmission are not clear, but experimental studies in the SIV-macaque model show focal infection of CD4+ T cells in the endocervical mucosa within a few days following intravaginal inoculation of SIV [25,26]. Although intraepithelial CCR5+ CD4+ CD3+ T cells, CD1a+ and Langerin+ cells have previously been detected in cytobrush-obtained human cervical samples [14,27], their in situ distribution has hitherto not been defined. The intraepithelial Langerin+

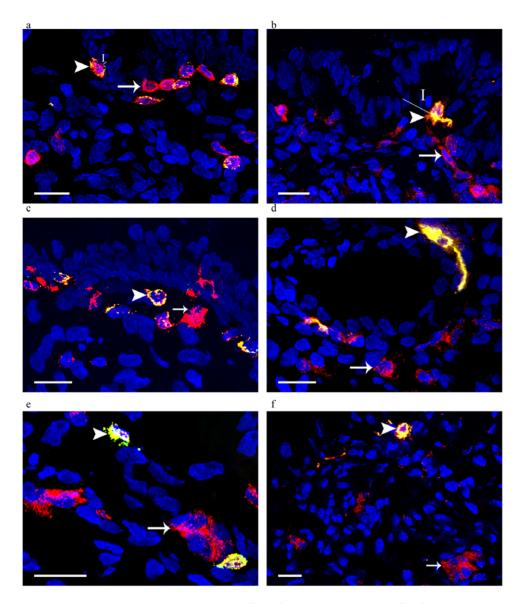

Figure 2. CD4 expression is present on T cells and antigen-presenting cell subsets. a: CD4+ (red),CD3+ (green), CD4+CD3+ (yellow), I: 3 μm, Scale bar: 25 μm. b: CD4+ (red), CD1a+ (green), CD4+CD1a+ (yellow), I: 24 μm, Scale bar: 25 μm. c: CD4+ (red), CD11c+ (green), CD4+CD11c+ (yellow), Scale bar: 25 μm. c: CD4+ (red), CD11c+ (green), CD123+CD4+ (yellow), Scale bar: 25 μm. e: CD123+ (red), CD4+ (green,) CD123+CD4+ (yellow), Scale bar: 25 μm. Arrows indicate single positive cells; arrowheads indicate double positive cells. doi:10.1371/journal.pone.0025551.q002

CD1a+ LCs were rare, but their location in the single-cell layered epithelium and their expression of Langerin and CD4 make them likely targets for primary HIV transmission. However, the direct sampling of viral particles by endocervical cells has not been shown in vivo. The ano-genital columnar epithelium has been proposed to lack LCs [28] and a previous study on human endocervices found no CD1a+ cells [19]. However,intraepithelial CD1a+ cells have been detected in endocervical tissue from rhesus macaques [16] and our group recently discovered Langerin+ CD1a+ cells in the single-layer uterine epithelium [23]. The cause of this discrepancy may be differing experimental procedures, underlying differences in the tissue or amount of tissue investigated. Furthermore, in contrast to previous findings in tissues from the human vagina [6] and cervix [27], we did not identify CD1a+ LCs that co-expressed CCR5.

Additional HIV target cells including DC-SIGN+ MR+CD11c+ myeloid DCs and MR+ CD68+ macrophages were disseminated within the endocervical submucosa. The compartmentalization of MR+ and DC-SIGN+ expressing cells to the endocervical submucosa is similar to previous findings in human skin [29], endometrium [23] and ectocervix [22]. In a recent report using primary genital epithelial cells of cervical and endometrial origin, exposure to the HIV envelope glycoprotein was found to reduce the epithelial monolayer's integrity by upregulation of inflammatory cytokines [30]. Thus, the underlying submucosal cells may theoretically be accessible to HIV-infected seminal fluid following sexual intercourse. Furthermore, the integrin CD11c together with the β chain CD18 form the complement receptor 4 (CR4 or CD11c/CD18). CR4 is expressed on antigen presenting cells including DCs and macrophages.

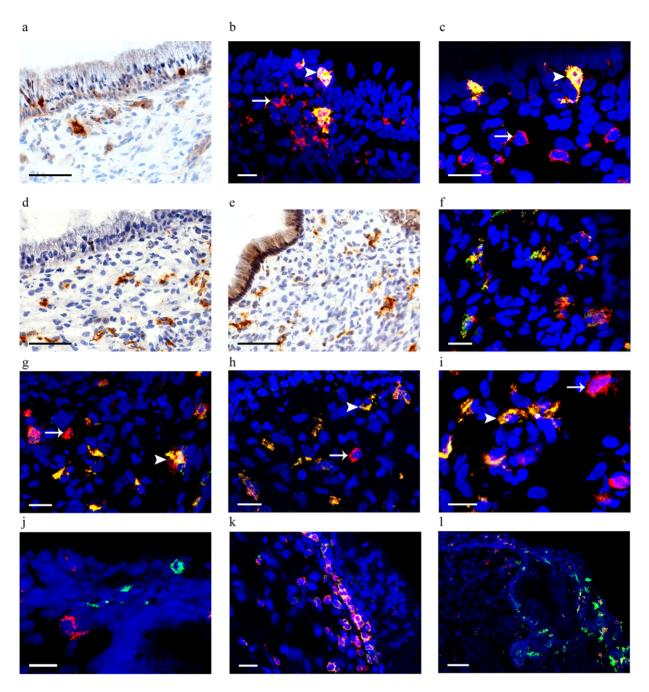

Figure 3. HIV-binding CLRs and CCR5 are expressed in the human endocervix. a: Langerin+, Scale bar: 100 μm. b: CD11c+ (red), Langerin+ (green), CD11c+ Langerin+ (yellow), Scale bar: 25 μm. c: CD4+ (red), Langerin+ (green), CD4+ Langerin+ (yellow), Scale bar: 25 μm. d: MR+, Scale bar: 100 μm. e: DC-SIGN+, Scale bar: 100 μm. f: MR+ (red), CD68+ (green), MR+CD68+ (yellow), Scale bar: 25 μm. g: DC-SIGN+ (red), CD68+ (green), DC-SIGN+CD68+ (yellow), Scale bar: 25 μm. g: DC-SIGN+ (red), CD11c+ (green), DC-SIGN+CD11c+ (yellow), Scale bar: 25 μm. j: CD1a+ (green), CCR5+ (red), Scale bar: 25 μm. l: CD14+ (green), CCR5+ (red), Scale bar: 25 μm. l: CD11c+ (green), CCR5+ (red), CD11c+ (green), CD11c+ (

Complement opsonized HIV can infect immature DCs through binding via complement receptor 3 (CR3) or CR4 and this has been shown to enhance HIV infectivity in vitro [31]. Thus, the CD11c+ cells in this study may bind HIV both via their CLRs as well as CR4. The endocervical mucosa is an immunologically active site including cells forming both innate and adaptive immune responses. A subpopulation of DCs, the BDCA-2+ CD123+ pDCs, forms an interface between innate and adaptive immunity, and these cells were found to be solely located in the submucosa. To our knowledge

this is the first report on the presence of BDCA-2+ CD123+ pDCs in a non-inflamed human endocervix, although the number of such cells was very low. pDCs have been implicated as important players in both immune control of recurrent HSV infection [32] and the immune response following SIV exposure in the endocervix of rhesus macaques [25], but their function in the human endocervix remains to be established.

Among the additional leukocyte populations amenable to interaction with HIV are natural killer cells [33] and DC-SIGN

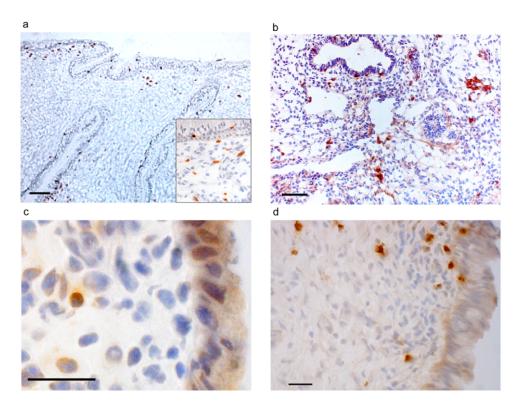

Figure 4. Endocervical distribution of immune effector cells. a: CD8+, Scale bar: 100 μm. Box depicts zoomed area proximal to columnar epithelium. b: CD56+, Scale bar: 100 μm. c: CD19+, Scale bar 50 μm. d: IgD+, Scale bar 50 μm. doi:10.1371/journal.pone.0025551.g004

expressing B cells [34]. However, the importance of these pathways for HIV-related immune events at different sites of the female genital mucosa needs further exploration. Indeed, natural killer cells express differing phenotypic markers throughout the female genital tract [35], and the CD56 marker used in the present study does not cover all these subtypes. Nevertheless, as reported previously [19,36] also under non-inflammatory conditions, several types of immune cells including CD8+, CD56+ and CD19+ cells as well as antibody-producing cells were present and located near the CD4, CCR5 and CLR-expressing cells.

The expression of HIV target cells and receptors is critically dependent on the inflammatory status of the genital mucosa, as suggested by a recent report that described the persistence of HIVreceptor positive inflammatory cells in herpes-affected genital skin even long after clinical healing and clearance of herpes simplex virus (HSV) antigen [37]. Furthermore, female sex hormone levels including exogenous hormonal contraceptives affect the immune response in the female genital tract [38,39,40]. For example, CCR5 expression on uterine epithelial cells increases during the proliferative phase [41], whereas it remains relatively stable throughout the menstrual cycle in ectocervical epithelium [42]. Based on this and other findings, a "window of vulnerability" has been proposed in an interval of 7-10 days after ovulation during which susceptibility to HIV transmission increases due to hormonally induced immune suppression [43]. Hormone levels also influence localization of the border between the ectocervix and the endocervix. During puberty, pregnancy and hormonal contraceptive use, the endocervical epithelium may be exposed to the vaginal lumen: a condition called cervical ectopy [44]. When the integrity of the epithelial layer has been disrupted through mechanical microabrasion after intercourse or inflammatory conditions, cells in the submucosa of females with ectopy may be directly exposed to virus-containing

seminal fluid. In fact, cervical ectopy has been associated with an increased risk of HIV infection [45]. The study subjects in this report represented three stages of the menstrual cycle, but the small size of this study group precluded the usefulness of statistical analysis of hormonal influence. However, the investigated markers were observed in endocervices representing all menstrual cycle stages.

The single-layer columnar epithelium of the endocervix is considered to make it a prime target site for sexual transmission of HIV. The detection at the single cell level enabled us to visualize the locations of the HIV-binding receptors in relation to one another, to plot their proximity to corresponding immune cells and to measure the distance of submucosal cells from the epithelial surface. An important application of our findings is that many of the current microbicide candidates are based on hindering the interaction of HIV with its receptors including the CCR5 and CLR molecules. Consequently, understanding susceptibility to HIV infection in non-inflamed human endocervical tissue during the relatively common situation of low-risk settings impacts the design of HIV receptor-blocking compounds. Future studies should also include subjects at higher risk of HIV infection such as those with inflammatory conditions and representatives of other ethnic and geographical settings.

Acknowledgments

We thank G. Morgan for fruitful discussions, P. Petersson and A. Hofmann for technical help, A. Tolf, S. Andersson and M. Ström for management of clinical data and collection of biopsies, and M. Mack for kindly providing us with the anti-CCR5 antibody.

Author Contributions

Conceived and designed the experiments: TH TK KB. Performed the experiments: TK. Analyzed the data: TH TK. Contributed reagents/materials/analysis tools: TH TK KB. Wrote the paper: TH TK KB.

References

- Iqbal SM, Kaul R (2008) Mucosal innate immunity as a determinant of HIV susceptibility. Am J Reprod Immunol 59: 44–54.
- Quayle AJ (2002) The innate and early immune response to pathogen challenge in the female genital tract and the pivotal role of epithelial cells. J Reprod Immunol 57: 61–79.
- Maher D, Wu X, Schacker T, Horbul J, Southern P (2005) HIV binding, penetration, and primary infection in human cervicovaginal tissue. Proc Natl Acad Sci U S A 102: 11504–11509.
- Spira AI, Marx PA, Patterson BK, Mahoney J, Koup RA, et al. (1996) Cellular targets of infection and route of viral dissemination after an intravaginal inoculation of simian immunodeficiency virus into rhesus macaques. Journal of Experimental Medicine 183: 215–225.
- Hu JJ, Gardner MB, Miller CJ (2000) Simian immunodeficiency virus rapidly penetrates the cervicovaginal mucosa after intravaginal inoculation and infects intraepithelial dendritic cells. Journal of Virology 74: 6087–6095.
- Hladik F, Sakchalathorn P, Ballweber L, Lentz G, Fialkow M, et al. (2007) Initial
 events in establishing vaginal entry and infection by human immunodeficiency
 virus type-1. Immunity 26: 257–270.
- Turville SG, Cameron PU, Handley A, Lin G, Pohlmann S, et al. (2002) Diversity of receptors binding HIV on dendritic cell subsets. Nat Immunol 3: 975–983.
- Larkin M, Childs RA, Matthews TJ, Thiel S, Mizuochi T, et al. (1989) Oligosaccharide-mediated interactions of the envelope glycoprotein gp120 of HIV-1 that are independent of CD4 recognition. AIDS 3: 793–798.
- Turville SG, Arthos J, Donald KM, Lynch G, Naif H, et al. (2001) HIV gp120 receptors on human dendritic cells. Blood 98: 2482–2488.
- Geijtenbeek TB, Kwon DS, Torensma R, van Vliet SJ, van Duijnhoven GC, et al. (2000) DC-SIGN, a dendritic cell-specific HIV-1-binding protein that enhances trans-infection of T cells. Cell 100: 587–597.
- de Witte L, Nabatov A, Geijtenbeck TB (2008) Distinct roles for DC-SIGN+dendritic cells and Langerhans cells in HIV-1 transmission. Trends Mol Med 14: 12–19.
- de Witte L, Nabatov A, Pion M, Fluitsma D, de Jong MA, et al. (2007) Langerin is a natural barrier to HIV-1 transmission by Langerhans cells. Nat Med 13: 367–371.
- Crowley-Nowick PA, Bell M, Edwards RP, McCallister D, Gore H, et al. (1995) Normal uterine cervix: characterization of isolated lymphocyte phenotypes and immunoglobulin secretion. Am J Reprod Immunol 34: 241–247.
- Prakash M, Kapembwa MS, Gotch F, Patterson S (2001) Higher levels of activation markers and chemokine receptors on T lymphocytes in the cervix than peripheral blood of normal healthy women. J Reprod Immunol 52: 101–111
- Quayle AJ, Kourtis AP, Cu-Uvin S, Politch JA, Yang H, et al. (2007) Tlymphocyte profile and total and virus-specific immunoglobulin concentrations in the cervix of HIV-1-infected women. J Acquir Immune Defic Syndr 44: 292-298.
- Miller CJ, McChesney M, Moore PF (1992) Langerhans cells, macrophages and lymphocyte subsets in the cervix and vagina of rhesus macaques. Lab Invest 67: 628–634.
- Poppe WA, Drijkoningen M, Ide PS, Lauweryns JM, Van Assche FA (1998) Lymphocytes and dendritic cells in the normal uterine cervix. An immunohistochemical study. Eur J Obstet Gynecol Reprod Biol 81: 277–282.
- Zhang L, He T, Talal A, Wang G, Frankel SS, et al. (1998) In vivo distribution
 of the human immunodeficiency virus/simian immunodeficiency virus coreceptors: CXCR4, CCR3, and CCR5. J Virol 72: 5035–5045.
- Pudney J, Quayle AJ, Anderson DJ (2005) Immunological microenvironments in the human vagina and cervix: mediators of cellular immunity are concentrated in the cervical transformation zone. Biol Reprod 73: 1253–1263.
- Lore K, Andersson J (2004) Detection of cytokine- and chemokine-expressing cells at the single cell level. Methods Mol Biol 249: 201–218.
- Hirbod T, Nilsson J, Andersson S, Uberti-Foppa C, Ferrari D, et al. (2006) Upregulation of interferon-alpha and RANTES in the cervix of HIV-1seronegative women with high-risk behavior. J Acquir Immune Defic Syndr 43: 137-142
- Hirbod T, Kaldensjo T, Lopalco L, Klareskog E, Andersson S, et al. (2009) Abundant and superficial expression of C-type lectin receptors in ectocervix of women at risk of HIV infection. J Acquir Immune Defic Syndr 51: 239–247.
- Kaldensjo T, Petersson P, Tolf A, Morgan G, Broliden K, et al. (2011) Detection
 of intraepithelial and stromal Langerin and CCR5 positive cells in the human
 endometrium: potential targets for HIV infection. PLoS ONE 6: e21344.

- Poonia B, Wang XL, Veazey RS (2006) Distribution of simian immunodeficiency virus target cells in vaginal tissues of normal rhesus macaques: Implications for virus transmission. Journal of Reproductive Immunology 72: 74-84
- Li Q, Estes JD, Schlievert PM, Duan L, Brosnahan AJ, et al. (2009) Glycerol monolaurate prevents mucosal SIV transmission. Nature 458: 1034–1038.
- Miller CJ, Li Q, Abel K, Kim EY, Ma ZM, et al. (2005) Propagation and dissemination of infection after vaginal transmission of simian immunodeficiency virus. J Virol 79: 9217–9227.
- Prakash M, Kapembwa MS, Gotch F, Patterson S (2004) Chemokine receptor expression on mucosal dendritic cells from the endocervix of healthy women. J Infect Dis 190: 246–250.
- 28. Kawamura T, Kurtz SE, Blauvelt A, Shimada S (2005) The role of Langerhans cells in the sexual transmission of HIV. J Dermatol Sci 40: 147–155.
- Angel CE, Lala A, Chen CJ, Edgar SG, Ostrovsky LL, et al. (2007) CD14+ antigen-presenting cells in human dermis are less mature than their CD1a+ counterparts. Int Immunol 19: 1271–1279.
- Nazli A, Chan O, Dobson-Belaire WN, Ouellet M, Tremblay MJ, et al. (2010) Exposure to HIV-1 directly impairs mucosal epithelial barrier integrity allowing microbial translocation. PLoS Pathog 6: e1000852.
- Bouhlal H, Chomont N, Requena M, Nasreddine N, Saidi H, et al. (2007) Opsonization of HIV with complement enhances infection of dendritic cells and viral transfer to CD4 T cells in a CR3 and DC-SIGN-dependent manner. J Immunol 178: 1086–1095.
- Donaghy H, Bosnjak L, Harman AN, Marsden V, Tyring SK, et al. (2009) Role for plasmacytoid dendritic cells in the immune control of recurrent human herpes simplex virus infection. J Virol 83: 1952–1961.
- Harada H, Goto Y, Ohno T, Suzu S, Okada S (2007) Proliferative activation upregulates expression of CD4 and HIV-1 co-receptors on NK cells and induces their infection with HIV-1. Eur J Immunol 37: 2148–2155.
- Rappocciolo G, Piazza P, Fuller CL, Reinhart TA, Watkins SC, et al. (2006)
 DC-SIGN on B lymphocytes is required for transmission of HIV-1 to T lymphocytes. PLoS Pathog 2: e70.
- Mselle TF, Meadows SK, Eriksson M, Smith JM, Shen L, et al. (2007) Unique characteristics of NK cells throughout the human female reproductive tract. Clin Immunol 124: 69–76.
- Kutteh WH, Mestecky J (1994) Secretory Immunity in the Female Reproductive Trace. American Journal of Reproductive Immunology 31: 40

 –46.
- Zhu J, Hladik F, Woodward A, Klock A, Peng T, et al. (2009) Persistence of HIV-1 receptor-positive cells after HSV-2 reactivation is a potential mechanism for increased HIV-1 acquisition. Nat Med 15: 886–892.
- 38. Prakash M, Patterson S, Gotch F, Kapembwa MS (2004) Ex vivo analysis of HIV-1 co-receptors at the endocervical mucosa of women using oral contraceptives. BJOG 111: 1468–1470.
- Wira CR, Fahey JV, Sentman CL, Pioli PA, Shen L (2005) Innate and adaptive immunity in female genital tract: cellular responses and interactions. Immunol Rev 206: 306–335.
- Kaushic C, Ferreira VH, Kafka JK, Nazli A () HIV infection in the female genital tract: discrete influence of the local mucosal microenvironment. Am J Reprod Immunol 63: 566–575.
- 41. Yeaman GR, Howell AL, Weldon S, Demian DJ, Collins JE, et al. (2003) Human immunodeficiency virus receptor and coreceptor expression on human uterine epithelial cells: regulation of expression during the menstrual cycle and implications for human immunodeficiency virus infection. Immunology 109: 137–146.
- Yeaman GR, Asin S, Weldon S, Demian DJ, Collins JE, et al. (2004) Chemokine receptor expression in the human ectocervix: implications for infection by the human immunodeficiency virus-type I. Immunology 113: 524–533.
- Wira CR, Fahey JV (2008) A new strategy to understand how HIV infects women: identification of a window of vulnerability during the menstrual cycle. AIDS 22: 1909–1917.
- Jacobson DL, Peralta L, Graham NM, Zenilman J (2000) Histologic development of cervical ectopy: relationship to reproductive hormones. Sex Transm Dis 27: 252–258.
- Moss GB, Clemetson D, D'Costa L, Plummer FA, Ndinya-Achola JO, et al. (1991) Association of cervical ectopy with heterosexual transmission of human immunodeficiency virus: results of a study of couples in Nairobi, Kenya. J Infect Dis 164: 588–591.

