

Correlation between mycosis fungoides and pregnancy

Farahnaz Fatemi Naeini, MD, Bahareh Abtahi-naeini, MD, Jamshid Najafian, MD, Ali Saffaei, PharmD, Mohsen Pourazizi, MD.

ABSTRACT

الأهداف: دراسة العلاقة بين مرض الفطار الفطراتي والحمل ومقارنة النتائج مع التقارير السابقة.

الطريقة: جرى تدقيق ملف 140 مريضة مصابة بالورم اللمفي الجلدي للكريات الليمفاوية التائية (T CTCL)، اللاتي دخلن مستشفى أصبهان الجامعي (المركز التخصصي لإحالة الورم اللمفي الجلدي في إيران) للعلاج خلال الفترة الممتدة من 2000 إلى 2013 بشكل استعادي حتى يتم تحديد جميع حالات الحمل خلال المرض.

النتائج: سجلت بيانات 8 حوامل كان متوسط عمرهن خلال التشخيص 26.7 عاماً (يتراوح بين 21 إلى 30 عاماً) وخلال الحمل 29.4 (يتراوح بين 27 إلى 31 عاماً). الكثير من المريضات كن مصابات بالمراحل الإبتدائية من مرض (Ia-Ib). وجرى تفاقم المرض في فترة الحمل أو مباشرة بعد الولادة ولم يسبب لهن المرض أي مشكلات خلال فترة الحمل.

الخاتمة: يبدو أنه لفترة الحمل تأثير سلبي على مسيرة تطوّر المرض وقد تكون هذه الفرضية بسبب ضعف جهاز المناعة خلال فترة الحمل. هناك حاجة إلى المزيد من الدراسات بشأن توضيح العلاقة بين مرض الفطار الفطراتي والحمل.

Objectives: To evaluate the effect of pregnancy on the natural course of Mycosis fungoides (MF) and compare the obtained results with previous reports.

Methods: The medical records of 140 patients with cutaneous T-cell lymphoma (CTCL) treated at the University Hospital of Isfahan (the academic referral center for CTCL) Isfahan, Iran. Between 2000 and 2013 were retrospectively reviewed to retrieve all cases of pregnancy during the course of MF disease.

Results: A total of 8 pregnancies were recorded. The median age of patients at the time of diagnosis was 26.7 (range 21-30 years) and pregnancy 29.4 (range 27-31 years). Most of patients had early-stage MF (Ia and Ib). All patients experienced aggravation of disease during pregnancy or immediately postpartum. Mycosis fungoides did not cause any complications during pregnancy.

Conclusion: Pregnancy appears to have a negative impact on the course of MF, probably due to immune system deteriorations during the pregnancy. Further studies are needed to clarify the interplay between pregnancy and MF.

Saudi Med J 2016; Vol. 37 (9): 968-972
doi: 10.15537/smj.2016.9.15838

From the Department of Dermatology (Fatemi Naeini, Abtahi-naeini), Skin Diseases and Leishmaniasis Research Center, Department of Cardiology (Najafian), Cardiovascular Research Center, Cardiovascular Research Institute, Department of Pharmacology (Saffaei), Student Research Committee, School of Pharmacy, Department of Ophthalmology (Pourazizi), Isfahan Eye Research Center, Isfahan University of Medical sciences, Isfahan, and the Department of Immunology (Pourazizi), Cancer Research Center, Semnan University of Medical Sciences, Semnan, Iran.

Received 26th May 2016. Accepted 29th June 2016.

Address correspondence and reprint request to: Dr. Mohsen Pourazizi, Department of Immunology, Cancer Research Center, Semnan University of Medical Sciences, Semnan, Iran. E-mail: m.pourazizi@yahoo.com

Mycosis fungoides (MF) is an extra-nodal non-Hodgkin's lymphoma with primary involvement of the skin.^{1,2} Mycosis fungoides usually has an indolent course and a good prognosis when identified in its early stages.³⁻⁵ The peak age at presentation of the disease is 55-60 years, with a 2:1 male to female ratio in Western countries.^{6,7} Due to the low prevalence of MF, the peak age at presentation (middle age), and the male gender preference, MF coincident with pregnancy is rare. Nevertheless, the prevalence of MF in Isfahan, Iran, has been estimated at 3.91 per million persons with a median age at presentation of 43 years and a male to female ratio of 3:4.⁸ Thus, these unique epidemiological characteristics have enabled us to study a number of concomitant pregnancy and MF cases. The

Disclosure. Authors have no conflict of interest, and the work was not supported or funded by any drug company.

literature reviewing concomitant MF and pregnancy is strikingly limited; therefore, the correlation between pregnancy and MF remains unknown. Some reports have shown that MF does not worsen during pregnancy and the postpartum period, and concluded that MF did not adversely affect pregnancy outcomes;⁹ however, there is a continued controversy regarding the effect of pregnancy on the progression of MF.¹⁰ The aim of this study is to evaluate the effect of pregnancy on the natural course of MF and compare the obtained results with previous reports.

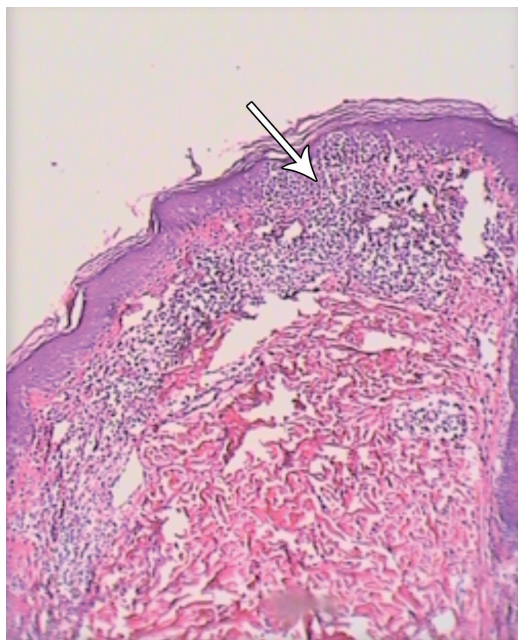

Figure 1 - Histopathological feature of the patch stage of mycosis fungoides. Sections from the patch show epidermotropism of atypical lymphocytes, mostly in basal layer and dermis, mild interstitial infiltrate of small lymphocytes are seen (Hematoxylin and eosin $\times 100$) (arrow).

Methods. This is a single-center, retrospective cohort analysis of cases treated at the Primary Cutaneous Lymphoma Center of Isfahan, University of Medical Sciences, which is the main referral center for primary cutaneous lymphoma. This study was approved by the Ethics committee of Isfahan, University of Medical Sciences, Isfahan, Iran. The medical records of 140 MF patients dating between 2000 and 2013 were retrospectively evaluated to detect female patients who had been pregnant during the course of the disease. For pregnant cases with MF, the patient's demographic characteristics, details of staging, treatment modalities, disease status before and after pregnancy, and complications during pregnancy were retrieved. The definition of MF in our study is consistent with the International Society for Cutaneous Lymphoma algorithm for uniform diagnostic criteria in MF.³ Descriptive statistics were performed to summarize the patients' characteristics. For statistical analysis, the Statistical Package for Social Sciences version 20 (IBM Corp., Armonk, NY, USA) was used.

Results. We identified 6 MF patients who had been pregnant during the course of their disease. Four patients were on their first gestation and 2 patients had 2 pregnancies during the course of their disease; therefore, a total of 8 pregnancy cases, were reviewed. The median age of patients at the time of diagnosis 26.7 (range 21-30 years) and pregnancy 29.4 (range 27-31 years). The patient characteristics are summarized in Table 1. Immunohistochemistry was possible in all cases. Five cases showed predominant CD4-positive epidermotropic infiltrates (Figure 1) and in one case the lymphocytic infiltration was CD4- and CD8-negative. Four of the patients had monoclonal TCR gene rearrangement. Most patients were staged as Ia or Ib and only one case was stage IIIa. All patients were in

Table 1 - Demographic data of 6 pregnant patients with mycosis fungoides.

Number	Number of gestation	Age during Dx of MF	Age at pregnancy	Dx	% Involvement BSA at the time of Dx
P1	G1	23	27	MF	<10
P2	G1(EP)	21	30	MF	<10
P3	G1	30	30	MF	>90
P4	G1	29	31	MF	<10
P5	G1	28	29	MF	<10
	G2		31		
P6	G1	29	29	MF	<10
	G2		30		

P - patient, G - gestation, Dx - diagnosis, MF - mycosis fungoides, EP - ectopic pregnancy, BSA - body surface area

complete remission before pregnancy, except for one case, which had been newly diagnosed (patient 3). In all cases, the erythematous scaly patch/plaque areas were histologically confirmed as present during the course of pregnancy and at postpartum (Figure 2). One case was afflicted by erythrodermic and tumoral lesions. Except for one case that had anaplastic large cell transformation, none of the other patients experienced

progression to advanced stages (Table 2). Most relapse cases occurred in the first 2 months after childbirth; however, 2 cases showed progression (patient 3) and relapse (patient 6) of disease during pregnancy. The patient who was diagnosed as stage IIIa before pregnancy refused the recommended treatment during pregnancy, but underwent combination chemotherapy during the puerperium period. Other patients who had flares shortly after delivery were treated with narrow-band ultraviolet B phototherapy. All patients had normal pregnancy and normal delivery, except for one ectopic pregnancy (patient 2). No complications were observed during the gestational period. The outcomes of the 7 pregnancies were normal and healthy neonates were delivered (Table 2).



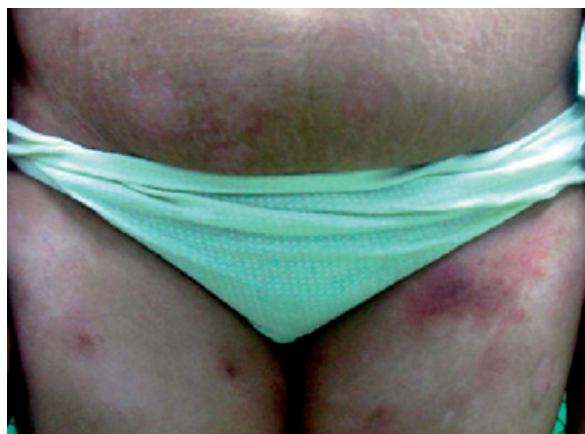

Figure 2 - Mycosis fungoides, an erythematous scaly patch in the upper part of left thigh in a 31 years-old female during pregnancy.

Discussion. The results of the present study showed that all patients experienced disease relapse, or aggravation during the course of pregnancy, or shortly after delivery. Nevertheless, MF did not adversely affect pregnancy outcomes, as suggested in previous reports. Immunophenotyping studies¹¹ have revealed that MF is one of many cutaneous T-cell lymphomas, typically of the CD4 helper T-cell phenotype. Recent studies,^{12,13} suggest that CD8-positive cytotoxic T-cells play a crucial

Table 2 - Exacerbation and progression of MF in pregnant patients and their treatment plan.

No.	Number of gestation	Stage pre-pregnancy	Statement pre-pregnancy	Clinical lesion during pregnancy	Progression during pregnancy	Time of exacerbation	Treatment in exacerbation	%involvement BSA at the exacerbation	Gestational period and delivery complication
P1	G1	Ia	CR	Erythematous - scaly plaque	-	2 months after initiation pregnancy	NB-UVB	<10	No complication
P2	G1	Ib	CR	Erythematous - scaly patch	-	2 months after Ectopic pregnancy after initiation pregnancy and after delivery	NB-UVB	>10	Ectopic pregnancy
P3	G1	IIIa	New case	Erythrodermic -tumoral lesion	Large cell transformation	1 months after delivery	Refuse the recommended Treatment (NB-UVB)	>90	No complication
P4	G1	Ia	CR	Erythematous - scaly plaque	-	G1: 1 months after delivery	NB-UVB	<10	No complication
P5	G1	Ib	CR	Erythematous - scaly patch / plaque	-	G2: 1 months after delivery	NB-UVB	<10	No complication
	G2			Erythematous - scaly patch / plaque					
P6	G1	Ib	CR	Erythematous - scaly plaque	-	G1: During pregnancy	NB-UVB	<10	No complication
	G2			Erythematous - scaly plaque		G2: 2 months after delivery			

P - Patient, G - gestation, MF - mycosis fungoides, CR - complete remission, NB-UVB - narrowband ultraviolet B

role in the antitumor response in MF; a correlation between high percentages of CD8-positive cytotoxic T-cells in the dermal infiltrates and better survival has been described. The CD8-positive T-cells exert their antitumor effect through a direct cytotoxic effect as well as by the production of cytokines, particularly interferon. Further more, they can mediate tumor cell lysis by exocytosis of cytotoxic granules containing perforin, granzymes, and T-cell intracellular antigen, and by expression of the Fas ligand, which interacts with Fas on the neoplastic T-cells.^{12,13} Both pathways ultimately lead to the activation of caspase 3 and tumor cell death.¹⁴ Decline in the number of peripheral blood CD8-positive T-cells, natural killer cell, and increasing circulating malignant T-cell totally associated with progression of MF.¹⁵ A gradual shift from a predominantly type I cytokine profile in MF plaques to a predominantly type 2 cytokine profile in MF tumors has been suggested.¹⁶ Also, a similar shift toward T-helper type 2 immunity has been suggested during the pregnancy.¹⁷ Therefore, the lack of strong maternal cellular immune response, and a more dominant humeral immune response toward the fetus have been thought to promote maternal acceptance of the fetal allograft.¹⁸ Thus, the decreased immune response accounts for the findings of the present study regarding flares and the occasional progression of MF during pregnancy and postpartum. Nevertheless, very little is known regarding the exact relationship between MF and pregnancy, and there is no clear consensus concerning the effect of pregnancy on MF flares and the effect of MF on pregnancy outcomes. Castelo-Branco et al,¹⁹ reported of a pregnant woman with advanced-stage MF around the conception time that managed with photon radiotherapy during the pregnancy, the outcome of her pregnancy was good and a healthy neonate was delivered. In another case report in 2001, Echols et al,²⁰ described 3 cases of pregnancy with MF, but only one case of a 26-year-old black woman diagnosed to be suffering from MF showed an increase in skin lesions. At the commencement of her third trimester, she presented with an acute exacerbation of MF, and complete remission with trial treatment with alpha-interferon was achieved. In a series of 9 pregnant women with MF,²¹ there was no evidence confirming the change of course of MF during pregnancy. They reported that pregnancy appeared to have had no impact on the course of early-stage of MF.²¹ In 2012, Ozturk et al,²² described a 30-year-old pregnant woman with MF in its early stages. They concluded that there were no changes in the severity and frequency of the lesions both during pregnancy and in the postpartum

period. Our findings regarding the exacerbation or even the progression of MF, correlate well with some of the previously mentioned reports. The limitations of this study were the short mean duration of follow-up, and the small sample size of subjects. Nevertheless, larger, long-term studies must be performed in order to firmly establish the exact relationship between MF and pregnancy.

In conclusion, on the basis of cases presented and the observed immunosuppression that occurs during pregnancy, in particular, the relative bias toward T-helper type 2 immunity, it follows that pregnancy may cause exacerbation or even progression of MF. However, on the contrary, MF does not have an adverse impact on pregnancy.

References

1. Naeini FF, Abtahi-Naeini B, Pourazizi M, Sadeghiyan H, Najafian J. Primary cutaneous lymphomas: A clinical and histological study of 99 cases in Isfahan, Iran. *J Res Med Sci* 2015; 20: 827-831.
2. Fatemi Naeini F, Abtahi-Naeini B, Sadeghiyan H, Nilforoushzadeh MA, Najafian J, Pourazizi M. Mycosis fungoides in Iranian population: an epidemiological and clinicopathological study. *J Skin Cancer* 2015; 2015: 306543.
3. Olek-Hrab K, Silny W. Diagnostics in mycosis fungoides and Sezary syndrome. *Rep Pract Oncol Radiother* 2014; 19: 72-76.
4. Fernandez-Guarino M. Emerging treatment options for early mycosis fungoides. *Clin Cosmet Investig Dermatol* 2013; 6: 61-69.
5. Fatemi Naeini F, Sadeghiyan H, Pourazizi M, Najafian J, Abtahi-Naeini B. Characteristics of Primary Cutaneous T-Cell Lymphoma in Iran: A 10-Year Retrospective Study. *Int Sch Res Notices* 2014; 2014: 5.
6. Akinbami AA, Osikomaiya BI, John-Olabode SO, Adediran AA, Osinaike O, Uche EI, et al. Mycosis fungoides: case report and literature review. *Clin Med Insights Case Rep* 2014; 7: 95-98.
7. Naeini FF, Soghrati M, Abtahi-Naeini B, Najafian J, Rajabi P. Co-existence of various clinical and histopathological features of mycosis fungoides in a young female. *Indian J Dermatol* 2015; 60: 214.
8. Salehi M, Azimi Z, Fatemi Naeini F, Rajabi P, Kazemi M, Amini G. Incidence rate of mycosis fungoides in Isfahan (Iran). *J Dermatol* 2010; 37: 703-707.
9. Fatemi Naeini F, Najafian J, Nilforoushzadeh M. CD30+ Large Cell Transformation of Mycosis Fungoides During Pregnancy. *Indian J Dermatol* 2013; 58: 160.
10. El-Messidi A, Patenaude V, Abenhaim HA. Incidence and outcomes of women with non-Hodgkin's lymphoma in pregnancy: A population-based study on 7.9 million births. *J Obstet Gynaecol Res* 2015; 41: 582-589.
11. Grzanka AA, Placek W, Grzanka A, Sokolowska-Wojdylo M, Zuryn A. Immunoelectron microscopy in mycosis fungoides and benign dermatoses. Expression of CD3, CD4 and CD7 receptors. *Neoplasma* 2010; 57: 41-46.

12. Al Hothali GI. Review of the treatment of mycosis fungoides and Sezary syndrome: A stage-based approach. *Int J Health Sci (Qassim)* 2013; 7: 220-239.
13. Kish DD, Gorbachev AV, Parameswaran N, Gupta N, Fairchild RL. Neutrophil expression of Fas ligand and perforin directs effector CD8 T cell infiltration into antigen-challenged skin. *J Immunol* 2012; 189: 2191-2202.
14. MacKenzie SH, Clark AC. Targeting Cell Death in Tumors by Activating Caspases. *Current Cancer Drug Targets* 2008; 8: 198-109.
15. Wysocka M, Benoit BM, Newton S, Azzoni L, Montaner LJ, Rook AH. Enhancement of the host immune responses in cutaneous T-cell lymphoma by CpG oligodeoxynucleotides and IL-15. *Blood* 2004; 104: 4142-4149.
16. Kim EJ, Hess S, Richardson SK, Newton S, Showe LC, Benoit BM, et al. Immunopathogenesis and therapy of cutaneous T cell lymphoma. *J Clin Invest* 2005; 115: 798-812.
17. Yip L, McCluskey J, Sinclair R. Immunological aspects of pregnancy. *Clin Dermatol* 2006; 24: 84-87.
18. La Rocca C, Carbone F, Longobardi S, Matarese G. The immunology of pregnancy: Regulatory T cells control maternal immune tolerance toward the fetus. *Immunology Letters* 2014; 162: 41-48.
19. Castelo-Branco C, Torne A, Cararach V, Iglesias X. Mycosis fungoides and pregnancy. *Oncol Rep* 2001; 8: 197-199.
20. Echols KT, Gilles JM, Diro M. Mycosis fungoides in pregnancy: remission after treatment with alpha-interferon in a case refractory to conventional therapy: a case report. *J Matern Fetal Med* 2001; 10: 68-70.
21. Amitay-Layish I, David M, Kafri B, Barzilai A, Feinmesser M, Hodak E. Early-stage mycosis fungoides, parapsoriasis en plaque, and pregnancy. *Int J Dermatol* 2007; 46: 160-165.
22. Öztürk M, Dede, M, Çoksüer H, Keskin U, Ercan C, Başer I, Akar A. Mycosis Fungoides and Pregnancy: A Case Report. *Kocatepe Medical Journal* 2012; 13: 43-46.

Illustrations, Figures, Photographs

All figures or photographs should be submitted in a high resolution (minimum 300 DPI) electronic version saved in jpeg or tiff format. Original hard copies of all figures may be requested when necessary. Photographs will be accepted at the discretion of the Editorial Board. All lettering, arrows, or other artwork must be done by an artist or draftsman. If arrows are used please ensure they appear in a different color to the background color, preferably black with a white border, or white with a black border. If arrows distinguish different items on the figure then different arrow styles should be used ie. long, short, wide, narrow. Written informed consent for publication must accompany any photograph in which the subject can be identified. Written copyright permission, from the publishers, must accompany any illustration that has been previously published.