



Case Report: Vaccine-Induced Immune Thrombotic Thrombocytopenia in a Pancreatic Cancer Patient After Vaccination With Messenger RNA-1273

Po-Hsu Su¹, Yi-Ching Yu², Wen-Hsin Chen³, Hsuan-Ching Lin³, Yih-Ting Chen⁴, Ming-Huei Cheng⁵ and Yen-Min Huang^{1,6*}

¹ Division of Hematology and Oncology, Department of Internal Medicine, Hemophilia and Thrombosis Treatment Center, Chang Gung Memorial Hospital at Keelung, Keelung, Taiwan, ² Department of Neurology, Chang Gung Memorial Hospital at Keelung, Keelung, Taiwan, ³ Division of Cardiology, Department of Internal Medicine, Chang Gung Memorial Hospital at Keelung, Keelung, Taiwan, ⁴ Division of Nephrology, Department of Internal Medicine, Chang Gung Memorial Hospital at Keelung, Keelung, Taiwan, ⁵ Department of Plastic Surgery, Center of Tissue Engineering, Chang Gung Memorial Hospital at Linkou and College of Medicine, Chang Gung University, Taoyuan, Taiwan, ⁶ Institute of Medicine, Chung Shan Medical University, Taichung, Taiwan

OPEN ACCESS

Edited by:

Wei Li, Marshall University, United States

Reviewed by:

Shyh Poh Teo, Raja Isteri Pengiran Anak Saleha Hospital, Brunei Wenjie Qi, Capital Medical University, China

> *Correspondence: Yen-Min Huang hym1000@gmail.com

Specialty section:

This article was submitted to Hematology, a section of the journal Frontiers in Medicine

Received: 09 September 2021 Accepted: 04 October 2021 Published: 01 November 2021

Citation:

Su P-H, Yu Y-C, Chen W-H, Lin H-C, Chen Y-T, Cheng M-H and Huang Y-M (2021) Case Report: Vaccine-Induced Immune Thrombotic Thrombocytopenia in a Pancreatic Cancer Patient After Vaccination With Messenger RINA–1273. Front. Med. 8:772424. doi: 10.3389/fmed.2021.772424 Vaccination plays an important role during the COVID-19 pandemic. Vaccine-induced thrombotic thrombocytopenia (VITT) is a major adverse effect that could be lethal. For cancer patients, cancer-related thromboembolism is another lethal complication. When cancer patients receive their COVID-19 vaccines, the following thromboembolic events will be more complicated. We presented a case recently diagnosed with pancreatic cancer, who had received the mRNA-1273 (Moderna) vaccination 12 days prior. Ischemic stroke and VITT were also diagnosed. We aggressively treated the patient with steroids, immunoglobulin, and plasma exchange. The titer of anti-platelet factor four and d-dimer level decreased, but the patient ultimately died. The complicated condition of VITT superimposed cancer-related thromboembolism was considered. To our knowledge, only one case of mRNA-1273 related VITT was reported, and this case study was the first to report a cancer patient who was diagnosed with VITT after mRNA-1273 vaccination. Therefore, when the need for vaccination among cancer patients increased under the current COVID-19 pandemic, the possible risk of VITT for cancer patients should be carefully managed. Further studies of the risk evaluation of the COVID-19 vaccine in cancer patients might be required in the future.

Keywords: messenger RNA-1273, vaccine-induced immune thrombotic thrombocytopenia, pancreatic cancer, COVID-19, platelet factor 4 (PF4)

INTRODUCTION

The coronavirus disease 2019 (COVID-19) pandemic caused by severe acute respiratory syndrome coronavirus 2 (SARS-CoV-2) had caused many mortalities since 2019. Cancer patients with COVID-19 seem to have a greater mortality risk compared to the general population (1). Thus, vaccination for cancer patients could prevent getting infected with COVID-19 (2).

1

Several vaccines against SARS-CoV-2 were developed and administrated worldwide, including BNT162b2 (BioNTech/Pfizer), mRNA-1273 (Moderna), Ad26.COV2.S (Johnson & Johnson), and ChAdOx1 (AstraZeneca). An association between the ChAdOx1 and rare cases of vaccineinduced immune thrombotic thrombocytopenia (VITT) or thrombosis with thrombocytopenia syndrome (TTS) was observed (3), with a very low prevalence (4).

Thirteen cases of immune thrombocytopenia were recorded among 16,260,102 doses of the mRNA-1273 vaccine (5). No cerebral venous sinus thrombosis (CVST) was found among 16,471 individuals who received at least one dose of mRNA-1273 by the Mayo Clinic Health System (6). In Germany, no CVST was reported after 1.2 million mRNA-1273 doses (7). Bases on the EudraVigilance database of the European Medical Agency, 213 CVST cases were identified, only one case of mRNA-1273-related CVST showed no thrombocytopenia (8). To our knowledge, only one case of VITT was reported after mRNA-1273 vaccination (9). Here we reported a pancreatic cancer patient who developed VITT after mRNA-1273 vaccination.

CASE DESCRIPTION

A 70-year-old man with atrial fibrillation, chronic obstructive pulmonary disease, and hypertension presented to our hospital with left side weakness for few hours. He had received a first dose of the mRNA-1273 vaccine 7 days before the onset of symptoms. He had regular rivaroxaban 10 mg per day for stroke prevention and had no known prior heparin exposure.

Creatinine, electrolytes, lactate dehydrogenase, aspartate aminotransferase, and alanine aminotransferase concentrations were within the normal limit. Magnetic resonance angiography of the brain showed scattered infarcts at the right thalamus, parietal cortex, medial temporal, parietal-occipital lobe, and left centrum semiovale (**Figure 1A**). A posterior cerebral artery territory infarct was also impressed. Moreover, the patient had moderate thrombocytopenia (77×10^9 cells/L) (**Table 1, Figure 1C**, and **Figure 2**). Given the thrombocytopenia and medical history, recombinant tissue-type plasminogen activator (rt-PA) or aspirin were not administrated.

Then, 12 days after vaccination, his thrombocytopenia progressed (44×10^9 cells/L) and his d-dimer level elevated (13.12 mg/L; reference value, <0.55 mg/L). The fibrinogen level decreased mildly (183 mg/dl; reference value, 190–380 mg/dl). The enzyme-linked immunosorbent assay for anti-platelet factor 4 (PF4) polyanion antibody was positive (0.679 optical density; reference value, <0.4 optical density). The diagnosis of VITT was confirmed.

Twenty milligrams of dexamethasone for 4 days and 2 gm/kg/day of immunoglobulin for two consecutive days were administered intravenously. After intravenous immunoglobulin, his platelet counts gradually recovered (68×10^9 cells/L), and the d-dimer level decreased (8.19 mg/L). The patient had progressive dyspnea and a lower fibrinogen level (63 mg/dl).

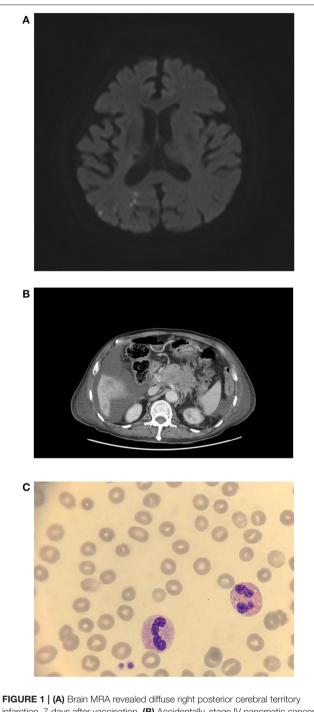

FIGURE 1 | (A) Brain MRA revealed diffuse right posterior cerebral territory infarction, 7 days after vaccination. **(B)** Accidentally, stage IV pancreatic cancer was found on abdominal CT. **(C)** Blood smear, 9 days after vaccination.

A computed tomography angiogram of the chest showed no evident pulmonary embolism but bilateral pleural effusion and massive ascites. Pancreatic cancer with multiple liver metastases was found (**Figure 1B**) accidentally, which was compatible with elevated CEA (358.0 ng/mL) and CA-199 (16.5 U/ml) levels. We initiated diuretics for fluid overload. Three days later, plasma

Abbreviations: VITT, vaccine-induced thrombotic thrombocytopenia; PF4, platelet factor 4; CVST, cerebral venous sinus thrombosis.

TABLE 1 | Laboratory characteristics.

Selected study	Result (reference value)
Polymerase chain reaction test for SARS-CoV19 virus test using a nasopharyngeal swab	virus not detected
Platelet count at admission, 1000/uL	77,000 (150000–450000)
Platelet count nadir, 1000/uL	17,000 (150000–450000)
Fibrinogen level nadir, mg/dl	63 (200–400)
D-dimer peak, <i>mg/l</i>	28.55 (< 0.5)
Prothrombin time at admission, s	14.5 (11–12.5)
Mean of standard Prothrombin time at admission, s	10.2
The international normalized ratio at admission	1.5(<1.2)
Mixing PT corrected PT, s	11.9
Activated partial thromboplastin time at admission, s	34.7(25–35)
Mean of standard activated partial thromboplastin time at admission, s	28.4
Mixing APTT corrected APTT, s	29.1
Thrombin Time, s	18.4 (14–21)
Anti-platelet factor 4/polyanion antibody at diagnosis, <i>optical density unit</i> , initial	0.679 (<0.399)
Anti-platelet factor 4/polyanion antibody at diagnosis, optical density unit, repeat after plasma exchange	0.279 (< 0.399)
C3, mg/dl	91.9 (90–180)
C4, mg/dl	12.3 (10-40)
Platelet function test, collagen/EPI, s	>220 (82–150)
Platelet function test, collagen/ADP, s	>255 (62–100)
ANA	negative (\leq 1:80)
Anti-ds DNA, WHOunit/mL	Negative, 12.7(<92.6)
CEA, ng/mL	358.0 (Smoker:≦6.5; Nonsmoker:<5.0)
CA199, U/mL	16.5 (<27)
Creatinine at admission, mg/dL	2.49 (0.64~1.27)
Sodium at admission, <i>mEq/L</i>	133 (134~148)
Potassium at admission, <i>mEq/L</i>	4.1 (3.6~5.0)
Total bilirubin at admission, mg/dL	1.4 (≤1.2)
ALT/GPT, U/L	55 (<36)
Albumin at admission, g/dL	2.87 (3.5–5.5)

exchange was also performed to further increase the d-dimer level (15.93 mg/L). However, the patient continued to deteriorate with respiratory distress; thus, endotracheal intubation with ventilator support was performed.

The d-dimer level and platelet count fluctuated even after plasma exchange and steroid administration. The repeated anti-PF4 antibody level was decreased (0.279 optical density). Panendoscopy was performed for hemostasis of massive upper gastrointestinal tract bleeding, which showed diffuse hemorrhage over gastric mucosa. Uncontrolled atrial fibrillation was recorded. Twenty-eight days after vaccination, the patient had sudden onset of cardiac arrest and was finally expired.

DISCUSSION

For VITT cases, thrombotic thrombocytopenic purpura (TTP) was a differential diagnosis. Several case reports had mentioned

the development of TTP after vaccination, including BNT162b2 (10, 11), ChAdOx1 (12), and Ad26.COV2-S (13). Diagnosis of TTP typically correlates with severely reduced ADAMTS13 activity. In addition, the presence of anti–PF4 IgG supports the diagnosis of VITT. In our case, the absence of schistocytes or microangiopathic hemolytic anemia on the blood smear excluded the possibility of TTP. The patient developed the VITT 12 days after vaccination of mRNA-1273 with cerebral arterial thrombosis, thrombocytopenia, markedly elevation of d-dimer, and positive ELISA on anti-PF4 antibody, thereby fulfilling the American Society of Hematology criteria for VITT. Urgent medical evaluation for VITT is indicated, usually 4–42 days after vaccination (14). Both venous and arterial thrombosis (CVST) was considered the most common site in some reports (3, 4).

The pathophysiology of VITT had been discussed in several studies (15, 16). All these reported VITT patients had high levels of IgG antibodies against the complex formed by PF4 and the heparin analog poly (vinyl sulfonate). This finding led to platelet activation and aggregation, which caused thrombosis and platelet consumption. Referring to previous VITT experience with the adenovirus-carrier vaccine, we initiated steroid treatment when the diagnosis was diagnosed. IVIG was administrated immediately after the positive finding of the anti-PF4 polyanion antibody. The patient had pulmonary edema 2 days after immunoglobulin administration. Transfusion-related immune response, fluid overload, or deterioration of heart function could be the possible etiology. The anti-PF4 activities decreased, but progressed thrombus formation was another consideration.

Plasma exchange could be a potential method for clearing autoantibodies (17). Some experts view plasma exchange as a plausible rescue therapy in depleting inflammatory mediators and extracellular vesicles (18). In our case, the d-dimer level dropped, and the platelet count initially improved after plasma exchange. However, the d-dimer level recovered, and the platelet count became worse after other plasma exchanges.

Trousseau's syndrome, the hypercoagulable state associated with malignancy, was a possible explanation for the poor response (19). Pancreatic cancer was mucin-producing carcinomas, along with thrombin and fibrin, which might trigger these thrombotic phenomena. Some studies mentioned that a high PF4 level was associated with high thromboembolism risk in patients with pancreatic cancer (20, 21). For patients with pancreatic cancer and a high level of PF4, COVID-19 vaccination could be a risk of thromboembolism events. When an anti-PF4 antibody wad triggered by the COVID vaccine, the previous existed PF4 level in pancreatic cancer patients may result in more platelet activation and aggregation.

To our knowledge, this case study was the first to report a cancer patient who acquired VITT after mRNA-1273 vaccination. The information about the actual cancerassociated PF 4 and VITT was limited. Therefore, further studies regarding the VITT and cancer patients are necessary. The potential thromboembolism risk after COVID-19 vaccine administration should be considered for patients with cancer and a hypercoagulable state.

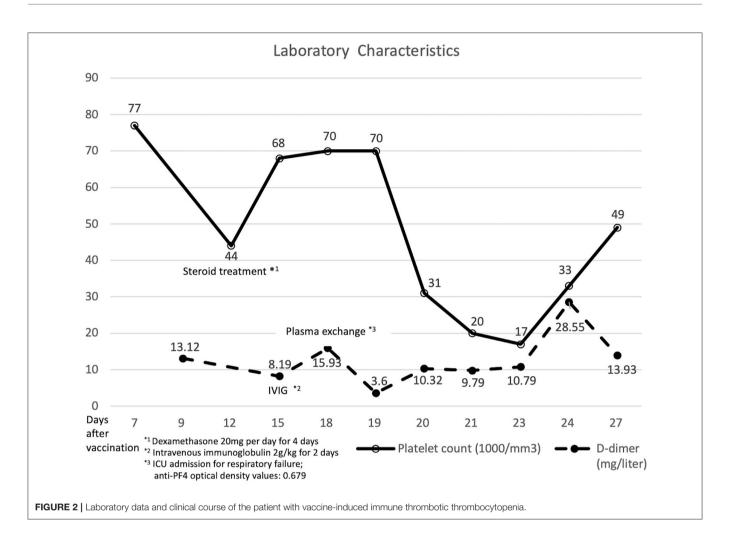

LIMITATIONS

This is only the first case presented about a cancer patient and mRNA-1273 related VITT. The confounding factors including underlying disease were not well-controlled. We intend to do more analysis when multisource COVID-19 vaccination datasets were available.

DATA AVAILABILITY STATEMENT

The original contributions presented in the study are included in the article/supplementary material, further inquiries can be directed to the corresponding author.

ETHICS STATEMENT

Ethical review and approval was not required for the study on human participants in accordance with the local legislation and institutional requirements. Written informed consent for participation was not required for this study in accordance with the national legislation and the institutional requirements. Written informed consent was obtained from the individual(s) for the publication of any potentially identifiable images or data included in this article.

AUTHOR CONTRIBUTIONS

Y-CY, W-HC, H-CL, and Y-TC performed the patient care and diagnosis. M-HC analyzed the laboratory diagnosis. P-HS and Y-MH wrote the first draft. All authors contributed to the article and approved the submitted version.

ACKNOWLEDGMENTS

We thank the Cancer Center of Chang Gung Memorial Hospital, Keelung and the patient's family.

REFERENCES

- Kuderer NM, Choueiri TK, Shah DP, Shyr Y, Rubinstein SM, Rivera DR, et al. Clinical impact of COVID-19 on patients with cancer (CCC19): a cohort study. *Lancet.* (2020) 395:1907–18. doi: 10.1016/S0140-6736(20)31 187-9
- Corti C, Crimini E, Tarantino P, Pravettoni G, Eggermont AMM, Delaloge S, e al. SARS-CoV-2 vaccines for cancer patients: a call to action. *Eur J Cancer*. (2021) 148:316–27. doi: 10.1016/j.ejca.2021.01.046
- Schultz NH, Sorvoll IH, Michelsen AE, Munthe LA, Lund-Johansen F, Ahlen MT, et al. Thrombosis and thrombocytopenia after ChAdOx1 nCoV-19 vaccination. N Engl J Med. (2021) 384:2124–30. doi: 10.1056/NEJMoa210 4882
- 4. SARS-CoV-2 Vaccine-Induced Immune Thrombotic Thrombocytopenia. N Engl J Med. (2021) 384:e92. doi: 10.1056/NEJMx 210006
- Welsh KJ, Baumblatt J, Chege W, Goud R, Nair N. Thrombocytopenia including immune thrombocytopenia after receipt of mRNA COVID-19 vaccines reported to the vaccine adverse event reporting system (VAERS). *Vaccine*. (2021) 39:3329–32 doi: 10.1016/j.vaccine.2021. 04.054
- McMurry R, Lenehan P, Awasthi S, Silvert E, Puranik A, Pawlowski C. Real-time analysis of a mass vaccination effort confirms the safety of FDA-authorized mRNA COVID-19 vaccines. *Med (N Y).* (2021) 2:965– 78.e5. doi: 10.1016/j.medj.2021.06.006
- Schulz JB, Berlit P, Diener HC, Gerloff C, Greinacher A, Klein C, et al. COVID-19 vaccine-associated cerebral venous thrombosis in Germany. *Ann Neurol.* (2021) 90:627–39. doi: 10.1101/2021.04.30.21256383
- Krzywicka K, Heldner MR, Sánchez van Kammen M, van Haaps T, Hiltunen S, Silvis SM, et al. Post-SARS-CoV-2-vaccination cerebral venous sinus thrombosis: an analysis of cases notified to the European Medicines Agency. *Eur J Neurol.* (2021) 28:3656–62. doi: 10.1111/ene.15029
- Sangli S, Virani A, Cheronis N, Vannatter B, Minich C, Noronha S, et al. Thrombosis with thrombocytopenia after the messenger RNA-1273 vaccine. *Ann Intern Med.* (2021). doi: 10.7326/L21-0244. [Epub ahead of print].
- Waqar SHB, Khan AA, Memon S. Thrombotic thrombocytopenic purpura: a new menace after COVID bnt162b2 vaccine. *Int J Hematol.* (2021) 114:626– 9. doi: 10.1007/s12185-021-03190-y
- Ruhe J, Schnetzke U, Kentouche K, Prims F, Baier M, Herfurth K, et al. Acquired thrombotic thrombocytopenic purpura after first vaccination dose of BNT162b2 mRNA COVID-19 vaccine. *Ann Hematol.* (2021). doi: 10.1007/s00277-021-04584-y. [Epub ahead of print].
- Al-Ahmad M, Al-Rasheed M, Shalaby NAB. Acquired thrombotic thrombocytopenic purpura with possible association with AstraZeneca-Oxford COVID-19 vaccine. *EJHaem.* (2021). doi: 10.1002/jha2.219. [Epub ahead of print].
- Yocum A, Simon EL. Thrombotic thrombocytopenic purpura after Ad26.COV2-S vaccination. Am J Emerg Med. (2021). doi: 10.1016/j.ajem.2021.05.001. [Epub ahead of print].
- 14. American Society of Hematology. Thrombosis with Thrombocytopenia Syndrome (also termed Vaccine-induced Thrombotic Thrombocytopenia).

Available online at: https://www.hematology.org/covid-19/vaccine-inducedimmune-thrombotic-thrombocytopenia?fbclid=IwAR28lsq1WJRrQP_ IRuI6upWah9FO3_EQ54p352k0Qbl_Nw4qzLaD5d7QILk, (accessed August 12, 2021).

- Scully M, Singh D, Lown R, Poles A, Solomon T, Levi M, et al. Pathologic antibodies to platelet factor 4 after ChAdOx1 nCoV-19 vaccination. N Engl J Med. (2021) 384:2202–11. doi: 10.1056/NEJMoa21 05385
- Novak N, Tordesillas L, Cabanillas B. Adverse rare events to vaccines for COVID-19: From hypersensitivity reactions to thrombosis and thrombocytopenia. *Int Rev Immunol.* (2021). doi: 10.1080/08830185.2021.1939696. [Epub ahead of print].
- Rizk JG, Gupta A, Sardar P, Henry BM, Lewin JC, Lippi G, et al. Clinical characteristics and pharmacological management of COVID-19 vaccine-induced immune thrombotic thrombocytopenia with cerebral venous sinus thrombosis: a review. *JAMA Cardiol.* (2021). doi: 10.1001/jamacardio.2021.3444
- Rock G, Weber V, Stegmayr B. Therapeutic plasma exchange (TPE) as a plausible rescue therapy in severe vaccine-induced immune thrombotic thrombocytopenia. *Transfus Apher Sci.* (2021) 60:103174. doi: 10.1016/j.transci.2021.103174
- Varki A. Trousseau's syndrome: multiple definitions and multiple mechanisms. Blood. (2007) 110:1723–9. doi: 10.1182/blood-2006-10-053736
- Poruk KE, Firpo MA, Huerter LM, Scaife CL, Emerson LL, Boucher KM, et al. Serum platelet factor 4 is an independent predictor of survival and venous thromboembolism in patients with pancreatic adenocarcinoma. *Cancer Epidemiol Biomarkers Prev.* (2010) 19:2605–10. doi: 10.1158/1055-9965.EPI-10-0178
- Fiedler GM, Leichtle AB, Kase J, Baumann S, Ceglarek U, Felix K. Serum peptidome profiling revealed platelet factor 4 as a potential discriminating Peptide associated with pancreatic cancer. *Clin Cancer Res.* (2009)15:3812– 9. doi: 10.1158/1078-0432.CCR-08-2701

Conflict of Interest: The authors declare that the research was conducted in the absence of any commercial or financial relationships that could be construed as a potential conflict of interest.

Publisher's Note: All claims expressed in this article are solely those of the authors and do not necessarily represent those of their affiliated organizations, or those of the publisher, the editors and the reviewers. Any product that may be evaluated in this article, or claim that may be made by its manufacturer, is not guaranteed or endorsed by the publisher.

Copyright © 2021 Su, Yu, Chen, Lin, Chen, Cheng and Huang. This is an open-access article distributed under the terms of the Creative Commons Attribution License (CC BY). The use, distribution or reproduction in other forums is permitted, provided the original author(s) and the copyright owner(s) are credited and that the original publication in this journal is cited, in accordance with accepted academic practice. No use, distribution or reproduction is permitted which does not comply with these terms.