

# A Case of Pulmonary Infection Caused by *Rhodococcus equi* in an AIDS Patient and Literature Review

Hong Zhu<sup>1,\*</sup>, Yongzheng Guo<sup>2,\*</sup>, Hongchao Chen<sup>3</sup>, Lingmei Ni<sup>1</sup>, Biao Zhu<sup>2</sup>, Tingting Qu<sup>4</sup>

<sup>1</sup>Infection Control Department, the First Affiliated Hospital, Zhejiang University School of Medicine, Hang Zhou, Zhe Jiang, People's Republic of China; <sup>2</sup>The Department of Infectious Diseases, the First Affiliated Hospital, Zhejiang University School of Medicine, Hang Zhou, Zhe Jiang, People's Republic of China; <sup>3</sup>Clinical Laboratory, the First Affiliated Hospital, Zhejiang University School of Medicine, Hang Zhou, Zhe Jiang, People's Republic of China; <sup>4</sup>State Key Laboratory for Diagnosis and Treatment of Infectious Diseases, the First Affiliated Hospital, Zhejiang University School of Medicine, Hang Zhou, Zhe Jiang, People's Republic of China

\*These authors contributed equally to this work

Correspondence: Tingting Qu; Biao Zhu, The First Affiliated Hospital, Zhejiang University School of Medicine, No. 79, Qingchun East Road, Shangcheng District, Hangzhou, Zhejiang, Email qutingting@zju.edu.cn; zhubiao1207@zju.edu.cn

**Abstract:** *Rhodococcus equi* is a rare opportunistic Gram-positive bacterium that primarily affects immunocompromised individuals, particularly those with human immunodeficiency virus (HIV)/acquired immunodeficiency syndrome (AIDS). The infection often presents as a multisystem, disseminated disease with rapid progression and high mortality if not promptly diagnosed and treated. We report the case of a 34-year-old male AIDS patient who developed pulmonary infection due to *Rhodococcus equi*. Cultures from bronchoalveolar lavage fluid, metagenomic next-generation sequencing (mNGS), and bronchoscopic brushing all indicated infection with *Rhodococcus equi*. Following combined anti-infective treatment, the pulmonary infection was controlled, and his condition improved. Clinicians should be alert to the possibility of *Rhodococcus equi* infection in AIDS patients, emphasizing early diagnosis and targeted therapy to improve patient outcomes.

**Keywords:** AIDS, *Rhodococcus equi*, rare opportunistic infection, mNGS

## Introduction

*Rhodococcus equi* (*R. equi*), an opportunistic pathogen, predominantly affects immunocompromised individuals, particularly those infected with HIV/AIDS. In recent years, with the escalating incidence of HIV/AIDS and advancements in medical technology, *R. equi* infections have become increasingly prevalent. HIV/AIDS patients are particularly vulnerable due to their immunosuppressed state, which facilitates rapid disease progression and elevates mortality rates if prompt diagnosis and effective treatment are not administered. The diagnosis of *R. equi* infection in HIV/AIDS patients poses significant challenges due to the morphological resemblance of *R. equi* to normal respiratory flora, stringent culturing requirements, slow growth characteristics, and lengthy traditional diagnostic procedures. Although molecular diagnostic techniques offer the potential for rapid and accurate diagnosis, their utilization remains suboptimal. Currently, the treatment of *R. equi* infections lacks standardization, relying heavily on case reports and expert consensus. Multi-antimicrobial therapy is frequently employed; however, antibiotic resistance and drug interactions pose significant complications, particularly in HIV/AIDS patients who are often prescribed multiple medications. Research in this area is imperative to elucidate the epidemiology, microbiology, antibiotic sensitivity profiles, and optimal treatment strategies for *R. equi* infections. This understanding is crucial for providing targeted diagnostic and therapeutic recommendations to clinicians. Additionally, the exploration of novel diagnostic and treatment modalities is essential to enhance the management of *R. equi* infections.<sup>1,2</sup>

We retrospectively review a case of pulmonary infection caused by *R. equi* in an AIDS patient managed at our institution, and conducts a comprehensive review of relevant literature to summarize and analyze the clinical characteristics, bacterial identification methods, and treatment modalities of this condition.

## Case Presentation

The patient was a 34-year-old male worker with a history of male homosexual behavior for 8 years. He was admitted to our hospital on April 6, 2024, presenting symptoms of cough, expectoration, and fever lasting over three months, worsening in the last half month. More than three months prior, the patient experienced recurrent coughing with white phlegm, accompanied by fever-reaching a maximum temperature of 39°C-without hemoptysis, blood in sputum, chest distress, or pain. His cough and expectoration intensified two weeks before admission, presenting with low afternoon fevers (37.5°C–37.7°C), night sweats, fatigue, but no dizziness or headaches. The patient sought treatment at a local hospital, where laboratory results indicated a white blood cell count of  $6 \times 10^9/\text{L}$  (normal range  $4 \times 10^9$ – $10 \times 10^9/\text{L}$ ), neutrophilia at 82% (normal range 50–70%), and C-reactive protein (CRP) was elevated at 48 mg/L (normal range 0–8 mg/L). A positive T-SPOT test noted, alongside chest CT revealing a right middle lobe shadow. Treatment included azlocillin, ceftriaxone, and moxifloxacin, with no marked improvement. During this process, the patient's appetite remained good with normal sleep patterns, though he experienced a weight loss of approximately 5 kg. On April 6, the patient was admitted to our hospital for further diagnosis and treatment. The patient was diagnosed with Human Immunodeficiency Virus (HIV) infection by HIV antibody supplementary test on April 1, 2024, with a viral load of  $5.54 \times 10^5$  IU/mL and no antiviral treatment.

Physical examination upon admission showed a body temperature of 36.8°C, pulse rate of 105/min, respiration at 20/min, and blood pressure of 127/95 mmHg. The patient was conscious, in fair spirits, with no palpable superficial lymphadenopathy. Auscultation revealed coarse breath sounds and scattered moist rales in the right lung. Additional diagnostic tests showed a white blood cell count of  $4.58 \times 10^9/\text{L}$ , with neutrophils at 72.3%, CRP at 54.5 mg/L, and a  $\text{CD4}^+$  T lymphocyte count of 26/ $\mu\text{L}$  (normal range 550–1440  $\mu\text{L}$ ). EBV DNA levels were at  $1.31 \times 10^4$  copies/mL (normal range 0–500 copies/mL), and CMV DNA was at  $1.09 \times 10^4$  IU/mL (normal range 0–200 IU/mL). Other assessments including liver and renal function tests, autoimmune screens, and fungal cultures revealed no significant abnormalities. Bronchoscopy revealed unobstructed bronchial passage with no visible tumors. The bronchoalveolar lavage fluid (BALF) was inoculated onto Columbia blood agar plates and incubated at 35°C under 5%  $\text{CO}_2$  for 24–48 hours. The colonies were identified using matrix-assisted laser desorption/ionization time-of-flight mass spectrometry. The culture results revealed the concentration of *R. equi* exceeding  $10^5$  CFU/mL (Figure 1). The mNGS assay was performed in our clinical laboratory, as previously described in our publications.<sup>3</sup> Briefly, BALF was processed to release microbial nucleic acids or genomes after cell lysis.



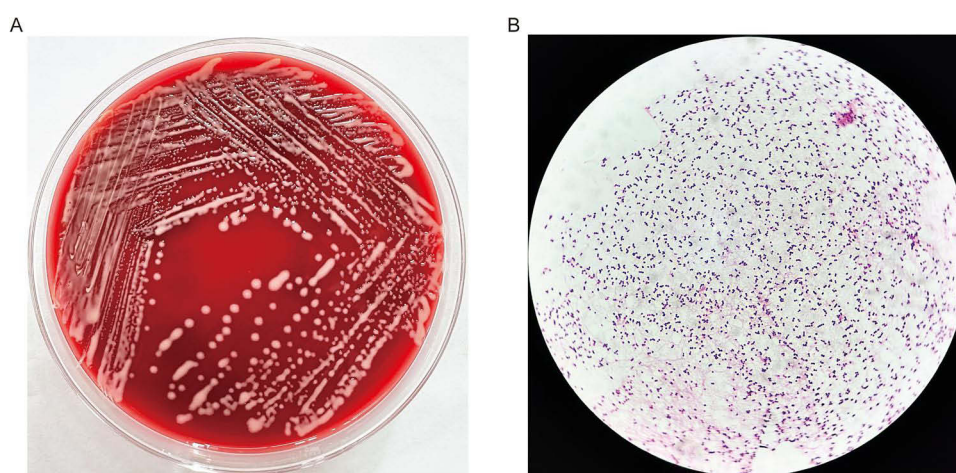

**Figure 1** Microbiological findings of *R. equi*. (A) After 48 hours of incubation, Orange-red mucoid colonies appeared on blood agar plate. (B) Gram stain for 48 hours showed Gram-positive coccobacilli.



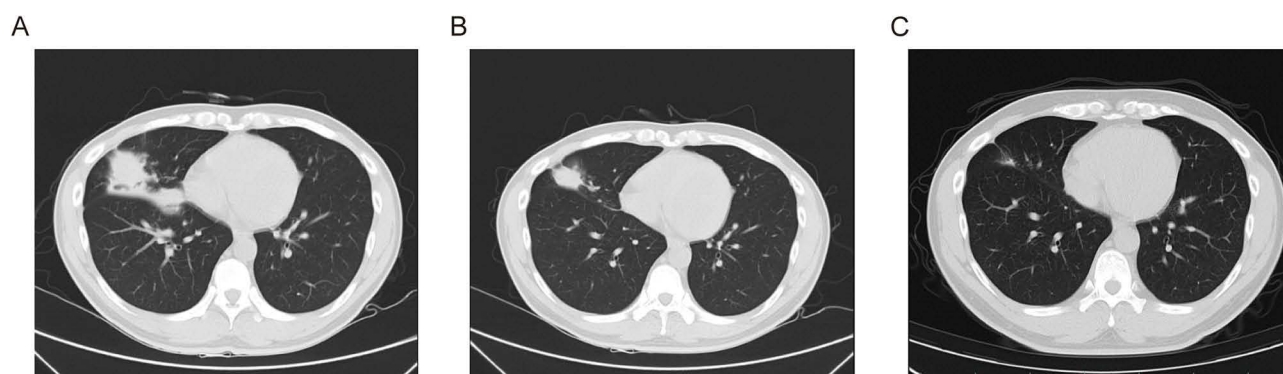

**Figure 2** Lung imaging changes during anti-infective therapy in AIDS patients with pulmonary infection by *R. equi*. (A) Before treatment (April 6, 2024): mass shadow in the middle lobe of the right lung, with scattered blurred shadows in both lungs; (B) After 4 weeks of combined anti-infective treatment (May 2, 2024): the lesion in the middle lobe of the right lung was absorbed and reduced; (C) Last follow-up (October 31, 2024): the lesion in the right lung was significantly reduced compared with before.

Nucleic acids were extracted using the QIAamp® kit, and libraries were constructed with the NextEra XT DNA Library Prep Kit (Illumina). Sequencing was conducted on the Illumina NextSeq CN500, producing approximately 20 million reads per sample through 75-bp or 50-cycle single-end sequencing (SE-75 or SE-50). Low-quality reads were removed, human sequences filtered, and remaining reads aligned to a microbial database for species identification. The results showed that *R. equi*, cytomegalovirus, and Epstein-Barr virus were detected (with sequence numbers 8758, 11, and 2, respectively). A plain and enhanced CT scan of the lungs indicated a mass shadow in the right lung's middle lobe, with scattered blurred shadows bilaterally (Figure 2A). The treatment plan initiated included nasal cannula oxygen inhalation (98%–100%, oxygen under 3 L/min), vancomycin (500 mg three times daily), moxifloxacin (400 mg once daily), and methylprednisolone (40 mg once daily). For cytomegalovirus, ganciclovir (150 mg three times daily) and foscarnet sodium (3 g twice daily) were administered, along with trimethoprim/sulfamethoxazole to prevent opportunistic infections. Post-treatment, the patient exhibited normalized temperature and improved cough and expectoration. By April 30, white blood cell counts had decreased to  $2.44 \times 10^9/\text{L}$ , neutrophils to 67.2%, and CRP to 1.50 mg/L, with CMV DNA at  $4.98 \times 10^2$  IU/mL. Chest CT showed a reduced lesion in the right lung's middle lobe (Figure 2B). The patient was discharged on May 4. Post-discharge, he was prescribed azithromycin (500 mg once daily) and linezolid (600 mg twice daily) for continued treatment against *R. equi*. By the last follow-up on October 31, the CD4<sup>+</sup> T lymphocyte count was 108 cells/ $\mu\text{L}$ , and HIV RNA was 30 copies/mL. Symptoms of cough, expectoration and fatigue were significantly improved, and the lesion in the right lung is significantly resorpted than before. (Figure 2C).

## Literature Review

We conducted a search on PUBMED for all cases of human *R. equi* infection reported up to the end of 2024, totaling 346 cases. An analysis was conducted on the underlying diseases, affected sites post-infection, and prognosis of these cases. Among these cases, 178 (52.05%) were associated with HIV/AIDS patients, followed by immunocompetent patients with 64 cases (18.71%), and patients post-organ transplantation with 42 cases (12.28%) (Figure 3A). The sites affected after infection were predominantly the lungs (72.22%), followed by bloodstream (11.99%), brain (9.36%), pericardium and endocardium (3.80%), skin and soft tissues (3.51%), etc. (Figure 3B). Of the cases where the prognosis was explicitly mentioned (231 cases), 169 cases (73.16%) improved or were cured, while 57 cases (24.68%) resulted in death (Figure 3C). Additionally, we compared the mortality rates among different groups: the mortality rate for HIV/AIDS patients was 35.24%, whereas it was 10.87% for immunocompetent patients, showing a statistically significant difference (OR 0.31; 95% CI 0.13–0.83;  $P = 0.0172$ ) (Figure 3D).

## Discussion and Conclusions

*R. equi* is an aerobic, Gram-positive bacillus characterized by pleomorphism and negative motility. As an intracellular pathogen capable of zoonotic transmission, it is commonly found in soil and animal manure. The first human case of



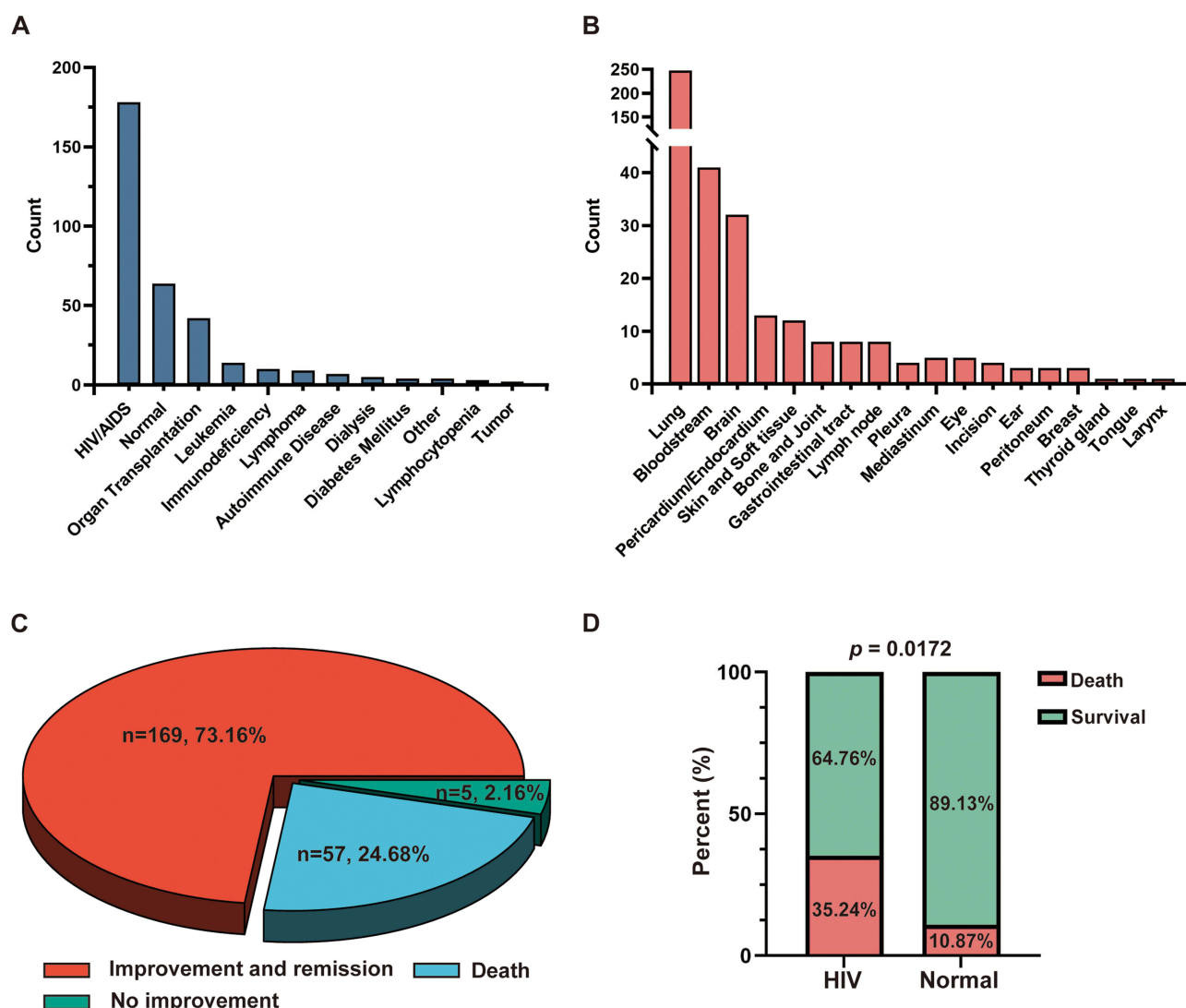

**Figure 3** Underlying diseases, affected sites post-Infection, and prognosis in cases of *R. equi* Infections in Humans. **(A)** Among these cases, 178 (52.05%) were associated with HIV/AIDS, 64 (18.71%) involved immunocompetent patients, and 42 (12.28%) occurred post-organ transplant. The remaining cases included patients with concurrent conditions such as leukemia, immunodeficiency disorders, lymphoma, autoimmune diseases, dialysis, diabetes mellitus, lymphocytopenia, tumor, etc. **(B)** The primary affected sites following infection were the lungs (72.22%), bloodstream (11.99%), brain (9.36%), pericardium and endocardium (3.80%), and skin/soft tissue (3.51%). Infections can also involve other areas such as bones, joints, gastrointestinal tract, lymph nodes, pleura, mediastinum, eyes, incisions, ears, peritoneum, breast, etc. **(C)** In these literatures, prognosis was explicitly mentioned for 231 cases, among which 169 cases (73.16%) improved or were cured, 57 cases (24.68%) resulted in death, and 5 cases (2.16%) did not improve. **(D)** The mortality rate among HIV/AIDS patients infected with *R. equi* was 35.24%, compared to 10.87% for immunocompetent patients, a difference that is statistically significant (OR 0.31; 95% CI 0.13–0.83;  $P=0.0172$ ).

*R. equi* infection was reported in 1967, involving a patient with autoimmune hepatitis.<sup>4</sup> Subsequently, cases of *R. equi* infection have been reported globally in immunocompromised individuals, including HIV-infected patients, leukemia patients, cancer patients, and organ transplant recipients, as well as in those with normal immune function.<sup>1,5</sup> The primary route of infection for *R. equi* involves inhalation of contaminated aerosols and dust, secondary intestinal infections can occur through the aspiration of tracheal secretions or direct contact via wounds and mucosal membranes.<sup>6</sup> Some previous reports of infections included cases with a clear history of animal contact,<sup>2,7,8</sup> but not all cases can trace their origins to such interactions.<sup>9,10</sup> In this case, the patient had no history of animal husbandry or agricultural activities, leaving the source of infection ambiguous.

Clinical manifestations of *R. equi* pulmonary infection are often non-specific. Approximately 80% of cases present symptoms such as cough, chest pain, fever, and dyspnea.<sup>6</sup> Physical exams may reveal decreased breath sounds and moist rales. Radiological presentations can vary widely, displaying infiltrative lesions, nodules, cavitations, pleural effusions,



and enlarged mediastinal lymph nodes. Immunocompromised individuals may experience disseminated infections, including bacteremia, brain abscesses, and osteomyelitis.<sup>11–13</sup> Given that *R. equi* can yield positive results in modified acid-fast staining, its clinical symptoms may overlap with those of *Mycobacterium tuberculosis* and *Nocardia* species, contributing to potential misdiagnosis. Bacterial culture remains the gold standard for diagnosing *R. equi* infections. Suitable specimens include blood, cerebrospinal fluid, pleural and ascitic fluid, sputum, pus, bronchoalveolar lavage fluid, lymph nodes, and tissue samples.<sup>14–16</sup> Histopathological examination typically reveals necrosis-like changes, dense histiocytic infiltration, microabscesses rich in neutrophils, and the presence of Michaelis-Gutmann bodies.<sup>6</sup> The implementation of mNGS has substantially expedited the diagnosis of rare opportunistic pathogens, including *R. equi*.<sup>17,18</sup> The patient presented with a clinical profile suggestive of tuberculosis, however, multiple cultures and mNGS results excluded common pathogens and ultimately identified *R. equi* as the causative agent. The significant improvement in clinical symptoms and absorption of lung lesions after targeted therapy further confirmed the diagnosis.

Although no standardized treatment plan exists for *R. equi* infections, it is generally recommended to use antibiotics with strong tissue penetration and varied mechanisms over prolonged periods. Most isolates are sensitive to agents such as rifampicin, vancomycin, linezolid, imipenem, macrolides, and fluoroquinolones. Current US ABX guidelines and the updated Sanford Guidelines on Antimicrobial Therapy recommend using drug combinations to enhance effectiveness.<sup>19,20</sup> The use of penicillins, cephalosporins, combination sulfonamides, clindamycin, and tetracyclines should be avoided.<sup>21</sup> Some strains may also exhibit resistance to macrolides and rifampin,<sup>22,23</sup> so it is necessary to refer to in vitro drug sensitivity tests to select sensitive antimicrobial agents or guide adjustments to the treatment regimen. Patients with immunodeficiency typically require 2–6 months of anti-infective therapy, depending on the severity of the infection.<sup>24</sup> In cases involving extensive lesions or large abscesses, surgical intervention may be warranted.<sup>21,25</sup> Recurrence rates can approach 50% post-treatment,<sup>26</sup> potentially linked to inadequate treatment duration, poor adherence to antiretroviral therapy, and low CD4<sup>+</sup> T lymphocyte counts.<sup>13</sup> Successful immune reconstitution following antiretroviral therapy has been shown to significantly reduce relapse rates in AIDS patients.<sup>24</sup> In this case, following the diagnosis of *R. equi* pulmonary infection, the patient was treated with a combination of vancomycin and moxifloxacin. Afterward, the regimen was adjusted to azithromycin and linezolid, alongside optimized antiretroviral therapy, achieving good control of HIV-RNA levels and recovery of CD4<sup>+</sup> T lymphocyte counts, improved symptoms, and absorption of lung lesions compared to before.

There are some limitations in this article. Firstly, the lack of animal contact history in the patient makes tracing the source of *R. equi* infection challenging, given its zoonotic nature and potential exposure through contaminated environments. Secondly, despite symptomatic improvement following treatment, complete resolution of pulmonary lesions was not observed, emphasizing the need for long-term follow-up to monitor for potential recurrence, particularly in immunocompromised patients. Thirdly, while this case report offers valuable insights into the clinical aspects of *R. equi* pulmonary infection in an AIDS patient, the conclusions drawn are constrained by the single-case nature of the study and require validation through larger, multi-center research to elucidate the broader epidemiology and optimal treatment strategies for *R. equi* infections.

In conclusion, in cases of pulmonary infections in patients with compromised immune systems, such as AIDS, it is crucial not to overlook the possibility of rare opportunistic pathogens like *R. equi*, in addition to recognizing common pathogens such as *Pneumocystis jiroveci*, *Mycobacterium tuberculosis*, and Cytomegalovirus. Successful management of these complex cases hinges upon the prompt and comprehensive application of various diagnostic techniques to achieve rapid and accurate diagnosis, thereby guiding tailored treatment strategies. For the treatment of *Rhodococcus equi* infections, combination therapy stands as a critical approach, utilizing multiple antimicrobial agents in conjunction to counter the intracellular survival traits of the pathogen and mitigate the emergence of drug resistance. Antibiotic susceptibility testing plays a pivotal role in guiding therapeutic decisions, with vancomycin being a commonly employed option, albeit with varying susceptibility profiles observed among other drugs, necessitating vigilance against resistance development. The duration of treatment must be individualized, considering the patient's clinical condition and immune status. In patients with HIV/AIDS, particular attention should be paid to potential drug interactions, with timely dose adjustments made as needed.

Future directions encompass the development of rapid diagnostic techniques, the formulation of personalized treatment plans, and the research and development of novel antimicrobial agents to address drug resistance. Additionally, the establishment of an effective monitoring system to adjust treatment regimens based on ongoing assessments is crucial. Interdisciplinary collaboration and multi-center studies will drive the application of these innovative strategies.

## Ethics Approval and Consent to Participate

This study has been reviewed and approved by the ethical research committee of the First Affiliated Hospital, Zhejiang University School of Medicine. The ethics committee approved the waiver of the patient's informed consent, with the justification that this was a retrospective study whose information was obtained from medical records and that the data were deidentified and anonymously analyzed.

## Consent to Publish

Written informed consent was obtained from the patient for publication of this case report and any accompanying images. A copy of the written consent is available for review by the Editor of this journal.

## Funding

There is no funding to report.

## Disclosure

The authors report no conflicts of interest in this work.

## References

1. Lin WV, Kruse RL, Yang K, et al. Diagnosis and management of pulmonary infection due to *Rhodococcus equi*. *Clin Microbiol Infect*. 2019;25:310–315. doi:10.1016/j.cmi.2018.04.033
2. Vandersnickt J, Van PJ, Vandamme S, et al. *Rhodococcus equi*, an unusual human pathogen that causes cavitating pneumonia in patients with AIDS. *Case Rep Infect Dis*. 2024;2024:5570186. doi:10.1155/2024/5570186
3. Han D, Yu F, Zhang D, et al. The real-world clinical impact of plasma mNGS testing: an observational study. *Microbiol Spectr*. 2023;11(2):e0398322. doi:10.1128/spectrum.03983-22
4. Golub B, Falk G, Spink WW. Lung abscess due to *Corynebacterium equi*. Report of first human infection. *Ann Intern Med*. 1967;66(6):1174–1177. doi:10.7326/0003-4819-66-6-1174
5. Yamshchikov AV, Schuetz A, Lyon GM. *Rhodococcus equi* infection. *Lancet Infect Dis*. 2010;10(5):350–359. doi:10.1016/S1473-3099(10)70068-2
6. Takai S, Mizuno Y, Suzuki Y, et al. *Rhodococcus equi* infections in humans: an emerging zoonotic pathogen. *Nihon Saikingaku Zasshi*. 2024;79(1):15–24. doi:10.3412/jsb.79.15
7. Darraj M, Fainstein R, Kasper K, Keynan Y. Immune reconstitution syndrome secondary to *Rhodococcus equi* infection in a patient with HIV and burkitt's lymphoma. *J Infect Public Health*. 2017;10(2):224–227. doi:10.1016/j.jiph.2016.05.001
8. Vechi HT, Oliveira ETG, Freitas MR, et al. Chronic cavitory pneumonia by *Rhodococcus equi* in a highly prevalent tuberculosis country: a diagnosis challenge. *Rev Inst Med Trop Sao Paulo*. 2018;60:e74. doi:10.1590/s1678-9946201860074
9. Alsaeed M, Mursi M, Eltayeb N, et al. Bifocal malakoplakia in a patient living with HIV: case report. *AIDS Res Ther*. 2024;21(1):3. doi:10.1186/s12981-024-00592-w
10. Chang CY, Ong ELC. Lung abscess caused by *Rhodococcus equi* in a patient with advanced retroviral disease. *Clin Case Rep*. 2022;10(7):e6073. doi:10.1002/ccr3.6073
11. Cui LX, Gu LN, Hou YB, et al. Purulent meningitis caused by *Rhodococcus equi*: a case report. *Medicine*. 2018;97(24):e11156. doi:10.1097/MD.00000000000011156
12. Tootsi K, Tamm H, Laisaar T. Isolated mediastinal lymphadenopathy caused by *Rhodococcus equi* infection. *Ann Thorac Surg*. 2018;106(2):e77–e79. doi:10.1016/j.athoracsur.2018.02.072
13. Alkhalifa W, Ali BA, AlDandan H, et al. *Rhodococcus equi* bacteremia with necrotizing pneumonia and brain abscess in a newly diagnosed HIV patient in Saudi Arabia: a case report and review of literature. *Heliyon*. 2023;9(11):e21953. doi:10.1016/j.heliyon.2023.e21953
14. Shah P, Rojas-Moreno C, Alexander J, et al. *Rhodococcus equi*: another great masquerader. *IDCases*. 2021;24:e01144. doi:10.1016/j.idcr.2021.e01144
15. Rabagliati R, Morales A, Baudrand R, et al. Necrotizing pneumonia due to *Rhodococcus equi* in non-HIV immunocompromised host. Case report and review. *Rev Chilena Infectol*. 2005;22(2):155–160.
16. Li N, Wu C, Cao P, et al. Multiple systemic infections caused by *Rhodococcus equi*: a case report. *Access Microbiol*. 2024;6(2):000600.v4. doi:10.1099/acmi.0.000600.v4
17. Li H, Gao H, Meng H, et al. Detection of pulmonary infectious pathogens from lung biopsy tissues by metagenomic next-generation sequencing. *Front Cell Infect Microbiol*. 2018;8:205. doi:10.3389/fcimb.2018.00205

18. Jiang Y, Li J, Qin W, et al. Tuberculosis with cavities? Rapid diagnosis of *Rhodococcus equi* pulmonary infection with cavities by acid-fast staining: a case report. *Front Public Health*. 2022;10:982917. doi:10.3389/fpubh.2022.982917
19. Gilbert J, Chambers R, Sagg J, et al. *Fever: Sanford Guide to Antimicrobial Therapy*. 53rd. Beijing: China Union Medical University Press; 2024.
20. Ma XJ, Xu YC, Liu ZY. *ABX Guidelines: Diagnosis and Treatment of Infectious Diseases*. Beijing: Science and Technology Literature Press; 2012.
21. Ranganath N, Mendoza MA, Stevens R, et al. *Rhodococcus* infection: a 10-year retrospective analysis of clinical experience and antimicrobial susceptibility profile. *J Clin Microbiol*. 2024;62(3):e0153723. doi:10.1128/jcm.01537-23
22. Giguère S, Lee E, Williams E, et al. Determination of the prevalence of antimicrobial resistance to macrolide antimicrobials or rifampin in *Rhodococcus equi* isolates and treatment outcome in foals infected with antimicrobial-resistant isolates of *R. equi*. *J Am Vet Med Assoc*. 2010;237(1):74–81. doi:10.2460/javma.237.1.74
23. Huber L, Giguère S, Slovis NM, et al. Emergence of resistance to macrolides and rifampin in clinical isolates of *Rhodococcus equi* from Foals in Central Kentucky, 1995 to 2017. *Antimicrob Agents Chemother*. 2018;63(1):e01714–18. doi:10.1128/AAC.01714-18
24. Gundelley P, Suzuki Y, Ribes JA, Thornton A. Differences in *Rhodococcus equi* infections based on immune status and antibiotic susceptibility of clinical isolates in a case series of 12 patients and cases in the literature. *Biomed Res Int*. 2016;2016:2737295. doi:10.1155/2016/2737295
25. Weinstock DM, Brown AE. *Rhodococcus equi*: an emerging pathogen. *Clin Infect Dis*. 2002;34(10):1379–1385. doi:10.1086/340259
26. Kedlaya I, Ing MB, Wong SS. *Rhodococcus equi* infections in immunocompetent hosts: case report and review. *Clin Infect Dis*. 2001;32(3):E39–E46. doi:10.1086/318520

## Infection and Drug Resistance

### Publish your work in this journal

Infection and Drug Resistance is an international, peer-reviewed open-access journal that focuses on the optimal treatment of infection (bacterial, fungal and viral) and the development and institution of preventive strategies to minimize the development and spread of resistance. The journal is specifically concerned with the epidemiology of antibiotic resistance and the mechanisms of resistance development and diffusion in both hospitals and the community. The manuscript management system is completely online and includes a very quick and fair peer-review system, which is all easy to use. Visit <http://www.dovepress.com/testimonials.php> to read real quotes from published authors.

Submit your manuscript here: <https://www.dovepress.com/infection-and-drug-resistance-journal>

**Dovepress**  
Taylor & Francis Group