RESEARCH ARTICLE

Measurement of shear wave speed dispersion in the placenta by transient elastography: A preliminary *ex vivo* study

Emmanuel G. Simon^{1,2}*, Samuel Callé^{1,3}, Franck Perrotin^{1,2}, Jean-Pierre Remenieras¹

1 UMR 1253, iBrain, University of Tours, Inserm, Tours, France, 2 Department of Obstetrics, Gynecology and Fetal Medicine, University Hospital Center of Tours, Tours, France, 3 GREMAN, UMR CNRS 7347, University of Tours, Tours, France

* emmanuel.g.simon@gmail.com

Abstract

Background

Placental elasticity may be modified in women with placental insufficiency. Shear wave elastography (SWE) can measure this, using acoustic radiation force, but the safety of its use in pregnant women has not yet been demonstrated. Transient elastography (TE) is a safer alternative, but has not yet been applied to the placenta. Moreover, the dispersion of shear wave speed (SWS) as a function of frequency has received relatively little study for placental tissue, although it might improve the accuracy of biomechanical assessment.

Objective

To explore the feasibility and reproducibility of TE for placental analysis, to compare the values of SWS and Young's modulus (YM) from TE and SWE, and to analyze SWS dispersion as a function of frequency *ex vivo* in normal placentas.

Materials and methods

Ten normal placentas were analyzed *ex vivo* by an Aixplorer ultrasound system as shear waves were generated by a vibrating plate and by using an Aixplorer system.

The frequency analysis provided the value of the exponent n from a fractional rheological model applied to the TE method. We calculated intra- and interobserver agreement for SWS and YM with 95% prediction intervals, created Bland-Altman plots with 95% limits of agreement, and estimated the intraclass correlation coefficient (ICC).

Main results

The mean SWS was 1.80 m/s +/- 0.28 (standard deviation) with the TE method at 50 Hz and 1.82 m/s +/-0.13 with SWE (P = 0.912). No differences were observed between the central and peripheral regions of placentas with either TE or SWE. With TE, the intraobserver ICC for SWS was 0.68 (0.50–0.82), and the interobserver ICC for SWS 0.65 (0.37–0.85). The



G OPEN ACCESS

Citation: Simon EG, Callé S, Perrotin F, Remenieras J-P (2018) Measurement of shear wave speed dispersion in the placenta by transient elastography: A preliminary *ex vivo* study. PLoS ONE 13(4): e0194309. https://doi.org/10.1371/ journal.pone.0194309

Editor: Antoine Nordez, Universite de Nantes, FRANCE

Received: June 5, 2017

Accepted: February 28, 2018

Published: April 5, 2018

Copyright: © 2018 Simon et al. This is an open access article distributed under the terms of the Creative Commons Attribution License, which permits unrestricted use, distribution, and reproduction in any medium, provided the original author and source are credited.

Data Availability Statement: All relevant data are within the paper and its Supporting Information files.

Funding: The authors received no specific funding for this work.

Competing interests: The authors have declared that no competing interests exist.

mean parameter n obtained from the fractional rheological model was 1.21 +/- 0.12, with variable values of n for any given SWS.

Conclusions

TE is feasible and reproducible on placentas *ex vivo*. The frequency analysis of SWS provides additional information about placental elasticity and appears to be able to distinguish differences between placental structures.

Introduction

In clinical practice, placental function is generally assessed by the following standard ultrasound (US) measurements: fetal growth, amniotic fluid index, fetal Doppler indexes (umbilical artery, middle cerebral artery, ductus venosus, and aortic isthmus), and the uterine artery Doppler. The placenta is usually considered primarily from a hemodynamic perspective, but can also be studied as a tissue by investigating its biomechanical properties. US elastography is a relevant tool for such an analysis, because it makes it possible to observe by US waves the deformation of an environment subjected to a constraint. This technology has already been successfully applied in many fields of medicine, such as hepatology [1,2], breast cancer [3], and renal [4], prostate [5] and thyroid conditions [6]. One of the other organs that are candidates for elastography (for example, skin [7], vessels [8], and brain [9]) is the placenta. Moreover, evidence supports the hypothesis that placental insufficiency (preeclampsia or intrauterine growth restriction (IUGR)) may modify elasticity. Significant changes in placental microarchitecture have already been described in these situations, including, for example, increases or decreases in the number of villi ramifications and in fibrin deposits in term villi [10–18]. These changes may affect the stiffness of the entire placenta, probably from early pregnancy, and can potentially be detected by elastography.

Some authors have recently studied the placenta by US elastography [19-36], but we propose a new method for this analysis. The field of elastography covers many different US techniques, based on physical approaches that are sometimes quite distant from one another [37-40] (Fig 1). Two basic methods of elastography can be distinguished: quasi static and dynamic. The first, quasi static elastography, measures relative deformation of the target (strain ε), most often by applying a stress T with the probe. This method use the linear relation between stress and strain in an isotropic elastic tissue ($T = E\varepsilon$) with E the Young modulus. The inverse problem $E = \frac{T}{c}$ is difficult to solve because the stress T is unknown inside the tissue (T is only known at the surface of the body). The stiffness is then estimated qualitatively by measuring only the strain ε everywhere in the region of interest. The second, dynamic elastography, involves generating a shear wave and measuring its speed (shear wave speed: SWS) by an ultrafast US device to deduce the elastic modulus (most of the time, ultrafast imaging is necessary). There are two possible ways to generate this shear wave: either radiation force (point SWS measurement, also known as acoustic radiation force impulse ARFI quantification, or SWS imaging, for example ShearWave[™] Elastography SWE[™], Supersonic imagine, France), or external vibrators (shakers/actuators) for transient elastography (TE). Recently, ARFI and Supersonic Imaging SSI have been used for placental exploration [20-22,27,34,35], but the safety of applying US radiation force *in vivo* to pregnant women has not yet been demonstrated [41]. These methods generate a considerably higher thermal index (TI) than a conventional US examination does. For that reason, some authors have studied SWE[™] on animals (pregnant

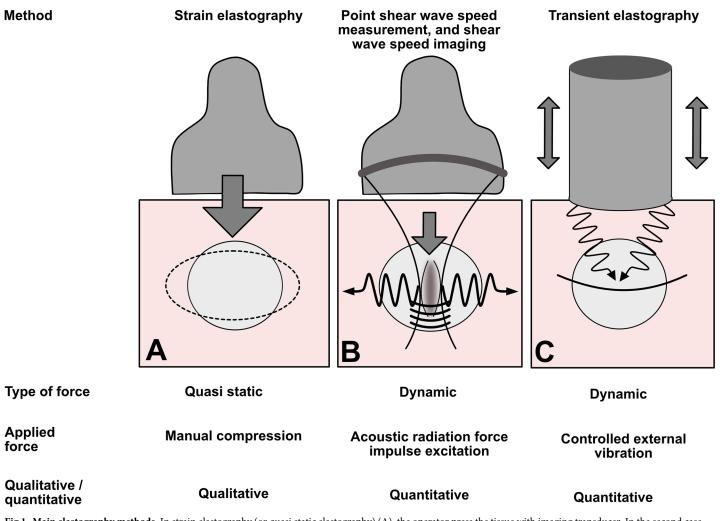

Fig 1. Main elastography methods. In strain elastography (or quasi static elastography) (A), the operator press the tissue with imaging transducer. In the second case, the shear wave is generated by acoustic radiation force impulse excitation. Several methods use this technique: point shear wave speed measurement (average shear wave speed in a region of interest) or shear wave speed imaging (in ShearWave[®] Elastography *SWE*[®], pushes are applied in several zones, and the corresponding structure of diffraction is controlled) (B). The last method (C) is transient elastography: the shear wave pulse is generated by a surface impulse—thumper. In clinical practice, this technique is used by the Fibroscan[®] 1-D system (Echosens, France), especially for the application of liver stiffness measurement.

https://doi.org/10.1371/journal.pone.0194309.g001

PLOS ONE

baboons) rather than pregnant women [23,42]. Although the early data appear reassuring, it is currently too early to generalize the use of these techniques on pregnant women and their fetuses. TE methods, on the other hand, use US only in imaging mode and thus have the advantage of generating fewer thermal and mechanical effects than radiation force methods (which use US in both imaging and push modes). For that reason, they may be safer for the fetus. The use of external shakers/actuators for US elastography is common in other areas of medicine (e.g., in hepatology [43]) but not in obstetrics. Nonetheless, similar devices could be developed for pregnant women. Operators could place them on the woman's abdomen, facing the uterus, while a US probe records the SWS.

TE methods have thus far not been applied to the placenta. While waiting to complete the safety data for the use of this type of vibrating shaker in pregnant women, we propose an *ex vivo* study of delivered placentas to assess the feasibility of a new 2D TE method and compare its results with those of SWE.

The second aim of our study is to analyze the SWS variation according to the frequency. Theoretical and physical considerations indicate that microscopic obstacles in a tissue may influence not only the absolute value of viscoelastic tissue parameters, but also their relation to frequency [44]. To date, among the elastographic methods that have been applied to the placenta, only one of them has analyzed the SWS as a function of frequency: a method called Shear Wave Absolute Vibro-Elastography (SWAVE) [36]. In our study, we propose to use a new method, different from SWAVE, to perform this frequency analysis. We hypothesize that this type of frequency analysis of SWS would provide additional information about the structure of the placental tissue. If so, it may be possible to improve the identification of placental insufficiency by using a tool more suitable for this tissue. In this preliminary feasibility study, we considered only normal placentas.

Materials and methods

Study population

The study sample included 10 normal placentas from pregnant women who gave birth vaginally between 37 and 41 weeks' gestation. The local ethics committee Espace de Réflexion Ethique Région Centre ERERC specifically approved this study (RNI 2017-037). Participants provided their verbal informed consent. This consent was collected and archived in the study data by two of the authors (ES and FP). Written consent was not sought in accordance with French legislation. The procedure for obtaining consent was approved by the ethics committee. These women had no diseases, had singleton pregnancies, a normal-weight fetus during previous US scans (estimated fetal weight between the 10th and 90th percentile), a normal amniotic fluid index, and normal fetal Doppler findings (pulsatility indexes of the umbilical artery and the middle cerebral artery). The exclusion criteria were cesarean delivery, manual removal of retained placenta, preexisting or gestational diabetes mellitus, preexisting or gestational hypertension, preeclampsia, sonographic suspicion of IUGR, small-for-gestational-age newborn (birth weight below the 10th percentile), macrosomia (birth weight above the 90th percentile), fetal malformation, uterine malformation, or multiple pregnancy. In all cases, the gestational age was determined from the first trimester US scan, between 11 and 14 weeks' gestation.

Table 1 presents the clinical characteristics of the study population.

Multi-frequency elastography system

The elastography method we developed is based on a previously published TE method [45], adapted to the placenta and extended to measure the dispersion of the shear modulus. The experimental setup was as follows: a rigid Plexiglas plate was used to produce mechanically a plane shear wave in the placenta (Figs 2 and 3). The plane shear wave propagates in the x direction along the aperture of the US probe. This shear wave is purely transversally polarized, *i.e.*, the transient displacement induced by the wave to the tissue is only in the z direction. An ultrafast US system (Aixplorer[™], Supersonic imagine, France) capable of acquiring 5000 frames per second was used with a 2.8 MHz linear probe (128 elements, Vermon SA, France) to record IQ (in-phase and quadrature) data (Pulse Repetition Frequency: 5 kHz). On each acquisition, the scanner triggered a signal generator (Tektronix AFG 31023), driving an electromechanical actuator (Bruel & Kjaer 4826). The plate was connected to the actuator generating a plane, low amplitude shear wave in the placenta. The signal use to drive the vibrator was a Gaussian shaped wave, providing a single, broadband acquisition [20–80 Hz]. The IQ data are obtained

Clinical features	Study population	
Maternal age (years) Mean +/- SD	30.7 +/- 4.08	
Parity		
- Nulliparous women n (%)	- 5 (50.00)	
- Parous women n (%)	- 5 (50.00)	
BMI: mean +/-SD	21.99+/- 2.22	
Median gestational age at delivery (weeks + days) (range)	39 + 6 (38 + 1; 40 + 2)	
Birth weight (g): mean +/- SD	3430 +/- 439	
Apgar score (1 min) n (%)		
- 10	- 9 (90.00)	
- <10	- 1 (10.00)	
- <u>≤</u> 5	- 0 (0.00)	
Apgar score (5 min) n (%)		
- 10	- 10 (100.00)	
- <10	- 0 (0.00)	
- <u>≤</u> 5	- 0 (0.00)	
Arterial pH value: mean +/- SD	7.27+/- 0.08	
Time of elastographic examination after childbirth (min): mean +/- SD	492 +/- 262	

Table 1. Clinical characteristics of the study population.

https://doi.org/10.1371/journal.pone.0194309.t001

from the Aixplorer^{**} scanner and we finally recorded a 3D matrix IQ(x,z,t) with $t = n\Delta t_{PRF} = \frac{n}{PRF}$ (Fig 2A and 2B).

The IQ signal can be written:

$$IQ(x, z, t) = I(x, z, t) + jQ(x, z, t) = A(x, z, n)e^{j\phi(x, z, t)}$$

where A is the signal amplitude, $\phi(x,z,t)$ the signal phase at position (x,z) and t the time. An algorithm was developed to compute tissue velocity from the IQ data, based on a subsample Doppler mean frequency estimation method [46]. The velocity estimator is an extension of the autocorrelation estimator developed by Hoeks *et al.* [47] and can be expressed mathematically as follows:

$$V(x,z,t) = \frac{\lambda}{4\pi T} \times \arg(\sum_{a=0}^{N_a} \sum_{b=0}^{N_b} IQ(x,z-a,t-b) \overline{IQ}(x,z-a,t-b-1))$$

where λ is the US wavelength (550µm) and T the time interval between two acquisitions, $T = \frac{1}{PRF} = 200\mu s. N_a$ is the number of samples defining the volume of interest ($N_a = 30$) and N_b the number of temporal samples in the autocorrelation over which the mean velocity is estimated ($N_b = 10$).

This algorithm estimates the tissue particle velocity V(x,z,t) from the temporal evolution of the IQ data between two successive acquisitions separated by the time $T = \frac{1}{PRF}$. The phase variation is averaged over N_b acquisitions to improve the performances of the algorithm [48]. Hoeks *et al.* proposed to average also the phase estimation over N_a spatially contiguous IQ samples in spatial dimension [47]. In this case the wavelength of the shear wave ($\lambda_S \simeq 2cm$) have to be much higher than the spatial resolution of IQ data to obtain local resolve estimates. Finally, we obtain a movie of the shear wave propagation (Fig 2C) $V_z(x,z,t)$ from this tissue Doppler method. From the Doppler equation, we measure the projection of the tissue particle velocity V_z along the direction of propagation of IU, *i.e.* on the z direction. This direction is exactly the direction of the motion induced by the shear wave. We select a specific z_0 position

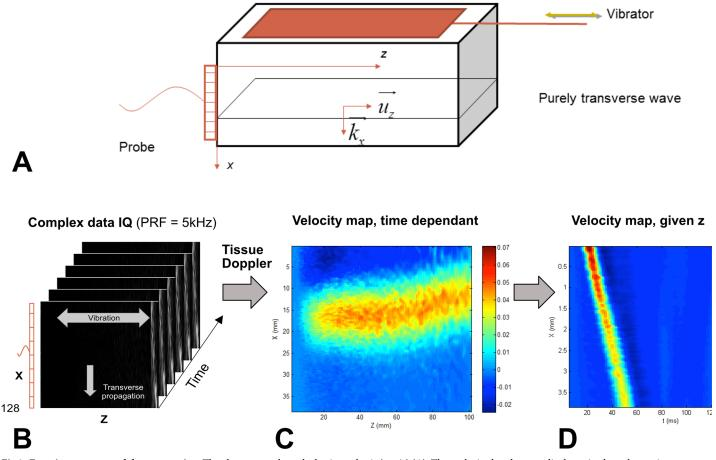

Fig 2. Experiment setup and data processing. The plate moves along the horizontal axis (z axis) (A). The probe is placed perpendicular to it, along the x axis. Beamformed demodulated IQ data is acquired with the scanner (B) and is only sensitive to V_z displacement velocity. Particle velocity map at a given time t_0 , confirming the plane nature of the shear wave (C). Particle velocity map for a given $z_0(D)$: $V_z(x,z,t_0)$. The slope of the curve provides a quick approximation of the group velocity. Then, we calculate the spatial FFTs of $V_z(x,t)$ to obtain $V_z(x,\omega)$.

https://doi.org/10.1371/journal.pone.0194309.g002

and analyze the propagation of the shear wave following $V_z(x,t,fixed position z_0)$ (Fig 2D). After Fourier transform, we obtain $V_z(x,\omega)$ and we can analyze for different fixed pulsations ω_f the tissue particle velocity $V_z(\omega_b x)$ assuming a plane wave model:

$$V_z\left(\omega_f, x
ight) = V_0\left(\omega_f
ight) e^{jrac{\omega_f}{c_s(\omega_f)}x} e^{-lpha(\omega_f)x}$$

with *f* the frequency, ω_f a fixed pulsation ($\omega = 2\pi f$), and α the attenuation coefficient.

This device has been further modified and adapted for *in vivo* use (S1 Appendix). This new TE system is based on the propagation of a shear wave generated by two vibrating rods placed on either sides of the US probe (same probe as before). The electrodynamical exciters (Visaton, Germany) are completely decoupled from the US probe and generate the vibration of the two rods. In this configuration, the shear wave is generated in the vibration direction in front of the US probe elements, between the two rods. The shear wave propagation, measured by the US probe, is due to the constructive interference between the two waves generated by the two rods.

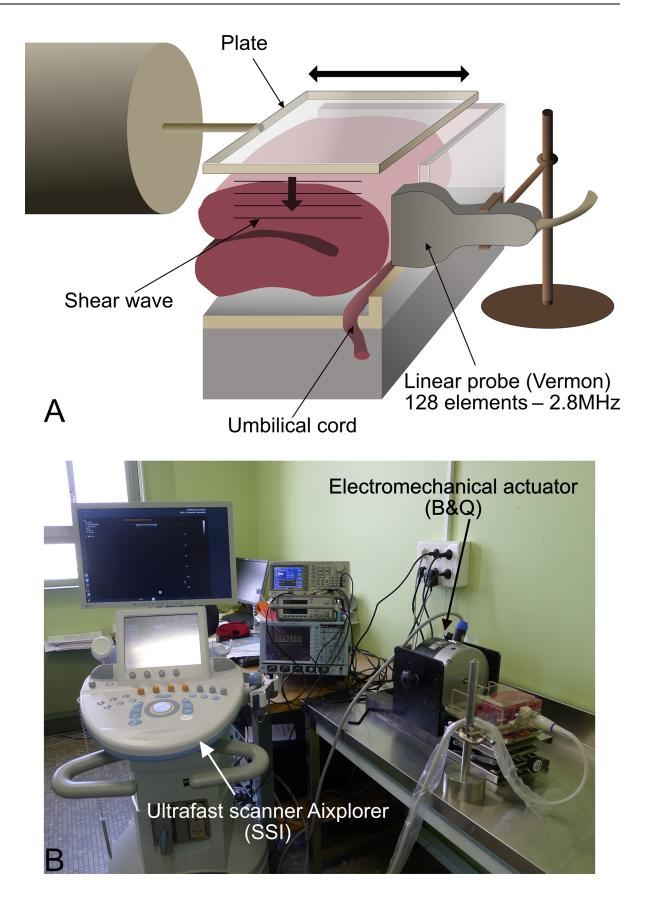

Fig 3. General setup of the experiment. A. A placenta is folded in half in a specially designed box. The umbilical cord is extended out to prevent interference with the measurements. A plate produces the plane shear wave, which is recorded by the Aixplorer[™] probe. B. Presentation of the experiment showing the ultrafast US imaging system (Aixplorer[™]), the US probe, the electromechanical shaker/actuator, and the placenta.

https://doi.org/10.1371/journal.pone.0194309.g003

Microscopic architecture, shear wave dispersion, and rheology

Theoretical and physical considerations suggest that the presence of microscopic obstacles influences not only the absolute value of viscoelastic tissue parameters, but also their relation to frequency. The propagation of shear waves in a viscoelastic medium is physically associated with the viscoelastic properties of the medium. In particular, the frequency behavior of tissue mechanical parameters can be modeled as a power law; it cannot, however, be modeled by the classical Voigt or Maxwell viscoelastic models widely used in elastography (Fig 4). We used a fractional rheological model that is capable of describing power law behavior for the complex shear modulus $G^*(\omega)$ [49]:

$$G^*(i\omega) = Ge + K.[i\omega]^r$$

In this model, G^* is the elastic modulus (Pa), Ge is the shear modulus at equilibrium (Pa), K is a constant (consistency coefficient, Pa.sⁿ), and n is a linear parameter (without unit). This exponent parameter n represents a mechanical property inherent to a given materiel [44] and was assumed in our study to provide information about the microscopic form of the tissue. Measurements were made in the bandwidth [20 Hz-80 Hz].

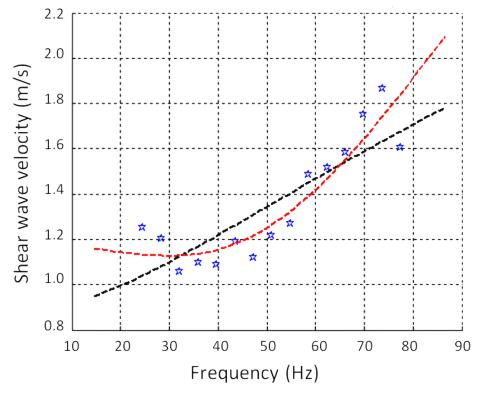

Fig 4. Dispersion of the shear wave speed according to frequency in one placenta. Blue points are the experimental data. The black dashed line represents the Voigt model, which is widely used in elastography, but does not accurately simulate viscoelastic behavior as a function of frequency variation. The red curve is a fractional rheological model, which fits the data better; n, its exponent, provides a simple quantitative interpretation of the measurements.

https://doi.org/10.1371/journal.pone.0194309.g004

This method has been validated on calibrated viscoelastic gels [46]

Description of the protocol

The placentas were analyzed < 12 hours after delivery (mean time: 8 h, Table 1). The placental membranes were resected, and the umbilical cord was extended out, horizontally, so that only the shear wave propagation within the cotyledons would be analyzed. The placenta was then placed in a specially designed box (Fig 3). Detection of the plane shear wave required that the probe be positioned perpendicularly to the fetal surface of the placenta. Because the placenta was too thin for this, however, it was folded over, in half. If we had not folded it, our area of exploration would have been very limited, and reflections of the support could have constituted an additional difficulty.

Measurements for each placenta were made in two different regions: in the central region (near the umbilical cord) and in the peripheral region (on the placental border). Accordingly, the placental position in the box was modified after the first measurement.

IQ data were recorded for each measurement, and the complex shear modulus was determined. In addition, Young's modulus (YM) and SWS were calculated with the SSI method for comparison with the values of our TE method.

In the SSI method, the central frequency of the shear wave depends on the duration of the push. The characteristics of this pulse are very variable, for example with the explored organ, and constitute information internal to the system. We did not have access to this frequency information. To compare the SSI and TE methods, we considered the SWS values at 50 Hz in TE, as it was the central frequency of the excitation signal of the shaker/actuator.

Each measurement (from TE and SSI) was repeated 3 times by repositioning the probe each time, and with two different operators (ES and SC). It was thus possible to calculate intra- and inter-operator reproducibility.

Statistical analysis

Categorical data are presented as numbers and percentages (n (%)), and continuous data as means with their standard deviations. All comparisons used the Mann–Whitney U-test. To assess intra- and inter-observer reproducibility, we calculated intraclass correlation coefficients (ICC). Bland-Altman plots with 95% intervals of agreement were generated for SWS and YM.

Differences were considered significant for *P*-values <0.05. R 3.3.2 software was used to perform the analyses.

Results

Measured with the SSI method, the mean YM value was 10.50 kPa +/- 1.73 in the central regions and 10.60 kPa +/- 2.17 in the peripheral regions (P = 0.791) (Table 2 and S1 Table). Measured with our new TE method, the corresponding YM values were 11.34 kPa +/- 4.49 in the central and 9.78 kPa +/-2.72 in the peripheral location (P = 0.579, and not significant for comparison between SSI and TE, P = 0.796 for the central and 0.384 for the peripheral regions).

The mean SWS values from SSI were 1.82 m/s +/- 0.15 (central) and 1.82 m/s +/- 0.18 (peripheral) (P = 0.684), and the corresponding values from TE were 1.86 m/s +/- 0.39 (central) and 1.75 m/s +/- 0.24 (peripheral) (P = 0.570). The SSI/TE comparisons were not significant either: P = 0.791 and 0.436 for the central and peripheral regions. The mean value for the n parameter calculated from TE was 1.15 +/- 0.18 in the central and 1.25 +/- 0.11 in the peripheral regions (P = 0.069).

	Method and comparison	General	Central region	Peripheral region	Comparison central/peripheral: <i>P</i> value
E (kPa) Mean+/-standard deviation	SSI	10.57 +/- 1.53	10.50 +/- 1.73	10.60 +/- 2.17	0.791
	ТЕ	10.56 +/- 3.25	11.34 +/- 4.49	9.78 +/- 2.72	0.579
	P value	0.912	0.796	0.384	
SWS (m/s) 50 Hz Mean+/-standard	SSI	1.82 +/- 0.13	1.82 +/- 0.15	1.82 +/- 0.18	0.684
deviation	TE	1.80 +/- 0.28	1.86 +/- 0.39	1.75 +/- 0.24	0.570
	P value	0.912	0.791	0.436	
n Mean+/-standard deviation	TE	1.21 +/- 0.12	1.15 +/- 0.18	1.25 +/- 0.11	0.069

Table 2. Values of Young's modulus, shear wave speed at 50 Hz, and n among 10 normal placentas, ex vivo.

E (Young's modulus), SSI (supersonic shear imaging), SWS (shear wave speed), TE (transient elastography), n (exponent of the fractional rheological model) All comparisons were tested with the Mann–Whitney *U*-test

https://doi.org/10.1371/journal.pone.0194309.t002

Table 3 and S1 Table present the SWS values calculated by both methods (SSI/TE) and the values of n (TE) for each placenta.

For TE, reproducibility was good for the calculation of SWS, both for the same and different examiners (ICC = 0.68 (95% CI 0.50, 0.82), and 0.65 (95% CI 0.37, 0.85) respectively)(Table 4). This reproducibility of SWS was lower for SSI (0.54 (95% CI 0.09, 0.75) and -0.13 (95% CI -0.59, -0.35) respectively). Bland-Altman plots are shown in Fig 5.

YM and SWS values measured at a fixed frequency by SWE and TE were of the same order of magnitude for both regions (Table 2). Moreover, the value of the parameter n appeared to be independent of the YM and SWS values. In the peripheral regions of placentas n°1 and n°8 (Table 3), the SWS values calculated from TE were very similar: 1.87 m/s +/- 0.19 (placenta n° 1) and 1.86 m/s +/- 0.24 (placenta n°8), but the corresponding parameters n obtained from the fractional rheological model were quite different: 1.10 +/- 0.05 (placenta n°1) and 1.35 +/- 0.07(placenta n°8). The SWS (TE method) in the central regions of placentas n°1 and n°10, were also similar: 2.27 m/s +/- 0.47 (placenta n°1) and 2.27 m/s +/- 0.25 (placenta n°10), while their n values were 1.17 +/- 0.06 and 0.93 +/- 0.19 respectively. In these examples, a difference in the SWS value of a few hundredths corresponded to a difference of a few tenths for n. This difference in these orders of magnitude suggests that the parameter n constituted additional information about placental elasticity.

Table 3.	Values of the shear	wave speed from su	personic shear	imaging and	transient elastography.
----------	---------------------	--------------------	----------------	-------------	-------------------------

		Central region	Peripheral region			
Placenta	SWS SSI (m/s) +/- SD	SWS TE (m/s)+/- SD	n+/- SD	SWS SSI (m/s) +/- SD	SWS TE (m/s) +/- SD	n +/- SD
1	1.82+/- 0.10	2.27+/-0.47	1.17+/-0.06	1.76+/-0.09	1.87+/-0.19	1.10+/-0.05
2	1.86+/-0.16	2.26+/-0.05	1.09+/-0.07	1.83+/-0.23	2.21+/-0.04	1.25+/-0.02
3	1.63+/-0.02	2.10+/-0.08	1.06+/-0.08	1.60+/-0.30	2.00+/-0.12	1.18+/-0.05
4	1.79+/-0.18	1.76+/-0.27	1.08+/-0.02	1.89+/-0.09	1.49+/-0.04	1.36+/-0.04
5	2.04+/-0.30	1.32+/-0.19	1.15+/-0.04	1.70+/-0.09	1.60+/-0.37	1.38+/-0.14
6	1.58+/-0.41	2.17+/-0.21	1.25+/-0.06	1.90+/-0.48	1.80+/-0.04	1.32+/-0.10
7	1.99+/-0.35	1.60+/-0.11	1.52+/-0.08	1.83+/-0.37	1.55+/-0.05	1.28+/-0.13
8	1.90+/-0.09	1.49+/-0.07	1.31+/-0.03	1.70+/-0.16	1.86+/-0.24	1.35+/-0.07
9	1.72+/-0.19	1.40+/-0.13	0.96+/-0.39	1.86+/-0.22	1.46+/-0.05	1.08+/-0.22
10	1.98+/-0.24	2.27+/-0.25	0.93+/-0.19	2.26+/-0.03	1.66+/-0.18	1.25+/-0.09

SSI (Supersonic Shear Imaging), SWS (Shear Wave Speed), TE (Transient Elastography)

https://doi.org/10.1371/journal.pone.0194309.t003

Method: SSI or TE	E or SWS	Intraobserver variability		Interobse	erver variability
		95% limits	ICC (95% CI)	95% limits	ICC (95% CI)
SSI	E (kPa)	-5.37, -5.45	0.54 (0.07, 0.76)	-9.80, -7.16	-0.09 (-0.57, -0.42)
	SWS (m/s)	-0.48, -0.49	0.54 (0.09, 0.75)	-0.84, -0.62	-0.13 (-0.59, -0.35)
TE	E (kPa)	-7.51, -4.47	0.64 (0.48, -0.81)	-5.76, -6.81	0.66 (0.41, 0.82)
	SWS (m/s)	-0.59, -0.61	0.68 (0.50, 0.82)	-0.51, -0.60	0.65 (0.37, 0.85)
	Parameter n	-0.46, -0.44	0.39 (0.02, 0.80)	-0.35, -0.30	0.60 (0.42, -0.80)

Table 4. Reproducibility of Young's modulus and shear wave speed from supersonic shear imaging and transient elastography.

E (Young's modulus), SSI (supersonic shear imaging), SWS (shear wave speed), TE (transient elastography)

https://doi.org/10.1371/journal.pone.0194309.t004

Discussion

Interpretation of main findings

Our study is the first application of a 2D TE method to the placenta. This method is feasible and reproducible on delivered normal placentas. The elastic parameters calculated at 50 Hz were quite similar to those obtained by SWE. The small differences observed can be explained by the fact that TE values were calculated at 50 Hz, which probably did not correspond to the same frequency in SWE. Moreover our method provides information about the variation law of these parameters as a function of frequency. This information is given by the exponent parameter of the power law, called "parameter n". Values of n should be interpreted as a result independent of the SWS and the YM, but specific to a given tissue architecture. This quantitative value of n can be simply interpreted for solids: the more n tends to 0, the more elastic its behavior, and conversely, the more n deviates from 0, the more viscous its behavior.

Recently, Abeysekera *et al.* published a multifrequency analysis of SWS in placenta using a 3-D motorized probe connected to an Ultrasonics SonixTouch platform with a conventional B-mode ultrasound transmission sequence [36]. The SWAVE system applies a longitudinal vibration to the surface of the placenta using a 3cm diameter circular steel plate connected to a voice exciter. This system uses monochromatic harmonic excitation to generate shear waves like in Magnetic Resonance Elastography and five excitation frequencies at 60, 80, 90, 100 and 120Hz are sequentially emitted. Since the radiated shear wave is not spread in a large bandwidth like in TE, this method allows a good penetration of the shear wave in the placenta even at 120Hz where we are limited at 80Hz in our experiments. The disadvantage is to repeat several times the measurement for each frequency unlike our TE method where the duration of the measurement is 51ms.

Regardless of the method used, TE or SWE, the orders of magnitude of SWS and YM in our study were consistent with previously published data (Table 5). In addition, consistent with the literature, we found no significant difference between the central and peripheral regions of these placentas [20–22,29].

Clinical meaning

The use of placental elastography is based on the hypothesis that placental insufficiency modifies the elasticity of this organ. This is a credible hypothesis already suggested by studies (Table 5). Among this literature, several *ex vivo* studies [20,26,36] and *in vivo* studies [19,22,27, 32–35] compared normal and insufficient placentas in humans (either preeclampsia, IUGR or both).

Almost all of these studies found that YM or SWS was elevated in cases of placental insufficiency.

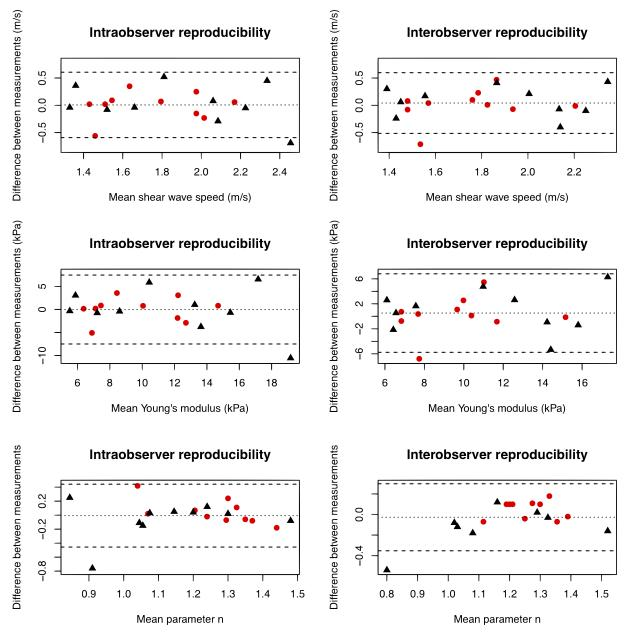

Fig 5. Intraobserver and interobserver variability of Young's modulus, shear wave speed, and parameter n values with 95% limits of agreement. Measurements in the central region of the placenta are represented by black triangles (\blacktriangle) and those in the peripheral region by red dots (\bullet).

https://doi.org/10.1371/journal.pone.0194309.g005

Most of the *in vivo* studies have investigated preeclampsia rather than IUGR (except Ohmaru *et al* [34] and Arioz Habibi *et al* [35]), whereas the *ex vivo* studies have tended to examine IUGR instead. On the whole, although these studies are fairly numerous, their sample sizes have been small and the levels of evidence generally very low.

Moreover, they have employed a diverse range of elastography techniques: strain elastography [19,26,30], ARFI [20,28,32–34], or SWE [21,22,25,27,29]. The orders of magnitude of the measurements sometimes differed from one study to another. For example, the mean YM in preeclampsia cases ranged from 7.01 kPa (range 3.79–13.3) [22] to 21 kPa (range 3–71) [27],

Table 5. Literature review of placental elastography.

Reference	Method	Placentas	Results	Histopathological evaluation	Safety data
Animal studies		·	·		·
Quarello E. <i>et al</i> , 2015 [23]	SWE	21 pregnant baboons. Second half of pregnancy.	Reproducibility study. Intra- and inter- observer ICC: (i) for single values, respectively 0.657 (95% CI 0.548 to 0.752) and 0.458 (95% CI 0.167 to 0.675); (ii) for mean values: 0.852 (95% CI 0.784 to 0.901) and 0.628 (95% CI 0.286 to 0.806).	Not reported	The offspring of these pregnancies were born without incident and the clinical follow-up was normal (10 months).
Quibel T. <i>et al</i> , 2015 [24]	SWE	18 Sprague Dawley rats. 217 feto- placental units. Ligation of the left uterine artery on embryonic day 17, ultrasound and elastography on embryonic day 19.	Mean YM+/-SD: Left horn 11.7 kPa +/- 1.5; Right horn 8.01 kPa +/- 3.8 ($P < 0.001$). Relation between placental elastography and fetal weight ($r = 0.42$; P < 0.001).	Yes	High rate of fetal mortality due to surgical ligation
Ex vivo studies		1	1	1	
Sugitani M. <i>et al</i> , 2013 [20]	ARFI	115 placentas (26–41 weeks gestation): 74 normal, 24 IUGR, 17 PIH.	Mean SWS values +/- SD. Normal: 1.31 m/s +/-0.35, IUGR: 1.94 m/s +/-0.74, PIH: 1.49 m/s +/-0.52.	Yes	No apparent histological damage to placental tissue
McAleavey S. A. <i>et al</i> , 2016 [25]	SWE	11 women: Uncomplicated term pregnancies. After cesarean deliveries, the placentas were placed in a plastic container with an open perfusion system (as a living placenta). Vasoactive substances employed.	SWS color images heterogeneous. Mean SWS: 1.92 m/s +/- standard error 0.05. After vasoconstrictor or vasodilator, heterogeneous and localized response.	No	Not reported
Durhan G. et al, 2017 [26]	SE	55 women:25 with IUGR (median gestational age: 38 weeks 2 days), 30 controls (median gestational age: 39 weeks 2 days).	Elasticity index (EI) and histopathological findings were compared between groups. Greater placental stiffness and more histopathological changes were observed in the IUGR group than in controls (P <0.05). Histopathological findings were associated with lower EI values, but no specific pattern of histologic abnormalities was identified except for villitis and delayed villous maturity.	Yes	Not applicable
Abeysekera J. M. et al, 2017 [<u>36]</u>	SWAVE	61 women. 37–41 weeks gestation. Clinically normal placentas. The elasticity and viscosity were estimated through rheological modeling.	SWS (\pm SD) at: 60 Hz: 1.23 m/s \pm 0.44; 80 Hz: 1.67 m/s \pm 0.76; 90 Hz: 1.74 m/ s \pm 0.72; 120 Hz: 1.80 m/s \pm 0.78. No difference between placentas with or without abnormalities.	Yes. Microscopic examination: 16 placentas had significant abnormalities.	Not reported
<i>In vivo</i> studies					
Cimsit C. <i>et al</i> , 2014 [19]	SE	144 women (20–23 weeks' gestation): 101 normal, 28 with preeclampsia, 15 with mild proteinuria or previous preeclampsia. Posterior-lying placentas excluded.	Elasticity ratio (mean, 95% CI): Normal: 0.9 (0.82–0.97); Preeclampsia: 1.56 (1.12–2.16); Proteinuria or previous preeclampsia: 0.72 (0.58–0.9). <i>P</i> <0.0001.	No	Not applicable
Cimsit C. <i>et al</i> , 2015 [22]	SWE	129 women (20–23 weeks' gestation): 101 normal, 28 with preeclampsia. Posterior-lying placentas excluded	Mean elastic modulus (range): Normal: 2.53 kPa (2.29–2.80); Preeclampsia: 7.01 kPa (3.79–13.3). No difference between the center or edge of the placenta.	No	Not reported

(Continued)

Table 5. (Continued)

Reference	Method	Placentas	Results	Histopathological evaluation	Safety data
Li W.J. et al, 2012 [21]	SWE	30 women. Normal pregnancies (28–41 weeks' gestation). Posterior-lying placentas excluded	Mean elastic modulus +/- SD: Placental edge (15 measurements per case, 30 cases): 7.60 kPa +/- 1.71; Central placenta: (15 measurements per case, 30 cases): 7.84 kPa +/- 1.68; Average for all measurements: 7.70 kPa +/- 1.61. No significant difference between the central placenta and the edge. No correlation with uterine or umbilical PI values.	Not reported	Not reported
Ohmaru T. <i>et al</i> , 2015 [<u>34</u>]	ARFI	199 women, 5 groups: 143 normal, 21 with IUGR, 15 with PIH, 13 with collagen disease	The correlation between SWS and gestational weeks was not significant. Mean SWS +/- SD: Normal group: 0.98 m/s +/- 0.21; IUGR: 1.28 m/s +/- 0.39; PIH: 1.60 m/s +/-0.45. SWS was significantly higher for IUGR and PIH. SWS and the expression ratio of collagen fibers were significantly correlated.	Yes	Not reported
Kilic F. <i>et al</i> , 2015 [27]	SWE	50 women (second or third trimester): 23 with preeclampsia, 27 normal.	Median elastic modulus (range): Preeclampsia: 21 kPa (3–71); Normal: 4 kPa (1.5–14). $P < 0.001$. Cut-off value maximizing the accuracy of diagnosis: 7.35 kPa. AUC: 0.895 (95% CI 0.791– 0.998).	No	Not reported
Alan B. <i>et al</i> , 2016 [<u>28]</u>	ARFI	74 women (18–28 weeks): 40 structural anomalies (thickened nuchal translucency, short femur, short humerus, pyelectasis, hyperechoic bowel, echogenic intracardiac focus, choroid plexus cyst, heart defects, omphalocele, ventriculomegaly, and limb abnormalities) or non-structural findings, 34 normal.	Mean SWS +/- SD: Study group: 1.89 m/s +/- 0.7; Control group: 1.59 m/ +/- 0.5. <i>P</i> = 0.04.	No	Not reported
Yuksel M.A. et al, 2016 [29]	SWE	76 women (mean gestational age at SWE: 30.5 weeks' gestation): 33 with gestational diabetes mellitus (GDM), 43 healthy pregnant women.	Mean YM+/-SD. Mean elasticity values of both the central and peripheral parts of the placentas were significantly higher in women with GDM (<i>P</i> <0.001): Central part: 10.63 kPa +/- 5.97 for women with GDM vs 5.47 kPa +/- 1.74 for control cases. Peripheral part: 10.67 kPa +/- 7.41 for GDM vs 5.23 kPa +/- 1.31 for control cases. The mean elasticity values did not differ between the central and peripheral placentas in either group (<i>P</i> >0.05).	No	Not reported
Albayrak E. et al, 2016 [30]	SE	70 women (second trimester). This study investigated the ability of the placental strain ratio to predict spontaneous preterm birth (sPTB). Mean gestational age at the time of the procedure: 22.51 weeks' gestation. sPTB group: 10 women, term birth group: 60 women.	Calculation of muscle-to-placenta strain ratio (MPSR) and fat-to-placenta strain ratio (FPSR). Gestational age at birth was slightly negatively correlated with MPSR (r = -0.300, <i>P</i> = 0.012) and moderately negatively correlated with FPSR (r = -0.513, <i>P</i> <0.001). The multivariate linear regression analysis showed that the FPSR (β = 0.609, <i>P</i> = 0.002) was a significant predictor of sPTB.	No	Not applicable

(Continued)

Table 5. (Continued)

Reference	Method	Placentas	Results	Histopathological evaluation	Safety data
Wu S. <i>et al</i> , 2016 [<u>31</u>]	ARFI	50 healthy pregnant women during the second trimester. 50 healthy pregnant women during the third trimester.	Mean SWS +/- SD: 0.983 m/s +/-0.260. Minimum SWS: 0.63 m/s. Maximum SWS: 1.84 m/s. No significant difference in SWS between the second and third trimesters (0.978 m/s +/-0.255 vs 0.987 m/s +/-0.266, P = 0.711).	No	Not reported
Alan B. <i>et al</i> , 2016 [<u>32</u>]	ARFI	86 women: 42 with preeclampsia, 44 controls.	Mean SWS (IQR): Preeclampsia group: 1.39 m/s (1.32–1.53); Control group: 1.07 m/s (1.00–1.14). $P < 0.001$. Mean SWS (IQR) among women with preeclampsia: Mild preeclampsia (n = 26): 1.34 m/s (1.31–1.39); Severe preeclampsia (n = 16): 1.56 m/s (1.53– 1.59).	No	Not reported
Karaman E. et al, 2016 [33]	ARFI	107 women: 38 healthy control subjects, 34 with gestational hypertension, 35 with preeclampsia.	Mean SWS (+/-SD): Controls: 0.91 m/s +/- 0.20; Gestational hypertension:1.27 m/s +/- 0.36; Preeclampsia: 1.93 m/s +/- 0.62. $P = 0.001$. SWS was higher in the preeclampsia group than in the other groups in all three regions of the placenta (fetal edge, maternal edge, central part of the placenta). $P = 0.01$.	No	No new data
Arioz Habibi H. <i>et al</i> , 2017 [35]	SWE	84 women: 42 IUGR, 42 controls.	Median YM (IQR): (i) IUGR central part: Maternal side: 28 kPa (16.8–35), Fetal side: 21.5 kPa (13.5–28.3); (ii) IUGR peripheral part: Maternal side: 22 kPa (13.8–31.3), Fetal side: 22.5 kPa (14.8–29.5); (iii) Control group central part: Maternal side: 6 kPa (4.38–7.45), Fetal side: 5 kPa (3.73–6.55); (iv) Control group peripheral part: Maternal side: 5.35kPa (4.78–6.28), Fetal side: 5.3 kPa (4–6.85).	No	Not reported

ARFI: acoustic radiation force impulse, GDM: gestational diabetes mellitus, IUGR: intrauterine growth restriction, AUC: area under the curve, PIH: pregnancy-induced hypertension, IQR: interquartile range, SD: standard deviation, SE: strain Elastography, sPTB: spontaneous preterm birth, SWE: shear wave elastography, SWS: shear wave speed.

https://doi.org/10.1371/journal.pone.0194309.t005

and the mean SWS value ranged from 1.34 m/s (IQR 1.31–1.39) [32] to 1.93 m/s (+/- SD 0.62) [33]. In normal placentas *in vivo*, mean YMs have varied from 2.53 kPa (range 2.29–2.80) [22] to 7.84 kPa (+/- SD 1.68) [21] and mean SWS from 0.91 m/s (+/- SD 0.20) [33] to 1.59 m/s (+/- SD 0.5) [28]. The values of SWS or YM found in our study are therefore slightly higher than those found in the literature, even in comparison with other *ex vivo* studies [20,25,26,36]. These heterogeneous results underline the need to improve tools for quantifying placental elasticity.

We can make some pathophysiological assumptions about changes in placental elasticity. The main interest of elastography does not lie in identifying localized placental lesions related to preeclampsia or IUGR. Conventional US can identify or at least call attention to suspicious lesions such as infarcts or hematomas. Furthermore, their absence does not exclude a diagnosis of placental insufficiency (whether preeclampsia or IUGR), and their presence is not pathognomonic of it [50,51]. These lesions are sometimes unrecognized when a large part of the placenta is hidden by the fetus, as in posterior locations. The identification of lesions that affect

the entire placenta is a more ambitious challenge, especially if these lesions are not visible on a standard US scan. Among the many abnormalities of the placental parenchyma that have been described, we do not know which ones might give rise to elasticity changes. However, the fractional rheological model that we used is known to be sensitive to a shape factor of the considered tissue [44]. We make the hypothesis that structural modifications of the placental parenchyma, whatever their type, have an impact on SWS dispersion. For example, trophoblastic fibrin deposits, calcifications, and changes in villi phenotype might be related to placental elasticity. Deposition of fibrinoid materials around the syncytium is often observed in case of preeclampsia or IUGR [17]. Furthermore, although an increased risk of adverse maternal and fetal outcomes in cases of preterm placental calcifications has not yet been proven, the studies suggesting such an association cannot be ignored [52]. According to the fetal hypoxia paradigm, fetal capillary morphology may differ in cases of preeclampsia and of IUGR, with and without severe Doppler abnormalities [11]. These changes in cotyledon microarchitecture are not currently accessible by conventional US exploration, but they could be interesting candidates for SWS dispersion analysis. The exponent parameter n of the power law has already been studied in several types of tissue, and different approaches have been used to model the dispersion of the shear modulus. Interesting results have been obtained in breast tumors [53] and liver tissue [54,55], with, for example, a multiparameter approach enabling the characterization of liver fibrosis and inflammation [54]. These results have served as a starting point for studying shear modulus dispersion in the placenta.

Strengths and limitations

The main strength of our study is to demonstrate the feasibility of placental exploration by TE and thus to pave the way of a new approach for biomechanical investigations of the placenta.

The weakness of this approach is the limited depth of exploration possible with TE—about 8 cm with our probe, although we note that other elastographic techniques are also subject to this depth constraint, and all the studies using SE or SWE have excluded posterior-lying placentas. Nonetheless, the literature suggests that there is no difference in elasticity between the central and peripheral regions of the placenta. In clinical situation in pregnant women, the posterior-lying placenta (46% of the cases in the Torricelli et al. cohort [56]) is more difficult to access, and anterior placenta seems to be a better candidate for the TE system that we have developed (S1 Appendix). But under certain conditions, it could be sometimes possible to access an edge of the posterior-lying placenta when the US probe is positioned very laterally on the abdomen (on the woman's lumbar or iliac region). For that reason, the question of placental heterogeneity remains important, and we did not find any differences between central and peripheral regions. In addition, ex vivo results should be interpreted with caution, as little is currently known about SWS variations as a function of placental vascularization. However, the only studies of delivered and non-perfused placentas found mean SWS values of 1.31 m/s [20], 1.23 m/s (60 Hz), 1.67 m/s (80 Hz), 1.74 m/s (90 Hz) and 1.80 m/s (120 Hz) [36]. These values are consistent with in vivo studies.

Folding the placenta in half could theoretically modify the elasticity of the latter, and SWAVE makes it possible to avoid this difficulty [36]. However, we did not observe any significant change in shear wave propagation at the interface between the two folded parts of the placenta.

Our study did not include a histopathological analysis of the placentas, as our main goal here was to determine the feasibility of this method as a first step. Moreover, routine anatomical analysis would not have made it possible to draw any further conclusions. In this type of study, it would be interesting to have more advanced analyses of the villous phenotypes, for example by morphometry, especially for comparison between normal and abnormal situations. The next step of this study is to compare the values of SWS, YM, and n in normal and abnormal placentas, first *ex vivo* and then *in vivo*.

Finally, our TE method using a vibrating plate is not suitable for clinical application to pregnant women. But this preliminary study enabled us to build a new device for *in vivo* examinations (S1 Appendix). With this new method the shear wave is followed in a different axis, and the question of folding the placenta no longer arises. For that reason, we have not continued these experiments on a larger sample of placentas. Our current experiments are applying our new device *in vivo*.

Conclusion

In this *ex vivo* study, our frequency approach (measurement by TE) provided a new quantitative parameter, the "exponent n" of the fractional rheological model for assessing placental elasticity, in addition to the standard parameters such as YM or SWS at a particular frequency. This parameter n is variable for any given value of SWS and should be considered to provide additional information about the placental tissue. In the perspective of clinical application, it will be necessary to evaluate the performance of this frequency analysis, comparing the values of n in normal and abnormal situations.

Supporting information

S1 Appendix. New device for 2-D transient elastography. (A) This system has been developed for clinical application *in vivo*. (B) 2-D transient elastography system applied to a homogeneous elasticity phantom. (C) *Ex vivo* measurement on placenta. (TIF)

S1 Table. Clinical features and data from ten placentas. (XLSX)

Acknowledgments

We thank Jean-Yves Tartu (UMR INSERM U930, University of Tours) for his assistance in the technical development of the system.

We also thank Emmanuel Nicolas (UMR INSERM U930, University of Tours) for his assistance in the experiments.

Author Contributions

Conceptualization: Emmanuel G. Simon, Samuel Callé, Jean-Pierre Remenieras.

Methodology: Emmanuel G. Simon, Samuel Callé, Jean-Pierre Remenieras.

Resources: Franck Perrotin.

Supervision: Samuel Callé, Jean-Pierre Remenieras.

Validation: Emmanuel G. Simon, Samuel Callé, Franck Perrotin, Jean-Pierre Remenieras.

Writing - original draft: Emmanuel G. Simon.

Writing – review & editing: Emmanuel G. Simon.

References

- Pavlov CS, Casazza G, Nikolova D, Tsochatzis E, Burroughs AK, Ivashkin VT, et al. Transient elastography for diagnosis of stages of hepatic fibrosis and cirrhosis in people with alcoholic liver disease. Cochrane Database Syst Rev. 2015; 1:CD010542. https://doi.org/10.1002/14651858.CD010542.pub2 PMID: 25612182
- Frulio N, Trillaud H. Ultrasound elastography in liver. Diagn Interv Imaging. 2013; 94: 515–534. https:// doi.org/10.1016/j.diii.2013.02.005 PMID: 23623211
- Barr RG, Nakashima K, Amy D, Cosgrove D, Farrokh A, Schafer F, et al. WFUMB guidelines and recommendations for clinical use of ultrasound elastography: Part 2: breast. Ultrasound Med Biol. 2015; 41:1148–1160. https://doi.org/10.1016/j.ultrasmedbio.2015.03.008 PMID: 25795620
- Grenier N, Gennisson J-L, Cornelis F, Le Bras Y, Couzi L. Renal ultrasound elastography. Diagn Interv Imaging. 2013; 94:545–550. https://doi.org/10.1016/j.diii.2013.02.003 PMID: 23567180
- Correas J-M, Tissier A-M, Khairoune A, Khoury G, Eiss D, Hélénon O. Ultrasound elastography of the prostate: state of the art. Diagn Interv Imaging. 2013; 94:551–560. https://doi.org/10.1016/j.diii.2013. 01.017 PMID: 23607924
- 6. Monpeyssen H, Tramalloni J, Poirée S, Hélénon O, Correas J-M. Elastography of the thyroid. Diagn Interv Imaging. 2013; 94:535–544. https://doi.org/10.1016/j.diii.2013.01.023 PMID: 23623210
- Dasgeb B, Morris MA, Mehregan D, Siegel EL. Quantified ultrasound elastography in the assessment of cutaneous carcinoma. Br J Radiol. 2015; 88:20150344. https://doi.org/10.1259/bjr.20150344 PMID: 26268142
- 8. Messas E, Pernot M, Couade M. Arterial wall elasticity: state of the art and future prospects. Diagn Interv Imaging. 2013; 94:561–569. https://doi.org/10.1016/j.diii.2013.01.025 PMID: 23619291
- 9. Di leva A, Grizzi F, Rognone E, Tse ZTH, Parittotokkaporn T, Rodriguez Y Baena F, et al. Magnetic resonance elastography: a general overview of its current and future applications in brain imaging. Neurosurg Rev. 2010; 33:137–145. https://doi.org/10.1007/s10143-010-0249-6 PMID: 20195674
- Kaufmann P, Mayhew TM, Charnock-Jones DS. Aspects of human fetoplacental vasculogenesis and angiogenesis. II. Changes during normal pregnancy. Placenta. 2004; 25:114–126. <u>https://doi.org/10.1016/j.placenta.2003.10.009 PMID: 14972444</u>
- Mayhew TM, Charnock-Jones DS, Kaufmann P. Aspects of human fetoplacental vasculogenesis and angiogenesis. III. Changes in complicated pregnancies. Placenta. 2004; 25:127–139. <u>https://doi.org/10.1016/j.placenta.2003.10.010</u> PMID: 14972445
- 12. Mayhew TM. Changes in fetal capillaries during preplacental hypoxia: growth, shape remodelling and villous capillarization in placentae from high-altitude pregnancies. Placenta. 2003; 24:191–198. PMID: 12566246
- Mayhew TM, Wijesekara J, Baker PN, Ong SS. Morphometric evidence that villous development and fetoplacental angiogenesis are compromised by intrauterine growth restriction but not by pre-eclampsia. Placenta. 2004; 25:829–833. https://doi.org/10.1016/j.placenta.2004.04.011 PMID: 15451198
- Macara L, Kingdom JC, Kaufmann P, Kohnen G, Hair J, More IA, et al. Structural analysis of placental terminal villi from growth-restricted pregnancies with abnormal umbilical artery Doppler waveforms. Placenta. 1996; 17:37–48. PMID: 8710812
- Kingdom J, Huppertz B, Seaward G, Kaufmann P. Development of the placental villous tree and its consequences for fetal growth. Eur J Obstet Gynecol Reprod Biol. 2000; 92(1):35–43. PMID: 10986432
- Scifres CM, Nelson DM. Intrauterine growth restriction, human placental development and trophoblast cell death. J Physiol. 2009; 587:3453–3458. https://doi.org/10.1113/jphysiol.2009.173252 PMID: 19451203
- 17. Roland CS, Hu J, Ren C-E, Chen H, Li J, Varvoutis MS, et al. Morphological changes of placental syncytium and their implications for the pathogenesis of preeclampsia. Cell Mol Life Sci. 2016; 73:365–376. https://doi.org/10.1007/s00018-015-2069-x PMID: 26496726
- McCarthy R, Orsi NM, Treanor D, Moran O, Vernooij M, Magee DR, et al. Three-dimensional digital reconstruction of human placental villus architecture in normal and complicated pregnancies. Eur J Obstet Gynecol Reprod Biol. 2016; 197:130–135. https://doi.org/10.1016/j.ejogrb.2015.12.015 PMID: 26745392
- Cimsit C, Yoldemir T, Akpinar IN. Strain elastography in placental dysfunction: placental elasticity differences in normal and preeclamptic pregnancies in the second trimester. Arch Gynecol Obstet. 2015; 291:81–87.
- Sugitani M, Fujita Y, Yumoto Y, Fukushima K, Takeuchi T, Shimokawa M, et al. A new method for measurement of placental elasticity: acoustic radiation force impulse imaging. Placenta. 2013; 34:1009–1013. https://doi.org/10.1016/j.placenta.2013.08.014 PMID: 24075540

- Li WJ, Wei ZT, Yan RL, Zhang YL. Detection of placenta elasticity modulus by quantitative real-time shear wave imaging. Clin Exp Obstet Gynecol. 2012; 39:470–473. PMID: 23444746
- 22. Cimsit C, Yoldemir T, Akpinar IN. Shear wave elastography in placental dysfunction: comparison of elasticity values in normal and preeclamptic pregnancies in the second trimester. J Ultrasound Med. 2015; 34:151–159. https://doi.org/10.7863/ultra.34.1.151 PMID: 25542951
- Quarello E, Lacoste R, Mancini J, Melot-Dusseau S, Gorincour G. [Shear waves elastography of the placenta in pregnant baboon.]. Gynecol Obstet Fertil. 2015; 43:200–204. <u>https://doi.org/10.1016/j. gyobfe.2015.01.004</u> PMID: 25724446
- Quibel T, Deloison B, Chammings F, Chalouhi GE, Siauve N, Alison M, et al. Placental elastography in a murine intrauterine growth restriction model. Prenat Diagn. 2015; 35:1106–1111. <u>https://doi.org/10.1002/pd.4654</u> PMID: 26193351
- McAleavey SA, Parker KJ, Ormachea J, Wood RW, Stodgell CJ, Katzman PJ, et al. Shear Wave Elastography in the Living, Perfused, Post-delivery Placenta. Ultrasound Med Biol. 2016; 42:1282–1288. https://doi.org/10.1016/j.ultrasmedbio.2016.01.009 PMID: 27006269
- 26. Durhan G, Ünverdi H, Deveci C, Büyükşireci M, Karakaya J, Değirmenci T, et al. Placental Elasticity and Histopathological Findings in Normal and Intra-Uterine Growth Restriction Pregnancies Assessed with Strain Elastography in Ex Vivo Placenta. Ultrasound Med Biol. 2017; 43:111–118. https://doi.org/ 10.1016/j.ultrasmedbio.2016.08.037 PMID: 27742142
- Kılıç F, Kayadibi Y, Yüksel MA, Adaletli İ, Ustabaşıoğlu FE, Öncül M, et al. Shear wave elastography of placenta: in vivo quantitation of placental elasticity in preeclampsia. Diagn Interv Radiol Ank Turk. 2015; 21:202–207.
- Alan B, Göya C, Tunç S, Teke M, Hattapoğlu S. Assessment of Placental Stiffness Using Acoustic Radiation Force Impulse Elastography in Pregnant Women with Fetal Anomalies. Korean J Radiol. 2016; 17:218–223. https://doi.org/10.3348/kjr.2016.17.2.218 PMID: 26957906
- 29. Yuksel MA, Kilic F, Kayadibi Y, Alici Davutoglu E, Imamoglu M, Bakan S, et al. Shear wave elastography of the placenta in patients with gestational diabetes mellitus. J Obstet Gynaecol. 2016; 36:585–588. https://doi.org/10.3109/01443615.2015.1110120 PMID: 27012734
- Albayrak E, Dogru HY, Ozmen Z, Altunkas A, Kalayci TO, Inci MF, et al. Is evaluation of placenta with real-time sonoelastography during the second trimester of pregnancy an effective method for the assessment of spontaneous preterm birth risk? Clin Imaging. 2016; 40:926–930. <u>https://doi.org/10. 1016/j.clinimag.2016.04.006</u> PMID: 27183142
- Wu S, Nan R, Li Y, Cui X, Liang X, Zhao Y. Measurement of elasticity of normal placenta using the Virtual Touch quantification technique. Ultrason Seoul Korea. 2016; 35:253–257.
- 32. Alan B, Tunç S, Agacayak E, Bilici A. Diagnosis of pre-eclampsia and assessment of severity through examination of the placenta with acoustic radiation force impulse elastography. Int J Gynaecol Obstet Off Organ Int Fed Gynaecol Obstet. 2016; 135:43–46.
- Karaman E, Arslan H, Çetin O, Şahin HG, Bora A, Yavuz A, et al. Comparison of placental elasticity in normal and pre-eclamptic pregnant women by acoustic radiation force impulse elastosonography. J Obstet Gynaecol Res. 2016; 42:1464–1470. https://doi.org/10.1111/jog.13078 PMID: 27460858
- Ohmaru T, Fujita Y, Sugitani M, Shimokawa M, Fukushima K, Kato K. Placental elasticity evaluation using virtual touch tissue quantification during pregnancy. Placenta. 2015; 36:915–920. <u>https://doi.org/ 10.1016/j.placenta.2015.06.008</u> PMID: 26149518
- Arioz Habibi H, Alici Davutoglu E, Kandemirli SG, Aslan M, Ozel A, Kalyoncu Ucar A, et al. In vivo assessment of placental elasticity in intrauterine growth restriction by shear-wave elastography. Eur J Radiol. 2017; 97:16–20. https://doi.org/10.1016/j.ejrad.2017.10.007 PMID: 29153362
- Abeysekera JM, Ma M, Pesteie M, Terry J, Pugash D, Hutcheon JA, et al. SWAVE Imaging of Placental Elasticity and Viscosity: Proof of Concept. Ultrasound Med Biol. 2017; 43(6):1112–1124. <u>https://doi.org/ 10.1016/j.ultrasmedbio.2017.01.014</u> PMID: 28392000
- 37. Gennisson J-L, Deffieux T, Fink M, Tanter M. Ultrasound elastography: principles and techniques. Diagn Interv Imaging. 2013; 94:487–495. https://doi.org/10.1016/j.diii.2013.01.022 PMID: 23619292
- Fink M. Elastography: A new modality of ultrasound imaging. Diagn Interv Imaging. 2013; 94:485. https://doi.org/10.1016/j.diii.2013.02.007 PMID: 23562136
- Bamber J, Cosgrove D, Dietrich CF, Fromageau J, Bojunga J, Calliada F, et al. EFSUMB guidelines and recommendations on the clinical use of ultrasound elastography. Part 1: Basic principles and technology. Ultraschall Med. 2013; 34:169–184. https://doi.org/10.1055/s-0033-1335205 PMID: 23558397
- Shiina T, Nightingale KR, Palmeri ML, Hall TJ, Bamber JC, Barr RG, et al. WFUMB guidelines and recommendations for clinical use of ultrasound elastography: Part 1: basic principles and terminology. Ultrasound Med Biol. 2015; 41:1126–1147. <u>https://doi.org/10.1016/j.ultrasmedbio.2015.03.009</u> PMID: 25805059

- Simon EG, Callé S. Safety of elastography applied to the placenta: Be careful with ultrasound radiation force. J Obstet Gynaecol Res. 2017; 43(9):1509. https://doi.org/10.1111/jog.13383 PMID: 28708328
- Quarello E, Lacoste R, Mancini J, Melot-Dusseau S, Gorincour G. Feasibility and reproducibility of ShearWave(TM) elastography of fetal baboon organs. Prenat Diagn. 2015; 35:1112–1116. https://doi. org/10.1002/pd.4655 PMID: 26194174
- Lupsor-Platon M, Badea R. Noninvasive assessment of alcoholic liver disease using unidimensional transient elastography (Fibroscan(®)). World J Gastroenterol. 2015; 21:11914–11923. https://doi.org/ 10.3748/wjg.v21.i42.11914 PMID: 26576080
- Holm S, Sinkus R. A unifying fractional wave equation for compressional and shear waves. J Acoust Soc Am. 2010; 127:542–559. https://doi.org/10.1121/1.3268508 PMID: 20058999
- 45. Catheline S, Gennisson JL, Delon G, Fink M, Sinkus R, Abouelkaram S, et al. Measuring of viscoelastic properties of homogeneous soft solid using transient elastography: an inverse problem approach. J Acoust Soc Am. 2004; 116:3734–3741. PMID: 15658723
- 46. Nicolas E, Callé S, Nicolle S, Mitton D, Remenieras JP. Biomechanical characterization of ex vivo human brain using ultrasound shear wave spectroscopy. Ultrasonics. 2017 4; 84:119–125. https://doi. org/10.1016/j.ultras.2017.10.009 PMID: 29112910
- 47. Hoeks AP, Brands PJ, Arts TG, Reneman RS. Subsample volume processing of Doppler ultrasound signals. Ultrasound Med Biol. 1994; 20(9):953–965. PMID: 7886854
- Kasai C, Namekawa K, Koyano A, Omoto R. Real-Time Two-Dimensional Blood Flow Imaging Using an Autocorrelation Technique. IEEE Transactions on Sonics and Ultrasonics. 1985; 32(3):458–454.
- 49. Nicolle S, Vezin P, Palierne J-F. A strain-hardening bi-power law for the nonlinear behaviour of biological soft tissues. J Biomech. 2010; 43:927–932. https://doi.org/10.1016/j.jbiomech.2009.11.002 PMID: 19954778
- Falco ML, Sivanathan J, Laoreti A, Thilaganathan B, Khalil A. Placental histopathology associated with pre-eclampsia: systematic review and meta-analysis. Ultrasound Obstet Gynecol. 2017; 50(3):295– 301. https://doi.org/10.1002/uog.17494 PMID: 28436167
- Vedmedovska N, Rezeberga D, Teibe U, Melderis I, Donders GG. Placental pathology in fetal growth restriction. Eur J Obstet Gynecol Reprod Biol. 2011; 155(1):36–40. <u>https://doi.org/10.1016/j.ejogrb.</u> 2010.11.017 PMID: 21183268
- Mastrolia SA, Weintraub AY, Sciaky-Tamir Y, Tirosh D, Loverro G, Hershkovitz R. Placental calcifications: a clue for the identification of high-risk fetuses in the low-risk pregnant population? J Matern-Fetal Neonatal Med. 2016; 29:921–927. https://doi.org/10.3109/14767058.2015.1023709 PMID: 25777792
- Sinkus R, Siegmann K, Xydeas T, Tanter M, Claussen C, Fink M. MR elastography of breast lesions: understanding the solid/liquid duality can improve the specificity of contrast-enhanced MR mammography. Magn Reson Med. 2007; 58:1135–1144. https://doi.org/10.1002/mrm.21404 PMID: 17969009
- 54. Ronot M, Lambert SA, Wagner M, Garteiser P, Doblas S, Albuquerque M, et al. Viscoelastic parameters for quantifying liver fibrosis: three-dimensional multifrequency MR elastography study on thin liver rat slices. PLoS One. 2014; 9(4):e94679. https://doi.org/10.1371/journal.pone.0094679 PMID: 24722733
- Barry CT, Hah Z, Partin A, Mooney RA, Chuang KH, Augustine A, et al. Mouse liver dispersion for the diagnosis of early-stage Fatty liver disease: a 70-sample study. Ultrasound Med Biol. 2014; 40(4):704– 713. https://doi.org/10.1016/j.ultrasmedbio.2013.10.016 PMID: 24412179
- 56. Torricelli M, Vannuccini S, Moncini I, Cannoni A, Voltolini C, Conti N, et al. Anterior placental location influences onset and progress of labor and postpartum outcome. Placenta. 2015; 36(4):463–466. https://doi.org/10.1016/j.placenta.2014.12.018 PMID: 25573094