#### Check for updates

#### **OPEN ACCESS**

EDITED BY Pasquale Cianci, Azienda Sanitaria Localedella Provincia di Barletta Andri Trani (ASL BT), Italy

REVIEWED BY Abdullah Ozgur Yeniova, Tokat Gaziosmanpaşa University, Turkey Marina Minafra, Ospedale civile "Lorenzo Bonomo", Italy \*CORRESPONDENCE Jun Yu jyu41@jhmi.edu Qian Liu liuqncc@foxmail.com <sup>1</sup>These authors have contributed equally to this work SPECIALTY SECTION This acticle was subscribted to Cursion

This article was submitted to Surgical Oncology, a section of the journal Frontiers in Surgery

RECEIVED 20 June 2022 ACCEPTED 12 August 2022 PUBLISHED 31 August 2022

#### CITATION

Zhao W, Chen J, Xing H, Yu J and Liu Q (2022) Case report: Melanosis coli combined with colon cancer, causality or coincidence? Front. Surg. 9:973883. doi: 10.3389/fsurg.2022.973883

#### COPYRIGHT

© 2022 Zhao, Chen, Xing, Yu and Liu. This is an open-access article distributed under the terms of the Creative Commons Attribution License (CC BY). The use, distribution or reproduction in other forums is permitted, provided the original author(s) and the copyright owner(s) are credited and that the original publication in this journal is cited, in accordance with accepted academic practice. No use, distribution or reproduction is permitted which does not comply with these terms.

# Case report: Melanosis coli combined with colon cancer, causality or coincidence?

Wei Zhao<sup>1†</sup>, Jianan Chen<sup>1†</sup>, Hongbin Xing<sup>2</sup>, Jun Yu<sup>3\*</sup> and Qian Liu<sup>1\*</sup>

<sup>1</sup>Department of Colorectal Surgery, National Cancer Center/National Clinical Research Center for Cancer/Cancer Hospital, Chinese Academy of Medical Sciences and Peking Union Medical College, Beijing, China, <sup>2</sup>Department of General Surgery, Affiliated Cancer Hospital of Zhengzhou University, Henan Provincial Cancer Hospital, Zhengzhou, China, <sup>3</sup>Department of Surgery, the Johns Hopkins University School of Medicine, Baltimore, MD, United States

The habitual use of laxative containing anthraquinone glycosides is considered to be the main cause of melanosis coli (MC). In the past, most scholars considered MC to be a benign and reversible disease. However, new evidence has emerged that MC may increase the risk of colon cancer. Here, we report a case of a 48-year-old woman diagnosed with MC and colon cancer. Through a literature review of previous basic and clinical studies, we summarize existing evidence that reveals the possible association between MC and colon cancer. Although this case cannot establish causality between MC and colon cancer, a high level of clinical vigilance for occurrence of colon cancer in patients with MC should be maintained.

#### KEYWORDS

melanosis coli, colonic neoplasms, colonic polyps, colectomy, case report

### Introduction

The habitual use of laxative containing anthraquinone glycosides is considered to be the main cause of melanosis coli (MC) (1, 2). In the past, most scholars considered MC to be a benign and reversible disease (3). In recent years, however, new evidence has emerged that MC may increase the risk of colon cancer (4). Here, we report a case of MC combined with colon cancer. Through a literature review of previous basic and clinical studies, we summarize existing evidence that reveals the possible association between MC and colon cancer.

#### Case report

A 48-year-old Asian woman presented to the colorectal department with a 2-month history of abdominal pain and bloating. She had suffered from chronic constipation for the past 15 years and had taken rhubarb as needed (rhubarb is an herb, which is grown chiefly in China and can be used in folk medicine as a laxative). The patient and her first degree relatives had no history of malignant tumours. In addition, we found no clear known risk factors for colon cancer in this patient. Her colonoscopy revealed that her colon was diffusely filled with dark brown pigmentation in a snakeskin-like pattern

(Figure 1). In the ileocecal region, a circumferential irregular ulcerative mass was found (Figure 2). There were also two polypoid masses located in the descending colon (Supplementary Figures S1A,B). On colonoscopy, the patient was diagnosed with an ileocaecal tumour, descending colon polyps and MC. A biopsy of the ileocecal ulcerative lesions confirmed a moderately differentiated adenocarcinoma. Biopsy of the dark brown intestinal mucosa showed that there were different degrees of macrophage deposition in the lamina propria interstitial cells of the mucosa, but the epithelial cell layer was normal (Figure 3). Laboratory studies of the patient's blood revealed a CEA level of 45.57 ng per millilitre (reference range, 0.0-5.0), a CA19-9 level of 30.53 U per millilitre (reference range, 0.0-27.0) and a haemoglobin level of 90 g per litre (reference range, 110-150 g per litre). The diagnosis of ileocecal malignancy was clear, and a laparoscopic right hemicolectomy was performed on June 2nd, 2021. The operation time was 186 min, and the intraoperative blood loss was 20 ml. There were no blood transfusions intraoperative or intraoperative complications. The pathological diagnosis was a poorly differentiated adenocarcinoma of the ileocecal region; the pathological staging was pT3N0M0 (according to AJCC 8th TNM staging system); the histological grade of the tumour was G3; there was no vascular cancer thrombus or nerve invasion; the surgical margin was negative; the number of examined lymph nodes was 30, none of which was positive for cancer; there were no cancer nodules; immunohistochemistry revealed MLH1 (+), MSH2 (+), MSH6 (+), PMS2 (+), and BRAF (V600E) (-) of tumour cells, and the positive rate of Ki-67 expression was 40%. Genetic testing did not detect mutations in known inherited tumour genes. The patient had an uneventful recovery with no postoperative complications or secondary surgery, and the postoperative hospital stay was 7 days. Postoperative adjuvant chemotherapy with the CapeOx (capecitabine and oxaliplatin) regimen was administered for 3 months. At 3 months after surgery, a CT scan and colonoscopy revealed no signs of recurrence or metastasis, and the pigmentation of colonic mucosa was reduced. At 9 months after surgery, a telephone follow-up indicated that the patient was in good condition without any signs of tumour recurrence or metastasis, and the patient said, "After surgical

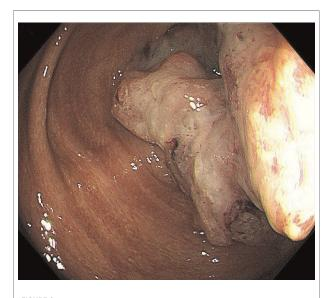

FIGURE 2 In the ileocecal region, a circumferential, irregular, ulcerative mass was found.

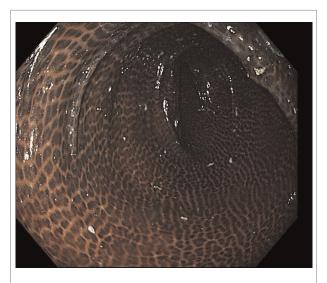

FIGURE 1

The colonoscopy revealed a colon that was diffusely filled with dark brown pigmentation in a snakeskin-like pattern.

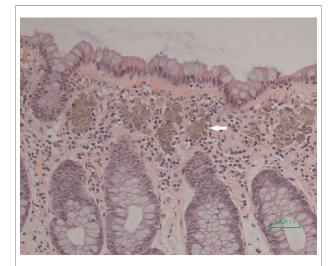

#### FIGURE 3

Biopsy of the dark brown intestinal mucosa showed that there were different degrees of macrophage deposition in the lamina propria interstitial cells of the colonic mucosa (white arrowhead), but the epithelial cell layer was normal.

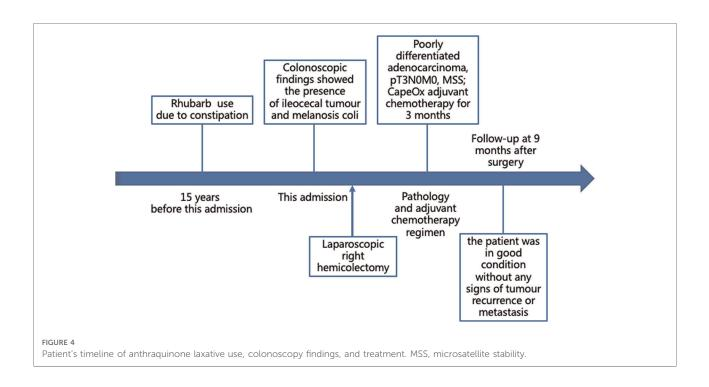

treatment, my abdominal pain and abdominal distention disappeared. On the doctor's advice, I regularly ate vegetables rich in fibre and fruits. My quality of life has improved." **Figure 4** indicates the clinical course of the patient.

#### Discussion

Although MC is known as a very rare condition, recent study reported a rate of 1.8% MC among approximately 350,000 cases (3). In 1830, Andral and Cruveilhier first reported melanosis of the large intestine and suggested that it was related to the deposition of lipofuscin in the lamina propria of the large intestine. It develops after a few months of taking anthraquinone laxative, including rhubarb and senna. Its pathogenesis is that anthraquinones directly damage colonic epithelial cells and induce apoptosis of colonic epithelial cells (5). After macrophages engulf the apoptotic cells, lipofuscin is produced by lysosomes, and then the lipofuscin migrates to the lamina propria of the intestinal mucosa, resulting in intestinal mucosal pigmentation (6).

Most scholars believe that MC is a benign and reversible noninflammatory intestinal mucosal lesion (3). As knowledge has progressed, it was found that patients with MC had a high adenoma detection rate, which may be related to the deep pigmented background of the intestinal mucosa in MC patients because this pigment increases the visibility of adenomas (7). However, there is ongoing debate about whether MC increases the risk of colon cancer (8–11). Van

Gorkon et al. (12) found that anthraquinone laxative can enhance cell proliferation activity, inhibit cell apoptosis, and may promote cell carcinogenesis. The European Food Safety Authority has reviewed the published scientific evidence on a possible link between the use of anthraquinone laxative and colon cancer and has confirmed that anthraquinone laxative should be considered genotoxic and carcinogenic (13). Some scholars have analysed the proteomic differences between colon melanosis tissues, colon cancer tissues, and normal colon mucosa by proteomic techniques, and some proteins related to colon cancer have been found in MC tissues (14, 15). In addition, prospective studies have shown a potential association between MC and cancer (16). It is therefore possible that a link may exist between MC and colon cancer. However, by far, there is still lack of convincing evidence to indicate that MC is related to colon cancer and further studies are required to clarify this point.

In our case, it is still unclear as to whether colon cancer is correlated with MC, or developed simply by coincidence. Although more cases and studies are required to support a causal relationship, it may be prudent to consider the alternative explanation that the patient coincidentally developed colon cancer of unknown cause and MC within 15 years of anthraquinone laxative use. This case should alert clinicians to possibility of colon cancer after the initial diagnosis of MC. For patients diagnosed with MC, scheduling regular clinical review should also be recommended. In addition, we recommended that anthraquinone laxatives be used only for treatment rather than for the prevention of constipation. Regular intake of vegetables rich in fibre and fruits can be considered for prevention on a regular, long-term basis. It is worth noting that the patient in this case anthraquinone laxative because of chronic constipation. However, some studies demonstrated no increase in prevalence of colorectal cancer in patients or individuals with constipation (17).

Although this case cannot establish causality between MC and colon cancer, a high level of clinical vigilance for occurrence of colon cancer in patients with MC should be maintained. More basic and clinical studies are needed to further explore the relationship between MC and colon cancer.

#### Data availability statement

The raw data supporting the conclusions of this article will be made available by the authors, without undue reservation.

## **Ethics statement**

Written informed consent was obtained from the individual(s) for the publication of any potentially identifiable images or data included in this article.

#### Author contributions

WZ, JC, and HX designed and wrote the paper. QL and JY reviewed and edited the manuscript. All authors contributed to the article and approved the submitted version.

## References

1. Cao Y, He Y, Wei C, Li J, Qu L, Zhang H, et al. Aquaporins alteration profiles revealed different actions of senna, sennosides, and sennoside a in diarrhea-rats. *Int J Mol Sci.* (2018) 19(10):3210. doi: 10.3390/ijms19103210

2. Nusko G, Schneider B, Schneider I, Wittekind C, Hahn EG. Anthranoid laxative use is not a risk factor for colorectal neoplasia: results of a prospective case control study. *Gut.* (2000) 46(5):651–5. doi: 10.1136/gut.46. 5.651

3. Wang S, Wang Z, Peng L, Zhang X, Li J, Yang Y, et al. Gender, age, and concomitant diseases of melanosis coli in China: a multicenter study of 6,090 cases. *PeerJ.* (2018) 6:e4483. doi: 10.7717/peerj.4483

 Lombardi N, Crescioli G, Maggini V, Bellezza R, Landi I, Bettiol A, et al. Anthraquinone laxative use and colorectal cancer: a systematic review and meta-analysis of observational studies. *Phytother Res.* (2022) 36(3):1093–102. doi: 10.1002/ptr.7373

5. Cheng Y, Zhang H, Qu L, He Y, Routledge MN, Yun Gong Y, et al. Identification of rhein as the metabolite responsible for toxicity of rhubarb anthraquinones. *Food Chem.* (2020) 331:127363. doi: 10.1016/j.foodchem. 2020.127363

# Funding

This work was supported in part by grants from the Medicine and Health Technology Innovation Project of the Chinese Academy of Medical Sciences (No. 2017-12M-1-006), the National Key Research and Development Program/Prevent and Control Research for Important Non-Communicable Diseases (No. 2019YFC1315705), and the Special Fund of China Cancer Research Foundation/Beijing Hope Marathon (No. LC2017L03).

# Conflict of interest

The authors declare that the research was conducted in the absence of any commercial or financial relationships that could be construed as a potential conflict of interest.

### Publisher's note

All claims expressed in this article are solely those of the authors and do not necessarily represent those of their affiliated organizations, or those of the publisher, the editors and the reviewers. Any product that may be evaluated in this article, or claim that may be made by its manufacturer, is not guaranteed or endorsed by the publisher.

## Supplementary material

The Supplementary Material for this article can be found online at: https://www.frontiersin.org/articles/10.3389/fsurg. 2022.973883/full#supplementary-material.

6. Byers RJ, Marsh P, Parkinson D, Haboubi NY. Melanosis coli is associated with an increase in colonic epithelial apoptosis and not with laxative use. *Histopathology*. (1997) 30(2):160–4. doi: 10.1046/j.1365-2559.1997.d01-574.x

8. Biernacka-Wawrzonek D, Stepka M, Tomaszewska A, Ehrmann-Josko A, Chojnowska N, Zemlak M, et al. Melanosis coli in patients with colon cancer. *Prz Gastroenterol.* (2017) 12(1):22–7. doi: 10.5114/pg.2016.64844

9. Cowley K, Jennings HW, Passarella M. Who turned out the lights? An impressive case of melanosis coli. *ACG Case Rep J.* (2015) 3(1):13–4. doi: 10. 14309/crj.2015.85

10. Hung CY, Shyung LR, Chen MJ. Pigmentation sparing on melanosis coli. *Gastroenterology*. (2012) 142(3):e10-1. doi: 10.1053/j.gastro. 2011.07.032

11. Kassim SA, Abbas M, Tang W, Wu S, Meng Q, Zhang C, et al. Retrospective study on melanosis coli as risk factor of colorectal neoplasm: a 3-year colonoscopic finding in Zhuhai Hospital, China. *Int J Colorectal Dis.* (2020) 35(2):213–22. doi: 10.1007/s00384-019-03435-7

<sup>7.</sup> Blackett JW, Rosenberg R, Mahadev S, Green PHR, Lebwohl B. Adenoma detection is increased in the setting of melanosis coli. *J Clin Gastroenterol.* (2018) 52(4):313–8. doi: 10.1097/MCG.000000000000756

12. van Gorkom BA, Karrenbeld A, van Der Sluis T, Koudstaal J, de Vries EG, Kleibeuker JH. Influence of a highly purified senna extract on colonic epithelium. *Digestion.* (2000) 61(2):113–20. doi: 10.1159/000007743

13. EFSA Panel on Food Additives and Nutrient Sources added to Food (ANS), Younes M, Aggett P, Aguilar F, Crebelli R, Filipic M, Frutos M, J, et al. Safety of hydroxyanthracene derivatives for use in food. *EFSA J.* (2018) 16(1):e05090. doi: 10.2903/j.efsa.2018.5090

14. Yuan S, Wang P, Zhou X, Xu J, Lu S, Chen Y, et al. Differential proteomics mass spectrometry of melanosis coli. *Am J Transl Res.* (2020) 12 (7):3133–48.

15. Zhou X, Wang P, Zhang YJ, Xu JJ, Zhang LM, Zhu L, et al. Comparative proteomic analysis of melanosis coli with colon cancer. *Oncol Rep.* (2016) 36 (6):3700–6. doi: 10.3892/or.2016.5178

16. Siegers CP, Hertzberg-Lottin von E, Otte M, Schneider B. Anthranoid laxative abuse-a risk for colorectal cancer? *Gut.* (1993) 34(8):1099–101. doi: 10. 1136/gut.34.8.1099

17. Power AM, Nicholas TJ, Alexander FC. Association between constipation and colorectal cancer: systematic review and meta-analysis of observational studies. *Am J Gastroenterol.* (2013) 108(6):894–903. doi: 10. 1038/ajg.2013.52