

Clinical & Translational Immunology 2020; e1201. doi: 10.1002/cti2.1201 www.wileyonlinelibrary.com/journal/cti

CASE REPORT

Standard treatment-refractory cytomegalovirus encephalitis unmasked by immune reconstitution inflammatory syndrome and successfully treated with virus-specific hyperimmune globulin

Natalia Maximova¹ , Annalisa Marcuzzi², Irene Del Rizzo³, Davide Zanon¹, Alessandra Maestro¹, Egidio Barbi^{1,3} & Roberto Sala⁴

¹Institute for Maternal and Child Health – IRCCS Burlo Garofolo, Trieste, Italy ²University of Ferrara, Ferrara, Italy ³University of Trieste, Trieste, Italy

⁴University of Parma, Parma, Italy

Correspondence

N Maximova, Bone Marrow Transplant Unit, Institute for Maternal and Child Health – IRCCS 'Burlo Garofolo', 34137 Trieste, Italy. E-mail: natalia.maximova@burlo.trieste.it

Received 18 May 2020; Revised 9 August and 23 September 2020; Accepted 2 October 2020

doi: 10.1002/cti2.1201

Clinical & Translational Immunology 2020; 9: e1201

Abstract

Objectives. Cytomegalovirus (CMV)-related encephalitis is a rare but potentially life-threatening complication of CMV infection in immunocompromised patients. The high mortality rate is associated with deficient immune system reconstitution after hematopoietic stem cell transplant (HSCT) and poor bioavailability of antiviral drugs in cerebrospinal fluid (CSF). CMV-related central nervous system (CNS) infection may occur with aspecific symptoms, without evidence of either blood viral load or magnetic resonance imaging (MRI) signs of encephalitis. Methods. Here, we describe a 10-year-old girl who underwent an allogeneic HSCT and subsequently developed CMV encephalitis. Because of the absence of CMV antigen in the blood, the diagnosis of encephalitis was proposed only after a delay, following the onset of immune reconstitution inflammatory syndrome (IRIS). Two months of combined dual antiviral therapy with ganciclovir and foscarnet proved ineffective against CMV and caused significant bone marrow and renal toxicity. To avoid further toxicity, the girl was given daily treatment with CMV-hyperimmune globulins alone. **Results.** After three weeks, the CSF viral load dropped significantly and was undetectable within three more weeks. In the meantime, the renal impairment resolved, and there was a complete bone marrow recovery. Conclusion. We suggest that this patient succeeded in achieving CMV CSF clearance with high dose of CMVhyperimmune globulin, given alone, because of the ability of immunoglobulins to penetrate the blood-brain barrier (BBB).

Keywords: cerebrospinal fluid CMV antibodies, CMV-hyperimmune globulin, cytomegalovirus (CMV)-related encephalitis, IL-6, immune reconstitution inflammatory syndrome (IRIS)

CASE REPORT

We present a 10-year-old girl who received allogeneic hematopoietic stem cell transplant (HSCT) for Philadelphia chromosome (Ph)-positive acute lymphoblastic leukaemia (ALL) and subsequently developed cytomegalovirus (CMV) encephalitis, successfully treated with CMVhyperimmune globulin (Figure 1).

The girl was diagnosed with ALL one year prior, and as a result of the positivity for the Ph chromosome, she underwent HSCT in first complete remission. The virological screening performed during the pre-transplant workup by quantitative polymerase chain reaction (PCR) showed CMV viral load а of 4.0×10^3 copies mm⁻³. The patient received antiviral treatment with ganciclovir, obtaining a complete virus clearance in а few davs.

Immediately before the HSCT, ganciclovir was replaced with valganciclovir.

body irradiation After total (TBI)-based myeloablative conditioning, the girl received 4.8×10^8 kg⁻¹ bone marrow total nuclear cells from the 10/10 HLA-matched, CMV-positive, unrelated donor. Graft-versus-host disease (GVHD) prophylaxis was performed with tacrolimus and mycophenolate mofetil. The patient received prophylaxis continuous antiviral with valganciclovir, except between days -1 and +20. Neutrophil and platelet engraftment were achieved at day +15 and day +22, respectively. The peripheral blood chimerism analysis at day +30 proved full donor chimerism, and the absence of BCR/ABL transcript in the bone marrow cells confirmed the complete molecular remission.

The patient could not start the maintenance treatment with tyrosine kinase inhibitors because

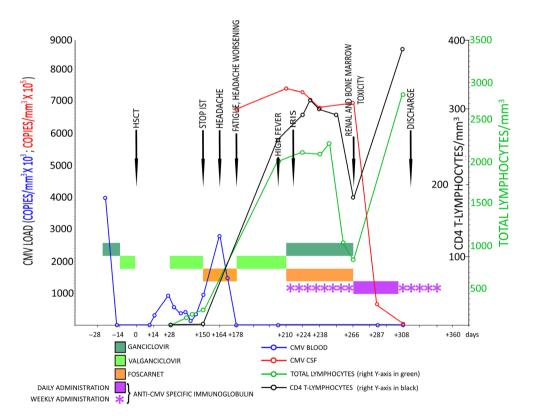

Figure 1. Lymphocyte count, cytomegalovirus (CMV) blood and cerebrospinal fluid (CSF) viral load, and the progression of symptoms and events over one year, in a 10-year-old girl who underwent allogeneic HSCT. Colour bars represent the timeline graph of antiviral treatments and their corresponding duration. After discontinuing the immune-suppressive regimen, the patient first experienced headaches with high blood CMV load, despite therapy with valganciclovir and foscarnet. Her symptoms then worsened until overt immune reconstitution inflammatory syndrome (IRIS) occurred, with high CSF CMV load, despite CMV clearance from the blood, together with an increase in lymphocyte count and severe bone marrow and renal toxicity. After the initiation of anti-CMV-specific immune globulins, the CSF viral load dropped rapidly, and symptoms improved. HSCT, hematopoietic stem cell transplantation; IST, immunosuppressive therapy; IRIS, immune reconstitution inflammatory syndrome; CMV, cytomegalovirus; CSF, cerebrospinal fluid.

of suboptimal graft function. She showed a marked lymphocyte depletion with a total lymphocyte count of 206 mm⁻³, CD3 4 mm⁻³, CD4 2 mm⁻³, CD8 1 mm⁻³ and CD19 4 mm⁻³ at day +150. For this reason, and because the loads of CMV, Epstein–Barr virus (EBV), human herpesvirus 6 (HHV-6) and BKV remained low, the immunosuppressive regimen was discontinued.

At day +164, she developed a persistent headache and high blood CMV, EBV, HHV6 and BKV virus loads were detected. Valganciclovir was shifted to foscarnet. Magnetic resonance imaging (MRI) of the brain did not show central nervous system (CNS) involvement.

Despite the rapid viral blood clearance, the headache worsened. and severe fatique developed. To rule out CNS disease relapse, at day +178, a lumbar puncture was performed. The cerebrospinal fluid (CSF) analysis revealed a lymphocytic pleocytosis (68 cells mm^{-3}), slightly elevated protein level (49 mg dL⁻¹) and normal glucose level (39 mg dL^{-1}), without evidence of blast cells (CD19⁺CD58⁺CD10⁺⁺) on flow cytometry. Tests for CSF toxoplasma, panfungal PCR and JC virus (JCV) were negative. The CSF specimen was stored at -80°C, pending some other diagnostic hypotheses, and the girl continued her outpatient antiviral treatment with valganciclovir.

At day +203, the patient presented with high fever and further worsening headache and fatigue. Lansky performance status decreased from 100% to 60%. A second MRI, serum C reactive protein (CRP) and all viral blood determinations were negative, while the total lymphocyte count increased to 2000 mm⁻³ with $> 600 \text{ CD3 mm}^{-3}$ and $> 200 \text{ CD4 mm}^{-3}$. At day +210, the girl was admitted because of fourth cranial nerve palsy with vertical diplopia and positive Bielschowsky test. A brain MRI showed multiple focal lesions with T1 hypointensity and diffusion hyperintensity without enhancement after contrasting medium administration. These findinas were suggestive of an immune reconstitution inflammatory syndrome (IRIS). Quantitative PCR on CSF for CMV, EBV, all herpesviruses, JCV, toxoplasma and panfungal PCR was performed and showed a very high CMV load $(7.3 \times 10^5 \text{ copies mm}^{-3})$, whereas the CMV PCR on blood was negative. A CMV PCR was also performed on the frozen CSF sample, collected at day +178. The viral load in this sample was also very high (6.8 \times 10⁵ copies mm⁻³). To detect why the clinical and radiological pictures were so different between the two episodes, despite the similar CSF viral loads in both specimens, CSF inflammatory cytokines concentrations were measured. IL-6 value was very high (96.07 pg mL) only in the CSF sample collected during the onset of neurological symptoms, suggesting a robust immune restoration and a likely CMV-induced IRIS.

The girl was started on a combined dual antiviral therapy with ganciclovir (10 mg kg⁻¹ day⁻¹), foscarnet (1800 mg kg⁻¹ day⁻¹) and weekly CMV-hyperimmune globulin (Cytotect CP, Biotest, Germany) infusions (200 U kg⁻¹ dose⁻¹). All the neurological symptoms began to improve right away. Unfortunately, the CSF viral load did not drop significantly after two, four and eight weeks of dual therapy. The possibility of a drug-resistant CMV strain was ruled out by the genotypic resistance test, which was aimed at detecting specific mutations in UL97 and UL54 genes.

At day +266, after two months of dual antiviral therapy, the girl developed severe renal impairment, neutropenia and thrombocytopenia. The CSF viral load was still very high, despite the complete clinical and radiological recovery. To avoid further renal and bone marrow toxicity, the dual antiviral therapy was suspended and Cytotect CP treatment alone was continued, at an increased frequency of 200 U kg^{-1} dose⁻¹ for five consecutive days every week. At day +287, the CSF viral load dropped to 900 copies mm^{-3} and was undetectable at day +308. In the meantime, the renal impairment resolved, and there was a complete bone marrow recovery. On discharge, the girl was in excellent clinical condition, and she continued the CMV-hyperimmune globulin prophylaxis once a week for two months as an outpatient. Five years out of HSCT, the girl remains in perfect health and has not experienced any further CMV reactivations. All data regarding blood and CSF viral loads are displayed in Table 1.

During the Cytotect CP treatment, we measured the CMV-IgG antibody levels in the blood and CSF of our patient. The CNS antibody levels were significantly higher than those in blood in all the comparison, we tests. For conducted а retrospective analysis based on plasma and CSF samples stored in our biobank. From our records, we identified 30 CMV-IgG-positive paediatric patients affected by haematologic malignancies who had undergone standard treatment protocols and for whom both plasma and CSF samples were

stored. None of these patients had CMV-related CNS involvement. All samples were obtained 3-5 months post-transplant. A minimum of three peripheral blood samples were collected for each patient. Except for the patient featured in this paper, there was only a single CSF sample for each of the patients. We divided selected patients into two comparable groups of 15 each. The patients in the first group had received prophylactic treatment with Cytotect CP (Cytotect group), while those in the second group had not (Control group). We performed serum and CSF CMV-IgG antibodies titre evaluation on the frozen samples. Comparing the titres of CMV-IgG antibody in blood and CSF, we found a statistically significant correlation in antibody concentration within each group, with an inverse correlation in the Cytotect group (P < 0.001 for the Cytotect group, P < 0.0001 for Control group). Comparing the titres of CMV-IgG antibody in blood and CSF across both groups, a positive correlation was found in blood antibody concentration, while CSF antibody concentration showed an inverse correlation (P < 0.0001 for both). Comparing the CMV-IgG antibodies blood/ CSF ratio, we found statistically significant differences in antibody concentrations between the two groups, with inverse correlation in the Cytotect group (P < 0.001 for Cytotect group, for Control *P* < 0.0001 group). Similarly, comparing blood and CSF CMV-IgG titres in both groups, the positive correlation was found in blood antibodies concentration, while CSF antibodies titre showed an inverse correlation (P < 0.0001 for both). The results are shown in Figure 2.

DIFFERENTIAL DIAGNOSIS

Early neurological complications of HCST, those that appear from the start of conditioning through the first month after transplant, may be a consequence of conditional regimen toxicity. CNS infections and haemorrhages durina prolonged aplasia, immunosuppressant-related neurotoxicity or proinflammatory state because of the release of cytokines.^{1–5} Late complications, occurring six months or more after HSCT, are more likely because of chronic GVHD, incomplete or aberrant regeneration of the immune system, secondary graft failure or recurrence of the primary disease.⁶ Complications occurring, as in our case, from two to six months from HSCT could have been because of some or all these conditions

In this patient, а conditioning-related complication was unlikely because of the lack of specific MRI features such as attenuation of the ventricular dilatation white matter, and intracerebral calcifications.⁷ Immunosuppressantrelated toxicity could be excluded because the onset of the symptoms began after the immunosuppressant treatment was discontinued. Cerebral toxoplasmosis and fungal brain abscess were ruled out because of negative microbiological and radiological assessments. Leukaemia relapse

Time of Sampling ^a	CMV		HHV-6		HSV1-2		EBV		VZV		JCV
	plasma	CSF	plasma	CSF	plasma	CSF	plasma	CSF	plasma	CSF	CSF
- 21	4000	NP	NEG	NP	NEG	NP	NEG	NP	NEG	NP	NP
- 14	NEG	NP	NP	NP	NP	NP	NP	NP	NP	NP	NP
+ 14	340	NP	NEG	NP	NEG	NP	NEG	NP	NP	NP	NP
+ 150	1010	NP	560	NP	NEG	NP	920	NP	NEG	NP	NP
+ 164	2980	NP	2210	NP	NEG	NP	5730	NP	NEG	NP	NP
+ 178	NEG	680000	1670	NEG	NEG	NEG	3220	NEG	NEG	NEG	NEG
+ 210	NEG	730000	NEG	NEG	NEG	NEG	NEG	NEG	NEG	NEG	NEG
+ 224	NEG	710000	NEG	NEG	NEG	NEG	NEG	NEG	NEG	NEG	NEG
+ 238	NEG	683000	NEG	NEG	NEG	NEG	NEG	NEG	NEG	NEG	NEG
+ 266	NEG	694000	NEG	NEG	NEG	NEG	NEG	NEG	NEG	NEG	NEG
+ 287	NEG	900	NEG	NEG	NEG	NEG	NEG	NEG	NEG	NEG	NEG
+ 308	NEG	NEG	NEG	NEG	NEG	NEG	NEG	NEG	NEG	NEG	NEG

Table 1. Timing from HSCT of detection and quantification of Herpes Family virus and JCV in plasma and CSF samples

CMV, cytomegalovirus; CSF, cerebrospinal fluid; EBV, Epstein–Barr virus; HHV-6, human herpesvirus 6; HSCT, hematopoietic stem cell transplantation; HSV, herpes simplex virus; JCV, JC virus; NEG, negative; NP, not performed; VZV, Varicella zoster virus. *Refers to days from HSCT.

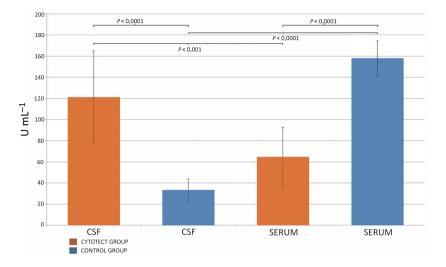

Figure 2. Serum and cerebrospinal fluid (CSF) cytomegalovirus (CMV)-lgG antibodies (Ab) titre evaluation in CMV-lgG-positive patients undergoing the Cytotect CP treatment (Cytotect group, n = 15) and those not so treated (Control group, n = 15). In the Cytotect group, the CSF CMV Ab levels were significantly higher than serum Ab levels (P < 0.001) and CSF Ab levels of the Control group (P < 0.0001). CMV serum and CSF Ab evaluations were performed in triplicates, and their results are shown as mean \pm SD. Statistical analysis was performed using the Mann-Whitney *U*-test.

was excluded by flow cytometry analysis, while a CNS-GVHD was highly unlikely because no other organs were involved.^{8–10}

Immune reconstitution inflammatory syndrome is a clinical entity related to the immune system's restoration, which follows immunosuppression allogeneic HSCT, presenting as the after unmasking of a clinically silent infection or as the worsening clinical manifestations of a pre-existing infection.¹¹ It should be ruled out in allogeneic HSCT recipients with neurological symptoms.¹² In our case, the development of CNS-IRIS allowed us diagnose a previously evolved CMV to encephalitis.

DISCUSSION

Cytomegalovirus-related encephalitis is a rare but potentially life-threatening complication of CMV infection in immunocompromised patients, including HIV-infected patients, solid organ transplant recipients and HSCT recipients. With the improvement in highly active antiretroviral therapy (HAART), it occurs less frequently in HIV, whereas allogeneic HSCT recipients remain at significant risk.¹³

Neurologic complications after HSCT have a detrimental impact on survival.¹⁴ The high mortality rates are associated with deficient

immune system reconstitution after HSCT and poor bioavailability of antiviral drugs in CSF.¹⁵ CMV-specific T lymphocytes are critical in protecting against severe CMV disease after allogeneic HSCT. Still, most patients are severely lymphocyte-depleted, since they receive either a T cell-depleted stem cell graft or antithymocyte globulin during conditioning. Lastly, HSCT recipients frequently have a history of CMV viremia treated with pre-emptive ganciclovir or foscarnet regimen, which may lead to the development of resistant strains.¹⁶

Cytomegalovirus-related CNS infection mav occur with aspecific symptoms, without evidence of either blood viral load or MRI signs of encephalitis. In the case of CMV infection, the difference between the viral load of blood compared with that of other tissues or body fluids is well recognized, particularly in gastrointestinal CMV disease.¹⁷ In addition, the absence of CMV in the blood of solid organ transplant recipients does not totally exclude CMV disease, because compartmentalized or localized CMV diseases have very low or transient periods of viraemia.¹⁸⁻ ²⁰ It is uncommon for encephalitis to present with a negative PCR test for blood CMV and in the absence of CNS disease symptoms.^{15,21} The absence of symptoms of CNS infection in this case is probably because of the lack of lymphocytes

and the state of profound anergy induced in the recipient. The virus cannot *per se* cause visible lesions without the host inflammatory response.²¹

It is plausible that the patient had an asymptomatic infection, clinically undetectable during the post-transplant phase of profound lymphopenia. With the subsequent reconstitution of her immune system, however, the immune response to the pathogen produced symptoms that unmasked the infection. This is a sequence of events well described in HIV-positive patients.^{22,23} The most common viral cause of IRIS is polyomavirus JC, but CMV can be a trigger.¹¹

The patient's symptoms, the high CSF viral load and the elevated levels of IL-6 in the CSF could all be consistent with enhanced permeability of the blood–brain barrier (BBB) because of inflammation, which would allow certain molecules to cross it in small amounts; this has been demonstrated in animal models.²⁴ BBB inflammation may also explain the initial rapid regression of symptoms at the start of antiviral therapy with ganciclovir and foscarnet, although they are known to have a poor BBB penetration.^{25,26} The subsequent restoration of BBB impermeability may explain why the CSF viral load subsequently remained almost unchanged despite the double antiviral therapy.

We suggest that high dosage CMV-hyperimmune globulin succeeded in achieving CMV clearance because of immunoglobulins' ability for BBB penetration. Murine models show that specific antibodies may cross the BBB in the context of a viral CNS infection and that specific anti-CMV antibodies may have a protective role in reducing viral lesions in brain tissue.²⁴ Furthermore, aseptic meningitis, an adverse effect of immunoglobulin treatment, may be because of a hypersensitivity reaction to the direct entry of a small quantity of immunoglobulin into the CNS compartment.^{27,28}

Blood immunoglobulins have to cross two different barriers to reach the CSF: the BBB and the blood–CSF barrier. A study reported that the concentration of injected humanized IgGs in rats decreased more slowly in the blood than in the CSF, showing that IgGs, once administered into the intra-cerebroventricular (ICV) space, are cleared by bulk flow, disappearing from CSF within 24 h with a half-life of 47.0 ± 6.49 min and a clearance of 29.0 ± 15.2 mL day⁻¹ kg⁻¹, comparable to the rate of inulin.²⁹

To prevent a reactivation of latent CMV infection, patients are treated with Cytotect CP, an immunoglobulin preparation from donor

plasma with a high antibody titre against CMV. It is well known that only a small fraction of injected immunoglobulins can cross the BBB, with a study reporting that $0.009 \pm 0.001\%$ and $0.0017 \pm 0.0005\%$ of systemically administered IgGs reached the cortex and hippocampus of animals after a single injection.³⁰

Although encephalitis is associated with an increase of BBB permeability, the diffusion of molecules follows the concentration gradient, and for that reason, we should not detect a concentration of IgGs in CSF greater than that found in plasma.

These data strongly support the view that when antibody levels are significantly higher in CSF than in plasma, it is not because of a decreased clearance from the CSF, but more likely because of an intrathecal production of new antibodies. While it is not surprising to find a very high IgG antibody titre (230 U mL⁻¹) in a patient suffering from a CMV encephalitis, it is interesting to note that patients who undergo prophylaxis with Cytotect CP also have a greater titre of anti-CMV-IgG in CSF than in plasma. After intravenous administration of anti-CMV-IgGs, the small amount of immunoglobulins that crosses the BBB is probably able to trigger the local production of anti-CMV-IgG. This offers confirmation of a protective role for intravenous immunoglobulins.

ACKNOWLEDGMENTS

This work was supported by an intramural grant from the Institute for Maternal and Child Health – IRCCS 'Burlo Garofolo', Trieste, Italy.

CONFLICT OF INTEREST

The authors have declared that no conflict of interest exists.

FUNDING

No specific funding was received.

AUTHOR CONTRIBUTIONS

Natalia Maximova: Conceptualization; Data curation; Writingoriginal draft. Annalisa Marcuzzi: Formal analysis; Investigation; Methodology. Irene Del Rizzo: Validation; Visualization; Writing-original draft. Davide Zanon: Resources; Supervision. Alessandra Maestro: Data curation; Investigation. Egidio Barbi: Project administration; Writingreview & editing. Roberto Sala: Supervision; Writing-review & editing.

REFERENCES

- 1. Zhang W, Egashira N, Masuda S. Recent topics on the mechanisms of immunosuppressive therapy-related neurotoxicities. *Int J Mol Sci* 2019; **20**: 3210.
- Wijdicks EF. Neurotoxicity of immunosuppressive drugs. Liver Transpl 2001; 7: 937–942.
- 3. Bechstein WO. Neurotoxicity of calcineurin inhibitors: Impact and clinical management. *Transpl Int* 2000; **13**: 313–326.
- 4. Dhar R, Human T. Central nervous system complications after transplantation. *Neurol Clin* 2011; 29: 943–972.
- 5. Carreras E, Diaz-Ricart M. The role of the endothelium in the short-term complications of hematopoietic SCT. *Bone Marrow Transplant* 2011; **46**: 1495–1502.
- Dulamea AO, Lupescu IG. Neurological complications of hematopoietic cell transplantation in children and adults. *Neural Regen Res* 2018; 13: 945–954.
- 7. Leiper AD. Late effects of total body irradiation. Arch Dis Child 1995; 72: 382–385.
- Pirotte M, Forte F, Lutteri L et al. Neuronal surface antibody-mediated encephalopathy as manifestation of chronic graft-versus-host disease after allogeneic hematopoietic stem cell transplantation. J Neuroimmunol 2018; 323: 115–118.
- 9. Openshaw H. Neurological manifestations of chronic graft versus host disease. In: Vogelsang GB, Pavletic SZ eds. *Chronic Graft versus Host Disease*. New York: Cambridge University Press, 2009: 243–251.
- Grauer O, Wolff D, Bertz H et al. Neurological manifestations of chronic graft versus-host disease after allogeneic hematopoietic stem cell transplantation: report from the consensus conference on clinical practice in chronic graft-versus-host disease. Brain 2010; 133: 2852–2865.
- 11. Martin-Blondel G, Delobel P, Blancher A *et al.* Pathogenesis of the immune reconstitution inflammatory syndrome affecting the central nervous system in patients infected with HIV. *Brain* 2011; **134**(Pt 4): 928–946.
- Airas L, Päivärinta M, Röyttä M et al. Central nervous system immune reconstitution inflammatory syndrome (IRIS) after hematopoietic SCT. *Bone Marrow Transplant* 2010; 45: 593–596.
- Baghban A, Malinis M. Ganciclovir and foscarnet dualtherapy for cytomegalovirus encephalitis: A case report and review of the literature. J Neurol Sci 2018; 388: 28–36.
- Gavriilaki M, Mainou M, Gavriilaki E et al. Neurologic complications after allogeneic transplantation: a metaanalysis. Ann Clin Transl Neurol 2019; 6: 2037–2047.
- Sarva H, Graber J, Remanan R, Rosenblum M, Omuro A. CMV encephalitis in BMT recipients. *Bone Marrow Transplant* 2012; 47: 318–320.
- 16. Reddy SM, Winston DJ, Territo MC *et al.* CMV central nervous system disease in stem-cell transplant recipients: An increasing complication of drug-resistant

CMV infection and protracted immunodeficiency. *Bone Marrow Transplant* 2010; **45**: 979–984.

- Paul M, Gupta E, Jain P et al. Diagnostic utility of quantitative cytomegalovirus DNA polymerase chain reaction in intestinal biopsies from patients with inflammatory bowel disease. J Lab Physicians 2018; 10: 38–43.
- Beam E, Razonable RR. Cytomegalovirus in solid organ transplantation: epidemiology, prevention, and treatment. *Curr Infect Dis Rep* 2012; 14: 633–641.
- Razonable RR, Humar A, AST Infectious Diseases Community of Practice. Cytomegalovirus in solid organ transplantation. *Am J Transplant* 2013; **13**(Suppl 4): 93–106.
- 20. Eid AJ, Razonable RR. New developments in the management of cytomegalovirus infection after solid organ transplantation. *Drugs* 2010; **70**: 965–981.
- Julin JE, van Burik JH, Krivit W et al. Ganciclovir-resistant cytomegalovirus encephalitis in a bone marrow transplant recipient. *Transpl Infect Dis* 2002; 4: 201–206.
- 22. Bowen L, Nath A, Smith B. CNS immune reconstitution inflammatory syndrome. *Handb Clin Neurol* 2018; **152**: 167–176.
- 23. Pruitt AA, Graus F, Rosenfeld MR. Neurological complications of transplantation: part I: hematopoietic cell transplantation. *Neurohospitalist* 2013; **3**: 24–38.
- 24. Sas A, Jones R, Tyor W. Intra-peritoneal injection of polyclonal anti-interferon alpha antibodies cross the blood brain barrier and neutralize interferon alpha. *Neurochem Res* 2008; **33**: 2281–2287.
- Reddy SM, Winston DJ, Territo MC et al. CMV central nervous system disease in stem-cell transplant recipients: an increasing complication of drug-resistant CMV infection and protracted immunodeficiency. Bone Marrow Transplant 2010; 45: 979–984.
- Wolf DG, Lurain NS, Zuckerman T et al. Emergence of late cytomegalovirus central nervous system disease in hematopoietic stem cell transplant recipients. Blood 2003; 101: 463–465.
- 27. Stiehm ER. Adverse effects of human immunoglobulin therapy. *Transfus Med Rev* 2013; **27**: 171–178.
- Cherin P, Marie I, Michallet M et al. Management of adverse events in the treatment of patients with immunoglobulin therapy: A review of evidence. Autoimmun Rev 2016; 15: 71–81.
- 29. Yuki N, Motohiro K, Kazuhisa O et al. Pharmacokinetics of an intracerebroventricularly administered antibody in rats. *MAbs* 2017; **9**: 1210–1215.
- St-Amour I, Paré I, Alata W et al. Brain bioavailability of human intravenous immunoglobulin and its transport through the murine blood-brain barrier. J Cereb Blood Flow Metab 2013; 33: 1983–1992.



This is an open access article under the terms of the Creative Commons Attribution License, which permits use, distribution and reproduction in any medium, provided the original work is properly cited.