

Contents lists available at ScienceDirect

# Trauma Case Reports



journal homepage: www.elsevier.com/locate/tcr

Case Report

# Locking compression plate fixation of periprosthetic distant humeral fracture after intramedullary nail for humeral shaft fracture: A case report

# Mei-Ren Zhang<sup>a,\*</sup>, Kui Zhao<sup>a,1</sup>, Jiang-Long Guo<sup>a</sup>, Hai-Yun Chen<sup>b</sup>

 <sup>a</sup> Guangzhou University of Traditional Chinese Medicine Second Affiliated Hospital, Guangdong Provincial Hospital of Traditional Chinese Medicine, Orthopedics Trauma Zhuhai Branch, Jingle Road Number 53, Xiangzhou District, Zhu Hai City, Guangdong Province 519015, China
<sup>b</sup> Guangzhou University of Traditional Chinese Medicine Second Affiliated Hospital, Guangdong Provincial Hospital of Traditional Chinese Medicine, Department of Orthopaedics, Dade Road Number 111, Yuexiu District, Guangzhou City, Guangdong Province 440100, China

#### ARTICLE INFO

Keywords: Periprosthetic distant humeral fracture Intramedullary nail Humeral shaft fracture

Periprosthetic distant humeral fracture after intramedullary nail for humeral shaft fracture is relatively rare in clinical practice. Only a few cases have been reported in literature [1,2]. It is extremely rare for a distal humerus fracture around the prosthesis due to reinjury only 3 weeks after intramedullary nailing. Also, the treatment of such case is very complex and challenging. Because it is always difficult to achieve satisfactory fixation with an intramedullary device, while minimizing soft tissue disruption. We hereby present a case of a periprosthetic distal humeral fracture (occurring below an intramedullary humeral nail inserted for fixation of a midshaft humeral shaft fracture) that was successfully managed using a locking compression plate with cerclage cables.

### **Case presentation**

A 47-year-old woman injured her left humerus due to a fall. Initial radiographs and CT revealed a transverse, angulated, midshaft of left humeral shaft fracture (2018 OTA 12A3) (Fig. 1a–b), and the patient underwent a close reduction and internal fixation with an intramedullary nail four days after injury. Excellent reductions were achieved according to post operation X-ray and CT (Fig. 1c–f). However, after the patient was discharged from hospital one week after the operation, the patient reinjured her left humerus with swelling and pain due to a fall from 0.8 meter high of window platform at home 3 weeks after the operation. She was then sent to the emergency department of our hospital immediately and initial radiographs revealed periprosthetic distal humeral fracture occurred below the intramedullary humeral nail while the humerus shaft fractures were well aligned without intramedullary nail loosening (Fig. 1g–i). She was readmitted and reoperated one week after the injury.

The patient was placed in a supine position under general anesthesia. The posterior-lateral of distal humerus approach was used. The distal locking screw was removed and radial nerve of posterior humerus was exposed and protected. Reduction forceps were used

\* Corresponding author.

Accepted 3 December 2021 Available online 8 December 2021 2352-6440/© 2021 Published by Elsevier Ltd. This is an open access article under the CC BY-NC-ND license (http://creativecommons.org/licenses/by-nc-nd/4.0/).

E-mail address: zhangmeiren@aliyun.com (M.-R. Zhang).

<sup>&</sup>lt;sup>1</sup> Co-first author.

https://doi.org/10.1016/j.tcr.2021.100565

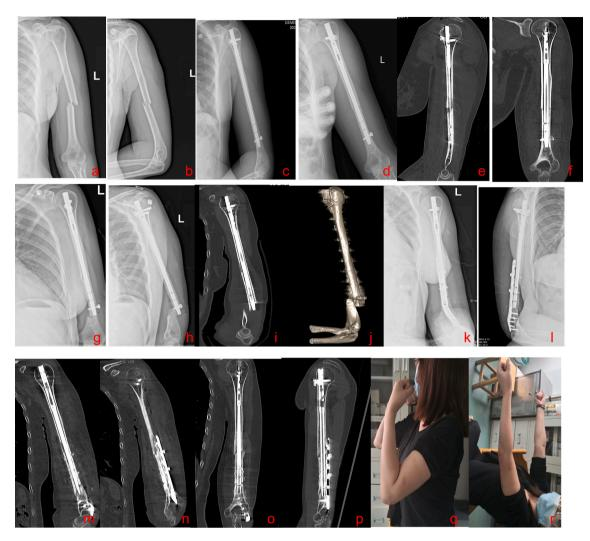

**Fig. 1.** Female 47 years old. Humeral shaft fracture of left side a–b. AP and lateral view X-ray of left humerus showed mid shaft of humeral fracture (OAT classification of 12A3). c–f. AP and lateral view X-ray and CT of left humerus first day after surgery showed excellent reduction and good alignment by intramedullary nail fixation. g–j. AP and lateral view X-ray and CT of reinjury left humerus three weeks after surgery showed periprosthetic distant humeral fracture. k–n. AP and lateral view X-ray and CT of left humerus first day after reoperation showed excellent reduction of periprosthetic distant humeral fracture.

o-p. CT of left humerus five months after reoperation showed union of periprosthetic distant humeral fracture. q-r. Outside view of patient five months after reoperation showed good motion of elbow joint.

to maintain reduction for the distal humeral fracture temporary. A six-hole distal humeral plate (LCP plating system, Depuy Synthes) was then chosen as a dynamic compression plate. After that, five locking screws were inserted into the distal humerus, while the proximal humeral of fracture were fixated by two unicortical locking screws and two cerclage cables. Good reduction and stable fixation of fracture were confirmed under direct vision. Postoperatively, a triangular towel was suspended on the forearm for 6 weeks, gradually restoring elbow function and allowing shoulder and elbow movement. CT showed bony union at 5 months after ORIF (Fig. 10–p). At the last follow-up on the end of 5 months postoperatively, the patient had no shoulder and elbow pain. The active elbow ranges of motion were an extending of 0°, flexion of 140° (Fig. 1r–s), pronation of 90°, supination of 90°. The active shoulder ranges of motion were an anterior elevation of 120, external rotation at the side of 50, and internal rotation to the 3rd lumbar vertebra. The numerical rating scale for pain was zero. The American Shoulder and Elbow Surgeons shoulder scores were 80 and she was able to perform all daily activities without assistance.

#### Discussion

Periprosthetic distal humeral fractures are uncommon injuries in clinical practice. There have been a number of reports in the literature on distal humeral fractures occurring near the humeral component of either a shoulder arthroplasty or an elbow

arthroplasty. Periprosthetic distant humeral fracture after intramedullary nail for humeral shaft fracture is relatively rare in clinical practice. Only a few cases have been reported in literature [1-3].

It is extremely rare for a distal humerus fracture around the prosthesis due to re-injury only 3 weeks after intramedullary nailing. As far as we know, there has been no report in the literature. Similar to our patient, the distal region of the intramedullary nail locking screw had an increased risk of fracture due to increased stress [3]. The treatment of such a case is very complex and challenging.

Firstly, Fractures of the distal humerus around prosthesis with intramedullary nailing are obviously displaced and difficult to reduce due to the mass effect of intramedullary nails. Secondly, for extremely unstable fractures, maintaining reduction with cast to this kind of short oblique fracture can also be complex and challenging. Even when unavoidable, prolonged immobilization can lead to stiff elbows and dysfunction. ORIF is a treatment option in the absence of evidence of intramedullary nail loosening.

ORIF is also a challenge in this situation. Both distal humeral and humeral shaft fractures require plate fixation after nail removal, which inevitably require extended incisions and extensive soft tissue dissection. And it would also lead to a nonunion or delayed union of humeral shaft fracture or even failure of operation that destroyed blood supply both inside and outside of humeral intramedullary.

It would limit the way of screw fixation on the proximal plate such as bicortical locking screws that cannot be fixed due to the mass effect of the nail and the thickness of the bone cortex. Therefore, it could only be done by cerclage cable or one cortical screw fixation which is inferior to bicortical locking screws concerning torsion load and axial compression load [4,5]. That is why we increased two cerclage cables after two unbicortical locking screw fixation in operation to avoid loose and failure of internal fixation. We removed the distant locking screw of the nail for the reason that it alleviates the distant humeral fracture and provides a better location of the plate. Primary humeral shaft fracture lines were confirmed under direct vision after removing the screw. Periprosthetic distant humeral fractures were found stable after fixation of a posterior lateral locking compression plate.

## Conclusion

The periprosthetic distant humeral fracture is rare in clinical practice but should be paid more attention to because of its special fracture site. We demonstrated how to manage these difficult fractures successfully through a posterior incision with the use of a single locking plate combination with unicortical locking screws and cables around the region overlapped with the humeral nail. Soft tissue management is paramount to maintain vascularity to the fracture region and maximize healing potentials.

#### **Consent informed**

Consent was obtained from the patient for publication of this case report and accompanying images.

### **Conflict of interests**

The authors declare that they have no conflict of interests.

#### References

- K.M. Sarraf, R. Singh, S.A. Corbett, Distal humeral plating of an intramedullary nail periprosthetic fracture using a miss-a-nail technique: a case report[J], Cases Journal 2 (5) (2009), 6704.
- [2] J.H. Shin, H.G. Chang, Y.W. Kim, N.K. Rhee, Y.B. Park, Y.K. Kim, Periprosthetic fracture after proximal humeral intramedullary nail, treated by functional bracing: a case report, J. Korean Fract. Soc. 24 (2) (2011) 185–190.
- [3] Hiren M. Divecha, A.J. Hans, Hans A.J. Marynissen, Distal Humeral Fixation of an Intramedullary Nail Periprosthetic Fracture, Case Rep. Orthop. 2013 (2013). Article ID 690906, 4 pages, https://doi.org/10.1155/2013/690906.
- [4] M. Lenz, S.M. Perren, B. Gueorguiev, D. Hontzsch, M. Windolf, Mechanical behavior of fixation components for periprosthetic fracture surgery, Clin. Biomech. 28 (2013) 988–993, https://doi.org/10.1016/j.clinbiomech.2013.09.005.
- [5] G. Canton, F. Fazzari, R. Fattori, C. Ratti, L. Murena, Post-operative periprosthetic humeral fractures after reverse shoulder arthroplasty: a review of the literature, Acta Biomed. 90 (supplement) (2019) 8–13. https://doi.org/10.23750/abm.v90i12-S.8974.