

Roxanna A. Irani, MD PhD¹ Kerry Holliman, MD² Michelle Debbink, MD PhD³ Lori Day, MD⁴ Krista Mehlhaff, DO⁵ Lisa Gill, MD⁶ Cara Heuser, MD MSCl⁷ Alisa Kachikis, MD MSc⁸ Kristine Strickland, MD⁹ Justin Tureson, DO¹⁰ Jessica Shank, MD¹¹ Rachel Pilliod, MD¹² Chitra Iyer, MD¹³ Christina S. Han, MD²

¹ Department of Obstetrics, Gynecology and Reproductive Sciences, Division of Maternal Fetal Medicine, University of California San Francisco, San Francisco, California

²Austin Maternal-Fetal Medicine, Austin, Texas

- ³Department of Obstetrics and Gynecology, Division of Maternal Fetal Medicine, University of Utah, Salt Lake City, Utah
- ⁴Obstetrix Medical Group, Beacon Memorial Hospital, Division of Maternal Fetal Medicine, South Bend, Indiana

⁵Department of Obstetrics and Gynecology, Division of Maternal Fetal Medicine, Walter Reed National Military Medical Center, Bethesda, Maryland

⁶ Department of Obstetrics, Gynecology, and Women's Health, Division of Maternal Fetal Medicine, University of Minnesota, Minneapolis, Minnesota

⁷ Department of Obstetrics and Gynecology, Division of Maternal Fetal Medicine, Intermountain Healthcare and University of Utah, Salt Lake City, Utah

AJP Rep 2022;12:e96-e107.

Francisco, CA, 94143 (e-mail: roxanna.irani@ucsf.edu). ⁸ Department of Obstetrics and Gynecology, Division of Maternal-Fetal Medicine, University of Washington, Seattle, Washington

of Obstetrics, Gynecology & Reproductive Sciences, University of California San Francisco, 550 16th Street, 7th floor, Box 0132, San

Address for correspondence Roxanna A. Irani, MD, PhD, Department

- ⁹ Prevea Health, Maternal Fetal Medicine, Green Bay, Wisconsin ¹⁰ Department of Obstetrics and Gynecology, Naval Readiness and Training Command, Twentynine Palms, Twentynine Palms, California
- ¹¹ Department of Obstetrics and Gynecology, Division of Gynecologic Oncology, Tulane University School of Medicine, New Orleans, Louisiana
- ¹²Department of Obstetrics and Gynecology, Oregon Health & Science University, Division of Maternal Fetal Medicine, Portland, Oregon
- ¹³Obstetrix Medical Group of Texas, Fort Worth, Texas

Abstract

Keywords

- antenatal complications
- multiple gestation
- twin pregnancy
- molar pregnancy
- gestational trophoblastic neoplasia
- maternal morbidity

Objective The objective of the study was to review the obstetric outcomes of complete hydatidiform molar pregnancies with a coexisting fetus (CHMCF), a rare clinical entity that is not well described.

Materials and Methods We performed a retrospective case series with pathologyconfirmed HMCF. The cases were collected via solicitation through a private maternalfetal medicine physician group on social media. Each contributing institution from across the United States (n = 9) obtained written informed consent from the patients directly, obtained institutional data transfer agreements as required, and transmitted the data using a Health Insurance Portability and Accountability Act of 1996 (HIPAA) compliant modality. Data collected included maternal, fetal/genetic, placental, and delivery characteristics. For descriptive analysis, continuous variables were reported as median with standard deviation and range.

Results Nine institutions contributed to the 14 cases collected. Nine (64%) cases of CHMCF were a product of assisted reproductive technology and one case was

received October 20, 2020 accepted after revision October 8, 2021 DOI https://doi.org/ 10.1055/a-1678-3563. ISSN 2157-6998. © 2022. The Author(s).

This is an open access article published by Thieme under the terms of the Creative Commons Attribution-NonDerivative-NonCommercial-License, permitting copying and reproduction so long as the original work is given appropriate credit. Contents may not be used for commercial purposes, or adapted, remixed, transformed or built upon. (https://creativecommons.org/ licenses/by-nc-nd/4.0/)

Thieme Medical Publishers, Inc., 333 Seventh Avenue, 18th Floor, New York, NY 10001, USA

trizygotic. The median gestational age at diagnosis was 12 weeks and 2 days (9 weeks–19 weeks and 4 days), and over half were diagnosed in the first trimester. The median human chorionic gonadotropin (hCG) at diagnosis was 355,494 mIU/mL (49,770–700,486 mIU/mL). Placental mass size universally enlarged over the surveil-lance period. When invasive testing was performed, insufficient sample or no growth was noted in 40% of the sampled cases. Antenatal complications occurred in all delivered patients, with postpartum hemorrhage (71%) and hypertensive disorders of pregnancy (29%) being the most frequent outcomes. Delivery outcomes were variable. Four patients developed gestational trophoblastic neoplasia.

Conclusion This series is the largest report of obstetric outcomes for CHMCF to date and highlights the need to counsel patients about the severe maternal and fetal complications in continuing pregnancies, including progression to gestational trophoblastic neoplastic disease.

Key Points

- CHMCF is a rare obstetric complication and may be associated with the use of assisted reproductive technology.
- Universally, patients with CHMCF who elected to manage expectantly developed antenatal complications.
- The risk of developing gestational trophoblastic neoplasia after CHMCF is high, and termination of the pregnancy did not decrease this risk.

Ultrasonographic evidence of an enlarged multicystic placenta with a normal-appearing fetus is an uncommon finding during routine surveillance of pregnancy. The differential diagnoses of these features include partial hydatidiform molar pregnancy with a coexisting fetus (HMCF) or complete HMCF (CHMCF), placental mesenchymal dysplasia (PMD), placental infarcts, chorioangioma, subchorionic hematoma, placental cysts, and placenta accreta spectrum (PAS) disorders. In the context of an otherwise normal-appearing fetus, the obstetrical course and postpartum follow-up of these conditions are vastly different (**-Table 1**).

In the case of a CHMCF, it is especially important to have an accurate diagnosis. This rare condition, affecting 20,000 to 100,000 pregnancies,^{1,2} is fraught with potential maternal complications, such as hemorrhage, preeclampsia, and preterm delivery of the viable coexisting fetus. Persistent gestational trophoblastic neoplasia (GTN) is also seen more frequently in CHMCF, when compared with a single complete mole, and termination of the pregnancy has not been shown to decrease this risk.^{1,3,4}

Although there have been large case series reported on CHMCF, they have focused mainly on outcomes as they relate to the GTN associated with this condition.^{1,3,4} In these reports, the use of artificial reproductive technology (ART) was either not reported or, when reported, did not account for a majority of cases (13%). An increased use of ART over the past several decades may affect the prevalence of CHMCF and so obstetricians should be cognizant of this condition and its associated ante-, intra-, and postpartum risks. When an isolated complete molar pregnancy is noted, evacuation of the premalignant molar tissue is recommended. However, in the case of a CHMCF, a woman may elect to be managed

expectantly to prolong the pregnancy. Here, we provide the first multicenter series of CHMCF reporting detailed accounts of the diagnosis, pregnancy outcomes, and postpartum follow-up, as well as a review of existing literature, to aid in the counseling of this at-risk cohort of pregnant women.

Materials and Methods

A retrospective analysis of women with CHMCF pregnancies was performed. The cases were collected via solicitation through a private maternal-fetal medicine physician group on social media. Each contributing institution from across the United States (n = 9) obtained written informed consent from the patient(s) directly, obtained institutional data transfer agreements as requested, and transmitted the data using a Health Insurance Portability and Accountability Act of 1996 (HIPAA) compliant modality.

Electronic records were reviewed and the following data were identified: maternal characteristics (age, gravidity, parity, prepregnancy body mass index, race, and prior maternal comorbidities); mode of conception; gestational age at diagnosis; human chorionic gonadotropin (hCG) at diagnosis; zygosity of the pregnancy; screening assessments (including laboratory and imaging); antenatal genetics (procedure type, results, and timing); and size of placental mass as measured by prenatal ultrasonography. Maternal complications including vaginal bleeding, hyperthyroidism, and hypertensive disorders of pregnancy were noted. The timing, mode, and indication for delivery, as well as the estimated blood loss or complications of delivery or procedure were recorded. Postnatal confirmation of genetics and **Table 1** Comparison of the clinical findings of placental mesenchymal dysplasia (PMD), complete hydatidiform mole (CHM), and partial hydatidiform mole (PHM)

	PMD	СНМ	РНМ
Ultrasound findings	Enlarged multicystic placenta wit Findings widely distributed, large	th anechoic regions ("moth-eaten" e edematous villi	appearance)
Fetus ¹⁸	 Can be unremarkable FGR (50%) IUFD or neonatal death (43%) Consider BWS findings: macroglossia, omphalocele, genitourinary abnormalities, overgrowth, polyhydramnios 	• Coexisting fetus can be unremarkable	• May be structurally abnor- mal triploid fetus ¹⁹
Pathology	 Enlarged stem villi with loose connective tissue and cisternlike formations Absent trophoblastic changes 	 Hydropic swelling of villi Diffuse trophoblastic hyperplasia Diffuse and marked trophoblastic atypia at the molar implantation site 	 Focal trophoblastic hyperplasia Marked variability in the size and degree of swelling, and cavitation of the villi Marked scalloping and prominent stromal trophoblastic inclusion in the villi Focal and mild trophoblastic atypia at molar implantation site
Associated maternal morbidities	None identified	• GTN • Preeclampsia • Choriocarcinoma	1. GTN 2. Preeclampsia 3. Choriocarcinoma
Cytogenetics	 Normal karyotype (89%) 46 XX (78%), 46 XY (22%) BWS: confirmed or suspected (23%)²⁰ 	 46 XX: haploid 23 X sperm duplicates its own chromo- somes^{21,22} 46 XY: ova penetrated by 2 sperm (dispermy), 46 XY²³ 	 Triploidy: extra haploid sperm⁴
Clinical presentation	No definitive clinical charac- teristics, but may be associat- ed with preterm labor, secondary to amniotic fluid abnormalities	 Vaginal bleeding Size greater than dates Theca lutein cysts Hyperemesis Preeclampsia Hyperthyroidism Pulmonary edema Respiratory distress 	 Commonly diagnosed after missed or incomplete abor- tion, based on pathology

Abbreviations: BWS, Beckwith–Wiedemann syndrome; CHM, complete hydatidiform mole; FGR, fetal growth restriction; GTN, gestational trophoblastic neoplasia; IUFD, intrauterine fetal demise; PHM, partial hydatidiform mole; PMD, placental mesenchymal dysplasia.

pathology, postpartum follow-up, including hCG trend and time to nadir, diagnosis of GTN, and subsequent treatments were identified.

Fetal and neonatal outcomes recorded included any structural anomalies noted prenatally, intrauterine fetal growth restriction, intrauterine or neonatal fetal demise, and neonatal birthweight.

Statistical Analysis

For descriptive analysis, continuous variables were reported as median with standard deviation and range. Categorical variables were reported as proportions.

Results

After solicitation via social media, nine institutions were able to obtain patient consent and contributed 14 cases in total.

Clinical characteristics of the patients are delineated in **-Table 2**.

Of the cases presented here, 64% were the product of ART: 29% ovulation induction alone, 21% ovulation induction with intrauterine insemination, and 14% in vitro fertilization. Only five cases (36%) were due to spontaneous conception. The median gestational age at diagnosis was 12 weeks and 2 days (9 weeks–19 weeks and 4 days), with 64% (n = 9) diagnosed in the first trimester and the remaining diagnosed by 20 weeks of gestation. Upon either diagnosis or suspicion of diagnosis, all patients were referred to a maternal-fetal medicine specialist, who was involved in the remainder of the pregnancy. The median hCG at diagnosis was 355,494 mlU/mL (49,770–700,486 mlU/mL). The largest dimension of the placental mass at the time of diagnosis varied, ranging from 3.5 to 12 cm. The size of the placental mass universally enlarged over the antenatal surveillance period. Antenatal

Case no.	Age (y)	G/P	Conception	BMI	Race/ethnicity	Comorbidities
1	30	2/1001	OI/GnTP/IUI	20.8	Caucasian	None
2	27	1/0	OI/CC	26.7	Caucasian	PCOS, seizure disorder on Lamictal
3	36	1/0	OI/CC/IUI	30.6	Caucasian	Lupus on Plaquenil
4	32	2/1001	Spontaneous	23.0	Caucasian	None
5	26	2/0010	Spontaneous	34.0	Caucasian/Asian	Anxiety, depression
6	29	2/1001	OI/GnTP	22.6	Caucasian	Chronic HTN
7	27	1/0	OI/CC	36.0	Caucasian	None
8	35	2/1001	Spontaneous	31.6	White	h/o Roux-en-Y, anemia, h/o gestational HTN
9	28	8/2052	OI/GnTP	28.2	White	Migraine, PCOS with infertility
10	28	3/1011	Spontaneous	19.4	Arab-American	h/o 2nd trimester IUFD (19 wk)
11	32	4/2012	Spontaneous	21.0	White	h/o bilateral PE, h/o 2nd trimester IUFD (16 wk)
12	38	2/1001	IVF	22.9	Asian	seizures on levetiracetam and lamotrigine
13	34	3/1011	COH/IUI	24.0	Caucasian	None
14	33	1/0	IVF	21.0	Asian	Asthma

Table 2 Patient characteristics and comorbidities

Abbreviations: BMI, body mass index; CC, clomiphene citrate; COH, controlled ovarian hyperstimulation; GnTP, gonadotropin; h/o, history of; HTN, hypertension; IUI, intrauterine insemination; IUFD, intrauterine fetal demise; IVF, in vitro fertilization; OI, ovulation induction; PCOS, polycystic ovarian syndrome; PE, pulmonary embolism.

genetic analysis was performed in 10 of the 14 cases. Insufficient sample or no growth of the sample from either amniocentesis (n=5) or chorionic villous sampling (CVS; n=5) was a common finding, occurring in 40% of cases sampled (n=4).

In the reported dizygotic CHMCF pregnancies, no malformations were identified. The one case of trizygotic CHMCF pregnancy had a complete mole, a coexisting structurally normal fetus, and a partial molar pregnancy with cystic hygroma and complex congenital heart defect.

Antenatal management and complications are described in **-Table 3**. Universally, patients with CHMCF experienced some form of antenatal complication, including vaginal bleeding (10; 71%), hypertensive disorder of pregnancy (4; 28.9%), pulmonary edema (1; 0.7%), and hyperthyroidism (1; 0.7%). Of the patients with vaginal bleeding, 4 of 10 (40%) required admission and/or transfusion. The case of hyperthyroidism required medical treatment with antithyroid medications and ultimately resulted in termination of pregnancy.

The majority of patients opted for expectant management (64.3%, n = 9), and the average GA at delivery was 28 weeks and 3 days (16 weeks and 6 days to 34 weeks and 5 days). One patient developed an early-onset HELLP-like syndrome at 16 weeks and 6 days, which prompted treatment with dilation and evacuation (D&E). Another patient experienced persistent vaginal bleeding throughout the pregnancy, resulting in preterm labor and vaginal delivery at 20 weeks and 2 days. A third patient developed hemorrhage and chorioamnionitis and was delivered at 17 weeks and 5 days. Two patients who opted for expectant management also had postpartum hemorrhage, with one of these requiring a hysterectomy due to bleeding after emergent delivery

at 24 weeks and 5 days. She subsequently required treatment for metastatic GTN (**- Table 3**).

None of the patients who opted for termination of pregnancy had complications from the procedure, including hemorrhage (**-Table 3**). One of the patients who underwent termination of pregnancy developed pulmonary edema at 20 weeks 0 days at the time of diagnosis.

GTN was diagnosed in 28.6% of patients (n = 4), with two (2/8; 25%) from the expectant management group and two (2/5; 40%) from the termination group. The two cases of GTN from the termination group were International Federation of Gynecology and Obstetrics (FIGO) stages 1 and 3, while the two cases from the expectant management were FIGO stages 3 and 4. All were treated with intravenous (IV) methotrexate. One patient also received leucovorin, and the patient with FIGO stage 4 disease also received IV dactinomycin. Two of these patients were also noted to have a nadir in their hCG levels by day 56 postdelivery/evacuation.

Discussion

In this series, we analyzed the patient characteristics, diagnosis, pregnancy complications, and resultant obstetric outcomes of 14 pregnancies complicated by CHMCF. Complete hydatidiform moles (CHM) are generally homozygous 46, XX and result from duplication of the haploid genome of a single sperm following fertilization of an ovum in which the maternal chromosomes are lost during meiosis, or due to postzygotic diploidization in a triploid conception.⁵ A multizygotic pregnancy consisting of a partial or complete HMCF is a rare complication of pregnancy, and the available cases series to date focus on GTN risk, instead of obstetrical risk.⁶ A multicystic placental mass on ultrasound imaging is

	Ireatment	IV MTX	None	None	IV MTX then IV dactinomycin	None	None	None	None	None	IV MTX and leucovorin
-	Subsequent Dx I	Metastatic GTN IN (FIGO stage 3) lung nodules	None	None	Metastatic GTN IN FIGO stage 4 ti d	None	None	None	None	None	Metastatic GTN IN FIGO stage 3 le
-	hCG trend	Plateau at 8 wk pp	Nadir by 12 wk PP	Nadir by 13 wk PP	Nadir by 8 wk PP, then increased	Nadir by 7 wk PP	Nadir by 4 wk PP	Not available	Nadir by 7 wk PP	Nadir by 10 wk PP	Nadir by 4 wk PP then elevated
:	Genetics prenatal	70 XXXY	None	T22	None	None	None	None	None	None	None
	EBL (mL)	1,000	300	200	2,500	125	250	1,000	1,500	350	250
:- (Delivery type	D&E	SVD	D&E	Emergent classi- cal CD	D&E	SVD	Classical CD	Urgent classical CD due to funic presentation	SVD	D&E
:	GA at delivery	16 wk and 6 d	20 wk and 2 d	13 wk and 3 d	24 wk and 5 d	21 wk and 1 d	34 wk and 5 d	34 wk and 2 d	32 wk and 2 d	28 wk and 3 d	15 wk
:	Complications	SAB of twin B at 14 wk HELLP at 16 wk	VB (admission) Anemia Preterm labor	VB Tachycardia Palpitations	VB Hyperthyroidism (admis- sion) Anemia/transfusion (2 U pRBC) PEC with severe features Hemorrhage with pas- sage of molar tissue Intraoperative transfu- sion (3 U pRBC) Hysterectomy due to postpartum hemorrhage	Pulmonary edema	SAB of twin A VB Superimposed PEC with severe features	VB GHTN	VB and anemia PTL Postpartum hemorrhage	VB PTL HTN Fever and tachycardia (unclear diagnosis)	Abnormal TFTs with pal- pitations (started methi- mazole)
-	Planned management	Expectant (initially declined termination) Serial growth ultrasounds Termination when HELLP	Expectant (declined ter- mination) Serial growth ultrasounds	Expectant	Expectant (declined termination)	Desired termination	Expectant Serial laboratories Serial growth ultrasounds	Expectant Serial laboratories Serial growth ultrasounds	Expectant Serial laboratories Serial growth ultrasounds	Expectant Serial laboratories Serial growth ultrasounds	Desired termination
,	Case no.	1	2	£	4	5	9	7	8	6	10

ontinue
\cup
Ē
m
Ð
-
_
g

5

Case no.	Case Planned management no.	Complications	GA at delivery Delivery type	Delivery type	EBL (mL)	Genetics prenatal	EBL (mL) Genetics hCG trend prenatal	Subsequent Dx Treatment	Treatment
		Bilateral ovarian masses (largest $10 \times 9 \times 8 \text{ cm}$)							
1	Expectant Serial laboratories Serial growth ultrasounds	VB PTL	34 wk and 2 d	SVD	300	None	Nadir by 6 wk PP	None	None
12	Desired termination	VB	16 wk and 6 d D&E	D&E	250	None	Nadir by 12 wk PP	None	None
13	Desired termination	None	15 wk	D&C	50	None	Plateau at 2 wk PP	GTN FIGO stage 1	IV MTX
14	Expectant	Chorioamnionitis Postpartum hemorrhage	17 wk and 5 d SVD	SVD	500	46 XX	Nadir by 12 wk PP	None	None
Abbravia	ations: CD_resarean_delivery: D8.C	Abhravistions: () cesses delivery: D&C dilation and curettane: D&E dilation and evacuation: EICO. International Ecderation of Cynecolony and Obstetrics: CA. nestational ane. CTD. nestational trooboblastic	ilation and every	on: ElG.O. International	Federation of i	Gynecology a	ind Obstatrics: C.A. dest	Pational age: CTD gest	tational tronhohlast

disease; GTN, gestational hypertension; HELLP, hemolysis, elevated liver enzymes, low platelets; HTN, hypertension; IV, intravenous; MTX, methotrexate; PTL, preterm labor; PP, postpartum; SAB, spontaneous

abortion; SVD, spontaneous vaginal delivery; VB, vaginal bleeding; PRBC, packed red blood cells.

typically seen in the first trimester (**-Figs. 1–4** and **-Supplementary Video S1**) and should trigger a referral to a maternal-fetal medicine specialist for further imaging and potential diagnostic testing. With improved ultrasound technology and rising rates of ART,⁷ HMCF diagnoses may be made earlier and more frequently, highlighting the importance of data accrual on the course and outcome of these pregnancies.⁸

The differential diagnosis of a multicystic placenta with a coexisting fetus can be broad, as a multicystic placenta can represent a hydropic abortus, chromosomal abnormalities, digynic triploid conceptions, PMD, or a molar pregnancy. These distinct diagnoses have varying complications, potential outcomes, and management strategies. The ability to differentiate between these diagnoses is key for optimal counseling and management. Pregnancies with these sonographic findings should be evaluated by and co-managed with a maternal-fetal medicine subspecialist. Maternal serum α -fetoprotein (MSAFP) measurements and β hCG measurements are helpful in confirming the diagnosis. The levels in our case series are comparable to previous case series with β hCG levels greater than 150,000 mIU/mL. Previous cases series have suggested a plateau of β hCG levels in the second trimester and that a failure to reach a plateau was associated with increased risk of adverse pregnancy outcomes.⁷

Ultrasound, β hCG, and MSAFP may not provide sufficient data to differentiate between possible diagnoses; thus, invasive diagnostic testing may be necessary for genetic analysis. Amniocentesis can be utilized to evaluate for a triploidy in the coexistent fetus or the placenta as this would be suggestive of a partial hydatidiform mole. Previous literature has suggested CVS of the suspected molar tissue as an alternative via molecular genotyping and segregation analysis of paternal and placental alleles, as absence of maternal alleles can confirm a diandrogenic complete mole.⁹⁻¹¹ Our series is the first to report common use of invasive testing in CHMCF, and to show that 40% of invasive procedures may yield no growth or insufficient sample in these cases. Preprocedural counseling regarding invasive testing should include this potential outcome of testing.

Furthermore, CHM is well recognized to have the potential for local invasion and distant spread. It has also been suggested that persistent trophoblastic disease and metastatic GTN are more pervasive with a multifetal gestation with concurrent mole, up to 30% increased risk.¹² β hCG and molar volumes have been used to predict malignant potential, although this is an area where more research is needed.¹²

The presence of a CHMCF creates complications for both the mother and the fetus with the clinical course frequently complicated by vaginal bleeding, preeclampsia, hyperemesis gravidarum, hyperthyroidism, and gestational trophoblastic disease.¹⁰ Our case series describes the complication rates in a modern cohort, particularly highlighting the significance of morbid vaginal bleeding and hypertensive disorders of pregnancy in these women. A recent systemic review reported similar findings of a high rate of perinatal morbidities.¹³

Including the cases reported in this series, 16 reports of trizygotic pregnancy with two coexisting fetuses and a

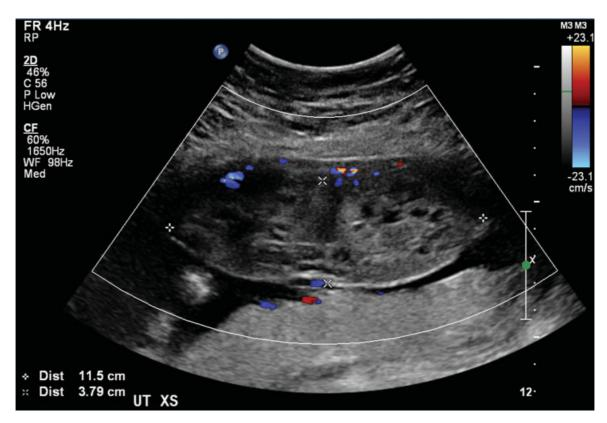

Fig. 1 Dizygotic pregnancy with large complete hydatidiform molar tissue and normal placenta.

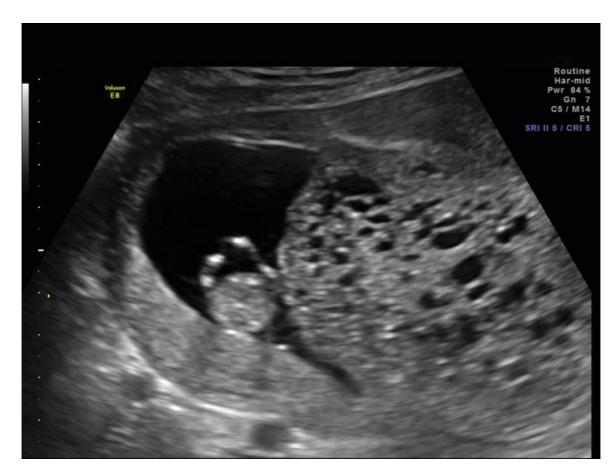

Fig. 2 Dizygotic pregnancy at 11 weeks and 4 days with complete hydatidiform molar tissue and viable fetus.

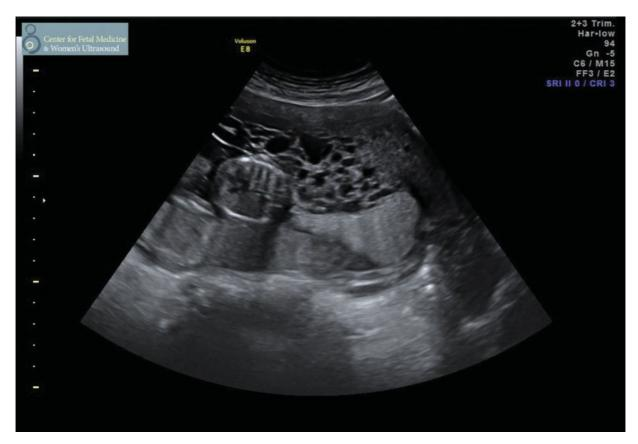

Fig. 3 Dizygotic pregnancy with complete hydatidiform molar tissue and abutting normal placenta from a viable fetus.

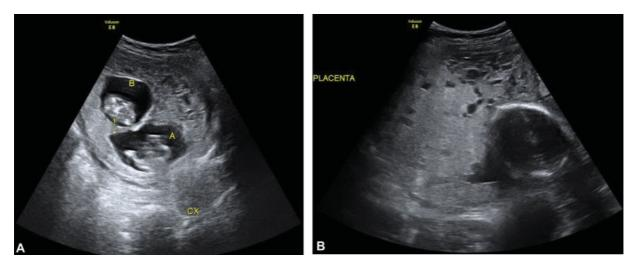

Fig. 4 Trizygotic pregnancy at (A) 11 weeks and 5 days with complete hydatidiform molar tissue and at (B) 24 weeks with the head of twin B and complete hydatidiform molar tissue.

complete mole have been reported (►**Table 4**).^{5,9,10,14–16} Of the 16 cases, 87.5% have been pregnancies conceived with ovulation induction medications. The clinical course of these pregnancies shows that vaginal bleeding is very common, presenting in 59% of the cases reported to date.

The risk of GTN is higher in the presence of a complete mole compared with a partial mole (14–20% compared with 1–5%).⁵ GTN can include invasive mole, choriocarcinoma, placental site trophoblastic tumor, and epithelioid tropho-

blastic tumor. The series reported here suggests that the incidence of GTN may be higher in CHMCF than in other molar pregnancies, with 28.6% of patients in this series having GTN. Although the group who opted for termination had a high percentage of GTN, the FIGO stages appeared to be lower. This highlights the importance of counseling regarding the risk of distant metastatic disease with expectant management and need for close patient follow-up postdelivery of patients with CHMCF.

co-existing twins
and two
ic pregnancies consisting of complete mole and two co-exist
nsisting of c
Jnancies cor
ygot
Cases of triz
Table 4

Study	Age (y)	Conception	GA at delivery (wk)	Maternal compli- cations	Pregnancy out- come	GTD	Postpartum therapy	Confirmation of diagnosis
Sauerbrei et al ¹⁴	23	Clomiphene	22	VB, PEC with severe features at 22 wk	Spontaneous abortion	No	MTX, ActD (5 cycles)	Postpartum by pla- cental pathology and elevated hCG
Ohmichi et al ¹⁵	34	hMG-hCG	17	VB	Spontaneous abortion	РТТ	N/A	Postpartum by pla- cental pathology and elevated hCG
Azuma et al ¹⁶	24	рМб-РСб	19	VB	Spontaneous abortion	No	N/A	Postpartum by pla- cental pathology
van de Geijn et al ²⁴	31	GIFT	24	VB	PTL, SVD, neonatal deaths of both twins	No	N/A	Antepartum US findings and elevat- ed hCG Confirmed postpartum
Shahabi et al ²⁵	25	Clomiphene	17	Hyperthyroidism, hyperemesis	Induced abortion due to hyperemesis	Choriocarcinoma, pulmonary metastasis	MTX (2 cycles)	Antepartum US findings and elevat- ed hCG Confirmed postpartum
Shozu et al ²⁶	31	IVF-ET	15	VB	Induced abortion due to VB	Invasive mole	MTX, ActD (6 cycles)	Postpartum by pa- thology and DNA polymorphisms in placental tissue
Higashino et al ²⁷	23	Clomiphene, hFSH-hCG	22	Hyperthyroidism, PEC with severe features, pulmo- nary edema	Induced abortion due to maternal status	Invasive mole	MTX (7 cycles), etoposide (2 cycles)	Antepartum US findings and elevat- ed hCG Confirmed postpartum
Gray-Henry et al ²⁸	31	Metrodin, hCG	16	Massive VB	Induced abortion due to life-threat- ening hemorrhage	No	N/A	Antepartum US findings and elevat- ed hCG Confirmed postpartum
Amr et al ²⁹	31	Clomiphene, hCG	30	None	PTL, SVD, neonatal death of 1 twin	No	N/A	Postpartum by pla- cental pathology and elevated hCG
Rajesh et al ¹¹	29	Spontaneous	24	VB	PTL, SVD, neonatal death of both twins	NO	N/A	Antepartum US findings and elevat- ed hCG Confirmed postpartum

(Continued)
4
e
P
Ta

Study	Age (y)	Conception	GA at delivery (wk)	Maternal compli- cations	Pregnancy out- come	GTD	Postpartum therapy	Confirmation of diagnosis
Malhotra et al ¹²	29	Spontaneous	21	VB	Spontaneous abortion	ON	N/A	Antepartum US findings and elevat- ed hCG Confirmed postpartum
Takagi et al ³⁰	37	hMG, hCG	28	Cerclage placed	PTL, CD for malpre- sentation, survival of both twins	Invasive mole, pul- monary metastases	MTX (6 cycles)	Antepartum US findings and elevat- ed hCG Confirmed postpartum
Bovicelli et al ⁸	32	ICS	31	VB	Emergency CD for nonreassuring fetal testing, IUFD of one twin (fetomaternal hemorrhage)	ON	N/A	Antepartum US findings and elevat- ed hCG CVS c/w all paternal genotype Confirmed postpartum
Steigrad et al ³¹	40	IVF	34	VB	CD due to VB, sur- vival of both twins	Metastatic GTN, pulmonary metastases	MTX, FA (3 cycles)	Antepartum US findings and elevat- ed hCG Confirmed postpartum
Ko et al ³²	36	IVF-ET, donor embryo	33	PEC with severe features	CD due to PEC, sur- vival of both twins	ON	N/A	Antepartum US findings and elevat- ed hCG Confirmed postpartum
This study	30	GnTp, IUI	16	HELLP	SAB of twin B, then induced abortion of twin A due to ma- ternal status	Metastatic GTN, pulmonary metastases	MTX	Antepartum US findings and elevat- ed hCG Confirmed postpar- tum (twin A unre- markable, twin B partial mole)
Abbreviations: ActD, actin gamete intrafallopian trar syndrome: hFSH, human f fertilization; MTX, methol	nomycin D; nsfer; GTD, ollicle stimu trexate; PEC	Abbreviations: ActD, actinomycin D; CD, cesarean delivery: EMA-CO, etoposide, methotrexate, actinomycin D, cyclophosphamide, vincristine; ET, embryo transfer; FA, folinic acid; GA, gestational age; GIFT, gamete intrafallopian transfer; GTD, gestational trophoblastic neoplasia; hCG, human chorionic gonadotropin; HEELP, hemolysis elevated liver enzymes low platelets syndrome; hFSH, human follicle stimulating hormone; hMG, human menopausal gonadotropin; ICSI, intracytoplasmic spermatic injection; IUFD, intrauterine fetal demise; IUI, intrauterine injection; IVF, in vitro fettilization; MTX, methotrexate; PEC, preeclampsia; PT, preterm; PTL, preterm labor; SAB, spontaneous abortion; SVD, spontaneous vaginal delivery; VB, vaginal bleeding.	O, etoposidé ase; GTN, ge 1 menopausa PTL, preterm	. methotrexate, actinomy stational trophoblastic ne donadotropin; ICSI, intra labor; SAB, spontaneous	e, methotrexate, actinomycin D, cyclophosphamide, vincristine; ET, embryo transfer; FA, folinic acid; GA, gestational age; GIFT, estational trophoblastic neoplasia; hCG, human chorionic gonadotropin; HEELP, hemolysis elevated liver enzymes low platelets al gonadotropin; ICSI, intracytoplasmic spermatic injection; IUFD, intrauterine fetal demise; IUI, intrauterine injection; IVF, in vitro n labor; SAB, spontaneous abortion; SVD, spontaneous vaginal delivery; VB, vaginal bleeding.	, vincristine; ET, embryo t rionic gonadotropin; HEEI ection; IUFD, intrauterine 1 ous vaginal delivery; VB, v	ransfer; FA, folinic acid; G P, hemolysis elevated live fetal demise; IUI, intrauter aginal bleeding.	A, gestational age; GIFT, er enzymes low platelets rine injection; IVF, in vitro

A recent meta-analysis by Albright et al states that the risk of GTN in patients with normalization of β HCG by day 56, or after 8 weeks, is 0.35% for complete mole and 0.03% for partial mole.¹⁷ This is in contrast to our series, where 50% of CHMCF patients who developed GTN had a nadir of β hCG by day 56. More studies and collaborative efforts are warranted to further evaluate the possibility of additional risk of GTN. It is well known that CHMCF carries a much greater risk of pregnancy complication if expectant management is performed, with increased risk of vaginal bleeding, preeclampsia, and preterm labor, but the increased risk of CTN, and this may indicate a longer period of serial β hCG measurements and surveillance and should prompt extensive patient counseling.^{1,3,4}

One of the greatest strengths of our study is that this is the largest series to date for obstetric data in CHMCF and includes a wide geographic region. Additionally, the use of social media to engage physicians from across the country is a novel approach to transmural collaborations, instead of individual reports of complex cases. Once connected, the physicians were able to use a standardized collection of data across institutions, giving more uniformity to the data for comparison. Although our study has many strengths, it is limited by the potential of selection bias, and given its retrospective recall of cases, the worst cases with the poorest outcomes could have been collected and reviewed. Furthermore, the observational nature of the study cannot truly compare the management protocols, as is often the case with rare disorders.

Conclusion

Overall, our findings demonstrate that it is possible to manage CHMCF expectantly but requires shared decisionmaking while factoring in maternal antepartum and peripartum risks, as well as increased risk of subsequent metastatic GTN. This case series can serve as a tool for engaging in full counseling of patients about the varied and potentially significant outcomes of CHMCF gestations, which are likely to be on the rise with the increasing use of ART.

Additionally, it is also important to consider innovative methods of extramural collaboration to amplify data accrual for rare disorders, such as CHMCF. This case series demonstrates a novel collaboration, as the idea was initiated in a private social media group of physicians and resulted in a wide collaborative effort from institutions across the United States. These same methods can be used with other rare complications to expand our knowledge base and lead to more meaningful observations from which to draw conclusions.

Supplementary Video S1

Dizygotic pregnancy with complete hydatidiform molar tissue and a viable fetus with normal placental tissue. Online content including video sequences viewable at: https://www.thieme-connect.com/products/ ejournals/html/10.1055/a-1678-3563. Conflict of Interest None declared.

References

- 1 Sebire NJ, Foskett M, Paradinas FJ, et al. Outcome of twin pregnancies with complete hydatidiform mole and healthy co-twin. Lancet 2002;359(9324):2165–2166
- 2 Steller MA, Genest DR, Bernstein MR, Lage JM, Goldstein DP, Berkowitz RS. Natural history of twin pregnancy with complete hydatidiform mole and coexisting fetus. Obstet Gynecol 1994;83 (01):35–42
- 3 Lin LH, Maestá I, Braga A, et al. Multiple pregnancies with complete mole and coexisting normal fetus in North and South America: a retrospective multicenter cohort and literature review. Gynecol Oncol 2017;145(01):88–95
- 4 Matsui H, Sekiya S, Hando T, Wake N, Tomoda Y. Hydatidiform mole coexistent with a twin live fetus: a national collaborative study in Japan. Hum Reprod 2000;15(03):608–611
- 5 Vassilakos P, Riotton G, Kajii T. Hydatidiform mole: two entities. A morphologic and cytogenetic study with some clinical consideration. Am J Obstet Gynecol 1977;127(02):167–170
- 6 Fishman DA, Padilla LA, Keh P, Cohen L, Frederiksen M, Lurain JR. Management of twin pregnancies consisting of a complete hydatidiform mole and normal fetus. Obstet Gynecol 1998;91(04): 546–550
- 7 Lee SW, Kim MY, Chung JH, Yang JH, Lee YH, Chun YK. Clinical findings of multiple pregnancy with a complete hydatidiform mole and coexisting fetus. J Ultrasound Med 2010;29(02):271–280
- 8 Bovicelli L, Ghi T, Pilu G, et al. Prenatal diagnosis of a complete mole coexisting with a dichorionic twin pregnancy: case report. Hum Reprod 2004;19(05):1231–1234
- 9 Wax JR, Pinette MG, Chard R, Blackstone J, Do, Cartin A. Prenatal diagnosis by DNA polymorphism analysis of complete mole with coexisting twin. Am J Obstet Gynecol 2003;188(04):1105–1106
- 10 Vejerslev LO. Clinical management and diagnostic possibilities in hydatidiform mole with coexistent fetus. Obstet Gynecol Surv 1991;46(09):577–588
- 11 Rajesh U, Cohn MR, Foskett MA, Fisher RA, el Zaki D. Triplet pregnancy with a coexisting complete hydatidiform mole of monospermic origin in a spontaneous conception. BJOG 2000; 107(11):1439–1442
- 12 Malhotra N, Deka D, Takkar D, Kochar S, Goel S, Sharma MC. Hydatiform mole with coexisting live fetus in dichorionic twin gestation. Eur J Obstet Gynecol Reprod Biol 2001;94(02):301–303
- 13 Zilberman Sharon N, Maymon R, Melcer Y, Jauniaux E. Obstetric outcomes of twin pregnancies presenting with a complete hydatidiform mole and coexistent normal fetus: a systematic review and meta-analysis. BJOG 2020;127(12):1450–1457
- 14 Sauerbrei EE, Salem S, Fayle B. Coexistent hydatidiform mole and live fetus in the second trimester: an ultrasound study. Radiology 1980;135(02):415–417
- 15 Ohmichi M, Tasaka K, Suehara N, Miyake A, Tanizawa O. Hydatidiform mole in a triplet pregnancy following gonadotropin therapy. Acta Obstet Gynecol Scand 1986;65(05):523–524
- 16 Azuma C, Saji F, Takemura M, et al. Triplet pregnancy involving complete hydatidiform mole and two fetuses: genetic analysis by deoxyribonucleic acid fingerprint. Am J Obstet Gynecol 1992;166 (02):664–667
- 17 Albright BB, Shorter JM, Mastroyannis SA, Ko EM, Schreiber CA, Sonalkar S. Gestational trophoblastic neoplasia after human chorionic gonadotropin normalization following molar pregnancy: a systematic review and meta-analysis. Obstet Gynecol 2020; 135(01):12–23
- 18 Nayeri UA, West AB, Grossetta Nardini HK, Copel JA, Sfakianaki AK. Systematic review of sonographic findings of placental mesenchymal dysplasia and subsequent pregnancy outcome. Ultrasound Obstet Gynecol 2013;41(04):366–374

- 19 Jauniaux E, Brown R, Snijders RJ, Noble P, Nicolaides KH. Early prenatal diagnosis of triploidy. Am J Obstet Gynecol 1997;176 (03):550–554
- 20 Cohen MC, Roper EC, Sebire NJ, Stanek J, Anumba DO. Placental mesenchymal dysplasia associated with fetal aneuploidy. Prenat Diagn 2005;25(03):187–192
- 21 Szulman AE, Surti U. The syndromes of hydatidiform mole. I. Cytogenetic and morphologic correlations. Am J Obstet Gynecol 1978;131(06):665–671
- 22 Kajii T, Ohama K. Androgenetic origin of hydatidiform mole. Nature 1977;268(5621):633–634
- 23 Ohama K, Kajii T, Okamoto E, et al. Dispermic origin of XY hydatidiform moles. Nature 1981;292(5823):551–552
- 24 van de Geijn EJ, Yedema CA, Hemrika DJ, Schutte MF, ten Velden JJ. Hydatidiform mole with coexisting twin pregnancy after gamete intra-fallopian transfer. Hum Reprod 1992;7(04):568–572
- 25 Shahabi S, Naome G, Cobin L, et al. Complete hydatidiform mole and coexisting normal fetuses. A report of two cases with contrasting outcomes. J Reprod Med 1997;42(11):756–760
- 26 Shozu M, Akimoto K, Kasai T, Inoue M, Michikura Y. Hydatidiform moles associated with multiple gestations after assisted reproduction: diagnosis by analysis of DNA fingerprint. Mol Hum Reprod 1998;4(09):877–880

- 27 Higashino M, Harada N, Hataya I, Nishimura N, Kato M, Niikawa N. Trizygotic pregnancy consisting of two fetuses and a complete hydatidiform mole with dispermic androgenesis. Am J Med Genet 1999;82(01):67–69
- 28 Gray-Henry DM, Ravindranath NT, Adeghe JH. Triplet pregnancy with complete hydatidiform mole coexisting with two fetuses. J Obstet Gynaecol 1999;19(01):80–81
- 29 Amr MF, Fisher RA, Foskett MA, Paradinas FJ. Triplet pregnancy with hydatidiform mole. Int J Gynecol Cancer 2000;10(01): 76–81
- 30 Takagi K, Unno N, Hyodo HE, et al. Complete hydatidiform mole in a triplet pregnancy coexisting two viable fetuses: case report and review of the literature. J Obstet Gynaecol Res 2003;29(05): 330–338
- 31 Steigrad SJ, Robertson G, Kaye AL. Serial hCG and ultrasound measurements for predicting malignant potential in multiple pregnancies associated with complete hydatidiform mole: a report of 2 cases. J Reprod Med 2004;49(07): 554–558
- 32 Ko PC, Peng HH, Soong YK, Chang SD. Triplet pregnancy complicated with one hydatidiform mole and preeclampsia in a 46,XY female with gonadal dysgenesis. Taiwan J Obstet Gynecol 2007;46 (03):276–280