

SUBSPECIALTY PROCEDURES

HARVEST AND APPLICATION OF BONE MARROW ASPIRATE CONCENTRATE TO ADDRESS ACETABULAR CHONDRAL DAMAGE DURING HIP ARTHROSCOPY

Scott D. Martin, MD, Christopher T. Eberlin, BS, Michael P. Kucharik, MD, Nathan J. Cherian, MD

Published outcomes of this procedure can be found at: *J Bone Joint Surg Am.* 2022 Jan 5; 104(1):4-14, and *Orthop J Sports Med.* 2021 Dec 7;9(12):23259671211059170.

Investigation performed at Massachusetts General Hospital, Mass General Brigham, Boston, Massachusetts

COPYRIGHT © 2023 THE AUTHORS. PUBLISHED BY THE JOURNAL OF BONE AND JOINT SURGERY, INCORPORATED. ALL RIGHTS RESERVED.



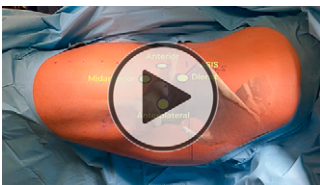

Click the arrow above or go to surgicaltechniques.jbjs.org to view the video article described in this summary.

Abstract

Background: During hip arthroscopy, managing concomitant cartilage damage and chondrolabral junction breakdown remains an ongoing challenge for orthopaedic surgeons, as previous studies have associated such lesions with inferior postoperative outcomes¹⁻⁷. Although higher-level studies are needed to fully elucidate the benefits, recent literature has provided supporting preliminary evidence for the utilization of bone marrow aspirate concentrate (BMAC) in patients with moderate cartilage damage and full-thickness chondral flaps undergoing acetabular labral repair^{7,8}. Thus, as the incorporation of orthobiologics continues to advance, there is a clinical demand for an efficient and reliable BMAC-harvesting technique that utilizes an anatomical location with a substantial concentration of connective tissue progenitor (CTP) cells, while avoiding donor-site morbidity and minimizing additional operative time. Thus, we present a safe and technically feasible approach for harvesting bone marrow aspirate from the body of the ilium, followed by centrifugation and application during hip arthroscopy.

Description: After induction of anesthesia and appropriate patient positioning, a quadrilateral arrangement of arthroscopic portals is established to perform puncture capsulotomy⁹. Upon arthroscopic visualization of cartilage/chondrolabral junction injury, 52 mL of whole venous blood is promptly obtained from an intravenous access site and combined with 8 mL of anticoagulant citrate dextrose solution A (ACD-A). The mixture is centrifuged to yield approximately 2 to 3 mL of platelet-rich plasma (PRP) and 17 to 18 mL of platelet-poor plasma (PPP). Then, approaching along the coronal plane and aiming toward the anterior-superior iliac spine under fluoroscopic guidance, a heparin-rinsed Jamshidi bone marrow biopsy needle is driven through the lateral cortex of the ilium just proximal to the sourcil. Under a relative negative-

Disclosure: The **Disclosure of Potential Conflicts of Interest** forms are provided with the online version of the article (<http://links.lww.com/JBSEST/A410>).

This is an open-access article distributed under the terms of the [Creative Commons Attribution-Non Commercial-No Derivatives License 4.0](https://creativecommons.org/licenses/by-nc-nd/4.0/) (CCBY-NC-ND), where it is permissible to download and share the work provided it is properly cited. The work cannot be changed in any way or used commercially without permission from the journal.

pressure vacuum, bone marrow is aspirated into 3 separate heparin-rinsed 50 mL syringes, each containing 5 mL of ACD-A. Slow and steady negative pressure should be used to pull back on the syringe plunger to aspirate a total volume of 40 mL into each syringe. To avoid pelvic cavity compromise and minimize the risk of mobilizing marrow-space contents, care should be taken to ensure that no forward force or positive pressure is applied during the aspiration process. A total combined bone marrow aspirate/ACD-A mixture of approximately 120 mL is consistently harvested and subsequently centrifuged to yield roughly 4 to 6 mL of BMAC. The final mixture containing BMAC, PRP, and PPP is combined with thrombin to generate a megaclot, which is then applied to the central compartment of the hip.

Alternatives: Currently, strategies to address acetabular cartilage lesions may include microfracture, autologous chondrocyte implantation, matrix-induced autologous chondrocyte implantation, autologous matrix-induced chondrogenesis, osteochondral allografts, and orthobiologics¹⁰. Orthobiologics have shown mixed yet promising results for addressing musculoskeletal injuries and may include bone-marrow-derived mesenchymal stromal cells, adipose tissue derivatives, and PRP^{7,8,11,12}. Specifically, bone marrow aspirate can be harvested from numerous locations, such as the iliac crest, the proximal aspect of the humerus, the vertebral body, and the distal aspect of the femur. Moreover, alternative approaches have utilized multiple-site and/or needle-redirection techniques to optimize cellular yield^{16,17}, while also appreciating the potentially variable cellular characteristics of aspirated and/or processed samples¹⁸. However, previous literature has demonstrated that the body of the ilium contains a CTP cell concentration that is similar to or greater than other harvest locations when utilizing this outlined single-site and unidirectional aspirating technique^{13,14}.

Rationale: This versatile and updated technique is a safe and reproducible method for BMAC harvesting, processing, and application that avoids donor-site morbidity, obtains a substantial concentration of CTP cells, minimizes additional operative time, and limits the hip arthroscopy and aspiration to a single procedure¹⁵. Specifically, this technique details an evidence-supported approach to addressing chondral injury in patients undergoing acetabular labral repairs^{7,8}.

Expected Outcomes: Patients with moderate cartilage damage treated with BMAC at the time of labral repair experienced significantly greater improvements in functional outcomes at 12 and 24 months postoperatively compared with similar patients without BMAC augmentation⁷. Furthermore, patients with full-thickness chondral flaps treated with BMAC at the time of arthroscopic labral repair demonstrated significantly greater improvements in functional outcomes at 12 months compared with microfracture. Moreover, 77.6% of the BMAC cohort reached the minimal clinically important difference threshold for the International Hip Outcome Tool-33 (iHOT-33) compared with 50.0% in the microfracture group⁸.

Important Tips:

- Utilize the previously established Dienst arthroscopic portal for the bone marrow aspiration in order to avoid secondary donor site morbidity.
- Under fluoroscopic guidance, approach the ilium along the coronal plane, aiming toward the anterior superior iliac spine.
- With a heparin-rinsed Jamshidi bone marrow biopsy needle, penetrate the lateral cortex of the ilium just proximal to the sourcil in order to consistently harvest a total combined bone marrow aspirate/ACD-A volume of approximately 120 mL.
- Simultaneously perform the bone marrow aspirate and whole venous blood centrifugation during the hip arthroscopy procedure in order to minimize additional operative time.
- Bone marrow aspiration should be performed without applied traction in order to minimize the risk of neurovascular complications associated with extended traction time.

Acronyms and Abbreviations:

- ACD-A = anticoagulant citrate dextrose solution A
- ADSCs = adipose-derived stem cells

- ASIS = anterior superior iliac spine
- BMAC = bone marrow aspirate concentrate
- CI = confidence interval
- CTP = connective tissue progenitor
- DVT = deep vein thrombosis
- HOS-ADL = Hip Outcome Score, Activities of Daily Living
- iHOT-33 = International Hip Outcome Tool-33
- MCID = minimal clinically important difference
- MRA = magnetic resonance arthrogram
- MSCs = mesenchymal stromal cells
- PPP = platelet-poor plasma
- PRP = platelet-rich plasma
- RBCs = red blood cells
- SD = standard deviation
- T1 = longitudinal relaxation time
- T2 = transverse relaxation time
- WBCs = white blood cells

Acknowledgment

NOTE: Video Production and Animation by Nicole Wolf, MS ©2023.

Scott D. Martin, MD¹

Christopher T. Eberlin, BS¹

Michael P. Kucharik, MD¹

Nathan J. Cherian, MD¹

¹Department of Orthopedics, Sports Medicine Center, Mass General Brigham, Boston, Massachusetts

Email for corresponding author: christopher.eberlin@gmail.com

References

1. Nwachukwu BU, McCormick F, Martin SD. Arthroscopic technique for chondrolabral capsular preservation during labral repair and acetabular osteoplasty. *Arthrosc Tech*. 2013 Jun 14;2(3):e213-6.
2. Philippon MJ, Briggs KK, Fagrelus T, Patterson D. Labral refixation: current techniques and indications. *HSS J*. 2012 Oct;8(3):240-4.
3. Beck M, Leunig M, Parvizi J, Boutier V, Wyss D, Ganz R. Anterior femoroacetabular impingement: part II. Midterm results of surgical treatment. *Clin Orthop Relat Res*. 2004 Jan;(418):67-73.
4. Chandrasekaran S, Darwish N, Gui C, Lodhia P, Suarez-Ahedo C, Domb BG. Outcomes of Hip Arthroscopy in Patients with Tönnis Grade-2 Osteoarthritis at a Mean 2-Year Follow-up: Evaluation Using a Matched-Pair Analysis with Tönnis Grade-0 and Grade-1 Cohorts. *J Bone Joint Surg Am*. 2016 Jun 15;98(12):973-82.
5. Domb BG, Chaharbakhshi EO, Rybalko D, Close MR, Litrenta J, Perets I. Outcomes of Hip Arthroscopic Surgery in Patients With Tönnis Grade 1 Osteoarthritis at a Minimum 5-Year Follow-up: A Matched-Pair Comparison With a Tönnis Grade 0 Control Group. *Am J Sports Med*. 2017 Aug;45(10):2294-302.
6. Byrd JWT, Jones KS, Bardowski EA. Influence of Tönnis grade on outcomes of arthroscopy for FAI in athletes: a comparative analysis. *J Hip Preserv Surg*. 2018 Apr 24;5(2):162-5.
7. Martin SD, Kucharik MP, Abraham PF, Nazal MR, Meek WM, Varady NH. Functional Outcomes of Arthroscopic Acetabular Labral Repair with and without Bone Marrow Aspirate Concentrate. *J Bone Joint Surg Am*. 2022 Jan 5;104(1):4-14.
8. Kucharik MP, Abraham PF, Nazal MR, Varady NH, Eberlin CT, Meek WM, Naessig SA, Martin SD. Treatment of Full-Thickness Acetabular Chondral Flaps During Hip Arthroscopy: Bone Marrow Aspirate Concentrate Versus Microfracture. *Orthop J Sports Med*. 2021 Dec 7;9(12):23259671211059170.

9. Conaway WK, Martin SD. Puncture Capsulotomy During Hip Arthroscopy for Femoroacetabular Impingement: Preserving Anatomy and Biomechanics. *Arthrosc Tech*. 2017 Nov 27;6(6):e2265-9.
10. Bagheri K, Sierra F, Jamali AA. Acetabular cartilage repair: state of the art in surgical treatment. *J Hip Preserv Surg*. 2020 Aug 6;7(2):205-24.
11. Schroeder A, Rubin JP, Kokai L, Sowa G, Chen J, Onishi K. Use of Adipose-Derived Orthobiologics for Musculoskeletal Injuries: A Narrative Review. *PM R*. 2020 Aug;12(8):805-16.
12. Miller LE, Parrish WR, Roides B, Bhattacharyya S. Efficacy of platelet-rich plasma injections for symptomatic tendinopathy: systematic review and meta-analysis of randomised injection-controlled trials. *BMJ Open Sport Exerc Med*. 2017 Nov 6;3(1):e000237.
13. Nazal MR, McCarthy MBR, Mazzocca AD, Martin SD. Connective Tissue Progenitor Analysis of Bone Marrow Aspirate Concentrate Harvested From the Body of the Ilium During Arthroscopic Acetabular Labral Repair. *Arthroscopy*. 2020 May;36(5):1311-20.
14. Otto A, Muench LN, Kia C, Baldino JB, Mehl J, Dyrna F, Voss A, McCarthy MB, Nazal MR, Martin SD, Mazzocca AD. Proximal Humerus and Ilium Are Reliable Sources of Bone Marrow Aspirates for Biologic Augmentation During Arthroscopic Surgery. *Arthroscopy*. 2020 Sep;36(9):2403-11.
15. Stelzer JW, Martin SD. Use of Bone Marrow Aspirate Concentrate with Acetabular Labral Repair for the Management of Chondrolabral Junction Breakdown. *Arthrosc Tech*. 2018 Sep 1;7(10):e981-7.
16. Kouroupis D, Ahari AF, Correa D, Shammaa R. Intralesional Injection of Bone Marrow Aspirate Concentrate for the Treatment of Osteonecrosis of the Knee Secondary to Systemic Lupus Erythematosus: A Case Report. *Front Bioeng Biotechnol*. 2020 Mar 20;8:202.
17. Oliver K, Awan T, Bayes M. Single- Versus Multiple-Site Harvesting Techniques for Bone Marrow Concentrate: Evaluation of Aspirate Quality and Pain. *Orthop J Sports Med*. 2017 Aug 29;5(8):2325967117724398.
18. Brozovich A, Sinicrope BJ, Bauza G, Niclot FB, Lintner D, Taraballi F, McCulloch PC. High Variability of Mesenchymal Stem Cells Obtained via Bone Marrow Aspirate Concentrate Compared With Traditional Bone Marrow Aspiration Technique. *Orthop J Sports Med*. 2021 Dec 6;9(12):23259671211058459.