CORRECTION Open Access

## Correction to: Cardiac rupture complicating acute myocardial infarction: the clinical features from an observational study and animal experiment



Qun Lu<sup>1\*</sup>, Ping Liu<sup>1</sup>, Jian-Hua Huo<sup>1</sup>, Yan-Ni Wang<sup>1</sup>, Ai-Qun Ma<sup>1</sup>, Zu-Yi Yuan<sup>1</sup>, Xiao-Jun Du<sup>2,3</sup> and Ling Bai<sup>1</sup>

Correction to: BMC Cardiovasc Disord (2020) https://doi.org/10.1186/s12872-020-01683-y

Following publication of the original article [1], the authors identified errors in Figs. 4 and 5. The correct figures are given below:

## **Author details**

<sup>1</sup>Department of Cardiovascular Medicine, First Affiliated Hospital, School of Medicine of Xi'an Jiaotong University, No.277 Yanta West Road, Xi'an, Shaanxi 710061, P. R. China. <sup>2</sup>Experimental Cardiology Lab, Baker Heart and Diabetes Institute, 75 Commercial Road, Melbourne, Victoria 3004, Australia. <sup>3</sup>College of Basic Medical Sciences, Xi'an Jiaotong University Health Science Center, Xi'an, Shannxi Province, P. R. China.

Published online: 08 October 2020

## Reference

 Lu Q, et al. Cardiac rupture complicating acute myocardial infarction: the clinical features from an observational study and animal experiment. BMC Cardiovasc Disord. 2020;20:409 https://doi.org/10.1186/s12872-020-01683-y.

The original article can be found online at https://doi.org/10.1186/s12872-020-01683-y.

Full list of author information is available at the end of the article

© The Author(s). 2020 **Open Access** This article is licensed under a Creative Commons Attribution 4.0 International License, which permits use, sharing, adaptation, distribution and reproduction in any medium or format, as long as you give appropriate credit to the original author(s) and the source, provide a link to the Creative Commons licence, and indicate if changes were made. The images or other third party material in this article are included in the article's Creative Commons licence, unless indicated otherwise in a credit line to the material. If material is not included in the article's Creative Commons licence and your intended use is not permitted by statutory regulation or exceeds the permitted use, you will need to obtain permission directly from the copyright holder. To view a copy of this licence, visit http://creativecommons.org/licenses/by/4.0/. The Creative Commons Public Domain Dedication waiver (http://creativecommons.org/publicdomain/zero/1.0/) applies to the data made available in this article, unless otherwise stated in a credit line to the data.

<sup>\*</sup> Correspondence: luqun00@163.com

<sup>&</sup>lt;sup>1</sup>Department of Cardiovascular Medicine, First Affiliated Hospital, School of Medicine of Xi'an Jiaotong University, No.277 Yanta West Road, Xi'an, Shaanxi 710061, P. R. China

Lu et al. BMC Cardiovascular Disorders (2020) 20:441 Page 2 of 2





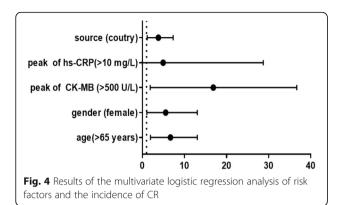

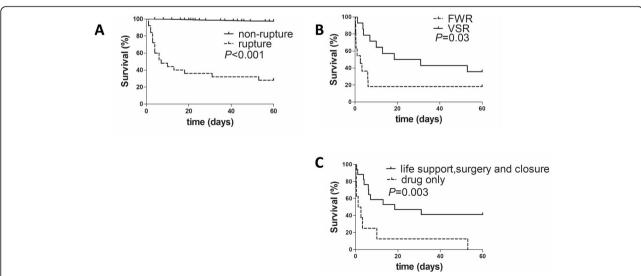

**Fig. 5** Survival curves of patients with cardiac rupture. **a** compared between in STEMI patients with and without CR. **b** compared between FWR group and VSR group. **c** compared between drug treatment only and life support, surgery and closure in CR. FWR: free wall rupture, VSR: ventricular septum rupture